

Why should surgeons need an understanding of wound healing? Why do wound infections have to be treated? Is the wound closed or left open? The classic approach is to suture and heal by first intention. The new approach is to debride and heal by second intention.

SMALL ANIMAL SURGERY SECRETS

Second Edition

**Questions and Answers
Reveal the Secrets
to the Principles and
Practice of Small
Animal Surgery**

JOSEPH HARARI, DVM, MS, DACVS

When should a wound be closed? When should it be treated? Are there the commonest cause of extrahepatic biliary obstruction?

HANLEY & BELFUS, INC.

An Imprint of Elsevier

The Curtis Center
Independence Square West
Philadelphia, Pennsylvania 19106-3399

SMALL ANIMAL SURGERY SECRETS
Copyright © 2004, 2000 Hanley & Belfus, Inc.

1-56053-579-2

No part of this publication may be reproduced or transmitted in any form or by any means, electronic or mechanical, including photocopy, recording, or any information storage and retrieval system, without permission in writing from the publisher.

Permissions may be sought directly from Elsevier Inc. Rights Department in Philadelphia, USA: phone: (+1)215 238 7869, fax: (+1) 215 238 2239, email: healthpermissions@elsevier.com. You may also complete your request on-line via the Elsevier Science homepage (<http://www.elsevier.com>, by selecting "Customer Support" and then "Obtaining Permissions.")

Notice

Veterinary Medicine is an ever-changing field. Standard safety precautions must be followed, but as new research and clinical experience broaden our knowledge, changes in treatment and drug therapy may become necessary or appropriate. Readers are advised to check the most current product information provided by the manufacturer of each drug to be administered to verify the recommended dose, the method and duration of administration, and contraindications. It is the responsibility of the treating physician, relying on experience and knowledge of the patient, to determine dosages and the best treatment for each individual patient. Neither the Publisher nor the author assumes any liability for any injury and/or damage to persons or property arising from this publication.

The Publisher

*In honor and memory of my uncle,
Zvi Eder,
a Pioneer of the Promised Land*

Acquisitions Editor: Liz Fathman

Developmental Editor: Jolynn Gower

Design Manager: Bill Drone

Publishing Services Manager: Gayle May

Marketing Manager: Greg Heth

International Standard Book Number 1-56053-579-2

Printed in the United States of America

Last digit is the print number: 9 8 7 6 5 4 3 2 1

HANLEY & BELFUS, INC.

An Imprint of Elsevier

The Curtis Center
Independence Square West
Philadelphia, Pennsylvania 19106-3399

SMALL ANIMAL SURGERY SECRETS
Copyright © 2004, 2000 Hanley & Belfus, Inc.

1-56053-579-2

No part of this publication may be reproduced or transmitted in any form or by any means, electronic or mechanical, including photocopy, recording, or any information storage and retrieval system, without permission in writing from the publisher.

Permissions may be sought directly from Elsevier Inc. Rights Department in Philadelphia, USA: phone: (+1)215 238 7869, fax: (+1) 215 238 2239, email: healthpermissions@elsevier.com. You may also complete your request on-line via the Elsevier Science homepage (<http://www.elsevier.com>, by selecting "Customer Support" and then "Obtaining Permissions.")

Notice

Veterinary Medicine is an ever-changing field. Standard safety precautions must be followed, but as new research and clinical experience broaden our knowledge, changes in treatment and drug therapy may become necessary or appropriate. Readers are advised to check the most current product information provided by the manufacturer of each drug to be administered to verify the recommended dose, the method and duration of administration, and contraindications. It is the responsibility of the treating physician, relying on experience and knowledge of the patient, to determine dosages and the best treatment for each individual patient. Neither the Publisher nor the author assumes any liability for any injury and/or damage to persons or property arising from this publication.

The Publisher

*In honor and memory of my uncle,
Zvi Eder,
a Pioneer of the Promised Land*

Acquisitions Editor: Liz Fathman

Developmental Editor: Jolynn Gower

Design Manager: Bill Drone

Publishing Services Manager: Gayle May

Marketing Manager: Greg Heth

International Standard Book Number 1-56053-579-2

Printed in the United States of America

Last digit is the print number: 9 8 7 6 5 4 3 2 1

CONTRIBUTORS

Tannaz Amalsadvala, BVSc, AH, MS

Veterinarian/Post-doctoral Fellow
Scott-Ritchey Research Center
College of Veterinary Medicine
Auburn University, Alabama

Kenneth E. Bartels, DVM, MS

McCasland Professor of Laser Surgery, Cohn
Chair for Animal Care
Veterinary Clinical Sciences
College of Veterinary Medicine
Oklahoma State University
Stillwater, Oklahoma

Trevor N. Bebachuk, DVM, DACVS

Associate Professor Small Animal Surgery
Small Animal Clinical Sciences
Western College of Veterinary Medicine
University of Saskatchewan
Saskatoon, Saskatchewan
Canada

Randy J. Boudrieau, DVM, DACVS

Professor of Surgery
Clinical Sciences
Tufts University School of Veterinary
Medicine
Tufts University
North Grafton, Massachusetts
Section Head – Small Animal Surgery
Clinical Sciences
Foster Hospital for Small Animals
North Grafton, Massachusetts

Elaine R. Caplan, DVM, DABVP, DACVS

Capital Area Veterinary Specialists
Austin, Texas

Bradley R. Coolman, DVM, MS, DACVS

Adjunct Assistant Professor
Veterinary Clinical Medicine
Purdue University
West Lafayette, Indiana
Chief of Surgery
Veterinary Surgical Services
Fort Wayne, Indiana

**Curtis W. Dewey, DVM, MS, DACVS,
DACVIM (Neurology)**

Long Island Veterinary Specialists
Plainview, New York

Dianne Dunning, DVM, MS, DACVS

Assistant Professor
Department of Veterinary Clinical Medicine
University of Illinois, College of Veterinary
Medicine
Urbana, Illinois

James M. Fingerroth, DVM, DACVS

Veterinary Specialists of Rochester
Rochester, New York

Randall B. Fitch, DVM, MS, DACVS

Veterinary Surgery Associates
San Mateo, California

J. David Fowler, DVM, MVSc, DACVS

Gulf Coast Veterinary Specialists
Houston, Texas

Joanne N. Franks, DVM, DACVS

Surgeon
Dallas Veterinary Surgical Center
Dallas, Texas

Lynetta J. Freeman, DVM, MS, DACVS

Director
Franchise Development
Ethicon Endo-Surgery, Inc.
Cincinnati, Ohio

Thomas R. Fry, DVM, MS, DACVS

Owner
Cascade Veterinary Specialists
Issaquah, Washington

Joseph C. Glennon, VMD, DACVS

Senior Surgeon
Department of Surgery
Veterinary Specialties Referral Center
Pattersonville, New York

Barbara R. Gores, DVM, DACVS

Arizona Veterinary Surgery
Tucson, Arizona

John Haburjak, DVM, DACVS

Chief of Surgery
Berkeley Center for Special Veterinary
Services of Surgery
(Orthopedic, Soft Tissue, Neurosurgical)
Berkeley, California
Associate/Consultant
Veterinary Orthopedic and Surgery Service
Fremont, California

Joseph Harari, MS, DVM, DACVS

Veterinary Surgical Specialists
Spokane, Washington

Patricia A. Heine, DVM, PhD

Indianapolis, Indiana

Robin Halliday Holtsinger, DVM, DACVS

Small Animal Surgeon
South Florida Veterinary Surgical Services,
Inc.
Fort Lauderdale, Florida

Spencer A. Johnston, VMD, DACVS

Professor
Department of Small Animal Clinical
Sciences
Virginia-Maryland Regional College of
Veterinary Medicine, Virginia Tech
Blacksburg, Virginia;
Staff Surgeon
Upstate Veterinary Specialists
Greenville, South Carolina

**Lisa S. Klopp, DVM, MS, DACVIM
(Neurology)**

Assistant Professor Neurology &
Neurosurgery
Colorado State University
Dept. of Clinical Sciences
Fort Collins, Colorado

Elizabeth J. Laing, DVM, DVSc, DACVS

Surgical Referral Service
Fort Atkinson, Wisconsin

Leigh A. Lamont, DVM, MS, DACVA

Assistant Professor of Anesthesiology
Department of Companion Animals
Atlantic Veterinary College
University of Prince Edward Island
Charlottetown, Prince Edward Island
Canada

Otto I. Lanz, DVM, DACVS

Virginia-Maryland Regional College of
Veterinary Medicine
Department of Small Animal Clinical
Sciences
Blacksburg, Virginia

**Sandra Manfra Maretta, MA, DVM,
DACVS, DAVDC**

Professor Small Animal Surgery and
Dentistry
Veterinary Clinical Medicine
University of Illinois
Urbana, Illinois

**Steven L. Marks, BVSc, MRCVS, MS,
DACVIM**

Associate Professor and Head
Small Animal Medicine
Department of Veterinary Clinical Medicine
University of Illinois
Urbana, Illinois

Juan M. Marti, MVM, DACVS

Veterinary Surgical Specialists
Chesapeake, Virginia

**Timothy C. McCarthy, DVM, PhD,
DACVS**

Owner/Chief Surgeon
Surgical Specialty Clinic for Animals
Beaverton, Oregon

**Sheila M. McCullough, MS, DVM,
DACVIM**

Clinical Assistant Professor
Director of Emergency Services
Small Animal Medicine
University of Illinois
Urbana, Illinois

Linda S. McGonagle, MSPT, LVT

Morningstar Animal Physical Therapy
Genoa, New York

Ron M. McLaughlin, DVM, DVSc, DACVS

Associate Professor and Head, Small Animal
Surgery
Department of Clinical Sciences
College of Veterinary Medicine
Mississippi State University
Mississippi State, Mississippi

Holly S. Mullen, DVM, DACVS

Chief of Staff
California Veterinary Surgical Practice
VCA Emergency Animal Hospital and
Referral Center
San Diego, California

Dennis E. Olsen, DVM, MS, DACVS

Program Director, Veterinary Technology
Division of Health Sciences
Community College of Southern Nevada
Specialty Surgeon
Southern Nevada Veterinary Surgical
Specialists
Las Vegas, Nevada

Sheldon L. Padgett, DVM, MS, DACVS

Metropolitan Veterinary Referral Group
Akron, Ohio

Mark B. Parchman, DVM, DACVS

South Bay Veterinary Specialists
San Jose, California

Mary K. Quinn, DVM, MS, DACVS

Dundee Animal Hospital
Dundee, Illinois

Robert M. Radasch, DVM, MS, DACVS

Dallas Veterinary Surgical Center
Dallas, Texas

MaryAnn Radlinsky, DVM, MS, DACVS

University of Georgia
College of Veterinary Medicine
Athens, Georgia

Kristi M. Sandman, DVM, MS

Surgeon
Animal Emergency and Treatment Center
Grayslake, Illinois
Surgeon
Mobile Animal Surgical Service
Lincolnshire, Illinois

Bernard Séguin, DVM, MS, DACVS

Assistant Professor
Department of Surgical and Radiological
Sciences
School of Veterinary Medicine
University of California, Davis
Davis, California

John T. Silbernagel, DVM, MS, DACVS

Indiana Veterinary Specialists
Indianapolis, Indiana

Michael J. Singer, DVM, MS

Boston Road Animal Hospital
Springfield, Massachusetts

C.W. Smith, DVM, MS, DACVS

Professor Emeritus
University of Illinois
Champaign, Illinois

Steven P. Swaim, DVM, MS

Wound Healing/Reconstructive Surgery
Program
Scott-Ritchey Research Center/Department of
Clinical Sciences
College of Veterinary Medicine
Auburn University, Alabama

D. Michael Tillson, DVM, MS, DACVS

Associate Professor
Clinical Sciences
Small Animal Surgery
Auburn University
College of Veterinary Medicine
Auburn, Alabama

Katherine L. Wells, DVM

Medical Director, Head of Surgery
Surgery
Metroplex Veterinary Referral Group
Irving, Texas

PREFACE TO THE SECOND EDITION

This second edition of *Small Animal Surgery Secrets* is intended to continue the tradition of the human and veterinary Secrets series in providing concise, relevant, and sometimes irreverent clinical information to readers. New contributors and chapters have been added, and previously published material has been updated to stimulate the interest of students, house officers, and practicing surgeons.

The organization of the book follows a format similar to that of the previous edition: general concepts, soft tissue surgery, orthopedic surgery, neurosurgery, oncologic surgery, oral surgery, and a review of veterinary surgery as a specialty. The content and question/answer format of the text are similar to the educational and training processes of surgery students, interns, and residents. Furthermore, readers will benefit from reviewing material obtained from a diverse group of clinicians in academic, industry, and private practice positions located throughout the country.

I am indebted to Bill Lamsback of Hanley & Belfus for assisting me with the development and completion of this project. Additionally, the contributors are sincerely thanked for donating their time and expertise to share their professional secrets with others.

Joseph Harari, DVM, MS, DACVS

Section I

General Concepts

1. WOUND HEALING

Joseph Harari, M.S., D.V.M., Dip A.C.V.S.

1. Why should surgeons need an understanding of wound healing?

The cornerstone of surgery is the restoration of function. Recovery of organ or limb function is based on cells and tissues regaining biologic integrity by healing from wounds created naturally or iatrogenically.

2. What is a wound?

Disruption of normal anatomic continuity and metabolic functions of body structures, including organs, tissues, and cells.

3. List common causes of wounds.

- Surgery
- Trauma (vehicular, firearm, fights)
- Neoplasia
- Topical medications
- Infection
- Chemicals
- Excessive temperatures
- Irradiation

4. What is wound healing?

The physiologic restoration of organ structure and function. It is characterized by cellular and biochemical processes occurring in an organized and sequential pattern lasting from days to months to years.

5. How do wounds heal?

1. After wounding, inflammation occurs within minutes and lasts for 1–3 days. This is also called the lag or substrate phase and is characterized by vasoconstriction followed by vasodilation and vascular fluid leakage secondary to release of chemical mediators (histamine, serotonin, prostaglandins) by mast cells and platelets. Neutrophils and monocytes migrate into the wound for phagocytosis and enzymatic destruction of foreign and host cellular debris. In situ macrophages release chemotactic substances to stimulate fibroplasia, angiogenesis, and collagen synthesis.
2. Between days 3 and 21, the repair or proliferative phase occurs. It is characterized by fibroblastic proliferation, capillary infiltration, and reepithelialization. Fibroblasts produce an amorphous ground substance and collagen, which is responsible for wound tensile strength. Vascular invasion supplies oxygenation and nutrition, whereas epithelial proliferation provides surface coverage of the wound.

3. After the repair phase, and lasting months to years, is the maturation or remodeling phase. It is characterized by increased cross-linking of collagen fibers, development of a basket-weave arrangement of the fibers, and deposition of the fibers along lines of stress.

6. How do wound defects close?

Via epithelialization and contraction. Marginal basal cells proliferate and mobilize over the adjacent healing granulation bed. Myofibroblasts contain actin and undergo cellular contraction, which results in a rearrangement and reduction of the surrounding tissue matrix.

7. What is the basis for wound strength?

Collagen is the major structural protein of connective tissue. In wounds, the initial type III is replaced by type I in the maturation phase. The strength of wound tissue approximates (80%) but never equals that of normal tissue and is related to cross-linking of collagen fibers, not continued deposition.

8. What marker is used to assess wound strength?

Hydroxyproline is assayed as an indicator of collagen content in the wound. The maximum rate of increasing wound strength occurs between days 5 and 12 postwounding.

9. Describe the categories of wound healing.

- First intention or primary wound closure is apposition of tissues by sutures, staples, tapes, or adhesives.
- Second intention or secondary wound closure occurs when large cutaneous wounds are allowed to close by granulation, epithelialization, and contraction without the use of sutures, staples, and so forth.
- Third intention wound healing is surgical closure of a granulating (second intention) wound after excision of granulation tissue or freshening of epithelial margins. These wounds heal more rapidly than primary wound closures because the inflammatory and proliferative phases of healing have already occurred.

10. What is granulation tissue?

A mixture of capillaries, lymph vessels, fibroblasts, macrophages, amorphous matrix, collagen, and elastin fibers developing within 1 week after injury. Its gross appearance (red and granular) is based on reforming capillary buds and loops. It provides a barrier to infection, a bed for epithelialization, and a cellular source for wound contraction and support.

11. Which cells are most important in influencing neovascularization, granulation tissue formation, and epithelial migration in healing wounds?

Macrophages—by their secretion of various growth factors, chemoattractants, and proteolytic enzymes.

12. Which growth factors are important in wound healing?

- Platelet-derived growth factors (initiate cellular division)
- Transforming growth factors (increase collagen synthesis)
- Epidermal growth factor
- Fibroblast and insulin-like growth factors—secreted by platelets, macrophages, and fibroblasts

13. Which factors affect wound healing?

Local

- Vascularity provides oxygenation and delivery of nutrients to cells and tissues.
- Foreign material can delay healing by exacerbating inflammation and promoting infection.

- Dead space and fluid accumulation inhibit cellular migration and increase risk of infection.
- Irradiation within 2 weeks of surgery decreases fibroblast formation, collagen synthesis, and capillary regeneration.
- Bacterial infection impedes healing because of persistent inflammation, tissue necrosis, and accumulation of fluids.
- Lavage solutions (lactated Ringer's, saline, 0.05% chlorhexidine, 0.1% povidone-iodine) can promote healing by reducing contamination.
- Nonadherent dressings promote epithelialization, whereas adherent gauze dressings mechanically débride contaminated wounds.
- Surgical technique promotes healing if Halsted's principles are followed.

Systemic

- Hypoproteinemia may delay fibroplasia, decrease wound strength, and produce edema.
- Uremia depresses granulation, epithelialization, and wound strength.
- Long-term, high doses of corticosteroids inhibit the inflammatory phase and decrease collagen synthesis.
- Chemotherapeutic agents inhibit the repair (cellular division) and maturation (collagen synthesis) phases.
- Advanced age slows cellular reparative functions.
- Distant malignancy may impair healing by producing cachexia, altering metabolism, and reducing inflammatory cell functions.
- Uncontrolled diabetes and hyperglycemia impair collagen synthesis, vascular ingrowth, and granulocyte cell functions.

14. Which factors affecting wound healing can be directly controlled by the surgeon?

Proper surgical technique by adherence to Halsted's principles:

- Gentle tissue handling
- Preservation of vascularity
- Surgical asepsis
- Approximation of tissues
- Obliteration of dead space
- Removal of necrotic tissue

15. Who was Halsted?

A Baltimore surgeon (1852–1922) whose name is associated with surgical instruments, sutures, and operations. He is considered by many to be the father of human surgical science in the United States based on the training program he established (following the example of the European schools) for surgeons at The Johns Hopkins Hospital.

16. Which technique is useful for treatment of chronic, nonhealing axillary or thigh wounds in cats?

A vascular omental pedicle graft externalized from the abdomen.

17. Which culinary compounds are effective and economic in treating large contaminated open wounds?

Honey and sugar have been used to accelerate tissue debridement and are bacteriocidal due to high osmolality and liberation of hydrogen peroxide.

18. What is a seroma?

A subcutaneous accumulation or pocket of protein-enriched serum in a closed wound. It serves as an excellent medium for bacterial growth and is isolated from cellular immune responses. It usually develops as a surgical failure in technique (see Halsted's principles).

19. What are characteristics of intestinal healing?

Wounds of the small intestine heal more predictably and with fewer complications than those of the large intestine as a result of a better vascular supply, more developed muscular layer, liquid state of contents, smaller bacterial content, and reduced tissue collagenolytic activity.

20. What is wound dehiscence?

Partial or total disruption of the operative wound layers.

21. What is evisceration?

Protrusion of viscera through a wound.

22. What is eventration?

Protrusion of the bowels through the abdominal wall.

23. What factors are associated with wound dehiscence?

- Local and systemic factors affecting wound healing (see earlier)
- Increased abdominal pressure
- Surgical technique and adequacy (suture selection, placement, knot tying) of closure

24. When does dehiscence usually occur?

Usually 3–5 days after surgery, before collagen synthesis increases wound tensile strength.

25. What are the signs of wound dehiscence?

- Incisional swelling
- Pain
- Discoloration
- Tissue necrosis
- Serosanguineous discharge

26. Describe the treatments for dehiscence.

Treatments are directly related to the severity of the lesion:

- Primary wound closure can be performed if the injury is minor; the wound is not infected; and tissue closure is necessary to protect body cavities, joints, implants, or pressure points.
- Second intention healing can be permitted in cases not requiring tissue apposition.
- Third intention closure is performed with large defects near pressure points or to avoid subsequent excessive tissue contraction.

Evisceration or eventration require surgical intervention after immediate coverage of the wounds with moistened towels. Therapeutic antibiotics (cephalosporins, clindamycin, enrofloxacin, amoxicillin/clavulanate) are necessary in these patients. Management of wound dehiscences includes lavage, sterile dressings, and drainage.

27. What are the characteristics of bone healing?

Bone healing results from a continuum of interactions and overlapping phases; sharp demarcations or stages do not occur because of variances in lesions and repairs. Initially the fracture site is a milieu of blood clots and devitalized osseous and soft tissue structures. Within 3–4 days, a soft fibrocartilaginous callus forms as a collar in and around the bone to serve as an internal splint. With poor vascularity, reduced oxygenation, and reduced motion, fibrous tissue develops during the next several months. With abundant vascularity, increased oxygenation, and limited motion, endochondral ossification predominates, and a hard callus is formed. After bone bridging and osseous union, remodeling of the endosteal and peritoneal surfaces occurs as bone is resorbed or produced based on natural stresses and strains. These osseous changes shape the bone during the ensuing months to years.

Primary bone union is via direct osteonal healing with a small gap or end-to-end bone contact and is associated with rigid implants such as plates and screws. Secondary bone healing is characterized by development of a fracture callus and is associated with nonrigid implants (pins, wires).

28. What is Wolff's law?

Published in 1892, it states, "Form follows function or bone develops as a structure most suited to resist the forces acting on it." This adaptive characteristic refers primarily to the cancellous trabeculae of bone and not just the cortex.

29. What are causes of abnormal bone healing?

Abnormal bone healing can be slowed (delayed union), nonexistent (nonunion), or inappropriate (malunion) and is associated with:

- Inadequate fracture stabilization
- Decreased osteogenesis
- Impaired vascularity
- Infection

30. What are treatment options for abnormal bone healing?

Treatments are based on underlying causes and include:

- Replacement of implants
- Rigid stabilization
- Cancellous grafting
- Débridement
- Antibiotic therapy
- Bone loading by reduction of stabilizing devices

31. How does cartilage heal after injury?

In response to superficial lesions, chondrocytes proliferate and synthesize the proteoglycans and collagen of the intercellular matrix. Avascularity of cartilage limits repair, and structural defects often persist. Deep lacerations breach the subchondral bone to produce an inflammatory response, including pluripotential cells, and subsequent filling of the defect with fibrocartilage.

32. List treatment options for damaged cartilage.

- Resection of the damaged cartilage and underlying bone
- Restoration via fibrocartilage secondary to drilling or curettage of subchondral bone
- Replacement with a prosthetic device
- Arthrodesis of the joint
- Medical therapy with joint fluid modifiers (glycosaminoglycans, sodium hyaluronate) and antiinflammatory medications (aspirin, glucocorticosteroids, carprofen, ketoprofen, etodolac, deracoxib)

33. How do tendons or ligaments heal after a crush injury?

Defects heal after a sequence characterized by hematoma formation and organization, inflammatory cellular migration, matrix and cellular (fibroblasts) proliferation, and scar tissue formation. Collagen reorientation occurs through the scar and based on remodeling forces. The mechanical derangement of the tissue takes 3–4 months to subside, but the material properties of the healed tissue never equal those of an intact tendon or ligament.

34. To what does the term one wound—one scar refer?

After tendon injury, the amalgam of fluid, severed tissues, injured fat, and possibly bone or cartilage develops into a single viscous gel that permeates the wound. Each structure in the wound is interconnected during one phase of scar evolution.

35. What are key issues of muscle repair?

Muscle cells do not regrow by mitosis and development of new cells and tissue; old myofibrils can regenerate if not strangled by extensive fibrous tissue. Careful excision of an old scar during secondary repair may offer the best chance for maximal muscle regeneration and minimal recurrence of fibrosis. Primary repair is best performed early after injury before fibrous protein synthesis; this would be indicated for extensive, palpable gaps in the injured muscle.

CONTROVERSIES**36. Does intestinal surgery in hypoproteinemic patients result in dehiscence?**

No. Intestinal biopsies of hypoalbuminemic dogs yielded uncomplicated healing during a 7-day postoperative period.

37. Do older animals heal more slowly than younger animals?

In healthy human beings, elderly volunteers had decreased epithelialization rates (2 days) and similar collagen synthesis compared to younger subjects after experimentally created thigh and catheter wounds.

38. Do patients receiving antineoplastic therapy develop nonhealing surgical wounds?

A definitive answer is impossible because of variable conclusions derived from a paucity of controlled clinical studies and a plethora of uncontrolled clinical studies and experimental models. In people, a combination of clinical determinants (e.g., age, concurrent disease, type of surgery, hypertension, uremia) rather than individual factors is thought to be helpful in predicting wound dehiscence.

BIBLIOGRAPHY

- Lascelles BD, White RS: Combined omental pedicle grafts and axial pattern flaps for treatment of chronic, nonhealing axillary wounds in cats. *Vet Surg* 30:20-285, 2001.
- Lucroy MD, Edwards BF: Low-intensity laser light-induced closure of a chronic wound in a dog. *Vet Surg* 28:292-295, 1999.
- Matthews KA, Binnington AG: Wound management using honey and sugar. *Comp Contin Educ Pract Vet* 24:41-59, 2002.
- O'Driscoll SW: The healing and regeneration of articular cartilage. *J Bone Joint Surg Am* 80:1795-1805, 1998.
- Pavletie MM: *Atlas of small animal reconstructive surgery*, ed 2. Philadelphia, 1999, W.D. Saunders, pp 11-40.
- Swaim JF: Wound contraction: basic and clinical factors. *Comp Contin Educ Pract Vet* 23:20-23, 2001.

2. CONTROL OF INFECTION

Joseph Harari, M.S., D.V.M., Dip A.C.V.S.

1. Define surgical wound infection.

In 1992, the Surgical Wound Infection Task Force established definitions of surgical site infections to reduce miscommunication in the medical and surgical communities. The term surgical wound was replaced by surgical site to include infections after surgery in organ spaces, such as bone and peritoneum, deep to the skin and soft tissues.

- Superficial incisional surgical site infection—purulence from superficial incision, microbial isolation, and local signs of inflammation.
- Deep incisional surgical site infection—purulence from deep incision, dehiscence, fever, local signs of inflammation, and deep abscessation.
- Organ/space surgical site infection—purulence from drain placed into organ/space, microbial isolation, and organ abscessation.

2. Historically, what other classification scheme has been used to predict probability of infection based on intraoperative contamination?

In 1964, the National Research Council, Ad Hoc Committee on Trauma established the following categories of wounds:

- Clean—elective procedure; primary closure; no break in aseptic technique; no entrance into alimentary, respiratory, or urogenital tracts.
- Clean-contaminated—nonelective procedure, controlled opening of normally colonized body cavity, minimal break in asepsis, reoperative through clean incision.
- Contaminated—major break in asepsis, penetrating trauma, <4 hours old, chronic open wound, acute nonpurulent inflammation.
- Dirty—purulence, drainage, penetrating wounds, >4 hours old, rupture of colonized body viscera.

3. What rates of infection have been published for the wound categories?

<i>Examples in Human Medicine</i>				
	CLEAN (%)	CLEAN-CONTAMINATED (%)	CONTAMINATED (%)	DIRTY (%)
Canada (1980)	1.5	7.7	15.2	40
Vermont (1986)	1.5	3.1	8.2	11.7
United States (1991)	2.1	3.3	6.4	7.1

<i>Examples in Veterinary Medicine^a</i>				
	CLEAN (%)	CLEAN-CONTAMINATED (%)	CONTAMINATED (%)	DIRTY (%)
California (1988)	2.5	4.5	5.8	18.1
Pennsylvania (1997)	4.7	5.0	12.0	10.1

^aWound infection based on purulent discharge within 14 days after surgery, dehiscence, or local signs of inflammation.

4. List the classic signs of inflammation.

- Redness (rubor)
- Swelling (tumor)
- Pain (dolor)
- Heat (calor)
- Loss of function (functio laesa)

5. Is wound contamination synonymous with wound infection?

No. Contamination describes microorganisms transiently present on tissue surfaces without invasion or physiologic response. Infection means multiplication of microbes within tissues and as subsequent host response.

6. What is the difference between disinfection and antisepsis?

An antiseptic is a chemical agent applied to a body surface to kill or inhibit growth of pathogenic microorganisms. A disinfectant is a chemical agent used to kill microorganisms on inanimate objects.

7. What is the difference between asepsis and sterilization?

Asepsis refers to the maintenance of a pathogen-free environment in biologic tissues. Sterilization is the complete elimination of all microorganisms from living or inanimate tissues.

8. List sources of bacterial wound infections.

- Patient
- Surgeon
- Surgical equipment (suction tips)
- Operating room air

9. Which wound factors can influence infection?

The degree of contamination, viability, and vascularity of tissues. Vascular perfusion is critical for delivery of oxygen and cellular elements necessary for metabolism, débridement, and repair in wounds.

10. Which human patient factors affect wound infection rates?

FACTOR	EFFECT
Increasing age	May be a modest risk factor
Preexisting illness	Increased ASA scores associated with increased infections
Diabetes	May be a significant factor not completely understood
Obesity	Weakly associated with certain incisions (sternotomies)
Preoperative hospitalization	Unproven association
Body site operation	Unclear association
Malignancy	Is not an independent risk factor for sepsis
Remote site infections	Catheterizations may be a concern
Malnutrition	Uncertain relationship to wound infection

ASA; American Society of Anesthesiologists.

11. Which operative factors affect wound infection?

FACTOR	EFFECT
Duration of surgery	Increasing length (>75th percentile) is a considerable risk for infection
Glove punctures	No effect
Emergency procedures	Higher rates but not statistically valid
Early morning (midnight to 8 AM) surgeries	Higher rates but not statistically valid
Summer months surgeries	Higher rates but unknown significance
Airborne contamination	Conflicting data
Preoperative hair removal	Increased infection rates unless done just before surgery
Adhesive drapes	Conflicting data
Topical wound irrigation	Questionable effect
Antibiotics	Prophylaxis or therapeutic

12. Which risk factors for wound infection have been identified in veterinary patients?

HIGH RISK	LOW RISK
Surgery sites clipped before induction	Surgery sites clipped after induction
Operative procedures >90 minutes	Operative procedures <60 minutes
Animals with clean wounds receiving antibiotics >2 hours before or >24 hours after surgery	Animals with clean wounds receiving perioperative antibiotics just before and not after (>24 hours) surgery
Length of anesthesia	Mild hypothermia

13. Which anesthetic agent has been implicated with increased postoperative wound infections?

Propofol; the lipid-based emulsion supports rapid microbial growth secondary to external contamination.

14. What is the relationship between antibiotics, surgery, and wound infections?

As stated by Wangenstein, "Antibiotics may turn a third-class surgeon into a second-class surgeon, but never turn a second-class surgeon into a first-class surgeon." Timing is everything. Antibiotics are given in a prophylactic manner to prevent bacterial infection or with therapeutic protocols to treat an existing infection.

15. When should antibiotic prophylaxis be instituted?

Intravenous administration should be performed just before surgery and repeated during the operative procedure, based on the elimination half-life, to maintain levels above the minimum inhibitory concentration at the wound site. Antibiotic prophylaxis is recommended for clean procedures in which infection would be disastrous (bone implants, prosthesis, neurosurgery or cardiopulmonary surgery) or clean-contaminated wounds.

16. Which drug is most frequently used for antibiotic prophylaxis?

Cefazolin, given at 20–22 mg/kg intravenously and repeated every 90–120 minutes during surgery.

17. When are therapeutic antibiotics administered?

In contaminated or dirty wounds with existing infection, antimicrobial drugs may be given orally or parenterally based on the severity of the wound and overall patient health. Selection may be based on tissue or fluid microbiologic culture and antibiotic sensitivity testing, Gram or Wright-Giemsa staining, or may be empiric based on previously known pathogens. Duration of treatment is variable (1–3 weeks) and determined by location of lesion (deep versus superficial) and signs of infection.

18. Which parameters are useful in evaluating the presence of infection?

- Clinical signs (fever, depression, inappetence, limb or organ dysfunction)
- Laboratory data (leukocytosis, degenerative left shift, anemia, elevated fibrinogen, positive cultures)
- Imaging studies (bone lysis, abscessation, implant failures, increased fluid density)

19. List bacteria most often associated with surgical infections.

- *Staphylococcus intermedius* (coagulase positive)
- *Escherichia coli*

- *Pasteurella multocida*
- *Pseudomonas aeruginosa*
- β -Hemolytic *Streptococcus*
- *Bacteroides* (anaerobe)
- *Klebsiella*

20. What are some useful antibiotics and their spectrum of activity for treating surgical wound infections?

- Cefazolin/cephalexin (*Staphylococcus*, *Streptococcus*, *E. coli*)
- Amoxicillin/clavulanate (*Staphylococcus*, *Streptococcus*, *Bacteroides*)
- Enrofloxacin (*Pasteurella*, *Pseudomonas*, *Klebsiella*, *E. coli*)
- Clindamycin (*Staphylococcus*, *Streptococcus*)
- Metronidazole (*Bacteroides*)

21. What issues need to be identified with antibiotic prophylaxis or therapy?

- Likelihood of bacterial infection
- Untoward effects of the drugs in debilitated patients (i.e., metabolism and elimination)
- Development of microbial resistance
- Costs to owners

22. What are causes of antibiotic treatment failures?

- Inappropriate antibiotic selection
- Dosing errors
- Lack of delivery to affected site
- Bacterial resistance
- Polymicrobial infection
- Implant-associated conditions
- Misdiagnosis (noninfectious causes)

23. What are nosocomial infections?

Wound infections, not present or incubating at the time of hospital admission, that develop during hospitalization.

24. List common associations of nosocomial infections.

- Breaks in aseptic or disinfecting techniques
- Prolonged hospitalization
- Recumbency
- Catheters
- Direct contamination of wounds and bandages
- Excessive use (or misuse) of antibiotics
- Unclean hospital (wards, surgery, intensive care unit) environment

25. Which surgical preparation protocols have been found useful in operative patients?

One-step, sealed kits containing 0.5% available iodine and isopropyl alcohol, povidone-iodine, or 4% chlorhexidine gluconate rinsed with saline or isopropyl alcohol. Chloroxylenol (3%) is less effective than chlorhexidine in immediate antimicrobial activity but is associated with similar low wound infection rates.

26. Which lavage solutions are useful in reducing bacterial contamination or infection?

Chlorhexidine diacetate solutions (0.05%) have been associated with less bacterial contamination than povidone-iodine (0.1%) or saline. High volumes (500–1000 ml) can be delivered via pulsatile jet lavage, with a 19-gauge needle and 35-ml (8 psi) syringe or gravity

flow. In vitro studies with fibroblasts reveal cytotoxic effects of normal saline and tap water compared with lactated Ringer's or phosphate-buffered saline.

27. What is the golden period?

Four to 6 hours after injury; a contaminated wound may be cleaned and primarily closed without the likelihood of infection developing. This assumes bacterial counts $<10^{5-6}$ per gram of tissue and normal host or tissue defense factors.

28. What is the relationship between sutures and infected wounds?

Multifilament, nonabsorbable sutures potentiate infection as a result of bacterial replication within the interstices of the material. Chromic catgut potentiates infection and has unpredictable absorption in infected (inflamed) tissues. Prolonged-degrading, absorbable sutures or inert, monofilament sutures are preferred in infected wounds. In general, if infected wounds are sutured, tension and large-gauge sutures and needles are avoided.

29. What parameters are used for sterilization of instruments and packs?

Although affected by pack size and content, gravity-displaced steam sterilization is performed for 10–20 minutes at 120–135°C (250–275°F). Prevacuumed sterilization is usually performed for 4 minutes at 135°C. Flash, emergency sterilization of unwrapped material is performed for 4 minutes at 135°C in a gravity-displaced autoclave. Steam sterilization causes microbial death by denaturation of cellular proteins.

30. What is ethylene oxide?

A flammable, carcinogenic gas mixture used to sterilize equipment not able to withstand steam sterilization. It destroys microbes and spores by alkylation; general guidelines include 40% humidity and 55°C (131°F) temperature for 4 hours poststerilization aeration to allow diffusion of ethylene oxide from the packs.

31. Discuss the physicians noted for their pioneering work in wound infection control.

Ignaz Semmelweis, a Hungarian surgeon, reduced puerperal sepsis by initiating handwashing protocols (Vienna, 1847–1849) with hypochlorite solutions. Joseph Lister, in England, followed Pasteur's germ theory and developed aseptic surgical techniques (1870) using carbolic acid as a disinfectant. John Burke published the first conclusive data (1961) on the timing of chemoprophylaxis for dermal wounds. Peter Cruse (1973) and Rosemary Ford (1980) in Alberta, Canada, published the earliest and largest prospective studies of wound infection rates.

32. How are open, contaminated fractures classified?

Based on the severity of the injury:

- Grade I—small, external puncture wound caused by underlying bone penetration
- Grade II—external wound apparent and contiguous with the fracture, moderate tissue damage
- Grade III—extensive damage and loss of soft tissues and bone (high-energy wound)

33. Which factors influence infection rates in humans with open fracture wounds?

INCREASED RISK

- No antibiotic treatment
- Antimicrobial resistance
- Increased time from injury to antibiotic treatment
- Extent of soft tissue damage

NO EFFECT

- Length of antibiotic treatment
- Time between injury and surgical débridement
- Type of wound closure (partial or delayed)

CONTROVERSY

34. Are bacterial cultures and antibiotic sensitivity assays useful in the management of open contaminated wounds and fractures?

Nearly 50% of cultures obtained at the beginning and end of fracture repair surgery yielded bacterial growth; postoperative complications were more common in dogs and cats with positive cultures than in animals with negative assays (Ohio, 1986). In 20 dogs with gunshot fractures, 19 had negative single intraoperative cultures; 3 of these dogs developed osteomyelitis (Virginia, 1995). In human patients with infections, predébridement and postdébridement cultures were rarely predictive with each other or subsequent disease (California, 1997). In all of these studies, questions abound regarding sampling techniques, effect of perioperative antibiotics, wound débridement and lavage, and a variable wound microbial population. With clean or elective orthopedic procedures, intraoperative bacterial isolation was not predictive for development of infection (Illinois, 1999).

BIBLIOGRAPHY

1. Beal MW, Brown DC: Effects of hypothermia and duration of anesthesia on postoperative wound infection rate. *Vet Surg* 29:123-127, 2000.
2. Brown DC, Conzemius MG: Epidemiologic evaluation of postoperative wound infections in dogs and cats. *J Am Vet Med Assoc* 210:1302-1306, 1997.
3. Budsberg SC, Kirsch JA: Antibiotic prophylaxis in veterinary orthopedic surgery. *Vet Comp Orthop Traumatol* 14:185-189, 2001.
4. Heldmann E, Brown CD: The association of propofol usage with postoperative wound infection rate in clean wounds. *Vet Surg* 28:256-259, 1999.
5. Hirsh DC, Jang SS: Antimicrobial susceptibility of selected infectious bacterial agents from dogs. *J Am Anim Hosp Assoc* 30:487-494, 1994.
6. Lee J: Efficacy of cultures in the management of open fractures. *Clin Orthol* 339:71-75, 1997.
7. Stevenson S, Olmstead ML: Bacterial culturing for prediction of postoperative complications following open fracture repair in small animals. *Vet Surg* 15:99-102, 1986.
8. Sturgeon C, Lampert AI: Bacterial contamination of suction tips. *Am J Vet Res* 61: 779-783, 2000.

3. SHOCK

Steven L. Marks, B.V.Sc., M.R.C.V.S., M.S., Dip. A.C.V.I.M.

1. What is shock?

Loss of effective circulating blood volume leading to poor tissue perfusion and inadequate oxygen delivery. This leads to an imbalance between tissue oxygen demands and oxygen supply. Ultimately, cellular hypoxia will result in cell death and multiple organ dysfunction syndrome.

2. List the different types of shock based on pathophysiology.

- Hypovolemic
- Distributive
- Cardiogenic
- Occlusive

3. Describe each of the listed categories of shock and provide a clinical example of each.

Hypovolemic shock: Loss of volume due to vomiting, diarrhea, diuresis, third-space effusions, or hemorrhage. Traumatic hemorrhage would be an example of hypovolemic shock.

Distributive shock: Vasogenic shock due to an inappropriate distribution of blood flow. Examples include anaphylactic, septic, or traumatic shock.

Cardiogenic shock: Cardiac output is decreased due to pump failure. Animals in congestive heart failure have cardiogenic shock.

Obstructive shock: Considered by some authors to be a subset of cardiogenic shock. Primarily found with pericardial effusion and cardiac tamponade, pulmonary hypertension, and thromboembolism.

4. Which type of shock is most commonly found in small animals?

Hypovolemic shock.

5. What are the classic clinical signs associated with shock?

They include pale mucous membranes, tachycardia, weak femoral pulses, oliguria, hyperventilation, and mental depression.

6. List the organ systems most commonly affected by hypoperfusion during shock.

Cardiovascular

Pulmonary

Renal

Gastrointestinal

Central nervous system

7. Can the clinical signs of shock be used to differentiate the etiology?

Possibly, based on physical examination; often, the clinical signs of shock are due to hypoperfusion and may be similar regardless of the underlying etiology.

8. How is shock treated?

Shock syndromes are best treated by identifying the underlying disease or problem whenever possible. In many cases, this is not possible and fluid therapy becomes the foundation of the therapeutic plan. Fluid therapy is beneficial in the majority of shock syndromes, excluding cardiogenic shock.

9. What is the fluid of choice to treat shock?

In most cases, crystalloid fluids are used to treat shock. They are rapidly and safely administered, cost-effective, and readily available. Balanced isotonic electrolyte solutions such as Normosol-R, Plasmalyte-A, and lactated Ringer's solution are common choices for fluid therapy. These fluids are similar in composition to plasma. Colloid solutions may also be used for rapid volume expansion. Products such as plasma, fresh whole blood, stored whole blood, packed red blood cells, hydroxyethyl starch, and Oxyglobin can be considered as dictated by the case.

10. What volumes of crystalloid should be administered for shock therapy?

90 ml/kg/hr intravenously for the dog

45 ml/kg/hr intravenously for the cat

11. How are these volumes best administered?

It is safe and convenient to divide the total shock volume to be administered into quarter doses. One quarter of the calculated dosage can be delivered over one quarter of the time frame. In other words, administer one fourth of the calculated volume over 15 minutes and then reassess the pet. The full shock dosage may not need to be given. A quick formula for calculating approximate one-quarter shock volumes is to add a 0 to the body weight in pounds for the dog or the body weight in kilograms for cats.

Example: 40 lb dog. $90 \text{ ml/kg/hr} = 18 \text{ kg} \times 90 = 1620 \text{ ml}$, and 405 ml is the 1/4 dose. Using the quick rule: adding a 0 to 40 gives 400 ml as the 1/4 dose.

Example: 10 lb cat. $45 \text{ ml/kg hr} = 4.5 \text{ kg} \times 45 = 202.5 \text{ ml}$, and 50.6 is the 1/4 dose. Using the quick rule: adding a 0 to 4.5 gives 45 ml as the 1/4 shock dose.

12. What is a colloid solution?

Colloids are a group of solutions that are isotonic, but contain large molecules that provide increased osmolality in the intravascular space. The colloids can be divided into natural colloids such as whole blood, plasma products, and albumin products; or synthetic colloids such as hydroxyethyl starch (Hetastarch) and dextrans.

13. What is the standard dosage of colloid that can be administered during shock?

The standard maintenance dosage of colloid that can be administered is 20 ml/kg/24 hours. This can be modified and the volume given over 4-6 hours during treatment for shock syndromes. Administration to effect can also be used in critically ill patients. This volume of colloid solution can be used in combination with crystalloid solution therapy.

14. What is hypertonic saline and how is it used?

Hypertonic saline is a hypertonic (7.5%), crystalloid solution that can be used for fluid resuscitation. It is generally administered as a bolus (1-4 ml/kg cat, 4-8 ml/kg dog) and provides rapid volume expansion. The mechanism of action is based on drawing interstitial and intracellular fluid into the vascular space. The effect is short lived, but hypertonic saline can be combined with a colloid solution to prolong the effect.

15. Is oxygen therapy beneficial to patients in shock, and how can it be provided?

Oxygen support may be beneficial during shock as hypoperfusion leads to poor oxygen delivery. Administration techniques include face mask, oxygen canopy, nasal cannula, and oxygen cage.

16. Are antibiotics indicated as adjunct therapy during shock?

The use of antimicrobial agents is highly recommended during therapy for shock. Certainly in septic shock it would seem intuitive that antimicrobial agents would be necessary, but, as a result of the cellular hypoxia and depressed immune function found in all shock syndromes, antibiotics should be considered in all such cases. Agents are broad spectrum and administered intravenously to provide four-quadrant ($G \pm 6$ aerobes, anaerobes) coverage. Penicillins or first-generation cephalosporins, in combination with enrofloxacin or an aminoglycoside, are suggested.

17. How is shock treatment monitored?

Physical examination should be performed at least twice daily as findings can change rapidly. Although subjective assessment of the patient may provide some information, objective parameters such as central venous pressure, pulmonary capillary wedge pressure, cardiac output, arterial blood pressure, pulse oximetry, arterial blood gas analysis, ECG, blood glucose, BUN, creatinine, PCV, total protein, CBC, electrolytes, urine output, and coagulation parameters should be followed.

18. What is a Swan-Ganz catheter?

The Swan-Ganz catheter is a flexible, balloon-tipped, flow-directed catheter that is placed into the pulmonary artery. There are two ports on this catheter. Once the catheter is properly placed, one port will be in the pulmonary artery and the other in the right atrium.

19. What information can a pulmonary arterial catheter supply?

A Swan-Ganz catheter placed in the pulmonary artery can provide cardiac output, pulmonary wedge pressure, central venous pressure, mixed venous O₂, core body temperature, and pulmonary arterial pressures.

CONTROVERSY**20. Should corticosteroids be used to treat shock?**

The use of corticosteroids remains controversial in the management of shock syndromes. Some studies have supported their use in septic shock, while others show no benefit at all. The suggested beneficial effects include enhanced phagocytic activity of the reticuloendothelial system, stabilization of lysosomal membranes, inhibition of vasoactive peptide release, reduction of cerebral edema, inhibition of the arachidonic acid pathway, and reduced platelet and neutrophil aggregation. Deleterious side effects include immunosuppression, gastrointestinal ulceration and hemorrhage, delayed wound healing, hepatopathy, and adrenal suppression.

BIBLIOGRAPHY

1. Haskins S: Therapy for shock. In Bonagura JD, editor: *Kirk's current veterinary therapy*, vol XIII. Philadelphia, 2000, W.B. Saunders, pp 140-147.
2. Kirby R, Rudloff E: Fluid and electrolyte therapy. In Ettinger SJ, Feldman EC, editors: *Textbook of veterinary internal medicine*, ed 5, Philadelphia, 2000, W.B. Saunders, pp 325-347.
3. Mathews KA. Shock. In Mathews KA, editor: *Veterinary emergency and critical care manual*, Ontario, 1996, Lifelearn, pp 23/1-23/8.
4. Raffie MR: Hemorrhage and hypovolemia. In Raffie MR, Wingfield WW, editors: *The veterinary ICU book*. Jackson Hole, Wyo, 2002, Teton New Media, pp 453-478.
5. Rudloff E: Resuscitation from hypovolemic shock. *Waltham Focus* 11:11-22, 2001.

4. ANESTHESIA

Leigh A. Lamont, D.V.M., M.S., DACVA

1. What are the goals of preanesthetic administration?

- Calm the patient
- Induce sedation and increase handler safety
- Provide analgesia and muscle relaxation
- Decrease airway secretion and salivation
- Obtund autonomic reflex responses
- Suppress or prevent vomiting or regurgitation
- Decrease anesthetic requirements
- Promote smooth induction and recovery from anesthesia

2. What types of cardiac dysrhythmias are most commonly associated with α_2 -agonist administration?

Both xylazine and medetomidine can produce profound bradycardia with potential for sinoatrial block, first-degree or second-degree atrioventricular block, atrioventricular dissociation, and, occasionally, sinoatrial arrest.

3. Is preemptive anticholinergic administration recommended before α_2 -agonist administration in the preanesthetic period?

Yes. It appears that preemptive administration or coadministration of an anticholinergic is a better approach to minimizing the development of bradyarrhythmias, instead of initiating treatment after the fact. Whenever administering an α_2 -agonist, heart rate and rhythm should be monitored closely.

4. What is the appropriate treatment for acepromazine overdose?

Aggressive fluid therapy to counteract hypotension caused by α_1 -receptor blockade, peripheral antiadrenergic activity, and direct vasodilatory effects. Vasopressors or catecholamines may be indicated if cardiovascular compromise is severe. Phenylephrine and ephedrine are the drugs of choice because their primary site of action is the α_1 -receptor.

5. Would epinephrine be useful after acepromazine overdose?

No. Epinephrine is contraindicated. In the presence of α_1 -receptor blockade, epinephrine administration may lead to unopposed β_2 -receptor activity, which augments vasodilation and makes hypotension more severe.

6. What preanesthetic drugs alter respiratory drive and may cause hypercapnea?

- Opioids
- Phenothiazines
- α_2 -agonists

7. Is opioid-induced respiratory depression a common enough occurrence that it warrants withholding postoperative analgesic treatment in veterinary patients?

No. In most patients, the use of low incremental doses administered to effect minimizes potential complications. In higher-risk patients (i.e., increased intracranial pressure or preexisting respiratory disease), opioids can still be used safely if monitoring is vigilant and ventilation can be supported.

8. Is routine preoperative anticholinergic administration recommended?

Not necessarily. In general, it is indicated to decrease salivary and respiratory secretions and to counteract sinus bradycardia. Its selective use is indicated when potent vagotonic preanesthetic and anesthetic drugs are used (e.g., α_2 -agonists) or if a powerful vagal response is anticipated during the procedure.

9. How do propofol and thiopental differ in their effects on cardiopulmonary function?

There is no appreciable difference. Both cause transient dose-dependent decreases in myocardial contractility and mean arterial blood pressure, usually accompanied by a compensatory increase in heart rate. Both are potent respiratory depressants. They reduce the central stimulating effects of arterial carbon dioxide and depress peripheral chemoreceptor sensitivity at higher doses.

10. Can induction apnea be avoided when administering propofol?

Slow administration over 60-90 seconds to facilitate dosing significantly decreases the incidence of apnea. By incorporating other agents to achieve balanced anesthesia, the required dose of propofol will be decreased and propofol-induced respiratory depression can be minimized.

11. What is the treatment for thiopental-induced or propofol-induced respiratory arrest?

Secure the airway and support ventilation first, then assess the stability of the cardiovascular system. Spontaneous ventilation resumes when sufficient drug has been redistributed (usually within 5-10 minutes).

12. How does recovery from single bolus injections of thiopental and propofol differ?

Though both drugs are rapidly redistributed from the central nervous system to the skeletal muscle and adipose tissue, recovery from propofol anesthesia is consistently more rapid and complete than with thiopental, with few residual central nervous system effects.

13. How does biotransformation of thiopental and propofol differ?

Propofol is rapidly metabolized in the liver, and to a lesser degree in extrahepatic sites, to the inactive metabolite, propofol glucuronide. It is then excreted in urine and feces. The relative importance of hepatic and renal processes in thiopental clearance varies among species; however, in all cases, metabolism is much slower.

14. Why is thiopental not recommended for induction of anesthesia in sight hounds?

Sight hounds have minimal stores of adipose tissue, which rapidly become saturated with thiopental during drug redistribution. Consequently, plasma concentrations of the drug are more likely to remain high and prolong anesthetic effects. Also, greyhounds have significantly lower hepatic clearance of thiobarbiturates compared with mixed-breed dogs, and the rate of drug elimination is nonlinear. This suggests that hepatic clearance may be a saturable process in this breed.

15. What effect does ketamine have on ventilation?

At high doses, ketamine causes a respiratory pattern called apneustic breathing, which is characterized by a prolonged inspiratory duration and relatively short expiratory time. If administered alone, ketamine causes minimal respiratory depression. In combination with other commonly administered adjuncts, such as benzodiazepines, acepromazine, opioids, or α_2 -agonists, minute ventilation is usually decreased, and arterial carbon dioxide partial pressure increases. Other respiratory effects include airway dilation and maintenance of laryngeal reflexes.

16. What effect does ketamine have on intracranial pressure (ICP)?

1. Ketamine can increase mean arterial blood pressure, which may increase cerebral blood flow, leading to a passive increase in ICP in patients that are unable to autoregulate blood flow efficiently.
2. Ketamine may contribute to respiratory depression, leading to an increase in arterial carbon dioxide (PaCO_2). The brain responds to elevations in PaCO_2 by increasing cerebral blood flow, which increases ICP.

17. What type of dysrhythmia is commonly associated with the thiobarbiturates?

Ventricular bigeminy, which is usually self-limiting and transient. Thiamylal is most often associated with this dysrhythmia, although the other thiobarbiturates, including thiopental, have also been implicated.

18. What is Telazol?

A combination of equal parts by weight of the dissociative anesthetic agent tiletamine and the benzodiazepine zolazepam.

19. How does recovery from Telazol anesthesia differ between dogs and cats?

The fixed ratio of dissociative anesthetic to benzodiazepine can cause different patterns of recovery among species.

In dogs, the zolazepam component seems to be metabolized more rapidly than the tiletamine component. Some dogs may exhibit muscle rigidity, mydriasis, vocalization, and dysphoria at recovery as a result of residual effects of the dissociative anesthetic.

In cats, tiletamine is typically metabolized more quickly than zolazepam, so that they often appear sedated for a prolonged period and awake more slowly and quietly.

20. Compare the cardiovascular effects of halothane, isoflurane, and sevoflurane.

Halothane

- Direct myocardial depression at clinically relevant concentrations
- ↓↓ Cardiac output
- ↓↓ Mean arterial blood pressure
- ↓↓ Heart rate
- Sensitizes myocardium to catecholamines

Isoflurane

- Minimal myocardial depression at clinically relevant concentrations
- Minimal effect on cardiac output
- ↓↓ Systemic vascular resistance
- ↓↓ Mean arterial blood pressure
- ↑↑ Heart rate
- No myocardial sensitization

Sevoflurane

- Minimal myocardial depression at clinically relevant concentrations
- Minimal effect on cardiac output
- ↓↓ Systemic vascular resistance
- ↓↓ Mean arterial pressure
- Minimal effect on heart rate
- No myocardial sensitization

21. Do volatile anesthetic agents possess analgesic properties?

No. With the exception of methoxyflurane, none of the commonly used volatile anesthetic agents (i.e., isoflurane, halothane, enflurane, sevoflurane, desflurane) have any clinically significant analgesic properties.

22. Define the terms low flow, closed, and semiclosed anesthesia.

Low-flow, closed, and semiclosed refer only to fresh gas flow rates within a circle system. Traditional semiclosed circles use fresh gas flows (25-50 ml/kg/min), which significantly exceed the patient's metabolic oxygen consumption (approximately 5-10 ml/kg/min). Low-flow circle systems use fresh gas flows greater than the patient's metabolic oxygen consumption but less than the traditional higher flow rates noted. In a closed circle, the fresh gas flow matches the patient's metabolic consumption of oxygen and anesthetic (i.e., 5-10 ml/kg/min). Because oxygen consumption varies among individuals, common practice is to set a flow rate that keeps the reservoir bag approximately 75% full. Although closed circle flow rates are more economical, patients anesthetized in this manner must be monitored closely to ensure adequate oxygenation.

23. What is total intravenous anesthesia (TIVA)?

Induction and maintenance of general anesthesia using intravenous agents only. Recovery is determined by the pharmacokinetic profiles of the drugs used and, in many cases, may be faster and smoother than after inhalation anesthesia. TIVA protocols still mandate endotracheal intubation and supplemental inspired oxygen.

24. What is the most commonly used anesthetic agent for TIVA in veterinary medicine?

Propofol. Its short duration of action and rapid biotransformation to inactive metabolites make it well suited for this purpose in the dog. Propofol infusions of 2 hours have been successfully used to provide anesthesia for a variety of surgical procedures in dogs. For major surgical procedures, coadministration of adjunctive drugs, such as opioids, α_2 -agonists, benzodiazepines, or acepromazine, is recommended to decrease propofol requirements and provide preemptive and intraoperative analgesia.

25. Can propofol infusions be used in cats?

Possibly. Propofol infusions in cats have not been studied in detail, but preliminary work suggests that prolonged infusions may have toxic effects on feline red blood cells and may result in delayed recoveries.

26. When is treatment of bradycardia in anesthetized patients indicated?

When bradycardia causes an excessive decrease in cardiac output or when heart rate decreases below 50-60 beats/min in an animal with adequate circulating volume. It is helpful to quantify intraoperative bradycardia in terms of the patient's resting heart rate (i.e., has heart rate dropped by 20-30% of the preanesthetic value?). Before treatment is initiated, consideration should be given to the cause of bradycardia.

27. List the causes of bradycardia in anesthetized patients.

- Excessive anesthetic depth
- Excessive vagal tone
- Anesthetic agents that decrease sympathetic tone or directly depress depolarization
- Hypothermia
- Exogenous toxemias
- Endogenous metabolic disturbances

28. What information does pulse oximetry provide about the patient?

Pulse oximetry is an indirect, noninvasive method of measuring the percent saturation of hemoglobin (SpO_2). Normal SpO_2 readings are >95%, whereas readings <95% indicate mild hypoxemia. Readings <90% indicate serious hypoxemia, and readings <75% indicate life-threatening hypoxemia. Although patients that are intubated and are breathing 100% oxygen are at much less risk of developing hypoxemia, pulse oximetry provides early warning of potentially dangerous desaturation. Cyanosis, the cardinal clinical sign of hypoxemia, is not apparent until severe desaturation has already occurred.

BIBLIOGRAPHY

1. Greene SA: *Veterinary anesthesia and pain management secrets*, Philadelphia, 2002, Hanley and Belfus.
2. Paddleford RR: *Manual of small animal anesthesia*, ed 2, Philadelphia, 1999, W.B. Saunders.
3. Quandt JE, Robinson EP, Rivers WJ, et al: Cardiorespiratory and anesthetic effects of propofol and thiopental in dogs. *Am J Vet Res* 59:1137-1143, 1998.
4. Thurmon JC, Tranquilli WJ, Benson GJ, editors: *Lumb and Jones veterinary anesthesia*, ed 3, Baltimore, 1996, Williams & Wilkins.
5. Wright B, Hellyer PW: Respiratory monitoring during anesthesia: pulse oximetry and capnography. *Comp Cont Educ Pract Vet* 18:1083-1096, 1996.
6. Zoran DL, Riedesel DH, Dyer DC: Pharmacokinetics of propofol in mixed-breed dogs and Greyhounds. *Am J Vet Res* 54:755-760, 1993.

5. PERIOPERATIVE PAIN MANAGEMENT

Leigh A. Lamont, D.V.M., M.S., DACVA

1. How do we know if an animal is in pain?

Veterinarians must rely on behavioral and physiologic parameters to assess pain. Because there are inherent limitations in all pain scoring systems, it is important to anticipate the level of pain associated with a particular trauma or surgical procedure and focus on proactive pain management. In most cases, the benefits of analgesic administration greatly outweigh the risks; if an animal's pain status is uncertain, anthropomorphism is appropriate in guiding analgesic therapy.

2. Describe the pathophysiology of acute postoperative pain.

The surgical insult activates a specialized set of peripheral nerve endings (nociceptors), which trigger transmission of the signal to the dorsal horn of the spinal cord. Other neurons can intervene at this level and modulate the afferent information. Spinal tracts then carry the impulse to higher brain stem and cortical structures. Pain is the end result of the integration, modulation and perception of noxious stimuli by the nervous system. Neurons can become sensitized by the release of inflammatory mediators from damaged tissue or by sustained noxious input to the dorsal horn. Sensitization reduces the stimulus threshold required to produce pain and causes an exaggerated response to noxious stimuli at the site of injury and in nearby noninjured tissue.

3. What are the adverse physiologic effects associated with postoperative pain?

- The release of stress hormones (catecholamines) secondary to pain can cause tachycardia and hypertension, which increase cardiac work and myocardial oxygen consumption.
- Increased sympathetic tone decreases gastrointestinal motility and may prolong recovery.
- Muscle splinting, arising from abdominal or thoracic pain, impairs chest wall excursions and may decrease alveolar ventilation and promote atelectasis.
- Metabolic processes are shifted into a catabolic state, immune function may be impaired, and behavioral patterns are affected.
- Animals experiencing postoperative pain often suffer from disruptions in their normal sleep cycle and may be unwilling to eat or drink, both of which can further delay recovery.

4. What is preemptive analgesia?

Administration of analgesic drugs before the initiation of painful stimuli. Acute postoperative pain may be associated with altered processing of pain information by the nervous system, a phenomenon referred to as sensitization. Preemptive analgesia is based on the premise that these changes can be minimized, resulting in a better response to postoperative pain treatment and an earlier return to function.

5. What is multimodal analgesia?

Administration of a combination of different classes of analgesic drugs to achieve optimal pain control in the perioperative period. The rationale is based on targeting several points along the pain pathway, resulting in additive or synergistic analgesic effects, while minimizing adverse side effects seen with the administration of larger doses of a single analgesic drug.

6. What preanesthetic drug combinations are commonly used to provide preemptive analgesia?

An opioid in combination with a sedative/tranquilizer such as acepromazine, medetomidine, or midazolam, administered intramuscularly before anesthesia. In geriatric or debilitated patients, the opioid may be administered alone. A variety of local and regional analgesic techniques may also be employed preemptively depending on the type of surgical procedure.

7. What drugs can be used to provide supplemental analgesia intraoperatively?

Supplemental doses of opioids, such as oxymorphone and fentanyl. The incorporation of local and regional techniques, such as epidural analgesia/anesthesia, greatly diminishes intraoperative requirements for additional analgesics, often resulting in a more stable plane of anesthesia with a lower inhalant anesthetic vaporizer setting. In very painful procedures, low doses of ketamine in combination with opioids may be administered intraoperatively.

8. In addition to intramuscular or subcutaneous injections, what other routes are available for administration of postoperative analgesic agents?

A constant rate infusion may be administered by adding morphine or fentanyl to the patient's intravenous fluids or by using a syringe pump. Transdermal opioid delivery is also available in the form of a fentanyl patch. Once the patient is awake, oral administration of a non-steroidal antiinflammatory drug (NSAID), such as carprofen or ketoprofen, may provide effective postoperative analgesia for a variety of orthopedic procedures.

9. List the commonest classes of analgesic drugs in veterinary medicine.

- Opioids
- NSAIDs
- Local anesthetics

10. In addition to opioids, NSAIDs, and local anesthetics, what other drugs can be used for perioperative pain management?

The dissociative agent, ketamine and the α_2 -agonists, such as medetomidine and xylazine, can be used in low, subanesthetic dosages in combination with other traditional drugs to enhance analgesia.

11. What is the mechanism of ketamine-induced analgesia?

Although ketamine has multiple binding sites, it is believed that *N*-methyl-D-aspartate (NMDA) receptor blockade is responsible for most of the drug's analgesic actions. Ketamine diminishes NMDA receptor-mediated wind-up and subsequent sensitization of dorsal horn neurons and may even abolish hypersensitivity once it is already established.

12. How do α_2 -agonists produce analgesia?

α_2 -agonists bind α_2 -receptors located in the dorsal horn of the spinal cord, which inhibits the release of substance P, calcitonin gene-related peptide, and various other neurotransmitters involved in transmission of pain impulses. Binding of α_2 -receptors located supraspinally in the locus coeruleus, thalamus, and cerebral cortex inhibits norepinephrine release, producing profound sedation, which diminishes the conscious perception of pain.

13. What are analgesic adjuncts?

Drugs that have primary indications other than pain but have analgesic actions in some painful conditions. Tranquilizers such as acepromazine and the benzodiazepines have little or no inherent analgesic effect when administered alone but may enhance analgesia produced by other drugs and minimize patient anxiety. Corticosteroids contribute to analgesia through their local antiinflammatory effects at the site of tissue injury.

14. What is the difference between opioid agonists and agonist-antagonists?

Pure opioid agonists, such as morphine, oxymorphone, and fentanyl, bind to and activate opioid receptors to produce analgesia. Opioid antagonists, such as naloxone, bind to and inhibit opioid receptors and may be used to reverse the effects of pure agonists. Drugs such as butorphanol and buprenorphine have agonist and antagonist actions at various subpopulations of opioid receptors.

15. Why is this difference clinically significant?

Mixed agonist-antagonist drugs have a ceiling effect. That is, once the maximal effect is achieved, further increases in dosage are not accompanied by additional analgesia. The interactions between opioid agonists and agonist-antagonists are complex, and the effect produced by combinations of such drugs may vary among species, with different dosages, and with different types of pain.

16. List potential side effects of opioid therapy.

- Urinary retention
- Nausea
- Vomiting
- Respiratory depression
- Bradycardia
- Sedation
- Dysphoria
- Histamine release (with urticaria, hypotension, erythema, pruritus)

17. What is the difference between opioid potency and efficacy?

Potency refers to the number of milligrams of drug required to produce an effect, whereas efficacy measures the capacity of the agonist-receptor complex to produce a response in an appropriate clinical setting. The potencies of commonly administered opioids relative to morphine are as follows: oxymorphone, 10; fentanyl, 75-125; butorphanol, 3-5; and buprenorphine, 300. If dosed appropriately, morphine, oxymorphone, and fentanyl are considered to be equally efficacious for moderate-to-severe pain, whereas butorphanol and buprenorphine tend to be effective for only mild-to-moderate pain.

18. Can cats be treated with pure opioid agonists?

Yes. Cats are more likely to experience opioid-induced excitement and dysphoria than are dogs. If intravenous bolus dosing is avoided and lower doses combined with a tranquilizing agent, such as acepromazine or medetomidine, are used, opioid agonists can and should be used preemptively in a preanesthetic protocol or postoperatively at regular dosing intervals to manage pain.

19. What is a fentanyl patch?

Fentanyl is a highly lipid-soluble opioid agonist that can be effectively absorbed through the skin. Fentanyl transdermal patches have been developed for use in humans and have been successfully used for perioperative pain management in dogs and cats, although they are not currently approved for use in these species. Plasma fentanyl concentrations usually peak within 24 hours of patch application in the dog and remain stable for 3 days, whereas plasma concentrations can peak as early as 4-8 hours in the cat and remain stable for 5 days. For

perioperative use, the patch should be applied 12-24 hours before surgery, and additional opioids may be required postoperatively to treat breakthrough pain.

20. What are complications of fentanyl patch usage?

In addition to side effects associated with any type of opioid administration, accidental human exposure and the potential for abuse are significant concerns. For this reason, many recommend that fentanyl patches be reserved for hospitalized patients only.

21. What are the onset and duration of action of local anesthetic agents commonly used in small animal patients?

DRUG	ONSET OF ACTION	DURATION OF ACTION
Lidocaine	5–10 min	1–2 h
Bupivacaine	20 min	4–6 h

22. What are the toxic doses of lidocaine and bupivacaine in dogs and cats?

In dogs, toxic side effects occur at intravenous doses of approximately 10 mg/kg of lidocaine and 3-5 mg/kg of bupivacaine. Rarely would doses greater than 5mg/kg of lidocaine and 2 mg/kg of bupivacaine be necessary in this species. In cats, total doses should not exceed 2.5 mg/kg of lidocaine and 1 mg/kg of bupivacaine.

23. List the toxic side effects of lidocaine and bupivacaine.

- Restlessness
- Muscle tremors
- Seizures
- Cardiopulmonary depression
- Coma
- Death

24. List the commonest local and regional analgesic techniques used in small animal patients.

- Surgical site infiltration
- Interpleural administration
- Regional nerve blocks (including dental nerve blocks and intercostal nerve blocks)
- Brachial plexus blocks
- Intraarticular blocks
- Epidural anesthesia/analgesia

25. What is epidural anesthesia/analgesia?

Analgesic agents are placed into the epidural space, located between the dura mater and the intervertebral ligament. The lumbosacral junction is the most commonly used site for accessing the epidural space in dogs and cats.

26. What types of drugs can be administered into the epidural space?

In small animal veterinary patients, local anesthetics and opioids are commonly used in epidural techniques, although other agents, such as α_2 -agonists and ketamine, are occasionally added to standard drug combinations.

27. Which opioids are most commonly administered in the lumbosacral epidural space?

DRUG	LIPID SOLUBILITY	DURATION OF ANALGESIA (h)	USES
Morphine	Low	18–24	Hindlimb, thoracic, and forelimb procedures with lumbosacral injection
Oxymorphone	Intermediate	8–10	Hindlimb procedures only with lumbosacral injection
Fentanyl	High	0.5–1	Infusion or repeated boluses through epidural catheter

28. For what types of procedures is epidural analgesia/anesthesia beneficial?

- Hindlimb orthopedic procedures
- Tail amputations
- Perineal hernia or perianal fistula repairs
- Cesarean sections or other painful abdominal procedures
- Forelimb orthopedic procedures (opioids only)
- Thoracotomies (opioids only)

29. Which NSAIDs are commonly used for pain management in veterinary patients?

- Carprofen
- Ketoprofen
- Deracoxib
- Etodolac
- Meloxicam
- Meclofenamic acid
- Aspirin

30. What types of pain can be effectively managed with NSAIDs?

Aspirin and the newer NSAIDs are the drugs of choice for management of mild-to-moderate inflammatory pain (musculoskeletal pain, including bone pain and arthritis) and are less effective for pain of visceral origin. Although traditionally used on an outpatient basis for the management of chronic pain syndromes, carprofen and ketoprofen may be used in select patients in the peri-operative period in combination with other analgesics as part of a balanced pain management protocol.

31. What are the adverse side effects associated with NSAID use?

- Gastrointestinal irritation and ulceration
- Renal insufficiency due to decreased renal blood flow
- Bleeding resulting from inhibition of platelet function

BIBLIOGRAPHY

1. Basbaum A: Anatomy and physiology of nociception. In Kanner R, editor: *Pain management secrets*, Philadelphia, 1997, Hanley & Belfus.
2. Kyles AE: Transdermal fentanyl. *Comp Cont Educ Pract Vet* 20:721-726, 1998.

3. Matthews KA: Nonsteroidal antiinflammatory analgesics to manage acute pain in dogs and cats. *Comp Cont Educ Pract Vet* 18:1117-1123, 1996.
4. Muir WW: Mechanisms of pain and therapeutic implications. *J Am Vet Med Assoc* 219:1346-1356, 2001.
5. Papich MG: Principles of analgesic drug therapy. *Semin Vet Med Surg Sm Anim* 12:80-93, 1997.
6. Pascoe P: Local and regional anesthesia and analgesia. *Semin Vet Med Surg Sm Anim* 12:94-105, 1997.
7. Raffe M: Recent advances in our understanding of pain: How should they affect management? *Semin Vet Med Surg Sm Anim* 12:75-79, 1997.
8. Tranquilli WJ, Thurmon JC: Perioperative pain and its management. In Thurmon JC, Tranquilli WJ, Benson GJ, editors: *Essentials of small animal anesthesia and analgesia*, Baltimore, 1999, Lippincott Williams & Wilkins.

6. PHYSICAL THERAPY

Lin McGonagle, M.S.P.T., L.V.T.

1. What is physical therapy?

Alleviation of impairment and functional limitation by design, implementation, and modification of therapeutic interventions. Prevention of injury and disability is also part of physical therapy.

2. Is physical therapy a replacement for traditional veterinary medicine?

No. Physical therapists work in collaboration with veterinarians using a team approach to examination and intervention. Acquiring a veterinary referral before client evaluation is the preferred model of practice.

3. What are the educational and licensure requirements for physical therapists?

Most physical therapists enter the profession with a master's degree, and many further their education by attaining a doctoral degree. There are 159 physical therapy programs, graduating approximately 4,500 therapists each year in the United States. The core curriculum requires 2 to 2½ years. Each student completes 4-6 months of clinical internships prior to graduation. Every therapist must pass a national licensure examination. Additional requirements vary from state to state.

4. List the benefits of physical therapy for animals.

- Improved recovery from injury or surgery
- Return to typical performance or work
- Enhancement of natural healing processes
- Reduced pain
- Increased speed and quality of movement
- Improved strength and endurance
- Minimized side effects of injury or surgery
- Improved biomechanics and posture
- Increased flexibility
- Prevention of future injury through owner/trainer education
- Positive psychological effects for pet and owner

5. List the common conditions addressed by physical therapist intervention.

- Postsurgical: orthopedic, neurologic
- Soft tissue injury
- Spinal dysfunction

- Gait abnormality or lameness
- Joint injury
- Contractures
- Managing performance in the canine athlete
- Rehabilitation for degenerative disease
- Geriatric issues—hospice
- Pain management
- Overuse injuries
- Edema and circulation deficiency
- Wound healing
- Respiratory complications
- Peripheral nerve injury
- Critical care recovery

6. List common physical therapy interventions.

- Massage
- Manual therapy, including joint mobilization and manipulation
- Range of motion and stretching
- Individualized conditioning and strengthening programs
- Hydrotherapy
- Magnetic field therapy
- Postural drainage and percussion
- Acupressure
- Physical agents—heat, cold, ultrasound, electric stimulation
- Electric stimulation—FES, transcutaneous electrical nerve stimulation (TENS)
- Home care instruction
- Functional training
- Neuromuscular facilitation and reeducation
- Wound care
- Relaxation techniques

7. Describe a typical physical therapy session.

After the initial visit for evaluation, a follow-up session may last 30-60 minutes. A brief discussion of responses to past treatment and new concerns occurs. The therapist assesses function and takes any objective measurements relative to the injury. The treatment protocol may include several techniques within one session. Measurements are documented after the intervention as needed. Modifications might be made to the home program. Client education and recommendations for future treatment are discussed.

8. What equipment is recommended for a rehabilitation clinic?

- Portable, adjustable-setting, electric stimulator
- Ultrasound that offers 1 and 3 MHz, pulsed and continuous
- Hot and cold pack
- Stethoscope
- Accustim for acupressure points
- Tape measure with pressure gauge
- Goniometer
- Reflex hammer
- Leash with collar, harness
- Muzzle
- Clipper
- Straps for electrodes

Theraband
 Obstacle course
 Physioball
 Access to stairs, ramp, curb
 Treadmill
 Video camera
 Laser
 Dog treats, carrots, corn
 Hydrotherapy tank with underwater treadmill
 Gait analysis system
 Rubber-mat, non-slip walkway

9. What might be a low-tech approach to rehabilitation in the intensive care unit?

- Massage and heat for relaxation
- Ice packs to decrease edema
- Pressure stockings to decrease edema
- Range of motion: 2-3 times/day to prevent joint contractures
- Postural drainage and percussion to improve ventilation
- Positioning changes every 2 hours to prevent pressure sores and urine scald

10. What would a rehabilitation plan include for geriatric patients, especially in cases dealing with osteoarthritis?

Individualized exercise programs
 Functional training
 Change environment (ramps, remove rugs, avoid slippery surfaces)
 Elevate food bowls
 Mobility sling or towel walking
 Massage
 Range of motion
 Heat and ice to decrease pain
 Restrict jumping
 Swimming
 Education in positioning and lifting
 Underwater treadmill
 Pain management using TENS and acupressure
 Wound care

11. What measurements are useful in a rehabilitation program?

- Limb circumference
- Range of motion
- Gait analysis
- Pain scale
- Functional skill inventory

12. What is the function of massage?

To stimulate circulation, reduce edema, improve muscle and tendon mobility, decrease muscle spasm, minimize scar tissue formation, and relax the patient through use of the hands to mobilize soft tissue (muscle, tendons, ligaments, and fascia).

13. Describe traditional massage techniques.

Swedish massage includes the traditional strokes: effleurage, petrissage, and friction.

- Effleurage is gentle stroking over large areas of the body using slight-to-moderate

pressure. It can have a stimulating or calming effect depending on the pressure and speed of the strokes.

- Petrissage is kneading and a deeper technique directed at specific muscles to decrease spasms and increase circulation.
- Transverse friction decreases scar tissue and prevents adhesions. The stroke consists of small circular strokes across muscle and tendon fibers using firm pressure.

14. What is the standard protocol for a cranial cruciate ligament repair?

There is no standard rehabilitation protocol for any surgical procedure—all intervention is tailored to the individual patient. A variety of approaches are summarized:

Day 1—crate confinement, ice for 10-15 minutes every 2-4 hours, compression bandages, range of motion 2-3 times-day, leash walks for toileting only.

Day 2—electric stimulation to quadriceps or biceps femoris and hamstrings once per day for 15 minutes for 4-5 days, then every other day for 4-5 weeks; active movement; joint approximation; laser for pain relief and to decrease edema.

Day 7-10—begin hydrotherapy: underwater treadmill or free swimming in a pool 2-3 minutes, then work up to 10-15 minutes; leash walks 5-10 minutes on flat surfaces, no hills, ramps, or stairs; continue with electric stimulation.

Week 2—add ultrasound (pulsed); add functional training.

Week 3-4—add inclines, walks 10-15 minutes.

Week 5-6—add stairs, leash walks 15-20 minutes, add dancing (walking on back legs while holding front legs off floor), balance activities.

Add running, jumping, and agility exercises as directed by the veterinarian.

15. List physical therapy interventions for acute back pain.

- Ice to painful area
- Electric stimulation for pain relief
- Ultrasound
- Laser
- Massage
- Myofascial release
- Acupressure

16. Should acute musculoskeletal injuries be treated with cold and chronic injuries with warmth?

Cold therapy should be used for the first 24-72 hours after an injury. Light pressure bandages to prevent further edema are also recommended. In the presence of swelling or heat, even in a chronic injury, it is advisable to use cold therapy initially. Warm compresses (moist hot packs) or continued cold can be effective. Alternating warm and cold baths are also used in clinical practice.

17. What rehabilitation approaches can improve postoperative care?

- Immediate and frequent use of ice and lightweight pressure bandages to reduce edema
- Early passive range of motion and stimulation of involved musculature
- Pain management interventions
- Early weight bearing through use of an underwater treadmill
- Postural drainage and percussion as appropriate to prevent respiratory complications
- Functional training to address individual patient goals
- Massage

18. What strategies are useful to encourage postoperative weight bearing?

- Wheelbarrow walk or dancing (forelimb/hindlimb usage)
- Slow walks on stairs, over obstacles, on sand, inclines and declines

- Syringe cap under contralateral foot
- Underwater treadmill
- Circle walks (injured limb inside)

19. List methods to enhance recovery from fracture repairs.

Superficial heat and cold therapies
 Massage
 Exercise
 Hydrotherapy
 Electrical stimulation to promote bone healing
 Pressure bandages
 Range-of-motion
 Controlled weight bearing

20. Define active and passive exercises.

Passive exercises are movements to the joints or muscles performed without the patient's participation. Range of motion and stretching are two common passive exercise methods used to increase flexibility. Range of motion involves cycling of a joint through all planes of movement. Each joint can be moved individually, or a total limb technique addressing several joints at the same time can be used. Stretching involves moving the muscle into an elongated position and holding it for several seconds to several minutes.

Active exercises involve the participation of the patient. The techniques of stimulating active movement in animals are aimed at improving strength, coordination, balance, and functional skills. Active exercise includes walking in a figure eight, using stairs and inclines, repeated sit-to-stand movements, underwater treadmill, and an agility obstacle course with jumps.

21. What can be done for pulmonary complications?

A rehabilitation program might include positioning, postural drainage, percussion, vibration, tracheal suctioning, rib springing, induced cough, massage, passive and active exercise, compression bandages, and standing frames or carts. Precautions to physical therapy intervention are pain, open wounds or burns, unstable cardiovascular conditions, recent skin graft, thoracotomy within the previous 24 hours, pneumothorax, coagulopathy, and rib fractures.

22. What would a rehabilitation plan include for TPLO?

In the first three weeks post-op, multiple short walks (5-10 min), passive range of motion, massage and ice. By the fourth or fifth week, walks can be increased to 20-30 min and strengthening activities can be added, i.e., sit to stand; figure-8; balance board. In weeks 6-8, stairs could be added, as well as controlled swimming, trotting in straight lines, tug of war, dancing, and ramps. More advanced activities such as running in a straight line, use of leg weights or resistance with Theraband, and zig-zag trotting can be added during weeks 9-12 as appropriate.

23. What functional skills would a physical therapist address in the dog?

- Ambulation in or on a straight line, circles, inclines, stairs, and curbs
- Arising, running, jumping, rolling, crouching, climbing
- Head and neck movements
- Performance of "work" related skills, e.g., sled dogs, police/rescue dogs

BIBLIOGRAPHY

1. Bloomberg R, Dee J, Taylor R: Canine sports medicine and surgery. In Taylor R, editor: *Physical therapy in canine sporting breeds*, Philadelphia, 1998, W.B. Saunders, pp 265-274.
2. Jeram RM, Hart RC, Shulz KS: Post-operative management of the canine spinal surgery patient—Part I. *Comp Cont Educ Pract Vet* 19:147-161, 1997.

3. Manning AM, Ellis D: Physical therapy for critically ill veterinary patients: Part I. Chest physical therapy. *Comp Cont Educ Pract Vet* 6:675-685, 1997.
4. Marsolais GS, Dvorak G, Conzemius MG: Effects of postoperative rehabilitation on limb function after cranial cruciate ligament repair in dogs. *JAVMA* 220:1325-1330, 2002.
5. Marsolais GS, McLean S, Derrick T, Conzemius MG: Kinematic analysis of the hind limb during swimming and walking in healthy dogs and dogs with surgically corrected cranial cruciate ligament rupture. *JAVMA* 222:739-743, 2003.
6. Millis DL, Levine D: The role of exercise and physical modalities in the treatment of osteoarthritis. *Vet Clin North Am Sm Anim Prac* 4:913-930, 1997.
7. Speciale J, Fingerhuth JM: Use of physiatry as the sole treatment for three paretic or paralyzed dogs with chronic compressive conditions of the caudal portion of the cervical spinal cord. *JAVMA* 217:43-47, 2000.

7. PERIOPERATIVE NUTRITION

Sheila M. McCullough, D.V.M., M.S., Dip. A.C.V.I.M.

1. What role does nutrition play in the perioperative patient?

- Enhances wound healing
- Enhances immunocompetence
- Speeds onset of therapeutic effects from other treatments
- Serves to meet the metabolic demands of the patient
- Improves survival rate of critical care patients

2. What are the goals of providing perioperative nutrition?

Provide enough calories to aid the body in healing from surgery and underlying disease
Prevent atrophy of the gut, which predisposes the patient to ulceration, bacterial translocation, and potential for sepsis
Ensure adequate glucose levels and avoid large fluctuations
Maintain neutral pH
Provide organs with nutritional support to prevent organ failure as a result of malnutrition

3. Describe the pathophysiology of starvation in the critically ill patient.

Demands on the body place the patient in a hypermetabolic and catabolic state. Hypermetabolism results from the increasing hormonal response (e.g., glucagon, epinephrine, norepinephrine, and cortisol) to maintain normal glucose levels and the production of inflammatory mediators, such as cytokines (e.g., tumor necrosis factor- α , also known as cachectin; interleukin-1, interleukin-6; prostaglandins). Increased oxygen consumption, hypoglycemia, and acidosis can progress rapidly.

4. How can the anorectic patient be fed with minimal invasiveness?

Force feeding is an option, although it may lead to food aversion and belligerent behavior. The initial approach is to test the appetite by small amounts of canned food in a flat dish. Sense of smell is enhanced by clearing nasal discharge, removing nasal tubing, using beef or chicken bouillon with food, making homemade recipes, or hand feeding. Often clients are involved in hospital feeding schedules. Appetite stimulants, such as cypheptadine, oxazepam, and diazepam, are useful but not completely reliable and may cause inappropriate sedation. Hepatic failure in feline patients resulting from diazepam therapy has been reported.

5. What are the approaches to feeding the surgical patient?

Enteral

- Force feeding/appetite stimulation
- Nasoesophageal tube
- Nasogastric tube
- Percutaneous endoscopic gastrostomy tube
- Esophagestomy tube
- Gastrostomy tube
- Jejunostomy tube

Parenteral

- Partial parenteral nutrition (PPN)
- Total parenteral nutrition (TPN)

6. What is parenteral nutrition?

TPN

- A mixture of dextrose, amino acids, and lipid solution providing 100% of the patient's nutritional requirements in a central vein

PPN

- Dextrose solutions that provide minimal calories to the patient
- Free amino acid solutions (FreeAmine, Aminosyn, Travasol) with balanced electrolytes added
- Amino acid and dextrose solutions (Clinimix, Quick Mix, ProcalAmine)
- Dextrose, amino acids, and lipid mixtures that provide 50% of the patient's caloric requirements

7. List the advantages and disadvantages of PPN.

Advantages

- Peripheral vein
- Noninvasive
- Easy to obtain
- Cost-effective
- Can feed immediately

Disadvantages

- Sepsis potential
- Partial nutrition
- Dedicated line
- Must be rehydrated

8. List the advantages and disadvantages of TPN.

Advantage

- Full nutrition

Disadvantages

- Expensive
- Central vein
- Dedicated line
- Sepsis potential
- Increase feedings gradually
- Must be rehydrated

9. List the advantages and disadvantages of enteral nutrition.*Advantages*

- Most physiologic
- Inexpensive
- Prevents gut atrophy and ulcers
- Decreases bacterial translocation

Disadvantages

- Invasive
- Infection
- Expensive
- Slow feeding

10. List the advantages and disadvantages of nasoesophageal and nasogastric tubes.*Advantages*

- Easy to place and care for
- Immediate nutrition
- Bolus feeding or constant rate infusion
- Does not require general anesthesia for placement

Disadvantages

- Must use liquid enteral solution
- Nasogastric tubes cross the lower-esophageal sphincter (with or without reflux esophagitis)
- Chronic vomiting may displace tube
- May require Elizabethan collar

11. What are the benefits of an esophagostomy or pharyngostomy tube?

An esophagostomy is the preferred choice because of fewer surgical complications. Properly placed esophagostomy or pharyngostomy tubes can be maintained for months if needed, are large enough to give pureed canned foods, and are easily managed by the client.

12. What are the indications for percutaneous endoscopic gastrostomy tubes?

- Bypass oral, pharyngeal, and esophageal dysfunctions
- Long-term hospital or home feedings
- Supplemental nutrition for hyporexic patient

13. What are the indications for jejunostomy tubes?

- Patients with gastroesophageal, pancreatic, and proximal intestinal dysfunctions
- Nutritional support and avoidance of aspiration pneumonia
- Open abdominal procedures and need for extended nutritional support

14. When is aggressive nutritional support indicated for a surgical patient?

- Patients present with anorexia, protracted vomiting, or diarrhea for a few days
- Patients have poor body condition scores or have not eaten for at least 3 days
- Patients with sustained illnesses, such as neoplasia, severe infection, or trauma

15. When are TPN and PPN indicated?

- Patients cannot tolerate enteral feeding
- As a supplement to enteral feeding

16. What is nutritional pharmacology?

The study of the importance of particular nutrients in the diet and their trophic effects on the gut.

17. Discuss the importance of glutamine to the diet.

Glutamine is a free amino acid that has been shown to be significant in maintenance of a functional gastrointestinal lining and local immune function. Glutamine is important in gluconeogenesis, nitrogen transport, nucleotide synthesis, and renal ammonia genesis, and as an energy source for dividing cells. In stressed animals, glutamine levels are low and may prove to be an essential requirement for enteral and parenteral nutrition formulations.

18. Define RER, IER, and PER.

RER: Resting energy requirement = amount of calories to maintain minimal metabolism;
 $30 \times \text{body weight (kg)} + 70 = \text{kcal/day}$ (for patients weighing 2-35 kg)

IER: Illness energy requirement = amount of calories required to feed an ill patient; $\text{IER} = \text{RER} \times \text{illness factor}$ (illness factors = cage rest [1.25], postsurgery [1.30], trauma [1.5])

PER: Partial energy requirement = amount of calories required to supply 50% of the IER

19. What are the major complications in enteral and parenteral nutrition delivery?

Mechanical: Blocked enteral tubes and kinked catheters can present physical difficulties

Metabolic: Alterations in electrolyte balances, hyperglycemia, acid-base disturbances, and hyperlipidemia occur. It is not uncommon to see diarrhea or soft stool from enteral nutrition.

Septic: Parenteral solutions are an ideal growth medium for bacteria (aseptic technique is essential when administering parenteral solutions).

20. How is a patient monitored during nutritional support?

Patients should be weighed daily. Temperature, pulse, and respiration can be monitored four times a day. A minimum database of packed cell volume, total protein, glucose, and blood urea nitrogen should be performed twice a day. Monitoring electrolyte imbalances, albumin, hypertriglyceridemia, hypercholesterolemia, hyperammonemia, and urine dipstick for glucosuria and ketones is recommended. The patient should be monitored for volume overload.

21. What is refeeding syndrome?

Occasionally, when a debilitated patient is started on nutritional support, severe electrolyte disturbances, such as hypokalemia, hypophosphatemia, and hypomagnesemia, may occur. Severe hypophosphatemia may result in red blood cell hemolysis.

22. How is refeeding syndrome managed?

It may be necessary to give a blood transfusion. The main directive is to continue supportive care, correct electrolyte imbalances, and maintain perfusion.

23. Why is nutritional assessment critical for patients?

“All deaths are hateful to miserable mortals, but the most pitiable death of all is to starve” (Homer, *Odyssey* XII:341).

BIBLIOGRAPHY

1. Chandler ML: Use of peripheral parenteral nutritional support in dogs and cats. *J Am Vet Med Assoc* 216:669-672, 2000.
2. Michel KE: Interventional nutrition for the critical care patient. *Clin Tech Sm Anim Pract* 13:204-210, 1999.
3. Stevenson MAM: One-step placement of a percutaneous nonendoscopic low profile gastrostomy port in cats. *J Am Vet Med Assoc* 217:1636-1641, 2000.
4. Zsombor-Murray E, Freeman LM: Peripheral parenteral nutrition. *Comp Contin Educ* 21:512-523, 1999.

8. DRESSINGS AND EXTERNAL COAPTATION

Joseph Harari, M.S., D.V.M., Dip A.C.V.S.

1. What are the functions of bandages?

- Cover and protect open wounds
- Reduce edema, hemorrhage, and dead space
- Promote wound healing
- Immobilize osseous and soft tissue structures

2. What are the components of a bandage?

- Inner, primary (contact) layer
- Middle, secondary (intermediate) layer
- Outer, tertiary (external) layer

3. What are the types of and indications for dressings used in the contact layer?

Adherent

- Wet or dry gauze used to absorb exudate or mechanically débride necrotic tissue

Nonadherent (See Figure 8-1)

- Semiocclusive dressings that retain moisture and promote epithelialization; used during reparative stages (healthy granulation, minimal tissue necrosis)
- Occlusive dressings, completely impermeable to air, that promote epithelialization and collagen synthesis

4. List examples of nonadherent, semiocclusive dressings.

- Commercial preparations (Telfa, Release)
- Petrolatum-impregnated (with or without antibiotics) autoclaved gauze sponges
- Polyurethane foam (Hydrabsorb)

5. List examples of nonadherent, occlusive dressings.

- Hydrocolloids (DuoDerm)
- Hydrogels (BioDres)
- Silicone membrane (BioBrane)
- Natural products such as seaweed fibers (Curasorb)

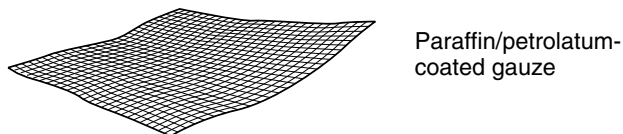
6. What biologic tissues have been used as wound dressings in veterinary medicine?

- Autogenous skin grafts
- Equine amnion
- Feline greater omentum
- Hydrolyzed bovine collagen

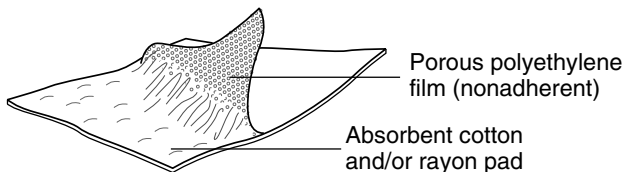
7. Who declared, “I dressed the wound (him) and God healed it.”

Ambroise Paré (1510-1590), the most celebrated surgeon of the Renaissance; famous for abolishing boiling oil treatment of gunshot wounds and using ligatures during limb amputation.

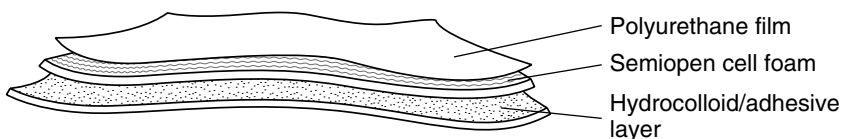
A. NONADHERENT, NONABSORBENT DRESSING



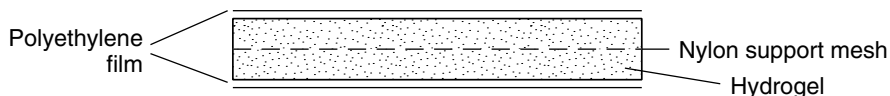
B. NONADHERENT, ABSORBENT DRESSING



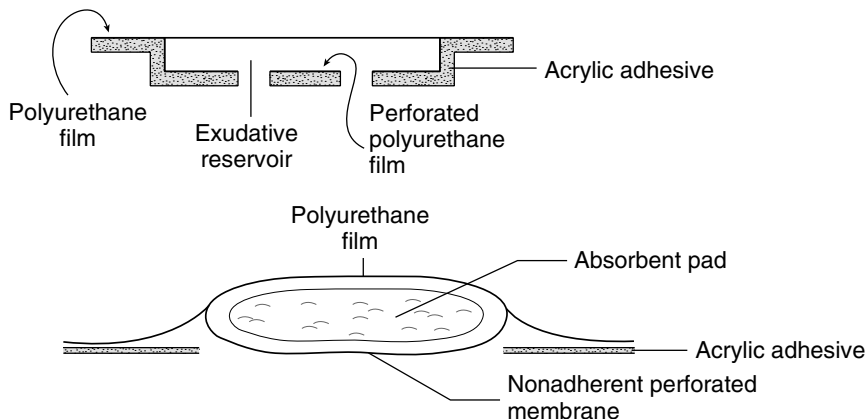
C. NONADHERENT, ABSORBENT, OCCLUSIVE DRESSING (HYDROCOLLOID)



D. NONADHERENT, ABSORBENT, OCCLUSIVE DRESSING (HYDROGEL)



E. NONADHERENT, ABSORBENT, SEMIOCCCLUSIVE DRESSING (COMPOSITE)



F. SEMIOCCCLUSIVE, NONABSORBENT TRANSPARENT FILM DRESSING

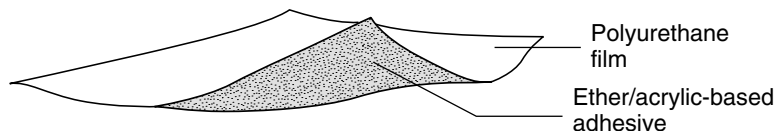


Figure 8-1 Composition of various nonadherent dressings. (Adapted from Cohen IK, Diegelmann RF, Lindbald WJ, editors: *Wound healing*, ed 1, Philadelphia, 1992, W.B. Saunders, p 568, with permission.)

8. What are the functions and composition of the intermediate bandage layer?

To absorb wound exudate, blood, and debris away from the wound, and inner bandage layer; secure the contact layer to the wound; reduce tissue swelling; and provide limb support. Materials used for this layer include cast padding, combine or cotton roll, and disposable diapers.

9. What are the functions and composition of the outer bandage layer?

To secure the other bandage layers in place, provide pressure support, and protect the middle layer from external contamination. Materials used include porous, elastic, or waterproof adhesive tape. Conforming stretch bandage, stockinette, and cling are also used in combination with tape.

10. Which lavage solutions have been used in contaminated or infected wounds?

- Tap water (severe contamination, cytotoxic)
- Saline (mechanical flushing, acidic pH)
- Lactated Ringer's (mechanical flushing)
- 0.05% chlorhexidine (antimicrobial)
- 0.1-1% povidone-iodine (antimicrobial activity inactivated by purulence, irritating)
- Tris-EDTA (increased susceptibility of gram-negative bacteria)

11. What volume of lavage solutions should be used to treat contaminated or infected wounds?

Difficult, if not impossible, to determine from the medical literature. General recommendations (500 ml-1.0 L) are to reduce gross contamination, while avoiding tissue edema and discoloration.

12. What rate of delivery is recommended for lavage solutions?

Various systems have been described: pulsatile lavage, gravity flow, or manual (8 psi) delivery via a 35-60 gauge syringe with an 18-19 gauge needle. Caution is always expressed for dispersal of contaminants through tissues.

13. List topical dressings that have been used in veterinary patients.

- Antimicrobials (bacitracin/neomycin/polymyxin, gentamicin, nitrofurazone, chlorhexidine, and silver sulfadiazine)
- Hydrophilic agents
- Enzymatic debridement agents
- Hydrogels
- Yeast derivatives
- Aloe vera

14. Which agents are useful in burns?

- Silver sulfadiazine (antimicrobial activity permeates eschar)
- Hydrogels (enhanced healing)
- Aloe vera (antithromboxane activity)

15. Is topical antibiotic lavage useful in reducing wound infections?

Not likely; some surgeons are convinced a reduction of bacterial contamination in the suction units may be the major benefit.

16. What are some general guidelines for applying bandages to small animals?

- Animals often require chemical restraint.
- Limbs and joints should be placed in near-normal positions, unless elimination of weight bearing is required.
- Joints above and below the injury need to be stabilized.

- Bandages and splints should be evaluated weekly for damage, soiling, or constriction of tissues.
- Postsplintage radiographs are useful in confirming adequacy of bone alignment.

17. What is a Robert Jones bandage?

A bulky and compressive cotton roll applied to injuries below the elbow and stifle joints. In general, 1 lb of cotton is used per 20 lb of body weight; correctly applied, it should sound like a ripe watermelon when tapped. Named after the British surgeon Sir Robert Jones (1858-1933).

18. What is a modified Robert Jones bandage?

Similar to a Schanz (German orthopedist, 1868-1931) padded limb bandage; cast padding is used instead of cotton roll and often supported with metal, aluminum, wooden, or cast splint.

19. What is a spica splint?

A lateral bandage (often supported with splints) applied over the shoulder and hip joints, adjacent vertebrae, and trunk. Used to immobilize proximal limb injuries; the name is derived from the Latin term *spica*, meaning ear of wheat (i.e., the bandage crosses on itself).

20. What is a Velpeau sling?

A padded bandage applied to a flexed forelimb held in close apposition to the thorax used to treat shoulder luxation and scapular fracture injuries; name is derived from a French surgeon, Alfred Armand Louis Velpeau (1795-1867).

21. What is an Ehmer sling?

Tape and bandaging material applied to a pelvic limb to produce non-weight-bearing, internal rotation, and abduction; used to treat coxofemoral fractures and luxations. Named after Anton Emerson Ehmer, a Washington State University veterinary alumnus (1918).

22. What is a Schroeder-Thomas splint?

A traction device composed of bandages, tape, and aluminum rods used for treatment of minimally displaced forelimb and hindlimb fractures. Named after a veterinarian, E. F. Schroeder, who described traction (1933) and modification of a splint developed by a British surgeon (Hugh Owen Thomas, 1834-1891).

23. What is a pelvic limb sling?

A combined limb and abdominal wrap used to control weight-bearing after hindlimb or pelvic injuries (surgery). It permits modified joint motions to prevent fibrosis and was developed by Louis McCoy, a veterinary technician, at the Henry Bergh Memorial Hospital in New York City during the 1970s.

24. Which factors determine the ultimate strength of a cast?

The tensile and compressive strengths of the material as well as the degree of adhesion (lamination) between the cast layers. The latter is affected by the amount and distribution of resin and efficiency of application.

25. What are some differences between plaster of Paris and fiberglass casts?

Plaster of Paris is stronger in compression than tension because of its crystalline structure, whereas fiberglass casting tapes are stronger in tension. Synthetic casts are lightweight, radiolucent, easy to apply, and more expensive than plaster casts.

BIBLIOGRAPHY

1. Brockman DJ, Pardo AD: Omentum-enhanced reconstruction and chronic nonhealing wounds in cats. *Vet Surg* 25:99-104, 1996.
2. Fossum TW: *Small animal surgery*, ed 2, St Louis, 2002, Mosby-Year Book, pp 145-153.
3. Morgan WP, Binnington AG: The effect of occlusive and semi-occlusive dressings on the healing of acute full-thickness wounds. *Vet Surg* 23:494-502, 1994.
4. Simpson AM, Beale BS: Bandaging in dogs and cats: basic principles. *Comp Contin Educ Pract Vet* 23:12-16, 2001.
5. Swaim, SF, Gillette RL, Sartin EA, Hinkle SH, Coolman SL: Effects of hydrolyzed collagen dressing in the healing of open wounds in dogs. *J Vet Res* 61:1574-1578, 2000.
6. Wilson DG, Vanderby R: An evaluation of fiberglass cast application techniques. *Vet Surg* 24:118-121, 1995.

9. MONITORING THE POSTOPERATIVE PATIENT

Steven L. Marks, B.V. Sc., M.S., M.R.C.V.S., Dip. A.C.V.I.M.

1. What parameters should be evaluated postoperatively?

Parameters are based on the underlying disease process or the surgical procedure performed.

- Heart rate
- Pulse quality
- Respiratory rate
- Capillary refill time
- Body weight
- Body temperature
- PCV
- Total protein
- Serum glucose
- Activated clotting time (ACT)

2. List techniques used to monitor the respiratory system.

- Visual assessment of respiratory rate and pattern
- Thoracic auscultation
- Thoracic percussion
- Pulse oximetry
- Blood gas analysis
- Thoracic radiographs

3. What is pulse oximetry?

A noninvasive technique that provides continuous estimation of arterial oxyhemoglobin saturation. A light source and photodetector are used to measure a difference in light absorption between pulsatile blood and background absorption to calculate a percentage of hemoglobin saturation (SaO_2). It does not correlate directly with PaO_2 but is an indicator of tissue perfusion. The pulse oximeter also provides a pulse rate.

4. What information does arterial blood gas analysis provide?

- pH
- PaO_2
- PaCO_2

- Sodium bicarbonate
- Base excess
- Hemoglobin saturation

5. What is the A-a gradient?

The alveolar-arterial gradient is calculated using arterial blood gas analysis in hypoxemic patients.

$$A = (BP - 47)0.21 - PaCO_2/0.8 \quad a = PaO_2$$

BP is barometric pressure.

47 is the vaporization pressure of water.

0.21 is the approximate concentration of O₂ in room air.

0.8 is the respiratory exchange ratio and is a constant.

A-a should be < 10 mm Hg.

Abnormal values indicate a significant oxygen transport problem.

At sea level (barometric pressure = 760 mm Hg), the formula can be simplified to $150 - PaCO_2/0.8$.

6. How is thoracic percussion performed?

Running the middle finger of one hand along the intercostal space and striking this finger with the middle finger of the opposite hand allows thoracic percussions to be heard. Change in resonance assists in detecting pulmonary or pleural space disease.

7. List techniques used to monitor the cardiovascular system.

- Thoracic auscultation
- Palpation of peripheral arterial pulses
- Capillary refill time
- Electrocardiography
- Echocardiography
- Thoracic radiographs
- Cardiac output

8. Does the ECG provide information about cardiac function?

No. The ECG provides information concerning electric activity of the heart and conduction of this activity. The morphology of the complexes suggests chamber size.

9. What is central venous pressure?

Central venous pressure is measured by placing a large-bore catheter via the jugular vein into the intrathoracic cranial vena cava. The catheter is connected to a fluid-filled line creating a continuous fluid column between the right atrium and a manometer. The manometer is zeroed at the approximate level of the right atrium with the animal in lateral or sternal recumbency. The monitoring of this parameter can be used to assess right atrial pressures and correlate well with hydration status. Normal values for the dog and cat are 0-5 cm H₂O.

10. What is a pulmonary artery catheter?

A flexible, balloon-tipped, flow-directed catheter placed into the pulmonary artery (also called Swan-Ganz catheter). This catheter has two ports. When placed correctly, the proximal port is in the right atrium and the distal port in the pulmonary artery. The information provided includes cardiac output, pulmonary artery pressure, mixed venous O₂, central venous pressure, pulmonary wedge pressure, and core body temperature.

11. Name three techniques for obtaining blood pressure measurements in the dog and cat.

1. Direct—catheterization of peripheral artery and connection to pressure transducer.
2. Indirect—Doppler crystal with inflatable cuff.
3. Indirect—oscillometric.

12. List the laboratory tests used to evaluate the coagulation system.

- ACT
- Prothrombin time (PT)
- Partial thromboplastin time (PTT)
- Buccal mucosal bleeding time (BMBT)

13. What do the tests measure?

- The ACT and the PTT evaluate the intrinsic and common pathways.
- The PT evaluates the extrinsic and common pathways.
- The BMBT evaluates platelet function and Von Willebrand's factor.

The intrinsic pathway can be remembered by the mnemonic "Kmart is in." At Kmart, the price is not \$12, but rather \$11.98 (intrinsic pathway contains factors 12, 11, 9, and 8). The extrinsic pathway only has one factor (7). The tests with more letters (ACT and PTT) evaluate the pathway with more factors (intrinsic). The test with fewer letters (PT) evaluates the pathway with fewer factors (extrinsic).

14. What is the normal urine output for a dog and cat?

1-2 ml/kg/hr. This is measured by an indwelling urinary catheter with a closed collection system.

15. What are ins and outs?

Ins and outs describe a technique for calculating fluid requirements based on measurement of urine output in the dehydrated patient with oliguria or diuresis. Initially a fluid rate based on the patient's hydration status is administered for 4 hours. When using this technique, fluid administration can be divided into six, 4-hour periods. At the end of the first 4 hours, urine output is measured, and this is the sensible portion of the fluid requirement for the next 4 hours. The insensible portion of the fluid requirement is calculated based on 20 ml/kg/24 hr (one third of maintenance, which is 60 ml/kg/24 hr) divided by 6. By calculating the insensible requirements and measuring the sensible requirements, the clinician meets the fluid requirements of the patient without overhydrating the patient.

16. List techniques for evaluating the neurologic system.

- Evaluate mentation
- Cranial nerve examination
- Complete neurologic examination

17. List monitoring techniques that can be used to assess the abdominal cavity.

- Abdominal palpation
- Abdominal paracentesis
- Diagnostic peritoneal lavage
- Abdominal radiographs
- Abdominal ultrasound

18. How does one monitor for pain in postoperative patients?

Signs of pain:

- Tachycardia
- Tachypnea

- Hypertension
- Cardiac arrhythmias
- Dilated pupils
- Salivation
- Vocalization
- Restlessness
- Behavior changes—aggression or depression
- Abnormal body postures
- Bruxism (teeth grinding)

BIBLIOGRAPHY

1. Fossum TW: Postoperative care of the surgical patient. In Fossum TW, editor: *Small animal surgery*, ed 2, St. Louis, 2002, Mosby, pp 69-91.
2. Quandt JE: Postoperative patient care. In Slatter D, editor: *Textbook of small animal surgery*, ed 3, Philadelphia, 2002, W.B. Saunders, pp 2608-2612.

10. SUTURES, STAPLES, AND ADHESIVES

Bradley R. Coolman, D.V.M., M.S., Dip A.C.V.S.

1. What are functions of sutures?

To facilitate healing (approximation of divided tissues) and control hemorrhage (ligation of severed vessels).

2. Do sutures have any negative effects on healing wounds?

Yes. Suture materials are foreign bodies in the wound, can delay healing, and can lead to the development of infection. Cutaneous wounds held together with tape heal faster than sutured wounds, suggesting that sutures may delay healing. In a classic study of human subjects, the number of *Staphylococcus* required to cause a subcutaneous infection decreased 10,000-fold when a single silk suture was added to the wound.

3. What guidelines should be used when placing sutures in surgical wounds?

The fewest number of the smallest diameter, least reactive sutures required to give adequate support to the wounded tissues should be used.

4. List the characteristics of an ideal suture material.

- Adequate tensile strength
- Good knot security
- Easy to handle
- Nonreactive, nonelectrolytic, noncapillary, nonallergenic, nontoxic
- Does not promote bacterial adherence or growth
- Absorbable at a dependable rate after healing is complete
- Readily available
- Easily sterilized
- Inexpensive

5. Does the ideal suture material exist?

No. Some of the currently available synthetic suture materials come close.

6. How are suture materials classified?

- Natural origin versus synthetic
- Absorbable versus nonabsorbable
- Multifilament versus monofilament

7. What is the difference between natural and synthetic sutures?

- Natural origin sutures are derived from plant (e.g., cotton) or animal (e.g., catgut, silk) sources.
- Synthetic origin sutures are polymers from man-made sources.

8. What is the difference between absorbable and nonabsorbable sutures?

- Absorbable sutures undergo degradation and rapid loss of tensile strength within 60 days of implantation.
- Nonabsorbable sutures retain tensile strength for 60 days after implantation.

9. What is the difference between multifilament and monofilament sutures?

- Multifilament sutures are made by twisting or braiding multiple smaller strands of a material into a larger suture. These sutures have an irregular surface, which increases the friction (drag) during placement and can harbor bacteria away from the patient's immune system.
- Monofilament sutures are a single, smooth strand of suture material made by extrusion. These materials have less tissue drag and decreased bacterial adherence.

10. How are some commonly used suture materials classified?

- Chromic catgut—natural, absorbable, multifilament
- Silk—natural, nonabsorbable, multifilament
- Polyglactin 910 (Vicryl), Polyglycolic acid (Dexon)—synthetic, absorbable, multifilament
- Polydioxanone (PDS), Polyglyconate (Maxon), Poliglecaprone 25 (Monocryl)—synthetic, absorbable, monofilament
- Polypropylene (Prolene), Nylon (Ethilon)—synthetic, nonabsorbable, monofilament

11. What is the origin of catgut suture material?

Not from the feline intestinal tract. Catgut is derived from the submucosal layer of sheep intestine or the serosa of bovine intestine and is composed of formaldehyde-treated collagen fibers.

12. How is catgut degraded and absorbed?

Catgut is absorbed in a two-staged process involving macrophages (phagocytosis). First, molecular bonds are broken by acid hydrolysis and collagenolysis. Then, the protein is digested and absorbed by proteolytic enzymes. Because catgut is a foreign protein, it stimulates a significant inflammatory reaction after implantation.

13. How are synthetic absorbable sutures degraded?

Synthetic absorbable sutures are broken down by hydrolysis through esterase enzyme activity. These materials are associated with a significantly decreased inflammatory process when compared with catgut and have a more consistent rate of absorption and a more constant rate of tensile strength loss after implantation in surgical wounds.

14. List commonly used absorbable suture materials from highest to lowest initial tensile strength.

- Poliglecaprone 25 (Monocryl) (strongest)
- Polyglyconate (Maxon)
- Polydioxanone (PDS)

- Polyglactin 910 (Vicryl)
- Polyglycolic acid (Dexon)
- Chromic catgut (weakest)

15. Which absorbable suture material retains its tensile strength the longest after implantation in a surgical wound?

Polydioxanone sulfate (PDS). It takes PDS approximately 6 weeks to lose half of its original tensile strength.

16. List commonly used nonabsorbable suture materials from highest to lowest initial tensile strength.

- Stainless steel (strongest)
- Polyester (Ethibond, Mersilene)
- Polymerized caprolactum (Vetafil, Braunamid)
- Nylon (Ethilon)
- Polypropylene (Prolene)
- Silk (weakest)

17. What determines the strength of a freshly closed surgical wound?

Sutured wounds are only as strong as the tissue anchoring the sutures. The strength of a closed wound depends on content and orientation of the collagen fibers in the sutured tissue (not the strength of the suture material).

18. What are the relative holding strengths of soft tissues?

- Strongest—ligaments, tendons, fascia, skin
- Intermediate—muscle, hollow organs (stomach and small intestine, colon and urinary bladder)
- Weakest—fat, parenchymal organs (liver, kidney, spleen)

19. What is knot security?

The ability of a suture to hold without slipping when tied with a square knot. Knot security is a relative measurement and an inherent property of the suture material.

20. How many throws are needed to tie a secure knot?

The minimum number of throws required depends on the suture material and suture pattern.

- Simple interrupted pattern:
Stainless steel—two throws (one square knot)
Polyglactin 910, polyglycolic acid, surgical gut, polypropylene—three throws
Polydioxanone, nylon—four throws
- Starting continuous patterns: add one additional throw for minimum security
- Ending continuous patterns:
Polyglycolic acid, surgical gut, polypropylene—five throws
Polyglactin 910, nylon—six throws
Polydioxanone—seven throws

21. What is the most frequent cause of dehiscence for beginning surgeons?

Improperly tied knots.

22. What are the advantages and disadvantages of interrupted suture patterns?

Advantages:

- Greater security
- Allow for precise adjustment of tension at each point of suturing

Disadvantages:

- Use more suture material (poor suture economy)
- Leave greater amounts of foreign material in the wound
- More time-consuming to place compared with continuous patterns

23. What is capillarity?

Ability of a suture material to act as a wick and transport contaminated fluid along the suture to adjacent sterile tissues.

24. Which suture materials have the greatest degree of capillary action?

Multifilament suture materials such as chromic catgut, silk, coated caprolactum, polyester, and cotton have the most capillarity and should be avoided in contaminated and infected wounds. Multifilament suture materials have a large surface area and interstices to harbor bacteria.

25. List some principles for selection and use of suture needles.

- Swaged needles are less traumatic and are preferred to eyed needles.
- Suturing deeper tissues requires a needle with a greater curvature.
- Taper-point needles should be used whenever possible because they are less traumatic and make a smaller hole in the tissue.
- Cutting-point needles should be used for skin, tendons, ligaments, and dense fascia.

26. What are the advantages and disadvantages of using surgical stapling devices in small animal surgery?**Advantages:**

- Speed
- Consistency of application
- Security of hemostasis
- Utility in areas that are difficult to access (i.e., deep cavity ligation)

Disadvantages:

- Increased cost
- Lack of availability of stapling equipment in many practices
- Lack of familiarity with stapling techniques
- Potential for failure if used improperly

27. What are some surgical stapling instruments used in small animal surgery?

- Skin staplers have been used for a wide variety of surgical applications, including skin closure, fixation of drains and surgical drapes, securing mesh for hernia repairs, fashioning colostomies, closure of gastrointestinal wounds, intestinal anastomoses, fixation of gastropexies, and emergency closure of penetrating cardiac wounds.
- Vascular clips are V-shaped metallic staples that are useful for rapid hemostasis or vessel ligation.
- Ligating-dividing staplers (LDS) apply two U-shaped vascular clips and simultaneously divide the vessel (useful for rapid splenectomy).
- Thoracoabdominal (TA) stapling instruments (United States Surgical Corporation, USSC) and the proximate linear stapler (Ethicon) are useful for lung lobectomy, division of large vascular pedicles, resection of atrial appendage tumors, typhlectomy, liver lobectomy, partial splenectomy, and closure of gastrointestinal incisions.
- Gastrointestinal anastomoses (GIA) staplers (USSC) and proximate linear cutters (Ethicon) can perform many of the same functions as the TA and linear staplers and are useful for partial gastrectomy, intestinal anastomoses, cholecystojejunostomy, and resection of esophageal diverticulum.

- End-to-end anastomosis (EEA) stapler is used for esophageal anastomosis, gastroduodenostomy (Bilroth I), and colorectal anastomosis (subtotal colectomy in cats).

28. What are tissue adhesives?

Cyanoacrylates are commercially available adhesives that polymerize in the presence of moisture (body fluids) to produce a strong, flexible bond.

29. List some common uses for tissue adhesives in small animal surgery.

- Skin closure
- Declawing injuries
- Tail docking
- Ear cropping
- Controlling hemorrhage

BIBLIOGRAPHY

1. Boothe HW: Suture materials, tissue adhesives, staplers, and ligating clips. In Slatter D, editor: *Textbook of small animal surgery*, ed 2, Philadelphia, 1993, W.B. Saunders, pp 204-212.
2. Booth HW: Selecting suture materials for small animal surgery. *Comp Cont Educ Pract Vet* 20:155-163, 1998.
3. Fossum TW: Biomaterials, suturing, and hemostasis. In Fossum TW, editor: *Small animal surgery*, ed 2, St. Louis, 2002, Mosby, pp 43-59.
4. Pavletic MM (ed): Surgical stapling. *Vet Clin North Am Sm Anim Pract* 24:225-429, 1994.
5. Smeak DD: Selection and use of currently available suture materials and needles. In Bojrab MJ, editor: *Current techniques in small animal surgery*, ed 4, Baltimore, 1998, Williams & Wilkins, pp 19-26.

11. LASER SURGERY

Thomas R. Fry, D.V.M., M.S., Dip A.C.V.S., and Kenneth E. Bartels, D.V.M., M.S.

1. What is a laser?

A device that emits a high-intensity, narrow spectral width, highly directional or near-zero divergent beam of light (electromagnetic radiation) by stimulating the transitions of electrons, ions, or molecules to higher energy levels and allowing them to fall to lower energy levels.

2. What is the derivation of the term laser?

Light Amplification by Stimulated Emission of Radiation.

3. Do all lasers emit radiation in the same region of the electromagnetic spectrum?

No. The electromagnetic spectrum relevant to lasers consists of invisible ultraviolet (short wavelength) radiation, visible light, and infrared (long wavelength) radiation. Medical lasers may be in all portions of the spectrum. Wavelength is most often measured in nanometers or 10^{-9} m. The most commonly used lasers in veterinary medicine include the diode (635-980 nm) and neodymium: yttrium-aluminum-garnet (Nd:YAG) (1,064 nm) lasers in the near-infrared spectrum, and the carbon dioxide (CO₂) (10,600 nm) laser in the far-infrared spectrum (see Figure 11-1).

4. What are the components of a generic laser?

- Optical resonator: a chamber containing the active medium. CO₂ lasers contain CO₂ gas and small amounts of nitrogen (serves as an excitor) and helium (serves as a buffer) inside the optical resonator as the active medium.

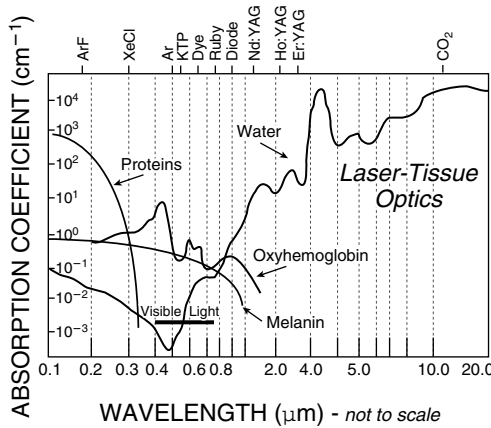


Figure 11-1

- Total and partially reflective mirrors at each end of the optical resonator allow laser energy (light) to bounce back and forth within the chamber and generate more light, a process known as amplification. The partially reflective mirror lets part of the light escape around its edge, through a hole, or through a partially transparent section. The light that leaks out of the laser cavity is the laser beam.
- Power source: electricity, another laser, or a flash/arc lamp. The power source causes the molecules of the lasing medium to reach higher energy levels, releasing photons, a process called stimulated emission.

5. What are the three types of laser delivery systems?

1. Articulated arms are a series of hollow tubes and mirrors that deliver the beam to the laser tip. Older-generation CO₂ lasers, excimer lasers, and ruby lasers all use this system. These are often bulky, easily damaged, and expensive to maintain.
2. Fiberoptic systems are thin-diameter quartz fibers capable of delivering laser energy through small-diameter fibers and are extremely useful in endoscopic or relatively inaccessible surgical sites. They are the most economical of the delivery systems. Nd:YAG, potassium titanyl phosphate (KTP), holmium:YAG, and diode lasers all use quartz fiber delivery.
3. Hollow waveguides are a refinement of articulated arm systems. They are small-diameter, flexible metal, plastic, or ceramic tubes lined with thin metal as a reflective surface. They are much more flexible than articulated arms, have lower maintenance, and have many of the advantages of quartz fiber systems. Newer-generation CO₂ lasers use this technology.

6. How may the surgeon vary the output of the laser beam or alter the tissue interaction?

- Power density (watts/cm²) on the target tissue may be changed by varying the power input or laser beam diameter (tip/fiber diameter or shape).
- Distance of fiber or waveguide tips from the target tissue plays a significant role in total energy delivery and concentration.
- Changing the energy delivery mode or energy gating mechanism. Medical lasers may be operated in continuous wave (CW), pulse, superpulse (CO₂), or Q-switched (Nd:YAG) modes.

7. What are the unique characteristics of laser light?

- Monochromatic—single color (wavelength)
- Coherent—a single wavelength that is spatially and temporally stable
- Nondivergent or collimated—light travels in parallel lines

8. How are lasers named?

Based on the active medium in the optical resonator or determined by the material stimulated by an energy source. Laser pointers (helium-neon lasers) have helium and neon gases as the active medium. Diode lasers are composed of wafers of a semiconductor material, such as gallium aluminum arsenide (GaAlAs).

9. How do lasers differ from electrosurgery devices?

Laser energy does not stimulate nerve and muscle causing movement in the patient, as do most electrosurgery devices. Lasers can photothermally seal nerve endings and lymphatic vessels. Appropriate surgical laser use results in reduced inflammation and lessens postoperative edema and discomfort. Depth of penetration and decreased collateral tissue damage are more reliable with lasers, which increases safety in applications next to vital structures. Coagulation ability differs tremendously between laser types. Carbon dioxide lasers are minimally effective for coagulating blood vessels > 0.5 mm diameter, whereas Nd:YAG and diode lasers may be quite effective if used properly. Lasers may be used to incise, coagulate, and vaporize tissue. Laser tissue vaporization can also reduce surface bacterial numbers on the wound surface.

10. What are the minimum standards for laser safety?

Standards are based on the American National Standards Institutes document: Safe Use of Lasers in Health Care Facilities, ANSI Z 136.3—1993. General considerations for safety should avoid a burn and learn attitude and include:

- Shielding patient corneas and using wavelength-specific goggles for the OR team.
- Using a smoke evacuator to minimize exposure to the laser plume (smoke). Laser plumes may contain carcinogens, toxins, viable bacteria, and viable viruses.
- Using gloves and gowns; saline-moistened sponges should be placed over any patient tissues at risk.
- Shielding or moistening anything (hair) at risk with drapes. Placing a moistened sponge into the rectum (of the patient) to minimize gas ignition (**flatulence is flammable**). Avoiding flammable preparations (isopropyl alcohol) on the skin.
- Avoiding polyvinyl chloride endotracheal tubes, which may ignite; use special laser tubes, which are commercially available.
- Using the laser in a closed room with appropriate warning signs.
- Using instruments with antireflective coatings if they will come in contact with the beam.
- Completing a training course specific to the type and manufacturer of laser being used.
- Observing state and Occupational Safety and Health Administration (OSHA) regulations applicable for lasers in veterinary medicine.

11. What are the types of laser-tissue interaction?

Laser-tissue interaction occurs when laser energy is converted to heat, chemical, acoustic, or plasma-type energy. These reactions are termed photothermal, photochemical, photomechanical, and photodisruptive reactions, respectively. All of these reactions are representative of absorption—which is defined as the conversion of one energy form to another.

12. What is meant by a cold laser and how are they used?

Low-energy laser radiation is thought by some to stimulate wound repair, regenerate tissues, or decrease painful stimuli. Most data regarding these properties are currently anecdotal.

13. Discuss undesirable laser-tissue interactions.

Reflection, scatter, and transmission are not desired reactions; absorption is the desired effect. Reflection of laser energy may injure the patient or operator. Scatter damages tissue adjacent to the intended target tissue, and transmission penetrates deep to the desired target tissue. Vaporization of the surgeon's own tissues is also undesirable. As laser technology and the concept of photonics (use of different types and aspects of radiant energy) advance, transmitted, absorbed, back-scattered, and reflective light energy will be used for diagnostic and therapeutic purposes.

14. What are typical soft-tissue responses in photothermal laser-tissue interaction?

Photothermal tissue responses to laser light are similar to burns. A superficial zone of vaporization (ablation) is adjoined by an intermediate zone of hyperthermia, coagulation, and necrosis and finally a deep zone of cellular edema, thermal injury, and repair. Tissue in the superficial and intermediate zones is ablated, whereas tissue in the deep zone is retained. Depth of this damage depends on laser type and wavelength, tissue characteristics, and laser settings.

15. What are some examples of lasers that work by the three different methods of absorption?

- Photothermal reactions are typical of CO₂, Nd:YAG, or diode. All three laser types can cause vaporization of tissues, but vary in their ability depending on tissue water content. Each is an example of an infrared laser in which water is differentially heated by the laser beam depending on laser wavelength. Other tissue components including hemoglobin, melanin, and proteins also play roles in differential laser energy absorption, also depending on laser wavelength. Depth of tissue penetration for the CO₂ laser is very superficial (0.1 mm), whereas penetrance of the Nd:YAG or diode lasers may be up to 5 mm.
- Photochemical reactions are typical of dye lasers or new-generation diode lasers in which laser light is applied to affected tissue that is pretreated with photosensitizing agents. Laser application results in singlet oxygen production at the mitochondrial level leading to tissue death. This process is known as photodynamic therapy and is useful in the treatment of certain tumors.
- Photomechanical or acoustic reactions occur when pulsed lasers such as the holmium:YAG laser are used at high-energy settings for lithotripsy of urinary-tract and gallbladder concretions. Interestingly, the holmium laser may also have photothermal effects similar to those of Nd:YAG and CO₂ lasers when used at similar settings. This effect is due to the wavelength, water absorption differences, and pulsed energy delivery system inherent in most holmium lasers.
- Photodisruptive tissue interaction is a more recently recognized type of laser ablation produced by femtosecond (10^{-15} sec) laser pulses. The intense ultrafast laser pulse ionizes atoms on the target surface and virtually athermally ablates tissue with no associated photothermal or photoacoustical collateral damage. The process is considered wavelength and material interdependent. Although devices are not currently available for common clinical use, ultrafast laser ablation could revolutionize the precision of laser surgery as we know it today.

16. Why choose one laser over another for a given task?

Absorption characteristics of the target tissue must be considered as well as the desired depth of ablation, which may be illustrated by the following examples (see figure with Question 3).

- CO₂ lasers are highly absorbed by water with little variability because of tissue pigments. CO₂ lasers would be a poor choice for tissue ablation if the tissue has low water content (i.e., bone).
- Ruby lasers are highly absorbed by dark pigment but minimally absorbed by hemoglobin. They are an excellent tool for tattoo removal in humans.

- Because of their greater depth of penetrance and tissue scatter, Nd:YAG and diode lasers are useful for large resections, particularly if coagulation of a rich blood supply is needed. Nd:YAG and diode laser energy is also readily absorbed by protein in addition to water. As a result, extensive adjacent thermal damage is possible if too aggressive an approach is made.

In summary, there is no one ideal laser for all tasks, but certain lasers work very well for specific procedures.

17. Discuss some uses for lasers in small animal surgery.

- Treatment of brachycephalic airway syndrome with CO₂, Nd:YAG, diode, and KTP lasers
- Nd:YAG palliation of meningioma and subtotal prostatectomy
- Ablation of numerous neoplasms using Nd:YAG, CO₂, diode, and KTP lasers
- Eosinophilic granuloma, feline stomatitis, perianal fistula resection with CO₂ and Nd:YAG modalities
- Feline onychectomy with CO₂ and diode lasers
- Treatment of nasal squamous cell carcinomas in cats with Nd:YAG, CO₂, and photodynamic therapy laser applications
- Pulpotomy as well as other dental procedures in dogs with the CO₂ laser
- Holmium:YAG laser for prophylactic ablation of canine intervertebral disks

The authors have used lasers for chronic wound treatment (tissue sterilization), ear canal ablation, salivary mucocele resection, nasopharyngeal stenosis treatment, tumor resections in pocket pets, oral mass resections, treatment of feline fibrosarcoma, anal sacculotomy, rectal polyp and neoplasia resections, feline thyroidectomy, orbital mass resections, acral lick lesions, lingual masses in dogs and cats, and ear tumor cytorreduction. Diode laser treatments in ophthalmology are now commonplace in the treatment of retinopathy and glaucoma. These same conditions have also been treated with Q-switched Nd:YAG lasers. The CO₂ laser was used to treat epibulbar melanomas in dogs as well as a variety of eyelid tumors.

BIBLIOGRAPHY

1. Bartels KE, editor: Lasers in medicine and surgery, Vet Clin N Am 32 (special issue), 2002.
2. Bartels KE: Laser surgery. In Bojrab MJ, editor: *Current techniques in small animal surgery*, Baltimore, 1998, Williams and Wilkins, pp 45-52.
3. Davidson EB, Davis MS, Campbell GA, et al: Evaluation of carbon dioxide laser and conventional incisional techniques for resection of soft palates in brachycephalic dogs. JAVMA 219:776-781, 2001.
4. Dickey DT, Bartels KE, Henry GA, et al: Percutaneous thoracolumbar intervertebral disc ablation in the dog using the holmium laser. J Am Vet Med Assoc 208:1263-1267, 1996.
5. Feder BM, Fry TR, Kostolich M, et al: Nd:YAG laser cytorreduction of an invasive intracranial meningioma in a dog. Prog Vet Neuro 4:3-9, 1993.
6. Ellison GW, Bellah JR, Stubbs WP, et al: Treatment of perianal fistulas with Nd:YAG laser results in twenty cases. Vet Surg 24:140-147, 1995.
7. Lucroy MD, Magne ML, Peavy GM, et al: Photodynamic therapy in veterinary medicine: current status and implications for applications in human disease. J Clin Laser Surg Med 14:305-310, 1997.
8. Lucroy MD, Bartels KE: Using biomedical lasers in veterinary practice. Vet Med, Suppl October: 4-9, 2000.
9. Lucroy MD, Bartels KE: Surgical lasers. In Slatter D, editor: *Textbook of small animal surgery*, ed 3, Philadelphia, 2003, W.B. Saunders, pp 227-235.
10. Taylor DL, Schafer SA, Nordquist RE, et al: Comparison of a high power diode laser with the Nd:YAG laser using in situ wound strength analysis of healing cutaneous incisions. Lasers Surg Med 21:248-254, 1997.

12. MINIMALLY INVASIVE SURGERY

Timothy C. McCarthy, D.V.M., Ph.D., Dip A.C.V.S.

1. What are the main advantages of minimally invasive surgery?

- Minimally invasive surgery is less traumatic than open laparotomy and thoracotomy (decreased postoperative pain).
- Exploratory examination and surgery are performed in the chest and abdomen through 5- to 10-mm diameter portals.
- Direct visualization of abdominal and thoracic structures and pathology with magnification and perfect lighting is possible.
- Submacroscopic lesions can be easily visualized with laparoscopy or thoracoscopy because of the magnification.
- The visual field is moved into the area of the operative site.

2. List the most common indications for minimally invasive abdominal and thoracic surgery.

- Thoracic and abdominal neoplasia
- Ovarian remnant syndrome
- Cushing's disease (adrenal hyperplasia and neoplasia)
- Cryptorchidism
- Cholecystectomy
- Pancreatic biopsy and partial pancreatectomy
- Gastric volvulus prevention (gastropexy)
- Spontaneous pneumothorax
- Pericardial effusions (pericardial window)
- Idiopathic pleural effusion
- Chylothorax (thoracic duct occlusion)
- Abdominal hemorrhage, hemothorax, pneumothorax
- Ovariohysterectomy

3. Can minimally invasive surgery be cost-effective (and profitable) in small animal practice?

Yes. The time savings in some common minimally invasive procedures are dramatic and can make minimally invasive surgery a profitable endeavor. The most significant deterrents (cost of the equipment and time spent on the learning curve) are easily overcome.

4. How long do minimally invasive surgical procedures take compared with traditional surgery?

An accomplished minimally invasive surgeon can expect to complete procedures in a time similar to the intraabdominal or intrathoracic portion of open surgery, without having to perform an open approach or closure. For the beginner, operative times are longer (in the time range of the first open surgical procedures performed by a beginning surgeon).

5. What hand instrumentation is needed for minimally invasive surgery?

- Metzenbaum scissors
- Tissue graspers (two)
- Dissectors

- Suture scissors
- Knot pusher
- Suction and irrigation cannula
- Hemostatic clip applicators
- Pretied suture loops
- Additional instrument cannulas
- Endo GIA staplers

6. Is a video camera required for performing minimally invasive surgery?

Yes. A good-quality endoscopic video camera system is an absolute necessity for performing minimally invasive surgery.

7. Is an insufflator required for performing minimally invasive abdominal surgery?

Yes. An automatic abdominal insufflator is necessary for performing minimally invasive surgery.

8. Is electrosurgery needed for most currently performed minimally invasive surgical procedures?

Yes. Electrocautery is not absolutely necessary for minimally invasive surgery but greatly facilitates procedures, shortens operative time, and moves the surgeon forward in the complexity of procedures that can be performed.

9. Can the same instrumentation and techniques be used for minimally invasive thoracic surgery as are used for minimally invasive abdominal surgery?

Yes. Almost all of the equipment used for laparoscopy can be used for thoracoscopy. There are five major differences in equipment:

- An abdominal insufflator is not needed.
- An anesthetic ventilator is required.
- Cannula designs are different, but laparoscopic cannulas can be adapted for thoracoscopy.
- 30° telescopes have advantages in the chest.
- Special double lumen endotracheal tubes or endobronchial blockers are needed for selective intubation if one-lung ventilation is used.

10. What telescope size and configuration are best for minimally invasive surgery in small animal practice?

The most common telescopes used for minimally invasive abdominal and thoracic surgery are 10- and 5-mm diameter laparoscopes. Another important telescope factor is the visual angle. Zero-degree telescopes, which view straight ahead, with the axis of the visual field centered on the axis of the telescope, provide the most accurate image orientation, least distortion, and least operator disorientation and are optimal for minimally invasive surgery. In the chest, a 30° angle of view, in which the axis of the visual field is angled 30° from the axis of the telescope, has advantages because the ribs of the rigid chest wall can interfere with positioning of the telescope.

11. Is more than one telescope needed?

No. A 5-mm-diameter, 0° visual angle telescope can be applied effectively for thoracic and abdominal, diagnostic and minimally invasive surgical procedures in small animal patients.

12. How much of an investment in equipment is required?

Total cost for a basic minimally invasive surgery system is \$20,000-50,000. Addition of minimally invasive surgery capability to an already existing diagnostic laparoscopy and thoracoscopy system could cost \$5000-15,000.

13. Can this equipment be used for anything else?

The video system and light source can be used for all diagnostic and operative endoscopic procedures. A 5-mm diameter 0° degree laparoscope can be used for diagnostic laparoscopy and thoracoscopy, bronchoscopy in small dogs, and transurethral or percutaneous cystoscopy in large female dogs.

14. Which insufflation gases and pressures are recommended for minimally invasive abdominal surgery?

Carbon dioxide is the standard for minimally invasive human surgery and has the major advantage of not supporting combustion. Carbon dioxide is readily available, colorless, and eliminated through the lungs. The major disadvantages of carbon dioxide are that it forms carbolic acid, which is irritating to visceral surfaces, and absorption can cause hypercarbia with acidosis and subsequent deleterious physiologic consequences. Nitrous oxide has been used more frequently in the past. Advantages of nitrous oxide are that it is not irritating, has analgesic properties that augment anesthetics and postoperative pain management, and does not contribute to hypercarbia. The major disadvantage of nitrous oxide is that it can support combustion and, in the presence of methane gas from the large bowel, can be explosive; it cannot be used in procedures employing electrosurgery or lasers.

15. What pressures are recommended for minimally invasive abdominal surgery?

Pressures above 20 mm Hg are to be avoided.

16. Is insufflation used for minimally invasive thoracic surgery?

Pleural insufflation is not commonly employed for minimally invasive thoracic surgery. Pleural insufflation has been used for cases with stiff noncompliant lungs that do not collapse well with simple pneumothorax. Pressures of less than 5 mm Hg are tolerated with minimal physiologic consequences. One-lung ventilation is preferred over pleural insufflation if there is an inadequate visual operative space.

17. Is one-lung ventilation necessary for minimally invasive thoracic surgery?

One-lung ventilation, the procedure of choice in human thoracoscopy, is not necessary for diagnostic thoracoscopy or for basic operative thoracoscopy. Single-lung ventilation produces complete collapse of the lung on the side of the invaded hemithorax. This greatly facilitates performing complex surgical procedures by improving visualization through reduced lung volume and reduced tissue movement with ventilator excursions.

18. What is VATS?

Video Assisted Thoracic Surgery; synonymous with minimally invasive thoracic surgery.

19. How is patient preparation compared to preparation for open surgery?

Preparation of patients for minimally invasive surgery is essentially the same as for open surgery. Anesthetic considerations are similar to those for open surgery, but one must consider the anesthetic consequences of abdominal insufflation and selective intubation with single-lung ventilation.

20. How is patient positioning compared to positioning for open surgery?

Patient positioning is critical with minimally invasive surgery because tissue retraction is more difficult than with open procedures. With minimally invasive surgery, *gravity is the best retractor*.

21. How does postoperative recovery from minimally invasive surgery compare with open surgery?

Postoperative recovery is much faster with minimally invasive surgery than with an open laparotomy or thoracotomy. Patients are typically fully recovered, pain-free, and acting as if nothing was done within a few hours after the procedure. Many patients can be released from the hospital on the day of or day after surgery (unless this is prevented by the underlying disease processes).

22. Are there any contraindications for performing minimally invasive surgery?

There are no defined contraindications for minimally invasive surgery in small animal practice. The complexity of procedures that can be performed is limited by the level of minimally invasive surgical skills.

23. Discuss the most common complications of minimally invasive surgery.

Most complications of diagnostic laparoscopy and minimally invasive abdominal surgery are associated with abdominal wall penetration and with insufflation. Severe complications associated with insufflation include:

- Laceration of solid organs with the Veress needle or with trocar placement
- Perforation of a hollow viscus with a trocar
- Perforation or laceration of major abdominal vessels
- Overinsufflation causing cardiorespiratory compromise or abdominal wall or diaphragm injury
- Pneumothorax from inadvertent penetration of the diaphragm
- Gas embolism

With proper care, attention to detail, and adequate training, the incidence of significant complications with minimally invasive thoracic and abdominal surgery is low.

24. Where can one receive training on minimally invasive surgery in animals, and are there any good references available?

Courses are available that cover instrumentation, indications, and technique with wet laboratories to provide initial exposure and experience. The definitive publication on minimally invasive surgery in veterinary medicine is *Veterinary Endosurgery*, edited by Lynn Freeman.

25. What is the learning curve for minimally invasive surgery, and is it worth the effort?

Basic minimally invasive surgery, even with the difficulties of becoming proficient, is within the reach of anyone who is willing to expend the effort and time needed to learn.

BIBLIOGRAPHY

1. Faunt KK, Cohen LA, Jones BD: Cardiopulmonary effects of bilateral hemithorax ventilation and diagnostic thoracoscopy in dogs. *Am J Vet Res* 59:1491-1498, 1998.
2. Faunt KK, Jones BD, Turk JR: Evaluation of biopsy specimens obtained during thoracoscopy from lungs of clinically normal dogs. *Am J Vet Res* 59:1499-1502, 1998.
3. Freeman LJ, editor: *Veterinary endosurgery*, St Louis, 1999, Mosby.
4. Remedios AM, Ferguson J: Minimally invasive surgery: Laparoscopy and thoracoscopy in small animals. *Comp Cont Educ Pract Vet* 18:1191-1198, 1996.
5. Twedt DC: Laparoscopy of the liver and pancreas. In Tams TR, editor: *Small animal endoscopy*, St Louis, 1999, Mosby, pp 409-426.
6. Walton RS: Thoracoscopy. In Tams TR, editor: *Small animal endoscopy*, St Louis, 1999, Mosby, pp 471-488.

13. ARTHROSCOPY

Timothy C. McCarthy, D.V.M., Ph.D., Dip. A.C.V.S.

1. What are the indications for arthroscopy in small animals?

Whenever a history, physical finding, radiographic change, or laboratory result suggests joint disease.

2. What are the major advantages of arthroscopy over conventional surgery?

1. Arthroscopy can provide more information about intraarticular pathology than any other diagnostic technique, including postmortem examination.
2. Arthroscopes magnify intraarticular structures, allowing visualization of anatomic details and pathologic changes that are beyond the resolution of radiographs, computed tomography, and magnetic resonance imaging.
3. Submacroscopic lesions missed with open surgical exploration can be easily visualized with arthroscopy.
4. The small sizes of telescopes allow placement into the deepest parts of joints and, combined with telescope angulation (30°), provide visual access to areas not seen with open surgery.
5. Arthroscopy is a minimally invasive technique causing less tissue trauma compared with arthrotomy.

3. Are there any disadvantages?

The long, difficult learning process. Arthroscopy is the most difficult of all endoscopic techniques to learn.

4. How much does arthroscopy equipment cost?

A basic arthroscopy setup with one telescope, hand operative instruments, and a video camera costs approximately \$20,000. A complete setup with multiple telescopes, a power cartilage shaver, and a complete video system can cost more than \$50,000.

5. Which joints can be examined with arthroscopy in dogs and cats?

In dogs, arthroscopy is performed most commonly in the shoulder, elbow, and stifle. Arthroscopy is also performed in the radiocarpal joint, hip, and tibiotarsal joint. Arthroscopy has been performed in the stifle and shoulder of cats. This technique is largely undeveloped in cats.

6. List the most common diagnoses with arthroscopy according to joints.

Shoulder

- OCD
- Bicipital tendinitis and ruptures
- Medial glenohumeral ligament and subscapularis tendon injuries
- Lateral glenoid labial separations
- Chondromalacia
- Ununited supraglenoid tubercle
- Neoplasia

Elbow

- Coronoid processes fragmentation
- OCD of the humerus

- Ununited anconeal process
- Joint incongruity
- Intracondylar fractures
- Synovitis and villus synovial proliferation

Radiocarpal

- Radial carpal bone fractures
- Chip fractures of the dorsal margin of the distal radius
- Dorsal joint capsule tears
- Immune-mediated arthropathies

Hip

- Hip dysplasia
- Dorsal joint capsule tears

Stifle

- Cruciate ligaments rupture
- Meniscal injuries
- OCD of the femoral condyles
- Medial patellar luxation
- Degenerative joint disease
- Intracapsular surgical failures
- Neoplasia

Hock

- OCD of the talus
- Intraarticular fractures
- Immune-mediated arthropathies

7. List the most common surgical procedures performed according to joints.

Shoulder

- OCD cartilage flap removal and lesion débridement
- Bicipital tendon transection
- Osteophyte and joint mouse removal
- Thermocapsulorrhaphy

Elbow

- Coronoid processes fragment removal
- Coronoid process revision for incongruity
- OCD cartilage flap removal and lesion débridement
- Anconeal process removal
- Osteophyte removal

Radiocarpal

- Carpal chip removal

Stifle

- Cruciate ligament débridement and removal
- Meniscectomy—partial
- OCD cartilage flap removal and lesion débridement
- Meniscal release
- Osteophyte removal

Hock

- OCD cartilage flap removal and lesion débridement
- Joint mouse removal
- Tarsal chip removal

8. What additional equipment is required for arthroscopy?

1. Telescopes (\$3,700-4,000): See Question 21 for recommendations on selection of a telescope for small animal arthroscopy. Telescope cannulas with blunt obturators and sharp trocars (\$500-800). Arthroscopes must be used with a cannula or sheath that protects the telescope and provides a channel for fluid flow.
2. Egress cannulas (\$400): A site is required for outflow of fluid from joints to maintain a clear visual field during arthroscopy.
3. Operating cannula (\$400): Access for instrumentation is established through the operative portal sites that are maintained by placing a cannula into the joint. Operative cannulas are optional with free passage of instruments through the portals without a cannula.
4. Operative hand instruments (\$1,800-3,600): Rongeurs, forceps, curets, probes, knives.
5. Light source (\$3,000-5,000): A light source and fiberoptic light guide cable are required for arthroscopy.
6. Power shaver (optional; \$8,000): Used to remove cartilage, bone, and soft tissues and to smooth surfaces after tissue removal.
7. Fluid pumps (optional; \$2,500-8,000): Mechanical pumps maintain constant intraarticular pressures by automatically varying flows.
8. Video system (\$10,000-30,000): Camera, monitor, printer and recorder.

9. Does one need a power shaver to get started with arthroscopy?

No. The most common beginning-level procedures, OCD and FCP management, can be performed adequately with hand instruments. The potential for excessive joint damage is greatly increased when an inexperienced surgeon attempts to use a power shaver.

10. What is the optimum fluid for joint irrigation during arthroscopy?

There are no proven clinical disadvantages or adverse effects of using either lactated Ringer's solution or saline.

11. Where are the portals for the commonly examined joints?

- A. Shoulder joint portals: see Figure 13-1.

Telescope:

- Craniolateral: Lateral portal placed distal to the tip of the acromion process and cranial to the acromion portion of the deltoid muscle.
- Craniomedial: A telescope portal can be established on the cranial aspect of the joint medial to the bicipital tendon for examining the lateral labia of the glenoid.

Egress:

- An outflow portal is established on the cranial aspect of the joint medial to the greater tubercle and lateral or medial to the bicipital tendon. If the craniomedial site is being used for a telescope portal, any unused telescope or operative portal site can be used as an egress portal site.

Operative:

- A caudolateral (similar to surgery) portal is used for removing OCD cartilage flaps and lesion débridement. A cranial operative portal site is employed for transecting the bicipital tendon.

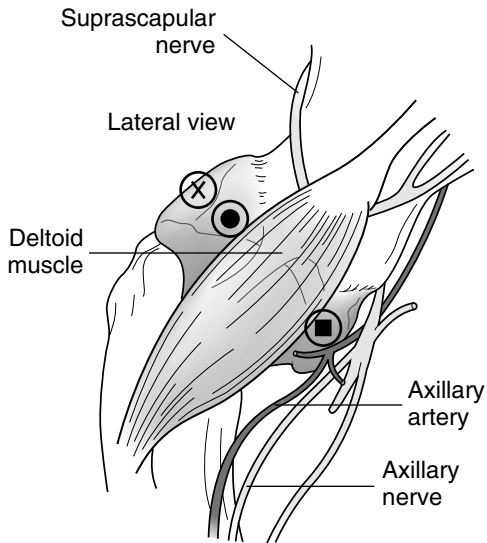


Figure 13-1 Arthroscopy portal sites on the lateral aspect of the shoulder joint for access to OCD lesions. Telescope portal (●), operative portal (■), and egress portal (x). For bicipital tendon surgery the OCD egress portal site is used and the operative portal can be used for an egress portal.

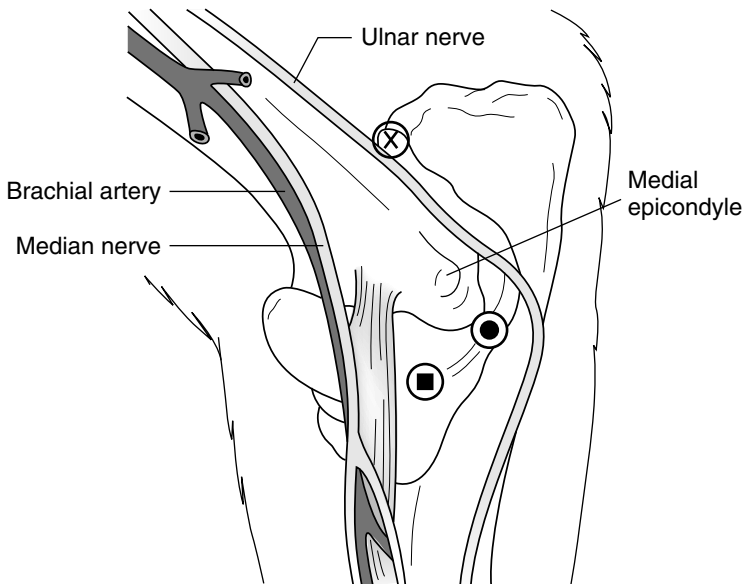


Figure 13-2 Arthroscopy portal sites on the medial aspect of the elbow for access to the medial coronoid process of the ulna. Telescope portal (●), operative portal (■), and egress portal (x).

B. Elbow joint portals: see Figure 13-2.

Telescope:

Medial: Located 1-1.5 cm directly distal and caudal to the tip of the medial humeral epicondyle.

Craniolateral: At the intersection of the cranial margin of the radial head and cranial aspect of the capitulum.

Caudal: The telescope can also be inserted into the olecranon fossa from medial, from lateral, or through the triceps tendon. This portal allows visualization of the anconeal process and olecranon fossa and provides access to the lateral coronoid process.

Operative:

- Craniomedial: Caudal to the medial collateral ligament and 1.0 to 1.5 cm cranial and slightly proximal to the cameral portal.
- Lateral: Access to the lateral coronoid process of the ulna and capitulum can be obtained by entering the joint on the lateral surface distal to the epicondyle.
- Craniolateral: An operative portal can also be established at the craniolateral camera portal site.

Egress:

- A caudal portal with the cannula positioned in the olecranon fossa is the standard egress portal site for the elbow joint, but if the caudal portals are being used for a procedure, any of the unused portal sites can be used for an egress cannula.

C. Radiocarpal joint portals: see Figure 13-3.

Portals for the radiocarpal joint are on the cranial or dorsal aspect of the joint either medial or lateral to the tendon of the common digital extensor tendon.

Common digital
extensor

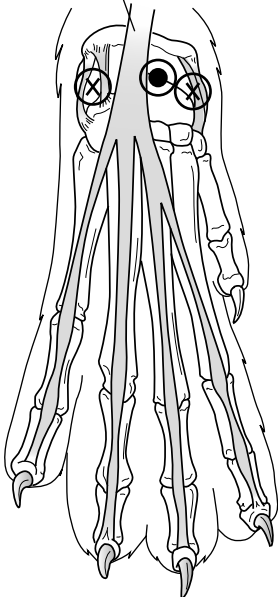


Figure 13-3 Arthroscopy portal sites on the dorsal aspect of the radiocarpal joint. Telescope portal (●), operative portal (■), and egress portal (x).

D. Hip joint portals: see Figure 13- 4.

All portals for the hip joint are on the dorsal aspect of the joint.

E. Stifle joint portals: see Figure 13- 5.

- Telescope: On the cranial aspect of the joint medial or lateral to the patellar tendon approximately halfway between the distal end of the patella and the tibial crest. Portals placed more distally at the level of the tibial plateau are preferred by some surgeons.
- Operative: Placed on the side of the patellar tendon not used for the telescope and at the same level as the telescope.
- Egress: Suprapatellar pouch.

F. Hock joint portals: see Figure 13- 6.

- Telescope: All four quadrants of the tibiotarsal joint can be entered for arthroscopy.
- Dorsal: Telescope and operative portals are interchangeable and are either medial or lateral to the long digital extensor tendon and the tendon of the cranial tibial muscle on the dorsal aspect of the joint.
- Plantar: Medial or lateral, at the junction of the plantar margin of the distal tibial articular surface and the plantar portion of the trochlear ridge of the talus.



Figure 13-4 Arthroscopy portal sites for the hip joint. Telescope portal (●), operative portal (■), and egress portal (x).

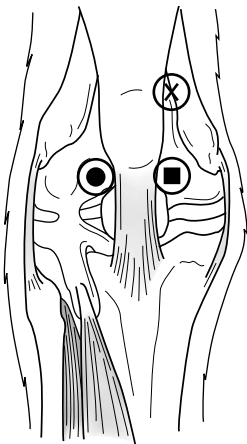


Figure 13-5 Arthroscopy portal sites on the cranial aspect of the stifle joint. Telescope portal (●), operative portal (■), and suprapatellar egress portal (x). The telescope and operative portals can be exchanged as needed.

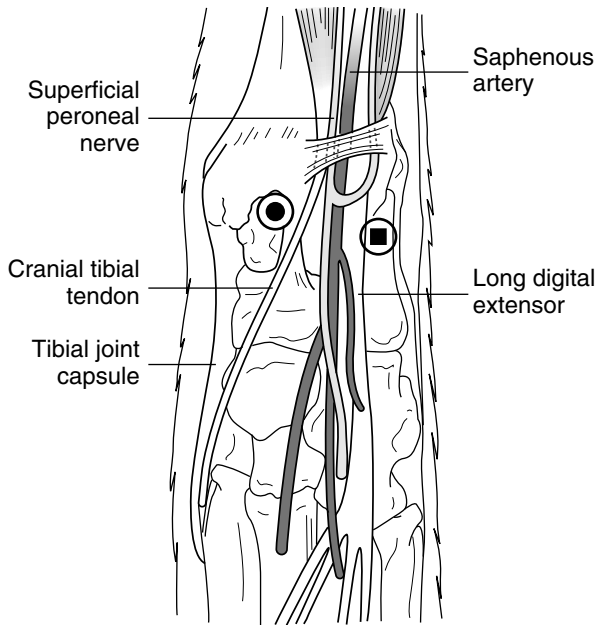


Figure 13-6 Arthroscopy portal sites for the tibiotarsal joint on the dorsal (a) aspect and the lateral aspect (b). Telescope portal (●), operative portal (■), and egress portal (x).

- Operative: Access to OCD lesions on the medial ridge of the talus can be achieved through a medial operative portal distal to the medial malleolus and immediately caudal to the collateral ligament.
- Egress: The tibiotarsal joint is small, and in many cases there is not enough room for all three portals. Egress is allowed to occur through the operative portal.

12. How is the patient positioned for arthroscopy on the different joints?

Most commonly, in a similar manner to what would be used for an open arthrotomy.

13. How long do typical arthroscopic procedures take compared with conventional surgery?

For the experienced arthroscopic surgeon, commonly performed procedures (OCD lesion or coronoid process fragment removal) take considerably less time than an open arthrotomy. Times are dramatically longer for the beginner. Speed is not the most important criterion or the most important advantage of arthroscopy over open arthrotomy.

14. How does postoperative recovery differ from that of open arthrotomy?

Recovery is much faster after arthroscopy than after an open arthrotomy. Most dogs recover to their preoperative status of lameness and pain within a few hours after arthroscopy.

15. What are the complications of arthroscopy?

Clinically significant complications are uncommon.

Potential complications include:

- Failure to enter the joint
- Articular cartilage damage

- Periarticular fluid accumulation
- Neurovascular injury (rare)
- Infection (rare)

16. What are the contraindications for arthroscopy?

There are no defined contraindications for arthroscopy in small animal practice.

17. How does one learn arthroscopy?

Courses are available that cover instrumentation, indications, and technique with hands-on wet laboratories to provide initial exposure and experience. Additional learning can be obtained on cadavers and by performing arthroscopy, initially as a diagnostic procedure, then as an operative procedure, on every joint that is going to have an open arthrotomy.

18. How difficult is arthroscopy to learn?

Arthroscopy is the most difficult of all the endoscopic techniques to master.

19. If arthroscopy is this difficult, is it worth learning?

Yes, because of its significance in small animal orthopedics.

20. Is the fragmented coronoid process syndrome a surgical or a medical disease?

Neither. It is an arthroscopic disease. Results after arthroscopic revision of the elbow joint for coronoid process fragmentation are superior to those with surgical or medical management.

CONTROVERSY

21. Which is the best arthroscope for small animal arthroscopy?

Commonly used telescopes include a long 2.7-mm arthroscope (multipurpose rigid telescope), a short 2.7-mm arthroscope, a 2.4-mm arthroscope, and a 1.9-mm arthroscope. Each has advantages, disadvantages, and applications. A practical answer to this question is based on practice type more than the attributes of individual telescopes. If the telescope is to be used exclusively for arthroscopy, the short 2.7-mm or the 2.4-mm arthroscope is the best choice. If the telescope is to be used for multiple applications (rhinoscopy and cystoscopy), the long 2.7-mm arthroscope is the best choice.

BIBLIOGRAPHY

1. McCarthy TC: Arthroscopy. In Freeman LJ, editor: *Veterinary endosurgery*, St Louis, 1999, Mosby, pp 237-250.
2. Taylor RA: Arthroscopy. In Tams TA, editor: *Small animal endoscopy*, St Louis, 1998, Mosby, pp 461-470.
3. van Bree HJ, Van Ryssen B: Diagnostic and surgical arthroscopy in osteochondrosis lesions. *Vet Clin N Am Sm Anim Pract* 28:161-189, 1998.

Section II

Soft Tissue Surgery

14. SKIN GRAFTS

Tannaz Amalsadvala, B.V.Sc., A.H., M.S.

Steven F. Swaim, D.V.M., M.S.

1. What is the difference between a skin graft and a skin flap?

- “A graft is a piece of detached skin, which is dead when you put it on and comes to life later. A flap is a partly attached piece of skin which is alive when you put it on and may die later.”²
- A **skin graft** is a piece of skin taken away from its blood supply and placed on a recipient wound, where it develops a new blood supply.
- A **skin flap** is a piece of skin that remains attached to a blood supply when it is placed over a recipient wound.

2. Where are skin grafts primarily used?

- To close wounds located in anatomical areas beyond the reach of flaps.
- To cover areas of the body where skin is sparse, taut and closely associated with vital structures such as blood vessels and nerves.
- To provide coverage where skin-relaxing and stretching techniques would prove insufficient for wound closure.
- To repair wounds over flexion surfaces, thereby preventing wound contraction from progressing to contracture.
- In summary – wounds on limbs, particularly distal limbs.

3. Considering paw wounds, why are skin grafts indicated?

- They provide closure where open wound healing and wound contraction could result in misalignment of the paw pads and weight bearing on skin not designed for that purpose.
- They provide durable coverage on an area subject to stress.

4. What skin stretching and relaxing technique can be used to close limb wounds so that a graft is not necessary (or reduce wound size so that only a small graft is needed)?

- An **adjustable horizontal mattress suture**. This is a continuous, monofilament, intradermal horizontal mattress suture. An adjustment apparatus on either end of the suture can modify the tension on this suture periodically.

5. What type of tissue must be present in a wound for a skin graft to heal?

- Healthy granulation tissue.
- Vascularized tissue that can produce granulation tissue.

6. What are the 3 primary reasons, grafts do not heal well?

- Movement of the graft on the wound.
- Hematoma or seroma formation beneath the graft.
- Infection beneath the graft.

7. What are the 3 types of skin grafts that help alleviate the reasons grafts do not heal well?

- Mesh grafts.
- Strip grafts.
- Pinch / Punch grafts.

8. How should a traumatic wound be treated in the early period of management to prepare it for grafting?

- Staged debridement and lavage with 0.05% chlorhexidine solution.
- Application of a topical water-soluble antibiotic/antibacterial (e.g. silver sulfadiazine or nitrofurazone ointment) compound.
- Daily bandage change with:
Gauze sponges as the primary layer to facilitate continued, mechanical debridement until the wound is free of necrotic tissue.
Polyurethane foam sponge or calcium alginate dressings to enhance granulation tissue formation.

9. How should the granulation tissue of a wound be treated the day before skin graft application?

- Gentle scraping of the surface with a # 10 surgical blade to help remove surface coagulum and resident bacterial flora.
- Application of 0.1% gentamicin sulfate ointment (**not cream**) on a sterile, open-mesh gauze sponge.
- Application of outer bandage layers.

10. On the day of surgery, what should be done to prepare the wound for grafting?

Nothing, except protection from contact with surgical preparation soaps and solutions used on the skin around the wound.

11. Where is the skin harvested for the graft?

Lower craniolateral thoracic area because the skin is thin and contains hair. The thinness of the skin is beneficial for quick revascularization and the hair provides a functional and cosmetic graft.

12. How should the donor site be prepared for surgery?

- It is important to clip hair **widely** on the donor site. Thus, as the donor site is closed, haired, unprepared skin is not pulled from under the drapes into the surgical field as wound edges are advanced and apposed.
- Routine scrub and antiseptic applications are used for skin preparation.

13. If a wound has granulation tissue and a rim of epithelium along the wound edge, what is the first thing to be done to prepare it for mesh grafting?

- A # 15 scalpel blade and thumb forceps are used to remove the rim of epithelium. The first incision is perpendicular to the wound surface at the junction of haired skin and epithelium (step 1 in Figure 14-1).
- The second incision is parallel to the wound surface under the epithelium (step 2 in Figure 14-1).

14. How is a pattern of the wound made and used to obtain the graft?

- A piece of sterile, surgical towel is cut to a size slightly larger than the wound and placed over the wound.

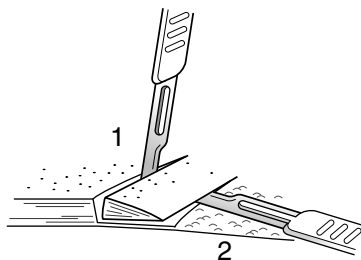


Figure 14-1 Removing epithelium from the wound edge prior to grafting.

- A blood imprint of the wound edge is made on the towel because the wound edge has a hemorrhagic surface (from epithelium removal).
- Using scissors, the towel is cut to the shape and size of the imprint to provide a template for the graft.

15. How is the towel pattern of the wound placed on the donor site?

- The pattern is placed on the donor site such that the direction of hair growth on the graft after it is placed on the wound is the same as the hair growth around the wound.

16. What happens if the towel pattern is accidentally turned over as it is transferred from the wound to the donor site?

After the graft is harvested, it fits on the wound only if it is placed epidermal (haired) side against the wound, obviously not a good situation.

17. To ensure accurate shape to the graft, what should be done?

- Trace around the pattern with a sterile, skin-marking pen.
- Alternatively, a sterile toothpick or a cotton-tipped applicator stick, broken to a splintered end, can be dipped in sterile methylene blue for tracing.
- The traced graft is then incised with a #15 scalpel blade.

18. How should the wound be managed while the graft is being harvested and prepared?

The wound should be covered with a sterile, saline-moistened sponge.

19. How is the dermal surface of the graft prepared for placement on the wound?

- Using hypodermic needles, the graft is fixed dermal-side up on a piece of autoclaved, corrugated cardboard.
- The graft is stretched in all directions as needles are placed. Thumb forceps and sharp-sharp scissors are used to remove **all** cutaneous trunci muscle and subcutaneous tissue from the dermis.
- The dermal surface should have a cobblestone appearance after this tissue is removed. The *cobblestones* are bulbs on hair follicles.

20. How is the graft maintained during preparation and until it is transplanted to the recipient site?

The harvested graft should be kept moist throughout by a sterile saline-soaked gauze sponge covering the exposed dermis.

21. What is a simple, inexpensive way to mesh a graft?

Mesh holes about 1 cm long can be cut with a # 11 scalpel blade in parallel, staggered rows 0.5 cm apart.

22. Describe the closure technique of the donor site.

- While one clinician is preparing a graft, another clinician can be closing the donor site.
- “Walking sutures” of 2-0 or 3-0 absorbable suture material (e.g. polydioxanone suture or polyglactin 910) are placed to advance the wound edged together.
- A simple continuous subcutaneous suture of 2-0 or 3-0, absorbable suture material (e.g. polydioxanone suture or polyglactin 910) is placed within the subcutaneous tissue to help obliterate dead space.
- Simple interrupted 2-0 or 3-0, non-absorbable sutures (e.g. polypropylene or nylon) or skin staples, are used for final skin apposition.

23. What are “walking” sutures?

Tension-distributing sutures placed in an interrupted pattern around a wound to advance wound edges together.

24. How are “walking” sutures placed and what is the appropriate suture material used?

- Skin around the wound is undermined, if necessary.
- At the fornix of the undermined area, the first suture bite is placed intradermal, within the skin surrounding the graft donor site defect. The needle is directed almost perpendicular to the wound edge.
- The skin in the area of the first suture bite is stretched toward the center of the wound without excess tension.
- The second suture bite is placed subcutaneously where the intradermal suture bite meets the donor site connective tissue.
- The suture is secured with a surgeon’s knot. As the knot is tied, that segment of the skin is “walked” closer to the center of the wound.
- “Walking” sutures are placed in two or three staggered rows, until both wound margins have been walked almost into apposition.
- Monofilament, absorbable suture material such as 2-0 or 3-0 polydioxanone may be used.

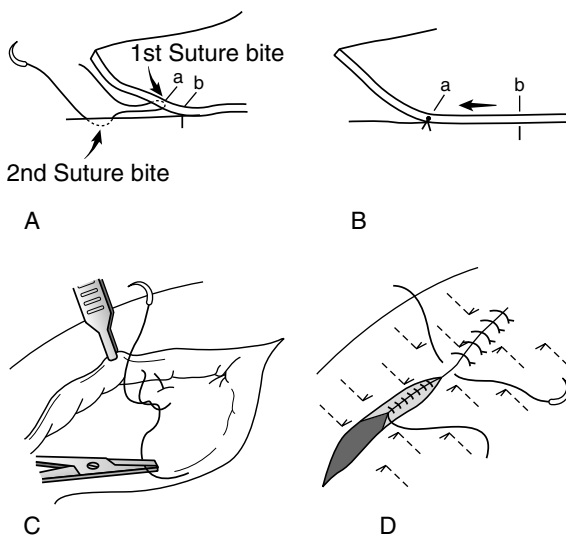


Figure 14-2 Walking sutures.

(A) Placing the first and second suture bites. Segment of skin to be stretched (a to b). (B) Tying a walking suture advances skin toward the center of the wound (a to b is increased). (C) Walking sutures placed in rows. (D) Placing a simple continuous subcuticular suture along the wound edge and simple interrupted skin apposition sutures. Broken lines are buried walking sutures. (A and B: From Swaim SF, Henderson RA: *Small animal wound management*, ed 2, Baltimore; 1997, Williams and Wilkins, p 154.) C and D: after Swaim SF. The repair of the skin: techniques of plastic and reconstructive surgery. In Bedford PGC, editor: *Atlas of canine surgical techniques*, Oxford; 1984, Blackwell Scientific, p 49.)

25. What are the three important properties of “walking” sutures?

- “Walking” sutures help eliminate dead space within the subcutaneous tissue.
- They help appose wound edges.
- They redistribute tension evenly and away from the wound edges.

26. After removing the graft from the cardboard and properly orienting it on the wound, what needs to be done immediately?

Placement of a simple interrupted suture to affix one point of the graft to the wound edge to avoid inadvertent loss of the graft (on the floor).

27. What should be done if a graft does fall on the floor?

- First, DO NOT step on the graft as you step back from the table to look for it.
- Second, remember that mom’s “three-second rule” for cookies DOES NOT apply to skin grafts. You cannot blow it off and continue.
- Lavage it thoroughly with 1:40 chlorhexidine solution, followed by sterile, physiologic saline and proceed with graft placement.
- Administer **systemic antibiotics** to the patient.

28. What are some ways to affix a graft to the wound edges?

Simple interrupted or simple continuous 2-0 or 3-0, monofilament nonabsorbable sutures (e.g. polypropylene or nylon) or skin staples.

29. After affixing the graft edges, what is the next important step?

Placement of tacking sutures follows graft edge fixation. These are placed *between* mesh holes, deep into the underlying tissue to help immobilize the graft on the wound surface.

30. Is it necessary to place tacking sutures between all mesh holes?

No; however, they should especially be placed in areas where there may be potential movement that would interfere with graft immobilization. They should also be placed in areas of wound concavity to pull the graft against the underlying wound surface.

31. What change in appearance of the graft is most obvious and why does it occur?

- The most obvious change is the alteration in graft color as healing progresses.
- Within the first 24-48 hours post-operatively, the graft appears almost white (anemic) due to total lack of blood supply.
- At approximately 48 to 72 hours post-operatively, the graft may appear cyanotic as a result of vasodilation, plasmatic imbibition and subsequent release of degraded hemic contents.
- Blood vessel inosculature with anastomosis of graft and wound bed vessels results in improved, yet sluggish blood supply, resulting in a congested (dark, dull red), edematous appearance of the graft.
- At approximately 72 to 96 hours post-operatively, ingrowth of new vessels into the graft is occurring, the congestion and edema are reduced (graft appears lighter red). As the vessels mature, blood flow regains its normal velocity and venous and lymphatic drainage are being re-established.
- By day 7-8 post-operatively, a reddish-pink hue is visible.
- Gradually, toward day 14 post-operatively, the graft assumes a healthy pink color of normal tissue perfusion.

32. What materials and medications should be used in bandaging the grafted area?

- **Primary layer** – semiocclusive, nonadherent bandage pad with a thin coat of 0.1% gentamicin sulfate ointment

- **Secondary layer** – soft absorbent bandage wrap
- **Tertiary layer – pre-torn strips** of 2-inch surgical, porous, adhesive tape.
- A metal Mason metasplint or a fiberglass splint is incorporated within the bandage, to provide adequate immobilization of the limb.

33. How often should bandages be changed?

- For dogs – daily for the first week, every other day for the second week and twice in the third week. Bandages are generally discontinued after 3 weeks. However, a bandage may be left in place for 1 more week if the dog shows signs of hyperesthesia of the graft because of re-innervation.
- For cats – bandage changes may be less frequent and for a shorter time because of more rapid healing.

34. When can the sutures be removed?

- Donor site – skin sutures may be removed by post-operative day 10.
- Graft site – peripheral and tacking sutures may be removed by post-operative day 14.

35. What are the advantages of a mesh graft?

- Increased extensibility - covering a larger area with a smaller graft.
- Increased flexibility - conforming intimately to the undulating surface of the wound bed.
- Adequate drainage through the mesh holes.
- Increased immobility – granulation tissue pegs grow through the mesh holes and help anchor the graft to the wound bed.
- Increased and more rapid revascularization – not only the dermal surface but also walls of mesh holes provide greater surface area for blood vessels to re-establish circulation.

36. What shape and location of wound lends itself to strip grafting?

A wound that is parallel to the long axis of the limb.

37. What type of wound bed is necessary for strip grafting?

A granulation tissue bed must be present so that grooves can be cut in it to place the grafts.

38. What are the dimensions for the grooves to accommodate strip grafts and the dimensions for the strip grafts?

Grooves for the grafts are parallel and approximately 2 mm deep and 3-5 mm apart. The grafts are measured 5 mm wide.

39. What is the most expedient way to remove subcutaneous tissue from a strip graft?

- Cut the long dimensions and one end of the grafts; leave the other end temporarily attached.
- Grasp the free end of each graft with thumb forceps and apply tension to stretch the graft because the remaining end is still attached to skin.
- Run scissors down the dermal side of the graft to remove subcutaneous tissue.

40. How are strip grafts sutured in place?

One simple interrupted 3-0 polypropylene or nylon suture is placed at each end of the graft and, where needed, along the edges of the graft to anchor it in the groove.

41. How do strip grafts heal in place?

- With the grafts setting in grooves, they revascularize from the bottom and edges of the grooves.

- Myofibroblasts, from the granulation tissue between grafts, attach to the graft edges and contract so grafts widen as they heal.
- Epithelium from the graft edges covers the granulation tissue between grafts.

42. What are the advantages and disadvantages of strip grafts?

- Advantages:
They require no special instruments
They heal quickly
- Disadvantages:
They may not be as cosmetic as mesh grafts or skin flaps.

43. What are the ways that pinch /punch grafts can be harvested?

- The point of a suture needle can be placed in the donor skin. Upward tension is placed on the needle to tent the skin. A # 15 scalpel blade is used to cut the tip off of the tent to provide a pinch graft (see Figure 14-3). Alternatively, a fine-toothed thumb forceps can be used to tent the skin.
- A dermal biopsy punch (4 to 6 mm diameter) can be used to cut a punch graft. By angling the biopsy punch parallel to the angle of the hair follicles in the skin, more intact hair follicles are obtained with each graft (see Figure 14-4).

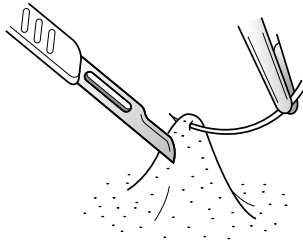


Figure 14-3 A suture needle tents the skin while a #15 scalpel blade cuts the tip off of the "tent."

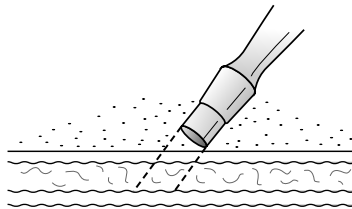


Figure 14-4 A dermal biopsy punch is angled parallel to the direction of hair follicles to cut a punch graft so it has the greatest number of viable hair follicles possible.

44. How is a recipient site prepared for a pinch/punch graft?

- A #15 scalpel blade can be inserted into the granulation tissue of the wound almost parallel to the wound surface to make pockets that are 2-4 mm deep and 5-7 mm apart.

After the pocket is made, a graft is placed in the pocket. A pocket and graft placement is done sequentially and immediately.

- A dermal biopsy punch 1 size smaller than the punch used to harvest the skin graft is used to cut a plug from the wound granulation tissue. After hemostasis is attained in the resulting hole with a cotton-tipped applicator stick, a pinch/punch graft is placed in the hole, being certain that the graft is below the level of the wound surface.

45. How is bandaging of pinch/punch grafts different from bandaging mesh grafts?

Bandages are not changed daily, but every third to fifth day. Because these grafts are not sutured in place, bandages are not changed as often to prevent disruption of the grafts.

46. What is a paw pad graft?

A paw pad graft is a piece of full-thickness pad skin, harvested from a healthy donor digital pad of the same animal and transplanted to a granulation tissue bed on an injured paw pad, generally a metacarpal or a metatarsal pad.

47. Why is haired skin not substituted for paw pad skin?

- Paw pad skin is specialized tissue with a thick, keratinized stratum corneum designed for weight bearing; whereas, haired skin has a thin, minimally keratinized stratum corneum that abrades easily.
- Haired skin, if transplanted on to paw pad, will not metaplast into paw pad tissue.

48. How are the pad grafts harvested?

- A 6-mm × 8-mm template/window is cut out on a small piece (5 cm × 5 cm) of x-ray film.
- Using a sterile, surgical skin marker, the template is traced in the center of intact, healthy digital pads (donor sites) of the same paw or another paw on the same animal.
- Digital pads are incised using a #11 scalpel blade and harvested using iris scissors and thumb forceps.
- All subcutaneous tissue is removed with the help of iris scissors.

49. How is the recipient site prepared for grafting?

- The recipient site / wound is managed as an open wound until a good bed of granulation tissue has formed.
- With a sterile surgical skin marker, the same template (described in Question 48) is traced at four to five, equidistant locations along the periphery of the granulation tissue bed.
- Marked segments of granulation tissue are incised with a #11 scalpel blade and removed with iris scissors and thumb forceps, creating 2 mm deep depressions within the granulation tissue.

50. How are the grafts maintained after transplantation?

- Each graft is placed in a single, granulation tissue depression.
- Four, simple interrupted sutures are placed, one at each corner of the graft, to immobilize the graft and maintain contact with the granulation tissue bed.
- 4-0 or 5-0, non-absorbable, monofilament suture material such as nylon or polypropylene is used.

51. How are the donor sites managed after harvesting the grafts?

- Donor sites are generally managed as open wounds.
- If there is sufficient surrounding pad tissue, the sites may be closed using 3-0, monofilament suture material (e.g. polypropylene or nylon) in a far-near-near-far pattern.

52. Why is the far-near-near-far suture pattern utilized?

This suture pattern distributes tension away from the suture line, simultaneously maintaining apposition of the wound margins.

53. How does immobilizing the limb for a paw pad graft differ from that for a mesh graft?

There must be relief of pressure off of the paw pads as they heal. Therefore, a “clam shell” bandage / splint is used as a localized crutch and weight is transferred from the paw pads to the distal ends of the splints.

54. What is a “clam shell” bandage?

- In addition to the routine, three-layer bandage described above, two metal, Mason metasplints are placed along the dorsal and palmar/plantar aspects of the limb, with the distal ends of the splints extending beyond the distal ends of the digits.
- The splints are taped in place using **pre-torn** strips of 2-inch, porous adhesive tape.

55. When are the sutures removed?

Graft and donor site sutures (if any) are removed on day 14, post-operatively.

56. How does paw pad graft healing differ from mesh graft healing?

With pad graft healing, the thick, hard stratum corneum is removed very easily post suture removal, exposing vital tissue that will regenerate new, keratinized stratum corneum. This tissue will extend from the graft to cover the intervening area between grafts as the wound contracts and coalesces the grafts together.

57. When are the splints and bandage removed?

By 21 days post-operatively, the splints are removed; however, a progressively lighter bandage is continued for another week.

58. How would the issue of patient comfort be addressed, once the light bandage is removed?

To make the transition from light bandage to no bandage smoother for the animal, a “bootie” may be used until such time as the animal is comfortable bearing normal weight directly on the grafted paw pads. This may take anywhere from 2 to 4 weeks.

BIBLIOGRAPHY

1. Fossum TW: *Small animal surgery*, ed 2, St Louis, Mosby, 2002, pp 135-228.
2. Gillies H, Millard DR: *The principles and art of plastic surgery*, Boston, 1957, Little Brown, p 113.
3. Pavletic MM: *Atlas of small animal reconstructive surgery*, ed 2, Philadelphia, 1999, W.B. Saunders, pp 275-296.
4. Scardino MS, Swaim SF, Henderson RA, Wilson ER: Enhancing wound closure on the limbs. *Comp Cont Educ Pract Vet* 18:919-933, 1996.
5. Swaim SF: Skin grafts. In Slatter DH editor: *Textbook of small animal surgery*, ed 3, Philadelphia, 2003, W.B. Saunders.
6. Swaim SF, Henderson RA: *Small animal wound management*, ed 2, Baltimore, 1997, Williams & Wilkins, pp 295-370.

15. SKIN FLAPS

J. David Fowler, D.V.M., M.V.Sc., Dip. A.C.V.S.

1. What is a skin flap?

The elevation of a skin region with a vascular attachment at the donor site.

2. How are skin flaps classified?

By their vascular supply:

- Axial pattern skin flaps incorporate a direct cutaneous artery and vein in the flap design.
- Subdermal plexus flaps are harvested without consideration of their inherent vascular supply. Blood reaches the flap via the subdermal vascular plexus, which is maintained at the cutaneous attachment. Also called random pattern or local flaps.

3. Is there a difference between axial flaps and subdermal plexus flaps in terms of size or reliability?

Yes. Axial flaps have a consistent and reliable vascular supply, whereas subdermal plexus flaps have an inconsistent vascular supply. As a result, extensive areas of skin can be elevated in an axial flap design.

4. Why would one use a subdermal plexus flap, if axial flaps are more consistent and reliable?

Subdermal plexus flaps are useful primarily for the local redistribution of tension around a wound. They are particularly helpful when reconstructing wounds located adjacent to critical structures, such as the eyelid, prepuce, or anus.

5. How are subdermal plexus flaps classified?

According to the type of movement used to transfer the flap from donor to recipient site:

- Advancement flaps are advanced in a linear direction parallel to the length of the flap.
- Rotation flaps are elevated using an arcuate incision extending away from the wound.
- Transposition flaps are elevated approximately 90° from the orientation of the wound.

6. What factors determine the choice of subdermal plexus flap design?

- Location, shape, and size of the wound
- Elasticity of surrounding skin

7. Is there a reliable method to determine the size of subdermal plexus flap that can be harvested relative to the size and location of the attached cutaneous border?

No.

8. What size subdermal plexus flap is generally considered safe?

Length-to-width ratios of less than 2:1 are quite safe. Longer and narrower flaps are at increased risk of partial flap necrosis.

9. At what tissue depth should subdermal plexus flaps be elevated?

To preserve the vascular supply to the flap, dissection should be carried out in deep subcutaneous tissue. Larger flaps located in areas where superficial cutaneous musculature exists should be dissected deep to the cutaneous muscle layer.

10. Should sutures be used to obliterate dead space underlying the flap?

No. Sutures placed into the deep surface of the flap compromise blood supply and increase the risk of partial flap necrosis. A drain should be used, if necessary.

11. What is a pouch flap?

A two-stage technique used for transfer of a single-pedicle or bipedicle flap from the body wall to a distal extremity.

12. Describe the pouch flap procedure.

In the first stage, a flap is elevated from the thoracic or abdominal wall. The distal extremity wound is placed beneath the flap, and the flap margins are sutured to wound margins as completely as possible. The limb is then bandaged such that it is stabilized onto the body wall for 10-14 days. During this period, vascular ingrowth occurs from the recipient wound bed into the overlying flap. During the second stage, the flap pedicle is transected, and the remaining margins between the wound and the flap are sutured. The donor site is débrided and closed.

13. When should pouch flaps be used?

Perhaps never, because a pouch flap is nothing more than a delayed skin graft. Skin grafts can be used with equal success and without the disadvantages of a staged surgical procedure and extended periods of immobilization in an unnatural and uncomfortable position.

14. When should axial pattern flaps be used?

For reconstruction of large defects located on the face or on the proximal to midextremities.

15. How many axial pattern flaps exist in the dog and the cat?

As many as there are direct cutaneous arteries and veins.

16. How is an axial pattern flap selected for clinical use?

The vascular territories (or angiosomes) that are supplied by direct cutaneous vessels vary considerably in size. Only the largest of the axial pattern flaps are used clinically. This reduces the number of clinically useful flaps to four or five. The flap that is chosen is the one that will reach the recipient wound after elevation.

17. How are axial pattern flaps defined?

According to the direct cutaneous vessels that support the flap.

18. What are the most useful axial pattern flaps?

- Superficial cervical (omocervical)
- Thoracodorsal
- Caudal superficial epigastric

19. How can the vascular pedicle be identified with certainty before dissection?

The general location of the vascular pedicle can be determined using anatomic landmarks. Precise localization can be achieved by locating the arterial signal using a Doppler flow probe.

20. What preoperative planning is necessary to ensure adequate flap dimensions?

The location of the vascular pedicle must be determined precisely because this forms the point of fixation for the flap. The distance from the vascular pedicle to the most distant point of the wound should be slightly less than the distance from the vascular pedicle to the most distant point of the flap.

21. Can inadequate length be compensated by excess width?

Yes, if the flap is not quite long enough to reach the most distant aspect of the wound comfortably. In this situation, the excess width of the flap can be translated into additional length without creating undue tension.

22. At what depth should axial pattern skin flaps be elevated?

Dissection should be performed to include all underlying subcutaneous tissue and superficial cutaneous musculature. This dissection ensures preservation of the flap's microvasculature.

23. Does a cutaneous attachment need to be maintained?

No. It is easier to transpose axial flaps into position if they are dissected as island flaps. The only attachment that should be preserved at the donor site is that of the vascular pedicle.

24. Can the flap be rotated without obstructing the vascular pedicle?

Yes. Flap rotation of 180° is well tolerated, as long as there is no tension placed on the vascular pedicle.

25. What should be done if intact skin is interposed between the donor and the recipient site?

An access incision should be made extending from the vascular pedicle to the recipient site. Skin edges can be undermined and the axial pattern flap placed into the resulting defect. The formation of tube flaps extending over intact skin between the donor and recipient sites is not recommended.

26. What is a reverse saphenous conduit flap?

A flap based on the cranial and caudal branches of the medial saphenous artery and vein. The saphenous vessels are ligated and transected as they arise from the femoral artery. Flap elevation is extended distally, raising the skin from the medial aspect of the crus with the branches of the saphenous vessels maintained with the elevated skin flap. The distal extension of the medial saphenous vessels is maintained, as is a distal cutaneous attachment. Vascular perfusion of this flap is provided by retrograde flow through the branches of the saphenous artery and vein, with arterial flow extending from distal to proximal and venous return flowing from proximal to distal. Anastomotic connections between the saphenous vessels and other arterial and venous systems in the foot are necessary to ensure flap perfusion.

27. What are the applications of a reverse saphenous conduit flap?

Reconstruction of wounds located on the tarsus and metatarsus.

28. What is a skin fold advancement flap?

Skin fold advancement flaps are large subdermal plexus flaps raised from either the axillary or inguinal skin folds.

29. How are skin fold flaps dissected?

Skin folds have lateral and medial attachments to the body wall and to the extremity. Skin fold flaps are elevated by incising three of these four attachments. The flap is nourished via the subdermal plexus at the remaining flap attachment.

30. What areas can be reconstructed using skin fold flaps?

Large wounds involving the proximal extremities or the body wall adjacent to skin folds can be reconstructed. Skin fold flaps can also be used to facilitate skin advancement into wounds distant to the flap.

BIBLIOGRAPHY

1. Fowler D, Williams JM: *Manual of canine and feline wound management and reconstruction*, Cheltenham, 1999, British Small Animal Veterinary Association.
2. Pavletic MM: *Atlas of small animal reconstructive surgery*, ed 2, Philadelphia, 1999, W.B. Saunders, pp 237-273.
3. Hunt GB, Tisdall PLC, Liptak JM, Beck JA, Swinney GR, Malik R: Skin-fold advancement flaps for closing large proximal limb and trunk defects in dogs and cats. *Vet Surg* 30:440-448, 2001.

16. MANAGEMENT OF BURN WOUNDS

J. David Fowler, D.V.M., M.V.Sc., Dip. A.C.V.S.

1. What are some common causes of burn wounds?

- Extreme temperature (thermal burns)
- Chemicals (caustic)
- Electricity
- Irradiation

2. How are burn wounds classified in small animals?

According to cause, depth of injury, or surface area involved. Burns are further classified as either partial-thickness or full-thickness injuries.

3. What is the rule of nine?

A rapid method to estimate the percentage of affected surface area:

- Each forelimb represents 9% of the total body surface area.
- The dorsal and ventral surfaces of each hindlimb represent 9%.
- The head and neck represent 9%.
- The dorsal and ventral surfaces of the trunk each represent 18%.

4. Is there a critical temperature at which thermal injury occurs?

No. Tissue injury depends on temperature and time of exposure. Thermal injury can occur at temperatures as low as 44°C (111°F) with prolonged exposure.

5. What patient factors predispose an anesthetized animal to thermal injury?

The ability of the animal to dissipate heat from an area of local application can affect the extent of injury. Dehydrated animals or animals with poor peripheral perfusion are at increased risk when exposed to relatively low-temperature heating devices (42°C) for prolonged periods of time.

6. List actions that can be taken to minimize the risk of iatrogenic thermal injury in anesthetized patients.

- Do not use electrical heating sources.
- Use circulating warming devices—either air or water.
- Avoid prolonged application of heat over pressure points.
- Maintain the patient's hydration, blood pressure, and peripheral perfusion.

7. How are burn wounds recognized?

Not easily in small animals because of an absence of blistering and a covering hair coat. Within the first few hours after injury, thermal wounds are characterized by erythema, transu-

dation of fluid, and easily epilated hair follicles. A full-thickness burn has three concentric zones of injury:

1. Central coagulative necrosis
2. Middle vascular stasis
3. Outer hyperemia

The ultimate depth and extent of tissue injury may not be readily apparent for 24-72 hours, at which time obvious margins of demarcation between healthy and nonviable tissue usually develop.

8. What causes fluid shifts after burn injury?

Thermal damage causes direct vascular injury, resulting in a breakdown of the semipermeable vascular wall. Large-molecular-weight compounds escape into surrounding tissues, and oncotic pressure becomes ineffective in maintaining intravascular volume. Massive loss of plasma albumin accompanies moderate-to-severe burns.

9. How are red blood cells damaged during burn wounds?

In severe injuries, many red blood cells are directly destroyed by heat. Red blood cell membranes can be damaged such that cells are removed prematurely from the circulating pool in the first 5-7 days. Red blood cell loss can be significant after thermal injury, necessitating whole-blood transfusion.

10. Which electrolytes must be monitored during the treatment of severe burn wounds?

Sodium and potassium.

11. How is sodium affected?

- Sodium loss directly accompanies intravascular fluid loss after injury.
- Sodium has a high affinity for denatured collagen in burn wounds.
- The sodium pump in damaged cells becomes inefficient.

12. How is potassium affected?

- Potassium is released from damaged red blood cells and other tissue cells immediately after injury and may cause a transient hyperkalemia.
- In the presence of adequate renal function, urinary potassium excretion increases, resulting in the potential development of hypokalemia.
- Intravenous fluid therapy can further aggravate hypokalemia.

13. Are there other systemic effects of burn wounds?

Yes. Immune competence is adversely affected by severe thermal injury and can predispose the patient to burn wound infection and septicemia. Nutritional demands increase in direct proportion to the severity of injury.

14. Discuss the immediate treatment of dogs and cats with severe burn wounds.

Fluid support using a balanced electrolyte solution is critical. Acute reduction of intravascular fluid volume must be offset to maintain cardiac output and peripheral tissue perfusion. Colloid and plasma replacement therapy is generally not indicated for the first 24 hours after injury because continued escape of large-molecular-weight compounds through damaged vessel walls can exacerbate ongoing fluid shifts. Analgesia (opioids) must also be provided. Non-steroidal antiinflammatory drugs may have a beneficial action in reducing the extent of ongoing tissue injury, but adequate renal function should be clearly established before their administration. Topical cooling is also effective in reducing pain associated with burn wounds.

15. Should systemic antibiotic therapy be initiated?

Probably not. Although burn wounds are susceptible to the development of infection, the prophylactic administration of antibiotics does not appear to decrease infection rates. Antibiotic therapy should be reserved for the management of established wound infection or septicemia, to avoid the risk of resistant bacterial infection.

16. How aggressively should nutritional support be provided?

Burn patients should be fed at least 1.5 times their resting energy requirement. Many animals do not eat, especially if oropharyngeal edema is present. Esophagostomy or gastrostomy tube placement is indicated in these patients.

17. Can respiratory tract injury occur subsequent to thermal injury?

Yes. Direct thermal injury is uncommon and is generally limited to the nasal cavity, pharynx, and larynx because of efficient heat exchange in these tissues.

18. What is the mechanism of injury to lower airways and lung?

Inhalation injury occurs secondary to toxic agents in smoke. The severity of inhalation injury depends upon the extent and duration of exposure as well as the source of the smoke. Wood fires are particularly damaging because of their elevated levels of carbon monoxide and aldehyde gases such as acrolein.

19. Is the severity of inhalation injury apparent at initial presentation?

No.

20. Over what time period do respiratory complications progress?

The first 24-36 hours are most crucial in predicting the severity of inhalation injury. Animals that do not develop severe respiratory complications within the first 24 hours generally make an uncomplicated recovery. Progressive respiratory compromise over the first 24 hours indicates a relatively poor prognosis for uncomplicated recovery.

21. How should inhalation injury be managed?

Delivery of supplemental oxygen is beneficial in improving oxygen delivery to tissues and in reducing carbon monoxide levels. Tracheostomy may be required if pharyngeal or laryngeal edema causes obstruction to air flow. Adequate intravenous fluid support reduces the risk of pulmonary edema and pneumonia.

22. When is débridement indicated for treatment of burn wounds?

Full-thickness injuries should be aggressively débrided as soon as areas of nonviable tissue are established. Maintaining the eschar over a burn wound is contraindicated and is associated with increased risk of infection and wound complications. Débridement can be conservative (hydrotherapy, wet dressings) or aggressive via surgery.

23. What bandaging techniques are indicated for the management of open burn wounds?

This depends on the size of the wound and complicating systemic factors.

- Smaller burn wounds in systemically healthy patients can be managed using a traditional wet-to-dry contact dressing to assist in wound débridement.
- Larger wounds in debilitated patients should receive a nonadherent contact dressing that provides a moist wound environment.
- Biologic dressings, such as freeze-dried porcine xenografts, can be considered for severe wounds to help reduce ongoing fluid losses.
- A topical nonirritating antimicrobial (water-miscible) agent, such as silver sulfadiazine, is useful.

24. How frequently should the wound be evaluated?

In most cases, daily assessment is required for the first several days because progressive tissue injury can occur during this period. Débridement is repeated to remove all nonviable tissue.

25. When should the wound be reconstructed?

In general, full-thickness burn wounds should be reconstructed as soon as

- There is no ongoing tissue necrosis.
- All nonviable tissue has been débrided from the wound.
- There is no complicating wound sepsis.
- In many cases this may be as early as 2-3 days after injury.

26. How should the wound be reconstructed?

Location, size, availability of regional tissues, and inherent vascularity of tissues in the wound bed should be considered in selecting an optimal method for reconstruction. Options include the following:

- Mesh grafts
- Axial pattern flaps
- Skin advancement

BIBLIOGRAPHY

1. Drobatz KJ, Walker LM, Hendricks JC: Smoke exposure in dogs and cats. *J Am Vet Med Assoc* 215:1306-1316, 1999.
2. Pavletic M: Burns. In Pavletic M, editor: *Atlas of small animal reconstructive surgery*, ed 2, Philadelphia, 1999, W.B. Saunders, pp 70-84.
3. Williams JM: Special considerations in wound management. In Fowler D, Williams JM, editors: *Manual of canine and feline wound management and reconstruction*, Cheltenham, 1999, British Small Animal Veterinary Association. pp 123-136.

17. PHARYNGEAL DISEASES

John J. Haburjak, D.V.M., Dipl. A.C.V.S.

1. Describe the three portions of the pharynx.

The pharynx is a passage common to the respiratory and digestive systems. The rostral respiratory portion (nasopharynx) extends from the choana of the nasal cavity caudally, above the soft palate, to the intrapharyngeal opening into the pharynx. The primarily digestive portion of the pharynx (oropharynx) is the area bounded dorsally by the soft palate, ventrally by the root of the tongue, and laterally by the tonsillar fossa. The common portion of the pharynx (laryngopharynx) is that portion of the pharynx which lies dorsal to the larynx.

2. What is the functional role of the laryngopharynx?

Deglutition (the act of swallowing).

3. What is the Eustachian tube and what is its function?

The Eustachian tube (named after Italian anatomist, Bartolomeo Eustachio, 1520-1574) or auditory tube (tuba auditiva) is a short canal that extends from the middle ear cavity to the nasopharynx. This tube functions to equalize atmospheric pressure on both sides of the tympanic membrane.

4. How are the nasopharyngeal meatus and nasopharynx related?

The nasopharyngeal meatus (meatus nasopharyngeus) is the caudal continuation of the ventral nasal meatus (meatus nasalis ventralis). It is considered part of the nasal cavity and separated from the nasopharynx by two caudal oval openings called choanae.

5. What are palatine tonsils and where are they located?

Tonsilla palatina are long, thin, paired lymph nodes located in each of the lateral walls of the oropharynx just caudal to the palatoglossal arch.

6. What are common pharyngeal diseases?

- Cricopharyngeal achalasia
- Cleft palate (see Chapter 103)
- Oropharyngeal polyps
- Tonsillitis
- Trauma

7. What is the most common presenting sign with pharyngeal disease?

Dysphagia.

8. Define dysphagia.

Difficulty with swallowing that may either be functional (motor disturbance) or mechanical (local anatomic lesion).

9. List other signs of pharyngeal disease.

- Anorexia or polyphagia
- Apparent pain on prehension
- Gagging
- Retching
- Coughing/dyspnea (lower or upper airway signs)
- Nasal discharge (exudative, hemorrhage)

10. Name the three phases of swallowing.

- Oropharyngeal
- Esophageal
- Gastroesophageal

11. Describe each of the three stages of the oropharyngeal phase of swallowing and list the motor and sensory innervation necessary for each stage.

STAGE	DESCRIPTION	CRANIAL NERVES
Oral stage	Food prehension, transportation caudally to the base of the tongue and accumulation into a bolus	V (trigeminal) VII (facial) XII (hypoglossal)
Pharyngeal stage	The prepared bolus is propelled, via tongue and pharyngeal constrictors across the pharynx. The epiglottis covers the glottis and the tongue covers the naso- and oropharynx	V (trigeminal) VII (facial) XII (hypoglossal) IX (glossopharyngeal) X (vagus)
Pharyngoesophageal stage	Cricopharyngeal muscle relaxes and the upper esophageal sphincter opens	IX (glossopharyngeal) X (vagus)

12. What is the most common stage of the oropharyngeal phase of swallowing implicated in swallowing disorders?

Pharyngoesophageal stage.

13. What is cricopharyngeal achalasia?

This is an acquired or congenital condition in which there is a failure to open (achalasia) or a failure to coordinate opening (asynchrony) of the pharynx in response to bolus presentation and pharyngeal constriction.

14. How is cricopharyngeal achalasia diagnosed?

Swallowing is an active process; therefore, fluoroscopic examination of a barium swallow is essential in this diagnosis.

15. What are typical findings of a fluoroscopic barium swallow from a patient with cricopharyngeal achalasia?

Good pharyngeal contractions force passage of a small stream of contrast through a closed, distorted cricopharyngeal area or into the caudal pharyngeal wall.

16. Why is it important to distinguish between cricopharyngeal achalasia and other forms of dysphagia?

Because treatment for cricopharyngeal achalasia may severely exacerbate other causes of dysphagia.

17. What is the treatment for cricopharyngeal achalasia and what is the prognosis?

Cricopharyngeal myotomy (resection of the dorsal part of the cricopharyngeus muscle) results in rapid and complete resolution of dysphagia from cricopharyngeal achalasia. The prognosis is excellent in congenital forms of this condition; however, in acquired forms the result may depend on other manifestations of polyneuropathic or polymyopathic diseases. If present, aspiration pneumonia must be treated to ensure surgical success.

18. What are feline otopharyngeal polyps?

These are benign, pendunculated, inflammatory growths of fibrous connective tissue with uncertain origin. However, current thought suggests the origin as the tympanic cavity or Eustachian tube.

19. List common clinical signs associated with feline otopharyngeal polyps.

Signs associated with this condition are referable to the area of polyp formation (ear versus pharynx). The signs are the result of obstruction and secondary bacterial infection or mechanical obstruction. The history may include otorrhea, stertorous respiration, nasal discharge, sneezing, dyspnea, dysphagia, Horner's syndrome, ataxia, head tilt, and nystagmus.

20. Name two treatment options for feline otopharyngeal polyps.

- Traction-avulsion
- Surgical extirpation (bullae osteotomy)

21. What is the success rate of the traction-avulsion technique for feline otopharyngeal polyps?

In a recent report, cats with nasopharyngeal polyps were nearly four times as likely to be cured with traction-avulsion than cats with aural polyps. In this report, long-term follow-up information revealed 59% (13/22) cats managed with traction-avulsion had no recurrence.

22. What is the success rate of surgical bullae osteotomy for feline otopharyngeal polyps?

All 29 cats followed long-term in one report demonstrated complete resolution of polyps.

23. What is the most common complication associated with surgical extirpation of feline otopharyngeal polyps via bullae osteotomy?

Horner's syndrome. In one report, 81% of patients had this complication. Most patients had complete resolution within 4 weeks of surgery.

24. What should be told to the owner of a cat presenting with feline otopharyngeal polyps and signs referable to inner ear disease (head tilt, nystagmus)?

Improvement, but not resolution of signs should be expected after surgery.

25. In dogs, what are the causes of tonsillitis?

Primary disease of the tonsil is rare; primary bacterial infection has been described in young, small-breed dogs and is usually bilateral, causing anorexia, fever, retching, and lethargy. Secondary tonsillitis is more common and typically secondary to upper or lower respiratory tract infections, periodontitis, gastric disorders that cause vomiting, and conditions causing regurgitation.

26. Is tonsillitis a surgical disease?

Typically not. Unless associated with neoplasia, treatment for tonsillitis should be directed toward the primary condition.

27. Oropharyngeal penetrating injuries in dogs have two presentations. Describe them.

- Acute—dysphagia, hypersalivation, oral pain, pyrexia, local cellulitis
- Chronic—discharging sinus of head, neck, or cranial thorax, diffuse swelling

28. Describe the common signalment of dogs with oropharyngeal penetrating injuries.

Medium- to large-breed dogs are implicated most commonly with oropharyngeal penetrating injuries. It is hypothesized that this is due to the speed and trajectory of their bodies and heads during retrieving exercises.

29. What is the most serious complication of oropharyngeal penetrating injuries in dogs?

Death from unrecognized esophageal laceration and mediastinal disease in the acute patient.

30. What is the most common complication of oropharyngeal penetrating injuries in dogs?

Chronic, unresolving discharging sinus is the most common complication. In a recent report, only 62% of patients that presented with chronic signs of oropharyngeal penetrating injuries had complete resolution of signs (compared to all dogs that presented acutely).

31. Describe the surgical management of a dog presenting with an acute oropharyngeal penetrating injury.

Dogs should be explored aggressively at initial presentation. The prognosis is better at this time, and the most serious complication, esophageal perforation, may be identified and ameliorated. These patients are usually best explored via an oral approach. Esophageal endoscopy may be helpful, as well as thoracic radiographs. Retrieval of a foreign body and débridement of compromised tissues should be the goal. Most acute injuries will be able to drain orally.

32. Describe the surgical management of a dog presenting with a chronic oropharyngeal penetrating injury.

Careful and complete surgical débridement of all sinus tracts is essential in obtaining a successful result. The use of an esophageal bougie at the time of débridement will be helpful in identifying critical anatomic landmarks. Tissues should be submitted for culture and sensitivity studies as well as histopathology. Ventral drainage should be established. The retrieval of a foreign body is not necessarily a determinant of success.

BIBLIOGRAPHY

1. Allen HS, Broussard J, Noon L: Nasopharyngeal diseases in cats: a retrospective study of 53 cases (1991-1998). *J Am Anim Hosp Assoc* 35:457-461, 1999.
2. Anderson DM, Robinson RK, White RAS: Management of inflammatory polyps in 37 cats. *Vet Rec* 147:684-687, 2000.
3. Griffiths LG, Tiruneh R, Sullivan M, Reid SWJ: Oropharyngeal penetrating injuries in 50 dogs: a retrospective study. *Vet Surg* 29:383-388, 2000.
4. Ladlow J, Hardie RJ: Cricopharyngeal achalasia in dogs. *Compend Cont Educ Pract Vet* 22:750-755, 2000.
5. Niles JD, William JM, Sullivan M, Crowsley FE: Resolution of dysphagia following cricopharyngeal myectomy in six young dogs. *J Sm Anim Pract* 42:32-35, 2001.

18. EAR CANAL RESECTION, ABLATION, AND BULLA OSTEOTOMY

Elizabeth J. Laing, D.V.M., D.V.Sc., Dip. A.C.V.S.

1. Lateral ear canal resection, vertical canal resection, and total ear canal ablation are all treatments for what common condition?

Otitis externa. Each procedure removes a progressively greater amount of tissue.

2. What are other indications for these surgical treatments?

They provide access to the deeper regions of the ear canal and tympanic bulla for removal of tumors, polyps, and foreign bodies.

3. When might a simple ear infection benefit from lateral ear canal resection?

When it has not responded to or has recurred after appropriate medical management. The goal of lateral resection is to provide drainage and ventilation to the horizontal ear canal, improving the efficacy of future medical treatment.

4. When should lateral resection not be performed in favor of a more radical procedure?

With chronic and diffuse hyperplastic otitis externa. Also, because most dogs require some degree of ear care after surgery, it is not the surgery of choice for aggressive dogs. For both of these reasons, it rarely is the best choice for cocker spaniels.

5. What is the overall success rate for lateral ear canal resection?

$\frac{1}{3}$ of patients are cured.

$\frac{1}{3}$ are better but require regular ear cleaning and medication.

$\frac{1}{3}$ continue to have recurrent and progressive ear disease.

6. What is the difference between a Zepp and Lacroix procedure?

These two terms are often used synonymously, albeit incorrectly, to describe the lateral ear canal resection. Although both procedures involve removal of the lateral wall of the vertical ear canal, only in the Zepp is that tissue used to form a ventral drain board.

7. What are the indications for a vertical ear canal resection?

- To remove tumors confined to the vertical ear canal
- To restore patency in cases of canal stenosis or trauma to the ear cartilages

- In rare instances, to treat hyperplastic lesions confined to the vertical canal. Although this technique will preserve hearing, these lesions frequently progress (despite treatment) to involve the horizontal canal.

8. What is the most common complication of lateral and vertical ear canal resections?

Impaired wound healing, with wound dehiscence and/or secondary stenosis of the canal opening.

9. How can this be avoided?

Wound dehiscence and stenosis of the canal opening can be minimized (but not entirely avoided) by meticulous tissue handling, accurate apposition of epithelial margins, and appropriate antibiotic therapy.

10. What are the most common ear canal tumors?

Benign tumors

- Inflammatory polyps
- Papillomas
- Sebaceous and ceruminous gland adenomas
- Basal cell tumors
- Cholesteatoma

Malignant tumors

- Ceruminous gland adenocarcinoma
- Squamous cell carcinoma
- Carcinoma of undetermined origin

11. Do malignant tumors look different from benign or inflammatory masses?

Only under a microscope.

12. From the surgeon's viewpoint, what are some of the characteristics of end-stage otitis?

- Severe calcification or rupture of the ear cartilages
- Occlusion of the ear canal by hyperplastic tissue
- Antibiotic-resistant bacterial infections of the external or middle ear
- Noncompliant patients and owners

13. What is the treatment of choice for end-stage otitis externa?

Total ear canal ablation with lateral bulla osteotomy.

14. Can dogs still hear after total ear canal ablation–lateral bulla osteotomy?

Maybe. Most studies show hearing loss after surgery, with any remaining auditory function resulting from bone conduction rather than air conduction. Because most dogs with chronic otitis already have diminished hearing, however, owners frequently do not notice any deterioration postoperatively.

15. How is such a radical procedure justified to the client?

Tell owners their pet will have less pain and odor.

16. What is the purpose of a lateral bulla osteotomy during total ear canal ablation?

To remove debris and epithelial remnants, decreasing (it is hoped) the incidence of postoperative fistula formation and improving middle ear drainage. Creating a wide opening to the tympanic bulla encourages granulation tissue ingrowth and provides the immune system with direct vascular access to any residual pathogens.

17. Should a lateral bulla osteotomy always be performed during total ear canal ablation?
Yes.

18. What nerve crosses the base of the ear canal and must be avoided during ear ablation—lateral bulla osteotomy?

The facial nerve. A prudent and meticulous surgeon can expect a 10% incidence of postoperative transient neurapraxia. Overzealous dissection or retraction may result in permanent nerve damage.

19. How would one diagnose postablation facial nerve injury?

The ipsilateral blink reflex is weak or absent.

20. How is this condition treated?

Artificial tears or ophthalmic lubricants until the blink reflex returns.

21. List three causes of paraaural abscess in dogs.

- Incomplete removal of debris and epithelium following total ear canal ablation
- Traumatic separation of the auricular and annular cartilages with secondary stenosis
- Rupture of the ear canal secondary to trauma, infection, or neoplasia

22. What is the recommended treatment for postablation fistulas?

If the fistula is due to residual infection, systemic antibiotics (based on bacterial culture and sensitivity) may be helpful. Usually, however, fistulas result from residual epithelial tissue and require surgical exploration. There is no consensus as to whether a lateral or ventral bulla osteotomy is a better approach in these cases.

23. What are middle ear polyps?

Benign growths that arise from the mucous membranes lining the tympanic cavity, auditory canal, and nasopharynx. They occur primarily in younger cats and, less frequently, dogs. They probably develop secondary to chronic inflammation and tissue irritation, although the exact cause is not known.

24. How are middle ear polyps treated?

Polyps extending along the auditory canal into the nasopharynx are removed through an oral approach, retracting the soft palate rostrally. Polyps within the middle ear are removed via a ventral bulla osteotomy, remembering that cats have a bipartite bulla divided by a bone septum and that both chambers must be explored. Alternatively the polyp can be removed via traction through the external ear canal, with the aid of a rigid fiberoptic scope. In any case, if excision is incomplete, expect recurrence.

CONTROVERSY

25. Should a drain be placed after total ear ablation and bulla osteotomy?

Conventional wisdom may suggest yes; however, a report showed no significant difference in treatment outcome between dogs having a passive drainage system and those without drains. The drainage group required a longer hospital stay. A drain may be useful in cases with preoperative clinical signs of otitis media, especially if associated with antibiotic-resistant bacterial infections. Otherwise, it probably is not necessary.

26. Is it possible to treat disease deep within the ear canal while preserving hearing?

Ventral bulla osteotomy generally has no long-term effect on hearing. A caudal auricular approach with reconstruction of the auditory ossicles and a tympanic membrane graft has also been used to preserve auditory function. Other techniques involving auditory canal reconstruction following removal of the ear canal are currently undergoing clinical evaluation.

BIBLIOGRAPHY

1. Connery NA: Para-aural abscessation following traumatic ear canal separation in a dog. *J Sm Anim Pract* 42:253-256, 2001.
2. Davidson EB, Brodie HA, Breznock EM: Removal of a cholesteatoma in a dog, using a caudal auricular approach. *J Am Vet Med Assoc* 211:1549-1153, 1997.
3. DeVitt DM, Seim HB, Wiler R: Passive drainage versus primary closure after total ear canal ablation-lateral bulla osteotomy in dogs: 59 dogs (1985-1995). *Vet Surg* 26:210-216, 1997.
4. Garosi LS: Review of diagnostic imaging of ear diseases in the dog and cat. *Vet Radiol and Ultrasound* 44: 137-146, 2003.
5. Holt D, Brockman DJ, Sylvestre AM: Lateral exploration of fistulas developing after total ear canal ablations: 10 cases (1989-1993). *J Am Anim Hosp Assoc* 32:527-530, 1996.
6. Krahwinkel DJ: External ear canal. In Slatter D, editor: *Textbook of small animal surgery*, ed 3, Philadelphia, 2003, W.B. Saunders, 1746-1756.
7. London CA, Dublizeig RR, Vail DM: Evaluation of dogs and cats with tumors of the ear canal: 145 cases (1978-1992). *J Am Vet Med Assoc* 208:1413-1418, 1996.
8. Pratscke KM: Inflammatory polyps of the middle ear in 5 dogs. *Vet Surg* 32: 292-296, 2003.
9. Smeak DD, Crocker CB, Birchard SJ: Treatment of recurrent otitis media that developed after total ear canal ablation and lateral bulla osteotomy in dogs. Nine cases (1986-1994). *J Am Vet Med Assoc* 209:937-942, 1996.
10. Vogel PL, Komtebedde J, Hirsch DC, et al: Wound contamination and antimicrobial susceptibility of bacteria cultured during total ear canal ablation and lateral bulla osteotomy in dogs. *J Am Vet Med Assoc* 214:1641-1643, 1999.

19. SALIVARY GLAND DISEASES

John J. Haburjak, D.V.M., Dip. A.C.V.S.

1. Name the four pairs of salivary glands.

1. Parotid
2. Mandibular
3. Sublingual
4. Zygomatic

2. Which important neurovascular structures lie in proximity to the parotid gland?

- Internal maxillary artery courses through the gland.
- Palpebral, auriculotemporal, and buccal nerves lie underneath the rostral portion of the gland.
- Facial nerve lies underneath the dorsomedial aspect of the gland in close proximity to the external ear canal.

3. What is the course of the parotid duct?

It arises from the rostral border of the gland and courses rostrally with the masseter muscle. It terminates by a small papilla opposite the caudal aspect of the fourth premolar.

4. Which important vascular structures lie in proximity to the mandibular gland?

The gland lies between the maxillary vein ventrally and the linguofacial vein dorsally.

5. Which salivary gland is closely associated with and shares the same fibrous capsule as the mandibular gland?

The monostomatic portion of the sublingual gland adjoins the rostroventral portion of the gland. Both glands share a common thick fibrous capsule that originates from the deep cervical fascia. Mucocele formation by the sublingual gland necessitates removal of both (sublingual and mandibular) glands.

6. What is the course of the mandibular duct?

It arises from the medial surface of the gland and runs rostrally in close association with and medially to the sublingual gland. It courses with the major sublingual duct and opens on a small papilla located lateral to the rostral end of the frenulum.

7. Describe the two parts of the sublingual gland.

1. The monostomatic part is flat, truncated, and darker than the mandibular gland. It is composed of lobules that are loosely arranged around the mandibular duct near the root of the tongue. Its secretions are emptied in the major sublingual duct.
2. The polystomatic portion is formed by 6-12 small lobules that secrete directly into the oral cavity.

8. Do the sublingual and mandibular glands have a common opening into the oral cavity?

Yes, in 20-34% of dogs.

9. Where is the zygomatic gland located?

Ventral to the zygomatic arch against the ventral portion of the periorbita.

10. Where is the zygomatic duct opening in the oral cavity?

The major zygomatic duct opens 1 cm caudal to the parotid papilla; several other small ducts open caudally to the major duct along the same plane.

11. What are the major diseases of the salivary system?

DISEASE	CLINICAL SIGNS
Sialadenitis (necrosis)	Enlarged, hard, painful glands; retching, vomiting, and/or regurgitation
Sialodentosis	Generalized enlarged, swollen, nonpainful salivary glands; retching, gulping, ptyalism
Infarction	Regional, firm swelling of salivary glands, pyrexia, anorexia
Sialocele (mucocele)	Regionally diffuse, nonpainful flocculent swelling sublingually, rostro-ventro cervically or submandibularly
Sialolithiasis	Painful, firm swelling of the salivary gland (usually parotid)
Neoplasia	Usually nonpainful, firm enlargement of a specific salivary gland

12. Which salivary disease is most common?

Mucocele: accumulation of saliva in the subcutaneous tissue subsequently causing tissue reaction to the saliva. The cause often remains obscure although trauma has been implicated. Mucocele occurs most commonly in the inframandibular space (cervical) but can be located orally (ranula) or in the pharyngeal wall (pharyngeal).

13. Which breeds are typically affected with a mucocele?

Toy and miniature poodles and German shepherds 2-4 years of age.

14. What are the treatment alternatives for mucocele (starting with the best option)?

- Surgical excision of the implicated gland
- Periodic drainage (not recommended for pharyngeal mucocele)
- Marsupialization (mostly for ranula and pharyngeal mucocele)

15. What is marsupialization?

Exteriorization or exposure of a cystic cavity by resection of the superficial wall and suturing of cut edges to adjacent skin. (From the Latin *marsupium*, pouch.)

16. What is the most common complication of mucocele surgery?

Recurrence (5%), resulting from failure to remove the entire affected gland or damage to the opposite gland when the sublingual gland is removed.

17. What is the most common tumor affecting the salivary gland?

Adenocarcinoma; this tumor is locally invasive, and metastasis to regional lymph nodes is common.

18. Describe the treatment of choice for adenocarcinoma.

Aggressive surgical excision is usually not curative and needs to be combined with radiation therapy to provide permanent local control and long-term survival. Median survival rate for animals treated with surgery with or without radiation is 12 months.

19. What is the treatment of choice for sialoliths?

Incision of the duct over the sialolith and removal.

20. What is sialadenosis?

Idiopathic, painless, noninflammatory glandular enlargement; resolves following phenobarbital administration.

21. What is sialadenitis?

Idiopathic, painful enlargement of all salivary glands associated with thoracic esophageal disease and possibly a vagal reflex arc.

BIBLIOGRAPHY

1. Bellenger CR, Simpson DJ: Canine sialoceles—60 clinical cases. *J Sm Anim Pract* 33:376-380, 1992.
2. Boydell P, Pike R, Crossley D: Sialadenosis in dogs. *J Am Vet Med Assoc* 216:872-874, 2000.
3. Schroeder H, Berry WL: Salivary gland necrosis in dogs: a retrospective of 19 cases. *J Sm Anim Pract* 39:121-125, 1998.
4. Withrow SJ: Cancer of the salivary gland. In Withrow SJ, MacEwen EG, editors: *Small animal clinical oncology*, ed 2, Philadelphia, 1996, W.B. Saunders, Philadelphia, pp 240-241.

20. BRACHYCEPHALIC SYNDROME

Holly S. Mullen, D.V.M., Dip. A.C.V.S.

1. What does brachycephalic mean?

Brachycephalic animals are characterized by a short, wide face. The bones of the base of the skull have reduced length and normal width. The soft tissues of the face, nose, and nasopharynx are relatively normal but excessive for a shortened skull.

2. Name some brachycephalic breeds.

Dogs

- Bulldog
- Boston terrier
- Boxer
- Lhasa apso
- Pug
- Pekingese
- Shar-pei

Cats

- Himalayan
- Persian

3. Why are brachycephalics predisposed to upper respiratory obstructive conditions?

Their shortened skulls cause compression and distortion of the nasal passages. During inspiration, these changes, plus redundant soft tissue in the nose and nasopharynx, increase negative pressure in the airway and cause secondary anatomic changes.

4. What are congenital components of the brachycephalic syndrome?

- Stenotic nares
- Elongated soft palate
- Hypoplastic trachea

5. What are acquired components of the brachycephalic syndrome?

- Everted laryngeal sacculles
- Laryngeal edema
- Laryngeal collapse
- Redundant (edematous) pharyngeal folds

6. List the clinical signs of brachycephalic syndrome.

- Exercise intolerance
- Respiratory distress
- Gagging and dysphagia
- Open mouth or stertorous breathing
- Sleep apnea
- Cyanosis
- Collapse

- Death as a result of respiratory obstruction
- Aspiration pneumonia

7. What is the best way to evaluate brachycephalic syndrome?

Thoracic radiography and oral examination of the dog under anesthesia (simultaneous surgical correction). Tracheoscopy and bronchoscopy may also be done.

8. What are some important anesthetic considerations in a brachycephalic patient?

Preoxygenation and rapid induction followed by prompt endotracheal intubation prevent hypoxemia and hypercapnea. Several sizes of endotracheal tubes need to be available in case the trachea is smaller than expected. A laryngoscope and spay hook can be used to move aside tissues (including an elongated soft palate) for a complete oral examination.

9. What is a hypoplastic trachea?

A congenital narrowing, not shortening, of the trachea.

10. List the three dog breeds, in descending order, with the highest incidence of hypoplastic trachea.

1. English bulldog (approximately 55% of dogs with hypoplastic trachea)
2. Boston terrier (approximately 15%)
3. Boxer (approximately 5%)

11. Has hypoplastic trachea been reported in the cat with brachycephalic syndrome?

No.

12. Is there a sex predilection for hypoplastic trachea?

Males are affected twice as often as females.

13. What is the clinical significance of hypoplastic trachea?

Reduced tracheal size means less respiratory volume per breath. In the absence of other respiratory or cardiac abnormalities, a hypoplastic trachea is usually fairly well tolerated. In combination with upper respiratory abnormalities, severe dyspnea can result.

14. Is there any effective treatment for hypoplastic trachea?

No. If there are underlying cardiac or respiratory conditions, correcting them may improve the situation.

15. Compare a normal and elongated soft palate.

NORMAL SOFT PALATE	ELONGATED SOFT PALATE
Extends to caudal aspect of tonsils Tip of palate barely touches epiglottis	Extends beyond the tonsils into the larynx Tip of palate falls into laryngeal opening, blocking air flow

16. List the surgical options for reduction of an elongated soft palate.

- Traditional excision
- Carbon dioxide laser excision

17. What is the optimal patient positioning for soft palate resection (staphylectomy)?

- Sternal recumbency, head elevated, mouth open
- Patient at end of table

18. How is soft palate excision performed?

1. Grasp the tip of the elongated soft palate with an Allis tissue forceps.
2. Place a 4-0 absorbable suture at one end of the proposed incision.
3. Excise one half of the redundant tissue.
4. Close oral mucosa to nasopharyngeal mucosa with a simple continuous suture pattern.
5. Excise the remaining half of redundant palate.
6. Continue the closure using the same suture pattern.

19. What are perioperative concerns with soft palate surgery?

1. Avoid cautery or crushing tissues; both cause increased swelling.
2. Minimize swelling in the first 24 hours by administering water-soluble, short-acting corticosteroids, if necessary.
3. Leave the endotracheal tube in as long as possible; partially deflate the cuff when extubating to help remove blood clots that may have fallen into the tracheal lumen.

20. What kind of postoperative care is needed?

1. Feed soft foods for 1 week.
2. Avoid situations that stimulate barking or heavy breathing for 1 week.

21. How soon after surgery can improvement be noted?

Immediately, unless there is a lot of postoperative swelling; improvement should continue over the next 3-4 weeks as healing occurs.

22. What are stenotic nares?

Mild-to-severe reduction of the nostril lumen resulting from excessively thickened or medially displaced nasal and alar folds.

23. What are some problems caused or enhanced by stenotic nares?

- Increased respiratory effort, leading to increased inspiratory pressure.
- Increased inspiratory pressure, leading to everted sacculles.
- Increased mouth breathing, causing increased swelling and dryness of oral membranes; nasal filtration and humidification systems are bypassed by mouth breathing.

24. In what three cat breeds are most stenotic nares noted?

- Persians and Himalayans—same mechanism as dogs
- Scottish fold—nonbrachycephalic; nasal folds may roll into the lumen of the nares, as a result of the same cartilaginous defect affecting ears

25. What is the best treatment for stenotic nares?

Nasal fold revision by horizontal, vertical, or lateral wedge resection, or by laser ablation.

26. What are everted laryngeal sacculles, and how do they occur?

The sacculles are the mucosal lining of the laryngeal ventricles. With chronic upper airway obstruction, this lining everts into the lumen of the larynx.

27. What is the appearance of everted sacculles?

Velvety pink, soft, round masses protruding into the ventral laryngeal lumen, just rostral to the vocal folds.

28. What is the surgical treatment for everted sacculles?

Grasp one sacculle with an Allis tissue forceps, exert craniomedial traction, and simply excise (no cautery) it at its base using surgical scissors. Repeat for the other side. Temporary extubation greatly facilitates removal of the sacculles. Replace the endotracheal tube after bilateral saccullectomy to allow good oxygenation during recovery.

29. What is the most severe, life-threatening secondary problem seen with brachycephalic syndrome?

Laryngeal collapse.

30. What is the sequence of events leading to laryngeal collapse?

Advanced, uncorrected brachycephalic syndrome → Excess negative pressure in the airway → Pharyngeal and laryngeal edema → Greater negative airway pressure → Everted sacculles → Even greater negative pressure → Cuneiform and corniculate processes of arytenoid cartilages fold during inspiration → Cartilages become chondromalacic → Arytenoid cartilages collapse into the laryngeal lumen → Complete, life-threatening obstruction.

31. What is the primary differential diagnosis for laryngeal collapse?

Laryngeal paralysis.

32. How would you differentiate the two conditions?

Oral examination.

33. What is the treatment for laryngeal collapse?

Permanent tracheostomy, a salvage procedure.

34. Are cats affected by brachycephalic syndrome?

Yes, but rarely. There are brachycephalic cat breeds, some of which have one or more components of brachycephalic syndrome.

35. What component of brachycephalic syndrome is most frequently seen in affected cats?

Stenotic nares.

BIBLIOGRAPHY

1. Hedlund CS: Brachycephalic syndrome. In Bojrab MJ, editor: *Current techniques in small animal surgery*, ed 4, Baltimore, 1998, Williams & Wilkins, pp 357-362.
2. Monnet E: Brachycephalic airway syndrome, In Slatter D, editor: *Textbook of small animal surgery*, ed 3, Philadelphia, 2003, W.B. Saunders, pp. 808-813.

21. LARYNGEAL PARALYSIS

Robert M. Radasch, D.V.M., M.S., D.A.C.V.S.

1. What is laryngeal paralysis?

The partial or, more commonly, the complete failure of the arytenoid cartilages and vocal folds to abduct during inspiration, leading to mechanical upper airway obstruction.

2. What causes laryngeal paralysis?

Interruption of the motor innervation to the intrinsic muscles of the larynx. Occasionally, it can be caused by primary laryngeal muscle dysfunction or fibrosis.

3. Which nerves supply motor innervation to the intrinsic laryngeal muscles?

The vagus nerve supplies all motor innervation to the intrinsic laryngeal muscles. The vagus gives rise to the cranial and caudal laryngeal nerves. The external branch of the cranial laryngeal nerve provides the sole innervation to the cricothyroideus muscle. The caudal laryngeal nerve leaves the vagus in the thorax and courses rostrally through the neck to terminate as the recurrent laryngeal nerve. The recurrent laryngeal nerve supplies motor function to all intrinsic abductor and adductor muscles except the cricothyroideus muscle.

4. What is the primary intrinsic laryngeal muscle responsible for abduction of the vocal folds and arytenoid cartilages to cause opening of the laryngeal rima glottis?

Cricothyroideus dorsalis muscle.

5. Name the two forms of laryngeal paralysis.

- Congenital
- Acquired

6. Which form of laryngeal paralysis is more common?

Acquired (>80% of reported cases).

7. What is the breed predisposition for the congenital form?

- United States—Siberian Huskies and possibly Dalmatians
- Netherlands—Bouvier des Flandres
- Britain—Bulldogs

8. What is the anatomic site of the primary neurologic abnormality in dogs affected by the congenital form of laryngeal paralysis?

The nucleus ambiguus of the brain. Wallerian degeneration of the recurrent laryngeal nerves has also been observed.

9. List the causes of acquired laryngeal paralysis.

- Trauma or surgery to the cranial aspect of the thorax or cervical area, resulting in injury to the vagus or recurrent laryngeal nerves
- Intrathoracic or cervical masses that cause vagal or recurrent laryngeal nerve damage or compression
- Primary recurrent laryngeal nerve lesions
- Generalized polyneuropathy, myopathy, or myasthenia gravis

- Hypothyroidism, possibly causing distal die-back of the recurrent laryngeal nerve
- Neoplasia, either primary or metastatic, affecting the recurrent laryngeal nerve, central or peripheral portions of the vagus nerve, or larynx
- Idiopathic, in which no underlying cause can be found. This is the most common form of laryngeal paralysis, usually occurring in middle-aged to older, large-breed dogs (e.g., Labrador retrievers, golden retrievers, Irish setters).

10. List characteristic clinical signs of laryngeal paralysis.

The following signs are progressive:

- Dysphonia—(70% of cases)
- Exercise intolerance—(90% of cases)
- Inspiratory stridor—(100% of cases)
- Postprandial gagging and coughing—(65% of cases)
- Respiratory distress and collapse

11. Does laryngeal paralysis occur in cats?

Yes, but less frequently than in dogs. The most common clinical signs are tachypnea, dyspnea, dysphagia, weight loss, change in vocalization, coughing, and lethargy. Cats with unilateral laryngeal paralysis have less severe clinical signs and can be managed medically, whereas cats with bilateral disease have more severe symptoms requiring surgical intervention.

12. How can laryngeal paralysis be definitively diagnosed?

- Electromyography of the laryngeal muscles to confirm denervation potentials
- Histopathology of intrinsic laryngeal muscles to identify denervation atrophy
- Laryngoscopy to confirm lack of abduction of the arytenoid cartilages and vocal folds

13. Is one method of diagnosis more accurate than another?

No. One study found 100% agreement between electromyographic studies and laryngoscopy. Bopsy is impractical. Most clinicians make the diagnosis by evaluating the lack of laryngeal motion under light general anesthesia.

14. Is the plane of anesthesia important for evaluation of laryngeal paralysis?

Yes. A normal animal has no laryngeal movements when placed under a deep plane of anesthesia. The patient should be anesthetized to a point where the mouth can be opened and a swallow laryngeal reflex initiated if the larynx is touched.

15. What should be seen during laryngoscopy to diagnose laryngeal paralysis?

- Medial displacement of the arytenoid cartilages and vocal folds, during inspiration and expiration (absence of normal abduction during inspiration)
- Inflammation and reddening of the edges of the arytenoid mucosa
- Occasionally, fluttering or partial abduction of the arytenoid cartilages during expiration (paradoxical motions). This should not be confused with normal abduction that occurs during inspiration.

16. What other diagnostic tests should be performed before surgery if laryngeal paralysis is suspected?

Chest radiographs, cervical neck palpation, and a thorough neurologic and physical examination to rule out neoplasia and generalized polyneuropathies or myopathies. Many patients with idiopathic laryngeal paralysis exhibit mild generalized neurologic weakness. Evaluation of thyroid function should also be considered because hypothyroidism has been associated with distal axon die-back, possibly resulting in polyneuropathy (including laryngeal paralysis). If indicated,

acetylcholine receptor antibody levels can be determined to rule out myasthenia gravis as a cause of polyneuropathy and laryngeal paralysis.

17. How should an animal presented with respiratory distress, resulting from laryngeal paralysis, be initially managed?

- Sedation (oxymorphone, butorphanol, acepromazine, or diazepam)
- Corticosteroids
- Cooling, if hyperthermic
- Supplemental oxygen can be considered (oxygen not helpful if the larynx is closed)

Animals failing to respond to sedation, steroids, or cooling should have an immediate temporary tube tracheostomy or definitive surgical correction of the laryngeal paralysis.

18. List surgical procedures that can be performed in patients with severe signs of respiratory distress resulting from laryngeal paralysis.

- Partial laryngectomy, combined with unilateral or bilateral ventriculocordectomy
- Modified castellated laryngofissure
- Permanent tracheostomy
- Muscle-nerve pedicle transposition to reinnervate the larynx
- Arytenoid cartilage lateralization (tie-back procedure)

19. What structures are removed with a partial laryngectomy?

One or both vocal folds and associated vocalis muscle; unilateral partial resection of the corniculate, cuneiform, and vocal processes of one arytenoid cartilage.

20. Name the approach used to perform a partial laryngectomy.

Oral or ventral midline laryngotomy.

21. What are the advantages and disadvantages of the oral approach for a partial laryngectomy?

Advantages:

- Technically easy
- Short operative time

Disadvantage:

- If excessive tissue is removed, glottic stenosis and aspiration of food and water can occur.

22. What are the advantages and disadvantages of ventral midline laryngotomy?

Advantage:

- Primary closure of the mucosa can minimize excessive scar tissue formation.

Disadvantages:

- Inability to evaluate functional size of the airway during procedure
- Excessive scar tissue along the ventral laryngotomy incision
- Aspiration of food and water if excessive tissue is removed
- Demanding surgical technique

23. Discuss the complications associated with partial laryngectomy versus ventriculocordectomy.

Of dogs with bilateral ventriculocordectomy, 58% have aspiration pneumonia, persistent cough, increased stridor, and exercise intolerance. In one study, 38% of dogs developed severe laryngeal webbing as a result of scar tissue (requiring a second surgery). Partial laryngectomy has

resulted in a 49% overall complication rate, including death, aspiration pneumonia, and excessive scar tissue.

24. Is there a contraindication to performing partial laryngectomy?

Yes. Dogs with laryngeal paralysis complicated by laryngeal collapse are poor surgical candidates. A 50-83% incidence of postoperative death has been reported. Laryngeal collapse complicating laryngeal paralysis has often been seen in brachycephalic breeds and should be treated by an arytenoid cartilage lateralization or permanent tracheostomy.

25. What is a castellated laryngofissure?

This procedure entails creating a stepped, or castellated, incision through the ventral surface of the thyroid cartilage. The two halves of the thyroid cartilage are then separated, staggered, and repositioned to widen the opening of the glottis. The halves of the thyroid cartilage are sutured together in this expanded position.

26. Why should this technique not be commonly performed?

- Technically demanding
- Associated with numerous complications
- Produces questionable results

27. Why is muscle-nerve pedicle transposition to reinnervate the intrinsic laryngeal muscles seldom used?

This procedure is technically demanding, and the reinnervation process takes 5-11 months before clinical improvement is seen. A patient in acute distress will probably die before it works, making it impractical for the management of acute respiratory distress.

28. What surgical procedure is currently recommended for an older large-breed dog with idiopathic laryngeal paralysis?

Unilateral arytenoid cartilage lateralization (laryngeal tie-back)

29. How effective is a laryngeal tie-back?

Studies have shown that the procedure results in a 70-80% increase in glottic diameter, with >90% of the patients having less respiratory distress and improved exercise tolerance.

30. What structures are tied back?

A nonabsorbable suture is placed through the muscular process of one arytenoid cartilage and tied back to either (1) the caudal third of the cricoid cartilage near the dorsal midline or (2) the caudodorsal aspect of the thyroid cartilage. Sutures tied to the thyroid cartilage pull the arytenoid laterally, whereas sutures tied to the cricoid mimic the function of the cricoarytenoideus dorsalis muscle and rotate the arytenoid laterally.

31. Is it more effective to suture the arytenoid cartilage to the cricoid or thyroid cartilage?

Both unilateral cricoarytenoid and thyroarytenoid lateralization are clinically successful methods. In a recent study, the increase in rima glottidis area, as expressed as a percentage of pre-operative area, was 140% and 207% for unilateral thyroarytenoid and cricoarytenoid lateralization, respectively.

32. Does the amount of suture tension used to lateralize the arytenoid cartilage during a "tie back" influence outcome?

Yes. Low suture tension (suture tightened only until resistance was felt) increased rima glottidis area by 82% while high suture tension (suture tightened as much as possible) increased it by 129%. However, high suture tension increased the aperture opening of the rima glottidis while

the epiglottis was in a closed position, potentially predisposing a patient to aspiration pneumonia. High suture tension may also cause the laryngeal cartilages to fissure or break. Low suture tension is therefore recommended!

33. Should arytenoid cartilage lateralization be performed bilaterally?

No, because of postoperative complications. Even though a bilateral procedure increases the glottic diameter 180%, it results in an unacceptably high rate (43%) of aspiration pneumonia.

34. List the common complications associated with arytenoid cartilage lateralization.

- Gagging and coughing after drinking water (improves with time)
- Aspiration pneumonia (incidence is less than that associated with performing a partial laryngectomy)
- Some residual inspiratory stridor, which usually does not cause any clinical problems
- Altered vocalization
- Fracture of the arytenoid cartilage resulting in recurrence of acute inspiratory stridor and respiratory distress

35. Should a permanent tracheostomy be considered as a treatment option for laryngeal paralysis?

This technique may be considered in the following situations:

1. Brachycephalic breeds presented with laryngeal paralysis complicated by laryngeal collapse
2. Extremely small patients
3. Cases in which excessive scar tissue has caused severe glottic stenosis
4. Arytenoid cartilage lateralization procedures that have failed because of fracture of the arytenoid cartilage

BIBLIOGRAPHY

1. Bureau S, Monnet E: Effects of suture tension and surgical approach during unilateral arytenoid lateralization on the rima glottidis in the canine larynx. *Vet Surg* 31:589-595, 2002.
2. Griffiths LG, Sullivan M, Reid SWJ: A comparison of the effects of unilateral thyroarytenoid lateralization versus cricoarytenoid laryngoplasty on the area of the rima glottidis and clinical outcome in dogs with laryngeal paralysis. *Vet Surg* 30:359-365, 2001.
3. Hedlund CS: Laryngeal paralysis. In Fossum TW, editor: *Small animal surgery*, ed 2, St Louis, 2002, Mosby.
4. Monnet E: Laryngeal paralysis. In Slatter D, editor: *Textbook of small animal surgery*, ed 3, Philadelphia, 2003, W.B. Saunders, pp 837-844.
5. Schachter S, Norris CR: Laryngeal paralysis in cats: 16 cases (1990-1999). *J Am Vet Med Assoc* 216: 1100-1103, 2000.

22. TRACHEOSTOMY

D. Michael Tillson, D.V.M., M.S., Dip. A.C.V.S.

1. What is a tracheostomy?

An opening between the skin and tracheal lumen. It allows air to enter the respiratory tract, while bypassing the nasal cavity, nasopharynx, and upper airway. In veterinary surgery, a tracheostomy is created as an emergency or adjunct procedure.

2. What are indications for tracheostomy tube placement?

- Life-threatening upper airway obstruction (current or anticipated)
- Prolonged ventilatory assistance in conscious or semiconscious patients
- Removal of aspirated materials
- Maintenance of a patent airway for oxygen delivery (with or without anesthetic gases) during surgeries of the upper airway or oral cavity

3. What changes in the respiratory tree are associated with tracheostomy tube placement?

Incision into the tracheal lumen and placement of a tracheostomy tube results in disruption of the mucociliary apparatus (retained respiratory secretions), cilia loss, epithelial ulceration, and inflammation of the submucosal layer. The disruption of the respiratory clearing mechanism predisposes the patient to bronchopneumonia or bronchi obstruction and lung atelectasis.

4. Is a temporary tracheostomy an emergency procedure?

The placement of a tracheostomy tube can be an emergency or elective procedure. Tracheostomy tube placement is rarely a crash procedure to prevent death from anoxia. In most cases, patients requiring tracheostomy tubes can be intubated and ventilated before and during surgery. In rare cases in which intubation is prevented because of obstructive lesions or laryngeal swelling, the insertion of a large-gauge catheter or needle into the tracheal lumen with attachment to an oxygen source is useful.

5. How is a tracheostomy tube placed?

The patient is placed in dorsal recumbency with the head extended and the neck supported or arched. The skin, subcutaneous tissues, and ventral neck muscles are incised from the larynx extending five to six rings caudally. The trachea is cleared approximately half the distance around—taking care to identify and preserve the major vessels and nerves in the area (jugular vein, carotid artery, cranial thyroid artery, recurrent laryngeal nerve, vagosympathetic trunk).

Once the proposed insertion point is identified, stay sutures are placed around a tracheal ring cranial and caudal to the proposed incision. When the site is prepared and the tube is ready, the endotracheal tube is removed, and incision is made into the tracheal lumen. While applying gentle traction to the distal stay suture, the proximal portion of the trachea is gently depressed and the tracheostomy tube is inserted. One or two simple interrupted sutures are used to close the extremes of the skin incision. A nonadherent pad is covered with a topical antibiotic and placed around the tracheostomy tube. The tube is secured around the neck with umbilical tape and a light wrap.

6. Describe three different methods for incision into the tracheal lumen.

In general, the tracheal incision is begun three to five rings below the cricoid cartilage (larynx).

1. The most common method is a horizontal incision (50% of circumference) between tracheal rings.
2. A second technique involves a longitudinal (vertical) incision across several tracheal rings.
3. The transverse flap tracheostomy involves the formation of a flap from the ventral wall of the trachea. This is done as either an I or lazy U incision.

7. What is the advantage of the transverse flap technique?

Ease in changing the tracheostomy tube: The trachea is elevated toward the skin because of relocation of the sternohyoideus muscle dorsally. No increase in stricture formation was reported when the flap method was compared with standard tracheostomy incisions.

8. List the complications associated with tracheostomy tube placement.

- Tracheal stenosis—tube or surgical trauma
- Asphyxiation—tube kinking, occlusion, improper placement
- Selective bronchial intubation—excessive tube length

9. What complications are associated with the maintenance of a tracheostomy tube?

- Occlusion of the tracheostomy tube and patient death from asphyxiation (prevented by routine removal and cleaning of the tracheostomy tube and periodic aspiration of the tracheal lumen) to remove excessive secretion. Tracheostomy tube cuffs are kept deflated except when the patient is being manually/mechanically ventilated.
- Respiratory tract drying (as a result of air bypassing nasal passages, oxygen supplementation, and decreased mucociliary mechanism).
- Local wound infection.
- Tracheal damage.
- Subcutaneous emphysema (usually mild and self-limiting).

10. Can tube-associated tracheal damage be minimized?

Yes, with use of a tube one half to two thirds of the tracheal lumen diameter, deflating the cuff.

11. How is drying of the respiratory tract managed?

The best method involves humidification (nebulizer) of oxygen flowing to a patient or intermittently infusing sterile saline into the tracheostomy tube and trachea.

12. How is suctioning of the tracheostomy tube performed?

The goal is to remove accumulated respiratory secretions without asphyxiating the patient. The tracheostomy tube is first cleaned to remove any accumulated material that could be dislodged into the lungs. The patient is hyperoxygenated (2-3 minutes) before suctioning. A sterile suction tube is inserted through the tracheostomy tube lumen and advanced to the level of the bronchi. Intermittent suction is applied while the tube is slowly withdrawn, gently rotating and twisting.

13. List desirable characteristics of tracheostomy tubes.

- Large enough to allow for adequate oxygen transport
- Rigid enough to prevent tube kinking/occlusion and to maintain its shape
- Flexible enough to prevent tracheal damage

14. What are advantages and disadvantages of a double-lumen tracheostomy tube?

A double-lumen tracheostomy tube allows the inner cannula to be unlocked and removed for cleaning. The outer cannula remains in place, providing a patent airway for the patient. The use of a double-lumen tube decreases the stress created by the routine removal of tracheostomy tubes for cleaning.

The disadvantage of double-lumen tubes is that a double-lumen tube provides the patient with a smaller airway compared with a single-lumen tube with the same outside diameter.

15. When is tracheostomy tube placement an elective procedure?

- Upper respiratory surgeries (soft palate resections, ventriculocordectomies, laryngectomies, modified castellated laryngofissures)
- Tracheal surgeries
- Surgeries involving the oral cavity when: (1) there is significant risk of postoperative airway obstruction or (2) an endotracheal tube increases the difficulty of the surgical procedure

16. Should a tracheostomy site be sutured after final tube removal?

Allow the wound to heal by second intention. Protect the site with a light bandage for 2-3 days to prevent aspiration and minimize subcutaneous emphysema.

17. What antibiotics are indicated for a patient with a temporary tracheostomy?

None for the tracheostomy; broad-spectrum, bactericidal agents, based on culture and sensitivity testing, for underlying disease.

18. What is the difference between a temporary and permanent tracheostomy?

A temporary tracheostomy allows access to the respiratory system during a limited period of time. Because the objective is not to create a permanent opening, it may be more accurate to use the term tracheotomy (otomy indicating an incision into a structure).

A permanent tracheostomy is a definitive treatment for specific diseases. It creates a permanent opening (stoma) for the tracheal lumen on the ventral surface of the neck, bypassing the nasal and pharyngeal portions of the respiratory system.

19. What are the steps for creation of a permanent tracheostomy?

1. A portion of overlying skin is removed from the proposed stoma site.
2. The trachea is elevated by separating the sternohyoideus muscles and suturing them together dorsally to the trachea.
3. A stoma is created by removing the ventral aspect of three to four rings, including the associated annular ligaments.
4. The trachea is sutured to the subcutaneous tissues to secure it in position.
5. The tracheal mucosa is elevated and sutured to the skin edge to form a mucocutaneous junction.

20. What is most critical in creating a successful permanent stoma?

The creation of a mucocutaneous junction. Accurate apposition of tracheal mucosa to skin edge is vital to prevent postoperative stricture of the stoma.

21. What is the aftercare for a permanent tracheostomy?

Because the surgical procedure creates a direct communication between the environment and the tracheal lumen, care must be taken to prevent aspiration of foreign materials (grasses, excessive dust, leaves, water), hair must be trimmed, and daily wound cleansing must be performed. Obese patients need to lose weight, and, in some cases, surgical removal of excessive skin is necessary.

BIBLIOGRAPHY

1. Colley P, Huber M: Tracheostomy techniques and management. *Comp Cont Educ Pract Vet* 21:44-53, 1999.
2. Nelson AW: Diseases of the trachea. In Slatter D, editor: *Textbook of small animal surgery*, ed 3, Philadelphia, 2003, W.B. Saunders, pp. 858-879.

23. TRACHEAL RESECTION AND ANASTOMOSIS

D. Michael Tillson, D.V.M., M.S., Dip. A.C.V.S.

1. What is the normal anatomy of the trachea?

The trachea is a semirigid tube connecting the oral cavity to the lower respiratory tract. In the dog and cat, it is composed of 35-45 C-shaped rings formed from hyaline cartilage (providing rigid support), a dorsal tracheal membrane (the trachealis muscle), and fibrous connective tissues stretching between the cartilage rings (annular ligaments). The tracheal lumen is covered by a ciliated columnar epithelium that is part of the mucociliary system. Blood vessels in the lateral pedicles provide a segmental vascular supply to the trachea.

2. List the clinical signs in animals with a tracheal lesion requiring resection and anastomosis.

- Dyspnea with noisy inspiratory (stertor) or wheezy expiratory (stridor) sounds
- Exercise intolerance
- Coughing (productive or with blood)
- Subcutaneous emphysema
- Cyanosis or syncopial episodes
- During hot weather, heat stress or stroke

3. What are the indications for tracheal resection and anastomosis?

- Any obstructive lesion of the lumen that results in a significant compromise in air passage: neoplastic lesions, inflammatory lesions, and strictures
- Severe tracheal damage from trauma, bite wounds, or infectious processes
- Tracheal avulsion after trauma

4. List the most common neoplastic diseases of the canine or feline trachea.

- Tumors of cartilage (chondromas, osteochondromas, chondrosarcomas)
- Osteomas
- Osteosarcomas
- Leiomyomas
- Mast-cell tumors
- Adenocarcinomas
- Lymphosarcomas
- Squamous-cell carcinomas
- Chondromas
- Epidermal-cell cancers

5. What techniques are used for lesion localization?

Radiographs are useful for intraluminal lesions because the air within the lumen tends to highlight intraluminal obstructions. Tracheoscopy is helpful for lesion localization and biopsy (neoplastic or granulomatous lesions).

6. Describe the surgical approaches to the trachea.

The cervical trachea is approached using a ventral midline incision. The trachea is found under the sternohyoideus muscle. Care must be taken during retraction and dissection to avoid injury to the contents of the carotid sheath (vagosympathetic trunk, carotid artery, internal jugular vein, and

recurrent laryngeal nerve) and the segmental blood supply to the trachea. In many cases, the midline cervical incision allows access to the trachea extending back to the second intercostal space. Incision through the manubrium and a few cranial sternebrae (limited sternotomy) may allow resection of lesions ranging from the cervical trachea into the proximal portion of the thoracic cavity.

Lesions closer to the tracheal bifurcation require a lateral thoracotomy for adequate exposure. The trachea is approached through a left third or fourth intercostal incision. The third intercostal space allows better exposure to the more proximal trachea, whereas the fourth space permits better exposure to the bifurcation and distal trachea. Median sternotomy offers limited exposure to the thoracic trachea and is especially difficult in large, deep-chested animals.

7. Name two methods of tracheal anastomosis.

1. Split ring technique: Using a sharp scalpel blade, the trachea is incised through the cartilage rings, proximal and distal to the lesion. The anastomosis is performed by placing a nonabsorbable, monofilament suture around the rings, gently apposing them. In most cases, there is minimal telescoping of the distal portion into the larger proximal portion.
2. Annular ligament anastomosis: A suture is placed around the first cartilage ring on either side of the incision.

8. Which method is preferred for tracheal resection and anastomosis?

Split ring technique. The annular ligament anastomosis technique created a greater amount of luminal stenosis when evaluated 2 months after surgery compared with the split ring anastomotic technique.

9. Is there a preferred suturing technique for tracheal anastomosis?

A study showed that although a simple continuous suture pattern required less time to complete, tissue apposition was improved and postoperative stenosis was decreased with an interrupted pattern. Long-lasting, monofilament, absorbable or nonabsorbable sutures can be used for tracheal surgery. Stay and tension-relieving sutures can be 2-0 or 3-0, whereas the actual anastomosis is performed with a smaller suture (4-0). After anastomosis, the stay sutures are converted into tension-relieving sutures by encircling a ring on either side of the incision.

10. How many tracheal rings can be removed?

Approximately 8-10 rings (25%) of the trachea can be resected in the adult dog. In juvenile animals, the risk of postoperative stenosis is increased (most likely because of growth), and removal of fewer rings is recommended.

11. Is tracheal resection and anastomosis considered a treatment for tracheal collapse?

No.

12. What factors should be considered relative to anesthesia and airway management in dogs undergoing tracheal resection and anastomosis?

Animals in respiratory distress should be preoxygenated and closely monitored after premedication administration. Smooth, rapid induction, along with the establishment of assisted ventilation, is important. A wide selection of endotracheal tubes should be available for use because the tracheal lesions may limit the size of endotracheal tubes that can be placed. Care is taken to ensure that the endotracheal tube extends beyond the lesion or is proximal to the lesion to avoid tube obstruction.

13. How does the patient get oxygen and anesthetic gases during resection and anastomosis?

Begin with preoperative planning in coordination with anesthesiologists.

1. The distal tracheal segment is intubated by the surgeon using a sterile endotracheal tube from the surgical site.

2. A long endotracheal tube is placed, and after a rapid resection of the affected area, the endotracheal tube is manipulated into the distal tracheal segment across the incision site.
3. A long endotracheal tube is placed beyond the tracheal lesion, and the trachea is resected around the tube.
4. Various combinations of these techniques may be required.

14. What steps should be taken to help ensure an uneventful anesthetic recovery?

- Aspiration of blood/fluids from tracheal lumen
- Supply supplemental oxygen (nasal oxygen)
- Adequate postoperative analgesia

15. Discuss the postoperative complications associated with tracheal resection and anastomosis.

Most patients show minimal complications after surgery. Laryngeal, pharyngeal, or tracheal edema can result in immediate postoperative respiratory distress. Laryngeal paralysis, secondary to trauma to the recurrent laryngeal nerve, can be a major complicating factor in dogs and cats during recovery. Swelling and occlusion of the anastomotic site could cause airway obstruction. Surgery on the trachea and suture placement within the tracheal lumen can also result in mucostasis. Failing to clear blood and mucus from the trachea after surgery can predispose the patient to aspiration pneumonia.

Long-term complications include tracheal dehiscence as a result of vascular compromise and airway obstruction secondary to stricture or granuloma formation. Granuloma formation has been associated with the use of braided, nonabsorbable suture materials.

16. What are reasons for the postsurgical stricture formation?

1. Tension across the anastomosis site. Tension creates stenosis by promoting tracheal elongation as a response to increased tensile forces. As the trachea elongates, tension across the anastomotic site decreases, but the lumen diameter also decreases, forming a stenotic area.
2. Poor apposition at the resection and anastomosis site. This is more commonly reported with the annular ring anastomosis than with the split ring anastomosis technique.

17. List techniques that can be used for reducing tension across a tracheal incision.

- Limiting the number of tracheal rings resected
- Use of tension sutures (using previously placed stay sutures)
- Annular ligament incisions (incise fibrous portion of annular ligament leaving mucosa intact)
- Flexion neck harnesses

18. What techniques are used to treat postoperative tracheal strictures?

Mild strictures are amenable to bougienage (dilation) and corticosteroid therapy. Tracheal stents can be used to help delay the reformation of strictures. The usefulness of this therapy is still debated. Severe tracheal strictures may require additional surgery (i.e., a second resection and anastomosis). Concurrent use of corticosteroids to slow the formation of fibrous tissue and restricture is questionable but frequently a component of stricture management.

19. What is mucostasis?

Disruption of the mucociliary transport mechanism caused by respiratory disease, mucosal trauma, or stenosis. Transport can occur across small gaps in the mucosa, but large gaps and stenosis result in reduction of this cleansing action. Reduced mucus clearance increases the risk of respiratory infections.

29. What clinical sign would be the most dramatic indication of a surgical dehiscence after tracheal resection and anastomosis?

The formation of severe subcutaneous emphysema.

In patients with a dehiscence of an intrathoracic portion of the trachea, the development of severe dyspnea is the primary clinical sign. This may indicate the development of a pneumothorax or possibly a life-threatening tension pneumothorax. Placement of a thoracostomy tube and continuous suction are needed to manage such a complication. Diagnostic tests, including radiography, tracheoscopic examination, and reoperation for direct visualization, are immediately undertaken to determine the cause and severity of the leakage. Immediate reoperation may be the most prudent option because chances of spontaneous healing are slight in cases with significant leakage. It is possible to see subcutaneous emphysema in cases of thoracic tracheal leakage instead of pneumothorax. This occurs when the pleura has healed, forcing leaking air to remain within the mediastinum. The air migrates through the thoracic inlet into the subcutaneous tissues.

BIBLIOGRAPHY

1. Fingland RB: Tracheal resection and anastomosis. In Bojrab MJ, editor: *Current techniques in small animal surgery*, Baltimore, 1996, Williams & Wilkins.
2. Hardie E, Spodnick GJ: Tracheal rupture in 16 cats. *J Am Vet Med Assoc* 214:508-512, 1999.
3. Mitchell SL: Tracheal rupture associated with intubation in cats: 20 cases (1996-1998). *J Am Vet Med Assoc* 216:1592-1595, 2000.

24. THYROID HYPERPLASIA AND NEOPLASIA

Sheldon Padgett, D.V.M., M.S., Dip. A.C.V.S.

1. What is the vascular supply to the thyroid gland in dogs?

The cranial thyroid artery (arising from the common carotid artery) is the primary arterial supply; the caudal thyroid artery (a branch of the brachiocephalic trunk) also supplies the gland. Each artery has a paired vein, which drains into the internal jugular vein.

2. Is the above anatomy also true for the cat?

No. The caudal thyroid artery is usually not present in the cat.

3. What are the indications for thyroid and parathyroid surgery?

Tumors.

4. What is the surgical approach for thyroid and parathyroid tumors?

Ventral midline, proximal cervical exploratory just distal to the larynx between the ventral strap muscles (sternocephalicus and sternohyoideus muscles) of the neck.

5. What are differences between thyroid tumors in dogs and cats?

Feline thyroid tumors

- Common
- Mostly benign (adenomatous hyperplasia)
- Functional
- Hyperthyroid

- Present with:
Weight loss
Hyperactivity
Polyphagia
Vomiting
Polyuria and polydipsia
Poor hair coat
- Elevated liver enzymes
- Elevated thyroxine (T₄) concentrations

Canine thyroid tumors

- Rare
- Mostly malignant (locally invasive, pulmonary metastasis)
- Nonfunctional
- Euthyroid
- Present with:
Ventral cervical mass (vascular)
Dysphagia
Dysphonia

6. What are the therapeutic options for thyroid tumors in cats?

1. Antithyroid medication to block release of thyroid hormone
Pro: No surgery (for patients unstable to undergo anesthesia, avoids complications of surgery)
Con: Lifelong daily medication, significant hematologic and gastrointestinal effects
2. Radioactive iodine (¹³¹I) to eradicate hyperplastic thyroid cells
Pro: No surgery, spares nonhyperplastic tissue, usually curative
Con: Availability of a nuclear medicine treatment facility, patient quarantine time varies with state law
3. Surgical removal of hyperplastic tissue
Pro: Widely available, can be curative
Con: Complications with inadvertent parathyroidectomy, recurrence with incomplete excision

7. What are the chances for unilateral versus bilateral involvement in feline hyperthyroidism?

Approximately 30% of hyperthyroid cats have unilateral involvement versus 70% that have bilateral involvement.

8. Can one accurately diagnose unilateral or bilateral involvement at surgery?

Not always. Approximately 15% of thyroid glands that look normal at the time of surgery contain adenomatous tissue. If a disease is truly unilateral, there should be atrophy of the normal gland because of the autonomous release of thyroid hormone from the hyperplastic gland.

9. How can one avoid the problems inherent in relying on gross evaluation of the feline thyroid?

Preoperative sodium pertechnetate (technetium) scanning demonstrates the location of hyperplastic thyroid tissue. Technetium scanning also demonstrates functional ectopic tissue and metastatic disease from thyroid adenocarcinomas.

10. What are the potential risks of surgical therapy for feline hyperthyroidism?

1. Postoperative hypoparathyroidism (commonest). If both external parathyroid glands are accidentally removed or the vascularity to the glands is disrupted, postoperative hypocalcemia can ensue. This can be severe and life-threatening.

2. Anesthetic death. Hyperthyroid patients commonly have compromised cardiac function because of tachycardia, hypertrophic cardiomyopathy, and myocardial sensitization to catecholamines.
3. Damage to recurrent laryngeal nerve (rare). The recurrent laryngeal nerve lies close to the thyroid gland; if this nerve is damaged, decreased function can lead to voice change or laryngeal paralysis.

11. In what ways can the risks of treating feline hyperthyroidism be decreased?

Hypoparathyroidism:

- Use meticulous surgical technique in preserving the external parathyroid gland and the associated vascularity.
- If bilateral thyroidectomy is needed, staging the procedure (performing two unilateral thyroidectomies, allowing 2-3 weeks between) decreases incidence of postoperative hypocalcemia.
- If both external parathyroid glands are inadvertently removed, one or both glands can be transplanted to a muscle belly and become functional in 2-3 weeks.

Anesthesia:

- Attain euthyroid state before surgery with methimazole (hypertrophic cardiac changes are reversible).
- Treat tachycardia with appropriate b-blocker before anesthesia.
- Use an anesthetic protocol that minimizes catecholamine-induced arrhythmias (premedication with acepromazine, avoid ketamine and xylazine, thiobarbiturates for induction, avoid methoxyflurane and halothane as inhalant anesthetic).

Nerve damage:

- Use meticulous surgical technique.

12. In addition to surgery, what other options are available for treatment of thyroid carcinomas in dogs?

- Doxorubicin
- Cisplatin
- Megavoltage irradiation

BIBLIOGRAPHY

1. Fineman LS: Cisplatin chemotherapy for treatment of thyroid carcinoma in dogs: 13 cases. *J Am Anim Hosp Assoc* 34:109-112, 1998.
2. Klein MK, Powers BE, Withrow SJ, et al: Treatment of thyroid carcinoma in dogs by surgical resection alone: 20 cases (1981-1989). *J Am Vet Med* 206:1007-1009, 1995.
3. Slater MR: Long-term health and predictors of survival for hyperthyroid cats treated with iodine-131. *J Vet Intern Med* 15:47-51, 2001.
4. Theon AP: Prognostic factors with unresectable thyroid carcinomas in dogs treated with megavoltage irradiation. *J Am Vet Med Assoc* 216:1775-1779, 2000.

25. PARATHYROID TUMORS

James M. Fingerroth, D.V.M., Dip. A.C.V.S.

1. In dogs and cats, how many parathyroid glands are present, and from what embryonic structures are they derived?

Both species normally have four glands. Two are external to the thyroid gland (at the cranial pole) and two are internal, within the thyroid parenchyma, caudally. They are derived from the third and fourth pharyngeal (branchial) pouches (endoderm), which in the embryo/fetus is located in the cranial thorax, and with development the glands migrate to their definitive cervical/thyroid location. Consequentially, it is possible to have ectopic parathyroid gland tissue along the course of this migration. This has clinical significance in both dogs and cats.

2. What are the functions of the parathyroid glands?

The parathyroid glands contain two cell types: the chief cells and oxyphils. Chief cells, in response to lowered levels of calcium ions in the blood, secrete parathyroid hormone (PTH), which acts with vitamin D on bone (osteoclasts), intestine, and the kidneys to increase ionized calcium levels in the blood. PTH production is normally reduced by negative feedback when ionized calcium levels are normal or elevated. Elevations of calcium above normal physiologic range are countered by secretion of calcitonin by the parafollicular cells ("C-cells") of the thyroid glands. This balancing mechanism is not sustained, however, since calcitonin is usually secreted only for short durations, and its potency is not great. The function of parathyroid gland oxyphils is not well understood.

3. What is the most common clinical parathyroid gland problem in the cat?

Spontaneous parathyroid gland disease in cats is rare, although both hyper- and hypoparathyroidism have been reported. The most common parathyroid gland abnormality seen in cats is iatrogenic hypoparathyroidism following bilateral thyroidectomy for hyperthyroidism. It is the result of removal or devascularization of the parathyroid glands during the operation.

4. What are the signs of feline iatrogenic hypoparathyroidism?

The loss of parathyroid function leads to inability to maintain calcium homeostasis. The clinical consequence is hypocalcemia. Marked reduction of ionized calcium increases the excitability of nerve fibers and muscle cells. Signs are related to increased nerve and muscle depolarization. Neurologic signs could be peripheral or central. Twitching, fasciculations, irritability, tachycardia, tetany, and seizures are reported in affected cats.

5. Do all cats that have inadvertent parathyroid gland removal/devascularization develop iatrogenic hypoparathyroidism?

No. Even cats that have had the four normal glands removed may not develop signs or serologic evidence of hypocalcemia. It is speculated that up to 35% of cats have functional ectopic parathyroid gland tissue that spares them the consequences of global parathyroidectomy. The problem is identifying these cats preoperatively. Surgical thyroidectomy should therefore be done with careful attention to identifying and preserving the external parathyroid glands and their blood supply (branch of the cranial thyroid artery).

6. How soon can iatrogenic hypoparathyroidism be identified?

The reported half-life of parathyroid hormone (PTH) is 30 minutes. This would suggest that signs should be seen quickly. Experimentally parathyroidectomized animals will have marked

decreases in serum calcium levels within 4 hours. However, clinical experience demonstrates that it may take as long as 72-96 hours after surgery to see signs. Serum calcium levels can be sequentially assayed, since decreases in the serum calcium concentration occur sooner than overt clinical signs. Treatment is based on calcium supplementation, either parentally or orally, and possibly adding a vitamin D analog.

7. What is the most common clinical parathyroid gland problem in the dog?

Spontaneous primary hyperparathyroidism is caused by a functional tumor in a parathyroid gland. Tumors can be benign (adenomas) or malignant (carcinomas). Dogs can also get renal or nutritional secondary hyperparathyroidism, and more rarely, spontaneous hypoparathyroidism.

8. What are the presenting signs of canine hyperparathyroidism?

Since parathyroid tumors are small, they typically do not induce local signs or become detectable by routine physical examination (parathyroid tumors in cats may be palpable). The classic tip-off is hypercalcemia. This may be found incidentally on a routine biochemical screen of serum, but if prolonged, will tend to induce clinical signs. These signs include polydipsia/polyuria, lethargy, weakness, urinary calculi, and in severe cases, pathologic fractures. In people, the syndrome of hyperparathyroidism has been described as “stones, groans, and old bones.” Cats usually do not evidence polydipsia.

9. What are other causes of hypercalcemia?

The most common cause for canine hypercalcemia is paraneoplastic syndrome, typically associated with multicentric malignant lymphoma, anal sac adenocarcinoma, or multiple myeloma. These tumors are postulated to produce a parathyroid-like hormone (PTH-related peptides), or so-called pseudohyperparathyroidism. Hypercalcemia can also be associated with other, non-neoplastic disease, including granulomatous disease, hypoadrenocorticism (Addison's disease), and renal failure. Signalment may yield some clues. Dogs afflicted with primary hyperparathyroidism often tend to be quite geriatric (12-15 years of age), which is older than the median age of dogs that develop diseases such as lymphoma. The one established breed predilection for primary hyperparathyroidism is in Keeshonds.

10. What does an elevated serum calcium mean?

The corrected calcium (factoring in the serum albumin level, since calcium is largely protein-bound) should be calculated, or samples for determination of ionized calcium levels. As with all abnormal laboratory tests, consider repeating the test to be sure it is not an error. If hypercalcemia is confirmed (hoofbeat), search first for the “horses” (lymphoma, anal sac tumor, multiple myeloma, other malignancies) before considering “striped equids” such as primary hyperparathyroidism.

11. How is it determined whether a dog has primary hyperparathyroidism?

The most useful test is assay of serum PTH levels. With pseudohyperparathyroidism, the calcium levels are elevated because of some process occurring away from the parathyroid glands. Consequently, the parathyroid glands respond normally to the negative feedback mechanism (elevated calcium) by decreasing their output of PTH. Some laboratories can assay for both PTH and PTH-related peptide, which can be very helpful in establishing the correct pathophysiology. If PTH levels are elevated in the face of hypercalcemia, it means the glands have lost their negative feedback response. Therefore, an elevated PTH signals either primary or secondary hyperparathyroidism. Since the latter is uncommon in dogs (few dogs nowadays have such poor diets that they develop nutritional secondary hyperparathyroidism, and most dogs with renal secondary hyperparathyroidism will have eucalcemia), the finding of an elevated PTH in a hypercalcemic dog warrants a high index of suspicion for a parathyroid gland adenoma or carcinoma.

12. Can a parathyroid gland tumor be palpated in a dog?

In numerous reports no one has been able to palpate these tumors reliably.

13. How else can a parathyroid gland abnormality be examined preoperatively?

Experienced ultrasonographers visualize the parathyroid glands using a 10-MHz linear-array high-resolution transducer. It is also possible to utilize scintigraphy and angiography, but these latter two are usually impractical or not justified in a cost/benefit analysis.

14. What is the treatment for primary hyperparathyroidism? Secondary hyperparathyroidism?

With the former, it is typical for only one gland to be affected. In secondary hyperparathyroidism, by definition, all the glands are hyperplastic. Uniglandular parathyroid tumors should be surgically ablated.

15. What is the preoperative workup?

This would include a complete blood count, biochemistry screen that includes renal function parameters, electrolytes and liver enzymes, urinalysis, chest radiographs (three projections) or chest CT scan, electrocardiogram, possibly abdominal radiographs (to assess bone density in the lumbar spine, and to look for evidence of urolithiasis, nephrocalcinosis, or soft-tissue mineralization secondary to an elevated calcium/phosphorus product), and possibly abdominal ultrasonography (again to screen for urolithiasis). It is not uncommon for these patients to have some compromised renal function, either as a consequence of advanced age or due to calcium-induced tubular nephrosis and nephrocalcinosis.

16. How is hypercalcemia managed before anesthesia?

Diurese the patient with isotonic normal saline solution (0.9% NaCl) at approximately 3 times their calculated fluid maintenance requirements. Be sure to check cardiac function before administering such high fluid rates, however. The saline will promote calciuresis. If the animal has an elevated phosphorous level it may be prudent to utilize phosphate binders per os. Other drugs can be used, too, including bisphosphonates, calcitonin, mithramycin, sodium EDTA, and glucocorticoids. If renal function is compromised and the animal is azotemic or uremic, other medical interventions (such as use of antacids, loop diuretics, and bicarbonate) may be warranted, too, and in severe cases, dialysis (hemo- or peritoneal) can be utilized.

17. What are treatment options for parathyroid tumors?

The traditional treatment is surgical excision. Percutaneous ablation using alcohol injection under ultrasonographic guidance has also been reported. The advantage of surgery is to more fully visualize the tumor (if present), effect complete removal, obtain specimens for histopathology, and perform a more complete exploration in the rare instance of an ectopic parathyroid gland tumor. The advantages of alcohol ablation are shortened anesthesia time, avoidance of surgical risk, and reduced cost.

18. What is the best surgical approach?

A standard, ventral midline approach with the patient in dorsal recumbency is best. The skin, subcutaneous tissues, and platysma muscle are incised and retracted bilaterally, exposing the paired sternothyroid/sternohyoid ("strap") muscles. These are separated on the midline, and self-retaining retractors are useful for maintaining exposure. The thyroid glands are visualized adjacent to the larynx. The external parathyroid glands appear as pale, somewhat spheroid tissues at the cranial pole of the respective thyroid gland. They may be surrounded by a layer of adipose tissue. If there is a tumor, the affected gland will appear grossly larger than the contralateral parathyroid gland, and on gentle palpation may be firmed. Fortunately (and for reasons that are obscure), most reported parathyroid gland tumors affect the external glands, making them readily

apparent. However, if the two external glands appear of equal and normal size, the thyroid glands should be palpated to try and identify a tumor of the internal gland. If the tumor involves an internal gland it can be removed either by enucleation (preserving the surrounding thyroid gland) or by unilateral thyroidectomy, depending on its accessibility. External parathyroid gland tumors are gently dissected away from the thyroid gland and capsule, and the afferent blood supply ligated, clipped, or electrocoagulated while preserving the main trunk of the cranial thyroid artery. Fine-tipped, bipolar electrocautery forceps are helpful for these dissections.

19. What are explanations for absence of an obvious tumor?

The tumor may be small and hard to grossly distinguish from the normal gland, there may be an ectopic tumor, or the diagnosis of primary hyperparathyroidism may be incorrect. Of these, an ectopic tumor is most likely. The exploration must be continued into the caudal aspect of the neck and cranial mediastinum.

20. How can ectopic tissue be identified?

Preferential vital staining that occurs in hyperfunctional parathyroid glands when exposed to intravenous Methylene Blue (IV MB) dye. The reason this occurs is not well known, but parathyroid gland tissue will take on a dusky blue tone after IV MB. Hyperfunctional tissue will stain more intensely, so an abnormal gland in its normal location or an ectopic gland should be distinguishable from normal tissues.

21. Can laboratory New Methylene Blue be used in place of Methylene Blue?

NO! Methylene Blue, USP, is a sterile product packed for in vivo, intravenous use. It is *not* the same as New Methylene Blue (NMB), and NMB is neither sterile nor safe for IV administration.

22. How is Methylene Blue administered?

A dose of up to 3 mg/kg is diluted in 250 ml of 0.9% saline solution and administered at the normal intraoperative crystalloid fluid rate of approximately 10 ml/kg/hr. Staining will usually be evident within 15-20 minutes after starting the infusion. The infusion can be stopped once the abnormal tissue is identified.

23. What are the potential negative consequences of using IV MB?

- Pseudocyanosis
- Renal toxicity
- Heinz body anemia

24. What are postoperative concerns following parathyroidectomy?

- Malignant or benign histologic diagnosis
- Hypocalcemia

25. What is the cause of postoperative hypocalcemia?

When there is a uniglandular functional tumor causing a syndrome primary hyperparathyroidism/hypercalcemia, the other glands are responding appropriately to the negative feedback of high serum calcium by shutting down production and release of PTH.

26. Are the signs of hypocalcemia in the dog the same as in cats?

They are, but one interesting tidbit observed in dogs is that they may develop signs of facial pruritis.

27. How is rebound hypoparathyroidism managed?

If the hypocalcemia is persisting (months), a vitamin D analog is warranted.

BIBLIOGRAPHY

1. Berger B, Feldman EC: Primary hyperparathyroidism in dogs: 21 cases (1976-1986). *J Am Vet Med Assoc* 191:350-356, 1987.
2. Fingerhuth JM, Smeak DD: Intravenous methylene blue infusion for intraoperative identification of parathyroid gland tumors in dogs. Part III: Clinical trials and results in three dogs. *J Am Anim Hosp Assoc* 24:673-678, 1988.
3. Flanders JA: Parathyroid gland. In Slatter D, editor: *Textbook of small animal surgery*, ed 3, Philadelphia, 2002, W.B. Saunders, pp 1711-1723.
4. Long CD, Goldstein RE, Hornof WJ, et al: Percutaneous ultrasound-guided chemical parathyroid ablation for treatment of primary hyperparathyroidism in dogs. *J Am Vet Med Assoc* 215:217-221, 1999.
5. Lurye JC, Behrend EN: Endocrine tumors. *Vet Clinics North Am: Small Anim Pract* 31:1099-1101, 2001.
6. Rosol TJ: Disorders of calcium: Hypercalcemia and hypocalcemia. In DiBartola SP, editor: *Fluid therapy in small animal practice*, ed 2, Philadelphia, 2000, W.B. Saunders, pp 108-162.
7. Wisner ER, Pennick D, Biller DS, et al: High-resolution parathyroid sonography. *Vet Radiol Ultrasound* 38:462-466, 1997.

26. PULMONARY LOBECTOMY

Robin H. Holtsinger, D.V.M., Dip. A.C.V.S.

1. List the indications for pulmonary lobectomy in the dog and cat.

- Primary pulmonary neoplasia
- Lung abscesses
- Pneumothorax resulting from bullae or cysts
- Severe pulmonary trauma
- Lung lobe torsion

2. What surgical approaches are commonly used for pulmonary lobectomy?

- Lateral intercostal thoracotomy
- Median sternotomy

3. What are the advantages and disadvantages of each of these approaches?

- Lateral thoracotomy allows access to a limited (specific) region of the thorax, whereas median sternotomy allows greater exposure to the entire thoracic cavity.
- Lateral thoracotomy is preferable to median sternotomy when access to the hilar or dorsal thoracic regions is required.
- Both approaches carry similar rates of postoperative morbidity and compromise to the patient's vital capacity.

4. Which intercostal space is most commonly chosen for lateral thoracotomy to perform pulmonary lobectomy?

The affected lung lobes are most commonly approached through a lateral 5th or 6th intercostal space thoracotomy; it allows the best access to the hilar region of all lung lobes. When in doubt, one should choose the more caudal space because ribs are more readily retracted cranially than caudally.

5. What two methods are most commonly used to perform pulmonary lobectomy?

1. Conventional lobectomy (isolation and transection of the airway and vasculature)
2. Use of surgical stapling equipment

6. What are pulmonary ligaments and why are they important?

Pleural reflections that attach the caudal lung lobes to the caudal mediastinum and diaphragm. Incision of these avascular ligaments facilitates mobilization of the lung lobes and exposure of the hilus.

7. How is a conventional pulmonary lobectomy performed?

The hilar region is approached and the bronchus identified by palpation and dissection. The pulmonary artery is isolated with right-angle forceps and triple-ligated, then divided between the distal two ligatures. The lung lobe is then retracted dorsally, and the pulmonary vein is isolated ventromedial to the bronchus and ligated and divided as the artery. The bronchus is then isolated and double-clamped with vascular forceps. It is transected leaving a 3- to 5-mm stump. Multiple overlapping interrupted horizontal mattress sutures are placed across the stump. The stump is then oversewn with a simple continuous pattern (use of a tapered needle and fine suture material decreases air leakage from needle passage sites).

8. How much lung tissue can be removed in the dog without compromising the animal?

Half (50%) of total lung mass. Because of its relatively smaller volume, the entire left lung can be removed if the right side is healthy. Conversely, acute removal of the entire right side is likely to be fatal, although staged excision of a greater volume may be possible.

9. Which of the currently available surgical stapling equipment is most useful for pulmonary lobectomy?

Most commonly used is the TA 30 linear vascular stapling device (United States Surgical Corporation), which fires a triple row of overlapping 2.8-mm staples, greatly speeding and simplifying lung lobectomy. The numeric designation refers to the length in millimeters of the staple row placed after discharge. The staples usually occlude the pulmonary vessels satisfactorily, but occasionally a residual leak from the bronchus necessitates hand suturing.

10. How is pulmonary lobectomy performed by stapling?

The tissue to be excised is placed in the jaws of the stapler, and they are closed. The approximating lever is gently closed to the desired degree of tissue compression. The safety catch is released, and the trigger is fired until it locks into the handle, sealing the tissue with staples. The edge of the stapling device is then used as a cutting guide for a blade to transect the tissue distal to the rows of staples. The jaws are released, and the instrument is removed. The stump is inspected closely for leakage. Additional sutures can be placed as needed.

11. When is partial lung lobectomy preferable to total lobectomy?

- Peripheral lobar lesions (such as pulmonary blebs or bullae)
- Tumor metastasis where complete lobectomy is not necessary

12. Name two methods of performing partial pulmonary lobectomy.

1. Surgical stapling using the TA 30 autostapler
2. Conventional partial lobectomy via a row of overlapping interrupted horizontal mattress sutures and a simple continuous oversew with fine monofilament absorbable sutures on a tapered needle

13. What are the advantages of the stapling technique in partial pulmonary lobectomy?

- Quicker
- Requires less tissue manipulation
- Results in less air leakage than hand-sewn partial lobectomy

14. After completion of either partial or complete pulmonary lobectomy, what steps are taken to ensure an uneventful postoperative course?

- The thorax is filled with warmed sterile saline and the surgical site evaluated during positive-pressure ventilation for air leakage (particularly from the bronchial stump).
- A chest tube is always placed before closure.
- Chest tubes are aspirated frequently (every 2-4 hours), and the amount of air is quantitated.
- Chest tubes are generally removed in 24-48 hours if air is not accumulating in the pleural space postoperatively.

15. When are most postoperative complications seen after pulmonary lobectomy?

Most occur within the critical 24-hour period after thoracotomy.

16. List the most common postoperative problems.

- Hypoventilation
- Hypoxemia
- Hypothermia
- Pain

17. What postoperative monitoring techniques are particularly helpful after lobectomy?

- Arterial blood gas measurement
- Respirometer to evaluate tidal volume
- Central venous pressure measurement
- Pulse oximetry
- Capnography

18. What does a PaO_2 of <60 mm Hg suggest in a postlobectomy patient?

A serious problem; supplemental oxygen or positive end-expiratory pressure therapy may be required.

19. When is surgical reexploration necessary postlobectomy?

When there is continuous leakage of air resulting from inadequate closure of the bronchial stump or a tear in the pulmonary parenchyma (>500 ml of air per 24 hours), or significant ongoing hemorrhage is observed. It is also important to rule out the primary incision and the chest tube as potential sources of air leakage before surgery is repeated.

20. What is the prognosis for a dog with a pulmonary abscess associated with chronic pneumonia?

Good, if the patient survives the critical perioperative period. There is a 20% perioperative mortality rate, a 50% rate of resolution with surgery, and a 25% rate of recurrent or unresolved pneumonia.

21. What are the most common primary pulmonary neoplasms in the dog?

Pulmonary adenocarcinomas and alveolar carcinomas comprise 95% of primary lung tumors.

22. What is the prognosis for a dog with a primary neoplasm after pulmonary lobectomy?

In patients in which complete excision has been performed and whose lymph nodes are free of tumor, the median survival time is approximately 1 year. If there has already been spread of tumor to the regional nodes, a median survival time of 2-3 months may be expected.

23. What is the rationale for considering patients for pulmonary metastectomy via partial lobectomy?

That gross metastatic disease in the lungs is poorly responsive to chemotherapy and immunotherapy.

24. Which lung lobe is most frequently involved in lung lobe torsion?

The right middle lung lobe.

25. What is the treatment of choice for this condition?

Lateral thoracotomy and lobectomy in situ is recommended to prevent the release of sequestered endotoxin and other vasoactive substances into the systemic circulation.

26. In cases of spontaneous pneumothorax, what is the most commonly reported histopathologic finding that causes the clinical signs?

Bullous emphysema, resulting in rupture of a bleb or bulla and accumulation of air in the pleural space. Other reported associated conditions include heartworm disease (thromboembolic events), neoplasia, and pneumonia.

27. What is the prognosis for dogs with spontaneous pneumothorax?

Guarded. Recurrence rates for dogs treated conservatively (thoracocentesis or tube thoracostomy) approach $\geq 80\%$, whereas those treated surgically have a 25% recurrence rate (other areas of the lung may develop bullae that subsequently rupture).

BIBLIOGRAPHY

1. Fossum TW: Surgery of the lower respiratory system: Lungs and thoracic wall. In Fossum TW, editor: *Small animal surgery*, ed 2, St Louis, 2002, Mosby, pp 760-788.
2. Holsinger RH, Beale BS, Bellah JR: Spontaneous pneumothorax in the dog: A retrospective analysis of 21 cases. *J Am Anim Hosp Assoc* 29:195-210, 1993.
3. Murphy ST: Pulmonary lobectomy in the management of pneumonia in five cats. *J Sm Anim Pract* 38:159-162, 1997.
4. Neath PJ: Lung lobe torsion in dogs: 22 cases (1981-1999). *J Am Vet Med Assoc* 217:1041-104, 2000.
5. Nelson WA: Lungs. In Slatter D, editor: *Textbook of small animal surgery*, ed 3, Philadelphia, 2002, W.B. Saunders, pp 880-888.
6. O'Brien MG, Straw RC, Withrow SJ: Resection of pulmonary metastases in canine osteosarcoma: 36 cases (1983-1992). *Vet Surg* 22:105-109, 1993.
7. Puerto D: Surgical and nonsurgical management and risk factors for spontaneous pneumothorax in dogs. *J Am Vet Med Assoc* 220:1670-1674, 2002.

27. CHYLOTHORAX

Dianne Dunning, D.V.M., M.S., Dip. A.C.V.S.

1. What is chyle?

The milky fluid that is taken up by the lacteals from the digested food in the intestine. It consists of droplets of triglyceride fat (chylomicrons) and typically contains $>80\%$ lymphocytes in a stable emulsion. Normally, it passes into the veins by the thoracic duct, becoming mixed with blood.

2. What constitutes a chylous effusion?

A chylous effusion develops when chyle from the cisterna chyli–thoracic duct system gains access to the abdominal or (more commonly) pleural space.

Characteristics of Chylous Effusion

PARAMETER	FINDING
Color	White-to-pink, forms a cream layer when left to stand
Clarity	Opaque; remains clear when centrifuged
Specific gravity	1.019–1.050
Protein content	2.5–4.0 g/dl
Chylomicrons	Present
Total WBC/ μ l	1650–24,420 μ /l
Predominant cell type	Lymphocytes or neutrophils
Triglyceride content	>Serum
Cholesterol content	Serum
Sudanophilic fat globules	Present
Ether clearance	Clears

WBC; White blood cells.

3. What is the cisterna chyli and where is it located in the dog and cat?

The thoracic duct is a cranial continuation of the cisterna chyli, which is an elongated saccular reservoir receiving lymph from the lumbar and mesenteric lymphatic trunks. In the dog, the cisternal chyli is sublumbar to vertebrae L1-L4, to the right of the dorsal aspect of the aorta, and is bordered laterally by the crura of the diaphragm. In the cat, the cisterna chyli is located ventral to T13-L4 and is bipartite with a large saccular portion dorsal to the aorta and a plexiform portion ventral to the aorta.

4. List common conditions associated with chylothorax.

- Idiopathic
- Thoracic duct ectasia
- Thoracic duct rupture
- Cranial vena cava obstruction
- Heartworm disease
- Restrictive pericarditis
- Cardiomyopathy
- Neoplasia (mediastinal lymphoma)
- Lung lobe torsion
- Diaphragmatic hernia
- Fungal pulmonary infections (blastomycosis)
- Long-term jugular catheter use

5. What are possible causes of chylothorax?

The exact etiology of chylothorax is unknown. Chylothorax may be secondary to conditions that cause obstruction of the thoracic duct or prevent lymph flow to venous circulation, leading to lymphatic hypertension, dilation, and subsequent transmural leakage of chyle. Experimental and clinical studies in dogs with idiopathic chylothorax reveal lymphangiectasia (dilation) of the mediastinal and pleural lymphatics consistent with aberrant lymphatic flow or obstruction.

6. Which breeds are at risk for chylothorax?

Typical signalment includes a middle-aged to older animal of any breed. Afghans, Sheba Inus, Siamese, and Himalayans appear to have an increased risk. Sheba Inus may present early, at <1 year of age.

7. What is the typical history for a dog or cat with chylothorax?

A vague history of coughing refractory to empiric medical management before the onset of respiratory distress. Coughing is caused by the irritation of the pleural cavity by chylous effusion.

8. Describe the typical presenting signs.

The most common presentation is dyspnea. Increased bronchovesicular sounds may be auscultated dorsally, with absent heart and lung sounds present ventrally. In addition to compromised respiration, chronic chylothorax may also result in the debilitation of the animal because of the loss of large amounts of proteins, fats, fat-soluble vitamins, and lymphocytes into the thoracic cavity. Common electrolyte abnormalities include hyperkalemia and hyponatremia.

9. How is the diagnosis of chylothorax best established?

Diagnosis is suspected based on auscultation of dull respiratory sounds in a dyspneic animal and may be confirmed via thoracocentesis and analysis of the fluid. Given the multitude of diseases associated with chylothorax, further diagnostic evaluations, including radiography, ultrasonography, fluid culture and sensitivity, and echocardiography, are recommended to identify an underlying primary disease condition. If no underlying pathology is identified, the diagnosis of idiopathic chylothorax is made.

10. Discuss the medical therapy for idiopathic chylothorax.

The goal is to provide for the nutritional and metabolic needs of the patient until the effusion resolves spontaneously. The main components of medical management are thoracocentesis and low-fat diet.

- Pleural drainage—alleviates signs of respiratory distress
- Dietary management:

Low-fat diets reduce the lipid content of the effusion, but do not seem to decrease the volume.

Medium-chain triglycerides (MCT) may be used to supplement the caloric content of the low-fat diet and are directly absorbed into the venous system.

- Total parenteral nutrition (TPN)—decreases the flow of chyle through the thoracic duct by the complete bypass of gastrointestinal tract
- Pharmaceuticals
 - Diuretics (furosemide) are not effective, may lead to dehydration, and are not recommended.

Steroids may decrease inflammation and pleuritis, enabling more effective fluid resorption and prevent fluid formation; however, no scientific evidence is available to support this assumption.

11. What is rutin?

A benzopyrone compound extracted from the fruit of the Brazilian Fava D'Anta (Dimorphandra) tree. In humans, it is used with mixed success in medical management of lymphedema associated with axillary lymph node extraction necessitated by metastatic breast cancer and elephantiasis caused by filarial disease. The overall conclusion within the human literature regarding the use of rutin in lymphedema is that it is safe, of variable effectiveness, but slow to work (months to years). Successful treatment of feline patients has been recently reported. Currently, there are two types of benzopyrones therapeutically in use in human and veterinary medicine: coumarin derivatives (benzoxypyrones) and flavone derivatives (benzoxypyrones). Rutin is a flavone derivative and available as a nutraceutical, sometimes referred to as a bioflavonoid.

12. List the proposed mechanisms of action of rutin and benzopyrone compounds.

- Reduces leakage from blood vessels
- Increases protein removal by lymphatic vessels

- Increases phagocytosis via stimulation of macrophages
- Increases number of macrophages in tissues
- Increases proteolysis and removal from tissues

13. When are animals with idiopathic chylothorax considered surgical candidates?

Absolute indications for surgery have not been established in veterinary medicine. However, surgery is usually considered if a patient fails to respond to medical management after 10-14 days. Other indications for surgery include a loss of chyle >20 ml/kg/day over a 5-day period or if the animal displays severe protein-calorie malnutrition and hypoproteinemia.

14. List the surgical options for chylothorax.

- Thoracic duct ligation
- Pleurodesis
- Active pleurovenous and pleuroperitoneal shunting
- Passive pleuroperitoneal shunting
- Omental pedicle drainage

15. What is the difference in surgical approaches between dogs and cats with chylous effusion?

Chyle is transported from the intestines to the venous system via the thoracic duct on the right side in dogs and on the left side of the thoracic cavity in cats. Because of the anatomic differences in location, the thoracic duct is approached through a right thoracotomy in dogs and a left thoracotomy in cats, at the 10th or 11th intercostal space. An abdominal approach is also described for cats.

16. What does thoracic duct ligation involve?

Some authors advocate identification and dissection of the thoracic duct and all its branches; others recommend en bloc ligation of mediastinal tissues dorsal to aorta.

17. How is successful thoracic duct surgery defined?

Complete resolution of the chylous effusion.

18. What is the success rate of thoracic duct ligation?

For dogs and cats, 20-60%, with more recent studies quoting 59% for dogs and 53% for cats with idiopathic chylous effusion. Long-term follow-up revealed recurrence of the effusion in two of 16 dogs, 5 years after successful surgical ligation of the thoracic duct, so initial "successful" results should be viewed with caution.

19. What preoperative and postoperative studies are required for thoracic duct ligation?

Preoperative and postoperative positive contrast lymphangiography. However, immediate postoperational ligation studies must be carefully interpreted as dissection of the tissues around the duct without ligation has been shown to impair lymph flow and thus may be a deceptive method for determining complete duct ligation.

20. How is Methylene Blue used in surgery to delineate the thoracic duct and ensure complete ligation?

The dye (0.5-1.0 ml) is injected into an adjacent mesenteric lymphatic or lymph node that is then picked up by the thoracic duct. Complete ligation is confirmed when there is no lymphatic drainage into the chest via the thoracic duct or any of its tributaries.

21. What is pleurodesis?

A method of treating pleural effusion by inducing diffuse adhesions between parietal and visceral pleura.

22. How is pleurodesis performed?

1. Chemical pleurodesis uses agents such as tetracycline, quinacrine hydrochloride, bleomycin, fluorouracil, and talc. Because of its safety and effectiveness, tetracycline has been the drug of choice used in both veterinary and human medicine for many years. But as a result of its decreasing availability, alternative methods of chemical pleurodesis, such as talc, are under investigation.
2. Mechanical pleurodesis is performed by rubbing a dry gauze sponge on the parietal pleurae.

23. What is the difference between active and passive shunts?

- Active pleurovenous and pleuroperitoneal shunts relocate fluid via negative pressure created by a manual pump into a large abdominal vein or the peritoneal cavity, where it is absorbed. The inflow tube is placed in thorax, which is connected to a pump chamber placed subcutaneously over a rib. The outflow tube is placed in a large abdominal vein (such as the caudal vena cava or azygous) or free floating within the abdominal cavity.
- Passive pleuroperitoneal shunts rely on gravity to move fluid from the pleural space to the peritoneal cavity via fenestrations in the diaphragm. Silastic mesh implants are most commonly employed; however, long-term patency may be compromised because of adherence of liver or omentum.

24. When are shunts contraindicated?

- All shunting techniques are contraindicated with sepsis.
- Most shunting techniques are not effective in cats because of their small size.
- Pleuroperitoneal shunts have been shown to be ineffective when there are disease processes present that impair absorption from the peritoneal cavity, such as right-sided heart failure or diffuse lymphatic disease.

25. How is the omentum used to treat chylothorax?

An omental pedicle is advanced into the thoracic cavity for a physiologic drain and prevention of chyle accumulation via its adherent and granulation properties.

26. Why would anyone ever want to peel a lung?

Peeling refers to decortication of a lung lobe, a process performed when restrictive or constrictive pleuritis exists, a condition seen more commonly in cats than dogs. Decortication involves the removal of the fibrous adhesions coating the surface of the lung, restricting its expansion and limiting air exchange. This procedure is associated with severe hemorrhage, persistent pneumothorax, and a high incidence of morbidity and mortality.

27. Can one treat chylothorax with Superglue?

Isobutyl 2-cyanoacrylate (Superglue) is combined with positive contrast agent injected through a catheter in a mesenteric lymphatic duct. Fluoroscopic monitoring is performed during embolization to prevent excessive amounts of this embolic compound from entering the vena cava. Complete obstruction of thoracic duct has been reported in the experimental and clinical setting, eliminating the need for a thoracotomy.

28. What are the complications that occur after thoracic duct ligation and embolization?

Recurrence of the original effusion or the appearance of a persistent nonchylous effusion. Recurrence of the chylous effusion is associated with the incomplete ligation of the thoracic duct or with the development of alternate pathways of lymph drainage within the thoracic and abdominal cavities. The development of a nonchylous effusion after thoracic duct ligation is a direct result of the inflammation associated with the residual pleuritis.

CONTROVERSY**29. Is surgery a reasonable treatment for animals with idiopathic chylothorax?**

There is considerable debate whether any animal is a surgical candidate, given the multitude of primary disease conditions associated with chylothorax, the relatively low success rate (approximately 60%) with thoracic duct ligation, and the potential of recurrence because of the extensive arborization of the lymphatic system. Some clinicians advocate only medical management for the treatment for idiopathic chylous effusion. Given the sometimes vague history and late presentation of clinical signs, however, early surgical intervention has been proposed as a means to prevent constrictive pleuritis, to which cats seem particularly sensitive. With chronic effusion, cats develop severe constrictive pleural fibrosis that compromises pulmonary function with chronic effusion from the irritative effects of chyle.

BIBLIOGRAPHY

1. Birchard SJ, Smeak DD: Treatment of idiopathic chylothorax in dogs and cats. *J Am Vet Med Assoc.* 212:652-657, 1998.
2. Hawkins EC, Fossum TW: Medical and surgical management of pleural effusion. In: Keen BW, Lehmkuhl LB, editors: *Kirk's current veterinary therapy XIII*, Philadelphia, 2000, W.B. Saunders, pp 819-825.
3. Jerram RM, Fossum TW: Efficacy of mechanical abrasion and talc slurry as methods of pleurodesis in normal dogs. *Vet Surg* 28:322-332, 1999.
4. Kovak JR, Ludwig LL: Use of thoracoscopy to determine the etiology of pleural effusion in dogs and cats: 18 cases (1998-2001). *J Am Vet Med Assoc* 221:990-994, 2002.
5. LaFond E, Weinrich WE: Omentalization of the thorax for treatment of idiopathic chylothorax with constrictive pleuritis in a cat. *J Am Anim Hosp Assoc* 38:74-78, 2002.
6. Monnet E: Pleura and pleural space. In Slatter D, editor: *Textbook of small animal surgery*, ed 3, Philadelphia, 2003, W.B. Saunders, pp 387-405.
7. Smeak DD, Birchard SJ: Treatment of chronic pleural effusion with pleuroperitoneal shunts in dogs: 14 cases (1985-1999). *J Am Vet Med Assoc* 219:1590-1597.
8. Thompson MS, Cohn LA, Jordan RC: Use of rutin for medical management of idiopathic chylothorax in cats. *J Am Vet Med Assoc* 215:345-348, 1999.
9. Williams JM, Niles JD: Use of omentum as a physiologic drain for treatment of chylothorax in a dog. *Vet Surg* 28:61-65, 1999.

28. THORACIC WALL RESECTION AND RECONSTRUCTION

D. Michael Tillson, D.V.M., M.S., Dip. A.C.V.S.

1. List the indications for thoracic wall reconstruction.

- En bloc resection of neoplastic diseases
- En bloc resection for chronic infections (bacterial or mycotic)
- Severe chest wall trauma
- Congenital defects

2. What is en bloc resection?

Removal of large portions of tissues without regard to tissue planes, intralesional dissection, or preservation of structures. When a chest wall mass is removed en bloc, the mass is removed with the surrounding tissues to achieve a clean surgical margin. This includes the skin, superficial and deep muscle layers, involved ribs and a rib cranial and caudal to the mass, intercostal muscles, and the pleura. Extension of the disease into the thoracic cavity may result in adhesions or local tumor metastasis requiring débridement or removal of pulmonary tissue as well.

3. Which tumors are most commonly associated with the thoracic wall?

- Osteosarcoma
- Chondrosarcoma

4. Which of these tumors has a better prognosis?

Chondrosarcoma (10.7 months versus 3.3 months for osteosarcoma).

5. State the goals of thoracic wall reconstruction.

- Restoration of thoracic cavity stability
- Creation of an air-tight cavity

6. Why is restoration of thoracic wall stability important?

Respiration involves active expansion of the thoracic wall and diaphragm. This action enlarges the thoracic cavity and creates a lower intrathoracic pressure. This pressure differential allows air movement into the lungs and alveoli. Unstable chest wall conditions (paradoxical chest wall movement) compromise respiration.

7. List several options for thoracic wall reconstruction.

- Primary closure with autogenous tissues
- Diaphragmatic advancement
- Reconstruction using prosthetic materials

8. Are there limits to the size of an en bloc resection?

Resection $\leq$ 6 ribs.

9. List the advantages and disadvantages using autogenous tissues for thoracic wall closure.

ADVANTAGES	DISADVANTAGES
Fewer complications	Increased surgery and anesthesia time
Low cost	Reduced margins because of fear of incomplete closure
Use of viable muscle tissues	Inadequate resection and contamination of flap tissues

10. What muscles are available for muscle flap elevation?

Although any of the thoracic wall muscles can be used for wound reconstruction, the latissimus dorsi muscle is preferred. The latissimus dorsi muscle is triangular, with the broad base originating from thoracolumbar fascia and the last ribs. Although some of the blood supply is ligated in raising the flap, the muscle can survive on the cranial vascular supply. The muscle can be released and rotated ventrally to close large defects.

11. What is diaphragmatic advancement?

Diaphragmatic advancement is the release and cranial movement of the diaphragmatic edge (crus). This repositioning practically changes the defect resulting from mass resection from a defect in the thoracic wall to an abdominal wall defect.

12. How does diaphragmatic advancement play a role in thoracic wall reconstruction?

It allows the surgeon to perform a technically simpler procedure than either prosthetic mesh implantation or muscle flap elevation and advancement.

13. List the advantages and the disadvantages in performing a diaphragmatic advancement for the repair of a chest wall defect.

ADVANTAGES	DISADVANTAGES
Technical ease Autogenous tissue Basic instrumentation Good cosmesis	Decrease in thoracic cavity Decrease in tidal volume and lung capacity

14. Can diaphragmatic advancement be used to convert any thoracic wall defect?

No. The diaphragm can be advanced only a certain distance without compromising respiratory function. A general guideline is diaphragmatic advancement can be used in resection of the caudal thoracic wall (ribs 9 to 13).

15. What synthetic materials can be used in thoracic wall reconstruction?

Polypropylene and polyethylene, nonreactive, nonabsorbable materials that maintain a high tensile strength, which are woven into mesh sheets. The open weave allows for ingrowth of fibrous tissue into the mesh. The inherent rigidity of the meshes and the ingrowth of fibrous tissue into the mesh weave help to restore chest wall stability. The primary disadvantages of the synthetic meshes are cost of the material and handling qualities. Closure of large wounds using combinations of mesh materials and supportive structures (plastic spinal plates, autogenous rib grafts, or molded methyl methacrylate) is reported in the veterinary literature. Other materials, including Silastic sheets, Dacron, and polytetrafluoroethylene (PTFE) patches, have been used to close thoracic wall defects. The flexible nature of these materials makes them less effective in reestablishing the rigidity of the chest wall unless combined with other materials.

A new option for reconstructing thoracic wall defects is the acellular collagen sheet (e.g., Biosyt SIS). Available in single and multiple layers, these products provide a biologic matrix for ingrowth of surrounding tissues. Although their flexibility when moistened can make handling difficult, acellular collagen sheets offer another option for sealing large thoracic wounds.

16. How is the mesh used?

After the mesh is correctly sized, it is sutured in place using simple interrupted or mattress-type sutures (monofilament, nonabsorbable). In closing thoracic wall defects, mesh is secured to the dorsal and ventral ribs using circumcostal sutures cranially and caudally and mattress sutures in the intercostal spaces. Care must be taken to avoid damaging the intercostal vascular structures. Any locally available soft tissues are used to cover the mesh and allow for final wound closure. Some surgeons cover both sides of mesh with vascular tissue to decrease adhesion formation and increase the chances of viable skin coverage. The omentum is the most widely described tissue used for this purpose. Cutting polyethylene mesh with electrocautery is reported to seal the edges, allowing for suture placement closer to the mesh edge.

17. How is omentum used to cover the implanted mesh?

1. A paracostal incision is made, and the abdomen is entered with a flank approach. The omentum is grasped and pulled into the subcutaneous tissues. A subcutaneous tunnel is created to allow the omentum to be advanced to the thoracic wall defect. The omentum is then placed over and around the mesh and sutured in place.
2. A small diaphragmatic incision is created for passage of the omentum. This approach requires an abdominal incision because gentle manipulation is used to maintain omental blood supply.

In both cases, minimal closure is performed to avoid placing sutures around or through major ommental vessels, and herniation is possible.

18. Are infections common after the implantation of synthetic materials?

No.

19. What routine precautions should be taken for prosthetic mesh implantation?

- Perioperative administration of a broad-spectrum antibiotic
- Débridement of the surgical field before prosthetic implantation
- Wound closure with elimination of dead space
- Limited use of drains in the postoperative period
- Reduced exposure of the mesh to the environment before implantation

BIBLIOGRAPHY

1. Aronsohn M: Diaphragmatic advancement for reconstruction of the caudal thoracic wall. In Bojrab MJ, editor: *Current techniques in small animal surgery*, Baltimore, 1996, Williams & Wilkins.
2. Bowman KLT, Birchard SJ: Complications associated with the implantation of polypropylene mesh in dogs and cats: A retrospective study of 21 cases (1984-1996). *J Am Anim Hosp Assoc* 34:225-233, 1998.
3. Johnson KA: Methylmethacrylate and polypropylene mesh for reconstruction of a thoracic wall defect. *Vet Comp Orthop Traumatol* 6:62-65, 1993.
4. Matthiesen DT, Clark GN: En bloc resection of primary rib tumors in 40 dogs. *Vet Surg* 21:201-204, 1992.

29. PATENT DUCTUS ARTERIOSUS

Joanne N. Franks, D.V.M., Dip. A.C.V.S.

1. What is the ductus arteriosus?

A normal fetal blood vessel connecting the main pulmonary artery and the aorta. The vessel allows shunting of blood away from the fetal lungs, into the systemic circulation, and normally closes shortly after birth.

2. What triggers the shunt to close?

At birth, a sudden increase in oxygen tension in the systemic circulation leads to smooth muscle contraction in the vessel wall, resulting in a physiologic closure. Over time fibrosis occurs, creating the ligamentum arteriosum.

3. What are the consequences of the ductus arteriosus remaining patent?

The shunt allows blood to circulate from the aorta to the pulmonary artery, causing pulmonary overcirculation and cardiac overload.

4. Describe the cardiac effects of a PDA.

Volume overload to the left side of the heart causes left ventricular dilation, stretching of the mitral annulus, and mitral regurgitation.

5. What happens if a PDA is uncorrected?

Mitral regurgitation worsens the left-sided volume overload, resulting in eventual congestive heart failure, pulmonary edema, and death. Of dogs with uncorrected PDAs, 70% die of

congestive heart failure and arrhythmias before a year of age, although another recent study found 40% of dogs were older than 1 year at initial presentation to a referral hospital.

6. Describe a “reverse” PDA.

In a reverse PDA, blood is shunted from the right side (pulmonary artery) to the left side (aorta).

7. Why do reverse PDAs develop?

Reverse PDAs may be congenital (persistent pulmonary hypertension after birth) or acquired. A left-to-right PDA may reverse over time because of secondary changes in the pulmonary vasculature resulting in pulmonary hypertension. Chronic increased pulmonary blood flow causes medial hypertrophy and intimal proliferation, narrowing the small pulmonary vessels. Vascular compliance decreases, resistance increases, and pulmonary hypertension develops. This leads to higher pressure on the pulmonary side of the shunt, and the flow through the PDA changes to right-to-left.

8. Are reverse PDAs common?

No. The reported incidence ranges from 1% to 6% of PDAs.

9. Diagram the circulatory pathways of left-to-right and right-to-left PDAs.

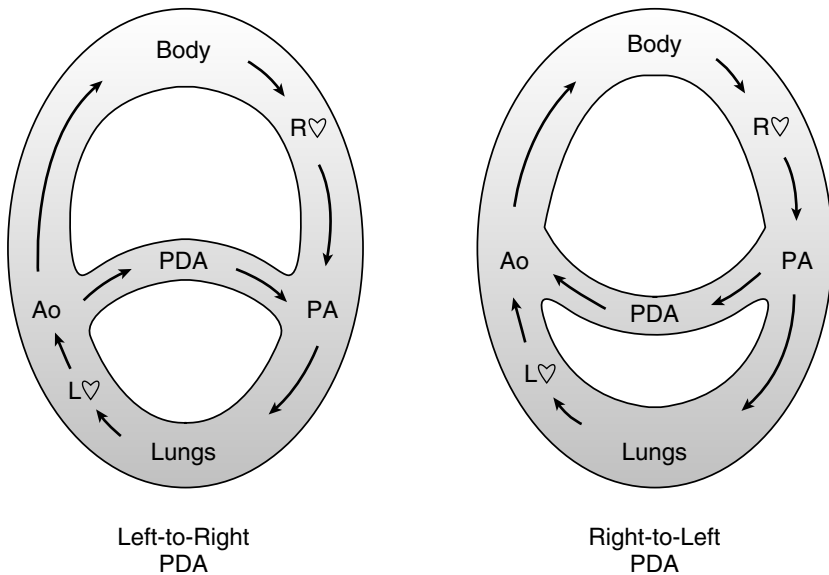


Figure 29-1 Schematic illustration of the circulatory pathways of left-to-right and right-to-left patent ductus arteriosus.

10. Name the breeds that are predisposed to PDA.

German shepherd, Cavalier King Charles spaniel, Maltese, Pomeranian, Sheltie, English springer spaniel, keeshonden, bichon frises, miniature and toy poodle, Yorkshire terrier, border collie.

11. Contrast clinical signs associated with standard and reverse PDAs.

Young animals with left-to-right shunts are usually asymptomatic, and the condition is detected on a routine physical exam. In older animals, signs are referable to cardiac enlargement or

congestive heart failure: cough, exercise intolerance, and dyspnea. Clinical signs associated with a reverse PDA include exercise intolerance, hindlimb weakness, collapse, lethargy, and seizures.

12. Describe physical exam findings for a dog with a PDA.

Normal general appearance, characteristic continuous “machinery” murmur over the left heart base, palpable cardiac thrill, hyperkinetic (“bounding”) femoral pulses, due to a large gradient between normal or high systolic followed by low diastolic pressures.

13. What are clinical abnormalities associated with a reverse PDA?

Differential cyanosis, hypoxemia. Dogs may have a systolic murmur or none.

14. What is differential cyanosis and why does it occur?

Cyanosis in the rear limb toenail beds and prepuce or vulva, but the oral mucous membranes are normal. The ductus is anatomically located caudal to the origin of the brachycephalic trunk and left subclavian arteries. Therefore oxygenated and nonoxygenated blood mix in the descending aorta and are delivered to the caudal part of the body, but the head and neck receive oxygenated blood.

15. What is the most common laboratory abnormality in patients with a reverse PDA and why? What are the consequences of the abnormality?

Polycythemia. Chronic hypoxemia stimulates increased erythropoietin levels. Polycythemia causes hyperviscosity and sludging of blood, and poor oxygen delivery to capillary beds.

16. List the diagnostic tests that may be used to confirm the diagnosis of standard or reverse PDA, and describe the most common abnormalities associated with each.

- Thoracic radiography: cardiomegaly, left atrial and ventricular enlargement, pulmonary overcirculation, dilation of the descending aorta on the dorsoventral view. A reverse PDA shows biventricular enlargement, dilated main pulmonary artery, and enlarged and tortuous lobar pulmonary arteries.
- Electrocardiography: tall R waves (>2.5 mV), deep Q waves, and wide P waves. Atrial fibrillation in advanced cases.
- Echocardiography: left ventricular dilation and hypertrophy, left atrial enlargement, pulmonary artery dilation, increased aortic ejection velocity, mitral regurgitation. Concurrent cardiac defects were found in 10% of cases. With a reverse PDA there will be right ventricular dilation and turbulent flow in the pulmonary artery as seen with Doppler sonography.

17. What is the “saline bubble” test?

A diagnostic procedure that assists in diagnosis of a reverse PDA. While the descending aorta is visualized echocardiographically, saline is injected into a peripheral vein. If a right-to-left shunt is present, bubbles (which would normally be dispersed in the pulmonary vasculature) will be visualized in the aorta.

18. How can PDAs be treated?

- Dissection and ligation via thoracotomy—most common
- Ligation and division via thoracotomy—performed due to ductal rupture during attempted ligation, or to treat recanalization
- Hemoclip occlusion via thoracotomy
- Intravascular coil occlusion

19. Describe ligation via thoracotomy.

A left fourth-space intercostal thoracotomy is performed. The vagus nerve is identified, dissected, and retracted. The ductus is identified and blunt dissection with a right-angle forceps

is used to isolate the vessel. A loop of silk or monofilament nonabsorbable suture is passed medial to the ductus and divided to create two ligatures. Each ligature is tied, aortic side first. Alternatively, one or more hemoclips can be used to occlude the ductus without the need to perform dissection around the medial wall.

20. What is the Jackson-Henderson ligation technique?

This technique allows ligation of the PDA without dissecting the medial side. The goal is to prevent hemorrhage from the medial wall of the ductus. The mediastinal pleura dorsal to the aorta is incised and dissection is performed over and around the right (medial) side of the aorta and aortic arch. An instrument is passed from ventral to dorsal under the right side of the aorta cranial to the ductus, and a loop of suture is drawn around the aorta. The instrument is then passed in the same direction just caudal to the ductus. The ends of the suture dorsal to the aorta are pulled around the aorta, to engage the medial aspect of the ductus between the aorta and pulmonary artery. The suture is divided and the PDA is double ligated. In a recent study, there was no significant difference between the two surgical techniques in terms of survival, occurrence of hemorrhage (8.3% as compared to 12.2% for standard ligation), or residual shunting.

21. What are the potential complications of surgery?

Intraoperative hemorrhage, residual ductal flow, and recanalization of the ductus postoperatively. Postoperative rupture of an aortic aneurysm has also been reported, as have cardiac arrest, wound seroma, atrial fibrillation, pneumothorax, pronounced Branham's reflex, chylothorax, laryngeal paralysis, iatrogenic lung wound, acute heart failure, and transient ventricular arrhythmias.

22. What are the clinical features of the most common complications?

- Hemorrhage due to rupture of the ductus during dissection is the most serious complication, occurring in 6-12% of dogs. Rapid exsanguination and death can occur, as seen in 1/64 (1.6%) of dogs in one study and 3% in another study. Risk of hemorrhage decreases with surgeon experience, careful dissection, and delicate tissue handling. Small ruptures may seal with digital pressure, but further dissection should not be performed. Larger ruptures require occlusion with vascular clamps and pledget-buttressed mattress suture repair or ductal division. The risk of hemorrhage with hemoclip occlusion is the same as with dissection and ligation. Some authors advocate the Jackson-Henderson ligation technique to avoid medial dissection, or preplacement of Rummel tourniquets around the vena cava, descending aorta, and brachiocephalic trunk in case of hemorrhage.
- Persistent ductal flow can occur from incomplete occlusion. The incidence in a recent study, as identified by color flow Doppler, was 23/51 (45%) for surgical ligation and 5/9 (55%) for coil occlusion. Residual flow may be clinically insignificant.
- Recanalization is reported to occur in an estimated 1-2% of ligations. Usually ductal flow is hemodynamically insignificant and clinical signs are not seen. Recanalization was not reported with hemoclip occlusion; however, one patient had incomplete occlusion at the time of surgery.

23. What is the Branham reflex?

Arterial hypertension and bradycardia seen immediately after ligation of the PDA due to a rapid increase in systemic blood flow.

24. Describe intravascular coil occlusion and potential complications.

Under general anesthesia, a femoral artery is catheterized to allow induction of the coil delivery system. One or more coils are fluoroscopically guided to the ductus and carefully deployed to engage the vessel walls. Occlusion is confirmed with arteriography. Potential complications include coil embolization (descending aorta or pulmonary artery), partial aortic deployment, femoral artery hemorrhage, and hemolysis.

25. What are advantages and disadvantages of intravascular coils?**Advantages:**

- Minimally invasive procedure
- Avoidance of thoracotomy, associated postoperative intensive care, and possible prolonged hospitalization
- Less postoperative pain than with thoracotomy
- Decreased risk of hemorrhage from rupture of the ductus

Disadvantages:

- Requires specialized equipment and fluoroscopy
- Requires specialized training and particular expertise
- Requires catheterization of the femoral artery, sometimes difficult in small patients
- Some ductal morphologies are not amenable to coil placement
- Residual flow through the ductus from incomplete occlusion occurs in 14-55% of cases

26. Is surgery indicated for a reverse PDA?

No. Ligation of a right-to-left PDA results in massive pulmonary hypertension and death.

27. Discuss treatment options for reverse PDA.

- Supportive care and exercise restriction.
- Intermittent phlebotomy is beneficial to relieve polycythemia, decrease blood viscosity, and increase perfusion. A recommended protocol for phlebotomy is removal of 10-28% of the patient's circulating blood volume every 3-8 weeks based on clinical signs. Some authors advocate volume replacement with crystalloids, but this has not been proven necessary. Patient survival of greater than 2 years has been reported.
- Hydroxyurea, a myelosuppressive agent, has also been reported to improve clinical signs coincident with reductions in PCV.

BIBLIOGRAPHY

1. Birchard SJ, Bonagura JD, Fingland RB: Results of ligation of patent ductus arteriosus in dogs: 201 cases (1969-1988). *J Am Vet Med Assoc* 196;2011-2013, 1990.
2. Corti LB, Merkley D, Nelson OL, et al: Retrospective evaluation of occlusion of patent ductus arteriosus with hemoclips in 20 dogs. *J Am Anim Hosp Assoc* 36:548-555, 2000.
3. Cote E, Ettinger SJ: Long-term clinical management of right-to-left ("reversed") patent ductus arteriosus in 3 dogs. *J Vet Intern Med* 15:39-42, 2001.
4. Fossum TW: Patent ductus arteriosus. In Fossum TW, editor: *Small animal surgery*, ed 2, St Louis, 2002, Mosby, pp 686-690.
5. Hunt GB, Simpson DJ, Beck JA: Intraoperative hemorrhage during patent ductus arteriosus ligation in dogs. *Vet Surg* 30:58, 2001.
6. Miller MW, Meurs KM, Gordon SG, et al: Transarterial ductal occlusion using Gianturco vascular occlusion coils: 43 cases, 1994-1998. Proceedings of the 17th Annual Veterinary Medical Forum of the American College of Veterinary Internal Medicine, Chicago, IL, 1999, p 713.
7. Moore KW, Stepien RL: Hydroxyurea for treatment of polycythemia secondary to right-to-left shunting patent ductus arteriosus in 4 dogs. *J Vet Intern Med* 15:418-421, 2002.
8. Olsen D, Harkin K, Banwell M, et al: Postoperative rupture of an aortic aneurysmal dilation associated with patent ductus arteriosus in a dog. *Vet Surg* 31:259-265, 2002.
9. Tanaka R, Hoshi K, Nagashima Y, et al: Detachable coils for occlusion of patent ductus arteriosus in 2 dogs. *Vet Surg* 30:580-584, 2001.
10. Van Israel N, French AT, Dukes-McEwan J, et al: Review of left-to-right shunting patent ductus arteriosus and short term outcome in 98 dogs. *J Small Anim Pract* 43:395-400, 2002.

30. CARDIAC VALVULAR SURGERIES

Dianne Dunning, D.V.M., M.S., Dip. A.C.V.S.

1. What causes mitral valve insufficiency?

Mucoid valvular degeneration and myxomatous transformation of the left atrioventricular valve, a process known as endocardiosis, secondary to unknown cause(s).

2. What is the incidence of mitral valve insufficiency?

Mitral valve insufficiency is one of the most common acquired heart diseases in the dog. It is seen more often in the small-breed dog, such as the poodle, and has a documented familial predisposition in the King Charles Cavalier spaniel. Prevalence increases with age, affecting 5% of the canine population <1 year and >75% of population by 16 years of age.

3. Discuss the pathophysiology of mitral insufficiency.

With mitral valve insufficiency, part of the blood flow normally ejected out of the aortic valve regurgitates back through the mitral valve, increasing the blood volume in the left atrium. With this increase in blood volume the left atrium and annulus begin to dilate. With chronic dilation, the left atrium begins to press on the trachea, causing the characteristic cough of mitral insufficiency. Late in the disease course, this chronic increase of left ventricular preload leads to left ventricular dilation and contractile dysfunction.

4. How is mitral insufficiency diagnosed?

The predominant physical examination finding is a holosystolic murmur, best auscultated at the left heart base. Diagnosis may be confirmed by echocardiography.

5. Discuss the indications for mitral valvular surgery.

Recommendations for surgery are based on the animal's clinical signs and echocardiographic findings. Indications for mitral valvular surgery in the dog have not been clearly defined. However, corrective surgery is usually reserved for the patient in medically refractive congestive heart failure, although the procedure must be undertaken before secondary cardiomyopathy has become irreversible.

6. Why is mitral valve surgery generally delayed in the dog?

1. Most dogs are not diagnosed with congestive heart failure resulting from mitral valve disease until much later during the disease course when compared with people.
2. The canine patient tolerates medical management reasonably well.

Delaying surgery until this late in the disease probably results in higher patient morbidity and mortality; however, a reversal of ventricular dilation and myocardial dysfunction after mitral valve replacement has been reported.

7. What procedures are available for mitral valve disease?

- Mitral valve repair
- Mitral valve replacement

8. What surgical procedures constitute mitral valve repair?

- Annuloplasty: repair of the valve's dilated ring annulus with imbrications, sutures, or a ring prosthesis
- Valvuloplasty: repair of the valve leaflets

9. What are the two basic types of valves available for mitral valve replacement?
- Mechanical valves
 - Bioprosthetic/tissue valves (usually porcine in origin)
10. What are the benefits and drawbacks of replacement versus repair?

Replacement	Long lifespan of the prosthesis	Anticoagulation required due to risk of thromboembolic disease
	Can be used at any stage of the disease	Failure of valves is catastrophic, resulting in death of patient
Repair	Guaranteed to be competent	
	Reduces risk of sepsis	Advanced stage of disease makes repair difficult
	Valve prosthesis not required	Sharp learning curve of surgery causes high initial mortality rate
	Long-term anticoagulation not required	Unclear if human techniques are applicable to dogs

11. What is the incidence of pulmonic stenosis?
- Common in dogs and uncommon in cats.
 - Estimated to occur in 1 of every 1000 live births in dogs
12. Which canine breeds are at risk for pulmonic stenosis?
- English bulldogs
 - Beagles
 - Cocker spaniels
 - Chihuahua
 - German shepherds
 - Miniature schnauzers
 - Samoyeds
 - Mastiffs
 - Terrier breeds

13. What is the most common anatomic anomaly in pulmonic stenosis?
- Pulmonic stenosis is a congenital narrowing of the pulmonic valve, pulmonary artery, or right ventricular outflow tract. In dogs, the stenosis is usually valvular, although supravalvular stenosis and subvalvular stenosis have also been reported. Valvular stenosis may be simple or dysplastic:
- Simple valvular stenosis consists of an incomplete separation of the bicuspid leaflets.
 - Dysplastic valvular stenosis is characterized by a hypoplastic valvular annulus and thickened immobile valve leaflets. Of dogs with pulmonic valvular stenosis, more than 80% are dysplastic.

14. Are there any other concurrent anomalies commonly associated with pulmonic stenosis?
- English bulldogs and boxers have a high concurrent incidence of an aberrant left coronary artery, which crosses directly over the stenotic valve. This artery is important to identify before attempting medical dilation or primary surgical enlargement of the pulmonary outflow tract

because laceration of this vessel results in death of the animal. These animals require a valved or nonvalved conduit placed between the right ventricle and pulmonary artery.

15. What is a typical history suggesting pulmonic stenosis?

Young animals are often asymptomatic. Older animals present with signs of exercise intolerance, syncope, or right-sided heart failure.

16. What physical examination findings suggest pulmonic stenosis?

The predominant physical examination finding is a systolic ejection murmur, loudest at the left heart base. Electrocardiogram findings are consistent with a right axis shift resulting from right heart enlargement or hypertrophy.

17. How is the diagnosis of pulmonic stenosis confirmed?

Echocardiography. Cardiac catheterization (the diagnostic gold standard in human medicine) is usually not necessary unless one suspects an aberrant left coronary artery.

18. What are the indications to treat pulmonic stenosis?

- Presence of clinical signs
- Progression of right ventricular enlargement
- Systolic pressure gradients obtained by echocardiography:

SYSTOLIC PRESSURE	GRADE OF	
< 50 mm Hg	Mild	Medical management
50–75 mm Hg	Moderate	Medical management, ± balloon dilation
> 75 mm Hg	Severe	Patch graft valvuloplasty or valved/nonvalved conduit

19. What is the medical management of pulmonic stenosis?

- Symptomatic treatment of congestive heart failure
- Fluoroscopically guided balloon catheter valvuloplasty, where a dilation catheter with a balloon is threaded across the stenosis during cardiac catheterization. Once at the stenotic site, the balloon is then inflated to expand the obstructing valve. This procedure is used most successfully in dogs with moderate grades of pulmonic stenosis, where the annulus is normally formed and the valves are thin and fused. However, delayed restenosis has been reported as a complication associated with this technique. Balloon dilation valvuloplasty is contraindicated in dogs with aberrant left coronary arteries and hypoplasia of the pulmonary annulus, as the results are less predictable and life-threatening complications are more common (i.e., rupture and exsanguination).

20. What surgical treatments are available for pulmonic stenosis?

- Transventricular valve dilation: used mostly in animals with moderate pressure gradients, simple valvular stenosis, and moderate right ventricular hypertrophy.
- Patch graft valvuloplasty: reserved for animals with severe pressure gradients, dysplastic valvular stenosis, and severe right ventricular hypertrophy.
- Open valvotomy or valvectomy under total venous inflow occlusion or with complete cardiac bypass: Allows direct visualization and manipulation of the stenotic lesion.

- Placement of a conduit from the right ventricle to the pulmonary artery: Bypassing the stenosis altogether.

21. Describe the technical details of transventricular valve dilation.

Surgery is performed via a left fourth intercostal thoracotomy. The pericardium is opened over the right outflow tract. A buttressed mattress suture is placed in the right ventricular outflow tract, ventral to the stenosis. A stab incision is made through the ventricle, and a dilating instrument, such as a Hegar or Cooley valve dilator, is passed through the incision into the right ventricular outflow tract and across the pulmonic valve. After dilation, the instrument is removed and the ventricular incision closed with the preplaced mattress suture.

22. Describe the technical details of patch graft valvuloplasty.

A technique for closed pulmonic patch graft valvuloplasty has been described and accomplished without inflow occlusion or cardiopulmonary bypass. However, the success of this essentially blind technique is heavily reliant upon accurate placement of a cutting wire through the ventricular outflow tract, and the technique is therefore prone to error and has fallen out of favor.

Open patch graft correction may be performed under mild hypothermia and inflow occlusion or full cardiopulmonary bypass. Surgery is performed via a left fourth intercostal thoracotomy. The pulmonary outflow tract is opened, and a patch graft is sutured with a simple continuous suture pattern, reinforced with pledget-buttressed (stented) mattress sutures.

23. What are the advantages and disadvantages of full-bypass patch graft valvuloplasty?

- Advantages: Provides ample time for full evaluation of the right ventricular outflow tract, ensuring correct patch size and positioning and a reduced operative mortality when compared with inflow occlusion.
- Disadvantages: Cost, limited availability of a bypass unit and trained surgical team, and a slightly increased postoperative morbidity.

24. If an aberrant left coronary artery is present, what surgical procedure can be used to treat a dog with pulmonic stenosis?

A valved or nonvalve conduit may be placed between the right ventricle and the pulmonary artery. This vascular conduit allows blood to bypass the stenosis, alleviating the right ventricular pressure overload.

25. List common complications associated with the patch graft technique.

- Failure to relieve stenosis and recurrence of stenosis
- Patch failure and leakage
- Coronary artery damage from an inappropriately positioned patch graft
- Hemorrhage
- Cardiac arrhythmias
- Complications associated with inflow occlusion or cardiopulmonary bypass

26. What is the incidence of aortic stenosis?

- Second or third most common congenital heart defect in the dog
- Uncommon in the cat

27. Which canine breeds are at risk for aortic stenosis?

- Newfoundland (genetic basis)
- Golden retriever
- Rottweiler
- German shepherd
- Boxers
- Samoyeds

28. Describe the most common anatomic anomaly in aortic stenosis.

A congenital narrowing of the aortic valve, aorta, or left ventricular outflow tract. In >90% of dogs, the stenosis is subvalvular; the severity and morphology of the lesion can vary greatly. The typical lesion is a discrete fibrotic ring located beneath the valve annulus and is associated with mild aortic insufficiency and left ventricular septal hypertrophy. In severe cases of aortic stenosis, mitral insufficiency is present because of the reflection of the fibrous ring lesion onto the adjacent mitral valve leaflets.

29. What is a typical history suggesting aortic stenosis?

Ranging from asymptomatic to exhibiting exercise intolerance, collapse, syncope, or sudden death.

30. Describe physical examination findings suggestive of aortic stenosis.

The predominant finding is a systolic ejection murmur, loudest at the left heart base but radiating to the right side of the thorax and thoracic inlet. Femoral pulses are weak and hypokinetic. Electrocardiogram findings are consistent with a left axis shift resulting from left heart enlargement or hypertrophy.

31. What is the most common cause of death in dogs with aortic stenosis?

The exact cause is unknown; however, profound reflex vasodilation and bradycardia or fatal ventricular dysrhythmias are suspected.

32. How is the diagnosis of aortic stenosis confirmed?

Systolic pressure gradients may be calculated from the peak aortic velocity.

33. What are the indications to treat aortic stenosis?

- Presence or development of clinical signs
- Progression of left ventricular hypertrophy
- Systolic pressure gradients obtained from echocardiography:

SYSTOLIC PRESSURE	GRADE OF	
< 50 mm Hg	Mild	Medical management
50–75 mm Hg	Moderate	Medical management, ± balloon dilation
> 75 mm Hg	Severe	Valve dilation or open fibrotic ring resection under cardiopulmonary bypass

34. What is the medical management of aortic stenosis?

- Symptomatic treatment of congestive heart failure
- β -Adrenergic blocker therapy
- Balloon dilation for moderate aortic stenosis

35. What surgical treatments are available for aortic stenosis?

- Transventricular valve dilation: Acute relief of stenosis is achieved, but pressure gradients usually recur within 3 months. This technique is not recommended.
- Open fibrotic ring resection: Reserved for animals with severe pressure gradients and

significant left ventricular hypertrophy. Cardiopulmonary bypass allows for direct visualization of the fibrotic ring. Operative mortality rates are 20%, and surgery is considered palliative (does not protect against sudden death); however, there may be some improvements in exercise tolerance in severely clinical patients.

36. Describe the technical details of fibrotic ring resection.

Surgery is accomplished via right fourth intercostal thoracotomy under cardiopulmonary bypass. A curvilinear incision is made on the aortic outflow tract, and the aortic valve leaves are gently retracted. The subvalvular ring is sharply resected, taking care not to damage the adjacent mitral valve or the conduction tissues along the septal wall. The aortotomy is closed with a continuous horizontal mattress suture pattern with the pledgets (stents), which is then oversewn with a simple continuous suture pattern.

37. List common complications associated with open fibrotic ring resection.

- Hemorrhage
- Rupture of the aorta
- Cardiac arrhythmias
- Restenosis
- Complications associated with cardiopulmonary bypass

38. Is there any surgical treatment for tricuspid valve dysplasia?

Medical management is more commonly employed; surgery is considered when medical management of right-sided congested heart failure is unsatisfactory but before end-stage right-sided heart failure. The valve may be repaired or replaced. If replacement is undertaken, a bioprosthetic valve is preferred because it reduces the risk of thromboembolic disease.

BIBLIOGRAPHY

1. Boggs, LS, Dewan SJ: Mitral valve reconstruction in a toy-breed dog. *J Am Vet Med Assoc* 209:1872–1876, 1996.
2. Bussadori C, DeMadron E: Balloon valvuloplasty in 30 dogs with pulmonic stenosis. *J Vet Intern Med* 15:553–558, 2001.
3. Dhokarika P, Caywood DD, Ogburn PN, Burtneck NL. Closed aortic valvotomy: A retrospective study in 15 dogs. *J Am Anim Hosp Assoc* 31:402–410, 1995.
4. Monnet E, Orton EC: Open resection for subvalvular aortic stenosis. *J Am Vet Med Assoc* 209:1255–1261, 1996.
5. Orton EC: Cardiac surgery. In Slatter D, editor: *Textbook of small animal surgery*, ed 3, Philadelphia, 2002, W.B. Saunders, pp 955–986.
6. Orton EC: Current indications for cardiac surgery. In Keene BW, Lehmkuhl LB, editors: *Kirk's current veterinary therapy XIII*, Philadelphia, 2000, W.B. Saunders, pp 745–748.
7. Orton EC, Herndon GD, Boon J, Gaynor J, Hackett TB, Monnet E: Influence of open surgical correction on intermediate-term outcome in dogs with subvalvular aortic stenosis: 44 cases (1991–1998). *J Am Vet Med Assoc* 216:364–367, 2000.

31. PERSISTENT RIGHT AORTIC ARCH

James M. Fingerroth, D.V.M., Dipl. A.C.V.S.

1. Can you define persistent right aortic arch?

Persistent right aortic arch, or PRAA, falls into the larger class of diseases known as vascular ring anomalies (VRAs). It is the most common of the VRAs, accounting for about 95% of reported cases. It is a lesion in which the aorta, which normally arises from the left fourth aortic arch, instead arises from the right fourth arch. It is shorthand for what better would be abbreviated as “PR(4th)AA/left 6th ductus” (persistent right fourth aortic arch with a ductus arteriosus arising normally from the left sixth aortic arch).

2. Is this a problem?

The embryonic ductus arteriosus (which then becomes the ligamentum arteriosum after closure at birth) connects the aorta and the pulmonary artery. With the aorta on the right side (PRAA), the ligamentum has to cross from left to right, which results in entrapment of the esophagus as it descends through the region over the base of the heart. This entrapment results in focal stenosis of the esophagus, and large food boluses cannot traverse the affected zone.

3. Are there breed predilections?

German shepherds, Irish setters, and Boxers are overrepresented, but it can occur in any breed as well as in mixed breeds. In cats, it seems more common in Siamese and Persians.

4. What are the aortic arches?

The aortic arches are the embryological primordia that differentiate into the heart and great vessels. There are normally six paired arches at the outset. Following a scheme of coalescence and dissolution, the aorta normally arises from the left fourth arch, and the ductus arteriosus from the left sixth arch. If there was a persistence of both a right fourth and a right sixth aortic arch, the esophagus would be normal, and we would probably not know the patient had a VRA except as an incidental radiographic, surgical, or postmortem finding.

5. What other abnormalities can exist?

While PR (4th) AA with a left sixth ductus/ligamentum is the most common, any failure of proper development can cause problems. Most of these will result in fetal death. The ones that survive include double aortic arches (both the left and right fourth arches persist, and these join over the heart to form a common aorta), persistent right sixth aortic arch with normal left aorta (a mirror image to the PR (4th)AA, with identical clinical consequences), and aberrant subclavian arteries (both left and right) due to maldevelopment of the third aortic arches. Some of these (PR(4th)AA/left 6th, PR(6th)AA/left aorta, double AA) form rings that completely encircle the esophagus (hence, “complete rings”), whereas others (aberrant subclavians) form only partial rings as they compress the esophagus from one side, cranial to the heart base. Double aortic arches may also produce signs referable to tracheal compression. It is also possible to have multiple anomalies (such as PRAA and aberrant subclavian) in the same patient.

6. Is there any hemodynamic significance to any of these VRAs?

Generally not, since the blood doesn't care if it's flowing on the left or the right. However, blood flow needs to be considered when performing any surgical correction. The classic “PRAA” is the least hemodynamically interesting since correction entails dividing a nonpatent vessel (the

ligamentum arteriosum). At least we presume it is nonpatent (see below). Correction of others (most notably the double aortic arch) requires division or rerouting of great arteries, and that certainly calls for proper planning and equipment.

7. What are the typical signs of a VRA?

The inability to pass boluses of food beyond the esophageal stricture results in signs of regurgitation, usually first noted at the time of weaning onto solid foods. The animal may appear distressed (choking) and may develop a visible/palpable bulge in the neck. Most animals will be presented to the veterinarian by the time they are 6 weeks of age, although, in rare instances that defy good explanation, some may not be evident for months or years. The frequency and severity of regurgitation in these young patients puts them at high risk for aspiration pneumonia, so coughing, fever, lethargy, and stunted growth are common sequelae. The inability to get adequate nutrition leaves them further compromised and vulnerable to secondary infections.

8. How should a suspected VRA be treated?

Surgery. Medical management is useful only in providing perioperative supportive care.

9. Which diagnostic tests need to be performed before surgery?

The development of regurgitation in association with weaning is the hallmark of VRA, and playing the (95%) odds, it is most likely “classic” PRAA. However, other diagnostic tests are warranted to help establish the specific diagnosis and to assess for concomitant problems. **Thoracic radiography** is important for helping establish the laterality (or bilaterality) of the definitive arch(es) of the aorta and assessing the presence of any pneumonia. **Angiography** is useful in those cases where double aortic arch, aberrant subclavian artery, or other anomaly is suspected. If the esophagus cannot be visualized on plain films, **contrast esophagraphy** with barium can be used to prove the presence of a stricture over the base of the heart. This will help distinguish VRA from those diseases that can produce diffuse esophageal dysfunction (e.g., myasthenia gravis, plumbism, congenital idiopathic megaesophagus). An early positive contrast esophagram also provides a baseline against which future (postoperative) esophagrams can be compared to assess improvement. **Fluoroscopic esophagraphy** is the best method for determining esophageal motility, and also provides a tool by which postoperative improvement can be quantified. Appropriate **laboratory analyses** should be conducted in anticipation of doing thoracic surgery on a malnourished, juvenile patient with possible pneumonia. **Endoscopic esophagoscopy** can be useful in confirming a stricture over the heart base, and in some cases visualizing the indentation by the ligamentum arteriosum as it crosses dorsolaterally to reach the (pulsating) aorta. Endoscopy will also reveal any ulceration or erosions in the mucosa due to prolonged contact with ingesta.

10. What preoperative medical therapy is useful to get the patient in the best shape?

Because of the rapid growth and development of these young patients, pathophysiology proceeds at an equally rapid clip. The most significant of these, beyond aspiration pneumonia, is progressive dilation of the esophagus cranial to the stricture and concomitant loss of peristaltic function due to damage of the esophageal wall. Unfortunately, by the time most patients are diagnosed (even at 5-6 weeks of age), there will already be significant esophageal dilation/ damage (see long-term results, below). However, the more quickly there is surgical intervention, the better the odds for successful outcome.

- If there is fever or pneumonia, the patient should be treated with **antibiotics**.
- If the patient is dehydrated, it should be on intravenous or intraosseous **fluids**.
- Nutritional support can be offered by placement of a **gastrostomy tube**, either in conjunction with the surgery to treat the VRA or done prior to thoracic surgery.

11. What are the goals and approach for surgery?

The first goal of surgery is to divide the ligamentum arteriosum, since this is the band of tissue that forms the ring and strictures the esophagus. The second, equally important goal of

surgery is to relieve fibrous bands in the wall of the esophagus that continue to cause stricture, even after the ligamentum has been divided. Surgical access is gained by performing a standard, left fourth intercostal space, lateral thoracotomy for “classic” PRAA, or via thoracoscopy.

12. How does the operative site appear?

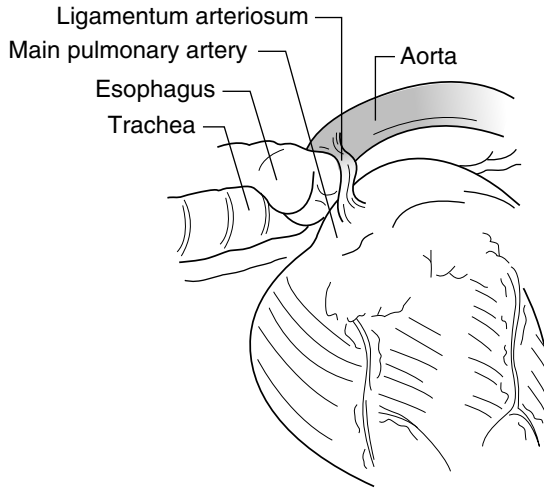


Figure 31-1 Pertinent anatomy of persistent right aortic arch as seen through a left fourth space intercostal thoracotomy.

Once the lungs are packed off, the **dilated esophagus** fills the cranial mediastinum. The proximal aorta is not seen because it's on the right side, behind the esophagus. The diagram in this chapter is highly stylized; the actual ligamentum will tend to be obscured in the depths of pericardial and mediastinal tissue formed behind the billowing esophagus. Dissection will be needed to actually perceive the **ligamentum**. Other structures (40% prevalence with PRAA) include a large venous structure running cranial to caudal, entering the right atrium. This would be a **persistent left cranial vena cava**. It is also of no hemodynamic significance, but may need to be retracted dorsally to improve visualization of the surgical field. A similar venous structure may be seen caudodorsally. This would be a **left hemizygous vein**. If it is obstructing visualization it can be ligated and divided. If an **aberrant left subclavian**, originating on the right side and crossing the esophagus cranial to the base of the heart, is significantly compressing the esophagus (partial ring), it can be sacrificed (blood should flow into the axillary artery via anastomoses with the vertebral and superficial cervical arteries).

13. What procedures are performed?

The ligamentum is carefully dissected circumferentially so that ligatures can be placed at the aortic and pulmonary artery sides. Although it is extremely rare for this fetal vessel to remain patent in a dog with PRAA, it's best to ligate first, then divide. The ligatures can be left long and used to retract the ligamentum dorsally and ventrally. The next procedure is to have an assistant pass a Foley-type (balloon-tipped) catheter per os through the esophagus. The bulb of the catheter can be positioned within the stricture and gently inflated. The surgeon can then delicately dissect fibrous bands in this region until the bulb can be more fully inflated and pass orad and aborad through this zone without impediment.

14. How should a dilated cranial esophagus be treated?

Unfortunately, there is no good surgical therapy. All kinds of resections and plications have been tried, but none have any proven benefit to the patient. The only instance where surgery on this part of the esophagus is warranted is when there is an impaction that can only be relieved by esophagotomy (kittens tend to make large hairballs and form an esophageal cast).

15. What is needed for postoperative care and management?

The thoracotomy is closed routinely, bearing in mind the age and size of the patient (e.g., there may be no need for an indwelling thoracostomy tube). In a 6-week-old puppy or kitten a thoracotomy incision isn't that much larger than the portals needed for passage of a thoracoscope and instruments, if one chooses a minimally invasive technique. If one hasn't been placed already, a left-sided gastrostomy tube can be installed if there are concerns about ongoing nutritional support. The esophagus may be slow to recover function and may never fully recover. Therefore, these animals need to be kept on gruel feedings initially and should be taught to eat from and maintain an upright position to have gravity aid in passage of ingesta into the stomach. Supportive care and treatment for concomitant problems (undernourishment, pneumonia, etc.) are continued as needed. Affected animals that survive should eventually be neutered because of the heritability of the disease.

CONTROVERSY

16. What is the expected long-term outcome?

There have been two long-term retrospective studies reported, with some conflicting results. Approximately 10-40% will die or be euthanized within a month of surgery because of intractable primary signs or sequelae. Those who survive will usually have some ongoing signs of dysphagia. While many can eventually abandon upright feedings, most will still require some dietary modification ranging from continued gruel feedings to simply avoiding foods that are a problem (e.g., semimoist foods may tend to stimulate choking and regurgitation more than dry kibble for some). Only about 10% will have excellent results (virtually no signs, or regurgitation less than once weekly).

BIBLIOGRAPHY

1. Ellison GW: Surgical correction of persistent right aortic arch. In Bojrab MJ, editor: *Current techniques in small animal surgery*, ed 4, Baltimore, 1998, Williams & Wilkins, pp 659-662.
2. Fingerhuth JM, Fossum TW: Late-onset regurgitation associated with persistent right aortic arch in two dogs. *J Am Vet Med Assoc* 191:981-983, 1987.
3. Isakow K, Fowler D, Walsh P: Video-assisted thoracoscopic division of the ligamentum arteriosum in two dogs with persistent right aortic arch. *J Am Vet Med Assoc* 217:1333-1336, 2000.
4. Kyles AE: The esophagus. In Slatter D, editor: *Textbook of small animal surgery*, ed 3, Philadelphia, 2002, W.B. Saunders, pp 573-592.
5. MacPhail CM, Monner E, Twedt DC: Thoracoscopic correction of persistent right aortic arch in a dog. *J Am Anim Hosp Assoc* 37:577-581, 2001.
6. Muldoon MM, Birchard SJ, Ellison GW: Long-term results of surgical correction of persistent right aortic arch in dogs: 25 cases (1980-1995). *J Am Vet Med Assoc* 210:1761-1763, 1997.
7. Shires PK: Persistent right aortic arch in dogs: A long-term follow-up after surgical correction. *J Am Anim Hosp Assoc* 17:773-776, 1981.

32. PERICARDIECTOMY

Joanne N. Franks, D.V.M., Dip. A.C.V.S.

1. What is the pericardium?

A thick double-layer sac around the heart. There is an outer fibrous layer and an inner serous layer. The fibrous layer is continuous with the adventitia of the great vessels dorsally and forms the pericardiophrenic ligament ventrally. The pericardium normally contains 1-15 ml of serous fluid.

2. List the functions of the pericardium.

- Maintains the heart in its normal anatomic position within the thoracic cavity
- Protects the heart during thoracic trauma
- Prevents great vessel kinking
- Provides a smooth gliding surface for heart motion
- Prevents spread of disease from the pleural space to the heart
- Prevents overdistension of the heart

3. What is the primary manifestation of pericardial disease?

Pericardial effusion.

4. List the types of pericardial effusion and give causes of each.

- Transudative—right-sided congestive heart failure, hypoproteinemia, incarceration of a liver lobe within the pericardium
- Exudative—bacterial (aerobic or anaerobic) or fungal infectious pericarditis arising from trauma, migrating foreign bodies, or hematogenous spread
- Sanguinous—neoplasia, idiopathic, coagulopathy

5. What are the most common causes of pericardial effusion in cats?

Pericardial disease is rare in cats, but may be caused by feline infectious peritonitis (FIP), feline cardiomyopathy, renal failure, neoplasia (lymphosarcoma, mesothelioma, metastatic carcinoma), bacterial or fungal organisms, or toxoplasmosis.

6. Describe the pathologic effects of pericardial effusion.

The severity of cardiac dysfunction depends on rate of fluid accumulation and compliance of the pericardium. The pericardium will expand from a gradual accumulation of fluid, and compensatory mechanisms minimize clinical effects until fluid volumes are large. Fluid accumulation within the pericardium increases pressure on the heart, reducing diastolic filling and cardiac output. Because of the relative difference in myocardial thickness, signs referable to right-sided heart failure are observed first. Cardiac tamponade, with large volume of fluid or small volume accumulated rapidly, leads to acute circulatory collapse. It is associated with reduced ventricular filling, decreased cardiac output, and arterial hypotension.

7. What are the most common neoplasms that cause pericardial effusion?

Hemangiosarcoma, chemodectoma/aortic body tumors, mesothelioma, ectopic thyroid carcinoma, metastatic carcinomas, lymphosarcoma.

8. What are the salient clinical features of the most common tumors associated with pericardial effusion?

- Hemangiosarcoma—an aggressive neoplasm that usually occurs on the right auricle or right atrium of large-breed dogs (particularly the German shepherd and golden retriever), short survival times (4-7 months maximum) due to high rate of metastasis (spleen, liver, lungs).
- Chemodectoma or aortic body tumor—usually older large-breed and brachycephalic dogs, tend to be slow growing and have the longest survival times (up to 2 years after pericardiectomy), although they are invasive and unlikely to be surgically removable
- Mesothelioma—a neoplasm of the visceral or parietal pericardium or pleura. Median survival time is 13.6 months. Cytologic exam of pleural effusion often finds reactive mesothelial cells, which should not be overinterpreted as neoplastic.

9. Describe idiopathic pericardial disease.

A hemorrhagic pericarditis of unknown cause that produces an aseptic, mild inflammatory effusion. It is the second most common cause of pericardial effusion. Most commonly seen in large-breed, middle-aged dogs.

10. Describe clinical signs that can be found in a patient with pericardial effusion.

Weakness, lethargy, exercise intolerance, abdominal enlargement, ascites, hepatomegaly, dyspnea, tachypnea, anorexia, muffled heart sounds, and weight loss may be identified. With cardiac tamponade, tachycardia, weak peripheral pulse quality, jugular vein distention, and decreased heart sounds are found.

11. What tests are used to diagnose pericardial effusion and what are the features of each?

- Thoracic radiography—reveals enlarged, globoid cardiac silhouette. Small amounts of fluid are difficult to identify. Pleural effusion may be present with right-sided heart failure.
- Echocardiography—sensitive for small amounts of fluid, can identify functional effects of the myocardium, may identify underlying cause (e.g., mass).
- Electrocardiography—diminished QRS amplitude, possible electrical alternans due to the shifting of the heart inside the pericardium with each beat (~50% of cases). Arrhythmias are uncommon.

12. When is pericardiocentesis indicated? Describe the procedure.

Pericardiocentesis is used for initial stabilization of a patient with signs referable to cardiac tamponade or as a temporary treatment for idiopathic effusion. It also allows for diagnostic analysis of the pericardial fluid. Ultrasound guidance may be used, but is not necessary unless the amount of pericardial fluid is small. The right hemithorax is aseptically prepared. The patient may be standing or recumbent; adequate restraint or sedation may be necessary. The puncture site is the cardiac notch at the right fourth or fifth intercostal space, at the level of the costochondral junction. A local lidocaine block is performed, to include the pleura. A 14- to 18-gauge needle or catheter attached to extension tubing and a three-way stopcock is slowly advanced through the thoracic wall, with constant negative pressure applied to the syringe. The needle is advanced to contact and then perforate the pericardium. Advancement is stopped as soon as fluid is withdrawn. The needle is carefully withdrawn if movement associated with contact of the myocardium is felt. Fluid obtained is submitted for analysis, cytology, aerobic and anaerobic culture, and/or fungal culture, as indicated clinically.

13. What are the potential complications of pericardiocentesis?

Cardiac puncture, hemorrhage, arrhythmias, coronary artery laceration, lung puncture or laceration, and dissemination of infection or neoplasia.

14. What is constrictive pericarditis?

An idiopathic pericardial disease whereby the layers of the pericardium become thickened, fibrotic, and inelastic. Diastolic filling of the heart is compromised, cardiac output decreases, and venous congestion develops. It may be difficult to differentiate constrictive pericardial disease from restrictive cardiomyopathy.

15. When is surgery for pericardial disease indicated?

Pericardiectomy is indicated for pericardial effusion, masses of the pericardium, infectious pericarditis, and constrictive pericarditis. Thoracic exploratory and pericardiectomy allow drainage of effusion, diagnosis, and possible excision or biopsy of mass lesions.

16. What surgical techniques are available for treatment of pericardial disease?

- Open pericardiectomy by thoracotomy or median sternotomy
- Thoracoscopic pericardiectomy
- Percutaneous balloon pericardiectomy

17. What approaches are used for open pericardiectomy? What are advantages and disadvantages of each technique?

- Intercostal thoracotomy is the most commonly used approach. It allows evaluation of the ipsilateral heart base for neoplasia. Mass lesions on the contralateral side might be missed, and it is difficult to visualize the far phrenic nerve and pericardium for excision.
- Median sternotomy allows access to both sides of the heart for a total or subtotal (subphrenic) pericardiectomy, but may be a more complex and painful procedure. It may be difficult to evaluate the base of the heart for masses in deep-chested dogs.

18. What is the difference between total pericardiectomy, subtotal pericardiectomy, and a pericardial window?

With a total pericardiectomy, both phrenic nerves are elevated from the pericardial sac and the pericardium is removed as close to the base of the heart as possible. A subtotal (subphrenic) pericardiectomy is performed by incising the pericardium just ventral to the phrenic nerves. A pericardial window indicates removal of a portion of the pericardium.

19. If pericardiectomy is performed palliatively, won't pleural effusion develop?

Yes, but in most cases the increased surface area of the pleural space allows for fluid resorption, and small amounts of fluid accumulation are often subclinical. Clinical signs associated with cardiac compromise are relieved. In one study, pleural effusion was the most common complication seen in the immediate postoperative period (8/22 dogs), but it resolved in all dogs by day 5. However, pleural effusion that develops >30 days after surgery is associated with recurrence of disease and poor survival rates.

20. Describe the surgical technique for subtotal pericardiectomy via thoracotomy.

A right fifth intercostal thoracotomy is performed. Horizontal and vertical ("T") incisions are made in the pericardium ventral to the phrenic nerve. The incisions are continued cranially and caudally and around the left side of the heart, protecting the myocardium, vena cava, and phrenic nerves. The pericardiophrenic ligament, attaching the pericardium to the diaphragm, is divided and the pericardium is removed. Hemostasis is confirmed. The heart base and right atrium are examined for mass lesions. A thoracostomy tube is placed and the thoracotomy is closed routinely.

21. What are the advantages and disadvantages of thoracoscopic pericardiectomy?**Advantages:**

- Avoids either surgical approach
- Decreased operative time with expertise

- Improved intraoperative visualization with illumination and magnification
- Decreased postoperative pain and morbidity
- Fewer wound complications
- Shorter postoperative hospitalization
- Pulmonary exclusion (one-lung ventilation) is usually not necessary

Disadvantages:

- Expense of specialized equipment
- Steep learning curve
- Potential complications: phrenic nerve transection, lung laceration, hemorrhage—possibly necessitating conversion to an open surgery

22. How does the long-term prognosis differ between idiopathic and neoplastic disease?

Pericardiectomy may be curative in dogs with idiopathic pericarditis. Survival of dogs >18 months after surgery was 72%. In another study median survival was 15.3 months. Prognosis for neoplastic disease depends on the tumor type. In general, reported survival time for dogs with neoplastic disease is a median of 52 days as compared to 792 days for benign disease.

23. What is the single most important factor affecting survival time in dogs with heart-based masses?

Performing a pericardiectomy. Dogs that underwent pericardiectomy had a significantly longer survival time (661 days) than dogs that were treated medically (129 days).

BIBLIOGRAPHY

1. Aronsohn MG, Carpenter JL: Surgical treatment of idiopathic pericardial effusion in the dog: 25 cases (1978-1993). *J Am Anim Hosp Assoc* 35:521-525, 1999.
2. Dunning D, Monnet E, Orton C, et al: Analysis of prognostic indicators for dogs with pericardial effusion: 46 cases (1985-1999). *J Am Vet Med Assoc* 212:1276-1280, 1998.
3. Dupre GP, Corlouer JP, Bouvy B: Thoracoscopic pericardiectomy performed without pulmonary exclusion in 9 dogs. *Vet Surg* 30:21-27, 2001.
4. Ehrhart N, Ehrhart EJ, Willis J, et al: Analysis of factors affecting survival in dogs with aortic body tumors. *Vet Surg* 31:44-48, 2002.
5. Fossum TW: Pericardial effusion and pericardial constriction. In Fossum TW, editor: *Small animal surgery*, ed 2, St Louis, 2002, Mosby, pp 701-706.
6. Kerstetter K, Krahwinkel D, Millis D, et al: Pericardiectomy in dogs : 22 cases (1978-1994). *J Am Vet Med Assoc* 211:736-740, 1997.
7. Vicari E, Brown DC, Holt DE, et al: Survival times of and prognostic indicators for dogs with heart base masses: 25 cases (1986-1999). *J Am Vet Med Assoc* 219:485-487, 2001.
8. Walsh PJ, Remedios AM, Ferguson JF, et al: Thoracoscopic versus open pericardiectomy in dogs: comparison of postoperative pain and morbidity. *Vet Surg* 28: 472-479, 1999.

33. ESOPHAGEAL FOREIGN BODIES

Katherine L. Wells, D.V.M.

1. Where do foreign objects commonly lodge?

Proximal esophagus, thoracic inlet, base of the heart, or the diaphragmatic hiatus.

2. List the clinical signs of a patient with an esophageal foreign body.

- Difficulty in swallowing
- Excessive salivation
- Regurgitation
- Fever, malaise
- Cervical swelling or drainage
- Inappetence (cats)
- Respiratory distress

3. How does the shape of the foreign body affect clinical signs?

1. Hollow bones may permit passage of fluids or semisolids.
2. Balls may completely obstruct the esophageal lumen.
3. Hooks and needles cause perforation and infection.

4. How is the diagnosis made?

- Suspicion based on clinical signs and history
- Survey or contrast radiography (obstruction, air or dye leakage)
- Endoscopy (direct visualization)

5. How are objects removed nonsurgically?

- Endoscopic retrieval
- Balloon inflation to dislodge embedded objects
- Gentle aboral dislodgment into the stomach

Success rates may be nearly 90%.

6. What are indications for surgical removal of a foreign object?

- Embedded objects
- Suspected perforations greater than 3 mm
- Prolonged unsuccessful endoscopy

7. What are the surgical approaches to the esophagus?

Ventral cervical or lateral thoracotomy (right side for heart base access, left side for lesions cranial or caudal to the heart).

8. What methods have been described for esophagotomy closure?

- Double-layer appositional
- Single-layer simple continuous
- Single-layer simple interrupted

9. Which is the holding layer of the esophagus?

The submucosa.

10. Discuss advantages and disadvantages of the different closure techniques.

The double-layer appositional technique requires the longest operative time. This technique is superior histologically and provides accurate tissue approximation. Single-layer simple continuous closure requires the least amount of operative time but results in the least wound strength and poorest tissue apposition of all three techniques. Single-layer simple interrupted is intermediate in operative time and results in mucosal eversion of tissue.

11. What are causes of dehiscence after esophageal surgery?

- Lack of serosal (omental) coverage for devitalized lesions
- Inadequate segmental blood supply or disruption of intramural vascular elements
- Excessive tension or motion (ingesta)
- Patient debilitation

12. Describe two ways to reinforce esophageal closure.

The two most common methods for reinforcement are **partial circumferential myotomy** and **omental flap**. Partial circumferential myotomy involves transection of only the longitudinal muscle. This preserves the submucosal vascular supply and is equally as effective as a complete circumferential myotomy in reducing tension. The omentum can be used to adhere to other organs, induce vascularization, fill dead space, and function in the face of infection. Omentum can be used to reinforce esophageal anastomoses.

13. What are complications associated with foreign body removal from the esophagus?

- Esophagitis
- Ischemic necrosis
- Dehiscence of the suture line
- Leakage
- Stricture
- Fistulae
- Esophageal diverticula

Perforation of the esophagus may lead to mediastinitis, pyothorax, and pleuritis.

14. Describe post-operative care after esophageal foreign body retrieval.

- Analgesics as necessary for thoracotomy patients
- Nothing per os for 24 to 48 hours
- Initially water (in 24 to 48 hours) then blenderized food for at least 7 days (if no vomiting or regurgitation)
- Gastrostomy tube if esophagitis is severe or anastomosis has been performed; tube feeding for a minimum of 7 days
- H₂ antagonists (cimetidine, famotidine) or proton pump inhibitors (omeprazole)
- Gastrointestinal protectants (sucralfate)
- Antibiotics for 7 days

CONTROVERSY**15. What contrast media should be used when performing an esophagram to aid in the diagnosis of a foreign body?**

- Barium paste or barium liquid: This contrast should be used when the esophagus appears to be intact.
- Water-soluble organic iodine contrast medium: This agent should be used instead of barium until a perforation can be ruled out. This agent is safer than barium but provides less detail. Iodinated contrast should not be used if a bronchoesophageal fistula is suspected. The hypertonicity of the agent may lead to pulmonary edema.

BIBLIOGRAPHY

1. Dallman MJ: Functional suture-holding layer of the esophagus in the dog. *J Am Vet Med Assoc* 192:638-640, 1988.
2. Hosgood G: The omentum—the forgotten organ: physiology and potential surgical applications in dogs and cats. *Comp Cont Educ Pract Vet* 12:45-50, 1990.
3. Oakes MG, Hosgood G, Snider TH, et al: Esophagotomy closure in the dog. A comparison of a double-layer appositional and two single-layer appositional techniques. *Vet Surg* 22:451-456, 1993.
4. Shamir MH, Shahar R, Johnston DE, et al: Approaches to esophageal sutures. *Comp Cont Educ Pract Vet* 21: 414-20, 1999.
5. Spielman BL, Shaker EH, Garvey MS: Esophageal foreign body in dogs: A retrospective study of 23 cases. *J Am Anim Hosp Assoc* 28:570-574, 1992.

34. DIAPHRAGMATIC HERNIA

D. Michael Tillson, D.V.M., M.S., Dip. A.C.V.S.

1. What is a diaphragmatic hernia? Are they congenital or acquired?

Diaphragmatic hernias are disruptions in the diaphragm resulting in the abnormal positioning of abdominal viscera within the thoracic cavity. Diaphragmatic hernias involve either a tear in the diaphragm that allows abdominal viscera to move into the pleural cavity (pleuroperitoneal) or a failure of the diaphragm to separate from the pericardial sack and to fuse into a single sheet (pericardioperitoneal). Acquired diaphragmatic hernias are seen most frequently in young male dogs and are associated with traumatic events. The formation of an iatrogenic hernia by improper surgical closure of the diaphragm or incisional dehiscence is also possible.

2. Describe the proposed etiology of traumatic diaphragmatic hernias.

Diaphragmatic tears result from the creation of a large pressure differential between the abdominal and thoracic cavities. As the abdomen is compressed, the increasing pressure is transmitted across the diaphragm to the thoracic cavity. When the glottis is closed, the thoracic and abdominal pressure is equalized across the diaphragm. If there is an open glottis, the air within the lungs escapes and the pressure across the diaphragm is unequal. The higher abdominal pressure ruptures the diaphragm creating the hernia.

3. Should veterinary patients routinely have thoracic radiography after a major trauma?

Yes. Diaphragmatic hernias are most commonly found in dogs and cats that are presented after major traumas, such as being struck by an automobile. The high correlation between traumatic accidents (automobiles) and diaphragmatic hernias means every dog with a history of such trauma should receive thoracic radiographs to rule out the presence of a diaphragmatic hernia as well as other pulmonary and cardiovascular injuries.

4. Will a diaphragmatic hernia heal on its own?

No. Surgical repair is appropriate as soon as the patient has been stabilized.

5. What are the clinical signs associated with traumatic diaphragmatic hernias?

Some dogs have no clinical signs, with the diaphragmatic hernia being an incidental finding on thoracic films, whereas other dogs are in acute respiratory distress and shock, with cardiac dysrhythmias (12%).

6. List useful diagnostic tests.

- Radiography (disruption in diaphragmatic outline or loss of diaphragmatic detail, increased soft tissue opacity, with or without gas-filled viscera in the thoracic cavity, pleural effusion).
- Ultrasonography (as above).
- Peritoneography (injection of radiographic contrast or air into the peritoneal cavity to document migration into the thoracic cavity).

7. What type of diaphragmatic tears are seen with hernias?

A radial tear begins in the central, muscular portion of the diaphragm and radiates outward. A circumferential tear denotes an avulsion of the diaphragm away from the abdominal wall. Commonly, a diaphragmatic hernia will comprise both radial and circumferential tears.

8. What is the difference in prognosis between acute and chronic diaphragmatic hernias?

- Acute hernia deaths are related to complications associated with performing anesthesia and surgery on an unstable patient (e.g., hypovolemic, cardiac arrhythmias, or respiratory or cardiovascular complications associated with the hernia itself).
- Chronic diaphragmatic hernia deaths are related to chronic organ compromise, adhesions between abdominal and thoracic structures, and postoperative complications (reperfusion injuries).

9. Discuss reperfusion injuries.

Reperfusion injury refers to a cascade of events occurring at the cellular level in response to the sudden reintroduction of highly oxygenated blood into an anaerobic environment. As the oxygen returns, there is generation of a large number of free oxygen radicals and other highly reactive compounds. These compounds have a short half-life and are unstable. They are generated and interact immediately with cells. This interaction can severely damage cellular integrity and generate more free radical molecules. Only by reacting with a free radical scavenger is the cycle interrupted.

This situation is important in chronic diaphragmatic hernia management because reexpansion of chronically atelectic lungs and restoring blood flow to chronically compromised portions of liver or gastrointestinal tract results in generation of free radicals. Conditions such as reexpansion pulmonary edema and liver shock, reported as complications of chronic diaphragmatic hernia repair, may be blunted by careful consideration of the potential for reperfusion injury. No single method is effective in preventing or managing reperfusion events in patients. Medications, such as steroids or free radical scavengers, and management practices, such as lobectomy for severely compromised liver lobes and slow gradual reinflation of compromised lung tissue over several days, may decrease the severity of reperfusion injury.

10. If acute diaphragmatic hernias have a high mortality rate, when should a diaphragmatic hernia be considered an emergency procedure?

- Entrapment of a distending hollow organ (stomach) in the thoracic cavity
- Visceral (spleen, liver, intestines) entrapment with vascular compromise
- An inability to stabilize the trauma patient

11. What are anesthetic guidelines for diaphragmatic hernia surgery patients?

- IV catheter and intravenous fluids.
- Supplemental oxygen or preoxygenation.
- Premedications to reduce patient anxiety, provide analgesia, and reduce dosage of induction agents.
- Rapid induction and endotracheal intubation (with assisted ventilation if required).
- ECG, pulse oximetry. An end-tidal CO₂ monitor helps evaluate ventilation.
- Gas anesthetics and controlled ventilation.
- Avoidance of nitrous oxide.

12. Why shouldn't nitrous oxide be used in animals anesthetized for diaphragmatic hernia repair?

Postoperatively, nitrous oxide exacerbates the pneumothorax by diffusing into the chest cavity, reexpanding the gas space, and inhibiting lung expansion.

13. What type of ventilation is appropriate?

Ventilation can be performed either by a mechanical ventilator or by an assistant/technician.

14. What parameters are used for ventilating a patient with diaphragmatic hernia?

- 6-10 respirations per minute
- Do not exceed airway pressures greater than 20 cm H₂O since this can result in barotrauma—especially in compromised lungs. Ventilation is continued throughout the surgical procedure until negative intrathoracic pressure has been reestablished. At that point, the rate of ventilation can be decreased and the patient is encouraged to begin spontaneous respiration. Intraoperative anesthesia can be supplemented by the administration of additional analgesics (opioids) when required to maintain a low inhaled gas percentage (under 2.0-2.5% isoflurane).
- A seemingly stable patient with a diaphragmatic hernia can quickly decompensate after administration of premedications or induction of anesthesia.

15. What is the surgical management for diaphragmatic hernia? What is the medical management?

- Generous surgical site clipped.
- Ventral midline celiotomy from xiphoid to pubis.
- Begin ventilation when the abdominal incision is begun.
- Identify the location and type of diaphragmatic tear. Carefully check the diaphragm to avoid missing a second tear.
- Gently manipulate herniated organs back into their normal position.
- Bluntly or sharply break down adhesions.
- Complete an abdominal exploratory to ensure that organs are healthy and correctly positioned.
- Use judicious débridement to freshen hernia edges.
- Appose tissues with long-lasting or permanent monofilament suture. Continuous suture patterns are the most efficient for diaphragmatic repair.
- Negative intrathoracic pressure is restored prior to abdominal closure.

16. What do you do if the herniated organs cannot be easily reduced into the abdominal cavity?

The hernia may have contracted or the herniated organs may have become larger or congested since the traumatic event that caused the hernia. Therefore, a surgeon who is having trouble reducing herniated organs should:

- Check for and resect any adhesions
- Increase the size of the hernia
- Extend the ventral midline incisions through the caudal portion of the sternum for better exposure

17. List intraoperative complications of diaphragmatic hernia surgery.

- Reexpansion and reperfusion injury of lungs
- Hemorrhage
- Chronic adhesions, strictures, or tears
- Loss of diaphragmatic tissue for repair

18. Describe the best way to close a diaphragmatic hernia.

- Begin closure dorsally and work in a ventral direction.
- Use a long-lasting absorbable or nonabsorbable suture in continuous, interrupted, or interlocking patterns.
- Close radial tears first.
- Leave the suture tag long so that it can be used as a stay suture.

19. Is special equipment needed for diaphragmatic hernia repair?

No. A routine surgical pack for abdominal surgery will generally be sufficient. However, the repair may be easier if you include Balfour abdominal retractors, long (>10-inch) needle holders and thumb forceps, malleable retractors, and a surgical assistant.

20. What is done if the diaphragmatic tear cannot be closed by reapposing the natural tissues?

A number of options are available to fill in gaps left in the diaphragm:

- Muscle flaps
- Prosthetic mesh
- Silastic sheeting
- Omental flaps
- Advancement of diaphragm

22. How can negative intrathoracic pressure be reestablished?

By placing a thoracostomy tube or percutaneous or transdiaphragmatic thoracocentesis. Transdiaphragmatic thoracocentesis is ideal because it allows the surgeon to see the restoration of negative thoracic pressure as the diaphragm resumes its normally curved shape. Failure to reestablish or maintain the transdiaphragmatic pressure differential (restoring normal shape and curvature) alerts the surgeon to the presence of significant leaks and helps identify other diaphragmatic lesions.

23. What parameters should be most closely monitored in the postoperative period?

- Respiratory rate and quality (tachypnea and cyanosis indicate problems).

Other postoperative considerations include adequate pain management, continued fluid support, and cardiac monitoring.

24. Are antibiotics required after repair of a diaphragmatic hernia?

In the absence of a long surgical procedure (>2 hours), use of a prosthetic mesh, or organ compromise, prophylactic antibiotic administration is not required. Otherwise, administration of a first-generation cephalosporin or aminopenicillin is appropriate. The most commonly compromised organ is the liver, and the antibiotic chosen should be effective against *Clostridium* organisms.

25. What is empty abdomen syndrome?

Adaptation of abdominal musculature in chronic diaphragmatic hernia cases to having less viscera in the abdomen. After returning the misplaced organs to the abdominal cavity, room is at a premium, and closure is tight. Care must be taken to avoid incorporating the viscera in the abdominal closure or creating excessive pressure within the abdominal cavity and compromising vascular supply. Although the abdominal cavity may be tight, it adjusts to the viscera in a short time.

CONTROVERSY**26. Is a thoracostomy tube required after repair of a diaphragmatic hernia?**

Not routinely. When continued accumulation of fluid or air is expected during the initial postsurgical period, a thoracostomy should be placed. A thoracostomy tube can be used for

intrapleural administration of bupivacaine for analgesia. One advantage of not placing a thoracostomy tube is that patients with compromised (atelectic) lungs are less likely to suffer reexpansion pulmonary edema secondary to excessive efforts to restore negative intrapleural pressure. Tubes require diligent maintenance to avoid iatrogenic problems.

BIBLIOGRAPHY

1. Boudrieau RJ, Muir WW: Pathophysiology of traumatic diaphragmatic hernia in dogs. *Comp Cont Educ Pract Vet* 9:379–385, 1987.
2. Hosgood G: Diagnosis and management of diaphragmatic diseases. *Waltham Focus* 6:2–9, 1996.
3. Schmiedt CW: Traumatic diaphragmatic hernia in cats: 34 cases (1991-2001). *J Am Vet Med Assoc* 222:1237-1240, 2003.
4. Spattini G: Use of ultrasound to diagnose diaphragmatic rupture in dogs and cats. *Vet Radiol Ultrasound* 44:226-230, 2003.

35. HEPATIC LOBECTOMY

Sheldon L. Padgett, D.V.M., M.S., Dip. A.C.V.S.

1. What are indications for partial or total hepatic lobectomy?

- Mass lesion (neoplasia, abscess, cyst)
- Fracture or damage to lobe with severe hemorrhage
- Hepatic arteriovenous fistula
- Hepatic lobe torsion

2. What is a maximum amount of canine liver that can be removed, assuming normal function of the remaining liver?

The maximum is 70-80%; regeneration via hyperplasia and hypertrophy of the remaining portion occurs within 6 weeks.

3. During lobectomy, which afferent vessels to the liver need to be identified and preserved to avoid fatal iatrogenic hemorrhage?

- Hepatic arteries (the number varies between two and five)
- Portal vein

4. If bleeding from the liver is uncontrolled and a source not readily identified, what potential life-saving measure can be performed by the surgeon at the time of laparotomy?

The Pringle maneuver acutely obstructs afferent sources of blood to the liver parenchyma. This obstruction is accomplished by occluding the structures (hepatic artery and portal vein) in the hepatoduodenal ligament between the thumb and forefinger at the level of the epiploic foramen.

5. List some local methods for controlling mild hepatic lobular hemorrhage secondary to trauma.

- Ligature of vessels
- Cautery
- Clips
- Fibrin glue

- Pressure by packing the area or reapposing the capsule with large mattress sutures
- Removal of affected lobe

6. What is the effect of ligating a hepatic artery supplying a liver lobe that is to remain in place?

No effect; collateral circulation supplies the affected lobe.

7. What is the effect of ligating a hepatic duct draining a lobe that is to remain in place?

Either lobar atrophy or biliary diversion to an adjacent lobe.

8. What is the effect of ligating a portal vein?

Acute, persistent ligation results in portal hypertension and death.

9. Does surgical stapling have a place in hepatic lobectomies?

Although both blunt dissection with ligation and surgical stapling are associated with minimal morbidity when performed correctly, stapling (Autosuture, TA 90, 55, or 30) is quicker and more complete.

BIBLIOGRAPHY

1. Fossum TW: Surgery of the liver. In Fossum TW, editor: *Small animal surgery*, ed 2, St Louis, 2002, Mosby-Year Book, pp 450-474.
2. Martin RA, Lanz OI: Liver and biliary system. In Slatter D, editor: *Textbook of small animal surgery*, ed 3, Philadelphia, 2003, W.B. Saunders, pp 708-725.
3. Swann H, Brown D: Hepatic lobe torsion in 3 dogs and a cat. *Vet Surg* 30:482-486, 2001.

36. PORTOSYSTEMIC SHUNTS

Sheldon L. Padgett, D.V.M., M.S., Dip. A.C.V.S.

1. What are the two major anatomic categories of portosystemic shunts (PSS)?

- Extrahepatic
- Intrahepatic

2. How are most extrahepatic PSS characterized?

Single (60-80%) congenital shunts in small dogs.

3. Which persistent fetal vessel commonly creates a single intrahepatic PSS?

The ductus venosus.

4. What side of the liver usually contains a persistent (patent) ductus venosus?

The left.

5. In single extrahepatic shunts, what are the common vessels of origin for the shunt?

- Portal vein
- Left gastric vein
- Splenic vein

- Cranial or caudal mesenteric vein
- Gastroduodenal vein

6. What physiologic abnormality leads to the development of multiple (extrahepatic) portosystemic shunts?

Portal hypertension.

7. List common physical examination findings in patients with a PSS.

- Small body size
- Other congenital abnormalities, such as a heart murmur or cryptorchidism
- Ascites (acquired shunt)

8. What physical examination finding is common in cats with PSS?

Ptyalism, and cats with copper-colored eyes.

9. List the commonest clinical signs associated with PSS.

- Neurologic signs (disorientation, seizures, coma) referable to hepatoencephalopathy (increased ammonia, aromatic amino acids)
- Polyphagia
- Vomiting or diarrhea
- Polyuria and polydipsia
- Prolonged anesthetic recovery

10. List common laboratory findings associated with PSS.

- Increased liver enzymes
- Decreased blood urea nitrogen
- Decreased albumin
- Increased fasting ammonia
- Elevated bile acids
- Ammonium biurate crystalluria

11. Why do many animals with PSS have urinary calculi?

One of the functions of the liver is to conjugate nitrogen-containing proteins into urea. With inadequate hepatic function, the high concentration of ammonium in the urine leads to calculi containing ammonium biurate.

12. Are ammonium biurate urinary calculi pathognomonic for PSS?

No, only for liver disease and Dalmatians.

13. A young dog presented with clinical signs of hepatoencephalopathy and blood work to support the diagnosis of a PSS (elevated serum bile acids, low albumin, and low blood urea nitrogen). At the time of exploratory surgery, no extrahepatic shunt is found. An intra-operative portogram is performed, and there is no evidence of a vascular anomaly. How do you explain the laboratory and clinical abnormalities?

The syndrome of hepatic microvascular dysplasia is most likely occurring. This condition consists of normal gross vascular anatomy, but shunting at the level of the hepatic sinusoids. Gross appearance and portography are normal. The diagnosis is confirmed on histologic examination of the liver tissue.

14. What is the prognosis of microvascular dysplasia compared to PSS?

Medical management of microvascular dysplasia is more successful than that of PSS. Abnormal gastrointestinal signs may not resolve while neurologic signs improve. Many animals do well with dietary management alone.

15. What is transcolonic scintigraphy?

Use of sodium pertechnetate (technetium-99m) applied colonically; in animals with PSS, blood is shunted away from the liver into systemic circulation, and nuclear activity is detected in the heart and lungs before the liver.

16. What other diagnostic test may be useful in diagnosing a PSS?

Ultrasonography.

17. What are the basic items used in medical therapy of a PSS and how are they beneficial?

- Lactulose—decreases colonic pH, decreasing the amount of ammonia absorbed
- Oral antibiotics—decrease the number of urease-producing bacteria in the colon, decreasing the amount of toxins absorbed
- Protein restriction—decreases the substrate for production of ammonia

18. What are anesthetic concerns for patients with PSS?

- Hepatic dysfunction or insufficiency—increased and unpredictable effect of drugs (diazepam, isoflurane are recommended)
- Pressure changes—hypotension resulting from hypoalbuminemia and surgical manipulations; decrease in central venous pressure after ligation of shunt (increase in portal pressures)
- Hypothermia and hypoglycemia in young, small patients

19. In what three intraabdominal areas should one look for a PSS?

- Right mesenteric root
- Epiploic foramen
- Left mesenteric root (traversing the diaphragm, as in a portoazygous shunt)

20. Once a shunt is found at surgery, what is done next?

Complete occlusion is the eventual goal; this can be done acutely via ligation or gradually with an ameroid constrictor or other gradual occlusion technique (such as cellophane banding).

21. What is the primary morbidity associated with acute occlusion of the anomalous vessel?

Severe portal hypertension (which can be fatal).

22. What is done to avoid acute portal hypertension during ligation?

Portal pressures are measured, via a manometer and portal vessel (mesenteric) catheter during slow ligation of the shunt. Portal pressures are maintained less than 10 cm H₂O over preligation pressures. If full ligation of the shunt is not possible, partial ligation is performed.

23. What other objective parameter can be measured during ligation to signal hypertension?

Central venous pressure can be measured via a jugular catheter; there should be less than a 1-cm drop in preligation pressures.

24. What are some subjective intraoperative methods to detect acute portal hypertension?

- Pulsating of splanchnic vasculature
- Congestion, cyanosis, or both, of the small intestine
- Hypermotility of the small intestine

25. How does an ameroid constrictor decrease morbidity?

The constrictor, when placed around the anomalous vessel, slowly (over weeks) decreases the lumen of the vessel. This allows the hepatic parenchyma to accommodate the increased blood flow gradually, decreasing the chance of portal hypertension.

26. What is an ameroid constrictor?

Casein in the ring expands because of its hygroscopic properties. The metal jacket around the constrictor forces inward expansion and, when placed around a shunt, leads to obliteration of the lumen.

27. Are there any treatments for multiple extrahepatic PSS?

Medical therapy is recommended. Banding of the posthepatic vena cava can be done to increase the caval pressure. Consequentially, this decreases the amount of blood that runs off into the cava, increasing portal flow. Although patients can tolerate caval banding with some morbidity, this procedure has not been shown to change long-term survival or quality of life.

28. What are the most common postoperative complications associated with ligation of a PSS?

- Ascites: prognosis good if mild.
- Portal hypertension: prognosis poor to grave if not treated by relieving portal hypertension.
- Generalized motor seizures: prognosis guarded to poor if not suppressed.

29. Are any animals more likely to seizure after ligation of a PSS?

Older animals (>1.5 years).

30. There has been a lot of discussion about partial versus complete ligation of portosystemic shunts; does it really matter?

Yes, partial ligation patients have a much higher incidence (50%) of long-term problems because of their shunt (persistent hepatoencephalopathy, gastrointestinal signs, or urinary calculi).

31. How can you avoid these late complications?

By using an ameroid constrictor or by repeating a laparotomy 1-4 months after the initial partial ligation and attempting full ligation at that time.

32. Are there any predictors for full shunt ligation?

Animals that are not encephalopathic have a greater chance (approaching 100%) of recovery from full ligation versus those with encephalopathy (60% chance that full ligation can be performed without causing fatal portal hypertension).

33. How can successful recovery from PSS surgery be documented?

- Absence of clinical signs and patient growth
- Minimal dietary requirements
- Repeat nuclear scintigraphy or portography

BIBLIOGRAPHY

1. Allen L, Stobie D: Clinicopathologic features of dogs with microvascular dysplasia. *J Am Vet Med Assoc* 214:218-220, 1999.
2. Boothe HW, How LM, Edwards JF, et al: Multiple extrahepatic portosystemic shunts in dogs: 30 cases (1981-1993). *J Am Vet Med Assoc* 208:1849-1854, 1996.
3. Christianson J, Hottinger H, Allen L, et al: Hepatic microvascular dysplasia in dogs: a retrospective study of 24 cases (1987-1995). *J Am Anim Hosp Assoc* 36:385-389, 2000.
4. Kyles A, Hardie E, Mehl M, et al: Evaluation of ameroid ring constrictors for the management of single extrahepatic portosystemic shunts in cats: 23 cases (1996-2001). *J Am Vet Med Assoc* 220:1341-1347, 2002.
5. Murphy S, Ellison G, Long M, et al: A comparison of the ameroid constrictor versus ligation in the surgical management of single extrahepatic portosystemic shunts. *J Am Anim Hosp Assoc* 37:390-396, 2001.
6. Tobias K: Portosystemic shunts and other hepatic vascular anomalies. In Slatter D, editor: *Textbook of small animal surgery*, ed 3, Philadelphia, 2003, W.B. Saunders, pp 727-752.
7. Youmans KR, Hunt GB: Experimental evaluation of four methods for progressive venous attenuation in dogs. *Vet Surg* 28:38-47, 1999.

37. BILIARY SURGERY

Sheldon L. Padgett, D.V.M., M.S., Dip. A.C.V.S.

1. What are the most important functions of the biliary tree?

Accumulation, concentration, storage, and delivery of bile.

2. Where is the gallbladder located?

Between the quadrate and right medial hepatic lobes.

3. Describe the anatomy of the extrahepatic biliary system.

Each liver lobe is drained by its own hepatic duct. The cystic duct supplies and empties the gallbladder. The cystic duct and the hepatic ducts converge to form the common bile duct (CBD). The CBD is located in the lesser omentum (hepatoduodenal ligament) and drains into the proximal duodenum (in dogs, at the major duodenal papilla with the ventral pancreatic duct).

4. What is the composition of canine choleliths?

Choleliths in the dog are usually formed from calcium salts of biliary pigment.

5. Are choleliths the most common cause of extrahepatic biliary obstruction?

In humans, yes; in dogs, no. Most cases of cholelithiasis are clinically silent.

6. What is the most common cause of extrahepatic biliary obstruction in dogs?

Obstruction (usually because of inflammation) of the CBD as it passes through the pancreatic area and empties into the duodenum.

7. List other possible causes of extrahepatic biliary obstruction in small animals.

- Inflammation of the biliary tract (cholangitis, cholecystitis)
- Biliary stasis
- Neoplasia (either of the biliary tree or extraluminal neoplasia leading to lumen compromise)
- Diaphragmatic hernias
- Parasitic infestation of the liver
- Congenital dysplasia

8. Should a coagulation profile be performed on a patient with chronic posthepatic biliary obstruction?

Yes. Fat absorption may be impaired with biliary obstruction; fat-soluble vitamin K is not well absorbed. Coagulation factors VII, IX, and X are vitamin K dependent and may not be produced in quantities sufficient for normal coagulation. Treatment with vitamin K₁ for 24-48 hours before surgery restores adequate vitamin K factors.

9. What is the most common type of biliary neoplasia?

Bile duct carcinoma is the second most common type of hepatic tumor and the commonest type of tumor in the biliary tree.

10. What is cholecystitis?

Inflammation and infection of the gallbladder.

11. What are the most common pathogenic organisms of cholecystitis?

Escherichia coli and *Klebsiella*.

12. When a physician client asks you if Charcot's triad is seen in canine cholecystitis, what is your response?

Although biliary colic (pain) and fever is present, as it is in humans, jaundice is not seen as often as vomiting in dogs.

13. What portion of the biliary tree most commonly ruptures?

CBD.

14. What are causes of biliary ruptures?

- Trauma (bile duct)
- Cholecystitis (gallbladder)
- Cholelithiasis (gallbladder)
- Mucocele (gallbladder)

15. What is a gallbladder mucocele?

Accumulation of congealed bile producing overdistension of the gallbladder and signs of cholangiohepatitis. The bile appears striated and looks similar to a kiwi fruit.

16. What is the treatment for a mucocele?

Cholecystectomy and antimicrobial therapy based on culture/sensitivity.

17. Discuss the preferred method of repair for biliary trauma.

Primary repair alone is usually not possible except in cases of avulsion of the CBD from its duodenal insertion. If trauma to the length of the CBD is minimal, primary closure with stenting via an intraluminal stent may be possible. If the CBD is severely traumatized, biliary diversion, as in cholecystenterotomy, should be performed. Trauma to the hepatic ducts is usually treated by ligation of the duct, and auxiliary routes drain bile from the affected lobe.

18. Discuss the preferred surgical treatment for cholecystitis.

Cholecystectomy is indicated to remove the infected tissue. This procedure involves dissection of the gallbladder from the hepatic fossa, freeing the cystic duct and accompanying vessels, and ligation at the junction with the CBD.

19. What are the indications for a cholecystotomy?

To remove contents from the gallbladder or CBD that cannot be removed by a less invasive method, such as aspiration. When performing a cholecystotomy for cholelith removal, one should consider performing a cholecystectomy because the survival rate is higher with the latter procedure for the treatment of choleliths.

20. When creating a stoma in the gallbladder and intestine for a cholecystenterotomy, what are guidelines for the dimensions of the opening?

Over time, the orifice strictures to approximately half of the original length. The stoma should be either the entire length of the gallbladder, from the apex to the infundibulum, or 4 cm in length, whichever is less.

21. What is the sequela of creating a stoma that is not large enough?

Chronic, recurrent ascending cholangiohepatitis.

22. What is the difference between cholecystoduodenostomy versus cholecystojejunostomy?

Location of the anastomosis of the gallbladder within the intestinal tract (duodenum [more physiologic] or jejunum).

23. What are treatment options for bile peritonitis?

Culture of the peritoneal cavity is indicated, and perioperative and postoperative antibiotics (enrofloxacin, amikacin, trimethoprim/sulfadiazine, second- or third-generation cephalosporin) should be given. The source of the biliary effusion should be identified and treated. High-volume lavage should be performed at the time of surgery. Open abdominal management of severe peritonitis is indicated, with all the attending management concerns (hypoproteinemia, sepsis, nutritional support).

24. What are some prognostic factors of bile peritonitis?

Sterile biliary effusions have a much higher survival rate than those with septic effusions. Average neutrophil count in animals that survive biliary rupture is significantly lower than in those who do not survive.

BIBLIOGRAPHY

1. Besso J, Wrigley R, Gliatto J, et al: Ultrasonographic appearance and clinical findings in 14 dogs with gallbladder mucocele. *Vet Radiol Ultrasound* 41:261-71, 2000.
2. Eich S, Ludwig L: The surgical treatment of cholelithiasis in cats: A study of nine cases. *J Am Anim Hosp Assoc* 38:290-296, 2002.
3. Martin RA, Lanz OI: Liver and biliary system. In Slatter D, editor: *Textbook of small animal surgery*, ed 3, Philadelphia, 2003, W.B. Saunders, pp 708-726.
4. Parchman MB, Flanders JA: Extrahepatic biliary tract rupture: Evaluation of the relationship between the site of rupture and the cause of rupture in 15 dogs. *Cornell Vet* 80:267-272, 1990.
5. Tobias KS: Hepatobiliary system. In Harari J., editor: *Small animal surgery*, Media, Penn, 1996, Williams & Wilkins, pp 143-155.

38. GASTRIC DILATATION–VOLVULUS

Bradley R. Coolman, D.V.M., M.S., Dip. A.C.V.S.

1. What is gastric dilatation–volvulus (GDV)?

An acute, life-threatening, medical and surgical emergency affecting primarily large and giant breeds of dogs. The stomach of affected dogs becomes distended with gas and malpositioned, leading to shock and rapid deterioration of the patient if not properly treated.

2. What causes GDV?

The exact cause of GDV is not known; however, several risk factors have been identified.

3. What are some specific risk factors that have been associated with GDV in dogs?

- Age—middle-aged and old dogs are at an increased risk.
- Body weight—breeds with a higher average adult body weight are at increased risk of GDV. Obesity is not a risk factor.
- Body conformation—dogs with deep, narrow thoracic conformation have an increased risk of GDV.

- Diet—dogs that eat few meals each day or ingest meals rapidly have increased susceptibility to GDV.
- Genetics—Purebred dogs have a higher risk of GDV than mixed-breed dogs.
- History—dogs with a family history of GDV have an increased risk of developing the syndrome.

4. List the clinical signs for a dog with acute GDV.

- Restlessness and pain
- Increased respiratory rates
- Nervous pacing
- Abdominal distention (bloat)
- Repeated vomiting (often nonproductive)
- Hypersalivation (ptyalism)

5. What comes first, dilation or volvulus?

This is the proverbial chicken or the egg question of the GDV syndrome. Most investigators believe that gastric dilation precedes rotation of the stomach. Analysis of the stomach gas from dogs with GDV shows that the gas filling the bloated stomach is essentially room air, and aerophagia is likely the cause of gastric dilation. Chronic partial gastric volvulus without dilation is also reported to occur.

6. In which direction does the stomach normally rotate during GDV?

Usually in a clockwise direction (to 270°) as viewed ventrodorsally into the abdomen (i.e., the position of the patient prepared for a ventral midline laparotomy).

7a-c. Discuss the pathophysiology of GDV.

a. Cardiovascular: Dogs with GDV present in shock. Dilation of the stomach causes compression of the caudal vena cava and portal vein, resulting in sequestration of blood in the caudal half of the body and markedly decreased venous return to the heart (hypovolemic shock). Decreased cardiac output and decreased arterial blood pressure result, which in turn lead to cellular hypoxia and a shift to anaerobic metabolism. Myocardial ischemia can lead to decreased contractility and arrhythmias, which contribute to cardiac dysfunction (cardiogenic shock). Stasis of the portal circulation decreases the ability of the hepatic monocyte-macrophage defense system to clear bacteria and endotoxins from the circulation, and consequently distributive or vasogenic shock may also ensue. Vascular stasis, hypoxia, acidosis, and circulating endotoxin can predispose to the development of disseminated intravascular coagulation.

b. Respiratory: The grossly distended stomach pushes on the diaphragm and results in decreased pulmonary compliance. The respiratory impairment leads to a ventilation-perfusion mismatch, which further decreases blood oxygenation and exacerbates tissue hypoxia.

c. Gastric: Increased luminal pressure and twisting of the stomach on its mesenteric axis causes compression of the thin-walled gastric veins, resulting in vascular stasis and edema of the gastric wall. Avulsion of the short gastric vessels along the greater curvature of the stomach often occurs secondary to volvulus and can contribute to gastric wall ischemia. Ultimately, partial-thickness or full-thickness necrosis of the gastric wall may occur, most commonly along the left side of the greater curvature and fundus.

8. How is GDV diagnosed?

Usually based on signalment, clinical signs, and physical examination.

9. Are abdominal radiographs required to diagnose GDV?

Only for radiologists.

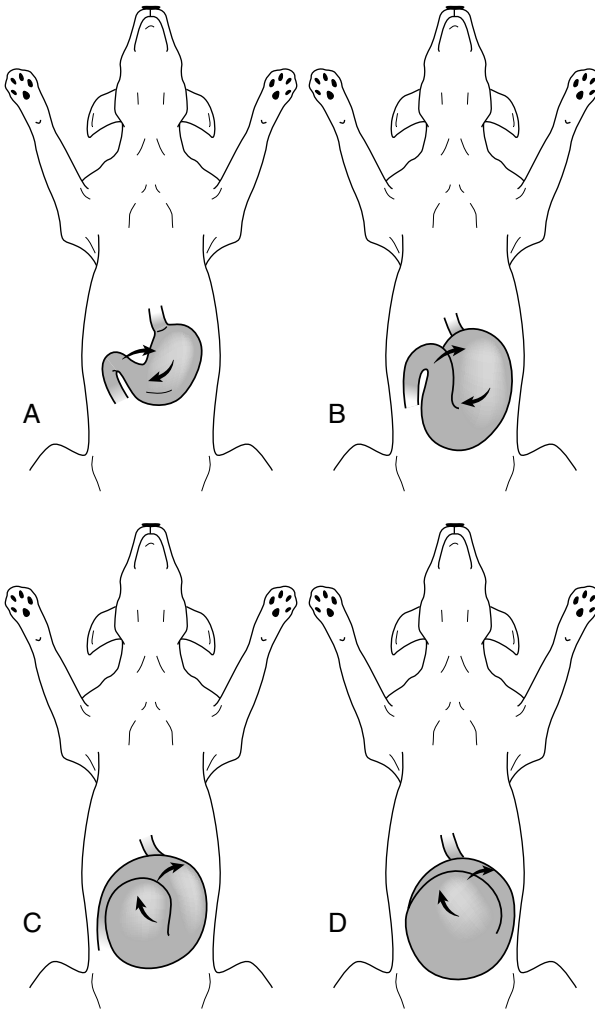


Figure 38-1 From Matthiesen DT: Gastric dilation–volvulus syndrome. In Slatter D, editor: *Textbook of small animal surgery*, ed 2; Philadelphia, 1993, W.B. Saunders, p 580.

10. Which radiographic view is recommended?

The right lateral recumbent view is considered the view of choice for confirming a diagnosis of GDV. Dogs with gastric volvulus have a distinct compartmentalization line between the gas-filled fundus and pylorus (double bubble or pillar sign).

11. Is it important to distinguish between simple gastric dilation and GDV?

No. Dogs with acute gastric dilation should be treated identically to dogs with GDV.

12. List some differential diagnoses for GDV in dogs.

- Mesenteric volvulus
- Splenic torsion

- Ascites
- Hemoabdomen
- Abdominal neoplasia

13. What are the emergency treatments for a dog that presents with acute GDV?

- Aggressive shock treatment (see Chapter 3)
- Gastric decompression with an orogastric tube or via percutaneous trocarization

14. List the goals of surgery for GDV.

- Gastric decompression and repositioning
- Assessment of abdominal organ viability
- Permanent gastropexy of the stomach to the body wall

15. List methods for intraoperative gastric decompression.

- Orogastric tube passed by an assistant and guided through the gastroesophageal junction by the surgeon.
- Trocarization with a large-bore needle (14–18 gauge) attached to the surgical suction hose.
- Temporary gastrostomy tube.

16. Is gastrotomy useful for intraoperative gastric decompression?

Gastrotomy should be avoided if possible and used only if a gastric foreign body or desiccated, packed gastric contents are present.

17. What is the first structure seen during an emergency celiotomy for GDV?

The omentum covering the distended stomach.

18. How is the stomach repositioned in a dog with a 180° clockwise rotation?

Carefully, to avoid organ trauma. With the surgeon standing on the dog's right side, the right hand reaches up toward the dog's left dorsal body wall and grabs the pylorus. The left hand pushes down on the stomach as the right hand gently lifts up and back on the pylorus. The stomach should flip back into a normal position. Complete derotation is confirmed by visualizing the esophagus, pylorus, omentum, and spleen in their normal positions.

19. What percentage of dogs with GDV have gastric necrosis?

Approximately 10%.

20. What criteria are used to determine gastric and splenic viability?

Evidence of gastric necrosis includes gastric contents in the peritoneal cavity, discoloration and thinning of the stomach wall, and lack of active bleeding after gastric incision.

Splenic necrosis, avulsion of splenic mesenteric vessels, and thrombosis of the splenic vessels are indications for splenectomy. An engorged spleen may return to normal size and color several minutes after repositioning.

21. Is intravenous fluorescein dye injection valuable for assessment of gastric viability?

No; it has no advantage over subjective assessment.

22. Which clinical laboratory assay has been described as useful in identifying gastric necrosis in dogs with GDV?

Preoperative plasma lactate concentration greater than 6 mmol/L.

23. Does splenectomy decrease the recurrence rate of GDV in dogs?

No.

24 List methods for partial gastrectomy.

- Surgical resection and two-layer inverting, hand-sewn closure.
- Resection and closure with automated surgical stapling equipment (i.e., TA 90 or GIA 55 staplers, United States Surgical Corporation).
- Invaginating the necrotic portion into the gastric lumen and oversewing of the gastric wall.
- For all gastrectomy techniques, an orogastric tube should be placed first to maintain patency of the esophageal-gastric opening.

25. What techniques are commonly used for permanent gastropexy?

- Tube gastropexy
- Circumcostal gastropexy
- Belt-loop gastropexy
- Incisional gastropexy
- Ventral midline gastropexy
- Laparoscopic gastropexy

26. Which gastropexy method creates the strongest adhesion in experimental cases?

Circumcostal gastropexy.

27. Is the increased strength of the circumcostal gastropexy clinically important?

No. All of the methods listed are associated with a low rate of recurrence (<10%). Surgeons should select a familiar and consistently successful method.

28. Should pyloromyotomy or pyloroplasty be routinely performed on dogs that have GDV?

No. These procedures do not increase gastric emptying rates or prevent future episodes of gastric dilation; they do increase the postoperative complication rates.

29. What is the case fatality rate of dogs with acute GDV?

15-33%.

30. What factors are associated with an increased risk of perioperative mortality?

- Poor physical condition on hospital admission (i.e., depressed or comatose dogs)
- Gastric necrosis or gastric rupture
- Splenectomy or partial gastrectomy
- Preoperative cardiac dysrhythmias
- Disseminated intravascular coagulation

31. List the primary immediate postoperative complications encountered in dogs with GDV.

- Shock
- Ventricular dysrhythmias
- Vomiting and gastritis
- Hypokalemia
- Hypoproteinemia
- Anemia
- Gastric atony
- Gastric necrosis
- Peritonitis
- Disseminated intravascular coagulation
- Death

CONTROVERSY**32. What is the optimal timing of surgery for a GDV patient?**

Most surgeons believe that the dog should be taken to surgery as soon as possible immediately after initiating shock therapy; others argue that the dog should be subjected to surgery only after a more extensive period of medical stabilization (12-24 hours). The timing of surgery ultimately depends on the condition of the patient, the response to shock treatment, the judgment of the attending clinician, and the availability of a surgeon.

33. Should prophylactic gastropexy be recommended?

Valuable working dogs or show dogs of "at risk" breeds may benefit from a prophylactic gastropexy. Dogs with a first-degree relative that had a GDV or a family history of GDV are at higher risk.

In all cases, the costs and risks of prevention versus treatment must be considered.

BIBLIOGRAPHY

1. Brockman DJ, Washabau RJ, Drobatz KJ: Canine gastric dilatation/volvulus syndrome in a veterinary critical care unit: 295 cases (1986-1992). *J Am Vet Med Assoc* 207:460-464, 1995.
2. Brouman JD, Schertel ER, Allen DA, et al: Factors associated with perioperative mortality in dogs with surgically managed gastric dilatation-volvulus: 137 cases (1988-1993). *J Am Vet Med Assoc* 208:1855-1858, 1996.
3. de Papp E, Drobatz KJ: Plasma lactate concentration as a predictor of gastric necrosis and survival in dogs with GDV. *J Am Vet Med Assoc* 215:49-53, 1999.
4. Glickman LT, Glickman NW, Schellenberg DB, et al: Multiple risk factors for the gastric dilatation-volvulus syndrome in dogs: A practitioner/owner case-control study. *J Am Anim Hosp Assoc* 33:197-204, 1997.
5. Glickman LT, Lantz GW, Schellenberg DB, et al: A prospective study of survival and recurrence following the acute gastric dilatation-volvulus syndrome in 136 dogs. *J Am Anim Hosp Assoc* 34:253-259, 1998.
6. Lantz GC: Treatment of gastric dilatation-volvulus. In Bojrab MJ, editor: *Current techniques in small animal surgery*, ed 4, Baltimore, 1998, Williams & Wilkins, pp 223-231.
7. Rawlings CA: Laparoscopic assisted gastropexy. *J Am Anim Hosp Assoc* 38:15-18, 2002.

39. GASTROINTESTINAL FOREIGN BODIES

Bradley R. Coolman, D.V.M., M.S., Dip. A.C.V.S.

1. Why are gastrointestinal foreign bodies a common problem in small animals?

Small animals (especially juveniles) have a high orolingual curiosity. The oropharyngeal entrance to the gastrointestinal tract has a larger diameter than any other portion of the digestive system.

2. What clinical signs are associated with foreign bodies in the stomach and intestine?

- Vomiting
- Dehydration
- Anorexia
- Depression
- Fever
- Abdominal pain

3. List the characteristic radiographic findings in an animal with mechanical obstruction of the intestine.

- Multiple loops of gas-filled or fluid-filled, dilated small intestine
- Radiopaque foreign material in the gastrointestinal tract
- Delayed passage (or retention) of gastrointestinal contrast material

4. Can gastric and intestinal foreign bodies be successfully removed with an endoscope?

Yes, for gastric foreign bodies.

No, for foreign bodies from the small intestine.

5. How long should an internist attempt endoscopic removal of a gastric foreign body before the patient is taken to surgery?

A time limit should be set at the start of the procedure (e.g., 30 minutes) to prevent excessive anesthesia time and patient trauma. The efficiency of removing the foreign body or the ability to decide that surgical retrieval is necessary often increases if the surgeon is present during the endoscopy.

6. Is conservative management (supportive care only) successful for gastric or intestinal foreign bodies?

Limited information is published concerning conservative management of gastrointestinal foreign bodies in small animals. In human patients (mainly pediatrics), 80-90% of ingested foreign bodies will pass without intervention and cause no adverse effects. In one report, 9 of 19 cats with linear foreign bodies responded successfully to conservative management after the sublingually lodged string was freed.

7. What are linear foreign bodies?

String, fabric, thread, or other objects that become fixed proximally in the gastrointestinal tract, extend distally, and cause partial gastrointestinal obstruction.

8. Describe the pathophysiology of a linear foreign body.

After the linear foreign body becomes fixed proximally, the intestine becomes plicated on the string because of repeated peristaltic activity. The linear foreign body becomes taut at the mesenteric border of the intestine and eventually begins to cut into the mucosa. If the string is not removed or released, the foreign body eventually cuts through the bowel. The end result is localized or generalized peritonitis, with extensive adhesions at the mesenteric border.

9. What radiographic findings are characteristic of linear foreign bodies?

- Plication of the intestine with sharp turns and irregular gas bubbles
- Loss of serosal detail or free gas in the abdominal cavity, which indicate bowel perforation and peritonitis

10. Where do linear foreign bodies typically lodge?

- Cats—around the base of the tongue
- Dogs—at the pylorus

11. Where do nonlinear gastric and intestinal foreign bodies typically become lodged?

- Pylorus
- Transverse portion of the duodenum
- Ileocecolic valve

12. List the indications for surgical removal of a gastric or intestinal foreign body.

- Complete gastrointestinal obstruction
- Increased vomiting or abdominal pain
- Fever, lethargy, or deterioration of patient status
- Failure of a foreign body to move (based on radiographs) for more than 8 hours
- Failure to pass a foreign body per rectum in 36 hours

13. What is the surgical treatment for a gastric foreign body?

Gastrotomy. The gastrotomy incision should be made in an avascular region of the body of the stomach and closed in one or two layers using either an appositional or an inverting pattern. Excessive inversion of the stomach should be avoided.

14. What are the surgical treatments for an intestinal foreign body?

Enterotomy made just aboral to the foreign body (in healthy bowel) and closed in a single-layer appositional pattern. Linear foreign bodies typically require a gastrotomy and one or more enterotomies for complete removal.

15. When should intestinal resection and anastomosis be performed?

- If the foreign body obstruction has caused necrosis of the bowel
- If perforation and localized peritonitis are present (i.e., linear foreign body)
- If the viability of the intestine is in question

16. Should a biopsy specimen of the bowel be obtained when removing a foreign body?

Yes, if the bowel is thickened or stenotic at the level of the obstruction.

17. Why should a biopsy be performed in this situation?

Patients can develop a foreign body obstruction secondary to neoplastic impingement into the bowel lumen. Neoplasia must always be considered in middle-aged and older patients.

18. What is the incidence of intestinal wound dehiscence in dogs and cats?

7-26%.

19. What risk factors have been associated with increased rates of intestinal dehiscence in small animals?

- Traumatic intestinal injuries
- Intestinal foreign body
- Peritonitis present at the initial surgery
- Serum albumin <2.5 g/dl

20. What is the average length of time elapsed between intestinal surgery and the identification of gastrointestinal wound dehiscence?

4 days—this corresponds to the end of the lag phase of intestinal healing.

21. What is the mortality rate for patients that experience intestinal dehiscence?

73-80%.

BIBLIOGRAPHY

1. Coolman BR, Ehrhart N, Manfra SM: Healing of intestinal anastomoses. *Compendium Cont Educ Pract Vet* 22(4):363-372, 2000.
2. Coolman BR, Ehrhart N, Manfra SM: Use of skin staples for rapid closure of gastrointestinal incisions in the treatment of canine linear foreign bodies. *J Am Anim Hosp Assoc* 36:542-547, 2000.
3. Evans KL, Smeak DD, Biller DS: Gastrointestinal linear foreign bodies in 32 dogs: A retrospective evaluation and feline comparison. *J Am Anim Hosp Assoc* 30:445-450, 1994.
4. Hedlund CS, Fossum TW: Surgery of the digestive system. In Fossum TW, editor: *Small animal surgery*, ed 2, St Louis, 2002, Mosby, pp 337-387.
5. Michels GM, Jones BD, Huss BT, et al: Endoscopic and surgical retrieval of fishhooks from the stomach and esophagus in dogs and cats: 75 cases (1977-1993). *J Am Vet Med Assoc* 207:1194-1197, 1995.
6. Ralphs SC, Jessen CR, Lopowitz AJ: Risk factors for leakage following intestinal anastomosis in dogs and cats: 115 cases (1991-2000). *J Am Vet Med Assoc* 223:73-77, 2003.

7. Rasmussen L: Stomach. In Slatter D, editor: *Textbook of small animal surgery*, ed 3, Philadelphia, 2003, W.B. Saunders, pp 592-640.
8. Wylie KB, Hosgood G: Mortality and morbidity of small and large intestinal surgery in dogs and cats: 74 cases (1980-1992). *J Am Anim Hosp Assoc* 30:469-474, 1994.

40. GASTRIC OUTFLOW OBSTRUCTION

Joseph Harari, M.S., D.V.M., Dip. A.C.V.S.

1. List the most common causes of gastric outflow obstruction in dogs and cats.

- Foreign bodies
- Pyloric stenosis
- Chronic hypertrophic pyloric gastropathy
- Infiltrative fungal diseases
- Gastric neoplasia
- Pancreatic abscess or neoplasia
- Previous gastric surgery

2. What is pyloric stenosis?

A congenital lesion characterized by a benign thickening of the circular smooth muscle of the pylorus.

3. What is the typical signalment of animals with pyloric stenosis?

Young animals having clinical signs after weaning. Brachycephalic dogs are most commonly affected, especially bulldogs, Boston terriers, and boxers. Siamese cats have also been diagnosed with this condition.

4. What is chronic hypertrophic pyloric gastropathy?

An acquired, benign condition involving hypertrophy (mucosal and/or muscular) of the pylorus.

5. List other names used synonymously with chronic hypertrophic pyloric gastropathy.

- Chronic antral mucosal hypertrophy
- Antral pyloric hypertrophy
- Chronic hypertrophic gastritis
- Acquired pyloric stenosis

6. What is the typical signalment of a patient presenting with chronic hypertrophic pyloric gastropathy?

Middle-aged to older, small-breed dogs weighing less than 10 kg.

7. Is there a gender predisposition in chronic hypertrophic pyloric gastropathy?

Male dogs are affected approximately twice as often as female dogs.

8. What infiltrative fungal disease may cause gastric outflow obstruction?

Pythiosis, caused by *Pithium insidiosum*. Ingested spores penetrate the gastric mucosa, enter lymphatics, and result in the development of granulomas within the submucosa and muscularis, causing gastric outflow obstruction.

9. What is the typical signalment of dogs affected with pythiosis?

Young, large-breed, male dogs living in the Gulf Coast areas of the southeastern United States.

10. What types of gastric neoplasia are seen in dogs and cats?

- Gastric adenocarcinoma—the most common type of gastric neoplasia in dogs.
- Leiomyomas and leiomyosarcomas—smooth muscle tumors. Leiomyomas are the most common benign gastric tumor in the dog.
- Lymphoma—the most common type of gastric neoplasia in the cat; also seen in dogs.

11. Which portions of the stomach are usually affected with gastric neoplasia?

- Adenocarcinomas—pyloric antral region or along the lesser curvature
- Leiomyomas—the cardia
- Lymphoma—discrete masses of the gastric wall or a diffusely infiltrative disease

12. What is the typical signalment of a patient presenting with gastric neoplasia?

Older dogs (8-9 years of age for adenocarcinoma). There is a breed predisposition in Belgian shepherd dogs, and male dogs of this breed are more frequently affected than females.

There is a breed predisposition for leiomyomas in beagles, with very old dogs (>15 years) affected most commonly.

Lymphoma affects primarily middle-aged to older dogs (average 6 years).

13. Describe the common clinical signs seen in patients with gastric outflow obstruction.

Chronic intermittent vomiting that may be projectile. Cats, especially, may regurgitate and have esophagitis. Some animals may be dehydrated and have electrolyte and acid-base imbalances, depending on the chronicity and severity of the obstruction.

14. What diagnostic tests are useful when working up a patient with gastric outflow obstruction?

- Complete blood count, chemistry profile, and urinalysis
- Abdominal radiographs—usually unrewarding, but may reveal an enlarged stomach
- Contrast radiographs—filling defects, irregular mucosal surfaces, gastric wall thickening, or delayed gastric emptying
- Thoracic radiographs—to evaluate for metastatic disease
- Abdominal ultrasound examination—to evaluate for metastatic disease
- Gastroscopy—the best diagnostic test, to identify and biopsy the lesion

15. What is the definitive treatment for gastric outflow obstruction?

Surgery.

16. What medical management should be provided before performing surgery?

The patients should be stabilized by rehydrating and correcting electrolyte and acid-base abnormalities. If esophagitis is present, H₂-receptor blockers or a protein-pump inhibitor should be administered. Perioperative antibiotics may be started preoperatively.

17. List the surgical procedures that can be used for treatment of gastric outflow obstruction.

- Fredet-Ramstedt pyloromyotomy
- Heineke-Mikulicz pyloroplasty
- Y-U pyloroplasty
- Billroth I gastroenterostomy
- Billroth II gastroenterostomy

18. What type of suture material should be used when closing gastric incisions?

Synthetic, monofilament, absorbable suture material, usually in 3-0 or 4-0 sizes for most small animal patients. Chromic gut suture material should not be used because it is rapidly removed when exposed to digestive enzymes and does not reliably retain its holding strength for an adequate period to allow for sufficient wound healing.

19. What is a Fredet-Ramstedt pyloromyotomy?

An incision through the serosa and muscularis over the pylorus, without penetrating the submucosa or mucosa. It is the least aggressive of the pyloric surgeries and used to be recommended for minor pyloric outflow obstructions (congenital pyloric stenosis). Because of rapid healing and fibrosis of the pyloromyotomy incision, long-term efficacy of this procedure is questioned, and many surgeons no longer recommend it.

20. Who were Fredet and Ramstedt?

Wilhelm Ramstedt (1867-1963) was a German surgeon who described pyloromyotomy. At the same time, Pierre Fredet (1870-1946), a French surgeon, reported a similar procedure.

21. What is a pyloroplasty?

One or more full-thickness incisions through the pylorus with subsequent suturing of the pyloric incisions together in a different direction, widening the gastric outflow tract. Pyloroplasty is indicated with mild pyloric outflow obstruction, when full-thickness excision of the gastric wall is not necessary to relieve the obstruction.

22. What is the Heineke-Mikulicz pyloroplasty?

A full-thickness, longitudinal incision centered over the pylorus on the ventral surface of the pylorus. The incision extends equal distances into the pyloric antrum and proximal duodenum and is closed transversely using a simple interrupted suture pattern.

23. Who were Heineke and Mikulicz?

Walter Hermann Heineke (1834-1901) was a German surgeon. Little information regarding his career is available from surgery history textbooks. Johann von Mikulicz-Radecki (1850-1905) began his career as an assistant to Billroth in Vienna. He was an active contributor to the surgical literature and is credited with being the first surgeon to require facemask usage during operations.

24. Describe the Y-U pyloroplasty.

An advance flap pyloroplasty procedure in which a full-thickness Y-shaped incision is made over the duodenum, pylorus, and pyloric antrum. The incision is then closed in a U shape.

25. What are the advantages of the Y-U pyloroplasty over the Heineke-Mikulicz pyloroplasty?

Adequate exposure is afforded to allow excessive pyloric mucosa to be resected. The longitudinal direction of the incisions results in less alteration of pyloric function.

26. What is a Billroth I gastroenterostomy?

A pylorectomy with a gastroduodenostomy. It is indicated when full-thickness resection of the stomach wall is required to relieve the obstruction and when the disease is localized to the pylorus and distal pyloric antral region.

27. What is a Billroth II gastroenterostomy?

A distal gastrectomy with gastrojejunostomy. It is indicated when extensive, full-thickness resection of the distal portion of the stomach, pylorus, and proximal duodenum is necessary and when the extent of the resection precludes the surgeon from performing an end-to-end anastomosis between the remaining stomach and duodenum.

28. Who was Billroth?

Theodor Billroth (1829-1894) was Germany's most celebrated surgeon. He was an outstanding surgical technician able to bring his experimental successes to the practical side of clinical surgery. He established one of the earliest surgical training programs at the University of Vienna, authored several texts, and pioneered numerous gastrointestinal surgical procedures.

29. What adjacent anatomic structures must be carefully protected during a gastroenterostomy?

The common bile duct and pancreatic ducts.

30. What treatment is appropriate if either of these structures becomes damaged during the gastroenterostomy or if the disease process involves these structures?

A cholecystoenterostomy may be necessary to reestablish biliary outflow from the gallbladder. If the pancreatic ducts are damaged, the patient may develop pancreatic exocrine insufficiency and needs to be treated with enzymes to allow for food digestion.

31. What complications may be seen in association with pyloromyotomy?

Inadequate long-term relief from the clinical signs associated with most types of gastric outflow obstruction. Consequently, it is recommended only for use in mild cases of congenital pyloric stenosis.

32. What complications may be seen in association with pyloroplasty?

- Suture line dehiscence or leakage and peritonitis
- Inadequate resection of tissues resulting in inadequate relief of clinical signs
- Duodenal-gastric reflux (is not as much of a problem with the Y-U pyloroplasty)

33. What complications may be seen in association with gastroenterostomy?

- Suture line dehiscence or leakage and peritonitis
- Inadequate resection of tissues resulting in inadequate relief of clinical signs
- Recurrence of neoplastic disease at the surgical site
- Metastasis of malignant neoplasms

34. What is the prognosis for a patient with surgically treated pyloric stenosis?

Excellent, if the condition is treated properly.

35. What is the prognosis for a patient with surgically treated chronic hypertrophic pyloric gastropathy?

Excellent. Surgery should be curative for this disease, assuming all abnormal tissue was resected.

36. Discuss the prognosis for a patient with gastric neoplasia that has been surgically treated.

If the tumor is benign (i.e., leiomyoma), surgery should be curative. Most gastric tumors are malignant, however, and are usually relatively refractory to adjunct chemotherapy. Consequently a guarded to poor prognosis for long-term survival must be given in these cases. The exception is lymphoma, which may respond to chemotherapy.

BIBLIOGRAPHY

1. Fossum TW: Surgery of the stomach. In Fossum TW, editor: *Small animal surgery*, ed 2, St Louis, 2002, Mosby-Year Book, pp 360-363.
2. Fossum TW: Presumptive iatrogenic gastric outflow obstruction associated with prior gastric surgery. *J Am Anim Hosp Assoc* 31:391-395, 1995.
3. Horstman CL: Gastric outflow obstruction after ingestion of wood glue in a dog. *J Am Anim Hosp Assoc* 39:47-51, 2003.
4. Swann HM: Canine gastric adenocarcinoma and leiomyosarcoma. *J Am Anim Hosp Assoc* 38:157-164, 2002.

41. INTUSSUSCEPTION

Barbara R. Gores, D.V.M., Dip. A.C.V.S.

1. Define intussusception.

An intussusception is the prolapse of one part of the intestine into the lumen of an immediately adjoining part. The portion entering the adjoining part is called the intussusceptum. The part receiving the bowel is called the intussusciens. Jejunum and ileum are most commonly involved; however, ileum into colon and stomach into esophagus also occur. The intussusception may be sliding (first forming, then self-reducing) and produce resolving clinical signs. Intussusceptions are usually a strangulating obstruction of the bowel.

2. What are the types of intussusception?

- Colic—involving segments of the large intestine
- Enteric—involving only the small intestine
- Ileocolic—ileum prolapses through the ileocecal valve into the colon
- Cecocolic—cecum prolapses into the colon
- Gastroesophageal—stomach prolapses into the esophagus

3. What causes intussusception?

The exact cause is unknown. It is considered a sign of an underlying disorder, such as:

- Parvovirus infection
- Severe intestinal parasitism
- Intestinal obstruction:
 - Foreign body
 - Mass (neoplastic, fungal, or granulomatous)

4. List the clinical signs of a patient with an intussusception.

- Vomiting (severity depends on location)
- Abdominal pain
- Melena or hematochezia
- Palpable abdominal mass

5. What is the differential diagnosis for intussusception?

- Intestinal foreign body
- Intestinal mass (neoplastic, fungal, granulomatous)
- Abdominal abscess
- Intestinal volvulus
- Inflammatory bowel disease
- Peritonitis

6. How is the diagnosis made?

1. Recognition of classic clinical signs.
2. Palpation of a bowel loop leading into an abdominal mass or a sausage-like mass associated with the intestines.
3. Survey radiography indicating bowel obstruction—gas-dilated or fluid-dilated loops of intestine proximal to the intussusception and a tissue density mass in the abdomen.

4. Contrast radiography:
 - a. Upper gastrointestinal view shows obstructive pattern sometimes with constriction of the dye column.
 - b. Barium enema may outline the intussusciptions.
5. Ultrasonography.

7. What is the initial medical management?

Correction of electrolyte, acid-base, and fluid imbalances with intravenous crystalloids, corticosteroids, antibiotics, and glucose.

8. When should surgery be performed?

After hemodynamic resuscitation or if worsening clinical status despite medical treatments.

9. Discuss the surgical options.

Manual reduction

- The bowel proximal to the intussusception is gently supported, while the intussusceptum is squeezed out of the intussusciptions.
- There is no correlation between the duration of signs and ability to reduce the intussusception manually.
- The degree of damage is related to the degree of vascular compromise.
- Small serosal tears may occur and do not necessarily compromise the bowel wall (think of pyloromyotomy incisions).
- Enteroplication may be performed, but is controversial.

Resection and anastomosis:

- Assess bowel viability to decide if resection is necessary.
 - Color
 - Peristalsis
 - Arterial pulsations
 - Pulse oximetry
 - Intravenous fluorescein dye injection—lack of fluorescence under ultraviolet light
- Consider for an irreducible lesion, questionable viability, or tearing through the muscularis layer.

10. How is intestinal resection and anastomosis performed?

Isolate affected bowel and ligate mesenteric vascular supply. Gently milk intestinal contents away from lesion and apply noncrushing (Doyen) forceps to remaining intestine. Angling the clamps and incision permits luminal parity between segments. Anastomosis is via a single-layer, simple interrupted or continuous approximating pattern. To reduce mucosa eversion, excess tissue can be resected before anastomosis or intramural sutures are placed to avoid the lumen. Synthetic absorbable monofilament or nonabsorbable monofilament sutures are used.

11. Can skin staplers be used for intestinal anastomosis?

Yes; simple, safe, and rapid end-to-end anastomoses can be performed.

12. How can leakage from anastomotic sites be minimized?

- Good operative technique
- Wrapping of the site with omentum
- Serosal patching via attachment of adjoining bowel loops

13. What is short-bowel syndrome?

Intractable diarrhea associated with malabsorption and bacterial overgrowth secondary to extensive (70-80%) bowel resection (with or without ileocecal valve function).

14. What is the postoperative care?

- Nothing by mouth for 12 hours.
- Water, then bland food at 12-24 hours.
- Antibiotics for 7 days if there is serosal tearing.
- Start feeding with mild foods when consistent borborygmus are heard.
- Continue to correct electrolyte and fluid deficits as required.
- Monitor for signs of intestinal breakdown and leakage.

15. What are the commonest postoperative complications after reduction of an intussusception?

- Recurrence of intussusception
- Breakdown of anastomosis
- Peritonitis

CONTROVERSY**16. Should enteroplication be performed after reduction or resection?***For*

Of patients that do not receive an enteroplication, 11-25% have another intussusception in the postoperative period. Enteroplication is a simple technique of suturing the antimesenteric borders of the bowel side-by-side in a series of gentle loops using an absorbable suture. It has been recommended that three loops of plicated bowel be used proximal and distal to the anastomosis or reduced intussusception.

Against

Fully 75-97% of patients do not suffer another intussusception after surgery, and the technique may increase operating time in a patient who is compromised. There is also a potential for complications directly related to the procedure. The complication rate (19%) is the same as the recurrence rate for dogs not undergoing enteroplication; the surgeon must, therefore, decide whether it needs to be routinely performed.

BIBLIOGRAPHY

1. Applewhite AA: Diagnosis and treatment of intussusceptions in dogs. *Comp Contin Educ Pract Vet* 24:110-126, 2002.
2. Applewhite AA: Complications of enteroplication for the prevention of intussusception recurrence in dogs: 35 cases (1989-1999). *J Am Vet Med Assoc* 219:1415-1418, 2001.
3. Brown DC: Small intestines. In Slatter D, editor: *Textbook of small animal surgery*, ed 3, Philadelphia, 2002, W.B. Saunders, pp 644-664.
4. Kyles AE, Schneider TA, Clare A: Foreign body intestinal perforation and intra-abdominal abscess formation as a complication of enteroplication in a dog. *Vet Rec* 143:112-113, 1998.
5. Oakes MG: Enteroplication to prevent recurrent intestinal intussusception. In Bojrab MJ, editor: *Current techniques in small animal surgery*, ed 4, Baltimore, 1998, Williams & Wilkins, p 254.
6. Patsikas MN: Ultrasonographic signs of intestinal intussusception associated with gastroenteritis in 19 young dogs. *J Am Anim Hosp Assoc* 39:57-66, 2003.

42. INTESTINAL VOLVULUS

Joseph Harari, M.S., D.V.M., Dip. A.C.V.S.

1. What is intestinal volvulus?

Abnormal twisting of the bowel on its mesenteric axis. It can include intestinal torsion, which is a rotation of the bowel along its long axis.

2. What are the patient data for this condition?

Infrequently identified in veterinary patients, intestinal volvulus occurs in young, medium to large dogs presented with peracute abdominal discomfort and pain, vomiting, bloody diarrhea, shock, and unexpected death. German shepherd dogs were most often reported as affected patients. Associated events before hospital admission include athletic activity, trauma, gastrointestinal disease, and dietary indiscretion.

3. What diagnostic parameters are useful in identifying the condition antemortem?

- Peracute, highly morbid clinical signs.
- Radiographic evidence of severe bowel distention.
- Abdominocentesis yielding a modified transudate.
- Blood work variable.
- Ultrasonography and laparoscopy may help determine diagnosis.
- Surgery or necropsy provides conclusive evidence.

4. What treatments should be instituted?

- Immediate fluid resuscitation for shock, including acid-base restoration
- Corticosteroid and antibiotic medications
- Exploratory celiotomy

5. List other conditions that should be considered in the differential diagnosis.

- Cecocolic volvulus
- Intestinal entrapment
- Gastric dilation or volvulus
- Splenic torsion
- Intestinal obstruction or intussusception
- Pancreatitis
- Hemorrhagic gastroenteritis
- Viral enteritis

6. What gross anatomic changes or pathology have been found at surgery or necropsy with this condition?

- Dilated, discolored, and ischemic bowel loops rotated clockwise around the mesenteric axis
- Thrombosis of the mesenteric vasculature

7. Which surgical procedures are recommended?

- Derotation and repositioning of the bowel and mesentery
- Intestinal resection and anastomosis
- Abdominal lavage and drainage
- Intraoperative euthanasia when the severity of the condition warrants

8. What conditions are the pathologic basis for the high degree of morbidity (or mortality) associated with intestinal volvulus?

- Intestinal obstruction and hypoxia
- Vascular compromise
- Endotoxemia
- Circulating shock
- Cardiovascular failure
- Postresuscitation injury

9. What is meant by postresuscitation injury?

After restoration of blood pressure, continued ischemia and progressive tissue injury may occur because of persistent hypoperfusion (no reflow phenomenon), reperfusion injury, and oxygen debt.

10. What is meant by reperfusion injury?

Toxic metabolites accumulating during ischemia are washed out during reflow and delivered to distant organs. These oxygen radicals react with cell membrane lipids (peroxidation) to produce a chain reaction of toxin generation and cell injury.

11. What is the prognosis for this disease?

Grave; mortality is nearly 100%.

BIBLIOGRAPHY

1. Cairo J, Font J: Intestinal volvulus in dogs: A study of four clinical cases. *J Sm Anim Pract* 40:136-140, 1999.
2. Carberry C, Flanders JA: Cecal-colic volvulus in two dogs. *Vet Surg* 22:225-228, 1993.
3. Carberry C, Harvey HJ: Small intestinal volvulus in a dog. *Comp Cont Educ Pract Vet* 11:1322-1325, 1989.
4. Shealy PM, Henderson RA: Canine intestinal volvulus. *Vet Surg* 21:15-19, 1992.
5. Wingfield, WE, Raffe MR: *The veterinary ICU book*, ed 1, Jackson Hole, Wyo, 2002. Teton New Media, pp 43-44

43. PERITONITIS

Mary K. Quinn, D.V.M., MS, Dipl. A.C.V.S.

1. What is the function of the peritoneum?

The peritoneum is a semipermeable membrane that lines the abdominal cavity and covers the visceral surface of the abdominal organs. The peritoneum produces a small amount of fluid that lubricates the viscera, removes excessive fluid and small particulate matter, and deposits fibrin for the formation of adhesions.

2. What is peritonitis?

Peritonitis is inflammation of peritoneum. There are a number of ways to classify peritonitis: primary versus secondary, acute versus chronic, localized versus generalized, and septic versus aseptic.

3. What is the most common form of peritonitis in dogs?

Secondary, generalized septic peritonitis.

4. List some common causes of aseptic peritonitis.

- Mechanical and foreign object-induced peritonitis
- Enzymatic from pancreatitis
- Starch granulomatous peritonitis
- Chemical peritonitis
- Parasitic peritonitis
- Urine peritonitis (usually aseptic)
- Bile peritonitis (usually aseptic)

5. List some of the sources of septic peritonitis.

- Leakage from the gastrointestinal tract
- Ruptured pancreatic, liver, prostatic, splenic abscesses
- Genitourinary tract
- Secondary to peritoneal dialysis
- Penetrating abdominal wound
- Surgical contamination

6. What are the clinical signs of a patient with peritonitis?

- Anorexia
- Vomiting
- Depression
- Pyrexia
- Dehydration
- Shock (weak femoral pulse)
- Abdominal pain
- Abdominal distention

7. What is the most useful diagnostic test for peritonitis?

Abdominocentesis. The cytologic characteristics of peritoneal fluid from an animal with septic peritonitis include: cloudy fluid with some color, large ($>500/\mu\text{l}$) numbers of degenerate neutrophils, and the presence of intracellular bacteria. A complete blood count, chemistry panel, abdominal ultrasound, and abdominal radiographs should also be performed.

8. What are the cytologic characteristics of a postoperative peritoneal tap?

Inflammation is created when abdominal surgery is performed regardless of the surgeon's skill. A postoperative peritoneal tap has 7000-9000 leukocytes/ μl with mild to moderate peritonitis and more than 9000 leukocytes/ μl with severe peritonitis. Intracellular bacteria should *not* be present.

9. What is the initial treatment for patients with peritonitis?

Aggressive fluid resuscitation is required in most cases. A combination of crystalloids and colloids can be used. Alterations in fluid therapy are based on serum electrolytes analysis. Antimicrobial therapy should be instituted as soon as peritoneal fluid samples have been collected for culture and sensitivity. A third-generation cephalosporin or ampicillin plus an aminoglycoside are generally recommended.

10. What are the goals of surgery for the treatment of septic peritonitis?

Surgery allows the diagnosis, correction, or elimination of the source bacterial infection and a decrease in the amount of bacteria, foreign material, inflammatory cells, and inflammatory mediators. Exploratory laparotomy can also establish peritoneal drainage and postoperative enteral nutrition.

11. What are the problems with peritoneal drainage?

A number of different materials and drain types have been evaluated for drainage of the peritoneal cavity. However, most types of drains inadequately empty the entire peritoneal cavity. In addition, the omentum commonly occludes the lumen of the drain or the drain exit sites. Acquired bacterial infections of the peritoneum may also occur with all methods of peritoneal drainage. The ideal method of peritoneal cavity drainage remains a matter of controversy.

12. What is open peritoneal drainage?

Open peritoneal drainage is accomplished by the placement of loose simple continuous monofilament suture to close the linea alba. A 1-cm to 6-cm gap is left between wound edges. Some surgeons also fix the omentum to areas of questionable viability to prevent it from migrating to the linea and occluding the open abdominal incision. The wound is then covered with sterile bandages.

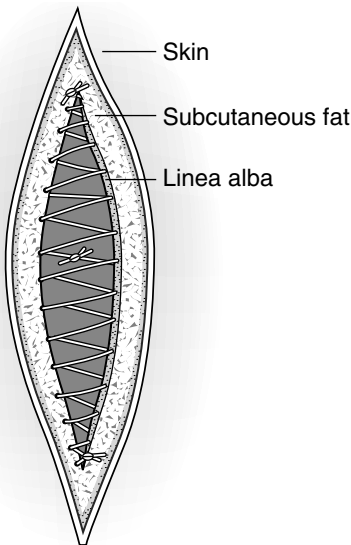


Figure 43-1 Simple continuous suture pattern used to close the linea alba loosely during open peritoneal drainage.

13. What is the postoperative management for patients with open peritoneal drainage?

The patient should be maintained in an intensive care unit in order to receive 24-hour care. Large volumes of fluid, protein, and some red blood cells are lost in the peritoneal drainage. Hydration status, albumin, electrolyte levels, and the hematocrit should be monitored and supported as needed. A closed urinary collection system should be placed in male dogs to prevent bandage soiling. The patient must be monitored to prevent disruption of the bandage.

14. How is the bandage changed?

The bandage is changed at least once daily. It may need to be changed more frequently if it becomes wet from the abdominal drainage, or if it is soiled from the outside. The bandage is changed with aseptic technique. Omental adhesions can be gently broken down with a sterile, gloved finger as needed. Bandages can usually be changed with the patient awake. Bandage materials will need to be sterilized prior to use.

15. When can the abdominal cavity be closed?

The abdominal cavity can be closed when there is gross improvement in the color and clarity of the drainage and progressive decrease in the volume of the drainage, and when

cytologic evaluation of the fluid reveals a decrease in cellular toxicity and absence of bacteria.

16. Should the peritoneal cavity be cultured at the time of closure?

Yes. It is not uncommon to obtain a positive culture from the peritoneal cavity at the time of abdominal closure. A nosocomial infection should be considered when the culture results differ from those taken at the initial surgery. Treatment for 1-2 weeks with an appropriate antibiotic is recommended. The presence of the same organism as was obtained at the first surgery may mean there is continued contamination of the peritoneum. Decisions about further medical and surgical treatment in this case depend on the patient's overall clinical status.

17. What about laparoscopic treatment?

The use of laparoscopy for the treatment of septic peritonitis in small animals has not been reported. In humans, laparoscopy has been used for the diagnosis and treatment of appendicitis and bacterial peritonitis. Some research has found laparoscopy to be detrimental in cases of peritonitis because of the diffuse damage to the peritoneum caused by insufflation. Further research is warranted on the topic.

18. What is the prognosis for septic peritonitis?

With advancements in critical care medicine, survival of patients with septic peritonitis has improved over the years. However, caution must be exercised when evaluating retrospective studies of this condition because of variabilities in case presentation and patient management. The mortality rate is generally around 50% both for open peritoneal drainage and in cases that are treated with correction of the underlying cause, peritoneal lavage, and aggressive postoperative care.

19. Are there ways to protect an anastomosis or enterotomy in the face of peritonitis?

Peritonitis has been associated with an increased risk of suture line disruption and leakage because of an increase in proteolytic activity. The suture line can be protected in the following ways:

- Serosal patching
- Omentalization
- Use of suture material (synthetic absorbable or nonabsorbable suture) that will provide prolonged wound support
- Avoid use of chronic gut

CONTROVERSY

20. Can septic peritonitis be treated surgically without abdominal drainage?

This is a controversial issue, as it has been generally accepted that some form of drainage is needed in cases of septic peritonitis. However, a recent report on the surgical treatment of septic peritonitis without postoperative drainage revealed that the mortality rate in dogs treated with surgical correction of the cause of the peritonitis, aggressive peritoneal lavage, appropriate antibiotics, and supportive therapy was not unlike the mortality of dogs treated with open peritoneal drainage. This suggests that when the source of the bacterial contamination is identified and corrected, the abdomen can be closed provided aggressive postoperative care is administered.

BIBLIOGRAPHY

1. Kirby BM: Peritoneum and peritoneal cavity. In Slatter D, editor: *Textbook of small animal surgery*, ed 3, Philadelphia, 2003, W.B. Saunders, pp 414-445.
2. Lanz OI, Ellison GW, Bellah JR, Weichman G, et al: Surgical treatment of septic peritonitis without abdominal drainage in 28 dogs. *J Am Anim Hosp Assoc* 37: 87-92, 2001.
3. Staatz AJ, Monnet E, Seim HB: Open peritoneal drainage versus primary closure for the treatment of septic peritonitis in dogs and cats: 42 cases (1993-1999). *Vet Surg* 31:174-180, 2003.

44. MEGACOLON

Joseph C. Glennon, V.M.D., Dip. A.C.V.S.

1. What is the anatomy of the colon?

The colon is divided into three regionally continuous portions: ascending, transverse, and descending. The ascending portion begins at the ileocolic valve on the right side of the abdomen and runs cranially ending at the right colic flexure (hepatic flexure). The transverse colon starts at the right colic flexure, runs transversely from right to left, and ends at the left colonic flexure (splenic flexure). The descending colon begins at the left colonic flexure and runs caudally along the left side of the abdomen to the pelvic inlet, where it becomes the rectum. The descending colon is the longest segment. The cecum is a diverticulum of the proximal colon separated by a cecocolic orifice located just distal to the ileocecal sphincter.

2. What is the blood supply to the colon?

The ileocolic artery, which arises from the cranial mesenteric artery, supplies the proximal portion. The branches of the ileocolic artery supply the cecum, the right colic artery, the ascending colon, and part of the transverse colon; and the middle colic artery supplies part of the transverse and half of the descending colon. The remainder of the descending colon is supplied by the left colic artery (some anastomoses with the middle colic artery), and the blood supply from these vessels to the colon is by numerous vasa recti. The caudal mesenteric artery also gives rise to the cranial rectal artery, which primarily supplies the rectum; however, it also supplies a short segment of the terminal colon via the vasa recti. Venous drainage is similar to the arterial supply.

3. What is the nerve supply to the colon?

The intrinsic portion is from the submucosal (Meissner's) plexus and myenteric (Auerbach's) plexus. The intrinsic innervation is responsible for intestinal contractions that occur even in the absence of extrinsic innervation. The extrinsic portion is from parasympathetic and sympathetic innervation. The parasympathetic (cholinergic) innervation is from the vagus and pelvic nerves. The sympathetic (adrenergic) innervation is from the paravertebral sympathetic trunk via the abdominal sympathetic ganglia. Parasympathetic innervation stimulates smooth muscle contraction, and sympathetic innervation suppresses smooth muscle activity.

4. What is the function of the colon?

The proximal colon functions to absorb water from the fecal material via an osmotic gradient created by the active absorption of sodium. During this process, bicarbonate ions are secreted in exchange for chloride ions. Potassium is lost from extracellular fluid by an active transport mechanism, secretion of mucus, and desquamation of mucosal epithelial cells. The distal colon functions to store the dehydrated fecal material. Numerous nutrients including vitamin K are synthesized in varying degrees by colonic bacteria. This is of little significance in the canine and feline.

5. What is megacolon?

Enlarged colon. It is not a specific disease but a descriptive term for the clinical signs of chronic constipation associated with increased colonic diameter and progressive colonic inertia (hypomotility). It represents the end stage of a condition that usually results in intractable constipation.

6. What is the difference between constipation and obstipation?

Much discomfort. Constipation is “crowding together of feces,” whereas obstipation is unrelievable constipation.

7. What are the causes of megacolon?

- Idiopathic: Unknown etiology. Generalized dysfunction of colonic smooth muscle, or intrinsic/extrinsic innervation. Most commonly seen in middle age to older cats; rare in the dog.
- Congenital: Sacral agenesis or dysgenesis (Manx cats); segmental agangliosis (two cats); absent myenteric ganglia (two cats)
- Acquired: Spinal cord trauma; pelvic fracture nonunion; chronic sacroiliac luxation, perineal hernia; perianal fistula; proctitis; rectal strictures; anal sac disease; chronic colonic inflammation; neoplasia; foreign body; dietary indiscretion; behavioral; endocrine (hypothyroidism); atresia ani; electrolyte imbalances (hypercalcemia, hypokalemia)

8. What is Hirschsprung’s disease?

A congenital disease in humans characterized by absence of ganglionic segments in the wall of the colon. The aganglionic segment remains tonically contracted and the colon proximal to this segment is dilated. This condition has not been documented in the dog or cat.

9. What are the common clinical signs of megacolon?

Clinical signs include tenesmus, anorexia, depression, weakness, vomiting, weight loss, and distended or possibly painful abdomen. Scant amount of feces or paradoxical diarrhea may occur due to liquid fecal matter passing around fecal concretions.

10. What is passage of bloody feces?

Hematochezia.

11. What are the common physical examination findings?

Lean body condition, poor hair coat, depression, and dehydration. Abdominal palpation reveals a firm, large tubular structure (feces filled colon) in the abdomen. The abdomen may be painful. Digital rectal examination reveals hard feces within the rectum.

12. What other diagnostics may be useful?

- Radiography: Distended colon filled with feces. The presence of pelvic, sacral, or coccygeal lesions should be noted. Positive contrast enema can help identify strictures or neoplasia.
- Ultrasonography and colonoscopy; used to identify strictures or neoplasia.

13. What is the treatment of megacolon?

It must be determined whether the megacolon is idiopathic, congenital, or acquired. If possible, the underlying etiology should be addressed first.

- Medical: Dehydration, electrolyte and acid-base imbalances need to be corrected. For immediate relief, evacuation of feces can be accomplished by stool softeners, enemas, and or manually (digitally or with instrumentation). General anesthesia may be required. Long-term management consists of high-fiber diets, stool softeners, bulk laxatives (canned pumpkin), and periodic enemas. Prokinetic drugs (cisapride) can be used once the colon has been evacuated; however, it appears to have limited usefulness.
- Surgery: Indicated in cases of chronic constipation that are refractory to medical therapy. Idiopathic megacolon in the cat is best managed by subtotal colectomy, which has minimal complications and good long-term results. Subtotal colectomy in the dog is also minimally complicated; however, chronic diarrhea, electrolyte imbalances, and bacterial overgrowth of the small intestine may occur, resulting in a less than favorable outcome.

14. Is presurgical bowel preparation necessary?

In most cases, immediate preoperative enemas are not necessary. If an enema is required, it is preferable that it be performed 3 to 4 days prior to surgery so the bowel is not inflamed and there is a minimum of dry feces at the time of surgery.

15. Are presurgical antibiotics necessary?

Parenteral prophylactic antibiotics effective against gram-negative aerobic and anaerobic organisms should be administered.

16. Should the ileocolic valve be preserved?

The ileocolic valve minimizes access of colonic bacteria to the small intestine. Removal of the valve can result in bacterial overgrowth in the small intestine and deconjugation of bile acids. This does not appear to be a problem in the cat; therefore preservation is not necessary. Removal allows for a tension-free ileocolic anastomosis. In the dog, bacterial overgrowth in the ileum causes long-term problems; therefore preservation of the valve is recommended.

17. How much of the descending colon should be removed?

As much as possible. In general, the colon is transected approximately 2-4 cm cranial to the pubis.

18. What vessels should be transected?

If the ileocolic valve is removed, transect the ileal arteries and veins, ileocolic arteries and veins, caudal mesenteric artery and vein, and the cranial rectal artery and vein. If the ileocolic valve is preserved, transect the right colic, middle colic, and caudal mesenteric vessels. In the canine, do not transect the caudal mesenteric artery and vein or the cranial rectal artery and vein. Transect only the left colic artery and vein and the vasa recta from the cranial rectal artery.

19. How should the anastomosis be performed?

If removing the ileocolic valve, an end-to-end ileocolostomy is performed. The luminal disparity can be corrected by transecting the smaller lumen bowel at an oblique angle or removing a wedge from the antimesenteric border and transecting the larger lumen bowel at a perpendicular angle. If the ileocolic valve is preserved, an end-to-end colocolostomy is performed. Side-to-end or side-to-side anastomosis is not necessary.

20. What type of suture and pattern should be employed?

In nondebilitated patients, a 3-0 or 4-0 monofilament absorbable material (polydioxanone, poliglecaprone25, or polyglyconate) is recommended. In debilitated or hypoalbuminemic patients, a 3-0 or 4-0 monofilament nonabsorbable material (nylon, polybutester, polypropylene) is preferred. In all cases, full-thickness simple interrupted pattern is utilized.

21. Can internal staplers be used?

A ring type (end-to-end anastomosis) stapler can be used. Anastomosis can be accomplished by inserting the instrument through an incision in the antimesenteric border of the cecum or colon. Upon completion of the anastomosis, the antimesenteric enterotomy can be closed with a linear stapler or by suture. The instrument can also be introduced transanally; however, in the cat the diameter of the anus and pelvic canal may be too small to accommodate the instrument.

22. What is the postoperative care?

Provided there is no gross abdominal contamination during surgery, antibiotics are not indicated beyond the perioperative period. Hydration status should be carefully monitored for several days after surgery because the patient will have loose stools. Fluid supplementation via intravenous or subcutaneous route may be necessary. Analgesics should be administered as necessary.

Food should be offered within the first 24 hours after surgery to help maintain nutritional status. Tenesmus, soft to liquid stool, and melena should be anticipated for several days after surgery.

23. What are the surgical complications associated with subtotal colectomy?

Dehiscence, leakage, peritonitis, stricture formation, ischemic bowel necrosis, and abscess formation are possible but uncommon.

24. Will the patient have diarrhea or fecal incontinence?

A soft formed stool should be expected along with an increased frequency of defecation (3-4 times/day). In cats, the stool generally will become more firm over 6 weeks. Occasionally, it may take 4-6 months for the stool to become firm. Rarely will diarrhea persist. Persistent diarrhea may result from removal of the ileocolic valve allowing for bacterial overgrowth, bile salt deconjugation, and steatorrhea. True fecal incontinence should not occur.

25. Will there be recurrent constipation?

Not commonly.

26. Will there be any nutritional, biochemical, or electrolyte imbalances?

No. The enteric function in cats with subtotal colectomy was found to be similar to that of normal cats. Restoration of appetite and weight should be anticipated.

27. What is the prognosis?

Subtotal colectomy in cats with idiopathic megacolon is associated with a very favorable prognosis. Subtotal colectomy in the dog may result in persistent diarrhea.

BIBLIOGRAPHY

1. Bertoy RW: Megacolon in the cat. *Vet Clin North Am Small Anim Pract* 32:901-915, 2002.
2. Hasler AH, Washabau RJ: Cisapride stimulates contraction of idiopathic megacolon smooth muscles in cats. *J Vet Intern Med* 11:313-318, 1997.
3. Holt DE, Brockman D: Large intestine. In Slatter D, editor: *Textbook of small animal surgery*, ed 3, Philadelphia, 2002, W.B. Saunders, pp 665-682.
4. Kudisch M, Pavletic MM: Subtotal colectomy with surgical stapling instruments via trans-cecal approach for treatment of acquired megacolon in cats. *Vet Surg* 22: 457-463, 1993.
5. Washabau RJ, Holt D: Pathogenesis, diagnosis, and therapy of feline idiopathic megacolon. *Vet Clin North Am Small Anim Pract* 29:589-603, 1999.

45. RECTAL TUMORS

Barbara R. Gores, D.V.M., Dip. A.C.V.S.

1. How common are rectal tumors?

Primary tumors of the colon and rectum are common; the rectum is more frequently affected than the colon. Tumors of the colon and rectum represent 36-60% of all canine intestinal neoplasia and 15% of all feline intestinal neoplasia. In the dog, twice as many tumors are malignant as opposed to benign. In the cat, tumors are almost always malignant.

2. What sort of tumors occur?

Most primary tumors exist as a solitary mass. In the dog, benign adenomas (polyps) are most frequent; adenocarcinomas (annular intraluminal and pedunculated forms) are second most common. Malignant transformation of adenomas, lymphosarcoma, leiomyosarcoma, and leiomyoma are also reported in the dog. In the cat, leiomyosarcoma, adenocarcinoma, and lymphosarcoma are the most frequent types of tumors diagnosed.

3. Where in the rectum are tumors most common?

Distal in the rectum; very distal tumors may even prolapse during defecation. Note, however, that midrectal tumors also occur, and a negative rectal exam does not rule out a tumor (even if one has a long finger).

4. List common clinical findings.

- Hematochezia
- Tenesmus
- Rectal prolapse
- Rectal licking
- Rectal bleeding
- Palpable rectal mass
- Palpable rectal constriction
- Scooting

5. What is the best way to confirm disease?

Colonoscopy:

- Determines location of the tumor
- Permits biopsy
- Rules out multiple tumors (uncommon)

6. Discuss the value of a biopsy.

A biopsy is extremely helpful, yet not always definitive to determine treatment options and prognosis. Ideally, biopsy specimens should always be taken before treatment is performed. The biopsy diagnosis may not always be in agreement with the final histologic diagnosis of the excised tumor (e.g., adenoma on biopsy may turn out to be adenocarcinoma on excised tumor). Several biopsy specimens should be taken. In the case of lymphosarcoma, the tumor area is often surrounded by marked lymphocytic-plasmacytic infiltrates, which may be misleading. An excisional biopsy of pedunculated tumors can be performed using a submucosal resection. As large a margin as possible should be taken because this may be a curative treatment if the tumor is benign. Diagnosis of a malignant tumor necessitates reexcision to achieve clean, wide margins.

7. What is a possible complication of rectal wall biopsy?

Rectal perforation after biopsy of an intramural lesion.

8. How common is metastasis?

Metastasis occurs readily for malignant disease, and the condition must be staged (evaluation of the sublumbar lymph nodes, abdominal radiographs, ultrasound, and fine-needle aspirate of enlarged lymph nodes) before treatment. Pulmonary metastasis is rare; however, thoracic radiographs are indicated to rule out multicentric or metastatic disease.

9. Is surgical resection the treatment of choice?

Depends on the diagnosis, stage of the disease, location of the tumor, and the pet owner's wishes for treatment given the prognosis. Surgery is the treatment of choice for solitary tumors such as adenoma, plasmacytoma, and polypoid adenocarcinoma. Chemotherapy is indicated for

multicentric disease such as lymphosarcoma, or as adjuvant therapy to surgery when complete excision is not possible. Radiation therapy may be indicated for nonresectable tumors or as adjuvant therapy to surgery when metastatic sublumbar lymph node disease is found.

10. How much tissue should be excised?

A submucosal resection may be curative for adenomas; however, a full-thickness rectal resection is required for malignant tumors.

11. What are some surgical approaches to the rectum?

The dorsal or ventral approach, which requires removal of the pubis, both offer limited access and do not always allow direct visualization of the tumor. The best method is a rectal pull-through procedure. This is a difficult procedure and despite grossly clear margins, local recurrence of malignant tumors often develops within 2 to 3 months. Surgical stapling instruments (EEA; End-to-End Anastomosis) have been used in place of hand-sewn anastomoses to reduce tissue trauma and surgical/anesthetic time.

12. What is the Swenson pull-through procedure?

An abdominal-anal pull-through procedure for terminal colonic or proximal rectal tumors. This procedure involves two surgeons; one working in the abdominal cavity, the other working rectally. A colorectal resection is performed by means of stay sutures. Considerable tension on the left colic artery may develop. Caution is required to avoid devascularization of the remaining colonic segment when a large section of colon or rectum is removed.

13. How much of the rectum can be removed without compromising function?

The rectum contributes to fecal continence by acting as a functional reservoir. Resection of a large portion of the rectum affects continence. Resection of 4 cm of rectum allows normal rectal function in the dog, but resection of 6 cm results in fecal incontinence.

14. What is the prognosis for rectal tumors?

For malignant tumors, poor because of recurrence. A benign tumor can also recur if not adequately resected. This is particularly applicable to benign tumors that are "lopped" off for a diagnosis with no follow-up resection performed. Malignant transformation of benign tumors can occur. Rechecks at 90-day intervals are indicated to closely monitor animals that have had tumors resected, even if the diagnosis was benign.

15. Has colostomy been performed in dogs?

Yes. Diverting flank colostomies have been described in dogs with pelvic and rectal tumors. Minimal complications (skin excoriation) were noted, and long-term home management was readily accomplished by owners.

BIBLIOGRAPHY

1. Aronson L: Rectum and anus. In Slatter D, editor: *Textbook of small animal surgery*, ed 3, Philadelphia, 2002, W.B. Saunders, pp 682-708.
2. Hardie EM, Gilson SD: Use of colostomy to manage rectal disease in dogs. *Vet Surg* 26:270-274, 1997.
3. Slawienski MJ, Mauldin GE: Malignant colonic neoplasia in cats: 46 cases (1990-1996). *J Am Vet Med Assoc* 211:878-881, 1997.
4. Valerius KD, Powers BE, McPherron MA, et al: Adenomatous polyps and carcinoma in situ of the canine colon and rectum: 34 cases (1982-1994). *J Am Anim Hosp Assoc* 33:156-160, 1997.
5. Williams FA Jr, Bright RM, Daniel GB, et al: The use of colonic irrigation to control fecal incontinence in dogs with colostomies. *Vet Surg* 28:348-354, 1999.

46. PERIANAL FISTULAE

Barbara R. Gores, D.V.M., Dip. A.C.V.S.

1. Are perianal fistulae a disease specific to German shepherd dogs?

No. They appear to afflict German shepherd dogs most frequently, although they are reported in other breeds, including Irish setters, spaniels, and mixed-breed dogs.

2. Are perianal fistulae a disease primarily of the anal sacs?

No. The disease appears to begin in the perineal epithelium with extension into the adnexal structures characterized by superficial necrosis and ulceration. Progressive involvement results in deep inflammation and creation of subcutaneous sinus tracts. The anal sacs become secondarily involved.

3. What is the cause of perianal fistulae?

Unknown. Historically, theories have cited hypothyroidism and bacterial pyodermitis combined with anatomic predisposition, such as increased density of apocrine sweat glands in the zona cutanea of the perianal region, and conformational characteristics, such as a low tail head position. An immune-mediated cause has also been proposed. The occurrence of perineal fistula has also been linked to concurrent inflammatory bowel disease and colitis.

4. Are these true fistulae?

No. By definition, a fistula is a communication between one epithelial surface and another. Unless they communicate between the skin and the rectum or the skin and the anal sac, the tracts, by definition, are sinuses (extend from a nonepithelial surface to an epithelial surface).

5. When are most clinical cases presented for treatment?

In a fairly advanced stage because early lesions are difficult to visualize.

6. What is the clinical presentation of early lesions?

Early lesions are characteristically pinpoint holes in the perianal surface and may go undetected unless the owner is prompted to look closely at the perineum of the dog after noticing bleeding from the area, excessive licking of the perianal region by the dog, or the dog straining to defecate (tenesmus). The dog may also show anorexia and weight loss. Fecal incontinence can occur, and surface tissue loss may be present.

7. Should perianal fistulae be differentiated from neoplasia before treatment is instituted?

Yes. Although perianal fistulae do not require histologic examination to confirm a diagnosis made on clinical findings, it is prudent to rule out neoplastic disease as a cause of the clinical findings. Perianal adenocarcinoma can present as a diffuse, ulcerated, dissecting lesion and should be on the differential list for a dog with perianal lesions. Histologic features of perianal fistulae are compatible with hidradenitis and necrotizing pyogranulomatous inflammation.

8. What is deroofting?

Excision of intact skin and, sometimes, granulation and necrotic tissue from the top of each tract to create a saucer-shaped wound.

9. What is fulguration?

Passage of a spark across a gap greater than 1 mm into tissues to create destruction (from Latin *fulgur*—lightning).

10. Is medical management a treatment option?

Yes. Two immunosuppressive medications have shown the best results: oral cyclosporine and topical tacrolimus. The cost of oral cyclosporine may be prohibitive, although it is similar to the cost for surgical treatment. Anecdotal reports of successful resolution of perianal fistulas using lower cyclosporine dosages to achieve whole blood trough cyclosporine concentrations of 100 ng/ml have made cyclosporine treatment more affordable. Concurrent administration of a cytochrome p-450 inhibitor such as ketoconazole may reduce the dosing requirements and cost of cyclosporine but may cause side effects. Tacrolimus ointment 0.1% applied topically once daily is very affordable and devoid of systemic side effects.

Other medical management is the administration of oral prednisone, metronidazole, or sulfasalazine for the treatment of concurrent inflammatory bowel disease.

11. Are stool softeners indicated or contraindicated for this disease?

Indicated. Usually, stool softeners that increase the bulk but decrease the consistency of the stool are preferred (i.e., psyllium). Diet management, in conjunction with treatment for inflammatory bowel disease, may achieve the same result.

12. What is the best approach to take when presented with a dog with perianal fistulae?

1. Be aggressive with therapy, do not give false hope to the owners, and closely monitor the dog—lesions can get out of hand in 2 weeks.
2. Offer medical and surgical management and the pros and cons of each.
3. Immunosuppressive therapy with either cyclosporine or tacrolimus is emerging as the treatment of choice because of the low morbidity and superior results compared to surgery.
4. Inform the owners of the necessity for strict compliance with dosing medications and close monitoring of the perianal region that will be required of them.
5. Rechecks every 2-3 weeks regardless of how the owner perceives the dog to be doing are highly recommended.

CONTROVERSY**13. Is surgery the treatment of choice for perianal fistulae?**

No. Initially start with medical management (cyclosporine or tacrolimus). Dogs with fistulas that resolve and then recur or fail to resolve completely should undergo bilateral anal saccullectomy. The majority of dogs will respond with this treatment alone. Many surgical approaches have been described, including cryosurgery, chemical cauterization (iodine, silver nitrate), en bloc resection and rectal pull-through, neodymium-yttrium-aluminum-garnet (Nd:YAG) laser debridement, surgical debridement (deroofing) and fulguration and high tail amputation. All have disadvantages, including failure to control disease, postoperative rectal and anal stricture, tissue sloughing, and fecal incontinence. Of the surgical treatments, high tail amputation (preferably in conjunction with anal saccullectomy) is preferred by the author.

14. Is tail amputation necessary for success of surgical treatment?

No, but it may help in the postoperative management of the perianal region. The only report evaluating tail amputation cited a 50% success rate of tail amputation alone (at the level of the second or third coccygeal vertebrae) in the treatment of perianal fistulae. Tail amputation may facilitate the postoperative management of the disease by allowing easy cleansing and aeration of the area and easy visualization of the lesions as they regress or progress.

15. Should the anal sacs be removed regardless of whether or not they are affected?

In cases of medical management with cyclosporine therapy where fistulas recur after complete resolution is achieved and medication is stopped, or when fistulas fail to resolve completely on cyclosporine therapy, performing bilateral anal sacculotomy results in complete resolution of fistulas in the majority of cases.

If surgical débridement is being performed, both anal sacs could be removed, regardless of their degree of involvement (never remove just one!).

BIBLIOGRAPHY

1. Aronson L: Rectum and anus. In Slatter D, editor: *Textbook of small animal surgery*, ed 3, Philadelphia, 2002, W.B. Saunders, pp 682-708.
2. Griffiths LG, Sullivan M, Borland WW: Cyclosporin as the sole treatment for anal furunculosis: preliminary results. *J Small Anim Pract* 40:569-572, 1999.
3. Mathews KA, Ayres SA, Tano CA, et al: Cyclosporine treatment of perianal fistulas in dogs. *Can Vet J* 38:39-41, 1997.
4. Missegheers BS, Binnington AG, Matthew KA: Clinical observations of the treatment of canine perianal fistulas with topical tacrolimus in 10 dogs. *Can Vet J* 41:623-7, 2000.
5. Patricelli AJ, Hardie RJ, McAnulty JE: Cyclosporine and ketoconazole for the treatment of perianal fistulas in dogs. *J Am Vet Med Assoc* 220:1009-1016, 2002.

47. PERINEAL HERNIA

John T. Silbernagel, D.V.M., M.S., Dip A.C.V.S.

Patricia A. Heine, D.V.M., Ph.D.

1. What is the perineal region?

The perineal region is the area between the base of the tail and scrotum (in the male) or the most caudal mammary glands (in the female). The area is bound laterally by the semimembranosus muscles. The perineum is the tissue (muscle and connective tissue) deep to this perineal region, primarily composed of the pelvic diaphragm.

2. What is the pelvic diaphragm?

The pelvic diaphragm is the major component of the perineum. It consists of the levator ani and coccygeal muscles, along with their fascial coverings. It is attached to the caudal vertebrae dorsally and pelvis ventrally, affording a stable closure to the pelvic outlet.

3. What are the major neurovascular structures pertinent to perineal hernia surgery?

- Pudendal nerve—Dorsolateral to the internal obturator, coccygeus, and levator ani muscles
- Sciatic nerve—Craniolateral to the sacrotuberous ligament
- Caudal rectal nerve—Caudal border of the levator ani muscle
- Caudal gluteal artery and vein—Lateral to the internal obturator muscle
- Internal pudendal artery and vein—Dorsolateral to the internal obturator, coccygeus, and levator ani muscles
- Caudal rectal artery and vein—Caudal borders of the levator ani muscles

4. What causes perineal herniation?

The primary factor predisposing to perineal herniation is a weakened pelvic diaphragm associated with older intact male dogs. Overrepresented breeds include Boston terriers, boxers, collies, Kelpies, Old English sheepdogs, and Pekingese.

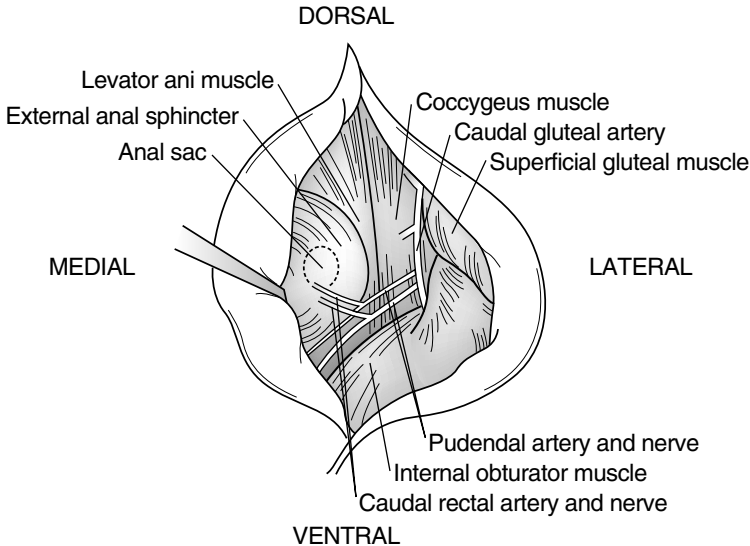


Figure 47-1 Important surgical landmarks for perineal herniorrhaphy.

5. List the typical clinical signs seen with perineal hernia.

- Perineal swelling
- Tenesmus
- Constipation
- Dyschezia
- Hematochezia
- Diarrhea
- Fecal incontinence
- Flatus

6. What is the prevalence of perineal hernia?

- 0.1-0.4% in dogs.
- Rare in cats.

7. Is medical management an option for animals with perineal hernia?

Yes, but not a good one. Medical and dietary treatments including high-fiber and high-moisture diets, bulk-forming laxatives, docusates, and hormone therapy, are better adjuncts to surgical management than sole treatments.

8. What surgical options are available for repair of perineal hernia?

- Standard herniorrhaphy
- Internal obturator muscle transposition
- Transposition of the superficial gluteal muscle
- Semitendinosus muscle flap
- Small intestinal submucosa used as a patch

9. List the advantages of internal obturator transposition over other surgical techniques.

- Less tension is placed on the repair.
- Less lateral deviation of the external anal sphincter.

- Procedure aids in closure of the ventral aspect of the hernia, typically the region most difficult to close.

10. What are the most commonly found hernial contents?

- Rectal sacculation or flexure
- Prostate gland
- Fluid
- Omentum
- Fat
- Urinary bladder

11. What secondary rectal abnormalities can be seen in conjunction with perineal hernias?

- Rectal deviation: Sigmoid curvature of the rectum.
- Rectal diverticulation: Mucosal protrusion within the pelvic canal resulting from separation of the muscular coat.
- Rectal sacculation: Unidirectional outpouching of the rectal wall usually toward the side of the hernia with all layers intact (most common).

12. What are the major postoperative complications of perineal hernia repair?

- Surgical site infection and abscess formation
- Rectal prolapse
- Hernia recurrence
- Fecal incontinence
- Hemorrhage
- Sciatic nerve entrapped in a suture
- Suture placed in the rectal lumen or anal sac
- Urethral damage

13. Which factors contribute to the recurrence of a hernia?

- Relative size of the defect when compared with the remaining levator ani, coccygeal, and external anal sphincter muscles
- Surgeon's inexperience
- Previous perineal surgery
- Males remaining sexually intact

BIBLIOGRAPHY

1. Bellenger CR, Canfield RB: Perineal hernia. In Slatter D, editor: *Textbook of small animal surgery*, ed 3, Philadelphia, 2002, W.B. Saunders, pp 487-498.
2. Hosgood G: Perineal herniorrhaphy: Perioperative data from 100 dogs. *J Am Anim Hosp Assoc* 31:331-342, 1995.
3. Krahwinkel DJ Jr: Rectal diseases and their role in perineal hernia. *Vet Surg* 12:160-165, 1983.
4. Marretta SM, Matthiesen DT: Problems associated with the surgical treatment of diseases involving the perineal region. *Prob Vet Med April* 1:215-242, 1989.
5. Matthiesen DT: Diagnosis and management of complications occurring after perineal herniorrhaphy in dogs. *Comp Cont Educ Pract Vet* 11:797-822, 1989.
6. Welches CD et al: Perineal hernia in the cat: A retrospective study of 40 cases. *J Am Anim Hosp Assoc* 28:431-438, 1992.

48. ANAL SAC DISEASE

John T. Silbernagel, D.V.M., MS, Dip A.C.V.S.

Patricia A. Heine, D.V.M., Ph.D.

1. What are the anal sacs (versus anal glands)?

The anal sacs are paired mucosal diverticula located at approximately 4 and 8 o'clock with respect to the anus in all carnivores. They are situated between the internal and external anal sphincter muscles, each connecting to the skin surface by a duct that opens at the level of the anocutaneous junction.

The anal glands are found in the anal sacs and in several locations in the perianal region. Anal glands produce either sebaceous or apocrine secretions. In dogs, the glands within the anal sacs produce only an apocrine secretion; however, in cats, both sebaceous and apocrine secretions are produced in the anal sacs.

2. What are the functions of the anal sacs?

The exact function is unknown, although their putrid contents may play a role in social communications, sexual attraction, and delineation of territory by releasing pheromones. They also play a role in defense in skunks and stripe-necked mongooses.

3. What are the three classifications of nonneoplastic anal sac disease?

- Impaction
- Sacculitis
- Abscessation

4. Describe the pathophysiology of nonneoplastic anal sac disease and predisposing factors.

Although the specific cause of anal sac disease is unknown, prolonged retention of secretions (i.e., impaction) in the sacs may be the initiating factor. Cats rarely have impacted anal sacs, suggesting that the sebaceous secretions in cats may provide enough lubrication to prevent impaction. In dogs, secondary bacterial infection leads to sacculitis and abscessation in many cases. Contributing factors include diarrhea, glandular hypersecretion, and poor muscle tone of the anal sphincter in small and obese dogs.

5. List common clinical signs of anal sac disease.

- Tenesmus
- Discomfort when sitting
- Licking or biting the anal area
- Tail chasing
- Scooting
- Perianal discharge

6. What are the differential diagnoses for animals with anal sac disease?

- Vaginitis
- Proctitis
- Ectoparasites
- Endoparasites

- Flea allergy
- Perianal fistulae
- Perianal tumor

7. What is the most common tumor of anal sacs?

Adenocarcinoma of the apocrine glands. These tumors tend to be highly malignant, invade surrounding soft tissues, and frequently metastasize to regional lymph nodes. This is most commonly seen in old female dogs.

8. What constitutes conservative therapy for anal sac disease?

- Manual expression of anal sac contents
- Anal sac irrigation with saline or dilute antiseptic
- Intraductal instillation of a corticosteroid antibiotic preparation
- Oral broad-spectrum antibiotics for cellulitis or abscessation

9. List the indications for anal saccullectomy.

- Recurrent episodes of impaction, sacculitis, or abscessation
- Neoplasia
- Perineal fistulas (adjunctive surgical treatment)

10. What two types of procedures are used for anal saccullectomy?

1. Open: The anal sac is incised via a groove director and scalpel or scissors through its duct before complete removal by sharp and blunt dissection.
2. Closed: A vertical incision is made over the anal sac, and it is dissected out intact.

11. When should each technique be used?

The open technique should always be used in cases of neoplasia. The open and closed techniques are equally effective for the treatment of non-neoplastic anal sac disease.

CLINICAL PRESENTATION	NEOPLASTIC	NONNEOPLASTIC
Tenesmus	Yes	Yes
Licking	No	Yes
Scotting	No	Yes
Tail chasing	No	Yes
Perianal discharge	No	Yes
Hypercalcemia	Yes	No
Rectal mass	Yes	No
Change in fecal shape	Yes	No

12. What are the major postoperative complications of anal saccullectomy?

- Fecal incontinence resulting from damage of the external anal sphincter muscle, pudendal nerves, or caudal rectal nerves
- Chronic draining tracts resulting from retained glandular tissue
- Tenesmus and dyschezia resulting from scar tissue formation

BIBLIOGRAPHY

1. Aronson L: Rectum and anus. In Slatter D, editor: *Textbook of small animal surgery*, ed 3, Philadelphia, 2003, W.B. Saunders, pp 697-701.

2. Bennett PF, DeNicola DB: Canine anal sac adenocarcinomas: Clinical presentation and response to therapy. *J Vet Intern Med* 16: 100-104, 2002.
3. Hill LN, Smeak DD: Open versus closed bilateral anal saccullectomy for treatment of non-neoplastic anal sac disease in dogs: 95 cases (1969-1994). *Am Vet Med Assoc* 221: 662-665, 2002.

49. ADRENALECTOMY

Elaine R. Caplan, D.V.M., Dip. A.B.V.P., Dip. A.C.V.S.

1. Where are the adrenal glands located?

Craniomedial to the ipsilateral kidney in the retroperitoneal space. The left adrenal lies between the aorta and the left kidney, and the right adrenal is between the caudal vena cava and the right kidney (from Latin *ad*, near, *ren*, kidney).

2. What is the blood supply to the adrenal gland?

Branches of the aortic, phrenic, renal, accessory renal, lumbar, and phrenicoabdominal arteries. The right adrenal vein empties into the vena cava, and the left adrenal vein empties into the left renal vein, or both can empty into phrenicoabdominal veins.

3. What substances are secreted by the adrenal cortex?

- Cortisol
- Mineralocorticoids
- Androgens
- Estrogens

4. What is secreted by the adrenal medulla?

Catecholamines (epinephrine and norepinephrine) are synthesized by hydroxylation and decarboxylation of phenylalanine and tyrosine.

5. List the indications for adrenalectomy.

- Hyperadrenocorticism caused by adrenocortical adenoma or carcinoma.
- Tumors of the adrenal medulla (pheochromocytoma).
- Pituitary-dependent hyperadrenocorticism (controversial, not frequently performed).

6. What is the most common cause of hyperadrenocorticism in the dog?

Pituitary microadenomas, which secrete excessive ACTH and result in bilateral adrenal hyperplasia.

7. Which histopathologic tumor type is most commonly found in the adrenal gland of the dog?

Carcinoma, based on most recent literature.

8. Which adrenal gland is most frequently affected with a tumor?

Right and left adrenal glands are equally affected.

- 9. List clinical presentations that are associated with canine adrenal medullary tumors (pheochromocytoma).**
- Hypertension (epistaxis, seizures, cerebrovascular accidents)
 - Panting
 - Dyspnea
 - Tremors
 - PU/PD
 - Anorexia
 - Tachycardia
 - Murmur
 - Arrhythmias
 - Dilated pupils
 - Signs associated with partial obstruction of the vena cava (ascites, rear leg edema, distention of the cauda epigastric veins)
- 10. List clinical presentations that are associated with canine adrenal cortical tumors.**
- PU/PD
 - Pendulous abdomen
 - Hepatomegaly
 - Skin atrophy
 - Hair loss
 - Polyphagia
 - Muscle weakness
 - Anestrus
 - Obesity
 - Muscle atrophy
 - Comedones
 - Excessive panting
 - Testicular atrophy
 - Calcinosis cutis
 - Facial dermatosis
 - Facial nerve palsy
 - Secondary bacterial infections
 - Thromboembolism
 - Diabetes mellitus
- 11. What clinical signs and associated organ findings can be seen in the ferret with an adrenal tumor?**
- Bilaterally symmetric alopecia
 - Enlarged vulva in spayed females
 - Prostatic or paraurethral cysts in males
 - Splenic enlargement
 - Cardiomyopathy
 - Concurrent pancreatic beta cell tumors
- 12. Which imaging modalities are helpful in the diagnosis of adrenal tumors?**
- Survey radiography (adrenal calcification)
 - Abdominal ultrasound
 - CT
 - Adrenal gland scintigraphy
 - MRI
 - Caudal vena cava venography (invasion by a pheochromocytoma)

13. What laboratory tests are used to diagnose canine adrenal cortical and medullary tumors?

Adrenal cortical tumors:

- CBC
- Serum chemistry
- Urinalysis
- ACTH response test
- Low-dose dexamethasone suppression test
- Urine cortisol-to-creatinine ratio

Pheochromocytomas:

- Indirect blood pressure profilometry
- Catecholamines and their metabolites (vanillylmandelic acid) in urine and plasma
- DHEAS (dehydroepiandrosterone sulfate)
- Plasma chromogranin A
- Nuclear scintigraphy using MIBG, NP-59, and 111-indium-pentetreotide and chemical shift resonance imaging techniques

14. How are adrenal tumors diagnosed in ferrets?

- Physical examination
- History
- Signalment
- Abdominal ultrasound
- Androgen steroid panel
- Abdominal exploratory surgery

15. What is the recommended preoperative treatment for pheochromocytoma patients?

Phenoxybenzamine hydrochloride (α -adrenergic blocker).

Propranolol (β -adrenergic blocker should be administered with phenoxybenzamine to avoid severe hypertension).

Esmolol (β -blocker)

16. Why is preoperative treatment recommended?

Preoperative medical therapy minimizes adverse effects of catecholamines (cardiac arrhythmias and hypertension).

17. Which anesthetic agents should be avoided in patients with suspected pheochromocytoma?

- Atropine—tachycardia often already present.
- Ketamine—increases circulating catecholamine levels, heart rate, and blood pressure.
- Xylazine—increases the myocardial sensitivity to catecholamines and arrhythmias.
- Halothane—greater myocardial sensitivity to catecholamines and arrhythmias than isoflurane

18. What drug can be administered to treat acute hypertension associated with manipulating the pheochromocytoma during surgery?

Phentolamine.

19. List perioperative considerations for dogs with hyperadrenocorticism.

- Diabetes mellitus.
- Hypokalemia (muscle weakness, bradycardias, ventricular dysrhythmias, hypotension).
- Osteoporosis (careful handling of patients).

- Muscle weakness (hypoventilation during surgery).
- Blood loss.
- Postoperative mineralocorticoid or glucocorticoid replacement.

20. Describe two surgical approaches for adrenalectomy.

Ventral midline:

1. Facilitates a complete exploratory procedure to evaluate both adrenal glands and check organs for metastasis.
2. Can be combined with a paracostal celiotomy for better access to liver, lymph nodes, and bilateral adrenalectomies.
3. A potential for dehiscence in dogs with hyperadrenocorticism.

Retroperitoneal:

1. Avoids damaging an enlarged fatty liver.
2. Less likely to result in wound dehiscence.
3. Avoids pancreatitis from excessive manipulation to expose the right adrenal gland.
4. Allows for adequate exposure of the right adrenal gland.
5. Easier to deal with large quantities of fat in Cushing's disease patients.
6. Incomplete abdominal exploratory surgery to identify metastases.

21. Describe the surgical technique for adrenalectomy.

1. After a complete exploratory (especially liver and lymph nodes) procedure, the area around the adrenal is isolated with moistened laparotomy pads and self-retaining retractors.
2. Gentle dissection of the adrenals is performed with moistened sterile cotton swabs.
3. Hemostatic clips are used to ligate separately arteries and veins (avoiding blood supply to the kidney).
4. Temporary partial occlusion and venotomy of the vena cava may be required to remove tumor thrombus.
5. All biopsy specimens are submitted for histopathology.

22. What organs should be examined for potential metastases?

- Liver and regional lymph nodes for metastasis
- Adjacent vena cava, aorta, and ipsilateral renal artery and vein for tumor thrombus

23. What suture material is recommended for abdominal wall closure after adrenalectomy for hyperadrenocorticism?

Nonabsorbable suture material.

24. Can the vena cava be occluded if necessary?

Yes. Vascular clamps are required so as not to damage the vessel wall. The caudal vena cava has been clamped for an hour in a ferret without causing clinical effects.

25. Name contraindications to adrenalectomy.

- Presence of extensive tumor metastasis.
- Invasion into the caudal vena cava and surrounding tissues, which makes complete excision unlikely
- Concurrent diabetes mellitus (lack of catecholamines may result in difficulty regulating)

26. What is the prognosis for dogs with adrenocortical tumors and adrenomedullary tumors?

- 1- and 2-year survival in dogs surviving resection of adrenal cortical tumors is approximately 80-90%.

- Removal of a pheochromocytoma has provided long-term control in about 50% of patients.

27. What is the perioperative mortality rate and common complications for dogs undergoing unilateral adrenalectomy for treatment of adrenocortical tumor?

- Mortality rate can be as high as 20%. Common causes of perioperative death include hemorrhage, untreated hypocortisolemia, peritonitis, renal failure, infection, thromboembolism, and pancreatitis.
- Replacement glucocorticoids before and after surgery may increase survival. ACTH stimulation test is done 24-48 hours postoperatively.
- Electrolyte balance must also be maintained.

BIBLIOGRAPHY

1. Anderson CD, Birchard SJ: Surgical treatment of adrenocortical tumors: 21 cases (1990-1996). *J Am Anim Hosp Assoc* 37:93-97, 2001.
2. Birchard SJ: Adrenalectomy. In Slatter D, editor: *Textbook of small animal surgery*, ed 3, Philadelphia, 2002, W.B. Saunders, pp 1694-1699.
3. Fossum TW: Surgery of the adrenal and pituitary glands. In Fossum TW, editor: *Small animal surgery*, ed 2, St Louis, 2002, Mosby, pp 487-497.
4. Locke-Bohannon LG, Mauldin GE: Canine pheochromocytoma: diagnosis and management. *Comp Contin Educ Pract Vet* 23:807-814, 2001.
5. Page R: Adrenal gland neoplasia. In Withrow SJ, MacEwan EG, editors: *Small animal clinical oncology*, ed 3, Philadelphia, 2001, W.B. Saunders, pp 433-436.

50. PANCREATECTOMY

Elaine R. Caplan, D.V.M., A.B.V.P., Dip. A.C.V.S.

1. When is surgery indicated for acute pancreatitis?

- Uncertain diagnosis, deteriorating patient
- Traumatic injury to parenchyma and excretory ducts
- Pancreatitis associated with infection and necrosis

2. List the surgical principles involved with severe pancreatitis and necrosis.

- Débridement and resection of necrotic tissue
- Preservation of major vessels, nerves, and ducts unaffected by disease
- Extensive lavage of abdominal cavity with warm sterile saline
- Drainage with sump drains or open peritoneal drainage

3. What is the postoperative care in patients with acute necrotizing pancreatitis?

- NPO for 2-5 days
- Broad-spectrum antibiotics
- Intravenous fluids, colloids, electrolytes, plasma (to replenish antiproteases)
- Jejunostomy tube or total parenteral nutrition, if recovery is extended
- Aseptic bandage changes for drains or open peritoneal drainage

4. **Name the short-term perioperative complications of acute necrotizing pancreatitis.**
 - Hypoproteinemia
 - Disseminated intravascular coagulation
 - Acute renal failure
 - Acute respiratory distress
 - Sepsis
 - Endotoxemia
5. **Name the long-term complications of acute necrotizing pancreatitis.**
 - Exacerbation of acute illness
 - Glandular fibrosis and pancreatic insufficiency
6. **What are complications of chronic pancreatitis and the surgical treatment for these complications?**

COMPLICATION	SURGICAL TREATMENT
Bile duct obstruction	Cholecystoenterostomy
Pyloric or duodenal obstruction resulting from fibrous tissue encroachment	Gastroduodenostomy, gastrojejunostomy, subtotal or total pancreatectomy ^a

^aSubtotal or total pancreatectomy is less commonly performed because of technical difficulty and endocrine and exocrine insufficiency.

7. **What is a pancreatic anatomic difference between the cat and dog?**
The cat has a common opening of the bile and pancreatic ducts.
8. **What is the prognosis for pancreatic abscess?**
Mortality rate is 50%; major complication is recurrence.
9. **List the goals of treatment for pancreatic abscess.**
 - Preoperative stabilization with fluids and electrolytes, antibiotics, and plasma
 - Débridement of necrotic debris
 - External sump drain or OPD (open peritoneal drainage)
 - Enteral hyperalimentation with jejunostomy tube or total parenteral nutrition
10. **What is a pancreatic pseudocyst?**
A collection of pancreatic fluid from ruptured ductules surrounded by a wall of granulation tissue that lacks an epithelial wall; it may be associated with trauma or recurrent acute pancreatitis.
11. **How is pancreatic pseudocyst treated?**
Surgical drainage of cyst or partial pancreatectomy; small ones may spontaneously resolve.
12. **Which is the most common malignant tumor of the pancreas in dogs and cats?**
Exocrine pancreatic adenocarcinoma (most metastasize by time of diagnosis).
13. **Why do patients with pancreatic adenocarcinoma develop abdominal effusion?**
Effusion forms as a result of tumor metastatic lesions on the peritoneum or compression of the caudal vena cava.

14. How is exocrine pancreatic adenocarcinoma diagnosed?

- Abdominocentesis with cytologic evidence of malignant cells
- Exploratory surgery

Staging includes serum chemistry (bilirubinemia if common bile duct occlusion), CBC, urinalysis, thoracic and abdominal radiography, and abdominal ultrasound.

15. What is the surgical treatment for exocrine pancreatic adenocarcinoma?

Evaluate metastasis to lymph nodes, liver, and peritoneum and biopsy all suspected metastatic lesions. Partial pancreatectomy can be performed. Total pancreatectomy is not recommended.

16. Does the presence of multiple small nodules on the pancreas indicate a poor prognosis?

Not necessarily; could be pancreatic nodular hyperplasia or pancreatic adenomas, both of which are benign.

17. Why is total pancreatectomy difficult and dangerous?

The blood supply to the right lobe of the pancreas is shared with the proximal part of the duodenum. Palliative gastrojejunostomy is a short-term option for duodenal obstruction.

18. Describe methods for partial pancreatectomy and advantages of each.

- Suture fracture technique—suture is looped around tissue and ligature is tied, crushing parenchyma and ligating ducts and vessels. (Reduced operative time.)
- Dissection and ligation technique—ligature is tied around individual vessels and ducts, and tissue is removed after ducts and vessels are transected. (Fewer inflammatory changes.) Defect in the mesentery is sutured.

19. How do pancreatic wounds heal?

By epithelialization, protein synthesis, and fibrin polymerization.

20. Where are the left and right lobes of the pancreas located?

- The left pancreatic lobe is in the deep leaf of the greater omentum.
- The right lobe is in the mesoduodenum.

21. What vascular supply might be affected when performing a partial pancreatectomy on the left pancreatic lobe?

Vessels of the gastrosplenic artery (potential interruption of blood supply to the spleen).

22. Are impaired endocrine and exocrine functions expected after extensive partial pancreatectomy?

Even after removal of 80-90% of the pancreas, no impairment of carbohydrate or fat metabolism is expected as long as the duct to the remaining portion is left intact.

23. Name four types of pancreatic islet cells.

1. A cells secrete glucagon.
2. B cells secrete insulin.
3. D cells secrete somatostatin.
4. F or P cells secrete pancreatic polypeptide.

24. Insulin-secreting islet cell tumors (insulinomas) result in hyperinsulinemia and hypoglycemia. List differential diagnoses for this disease in the dog.

- Hypoadrenocorticism
- Sepsis
- End-stage liver disease or cirrhosis

- Hunting dog hypoglycemia
- Starvation or cachexia
- Hepatic glycogen storage disease
- Portosystemic shunt
- Extrapancreatic tumors, including lymphoma
- Hepatoma
- Hepatocellular carcinoma
- Multiple myeloma
- Toxicities (ethanol, salicylates, propranolol)

25. What is Whipple’s triad?

1. Clinical signs associated with hypoglycemia
2. Fasting blood glucose <60 mg/dl at the time the animal is symptomatic
3. Relief of clinical signs by administration of dextrose

26. Compare common findings with insulin-secreting islet cell tumors for dogs and for ferrets.

DOGS	FERRETS
Seizures	Hypersalivation
Hindlimb or generalized weakness	Weakness
Collapse	Lethargy
Muscle tremors	Collapse
Ataxia	Seizures less common
Slowly progressive and episodic	

27. How are B-cell islet cell tumors diagnosed?

- A high immunoreactive insulin level in a dog with hypoglycemia (<60 mg/dl) strongly suggests insulinoma.
- The most reliable diagnostic tool is abdominal exploratory surgery and biopsy with histopathology of suspicious lesions of the pancreas, liver, lymph nodes, duodenum, mesentery, omentum, and spleen.

28. What is the indication for methylene blue injection for insulinomas?

Administration (3 mg/kg, IV 30 minutes before exploratory surgery) helps identify abnormal tissue to resect neoplastic tissue completely, prolonging remission of clinical signs.

29. List complications of methylene blue injection.

- Inadequate uptake by islet cells
- Pseudocyanosis
- Regenerative anemia
- Acute renal failure

30. List complications after surgical removal of insulinoma.

- Pancreatitis
- Hyperglycemia (as a result of suppression of normal beta cells by tumor-derived insulin)
- Diabetes mellitus
- Hypoglycemia

- 31. What is the prognosis for dogs after surgery with insulinoma?**
Mean survival is 12 months. Dogs with distant metastasis have shorter survival times.
- 32. List the features of Zollinger-Ellison syndrome resulting from a non-beta cell pancreatic tumor (gastrinoma) producing excessive gastrin.**
 - Excessive hydrochloric acid secretion from the parietal cells of the stomach
 - Hyperplasia and edema of the gastric mucosa
 - Duodenal ulceration from gastric hyperacidity
 - Villous atrophy and edema of the small intestine
 - Diarrhea with malabsorption
 - Steatorrhea resulting from acid inactivation of pancreatic lipase
- 33. Why do dogs with gastrinoma have hypocalcemia?**
Gastrin stimulates calcitonin secretion.
- 34. What is the most valuable nonsurgical diagnostic technique for gastrinoma?**
Demonstration of elevated fasting gastrin concentrations and basal gastric acid secretion.
- 35. What is the best therapy for gastrinomas?**
 - Exploratory surgery, complete excision of tumor masses, and evaluation for metastasis.
 - Medical management of hypergastrinemia and hyperchlorhydria with H₂-blockers, proton-pump inhibitors, and somatostatin analogues.
- 36. What is the prognosis in dogs with gastrinomas?**
75% metastasize by diagnosis; survival averages 4.8 months; highly malignant.

BIBLIOGRAPHY

1. Fossum TW: Surgery of the pancreas. In Fossum TW, editor: *Small animal surgery*, ed 2, St Louis, 2002, Mosby, pp 501-516
2. Meleo KA, Caplan ER: Treatment of insulinoma in the dog, cat, and ferret. In Kirk RW, editor: *Current veterinary therapy*, ed 13, Philadelphia, 2000, W.B. Saunders, pp 357-361.
3. Page R: Neoplasia of the endocrine pancreas. In Withrow SJ, MacEwen EG, editors: *Small animal clinical oncology*, ed 3, Philadelphia, 2001, W.B. Saunders, pp 436-444.
4. Thomson M: Alimentary tract, liver, pancreas. In Slatter D, editor: *Textbook of small animal surgery*, ed 3, Philadelphia, 2002, W.B. Saunders, pp 2368-2377.
5. Withrow SJ: Exocrine cancer of the pancreas. In Withrow SJ, MacEwen EG, editors: *Small animal clinical oncology*, ed 3, Philadelphia, 2001, W.B. Saunders, pp 321-323.

51. SPLENECTOMY

Joseph Harari, M.S., D.V.M., Dip. A.C.V.M.

- 1. List the functions of the spleen.**
 - Hematopoiesis
 - Storage of platelets and red blood cells
 - Selective filtration of old, abnormal red blood cells
 - Antibody (IgM) production by B cells
 - Trapping and processing of bacteria

2. What are the most common splenic diseases in dogs and cats?**Dogs:**

- Hemangiosarcoma
- Hyperplastic nodules
- Hematomas

Cats:

- Mast cell tumor
- Lymphosarcoma

3. What are indications for splenectomy?

- Splenomegaly resulting from neoplasia, torsion, immune-mediated thrombocytopenia and anemia, congestion, and lymphoproliferative diseases
- Splenic infarct

4. Why is splenectomy frequently performed?

Abnormalities of the organ are readily identified by palpation and diagnostic imaging; the organ is accessible following a midline celiotomy; minimal mesenteric attachments and identifiable vasculature promote uncomplicated ligations, resection, and removal (see Figure 51-1).

5. What hematologic changes occur in normal dogs after splenectomy?

- Leukocytosis
- Regenerative anemia
- Increased Howell-Jolly bodies
- Nucleated red blood cells, target cells, and platelets
- Decreased red blood cell turnover
- Anemia in dogs with *Hemobartonella canis*

6. What are Howell-Jolly bodies?

Unimportant nuclear fragments found in newly released erythrocytes.

7. What are target cells?

Red blood cells with abnormal cellular membrane swelling, resulting from increased lipid content, which appear as a target; also called codocyte; clinically insignificant.

8. What laboratory changes have been documented in sick (e.g., torsion, congestion, neoplasia) dogs?

None consistently identified; 35% of aerobic bacterial cultures of splenic tissue were positive (*Staphylococcus*), although the clinical significance of this finding was unknown.

9. List complications of splenectomy.

- Hemorrhage
- Ventricular tachycardia
- Traumatic pancreatitis (rare)
- Gastric fistula (rare)

10. How is partial splenectomy performed?

Suturing (resection followed by a continuous oversew) or stapling; the latter reduces operative time and omental adhesions. Ultrasonic cutting devices and a carbon dioxide laser can also be used.

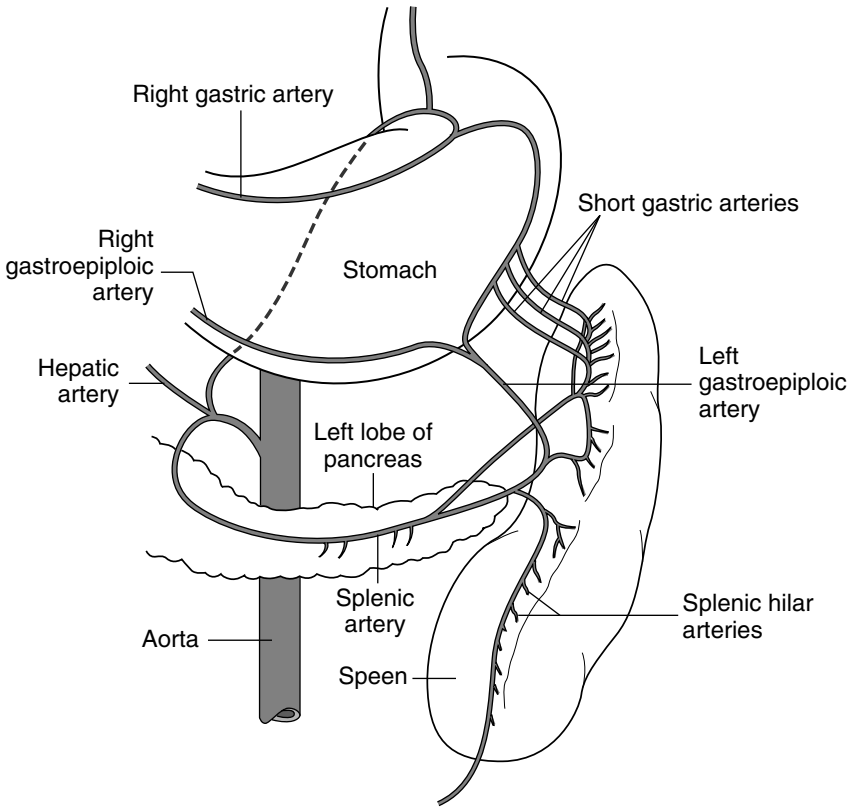


Figure 51-1 Vascular anatomy of the spleen and stomach illustrating major vessels for ligation. (From Hosgood G, Bone DL: Splenectomy in the dog by ligation of the splenic and short gastric arteries. *Vet Surg* 18:110-113, 1989, with permission.)

11. For total splenectomy, would ligation of the gastric and splenic arteries produce gastric necrosis?

No. Ligation of the splenic, short gastric, and left gastroepiploic arteries does not compromise stomach blood flow but does reduce operative time compared with splenic hilar vessel ligations.

12. What are the major clinical signs of splenic hemangiosarcoma?

- Acute collapse
- Pale mucous membranes
- Abdominal distention
- Hemoperitoneum

13. In dogs with splenic hemangiosarcoma, which two other organs need to be evaluated?
Liver and right atrium.

14. Which useful diagnostic tools can be used to evaluate a dog with suspected splenic neoplasia?

Ultrasound-guided fine needle aspirate or fine needle biopsy.

15. Although related to tumor staging, in general, what are the median survival times for dogs and cats with splenic hemangiosarcoma?

- Dogs: 2-3 months (chemotherapy may double these figures)
- Cats: 4-5 months

16. Which chemotherapeutic agents have been used to prolong recovery in dogs affected with splenic hemangiosarcoma?

- Doxorubicin
- Vincristine
- Cyclophosphamide

CONTROVERSY

17. What is the law of two-thirds for splenomegaly?

Two thirds of dogs with splenomegaly have splenic neoplasia, and two thirds of these patients have hemangiosarcoma. Mentioned, but not cited, is the addendum that two thirds of these dogs with hemangiosarcoma have microscopic regional and distant metastasis at the time of presentation. Contrary to this law, published data from samples submitted for histologic evaluation indicate that benign lesions, such as hyperplasia and hematoma, exceed hemangiosarcoma by nearly a 2:1 ratio. In cats, antemortem ultrasound-guided needle aspirates and biopsies revealed two thirds of splenic lesions to be malignant.

BIBLIOGRAPHY

1. Hanson JA, Papageorges M: Ultrasonographic appearance of splenic disease in 101 cats. *Vet Radiol Ultrasound* 42:441-445, 2001.
2. Hosgood G, Bone DL: Splenectomy in the dog by ligation of the splenic and short gastric arteries. *Vet Surg* 18:110-113, 1989.
3. Morrison WB: *Cancer in dogs and cats*, ed 1, Baltimore, 1998, Williams & Wilkins, pp 705-715.
4. Neath PJ, Brockman DJ: Retrospective analysis of 19 cases of isolated torsion of the splenic pedicle in dogs. *J Sm Anim Pract* 38:387-392, 1997.
5. Richardson EF, Brown NO: Hematological and biochemical changes and results of aerobic bacteriological culturing in dogs undergoing splenectomy. *J Am Anim Hosp Assoc* 32:199-210, 1996.
6. Spangler WL, Culbertson MR: Prevalence, type, and importance of splenic diseases in dogs: 1,480 cases (1985-1989). *J Am Vet Med Assoc* 200:829-834, 1992.
7. Spangler WL, Culbertson MR: Prevalence and type of splenic diseases in cats: 455 cases (1985-1991). *J Am Vet Med Assoc* 201:773-776, 1992.
8. Spangler WL, Kass PH: Pathologic factors affecting postsplenectomy survival in dogs. *J Vet Intern Med* 11:166-171, 1997.
9. Waldron DR, Robertson J: Partial splenectomy in the dog: A comparison of stapling and ligation techniques. *J Am Anim Hosp Assoc* 31:343-348, 1995.

52. RENAL NEOPLASIA AND CALCULI

Dennis E. Olsen, D.V.M., M.S., Dip. A.C.V.S.

1. How common are primary tumors of the kidneys?

- In dogs, 0.3-2.5% of all tumors
- In cats, 0.6%-2.5% of all tumors (variability due to controversy regarding inclusion of lymphoma as a primary renal neoplasm)

2. Which are more common—primary tumors or metastases?

Metastases because of high blood flow through the kidneys and the rich capillary network.

3. List the most common types of tumors.

- Renal tubular adenocarcinomas (54-70% in canine; 40-68% in feline)
- Transitional cell carcinomas
- Squamous cell carcinomas
- Hemangiosarcoma
- Nephroblastoma
- Lymphoma (feline)

4. What is the biologic behavior of renal tumors?

Greater than 90% are malignant. At the time of diagnosis metastasis may be seen in up to 48% of renal adenocarcinoma. Reports indicate that nearly all cats and approximately 30% of dogs with transitional cell carcinoma will have evidence of metastasis at presentation.

5. What is the general signalment of animals with renal tumors?

Older animals (except nephroblastoma); more male canines with primary renal carcinoma than females; the only canine breed known to have a predisposition for renal neoplasia is the German Shepherd dog. No feline gender or breed dispositions.

6. Describe the clinical presentation of a renal tumor.

The reported classic triad of signs—hematuria, a palpable abdominal mass, and pain in the flank region—is rarely seen (<15% of cases).

Clinical signs are generally nonspecific, such as anorexia, weight loss, vomiting, and possible lameness secondary to hypertrophic osteopathy.

7. What are some diagnostic procedures and possible findings?

- Careful palpation: mass, possibly painful, in the cranial aspect of the abdomen
- Hematology: changes not always present; may see mild anemia resulting from alterations in erythropoietin or chronic hematuria; polycythemia and hypercalcemia have also been seen
- Diagnostic imaging: survey and contrast radiography, computed tomography, and ultrasonography
- Needle aspiration or biopsy: with ultrasound
- Surgical exploration: diagnosis and therapy (removal)

8. What types of therapies are available for renal tumors?

1. The treatment of choice for unilateral renal tumors that have not metastasized is complete nephrectomy. If possible, early venous ligation should be attempted to diminish

the potential of releasing tumor emboli into the systemic circulation. The kidney and ureter as well as perinephric fat and, if necessary, sublumbar musculature should be removed.

2. Chemotherapy for lymphoma may be very effective, but protocols used for other tumors generally have equivocal results.

9. What is the prognosis?

Many tumors have metastasized at the time of diagnosis, and metastatic disease is often the cause of death soon after diagnosis. Generally, if a dog survives surgical removal of the carcinoma for 21 days, the median survival is approximately 7 months. Transitional cell carcinoma cases have a median survival of approximately 11 months.

10. How common are renal calculi (nephroliths)?

- In dogs, 1-4% of all urolith cases
- In cats, 2.8-5% of all urolith cases

11. Is there an association of nephroliths with uroliths in other locations?

Between 25% and 50% of dogs with nephroliths also have uroliths in another location of the urinary tract. Cats have uroliths in other locations 15% to 17% of the time.

12. List dog breeds that are at greater risk to develop kidney stones.

- Miniature schnauzers
- Shih Tzus
- Lhasa apsos
- Yorkshire terriers
- Female pugs
- Dalmatians
- Male basset hounds

13. How does nephrolithiasis in cats compare with nephrolithiasis in dogs?

- Cats slightly higher risk
- Age: similar to dogs; mean 8.5 years
- Gender: no clear distribution whereas in dogs, ♀ > ♂
- 9% bilateral occurrence versus 19% in dogs
- Incidence increasing
- May see hypercalcemia with calcium oxalate stones

14. What types of stones are commonly seen?

The most common type in the female canine seems to be struvite, whereas calcium oxalate is most common in the male. The most common type of feline nephroliths are calcium oxalate followed by calcium phosphate.

15. What are the clinical manifestations of nephrolithiasis?

Without obstruction or infection, renal calculi are asymptomatic and incidentally diagnosed while performing abdominal radiography or ultrasound for an unrelated condition. Complete obstruction results in hydronephrosis, which may cause abdominal pain. Unilateral renal calculi can exhibit recurrent urinary tract infection if the stone is infected. Bilateral urinary obstruction, even partial, often leads to reduced renal function and signs of uremia.

16. How is a diagnosis of nephrolithiasis confirmed?

Laboratory test results are variable: Pyuria, hematuria, bacteriuria, an active sediment containing casts and crystals, and impaired concentration of urine may be noted on urinalysis with

infection or obstruction. Blood chemistry may show evidence of renal dysfunction with an obstruction. Diagnostic radiography (intravenous urograms) or ultrasonography confirms the presence of calculi within the kidney.

17. What procedures should be performed before definitive therapy?

- Nuclear scintigraphy to quantify kidney contribution to overall renal function.
- Urinalysis, culture, and radiology can help in predicting the mineral composition of the stone.

18. Discuss the treatment options.

Therapy of asymptomatic renal calculi that are incidentally found during diagnostics for unrelated conditions is controversial. It is prudent to evaluate renal function, to begin medical therapy based on abnormal lab results and stone composition, and periodically to monitor the stone. Surgical removal of nephroliths should be considered when there is continued risk for loss of renal function beyond that created by surgical intervention. Also, when stones are not amenable to medical dissolution and there is evidence of renal dysfunction, surgery should be considered. Shock-wave lithotripsy (fragmentation of stones) has the advantage of inducing less damage to the renal parenchyma than invasive surgery. Equipment for this procedure is not readily available in veterinary medicine.

19. What surgical techniques are available?

- Nephrolithotomy (percutaneous and via surgical laparotomy)
- Pyelolithotomy if the renal pelvis is dilated
- Nephrectomy in unilateral cases in which contralateral renal function is adequate

20. What is the technique for nephrolithotomy via laparotomy?

Temporary occlusion of arterial blood flow to the kidney. The convex surface is incised, and renal parenchyma is bluntly dissected to the level of the renal pelvis. Any arcuate vessels that span the dissection site should be ligated and divided. The stone is removed and all diverticuli are gently explored. A catheter should be inserted into the ureter and flushed to ensure patency. The kidney is then reapposed, the vascular occlusion released, and digital pressure applied until the blood flow has ceased and the clot has sealed the cut surfaces. A capsular suture can then be placed.

21. What are the potential complications of nephrolithotomy?

- Recent work has shown that nephrotomy does not compromise renal function to the degree once thought. Administration of mannitol prior to temporary vascular occlusion may contribute to lessened renal damage.
- Failure to remove all of the stones from the kidney because of inaccessible location or increased patient risk.
- Potential for recurrence if surgery is not complemented with appropriate medical therapy.

22. What is pyelolithotomy?

An incision into the renal pelvis for removal of stones. This procedure can be performed when there is pelvic dilation secondary to obstruction, which will allow an incision in the dorsolateral aspect. The renal blood supply need not be occluded and damage to the parenchyma is limited. After removal of the stone, the pelvis is flushed, and a catheter is used to ensure patency of the ureter. The renal pelvis is meticulously closed without placing sutures within the lumen.

23. How are bilateral conditions treated?

A choice is made between removal of the stones from both kidneys during one surgery or performing staged unilateral procedures. This decision is based on renal function, presence of

infection, degree of urinary obstruction, and overall health. Staged unilateral surgery can be performed when urine flow is not obstructed. The kidney that is least likely to be compromised and will support the patient should be selected for the first procedure. Renal function should be reassessed following recovery and the results used to plan the timing of the subsequent procedure.

BIBLIOGRAPHY

1. Adams LG, Senior DF: Electrohydraulic and extracorporeal shock-wave lithotripsy. *Vet Clin North Am Sm Anim Pract* 29:293-302, 1999.
2. Rawlings CA, Bjorling DE: Kidneys. In Slatter D, editor: *Textbook of small animal surgery*, ed 3, Philadelphia, 2003, W.B. Saunders, pp 1606-1618.
3. Ross SJ, Osborne CA, Lulich JP, et al: Canine and feline nephrolithiasis: Epidemiology, detection, and management. *Vet Clin North Am Sm Anim Pract* 29:231-250, 1999.
4. Stone EA: Surgical therapy for urolithiasis. In Stone EA, Barsanti JA, editors: *Urologic surgery of the dog and cat*, Philadelphia, 1992, Lea & Febiger, pp 174-181.
5. Withrow SJ: Tumors of the urinary system. In Withrow SJ, MacEwan EG, editors: *Small animal clinical oncology*, ed 3, Philadelphia, 2001, W.B. Saunders, pp 490-500.
6. Henry CJ, Turnquist SE, Smith A, et al: Primary renal tumours in cats: 19 cases (1992-1998). *J Feline Med Surg* 1:165-170, 1999.
7. Lanz OL, Waldron DR: Renal and ureteral surgery in dogs. *Clin Tech Sm Anim Pract* 15:1-10, 2000.
8. Stone EA, Robertson JL, Metcalf, MR: The effect of nephrotomy on renal function and morphology in dogs. *Vet Surg* 31:391-397, 2002.

53. ECTOPIC URETERS

Mary K. Quinn, D.V.M., M.S., Dip. A.C.V.S.

1. What is an ectopic ureter?

A congenital anomaly in which one or both ureters empty beyond the bladder. The ureter may be intraluminal or extraluminal in position.

2. List common sites of ectopic ureter termination.

- Vagina (most frequent)
- Urethra
- Neck of bladder
- Uterus

3. What is the difference between an intraluminal and extraluminal ectopic ureter?

- Extraluminal ureters completely bypass the bladder.
- Intraluminal ureters course submucosally within the bladder wall before emptying into the urethra or vagina.
- Intraluminal ureters are more common.

4. What is the cause of ectopic ureter?

An abnormal differentiation of the mesonephric (embryonic kidney) and metanephric (definitive kidney) ducts.

5. List other urinary abnormalities that are associated with ectopic ureter.

- Hydroureter
- Hydronephrosis

- Functional bladder or urethral abnormalities
- Bladder hypoplasia
- Ureterocele
- Double ureteral openings
- Vestibulovaginal abnormalities
- Ureteral trough (elongated opening)

6. Is ectopic ureter an inherited condition?

This has not been established. A familial predisposition occurs in Siberian huskies, retrievers, and poodles. The mode of transmission is unknown.

7. Is there a gender predilection for ectopic ureter?

Possibly. The ratio of affected females to males is 20:1. Affected males, however, may be less commonly diagnosed because of a longer urethra, urethral-vesicular reflux, and external urethral sphincter pressures (all prevent dribbling).

8. What is the most common sign associated with ectopic ureter?

Constant or intermittent urinary incontinence after weaning. Normal voiding may occur with intermittent dribbling. Incontinence may occur less commonly in male compared with female dogs.

9. How do ectopic ureters in cats differ from those in dogs?

The majority of dogs (70-80%) have unilateral abnormalities. Intramural ureters are the most common. Ectopic ureters are less common in cats, but they are more likely to have bilateral abnormalities.

10. How is ectopic ureter diagnosed?

Excretory urography is the method of choice for confirming ectopic ureters and defining associated urogenital abnormalities. The size and shape of the kidneys, ureters, and bladder; termination of the ureters; and any other urinary abnormalities are noted. Excretory urography is not 100% successful in demonstrating urinary lesions.

Ultrasonography was compared with excretory urography and the results found to be similar, although ultrasonography was more accurate in identifying normal ureteral anatomy.

Cystoscopy may be a reliable method as well.

11. What laboratory evaluations are important in patients with ectopic ureter?

- Complete blood count
- Chemistry profile
- Urinalysis and urine culture

12. How are patients with ectopic ureters treated?

The choice of the surgical procedure should be based on the functional capability of both kidneys, presence of infection, or other pathologic changes in any portion of the urinary tract.

Ureterovesical anastomosis should be considered in the following situations:

- Normal function of the kidney drained by an ectopic ureter
- Bilateral ureteral ectopia
- Hypofunction of both kidneys

Ureteronephrectomy should be performed if the kidney drained by the ectopic ureter is non-functional or an intractable infection is present, provided the remaining kidney has adequate function.

13. What is neoureterostomy?

Formation of a new opening for intraluminal ectopic ureters. A ventral cystotomy incision is made near the urethra. Pressure applied to the urethra facilitates identification of the intraluminal

ectopic ureter, which appears as a swelling or ridge within the bladder wall. A 3- to 5-mm longitudinal incision is made through the bladder mucosa into the lumen of the ureter. Small absorbable sutures are placed in a simple interrupted pattern to suture the ureteral mucosa to the bladder. A 3.5 or 5 French catheter is introduced into the distal ureter. Just distal to the new ureteral stoma, two nonabsorbable sutures (3-0 to 4-0) are passed from the serosal surface around the tube staying beneath the bladder mucosa. These sutures are tied, after removal of the catheter, to ligate the distal ureter.

14. What is a ureteroneocystostomy?

Reconnection into the bladder for extraluminal ectopic ureters. The ureter is resected and reimplanted into the bladder lumen. A stay suture is placed through the proximal end of the transected ureter. After a ventral cystotomy, an incision is made through the bladder mucosa, and a short oblique submucosal tunnel is created in the bladder wall. Using the stay suture, the ureter is pulled through the bladder wall into the lumen. The ureter is spatulated and sutured to the bladder mucosa with small absorbable sutures in a simple interrupted pattern.

15. Why is it important to handle the bladder gently?

The bladder responds to trauma by becoming edematous. Edema can occlude the ureteral openings.

16. What type of suture material should be used in the bladder?

Absorbable suture such as polyglactin 910 (Vicryl), polyglycolic acid (Dexon), polydioxanone (PDS), or polyglyconate (Maxon) should be used in the bladder. Nonabsorbable suture material may promote calculus formation or infection. Small suture (4-0 or 5-0) is preferred to suture the ureter to the bladder mucosa.

17. What is the prognosis for surgical treatment of ectopic ureters?

After surgery, 30-55% of patients continue to show some degree of urinary incontinence. Repair of extraluminal ureters (terminating in urethra, uterus, or vagina) and patients with hydroureter have a poor prognosis.

18. Why would urinary incontinence persist after surgical correction?

Urethral sphincter incompetence may also be present. Cystometrographic studies and urethral pressure profiles can be used to detect functional abnormalities before surgery.

19. What drugs can be used to help control postoperative urinary incontinence?

- Phenylpropanolamine (α -adrenergic agonist) to increase urethral sphincter tone.
- Diethylstilbestrol to increase sensitivity of α -receptors and enhance urethral mucosal sealing, collagen content, and vascularity.

BIBLIOGRAPHY

1. Anderson CC, Cook CR: What is your diagnosis? Ectopic ureter. *J Am Vet Med Assoc* 214:1321-1322, 1999.
2. Fossum TW: Surgery of the kidney and ureter. In Fossum TW, editor: *Small animal surgery*, ed 2, St. Louis, 2002, Mosby, pp 558-564.
3. Lamb CR, Gregory SP: Ultrasonographic findings in 14 dogs with ectopic ureter. *Vet Radiol Ultrasound* 39:218-223, 1998.
4. Rawlings CA: Ureter. In Bojrab MJ, editor: *Current techniques in small animal surgery*, ed 4, Baltimore, 1998, Williams & Wilkins, pp 445-449.

54. URETERAL TEARS AND CALCULI

Dennis E. Olsen, D.V.M., M.S., Dip. A.C.V.S.

1. How often are traumatic ureteral tears diagnosed?

Rarely in small animals because the ureter is well protected from injury by the sublumbar musculature and spine. Iatrogenic damage during surgical procedures of the female reproductive tract may be one of the most common causes. Trauma from misplaced clamps and sutures has been implicated in causing ureteral necrosis and leakage. Blunt abdominal trauma is also a reported cause of ureteral rupture. Increasing use of minimally invasive surgical technology and endoscopic techniques may contribute to the incidence of ureteral trauma.

2. What are the clinical manifestations of a ureteral tear?

- A clinical history of abdominal trauma, abdominal surgery, or urolithiasis should raise index of suspicion.
- Sterile urine in the retroperitoneum or peritoneum does not cause immediate clinical signs.
- Urine accumulation in the retroperitoneum can lead to a sublumbar cellulitis and potentially urinoma formation, which may manifest as abdominal tenderness and a palpable mass in the dorsal abdominal region. Urine accumulation within the abdominal cavity may lead to abdominal distension and peritonitis.
- Infected urine will result in a more acute presentation.

3. How are tears in the ureter diagnosed?

- Laboratory findings: inconclusive on early presentation. Chronic leakage will induce serum electrolyte abnormalities such as low sodium and chloride concentrations and increased potassium. Azotemia will also be noted.
- Abdominocentesis: increased creatinine compared with serum concentrations (only if in abdominal cavity).
- Urinalysis: hematuria (maybe). May be gross or microscopic.
- Diagnosis imaging: Survey radiography—Loss of retroperitoneal detail, with or without soft tissue mass effect caudal to the kidneys. Hydroperitoneum, if leakage into the peritoneal cavity. Contrast radiography—contrast extravasation into the retroperitoneum or peritoneum. Intravenous urography may not be diagnostic, and direct infusion of contrast material into the ureter through antegrade pyelography or retrograde ureterography (endoscopically guided) may be required. Ultrasonography—possible hydronephrosis or cyst-like structure (urinoma).
- Exploratory laparotomy: direct visualization. Infusion of vital dye (e.g., fluorescein) through catheter placed into the ureteral orifice within the bladder may facilitate localization.

4. What are the treatment options for a ureteral tear?

The ureter has remarkable regenerative capability, and even large full-thickness defects can heal if a properly sized stenting catheter is placed across the defect. Small tears in the ureter may heal completely without surgical intervention or catheter placement. However, because there is no information concerning the results of unassisted healing, most if not all cases of ureteral laceration are surgically approached.

If a clamp or suture inadvertently placed during ovariohysterectomy is removed quickly (within 60 minutes), 90% of the resulting strictures resolve by 12 weeks. If the obstruction is

removed by 1 week and the ureter is repaired, normal renal and ureter function can be regained. If the obstruction has been present for 4 weeks or longer, renal function is completely lost.

5. List surgical techniques used for ureteral tears.

- Transureter stenting catheters
- Primary closure
- Nephroureterectomy
- Ureteroneocystostomy
- Ureteral replacement
- Renal autotransplantation
- Bladder-tube flap ureterostomy (Boari flap)
- Ureteral anastomosis
- Temporary urinary diversion

6. What is renal descensus?

Mobilization and caudal displacement of the kidney to reduce tension on the ureter.

7. What is psoas cystopexy?

Cranial displacement and attachment of the bladder to the psoas fascia/muscle in an effort to reduce tension on a ureteral surgery site or point of implantation into the bladder.

8. What are the principles of ureteral surgery?

1. Avoid disruption of ureteral vascularity.
2. Provide accurate apposition.
3. Avoid tension on the anastomosis site
4. Spatulate ends of the ureter prior to anastomosis.
5. Avoid urine leakage from repair site.

9. What are the potential complications of ureteral tears and of surgical repair?

- Urine leakage/urinoma formation/cellulitis/uroabdomen/peritonitis
- Ureteral stricture formation and partial or total obstruction
- Loss of functional renal tissue

10. What are some postoperative protocols?

1. Repeated contrast urograms or ultrasound examinations (or both) can be done to determine the presence of leakage, stricture formation, and recurrence of calculi.
2. Fluid and nutritional support may be required because of postoperative anorexia.
3. Proper antimicrobial therapy should be selected based on culture and sensitivity samples obtained from the site.
4. Renal function should be closely monitored to determine the degree of recovery or detect evidence of deterioration.

11. How common are ureteral calculi?

In a large retrospective study of dogs, ureteral calculi were seen with renal calculi in 0.3% of urolithiasis cases and ureteral calculi alone in 0.7%. In cats, incidence may be increasing.

12. What types of stones are commonly seen?

The mineral composition of ureteroliths reflects the composition of nephroliths. Struvite and calcium oxalate stones are the most common types found in dogs; in cats, the most common stone type is calcium oxalate.

13. What are the clinical manifestations of ureteral calculi?

Depression, lethargy, anorexia, vomiting, dysuria. All may be due to pain. When urine flow is obstructed azotemia and renal compromise may be seen.

14. How is a diagnosis of ureteral calculi confirmed?

- Radiography: dense calculi, enlarged kidney, hydronephrosis, and hydroureter (contrast).
- Ultrasonography: hyperechoic shadows, dilation of ureter.
- Surgical exploration: visualization and palpation.
- Possible increase in serum calcium levels in cats.
- Hematuria, gross or microscopic, is common.

15. What special procedures should be performed prior to definitive therapy?

- Monitor transit of calculus.
- Evaluate renal function: nuclear scintigraphy (glomerular filtration) or contrast studies (iohexol).
- Evaluate entire tract for stones.

16. What are the treatment options?

- Inducing diuresis
- Treatment with analgesics and/or smooth muscle relaxants
- Lithotripsy—not in cats
- Surgical removal

17. What surgical techniques are available?

- Nephroureterectomy: avoid if possible when kidney function is present, especially when the function of the affected kidney is essential to maintain life
- Pyelotomy or ureterotomy
- Ureteroneocystostomy: mucosal apposition, mobilization of kidney or bladder
- Ureteral resection and anastomosis

18. What are the indications for surgical intervention?

Indications include lack of transit through the ureter with evidence of obstruction and renal dysfunction especially if accompanied by infection.

19. Can ureteral calculi be medically dissolved?

Medical dissolution is unlikely to be successful because stones are not bathed in urine or are of nondissolvable composition.

BIBLIOGRAPHY

1. Adams LG, Senior DF: Electrohydraulic and extracorporeal shock-wave lithotripsy. *Vet Clin North Am Sm Anim Pract* 29:293-302, 1999.
2. Kyles AE, Stone EA, Gookin J: Diagnosis and surgical management of obstructive ureteral calculi in cats: 11 cases (1993-1996). *J Am Vet Med Assoc* 213:1150-1156, 1998.
3. McLoughlin MA: Ureters. In Slatter D, editor: *Textbook of small animal surgery*, ed 3, Philadelphia, 2003, W.B. Saunders, pp 1619-1628.
4. Moores AP, Bell AM, Costello M: Urinoma (para-ureteral pseudocyst) as a consequence of trauma in a cat. *J Sm Anim Pract* 43:2213-216, 2002.
5. Smith TG 3rd, Gettman M, Lindberg G, et al: Ureteral replacement using porcine small intestine submucosa in a porcine model. *Urology* 60:931-934, 2002.
6. Weiss C, Aronson LR, Drobatz K: Traumatic rupture of the ureter: 10 cases. *J Am Anim Hosp Assoc* 38:188-192, 2002.

55. URINARY BLADDER CALCULI AND NEOPLASIA

Trevor N. Bebachuk, D.V.M., Dipl. A.C.V.S.

1. What are common urinary calculi in the dog and cat?

- Calcium oxalate monohydrate and dihydrate
- Magnesium ammonium phosphate hexahydrate struvite
- Ammonium and sodium urates
- Cystine
- Silicone dioxide
- Xanthine

2. Are there any breed-associated uroliths?

BREED	UROLITH	OCCURRENCE (%)
Dalmatian	Ammonium and sodium urate	98
Miniature schnauzer	Calcium oxalate	28
	Struvite	67
	Struvite	90
Bichon frise	Struvite	90
English bulldogs	Ammonium and sodium urate	35
	Cystine	42
Yorkshire terriers	Calcium oxalate	45

3. Which stone composition is most common in the dog and cat?

Dogs

- Struvite
- Calcium oxalate

Cats

- Calcium oxalate
- Struvite

4. Is there an association between a specific type of urolith and urinary tract infection (UTI)?

Struvite uroliths are most commonly associated.

5. List the different types of urolith in order of radiographic density, from most radiodense to least radiodense.

- Phosphate (apatite, struvite)
- Calcium oxalate
- Cystine
- Urates

6. Which types of calculi can be managed with dietary changes?

1. Struvite uroliths are the most responsive to dietary management (reduced protein, phosphorus, and magnesium). The diets also commonly have increased sodium chloride to stimulate thirst and polyuria.
2. Ammonium urate uroliths may also be managed by diet (purine-restricted alkalinizing diet with no supplemental sodium).
3. Cystine urolithiasis may also be managed with diet because the urine composition can be modified to contain less cystine.
4. Calcium oxalate uroliths may be decreased by feeding diets high in protein, sodium, potassium, calcium, phosphorus, magnesium, and moisture; and diets low in carbohydrates.

7. What systemic metabolic conditions are associated with urolithiasis?

Dalmatian dogs have a decreased ability to oxidize uric acid to allantoin. This results in the excretion of high levels of uric acid in the urine, which predisposes Dalmatians to urate urolithiasis. Dogs with portal vascular anomalies or hepatic microvascular dysplasia are also predisposed to urate urolithiasis because the blood is shunted around the liver, preventing the conversion of uric acid to allantoin. Cystinuria leading to cystine uroliths is an inborn error of metabolism, but the precise mechanism of abnormal renal transport and the genetic mode of inheritance are unknown.

8. Is it important to know what types of calculi are present?

Yes. Different stones require different medical and surgical management, and some may be evidence of a systemic metabolic abnormality. Also, the dissolution diets used for some stones (struvite) may predispose to the formation of others (calcium oxalate).

9. What tests can be used to determine the type of urolith present?

- Urinalysis, including visual analysis of crystals present. This may not be accurate, especially when dealing with stones of mixed composition.
- Imaging studies, radiographs, pneumocystography, double contrast radiography, and ultrasonography. These provide information on the size, shape, radiopacity, location, and number of stones detected, which may give clues to mineral composition.
- Surgical removal and stone submission for analysis, the only guaranteed means of accurate mineral composition analysis.

10. What potential problems can be associated with urolithiasis?

Obstruction of the renal pelvis, ureter, trigone, or urethra. If the obstruction is persistent, hydronephrosis, hydroureter, and even urethral rupture may occur. Chronic UTIs may also be sequelae.

11. Is urolithiasis an emergency?

Yes, if the animal has a urinary tract obstruction as a result of lodging of the urolith in a ureter, bladder neck, or urethra (post-renal azotemia). This obstruction has systemic metabolic effects (uremia) and could lead to ureteral, bladder, or urethral rupture if urinary obstruction is severe and allowed to persist for several days.

12. What are the indications for cystotomy and urolith removal?

- Obstructive uropathy
- Calcium oxalate, calcium phosphate, silica, and sometimes cystine uroliths
- Uroliths that are refractory to medical dissolution
- Contraindications to medical management (nutritional concerns)
- Anatomical defects predisposing to UTI (urachal diverticulum)
- Male gender because medical dissolution of urinary calculi carries with it a greater risk of urethral obstruction

13. If a dog has urethral stones, what technique can be used to attempt to move them into the bladder for removal via cystotomy?

Retrograde urohydropropulsion. This technique should be employed if voiding urohydropropulsion has failed. A cystotomy is a much more benign procedure than urethrotomy or urethrostomy. This technique involves pulsatile sterile saline infusion into a urethral catheter with the catheter tip and inflated balloon located just distal to the stone. This urethra is distended and the stone flushed retrograde. If required, pressure can be placed on the urethra proximal to the stone per rectum to cause more urethral dilation. Heavy sedation or general anesthesia is necessary to perform this, and local anesthesia of the urethra with lidocaine gel may help prevent urethrospasm. Complications include urethral and bladder rupture.

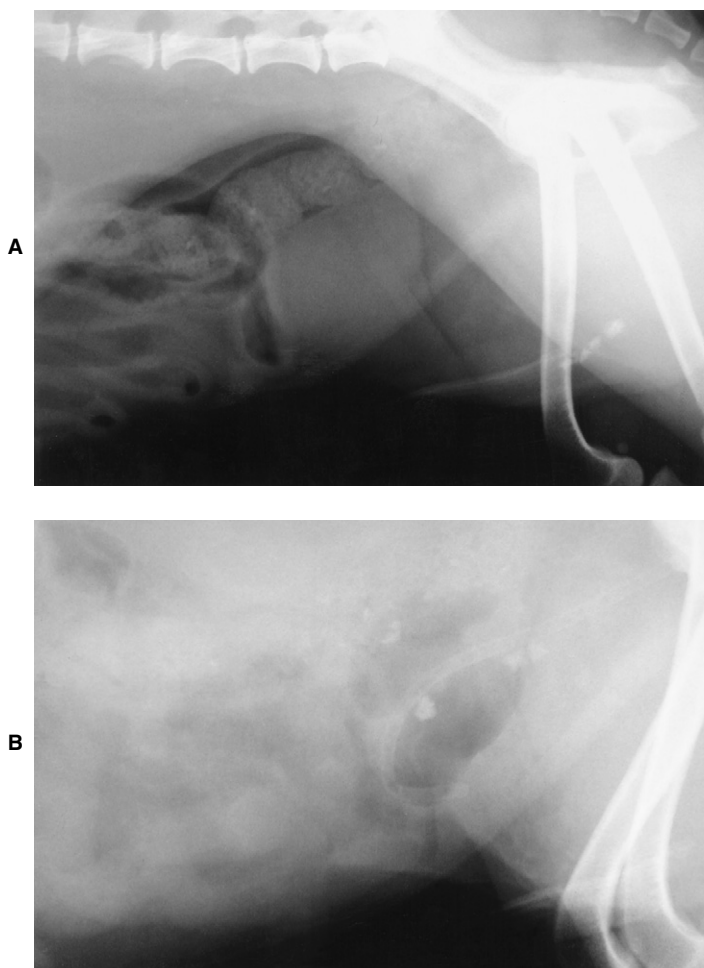


Figure 55-1 (A) A 6-year-old male Bichon Frise with stranguria and radiographic evidence of radiopaque urethral calculi just caudal to the os penis. (B) The same dog following urohydropropulsion to advance the stones retrograde into the bladder for removal via cystotomy. Note the twin areas of negative contrast and the indistinct bladder margins. One of the stones does not appear to be within the bladder. At surgery a dorsal bladder rupture was confirmed secondary to exuberant urohydropropulsion.

14. What are the surgical approaches to the bladder for urolith removal?

The bladder can be approached via a caudal ventral midline abdominal incision. In male dogs, the incision begins at the umbilicus and curves peripreputially. Branches of the caudal superficial epigastric vessels are ligated, and the abdomen is entered on ventral midline. The bladder should be elevated out of the abdomen and isolated with moistened laparotomy sponges. A stay suture is then placed at the apex of the bladder at the cranial end of the proposed incision with another stay suture at the caudal end of the proposed incision. The ventral bladder incision should be made in a relatively avascular area, and the trigone must be avoided.

15. What methods have been described for the closure of the urinary bladder?

The most frequently recommended is a double closure with a simple continuous pattern in the mucosal layer, taking care to place minimal suture material within the bladder lumen. The serosal and muscular layers are closed in a continuous inverting pattern, such as a Cushing or Lembert pattern.

Single-layer appositional techniques, such as simple interrupted and simple continuous patterns, have also been proposed. In normal canine bladders, the single-layer closure provides as good a seal as the two-layer, inverting pattern. In a thickened bladder wall, it is often difficult to place an effective inverting pattern, and a single-layer appositional pattern is indicated. If anatomic defects that may predispose to UTI exist, they should be corrected before cystotomy closure.

16. Discuss the types of suture material that are best suited for urinary bladder surgery.

The ideal suture material would have strength at least as great as that of normal bladder tissue, and it would retain that strength for the 14-21 days it takes injured bladder tissue to retain 100% of prewound strength. It should be absorbable suture material to avoid acting as a nidus for stone formation. Two synthetic braided absorbable suture materials, polyglycolic acid (Dexon) and polyglactin 910 (Vicryl), have sufficient tensile strength and maintain that strength for an adequate period, with all the strength lost by 28 days. They degrade over 3-6 weeks, but this may occur faster for polyglycolic acid in the face of UTI. Two monofilament suture materials, polydioxanone (PDS) and modified polyglycolic acid (Maxon), have 20% greater tensile strength than similar synthetic braided materials, less tissue drag, and prolonged decay. The first two properties are useful, but the prolonged decay may lead to a suture nidus and stone formation.

17. What techniques can be used to ensure that all uroliths are surgically removed from a bladder?

- Preoperative radiography notes the number and location of the radiodense uroliths.
- During surgery, a catheter can be placed into the urethra and saline flushed normograde to evaluate for the presence of stones in the urethra. Alternatively, a catheter can be placed retrograde in the urethra and a nonsterile assistant can flush sterile saline retrograde into the bladder. This helps to flush stones from the urethra into the bladder, where they can be removed.
- Postoperative radiography of the abdomen helps ensure that stones were not retained in the bladder or urethra.

18. What is the incidence of bladder cancer in the dog and cat?

Less than 1% of all cancers. It is more common in the dog than the cat, and malignant tumors are more common clinically than benign ones. The most common histologic types are transitional cell carcinoma, followed by squamous cell carcinoma and adenocarcinoma; however, hemangiosarcoma has also been noted. Primary sarcomas are rare, and young dogs can have a rare tumor called a botryoid or embryonal rhabdomyosarcoma. The most common benign lesions are fibromas, leiomyomas, and papillomas.

19. What is the biologic behavior of the most common tumors?

Malignant bladder carcinomas, especially transitional cell carcinomas, are locally invasive and, in >50% of cases, metastasize to the regional lymph nodes and lungs.

20. What clinical signs are most commonly associated with bladder neoplasia?

- Chronic signs of hematuria, dysuria, and pollakiuria
- Hypertrophic osteopathy, especially in cases of botryoid rhabdomyosarcoma
- Any cystitis refractory to medical therapy (warrants further diagnostic evaluation)

21. Describe the techniques of urinary diversion to deal with nonresectable bladder neoplasia or tumors of the trigone region.

If a bladder tumor is not resectable and the trigone is involved, two different diversion techniques have been reported:

1. Ureterocolonic anastomosis or trigonal-colonic anastomosis has had limited success in dogs. Complications associated with this procedure include pyelonephritis, ureteral obstruction, and hyperchloremic acidosis. In a case series of 10 dogs, mean survival was only 4 months. When the morbidity of the procedure and metastatic rate are considered, this treatment is rarely indicated.
2. As a palliative technique, a prepubic cystostomy catheter can be placed, allowing for urine evacuation in cases in which the tumor is causing an obstruction and is not resectable.

22. Can bladder tumors be resected?

The bladder can be partially resected, but the trigone must be left for normal function to continue. Nearly 80% of the bladder can be removed with a return to normal or near-normal volume capacity. Tumors of the apex can be removed with wide margins, but tumors of the trigone present a bigger challenge. Transitional cell carcinomas frequently involve the trigone and ureters. Because of the high metastatic rate of the malignant carcinomas, an exploratory laparotomy, including examination of the sublumbar lymph nodes, should be made to identify metastases before tumor resection. Surgery tends to be palliative rather than curative for carcinomas.

23. What are options for bladder reconstructions?

The main reconstructive techniques for the bladder involve the isolation of a portion of the small intestine on its vascular supply and using this bowel segment to enlarge the bladder reservoir. In the dog, a modified cup-patch ileocystoplasty has been described in which a segment of ileum was used to reconstruct the bladder after removal of all but the bladder neck and trigone. The intestine should be denuded of its mucosa to prevent mucus production and secondary urinary obstruction and to allow uroepithelial migration from the remaining bladder neck.

24. What are the possible complications associated with bladder tumor excision?

- Urinary leakage resulting from small bladder volume or poor healing of the bladder closure because of incomplete tumor margins.
- Subcutaneous surgical transplantation of the tumor after surgical biopsy or excision. In this instance, instead of removing the tumor, the surgeon actually facilitates its spread. For this reason, a surgeon should use a different set of instruments and new gloves for closure, and all contact between tumor and healthy tissues should be minimized.

25. Are there any chemotherapeutic options for bladder neoplasia?

- The use of cisplatin, or a combination of cisplatin and radiation, seems reasonable (cisplatin is excreted in its active form in the urine).
- Local infusion of chemotherapeutics is an option, but previous work suggests that the drug would not penetrate beyond the submucosa.

- Doxorubicin and cyclophosphamide have provided a longer median survival than surgery alone.
- A nonsteroidal antiinflammatory drug, piroxicam, may provide several months of palliation.

26. What adjuvant therapies can be employed with surgery for the treatment of bladder neoplasia?

- Chemotherapy
- Hyperthermic therapy
- Immunotherapy
- Radiation

BIBLIOGRAPHY

1. Lekcharoensuk C, Osborne CA, Lulich JP, et al: Associations between dietary factors in canned food and formation of calcium oxalate uroliths in dogs. *Am J Vet Res* 63:163-169, 2002.
2. Osborne CA, editor: Science of canine urolithiasis. *Vet Clinics North Am Sm Animal Pract* 29:1-304, 1999.
3. Stone EA, George TF, Gilson SD, et al: Partial cystectomy for urinary bladder neoplasia: Surgical technique and outcome in 11 dogs. *J Sm Animal Pract* 37:480-485, 1996.
4. Waldron Dr: Urinary bladder. In Slatter D, editor: *Textbook of small animal surgery*, ed 3, Philadelphia, 2002, W.B. Saunders, pp 1629-1637.
5. Withrow SJ: Tumors of the urinary system. In Withrow SJ, MacEwen EG, editors: *Small animal clinical oncology*, Philadelphia, 1996, W.B. Saunders, pp 380-389.

56. URETHROSTOMIES

Katherine L. Wells, D.V.M.

1. What is a urethrostomy?

Creation of a permanent or temporary (nonsutured) opening in the urethra.

2. What are the indications for urethrostomy in the dog?

- Calculi that cannot be removed by urethrotomy or retrograde flushing into the bladder
- Recurrent calculi production that cannot be managed medically
- Urethral strictures distal to the scrotum from calculi, trauma, or urethrotomy
- Severe penile trauma or neoplasia of the prepuce or urethra when penile amputation is necessary
- Congenital diseases (hypospadias, deficiency in penile or preputial length) that require amputation of the penis or prepuce (or both) and formation of a more proximal urethral opening

3. Where is the most common location for urethral obstruction in the dog?

Calculi most frequently lodge just caudal to the os penis.

4. In the dog, at what levels can urethrostomy be performed?

- Prescrotal
- Scrotal
- Perineal
- Prepubic or antepubic

5. How is a site selected for a urethrostomy?

Based on the site of the obstruction and the surgeon's preference. If a choice exists and the patient can be castrated, scrotal urethrostomy is preferred. Obstruction of the proximal urethra above the scrotum requires perineal or prepubic urethrostomy.

6. List the advantages of a scrotal urethrostomy.

- Wide, superficial urethra
- Less cavernous tissue (hemorrhage)
- Direct exit for calculi
- Less urine scalding

7. Describe how to perform a scrotal urethrostomy using the simple continuous suture technique.

The dog is placed in dorsal recumbency and the surgery site and scrotum are clipped and prepped. An elliptic, full-thickness skin incision is made around the base of the scrotum. If the dog is intact, routine castration is performed. The paired retractor penis muscles are sharply dissected and retracted laterally to expose the spongiosum urethrae. A urinary catheter is passed retrograde and the ventral midline of the urethra is incised over the catheter. The incision is enlarged to 2.5 to 4 cm in length. The urethral mucosa is apposed to the skin using monofilament, non-absorbable suture material. Each suture pass comprises three tissue bites. The first bite includes 2 mm of urethral mucosa. The needle is then passed through a 2-mm bite of fibrous tunica albuginea and finally through 2 to 3 mm of split-thickness skin.

8. What are advantages of a single-layer, simple continuous versus simple interrupted closure of a canine scrotal urethrostomy?

- Control of hemorrhage
- Strength of closure (incorporating tunica albuginea)
- Technical ease and speed

9. Discuss the complications that may occur with scrotal urethrostomy.

1. Hemorrhage commonly occurs when the dog gets excited or urinates and can persist intermittently for 7-10 days after surgery. It is usually self-limiting, and sedation is helpful to prevent this risk.
2. Licking and self-mutilation may occur and can be controlled with an Elizabethan collar.
3. Bruising and swelling of the skin around the urethrostomy may indicate leakage of urine into the subcutaneous tissues. If this occurs, an indwelling catheter may be necessary for 3-5 days, or surgical intervention may be indicated.

10. What are indications for a prescrotal urethrostomy in the dog?

Removal of urethral calculi, tumors, or strictures lodged caudal to the os penis; owner refusal for scrotal urethrostomy and castration.

11. What major complications can occur with prescrotal urethrostomy?

- Leakage of urine into the scrotum, which may lead to cellulitis
- Hemorrhage in unsutured incisions
- Painful erection and ejaculation

12. Why is perineal urethrostomy seldom used in the dog?

- Urine scalding
- Profuse hemorrhage (cavernous tissues)
- Deep location of urethra (suture line tension)

13. What is a subpubic urethrostomy?

A subpubic urethrostomy exteriorizes the urethra caudal to the brim of the pubis, unlike a prepubic urethrostomy, which exposes the urethra cranial to the pubic brim.

14. What urethrostomy technique is most commonly used in male cats and why?

Perineal urethrostomy is the procedure of choice in male cats when urethral obstruction cannot be relieved by nonsurgical methods. A perineal urethrostomy (PU) creates a larger urethral stoma just cranial to the caudal aspect of the bulbourethral glands. The internal diameter of the urethra at the level of the bulbourethral glands is nearly twice that of the penile urethra. Intact male cats must be castrated.

15. What are some preoperative considerations when performing a perineal urethrostomy?

Cats that have been obstructed are poor anesthetic risks. After unblocking, diuresis should be performed. If unblocking is impossible, antepubic urinary diversion by temporary cystostomy may be necessary to stabilize the ill patient before urologic surgery.

16. Describe the classic Wilson and Harrison technique for perineal urethrostomy.

The cat is positioned in dorsal or ventral recumbency. After placement of a purse-string suture in the anus, an elliptical incision is made around the scrotum and prepuce, and the cat is castrated. The penis is isolated, the ischiocavernosus muscles are exposed, and the ischial attachments of these muscles are severed. The fibrous ventral band to the penis is identified and cut. Careful blunt dissection ventrally and digital elevation of the penis and pelvic urethra from the pelvic floor permit mobilization and posterior displacement of the penis and pelvic urethra. The loose tissue near the penis is carefully excised to expose the retractor penis muscle, bulbocavernosus muscle, and bulbourethral glands. The retractor penis muscle is transected near the external anal sphincter muscle, dissected from the urethra, and excised. Careful dissection dorsal and lateral to the urethra is performed to avoid damage to the pelvic nerves. The penile urethra is incised on its dorsal surface to the level of the bulbourethral glands. At this point, the urethral opening is about 4 mm in diameter. The incised pelvic urethra and two thirds of the penile urethra are sutured to the skin using small, monofilament nylon or synthetic absorbable suture material in a simple interrupted pattern. The remaining urethra and penis distal to the urethrostomy is excised. A mattress suture may be placed through the retained penile shaft to control hemorrhage. The remaining skin incision is closed routinely. The purse-string suture is removed.

17. Discuss the postoperative care for perineal urethrostomy.

The purse-string suture in the anus is removed, and analgesics are administered. Elizabethan collars are used to prevent licking and self-mutilation. Indwelling urinary catheters are avoided because of the increased risk of ascending infection and stricture formation. Maintaining hydration and alimentation is important. Electrolytes should be monitored, especially potassium. Clots and debris obstructing the new opening should be gently removed postoperatively (some clinicians apply a dollop of Panalog ointment in the urethral meatus to reduce swelling and prevent encrustation). Shredded paper is used in the litter pan. Ointment can be used to protect the perineum. Bladder function is monitored; it is manually expressed because bladder atony can occur after obstruction.

18. What are common complications of a perineal urethrostomy?

Inadequate mobilization and incising of the proximal urethra, causing tension on the suture line and stricture formation (closure of the orifice).

19. What are other problems after surgery?

- Hemorrhage
- Ascending cystitis resulting from underlying uropathy or alteration of urethral meatus

- Subcutaneous urine leakage and incisional dehiscence
- Urinary and fecal incontinence caused by dissection injury to nerves

20. Preservation of lower urinary function in cats to prevent postoperative dysuria may be enhanced by what procedure?

Minimal dissection dorsal to the urethra to avoid trauma to the pelvic plexus and pudendal nerve.

21. How are strictures after perineal urethrostomy managed?

Dilation is rarely successful. Surgery to remove the scarred area of the urethra, further mobilization of the urethra, and suturing of the urethra to the skin are necessary. If further mobilization cannot be done, antepubic urethrostomy is indicated.

BIBLIOGRAPHY

1. Baines SJ: Prepubic urethrostomy: A long-term study in 16 cats. *Vet Surg* 30:107-113, 2001.
2. Bjorling DE: The urethra. In Slatter D, editor: *Textbook of small animal surgery*, ed 3, Philadelphia, 2002, W.B. Saunders, pp 1638-1651.
3. Newton JD, Smeak DD: Simple continuous closure of canine scrotal urethrostomy. *J Am Anim Hosp Assoc* 32:531-534, 1996.
4. Smeak DD, Newton JD: Canine scrotal urethrostomy. In Bojrab MJ, editor: *Current techniques in small animal surgery*, ed 4, Baltimore, 1998, Williams & Wilkins, pp 465-467.
5. Wilson GP, Harrison JW: Perineal urethrostomy in cats. *J Am Vet Med Assoc* 169:1789-1793, 1971.

57. PYOMETRA

Robin H. Holtsinger, D.V.M., Dip. A.C.V.S.

1. What is pyometra?

Collection of purulence within the uterus. Open pyometra is characterized by vaginal discharge (versus closed).

2. Which two hormones are implicated in the pathogenesis of pyometra in cats and dogs?

Progesterone and estrogen.

3. How does progesterone affect the uterus?

Stimulates the growth and secretory activity of the endometrial glands, while decreasing myometrial activity.

4. Which bacteria is cultured most frequently from the uterus in pyometra?

Escherichia coli.

5. When is pyometra most frequently diagnosed?

- 1-4 weeks after estrus in intact female cats
- 4-8 weeks after estrus in intact female dogs

6. What conditions in male dogs have been associated with the development of pyometra?

- Pseudohermaphroditism
- Sertoli cell tumors

7. Name the most common acid-base abnormalities associated with pyometra.

- Respiratory alkalosis
- Metabolic acidosis

8. List the types of renal dysfunction that have been reported to occur in dogs with pyometra.

- Prerenal azotemia
- Primary glomerular disease
- Decreased renal tubular concentrating capacity
- Tubular interstitial disease
- Decreased glomerular filtration rate without concomitant azotemia
- Concomitant renal disease
- Combinations of these

9. What coagulation disorder is most frequently associated with pyometra?

Disseminated intravascular coagulation caused by circulating thromboplastins, tissue hypoperfusion or hypoxia, and vascular endothelial damage.

10. What histopathologic condition of the uterus typically precedes the development of pyometra?

Cystic endometrial hyperplasia. It develops secondary to progesterone influences and results from glandular proliferation and enlargement.

11. Why is the incidence of pyometra so much lower in queens than in bitches?

Ovulation in queens is induced rather than spontaneous. Ovulation and subsequent corpus luteum formation and progesterone secretion usually occur only after mating. In this situation, queens are usually pregnant—they do not usually have prolonged exposure to progesterone during nonpregnancy, a feature of the canine cycle.

12. What is the most consistent clinical chemistry finding in patients with pyometra?

Elevated serum alkaline phosphatase is present in 50-75% of cases; occasionally, serum alanine transferase concentrations are mildly elevated. These changes reflect hepatocellular damage in response to toxemia or decreased hepatic circulation secondary to dehydration.

13. What is the recommended treatment for pyometra in dogs and cats?

The traditional therapy for pyometra in bitches and queens is surgical (ovariohysterectomy). Many of these patients are sick; although surgery should be performed as soon as possible after diagnosis, patients should be stabilized for surgery with intravenous fluids and broad-spectrum antibiotics. Medical management of pyometra should be reserved for metabolically stable, valuable breeding animals.

14. Is a closed pyometra a true surgical emergency?

Yes. "The sun should never set on a closed pyometra."

15. What intraoperative problems have been described in animals with pyometra?

- Hemorrhage
- Peritonitis
- Uterine torsion
- Entrapment of the pyometra in an inguinal hernia
- Uterine tumors

16. Name two common postoperative problems in pyometra patients.

Inappetence and hypothermia.

17. Name a common concurrent problem in patients with pyometra.

Urinary tract infection.

18. What are the most common clinical signs noted by owners in cats with pyometra?

- Vaginal discharge (may not be noticed because of cats' grooming habits)
- Anorexia
- Lethargy

19. How is the diagnosis of pyometra confirmed?

Abdominal radiographs or abdominal ultrasonography.

20. What is a stump pyometra?

Uterine stump pyometra may occur after incomplete ovariohysterectomy during which a segment of the uterine body or horns and a portion of the ovarian tissue are not removed or if exogenous progestational compounds have been given.

21. What should you suspect if a postoperative pyometra patient develops a fever, neurologic signs, or lameness?

Bacterial septicemia with thromboemboli, polyarthritis, or both.

22. What is the treatment for bacterial septicemia?

Supportive care and appropriate antibiotic therapy based on bacterial culture and sensitivity testing.

23. What is the prognosis for patients with pyometra?

In general, good with ovariohysterectomy, if abdominal contamination is avoided, shock and sepsis are managed appropriately, and renal insult is reversed with aggressive fluid therapy and elimination of bacterial antigens.

BIBLIOGRAPHY

1. Hedlund CS: Pyometra. In Fossum TW, editor: *Small animal surgery*, ed 2, St Louis, 2002, Mosby, pp 639-644.
2. Kenney KJ, Matthiesen DT, Brown NO: Pyometra in cats: 183 cases (1979-1984). *J Am Vet Med Assoc* 191:1130-1132, 1987.
3. Sevelius E: Pyometra in the dog. *J Am Anim Hosp Assoc* 26:33-38, 1990.

58. EPISIOTOMY AND EPISIOPLASTY

Robin H. Holtsinger, D.V.M., Dip. A.C.V.S.

1. What is an episiotomy?

An incision of the vulvar orifice to allow access to the vestibule and the vagina.

2. What are the indications to perform an episiotomy?

- Surgical exploration of the vagina
- Excision of vaginal masses

- Repair of vaginal lacerations
- Modification of congenital defects or strictures
- Exposure of the urethral papilla
- Facilitation of manual fetal extraction

3. What is vulvar stenosis?

Abnormal fusion of the genital folds or genital swellings. Vulvar stenosis can occur in the body of the vestibule but more commonly in the vulva. Dogs have pain or difficulty mating. It is most commonly described in collies and Shelties.

4. How is vulvar stenosis treated?

Via partial episiotomy to enlarge the vulvar opening.

5. What causes a persistent hymen?

Failure of the paramesonephric ducts to unite or to cannulate with the urogenital sinus.

6. List the clinical signs associated with vaginal septa.

- Chronic vaginitis
- Urine pooling
- Difficulties in whelping or breeding

7. How are vaginal septa diagnosed?

- Digital vaginal examination
- Vaginoscopy
- Positive contrast vaginography

8. How are vaginal septa treated?

By episiotomy and resection of the bands at their attachments. Dogs without clinical signs need not be treated or may be treated by ovariohysterectomy alone.

9. List the clinical signs associated with vestibulovaginal stenosis.

- Urinary tract infection
- Urinary incontinence
- Chronic vaginitis
- Failure to mate

10. How is vestibulovaginal stenosis treated in the dog?

Vaginoplasty, in which the episiotomy incision is closed in a T fashion to enlarge the diameter of the vaginal lumen. This technique is technically demanding, and the results of surgery have been poor.

11. What is vaginal hyperplasia?

Excessive mucosal folding of the vaginal floor that occurs during the follicular phase of the estrus cycle. This mucosa becomes thickened and edematous and is prolapsed through the vulva. It arises just cranial to the urethral papilla.

12. What breeds are most commonly affected?

Brachycephalic breeds.

13. What is another condition that might be mistaken for vaginal hyperplasia?

Vaginal prolapse. This usually follows parturition and is characterized by complete eversion of the vagina. It is typically donut-shaped.

14. What is the treatment of choice for vaginal hyperplasia?

Episiotomy followed by resection of affected tissue. It is important to identify and catheterize the urethral papilla to protect it during excision. Ovariohysterectomy prevents future occurrences.

15. What are the most common tumors of the vulva and vagina in the dog?

- Leiomyomas and fibromas are reported most frequently.
- Leiomyosarcomas and transmissible venereal tumors are the commonest malignant tumors.
- Benign tumors occur most frequently in intact animals, and malignant tumors are seen more commonly in ovariohysterectomized animals.

16. How are vulvar and vaginal tumors treated?

Surgically by episiotomy and local resection. Extensive tumors can be treated with vulvo-vaginectomy and urethrostomy. The entire vagina and vulva can be safely resected, whereas the distal one third to one half of the urethra can be removed, while still preserving urinary continence.

17. What is an episioplasty?

A reconstructive procedure that is most commonly performed to excise excess skin folds around the vulva that cause perivulvar dermatitis.

18. What is another disorder that necessitates episioplasty?

Vulvar hypoplasia or infantile vulva, which is recognized most frequently in spayed females. The infantile vulva is retracted into perineal skin folds, resulting in recurrent vestibulitis and cystitis.

19. Describe the procedure for performing an episioplasty.

The patient is placed in sternal recumbency with the hind end elevated. After purse-string suture placement, the excessive skin folds are pinched between thumb and index finger to determine the amount of tissue to be removed to exteriorize the vulva. Two parallel crescent-shaped incisions are made around the folds. The skin and subcutaneous fat between the two incisions are excised. Sutures are preplaced at 9, 12, and 3 o'clock, and if the vulva is still recessed, additional tissue is excised. Hemorrhage is controlled, and the incision is closed in two layers.

20. What postoperative measures are taken to optimize surgical results?

- Antibiotics are continued as necessary for the pyoderma.
- An Elizabethan collar is placed until suture removal.
- Weight reduction is recommended.

21. When is episioplasty recommended in cats?

To treat conditions of skin-fold pyoderma after perineal urethrostomy.

BIBLIOGRAPHY

1. Hammel SP: Results of vulvoplasty for treatment of recessed vulva in dogs. *J Am Anim Hosp Assoc* 38:79-83, 2002.
2. Hedlund CS: Episiotomy and episioplasty. In Fossum TW, editor: *Small animal surgery*, ed 2, St Louis, 2002, Mosby, pp 625-626.
3. Lightner BA: Episioplasty for treatment of perivulvar dermatitis or recurrent urinary tract infections in dogs with excessive skin folds. *J Am Vet Med Assoc* 219:1577-1581, 2001.

59. MASTECTOMY

Elaine R. Caplan, D.V.M., D.A.B.V.P., Dip. A.C.V.S.

1. What is the prevalence of mammary gland tumors (MGTs) in the bitch?

The most common tumor of the female dog.

2. What is the relationship of developing MGTs and ovariohysterectomy (OHE)?

Risk of developing MGTs:

- 0.05% if spayed before the first estrous cycle.
- 8.0% if spayed after the first estrous cycle.
- 26% if spayed after the second cycle.
- OHE within 2 years of developing MGTs have improved survival.
- Cats with OHE before 6 months of age are 82% less likely to develop mammary carcinoma.

3. How are hormone receptors in dogs involved with MGTs?

- <50% of malignant MGTs are receptor (estrogen or progesterone) positive.
- 70% of benign MGTs are receptor positive.
- Rare occurrence of receptors in metastases.

4. What is the likelihood that a MGT is malignant in the dog or the cat?

- 35-50% in dogs
- 80% in cats

5. How many pairs of mammary glands are present in the dog and cat?

- Five pairs in the dog.
- Four pairs in the cat.

Pairs are numbered cranial to caudal.

6. In which mammary glands do most tumors occur in the dog?

Mammary glands 4 and 5.

7. What is an inflammatory mammary carcinoma?

A poorly differentiated, fast-growing MGT that invades lymphatics and appears as an inflamed, edematous, and ulcerative mass.

8. How do you differentiate between an inflammatory carcinoma and mastitis?

- Inflammatory carcinomas are firm with diffuse swelling.
- Mastitis is more localized and usually seen after estrus or pseudocyesis.
- Biopsy provides definitive diagnosis.

9. List the elements of the diagnostic workup for a MGT?

- Physical examination, including rectal palpation to evaluate internal iliacs
- CBC
- Serum chemistry
- Three-view thoracic radiographs to evaluate lungs (25-50% metastases in dogs with malignant MGTs) and sternal lymph nodes

- Abdominal radiographs
- Abdominal ultrasound
- Urinalysis

10. Why is a coagulogram recommended for a suspected inflammatory carcinoma?

Inflammatory carcinoma is associated with disseminated intravascular coagulopathy.

11. Is fine-needle aspirate and cytology a valuable tool to differentiate between a benign and malignant MGT?

No; it is an insensitive test, and results do not change surgical treatment. Excisional biopsy results in definitive diagnosis.

12. Is fine-needle aspirate and cytology ever beneficial in the diagnostic workup for MGT?

Yes; to evaluate lymph nodes for metastasis and for inflammatory carcinomas.

13. How are MGTs staged in dogs?

<i>World Health Organization TNM Staging System</i>		
T (TUMOR SIZE)	N (REGIONAL LYMPH NODE METASTASIS)	M (DISTANT METASTASIS)
T1: <3 cm	N0: no histologic metastasis	M0: no distant metastasis
T2: 3-5 cm	N1: nodal metastasis	M1: distant metastasis
T3: > 5 cm		

14. What is the treatment of choice for MGTs?

Surgery.

15. List the types of mastectomies.

- Lumpectomy—removal of nodule or part of mammary gland
- Simple mastectomy—removal of a single gland
- Regional mastectomy—excision of involved and adjacent glands
- Unilateral mastectomy—removal of all glands and subcutaneous and lymph tissues on one side of the midline
- Bilateral mastectomy—staged or simultaneous removal of both mammary chains and associated tissues

16. What are the treatment options for inflammatory carcinoma?

- Radiation
- Chemotherapy (doxorubicin, cyclophosphamide, or carboplatin)
- Very poor prognosis

17. Does radical mastectomy result in better survival times compared with lumpectomy in the dog?

No difference in recurrence rate or survival time.

18. What is the goal of surgery in canine patients with MGTs?

Remove all tumors by the simplest surgical procedure.

19. What determines the surgical dose for canine MGTs?

- Size
- Fixation to surrounding tissue
- Number of lesions

20. What is the indication for nodulectomy and lumpectomy?

A 0.5-cm firm, superficial, nonfixed nodule.

21. When is mastectomy performed?

- Lesion >1.0 cm
- Lesion centrally located within the gland
- Fixation to skin of lesion or fascia.

22. What are indications for unilateral or bilateral mastectomy?

Multiple tumors or several small tumors when this procedure is faster than multiple lumpectomies or mastectomies.

23. What is tamoxifen, and is it generally used for canine MGTs?

An antiestrogen drug; no.

24. List significant prognostic factors for canine MGTs.

- Nuclear differentiation (grade)
- Histologic type
- Degree of invasion
- Tumor size
- Age at diagnosis
- Positive lymph nodes
- Hormone receptor activity
- Ulceration

25. Name common metastatic sites for malignant MGTs in the dog.

- Lung
- Sublumbar lymph nodes
- Liver
- Bone
- Kidney
- Heart
- CNS

26. How do MGTs differ in the cat?

- Prevalence is 17%.
- Positive association between progesterone drugs and development of mammary masses in cats.
- Lower number of progesterone and estrogen receptors compared with the dog.

27. To what organs do malignant MGTs metastasize in the cat?

- Lymph nodes
- Lungs
- Pleura
- Liver
- Diaphragm
- Adrenal glands
- Kidney

28. Does an enlarged, erythematous, necrotic mammary gland indicate inflammatory carcinoma in the cat?

No. This is a benign condition called fibroepithelial hyperplasia, which occurs 1-2 weeks after estrus. Ovariohysterectomy prevents its recurrence.

29. How does pulmonary metastasis appear on thoracic radiographs in a cat?

Interstitial densities or miliary lesions with pleural effusion.

30. What is the surgical dose for malignant feline MGT regardless of size?

- Complete unilateral mastectomy if one side is affected
- Staged or simultaneous bilateral mastectomy when tumors are bilateral.

31. Is ovariohysterectomy recommended in the cat at the time of MGT removal?

- Does not decrease recurrence rate
- Perhaps useful with concurrent ovarian or uterine disease

32. What is the prognosis for malignant MGTs in the cat?

Median survival time is 11-12 months.

33. What are significant prognostic indicators in the cat?

Mean survival times:

- Tumor >3 cm, 4-6 months
- Tumor 2-3 cm, 2 years
- Tumor <2 cm, 3 years

Histologic grade:

- Well-differentiated tumor with few mitotic figures increases survival time.
- Extent of surgery.
- Lymph vessel infiltration: 18 months without and 7 months with.

BIBLIOGRAPHY

1. Hedlund CS: Mammary neoplasia. In Fossum TW, editor: *Small animal surgery*, ed 2, St Louis, 2002, Mosby, pp 632-638.
2. Morrison WB: Canine and feline mammary gland tumors. In Morrison WB, editor: *Cancer in dogs and cats*, Philadelphia, 1998, Lippincott, Williams, and Wilkins, pp 591-598.
3. Overly B, Sherer D, et al: Case-control study of hormonal influences on the development of feline mammary gland carcinoma. In Proceedings VCS 22nd Annual Conference, 2002, p 36.
4. Ozawa S, Minami T, et al: Study on histopathological prognostication of mammary gland tumor in cats (97 cases). In Proceedings VCS 22nd Annual Conference, 2002, p 12.
5. Rutteman GR, Withrow SJ, MacEwen: Tumors of the mammary gland. In Withrow SJ, MacEwen EG, editors: *Small animal clinical oncology*, ed 3, Philadelphia, 2001, W.B. Saunders, pp 455-473.

60. PROSTATIC DISEASES

MaryAnn Radlinsky, D.V.M., M.S., Dip. A.C.V.S.

1. What is benign prostatic hyperplasia (BPH)?

Spontaneous enlargement of the prostate gland that occurs in male dogs as they age. There is an increase in the number and size of epithelial cells, so that both hyperplasia and hypertrophy occur. An altered androgen-to-estrogen ratio has been postulated as a cause of BPH. Male dogs castrated early in life do not develop prostatic hyperplasia, and castration results in the regression of prostatic hyperplasia. Estrogen may enhance the sensitivity of the prostate to dihydrotestosterone, potentiating hyperplasia, and estrogen may also cause squamous metaplasia of the prostatic epithelium.

2. If BPH is a benign condition, why is it of clinical concern?

BPH-associated hyperplasia and hypertrophy cause prostatomegaly-related clinical signs:

- Constipation
- Tenesmus
- Dyschezia
- Ribbon-like stool
- Dysuria
- Strangury
- Hematuria
- Discharge from the penile urethra
- Decreased libido
- Reluctance to breed
- Hemospermia and locomotion abnormalities

3. How is BPH diagnosed?

A presumptive diagnosis of BPH may be based on the signalment, history, and physical examination findings in an otherwise healthy, male dog. Abdominal radiographs show prostatomegaly. Ultrasound evaluation reveals homogeneous enlargement of the prostate. Dogs with symmetric prostatic enlargement, history, clinical pathologic results, and radiographic and ultrasonographic findings consistent with BPH should respond to castration.

If alleviation of prostatomegaly and clinical signs does not occur after castration, repeat evaluation and prostatic fine-needle aspirate or preferably biopsy should be performed.

4. What are the treatment options?

- Castration: Permanent involution of the prostate takes a minimum of 2-3 weeks.
- Hormone manipulations: Synthetic progestins can alleviate signs associated with BPH in dogs, but relapses occur and side effects of the drug should be considered.

5. How common is prostate cancer?

- Dogs: 0.29 to 0.6%. Neoplasia represents approximately 5% of all prostatic diseases, but 15% of prostatic disorders prompt diagnostic evaluation.
- Cats: rare.

6. List common types of tumors.

- Adenocarcinoma (most common)
- Undifferentiated carcinoma

- Transitional-cell carcinoma
- Squamous-cell carcinoma
- Leiomyosarcoma
- Fibromyoma
- Leiomyoma

7. Is failure to castrate a predisposing factor for prostate cancer?

No.

8. What clinical signs may be associated with prostatic neoplasia?

1. Animals with prostatic cancer are usually 8-10 years of age with clinical signs of obstruction of the intestinal or urinary tract by the enlarged prostate gland or by local invasion of the tumor.
2. Signs include tenesmus, constipation, dyschezia, dysuria, hematuria, penile urethral discharge, and strangury.
3. Metastatic lesions may cause pain or lymphatic or venous obstruction, leading to lumbar pain, pelvic limb lameness or weakness, and pelvic limb swelling.

9. What should be included in the diagnostic plan for prostatic neoplasia?

- Rectal examination
- Complete blood count
- Chemistry profile
- Radiography
- Ultrasound
- Ultrasound-guided fine-needle aspirates
- Prostatic biopsy

10. Discuss types of therapy available for prostatic tumors.

Most prostatic tumors have metastasized at the time of diagnosis. The goal of therapy becomes temporary control of the tumor. For tumors localized to the prostate gland, prostatectomy and irradiation are possible modes of therapy. Prostatectomy results in urinary incontinence from decreased maximum urethral closure pressure and detrusor instability. Radiation can be palliative, and orthovoltage may result in a median survival of 114 days. Chemotherapy combined with total or partial prostatectomy or intraoperative radiation results in 3- to 5-month survival. Best results are obtained if the tumor is localized to the prostate.

11. What is the prognosis of prostatic neoplasia?

Poor. Patients often die of local disease or metastasis 3-5 months after diagnosis, although survival to 29 months has been reported.

12. What is a prostatic cyst?

There are four different types of prostatic cysts:

1. Multiple cysts associated with BPH
2. Prostatic retention cysts (communication with urethra)
3. Cysts associated with squamous metaplasia (estrogen-dependent) of the prostate gland
4. Paraprostatic cysts

13. Because a prostatic cyst is just a collection of fluid, is there any clinical significance?

Cysts may cause any of the clinical signs associated with prostatomegaly or the presence of a caudal abdominal mass causing encroachment of the urinary or gastrointestinal tracts. Secondary ascending urinary tract infection resulting in abscessation may result in life-threatening sepsis.

14. How is a prostatic cyst diagnosed?

- Rectal examination
- Fine-needle aspiration
- Radiography
- Ultrasound

15. Discuss treatment options for prostatic cysts.

The goal of therapy is to remove, reduce, or drain the prostatic cyst. Castration is used to decrease prostatic secretion and should accompany any surgical manipulation for prostatic cysts. Cystic prostatic hyperplasia responds to castration. Cysts associated with squamous metaplasia require removal of the source of estrogen (discontinuation of administration or castration for removal of testicular neoplasia). Retention cysts, large cysts associated with squamous metaplasia, and paraprostatic cysts are treated by cyst excision, excision and omentalization, excision and partial prostatectomy, and marsupialization. A recent report described ultrasound-guided percutaneous fine-needle drainage of cysts in dogs.

16. What is marsupialization?

Creation of a permanent stoma for drainage of the cyst and an orifice for lavage (from the Latin *marsupium*—pouch).

17. What is omentalization?

Packing of affected tissues with omentum to promote angiogenesis, enhance lymphatic drainage, create adhesions, and resolve chronic infection.

18. Are there any special postoperative concerns with the surgical treatment of prostatic cysts?

- Chronic urinary tract infections
- Recurrence if incomplete excision
- Urinary incontinence
- Abscessation

19. What causes infection of the prostate?

An ascending infection from the urinary or reproductive tracts; however, hematogenous seeding of the prostate is possible. The adjacent urethra has a normal flora with defenses against infection, including mechanical flushing of the tract with urination, zone of high positive pressure, surface characteristics of the mucosal lining, and normal urethral peristalsis. Zinc-associated antibacterial factors are present within prostatic secretions, providing a local defense within the prostate. Loss of any of these protective functions may result in urethritis, cystitis, and ascending prostatitis.

20. What are the most commonly isolated pathogens?

- *Escherichia coli* (most common)
- *Proteus*
- *Staphylococcus*
- *Streptococcus*
- *Pseudomonas*
- *Brucella canis*

21. What special concern is associated with *B. canis*?

B. canis has zoonotic potential, and dogs showing any signs should be tested and owners notified of results.

22. How serious is prostatic infection?

1. Signs vary from mild clinical abnormalities (pain, fever) to lethargy, anorexia, vomiting, sepsis, shock, and death.
2. Chronic prostatitis may be asymptomatic, or the dog may have intermittent episodes of dysuria and hematuria.
3. Infertility may also be the presenting complaint.

23. How is prostatitis diagnosed?

- Pain during rectal palpation
- Leukocytosis with a left shift
- Elevated serum alkaline phosphatase, alanine aminotransferase, bilirubin, prothrombin time, activated partial thromboplastin time, and fibrin degradation products
- Hematuria, bacteriuria, and pyuria
- Prostatomegaly with mineral densities (radiography)
- Fibrosis, mineralization, cavitation, and hyperechogenicity (ultrasonography)

24. What are the treatment options for dogs with prostatitis?

Antibiotics with a high pK_a (erythromycin, clindamycin, and potentiated sulfas) or a high lipid solubility (chloramphenicol, macrolides, potentiated sulfas, and fluoroquinolones).

25. Describe the surgical techniques that are available for prostatic abscessation.

Drainage via passive or active drains, partial prostatectomy, or omentalization. The gland should be isolated from the abdomen with laparotomy sponges, and dorsal dissection should be minimized to protect the nervous and vascular supply. A urinary catheter placed before surgery allows identification and preservation of the urethra. After drainage and culture of the abscess, any defects in the urethra may be sutured, or urinary diversion with an indwelling urethral catheter or tube cystostomy and closed collection system should be instituted.

The cavities within each lobe or in the entire prostate are digitally dissected and copiously lavaged. Omentalization is the most common surgical technique. The omentum is passed through bilateral incisions in the ventrolateral prostate to encircle the prostatic urethra. Care is taken to make the incisions large enough for easy passage of the omentum and to avoid compression of the urethra. Alternatively, Penrose drains or closed suction drains may be placed in the prostate and the caudal abdomen bandaged after surgery.

26. Describe nonsurgical techniques available for prostatic abscesses and cysts.

Ultrasound-guided, multiple percutaneous drainage using spinal needle.

27. What is subtotal prostatectomy?

Intracapsular electroscalpel dissection of the prostate proceeds with sequential half-moon incisions, ultimately retaining 2-3 mm of parenchyma adjacent to the urethra. Alternatively, a laser (neodymium-yttrium-aluminum-garnet) may be used to ablate all ventrolateral parenchyma, leaving the dorsal and periurethral parenchyma intact. An ultrasound surgical aspirator may also be used to perform intracapsular subtotal prostatectomy in dogs. The advantage of the aspirator is the preservation of nerves and vessels within the prostate.

28. What is total prostatectomy?

The neurovascular structures and as much urethra as possible must be preserved, followed by prostatic excision and urethral anastomosis. Most dogs are incontinent after prostatectomy. Total prostatectomy for prostatic abscessation is technically difficult and rarely performed.

29. Are there any special postoperative concerns with surgical treatment of prostatic abscesses?

- Urinary incontinence
- Urinary tract infection
- Recurrent abscessation

30. What is the prognosis?

Approximately 50%; dogs with sepsis, shock, or cardiopulmonary failure have a poor prognosis.

BIBLIOGRAPHY

1. Basinger RR, Robinette CL, Hardie EM, et al: The prostate. In Slatter D, editor: *Textbook of small animal surgery*, ed 3, Philadelphia, 2003, W.B. Saunders, pp 1542-1557.
2. Boland LE: Ultrasound-guided percutaneous drainage for prostatic abscesses and cysts in dogs. *J Am Anim Hosp Assoc* 39:151-159, 2003.
3. Caney SM, Holt PE: Prostatic carcinoma in two cats. *J Sm Anim Pract* 39:140-143, 1998.
4. Gobello C: Noninfectious prostatic diseases in dogs. *Comp Contin Educ Pract Vet* 24:99-107, 2002.
5. Kincaid LF, Sanghvi NT: Noninvasive ultrasonic subtotal ablation of the prostate in dogs. *Am J Vet Res* 57:1225-1227, 1996.
6. Rawlings CA, Mahaffey MB, Barsanti JA, et al: Use of partial prostatectomy for treatment of prostatic abscesses and cysts in dogs. *J Am Vet Med Assoc* 211:868-871, 1997.
7. White RAS, Williams JM: Intracapsular omentalization: a new technique for management of prostatic abscesses in dogs. *Vet Surg* 24:390-395, 1995.

61. ECTOPIC AND NEOPLASTIC TESTICLES

Holly S. Mullen, D.V.M., Dip. A.C.V.S.

1. What are ectopic testicles?

Testicles located somewhere other than in the scrotum; also called undescended testicles.

2. What is cryptorchidism?

A developmental defect characterized by the failure of one (unilateral cryptorchid) or both (bilateral cryptorchid) testes to descend into the scrotum.

3. Where may ectopic testicles be located?

- Intraabdominal—between the kidney and inguinal ring
- Subcutaneous—between the inguinal and prescrotal areas

4. How do the testicles descend into the scrotum?

The gubernaculum (from the Latin for helm, or something that guides), a fetal ligament attached to the caudal epididymis and testis and the bottom of the scrotum guides the descent of the testes into the scrotum; it atrophies at the time of birth.

5. What is monorchidism?

The rare condition of having only one testicle. The ductus deferens, cremaster muscle, testicular artery, and vein are usually present on the affected (missing) side.

6. How does monorchidism occur?

- Congenital testicular agenesis—testicle never develops.
- Congenital testicular hypoplasia—testicle develops, then undergoes regression before birth, probably because of intrauterine torsion of the testicle.

7. What is anorchidism?

Having no testicles. This term refers to castrated males because congenital anorchidism has not been reported.

8. Is cryptorchidism an inherited trait?

- Definitely in some breeds; probably in most.
- In dogs, it is a sex-linked autosomal recessive occurring most frequently in small-breed dogs.
- In cats, it is presumed to be a similar trait, although less common.

9. Which is more common, unilateral or bilateral cryptorchidism?

- Dogs—Unilateral; right side retained twice as frequently
- Cats—both sides retained with the same frequency

10. Are there breed predispositions for cryptorchidism?***Dogs***

- Miniature schnauzer
- Poodle
- Pomeranian
- Chihuahua
- Yorkshire terrier
- Siberian husky
- Shetland sheepdog

Cats

- Persian

11. At what age should the testicles be descended?

At, or shortly after, birth. Evidence suggests that testicles not located in the scrotum by 2-3 months of age should be considered permanently undescended.

12. What are some characteristics of the retained testicle?

- Smaller than normal size
- Loss of exocrine function (infertile) because of exposure to body heat
- Normal endocrine function (produces testosterone)
- More prone to neoplasia and torsion than normal testicle

13. Can the scrotal testicle of a unilateral cryptorchid be considered normal?

No. There is a higher incidence of disturbed function and increased incidence of testicular neoplasia of more than one histologic type even in the scrotal testicle.

14. Is there any medically effective therapy to bring down a retained testicle?

No.

15. How accurate is palpation for detection of a retained testis?

Not very. Palpation of retained abdominal testicles is almost impossible. Prescrotal testicles are felt easily, but retained inguinal testicles can be reliably palpated only about 50% of the time in cats and slightly more often in dogs.

16. What physical examination finding helps in determining the intact nature of a young adult stray male cat with an empty scrotum?

Examine the penis. Penile barbs, or spines, are present. Barbs develop only when testosterone is present in the body. The cat is bilateral cryptorchid.

17. What is a method of detecting a retained, unpalpable testicle in a dog or cat with an empty scrotum who is showing signs of testosterone influence?

HCG stimulation test—to see if there is an increase in endogenous testosterone production (usually from a retained testicle, but cannot rule out a tumor).

18. Describe the best method for castration of a unilateral cryptorchid.

Dog

Make a prescrotal incision for normal testicle removal; it may be possible to retrieve a caudad inguinal retained testicle from the same incision. If not, make an incision directly over the retained inguinal testicle. If an abdominal testicle, make a parapreputal skin incision on the affected side, lateral to the tip of the prepuce; separate muscle layers and enter the peritoneum; 90% of the time the testicle is found at this point in the abdomen.

Cat

Make a scrotal incision for the normal testicle; make a caudad abdominal skin incision, and expose the inguinal ring on affected side. If the ductus deferens exiting the ring is seen, follow it until the testicle is found in the subcutis. If no ductus, make a caudad abdominal, ventral midline incision, and look along the dorsolateral abdominal wall.

19. Describe the best method for castration of a bilateral cryptorchid.

Dog

Make a lateral parapreputal skin incision, reflect the prepuce, and enter the abdomen through a ventral midline linea incision that starts at about the tip of the prepuce; look laterally along the right and left dorsal abdominal wall.

Cat

Use the same approach as for a unilateral cryptorchid.

20. What structure may be confused for the ductus deferens and injured during abdominal castration?

Ureter.

21. What can the surgeon do if he or she is having trouble locating a retained abdominal testicle?

Find the ductus deferens at the level of the prostate and follow it down to the testicle.

22. Do cats have a prostate, and, if so, is it easily identified?

Yes, and no.

23. How common are testicular tumors in the dog and cat?

- Dog—testicular tumors make up 5-15% of all tumors.
- Cat—very rare.

24. List the tumor types that have been reported in the testicles.

- Sertoli cell
- Interstitial (Leydig) cell
- Granulosa cell

- Sarcoma
- Seminoma
- Hemangioma
- Embryonal carcinoma
- Metastatic (rare)

25. What are the three most common testicular tumor types in the dog?

Sertoli, seminoma, and interstitial-cell tumors occur with equal frequency in descended testes. In retained testes, 60% of tumors are Sertoli cell, and 40% are seminomas. Two or more tumor types can occur in the same testicle.

26. How do these three tumors behave in the dog?

1. Sertoli—10-20% metastasize, 20-50% cause feminization (of these, 15% develop estrogen-induced bone marrow suppression).
2. Seminoma—<5% metastasize, do not feminize.
3. Interstitial—unlikely to metastasize, rarely may cause feminization.

27. What tumors are commonest in cats?

Not enough information exists to be sure. One study suggests Sertoli and interstitial-cell tumors, followed by carcinoma and seminoma. All have been reported to metastasize except interstitial-cell tumor.

28. How common are testicular tumors in undescended testicles?

Occur 13 times more frequently (and in younger dogs) in retained testicles. They are twice as common in inguinal versus abdominal testicles.

29. List clinical signs of testicular neoplasia.

- Scrotal asymmetry
- Testicular firmness
- Feminization
- Acute abdomen associated with torsion of a retained abdominal testicular tumor
- Palpable testicular mass
- Painful testicle
- Abdominal or inguinal mass (retained testicle)

30. Name the differential diagnoses for testicular tumors.

- Testicular torsion
- Trauma (hematoma)
- Scrotal hernia
- Orchitis
- Epididymitis
- Spermatocoele
- Scrotal neoplasia (rare)

31. Name some signs of hyperestrogenism in a dog with a feminizing testicular tumor.

- Attraction to other males
- Contralateral testicular atrophy
- Prostatomegaly (BPH)
- Gynecomastia
- Pendulous prepuce
- Bone marrow suppression

- Alopecia
- Pigmentary changes

32. Besides estrogen, are other feminizing hormones secreted by neoplastic testicles?

Progesterone from a Sertoli-cell tumor has been reported to cause nonpruritic alopecia in a dog.

33. What is the best treatment for testicular neoplasia?

Castration. If there is any suggestion of feminization, check a complete blood count for effects of bone marrow suppression.

BIBLIOGRAPHY

1. Boothe HW: Testes and epididymides. In Slatter D, editor: *Textbook of small animal surgery*, ed 3, Philadelphia, 2003, W.B. Saunders, pp 1325-1336.
2. Crane SW: Orchiectomy of descended and retained testes in the dog and cat. In Bojrab MJ, editor: *Current techniques in small animal surgery*, ed 4, Baltimore, 1998, Williams & Wilkins, pp 517-523.
3. Millis DL, Hauptman JG, Johnson CA: Cryptorchidism and monorchidism in cats: 25 cases (1980-1989). *J Am Vet Med Assoc* 200:1128-1130, 1992.
4. Richardson EF, Mullen HS: Cryptorchidism in cats. *Comp Cont Educ Pract* 15:1342-1345, 1993.

Section III

Orthopedic Surgery

62. PRINCIPLES OF FRACTURE REPAIR

Robert M. Radasch, D.V.M., M.S., Dip. A.C.V.S.

1. What is the goal of fracture fixation?

An early return to normal limb function.

2. How is this goal obtained?

- Functional or anatomic reconstruction of damaged bone column
- Maintenance of proximal and distal joint alignments
- Preservation of neurovascular elements, periosteal soft tissue, and bone structures
- Rigid (early) fracture stability

3. Which bones in dogs are most frequently fractured (or presented for treatment)?

According to the Veterinary Medical Data Bank at Purdue (1980-1990):

- Pelvis 22%
- Femur 19%
- Radius/ulna 10%
- Tibia/fibula 9%
- Humerus 8%
- Hind/forefeet 6%
- Scapula 2%

4. List the common factors that determine location and pattern of a fracture.

- Nature and magnitude of the disruptive forces (compression, bending, shear, tension, torsion)
- Material properties (cortical or cancellous) of the bone, porosity, rate of bone loading, and orientation of the bone's microstructure
- Age, size, and shape of bone
- Concomitant bone defects or disease

5. What are the five basic forces that cause bone fractures?

1. Compression
2. Tension
3. Bending
4. Shear (transverse)
5. Torsion

6. What typical fracture pattern develops in a bone subjected to these loads?

LOADING MODE	FRACTURE PATTERNS
Compression	Short oblique*
Tension	Transverse
Shear	Short oblique
Bending	Transverse, or short oblique with butterfly fragment on compression surface [†]
Torsion	Oblique spiral fracture
Combined	Complex fracture with comminutions, fissures, and fracture lines

*Occasionally, a transverse fracture occurs in a vertebral body or growth plate.
[†]Combined bending and compressive loading accentuates the obliquity of fracture lines on the compression surface, resulting in a butterfly fragment.

7. Most fractures occurring in vivo are a result of which forces?

A combination of three or more loading forces.

8. Which disruptive forces most commonly affect repaired diaphyseal fractures during the postoperative period?

Bending, compression, and torsional disruptive forces are present as a result of normal weight-bearing and muscular contractions. Depending on the bone and fracture location, tensile and shear forces may also be present.

9. What is strain?

Change in bone dimension (as a result of loading) compared with the bone's original dimension (strain = change length/original length).

10. Define the interfragmentary strain theory.

Pluripotential cells located at a fracture are sensitive and responsive to the degree of deformation or strain present at the fracture gap. Different cell lines withstand varying levels of strain, beyond which the cells are incapable of survival.

11. How much strain can granulation tissue, cartilage, fibrous tissue, and bone tolerate and still heal?

Granulation tissue—100%

Fibrous tissue—20%

Cartilage—10%

Bone—2%

12. What factors should be considered when choosing an implant system to repair a fracture?

- Patient factors (e.g., age, health) and characteristic of the fracture (transverse, spiral, etc.)
- Owner compliance and patient's environment
- Available orthopedic equipment and expertise of surgeon
- Expense of treatment

13. What is the fracture-assessment score?

A scale of 1 through 10 representing mechanical (size of dog, character of fracture, number of affected limbs), biologic (patient and tissue healths), and clinical (postoperative care) factors

that affect treatment outcome. Low numbers (<4) reflect guarded prognosis and imply selection of technically demanding techniques and implants. High numbers (>8) suggest a good prognosis for easily treatable and recoverable injuries and involve less complex procedures.

14. List common implant systems used to repair long-bone fractures.

- Intramedullary (IM) pins
- Rush pins
- Cerclage/hemicerclage and Kirschner wires
- Linear external fixators
- Circular external fixators
- Hybrid external fixators
- Interlocking nails (IN)
- Plates and screws

15. What are the capabilities of primary fixation devices to neutralize disruptive fracture forces?

FIXATION DEVICE	DISRUPTIVE FORCE				
	TENSION	COMPRESSION	SHEAR	BENDING	TORSION
Cast/splint	–	–	–	+	+
Single IM pin	–	–	±	+	–
Multiple IM pins	–	–	±	+	±
Bone plate	+	+	+	+	+
Plate–rod	+	+	+	+	+
IN	+	+	+	+	+
Linear external fixator	+	+	+	+	+
Circular external fixator	+	+*	+	+	+
Hybrid external factors	+	+*	+	+	+

+ = effective; – = ineffective; ± = potentially effective.
*Narrow, tensioned wires permit controlled axial micromotion.

16. What are the functions of auxiliary implants?

Cerclage/hemicerclage, Kirschner wires (K-wires), and (lag) screws provide fragmentary alignment. They are susceptible to disruptive forces and require protection (from failure) by use of primary implants.

17. Which three implant systems provide excellent biomechanical stability, biologic preservation, and complementary support?

1. IN and screws
2. IM pin and plate construct
3. IM pin and external fixation (connected)

18. How do bone fractures heal?

- Indirect union occurs with unstable (pins, wires) implants and is composed of fracture gaps filled with (in sequence) a hematoma, granulation tissue, fibrocartilage, cancellous bone, and cortical bone. A periosteal callus is visible radiographically.

- Direct bone union occurs with a stable implant (plate) producing cortical contact or small (200 μ) gaps. Bone formation develops directly through haversian remodeling without fibrocartilage formation. Radiographs reveal little callus and loss of fracture lines.

19. How do fractures heal after stabilization with an external fixator?

Combination of endosteal uniting and periosteal callus formation based on the character of the fracture and degree of stabilization (type of fixator).

20. What is dynamization and staged disassembly?

Dynamization is the concept of allowing free axial loading creating “axial micromotion” of a fracture while controlling bending, shear, and rotational forces. Circular external fixators may allow axial micromotion at a fracture to stimulate early callus formation.

Staged disassembly is the technique of manipulating and destabilizing an implant system used to repair a fracture. This allows controlled axial load sharing by the fracture, while preventing excessive bending and rotational disruptive forces. Staged disassembly is believed to stimulate early callus formation. Linear external fixators are easily disassembled during the PO period.

21. Is there a specific time when staged disassembly should be performed?

Yes. To be effective, staged disassembly of a fixator should be performed 6-8 weeks postoperatively, often before radiographic evidence of callus formation is present.

22. What implant systems can be dynamized?

Virtually any system by removal of screws or pins. Because of their external location, linear, circular, and hybrid fixators lend themselves best to this process.

23. How are open fractures classified?

- Grade I—bone fragments penetrate the muscle and skin from within, minimal soft tissue damage.
- Grade II—external trauma causes a penetrating wound of the soft tissues with exposure of the bone, moderate soft tissue damage.
- Grade III—external trauma causes a penetrating wound of the soft tissue and exposure of bone, severe soft tissue and bone damage.

24. How likely are grade I, II, and III open fractures to develop postoperative osteomyelitis?

- Grade I and II open fractures, if properly managed, are no more likely to develop osteomyelitis than a closed fracture.
- Grade III open fractures, because of the extensive soft tissue damage, vascular impairment, and contamination, are likely to develop osteomyelitis.

25. Can open reduction and internal fixation be performed if bacterial contamination of a fracture is present?

Yes. Bone heals in the face of infection if adequate stability is provided (and proper medical therapy initiated).

26. What is biologic osteosynthesis?

Also referred to as biologic fracture fixation or bridging osteosynthesis; it involves a limited surgical approach to a comminuted fracture with minimal manipulation of the fracture fragments. This concept is based on the preservation of the surrounding soft tissue envelope (favoring the local biology) and distribution of interfragmentary motion to a level that favors bone healing. Spatial realignment of the limb (joint surfaces) is achieved and the fracture buttressed with an appropriate implant, such as a pin-plate combination, IN, or external fixator. Anatomic reconstruction is sacrificed; however, healing times are reduced and complications are minimized.

27. Does an end-threaded trocar pin have any advantages over a smooth trocar pin?

No. The end-threaded trocar pin was initially developed to have improved holding power in cancellous bone. Because the thread is cut into the pin shank (negative-profile), however, no improvement in holding power is offered by the pin. Where the threads are cut into the pin shank, a significant loss of strength occurs and predisposes the pin to cycle and break at that point.

28. When using an IM pin to repair a fracture, what diameter of pin should be selected?

The ability of an IM pin to resist bending is directly proportional to its radius raised to the fourth power. Filling the medullary cavity at the fracture site maximizes the resistance to bending and horizontal shear forces; however, it can result in damage to the medullary blood supply. It is generally recommended to choose an IM pin diameter that fills approximately 60-70% of the medullary cavity.

29. What is a Rush pin and how is it used?

A form of IM pin that is designed to be driven into bone with special instruments. A true Rush pin has a beveled or sled point. The pin enters the bone distal to the fracture, crosses the fracture, deflects and glides off the opposite inner cortex traveling up the medullary cavity, and becomes seated in the proximal end of the bone. This provides three-point fixation under spring-loaded tension. Rush pins are generally used for metaphyseal fractures of long bones. The pins were developed by physicians (Rush family) in the 1930s in Mississippi.

30. What is stack pinning?

An IM pinning technique in which multiple small-diameter pins are placed down the medullary cavity rather than a single larger pin.

31. Biomechanically, does stack pinning have any benefit over using a single IM pin?

Probably not. Stack pinning improves rotational stability (contact between pins and endosteal cortex). Clinical studies have shown a greater than 50% complication rate and generally unsatisfactory results with the use of stack pinning.

32. What is a Trilam nail?

It is a stainless steel intramedullary fixation device. A Trilam nail has three lamellae running along its length—in cross section it is an equilateral triangle. The points of the triangle (the lamella) cut into the inner cortical bone, preventing rotational instability.

33. What are the fundamental principles used for proper cerclage wire applications?

- Length of the fracture is two times the diameter of the bone.
- Wires should be used only if the full cylinder of bone can be reconstructed.
- No more than two fragments and two fracture lines should be present.
- 18- or 20-gauge wires should be used.
- Wires should be tight and avoid soft-tissue entrapment.
- Wires should be perpendicular to the long axis of the bone.
- Wires should be 0.5 cm from fracture ends and spaced 1 cm apart.
- At least two to three wires should be used.

34. List the basic types of knots used to tighten a cerclage wire.

- Looped knot
- Twist knot
- Granny knot

35. Is one form of knot better than another?

Yes. Generally, loop and twist knots work well in clinical cases, and granny knots do not.

36. What are the advantages of each type of knot used to tighten a cerclage wire?

- Looped knot: 40-60% more static tension than twist knot, more bone compression, less soft tissue irritation
- Twist knot: Resists knot slippage and distraction better than looped, requires greater tensile force to break

37. What is the tension band principle?

An engineering principle in which tensile or distractive forces are converted into compressive forces at the fracture site. It is most often accomplished by the use of 2 K-wires or pins and a figure-eight wire, placed across an osteotomy or fracture in which the pull of muscles, tendons, or ligaments results in distraction of bone fragments.

38. Name three functions of a bone plate.

(1) Compression, (2) neutralization, or (3) buttress of the fracture.

39. Do different types of plates serve as compression plates, neutralization plates, or buttress plates?

No. Any dynamic compression plate can be used as a compression, neutralization, or buttress plate. The difference is how the plate and screws are applied and the type of fracture.

40. What type of fracture should be stabilized by a compression, neutralization, or buttress plate?

- Compression plate—a transverse or short oblique fracture
- Neutralization plate—comminuted fracture anatomically reconstructed
- Buttress plate—bone loss present or anatomic reconstruction cannot be obtained

41. What are the ways in which the bending stiffness and strength of a plated fractured bone can be maximized?

- Spanning the length of bone with the plate
- Using wide and thick plates
- Using the largest screws possible
- Filling all holes of the plate with a screw
- Using a plate-rod construct

42. The tension band principle also applies to bone plating. Plates placed on the tension band surface of long bones are intended to convert tensile forces into compressive forces. What is the tension band surface of the femur, tibia, humerus, and radius?

- Femur: craniolateral surface
- Tibia: craniolateral surface
- Humerus: craniomedial surface
- Radius: cranial surface

43. What is the minimum number of screws placed on each side of a fracture when using a bone plate?

Enough screws should be used so that six cortices on each side of the fracture are engaged by screws. Three screws could be used if each screw engages two cortices.

44. What is an LC-DCP implant, and what are its potential benefits over a DCP plate?

LC-DCP = Limited contact dynamic compression plate. The bottom of the plate is contoured (undercut between screw holes) to reduce contact between the plate and bone.

Benefits of the LC-DCP:

- Decreases bone contract of plate to improve cortical perfusion

- Results in less bone porosis under the plate
- Screw holes are less of a stress compared to DCP
- Compression of fracture can be done at several levels and in different directions
- Undercutting of plate allows greater screw angulation (up to 40° as compared to 12.5° with a DCP)

45. What are the advantages of titanium over 316 L stainless steel plates?

- Lower modulus of elasticity making the plate more flexible
- Less fatigue failure over physiologic ranges of cycling
- More biocompatible
- Less corrosion
- Lighter

46. What is a plate–rod construct?

The combination of a bone plate and an IM pin that occupies approximately 35-40% of the marrow cavity. Generally, plate–rod constructs are used when a plate must buttress a section of bone because anatomic reconstruction was not or could not be performed.

47. What biomechanical advantages does a plate–rod construct have over a buttress plate?

1. Combining an IM pin with a bone plate reduces the bending strain in the plate by half.
2. The IM pin increases the fatigue life of the plate tenfold.

48. What is an IN?

A large-diameter pin with holes to accept screws. The nail is placed into the medullary cavity of a fracture bone and locked to the bone by inserting screws through the holes in the IN and corresponding holes drilled into the cis-cortices and trans-cortices of the bone.

49. What biomechanical advantages does an IN have over an IM pin or plate?

1. An IN is placed along the neutral axis of the bone similar to an IM pin instead of eccentrically located like a bone plate.
2. An IN provides superior bending stiffness, resistance to torsional forces, axial stability, and lower implant failure rates than IM pins or bone plates.

50. The holes in an IN are mechanically the weakest part of the nail. What rule of thumb should be followed when placing a nail to prevent the IN from breaking at a screw hole?

A screw hole in the nail should be 2 cm or more away from the fracture to minimize the stress riser effect, nail fatigue, and breakage.

51. When applying an interlocking nail to stabilize a fracture, which screw should be inserted first?

The distal one. Inserting the distal screw first “locks” the distal end of the implant into the bone and clinically reduces the chance of missing the other holes in the nail while drilling and inserting screws.

52. List the factors that affect stiffness and strength of an external fixator.

- Frame geometry
- Number and size of pins
- Pin design (threaded versus nonthreaded, negative versus positive profile pins)
- Spatial orientation of fixation pins
- Number of pins inserted into each bone fragment
- Distance between bone and clamps (working length of pin)

- Distance between clamps
- Orientation of clamps
- Size, number, and length of interconnecting rods
- Material property of interconnecting rod (metal versus acrylic or epoxy)
- Method of pin insertion (hand chuck versus slow and fast power insertion)

53. List the four basic frame configurations of linear external fixators.

I-A = unilateral—uniplanar

I-B = unilateral—biplanar

II = bilateral—uniplanar

III = trilateral—biplanar

54. What does the term KE fixator refer to?

Kirschner-Ehmer external fixation splint, developed in Seattle in the 1940s by Ehmer, a Washington State veterinarian, and the Kirschner manufacturing company.

55. What is a half and full pin?

Half pin—penetrates one skin surface and both cortices

Full pin—penetrates two skin surfaces and both cortices

56. What diameter of acrylic tubing equals the strength of a medium external fixator stainless steel interconnecting rod?

2 cm (approximately 3/4 inch).

57. What damaging physical phenomenon occurs when using acrylic to form an interconnecting external fixation rod?

As acrylic polymerizes, it creates an exothermic reaction, which can generate high temperatures at the pin-bone interface, creating thermal necrosis of bone. This can result in premature pin loosening. Bathing the acrylic bar or fixation pins in saline-cooled sponges minimizes heat conduction from the acrylic to the fixation pin and bone.

58. What are the two most common complications associated with linear external fixation?

- Pin loosening
- Pin tract drainage/sepsis

59. What type of pin offers the best resistance to pull-out when applying an external fixator?

A positive-profile, end-threaded pin. This is a pin in which the threads have been rolled onto the pin shank.

60. Is external fixation pin insertion speed important?

Yes. If a smooth or threaded pin is inserted at a high RPM, heat generation at the bone-pin interface occurs, causes thermal necrosis of the bone, and leads to premature pin loosening and pin tract drainage.

61. If using power equipment, what speed of pin insertion should be used?

Less than 150-200 RPMs.

62. What is predrilling, and what benefit does it have?

A technique used for external fixation pin insertion to reduce microfracturing of bone and minimize thermal necrosis during pin insertion. A drill bit (smaller in diameter than the threaded ESF pin) is used to predrill a hole through the bone before fixation pin insertion. After the hole has been predrilled, the external fixation pin is inserted by hand or slow-speed power.

63. When choosing a transfixation pin, what rule in pin diameter selection should be followed?

The diameter of the transfixation pin should not be greater than 20-30% of the bone diameter. Use of a larger diameter pin may lead to a stress riser effect and fracture of the bone at the pin insertion site.

64. List other basic rules of linear external fixation pin insertion.

- Pin spacing relative to the ends of the bone and fracture site should be far-near-near-far (pins inserted near joint surfaces and near fracture).
- Pins should be 1-2 cm from fracture line/fissure.
- Cancellous profile pins are only to be used in proximal humerus, proximal tibia, and distal femur.
- Pins should be inserted perpendicular to bone axis, and the trocar point exits the far cortex for a distance of 2-3 mm.

65. What is a circular external fixator?

An apparatus that consists of full cylindrical rings, partial rings, and arches connected to each other using all-thread, linear motors or hinges. It has commonly been referred to as the Ilizarov apparatus. The rings are connected to the bone by the use of narrow wires, which are placed under tension.

66. Who was Ilizarov?

A preeminent Russian orthopedist (1921-1992) who developed the external fixator (in Siberia) to treat complex and infected fractures as well as shortened, deformed limbs. After his successful treatment in 1967 of Olympic high jumper Valerie Brumel's chronically infected nonunion fractures of both legs, Ilizarov's reputation soared into national medical prominence.

67. What is a hybrid fixator?

It is a combination of a circular and a linear fixator. Often a ring or arch is attached to a hybrid post. The ring is secured to the bone with narrow wires and the posts are secured using half or full pins.

68. Do circular external fixators have any benefit in the treatment of fractures?

Yes. In highly comminuted fractures, circular fixators enhance the rate of healing. Because the fixator is usually placed on the bone in a closed fashion, it maximizes the principle of biologic osteosynthesis.

69. What unique and advantageous biomechanical characteristics do circular external fixators possess?

Circular external fixators are attached to the fractured bone with narrow-tensioned wires. These wires allow controlled (<1mm) axial micromotion at the fracture site during weight-bearing, which stimulates early bone healing by distraction osteogenesis.

70. What is an olive wire?

A narrow-diameter pin (similar to a K-wire) with a bead on its shank. It is used with circular external fixators as a transfixation wire holding the device to the bone. Use of olive wires imparts resistance to bone translation. It can also be used to move bone segments or fragments to improve bone alignment.

71. List the parameters of a circular external fixator that can be altered to change the degree of rigidity (or elasticity) in a fracture.

- Ring diameter and wire length
- Number of rings above and below the fracture
- Spatial orientation of rings in relationship to the fracture
- Diameter of transfixation wires

- Wire tension
- Position of the bone within the rings
- Number of wires used
- Angle of wire intersection

72. What are major complications of fracture repair?

- Nonunion
- Malunion
- Delayed union
- Acute or chronic osteomyelitis
- Fracture disease

73. What is fracture disease?

A set of soft-tissue complications secondary to a fracture or the results of a fracture repair:

1. Adhesions (periosteos) preventing the normal gliding motion of muscles and tendons
2. Excessive periarticular capsular fibrosis resulting in reduced joint range of motion
3. Disuse atrophy of articular cartilage leading to secondary degenerative joint disease

74. What is stress protection or stress shielding?

A sequela to the use of an excessively rigid implant, such as a bone plate. The rigid implant prevents the bone from responding to normal physiologic stresses as a result of a mismatch of stiffness between the implant and bone, leading to thinning of the surrounding cortical bone. It is particularly common in toy breeds, in which forelimb bone plate repair has been performed. It can result in near-complete bone resorption under a plate and a secondary pathologic fracture. Any implant system can result in stress protection.

75. How can stress protection be avoided?

- Use of limited contact plates
- Reducing construct stiffness by removing bone screws or fixator pins during healing (6 weeks postsurgery)

76. What is the triple A score for postoperative evaluations of fracture repair?

- Activity (osteogenesis, bone healing)
- Alignment (apposition of fragments)
- Appliance (apparatus or implant stability)

BIBLIOGRAPHY

1. Farese JP, Lewis DD, Cross AR, Collins KE, Anderson GM, Halling KB: Use of IMEX SK-circular external fixator hybrid constructs for fracture stabilization in dogs and cats. *J Am Anim Hosp Assoc* 38:279-288, 2002.
2. Hach V: Initial experience with a newly developed medullary stabilization nail (Trilam nail). *Vet Comp Orthop Traumatol* 13:109-114, 2000.
3. Hulse DA, Johnson AL: Fundamentals of orthopedic surgery and fracture management. In Fossum TW, editor: *Small animal surgery*, ed 2, St Louis, 2002, Mosby, pp 821-900.
4. Lewis DD, Bronson DG, Sanchukov ML: Biomechanics of circular external skeletal fixation. *Vet Surg* 27:454-464, 1998.
5. Marcellin-Little D: External skeletal fixation. In Slatter, editor: *Textbook of small animal surgery*, ed 3, Philadelphia, 2003, W.B. Saunders, pp 1818-1834.
6. Palmer R: Biological osteosynthesis. *Vet Clin North Am Sm Anim Pract* 29:1171-1186, 1999.
7. Roe S: Internal fracture fixation. In Slatter D, editor: *Textbook of small animal surgery*, ed 3, Philadelphia, 2003, W.B. Saunders, pp 1798-1816, 2002.
8. Piermattei DL, Flo GL: Fractures: classification, diagnosis, and treatment. In Piermattei DL, Flo GL, editors: *Handbook of small animal orthopedics and fracture treatment*, ed 3, Philadelphia, 1997, W.B. Saunders, pp 24-146.
9. Radasch RM: Biomechanics of bone and fractures. *Vet Clin North Am Sm Animal Pract* 29:1045-1082, 1999.

63. MANDIBULAR AND MAXILLARY FRACTURES

Kristi M. Sandman, D.V.M., M.S., Dip. A.C.V.S.

1. What are the common causes for jaw fractures in the dog and cat?

Trauma

- Vehicular trauma
- Fights with other animals
- Kicks
- Gunshot wounds
- High-rise syndrome in cats

Pathologic

- Periodontal disease
- Oral neoplasia
- Metabolic derangements

2. Where do fractures of the mandible commonly occur?

In dogs:

- Premolar
- Molar
- Symphyseal

In cats:

- Symphyseal

3. What are important preanesthetic considerations for an animal with a jaw fracture?

- Patent airway
- Hemorrhage from facial and oral injuries
- Cardiac dysrhythmias
- Brain trauma
- Pneumothorax and hemothorax
- Pulmonary contusions
- Diaphragmatic hernia

4. What is the primary goal of jaw fracture repair?

Restoration of proper dental occlusion.

5. Why would it be advantageous to perform a pharyngostomy to administer anesthesia for repair of jaw fractures?

In mandibular and maxillary fracture repairs, frequent closure of the mouth (without tube interference) during surgery is necessary to assess proper dental occlusion. Temporary tracheostomy is also an option.

6. Name some other important principles of jaw fracture repair.

- Stable anatomic or functional fixation of fracture fragments
- Avoidance of soft tissue entrapment and dental trauma
- Assessment of tissue viability

- Avoidance of excessive soft tissue elevation from bone surfaces
- Coverage of exposed bone with soft tissues
- Rapid restoration of oral functions

7. What are common complications of mandibular fracture repair?

Dog

- Dental malocclusion
- Osteomyelitis
- Nonunion and malunion
- Appliance failure

Cat

- Dental malocclusion
- Soft-tissue infection
- Temporomandibular degenerative joint disease
- Nonunion

8. List treatment options for jaw fractures.

- Tape muzzles
- Circumferential wiring
- Interarcade wiring
- Dental composite
- Interosseous wiring
- Partial mandibulectomy
- Interdental wiring
- Acrylic splints
- External skeletal fixation
- Intramedullary pinning
- Bone plating

9. What is the fracture assessment score?

Use of information from the patient's mechanical, biological, and clinical parameters to assist implant selection for fracture repair. A low number represents factors that do not favor rapid bone healing and return to function.

10. How does one select among treatment options?

Fracture – Assessment Score	
SCORE	FIXATION
0–3	Closed reduction and external fixator application Plate and screw fixation
4–7	Tape muzzle for vertical ramus Interfragmentary wire Bone plate and screws External skeletal fixation
8–10	Tape muzzle Interdental wiring Interfragmentary wiring Cerclage wires (symphyseal fractures)

11. What principles should be followed when using external skeletal fixators on mandibular/maxillary fractures?

- Use largest diameter pin feasible for bone size
- Use threaded pins versus smooth pins
- Engage both cortices
- Place a minimum of two pins in each fracture segment
- Evenly space pins in each fragment
- Avoid tooth roots
- Use acrylic bars for ease of application and alignment

12. Where is the tension side of the mandible?

The alveolar margin.

13. Which neurovascular structures may be damaged with jaw fractures?

The maxillary branch of the trigeminal nerve innervates the cutaneous muscles of the head and nasal and oral cavity and muscles of mastication. It passes rostrally through the alar canal and can be damaged with maxillary fractures. The mandibular alveolar nerve passes through the mandibular canal and is sensory to the teeth of the mandible. The mandibular alveolar artery supplies the cortical and alveolar bone and teeth of the mandible; it passes along with the mandibular alveolar nerve in the canal. Although these structures can be damaged in mandibular fractures, clinical signs may not be evident.

14. Which fractures may be amenable to tape muzzles?

- Minimally displaced or nondisplaced fractures
- Highly comminuted fractures with the opposite hemimandible intact
- Vertical ramus fractures
- Adjunctive treatment to internal reduction

15. What are tape muzzles?

Nonelastic tape (0.5-2 inches) encircling the muzzle and skull. Tape muzzles are inexpensive, practical, noninvasive, and generally well tolerated by dogs.

16. What is the best treatment method for articular fractures of the temporomandibular joint?

Removal of the mandibular condylar head to create a pseudarthrosis (similar to femoral head ostectomy in the hip joint).

17. Do all maxillary fractures require surgical treatment?

No. If there is not severe displacement, healing quickly occurs. Maxillary fractures that should be surgically treated include lesions causing malocclusion, large areas of oronasal communication, facial deformity, and obstruction to airflow through the nasal cavity.

18. How does the direction of obliquity in longitudinal fractures of the mandible affect the stability of the fracture?

The combined effects of the masseter, pterygoid, and temporalis muscles tend to displace caudad fragments dorsally. This force is resisted by the rostral fragment if the fracture line is dorso-caudal to rostroventral.

19. Which of the following interdental fixations is strongest: metal, metal with acrylic reinforcement, or acrylic alone?

Metal with acrylic reinforcement.

CONTROVERSY**20. How should teeth in the fracture line be handled?**

A stable tooth in the fracture line should remain in place and be extracted only if there are clinical complications. Teeth help with anatomic alignment and stability of the fracture repair.

Increased infection may occur when damaged or loose teeth are retained in the fracture line, and early antibiotic therapy is recommended by some clinicians. Diseased teeth should be removed from the fracture site to facilitate healing in animals with pathologic fractures secondary to periodontal disease.

The answer may also depend on the clinician: orthopedic surgeons tend to treat the bone fractures primarily and address dental problems later, whereas veterinary dentists focus on dental lesions in the initial assessment.

BIBLIOGRAPHY

1. Bennett JW, Kapatkin AS, Manfra Marretta S: Composite for the fixation of mandibular fractures and luxations in 11 cats and 6 dogs. *Vet Surg* 23:190-194, 1994.
2. Davidson JR, Bauer MS: Fractures of the mandible and maxilla. *Vet Clin North Am* 22:109-119, 1992.
3. Kern DA, Smith MM, Grant JW, et al: Evaluation of bending strength of five interdental fixation apparatuses applied to canine mandibular. *Am J Vet Res* 54:1177-1182, 1993.
4. Sandman KM, Smith CW, Marretta SM: Comparison of pull-out resistance of Kirschner wires and Imex miniature interface fixation half pins in polyurethane foam. *Vet Comp Orthop Traumatol* 15:18-22, 2002.

64. FRACTURES OF THE SCAPULA

Joseph Harari, M.S., D.V.M., Dip. A.C.V.S.

1. How common are fractures of the scapula?

They have been reported to range from 0.5% to 2.4% of all fractures identified at veterinary teaching hospitals.

2. What is the anamnesis for the injury?

Vehicular trauma in most cases, affecting young (<4 years of age), intact male dogs with most of the lesions involving the left scapula.

3. What other injuries can occur concurrently?

- Thoracic trauma (pulmonary contusions, pneumothorax)
- Other forelimb or hindlimb orthopedic injuries
- Soft-tissue wounds
- Nerve (brachial plexus, spinal cord) damage

4. Are scapular fractures easily diagnosed?

No. Many lesions are overlooked because of:

- Difficulty in palpation of a bone surrounded by extensive muscular elements.
- Missing a lameness in a patient who is completely nonambulatory or ambulatory with a mild injury.
- Misinterpretation of radiographs because of malpositioning or superimposition of other structures.

5. Which radiographic projections are useful in diagnosis?

- Lateral view with the affected limb cranially extended
- Caudocranial view (patient is in dorsal recumbency and limb is pulled cranially)
- Distoproximal view (patient is in dorsal recumbency and leg is pulled caudally)

Patient is heavily sedated or anesthetized for all views.

6. Which (indirect) radiographic projection has been used frequently to diagnose a scapular fracture retroactively?

Lateral and ventrodorsal projections of the thorax.

7. How are scapular fractures classified?*Traditional scheme based on location*

- Body
- Spine and acromion
- Neck including glenoid region

Biomechanical scheme

- Stable extraarticular
- Unstable extraarticular
- Intraarticular

8. How are scapular fractures treated?

1. Stable extraarticular lesions can be treated with cage rest or bandage (e.g., Velpeau, spica) support.
2. Unstable extraarticular and intraarticular lesions are usually treated with internal implants, such as wires, pins, bone plate (stainless steel or plastic), and screws.

9. What types of stainless steel plates are useful for repair of scapular fractures?

Small fragment or miniplates with angled (L) or T configurations.

10. Which orthopedic principle needs to be followed for repair of supraglenoid tubercle or acromion fractures and avulsions?

Tension band principle with figure-8 wire and pins or bone screw, with or without pin, to counteract the distractive forces of the biceps brachii tendon of origin or acromial head of deltoid muscle.

11. What type of bone plate is useful for stabilizing horizontal fractures of the scapular body?

Semitubular plates inverted and placed cranially or caudally along the base of the scapular spine.

12. How are articular (glenoid) fractures classified?

As Y or T fractures based on the configuration of the lesion.

13. Which surgical approach is useful for glenoid or articular fractures?

Craniolateral approach with osteotomy of the acromion and tenotomy of the infraspinatus muscle.

14. What is the metacromion?

A caudally projecting protuberance on the feline scapular spine, located 1-2 cm proximal to the acromion and overhanging the infraspinatus muscle.

15. What important structures need to be identified and preserved during repair of glenoid fractures?

Suprascapular artery, vein, and nerve.

16. What is the prognosis after treatment of scapular fractures?

Although based on the degree of injury, bone healing is favored by periosteal muscular coverage and vasculature and cancellous bone in the body of the scapula. Complex articular fractures may warrant a guarded prognosis because of the severity of bone trauma and subsequent implant failures. Scapulohumeral arthrodesis may be an alternative, although lameness persists. Amputation has also been performed after failed surgeries or in animals with severe irreparable injuries.

BIBLIOGRAPHY

1. Cook JL, Cook CR: Scapular fractures in dogs: Epidemiology, classification, and concurrent injuries. *J Am Anim Hosp Assoc* 33:528-532, 1997.
2. Harari J, Dunning D: Fractures of the scapula in dogs. *Vet Comp Orthop Traumatol* 6:105-108, 1993.
3. Johnston SA: Articular fractures of the scapula in the dog. *J Am Anim Hosp Assoc* 29:157-164, 1993.
4. Jerram RM, Herron MR: Scapular fractures in dogs. *Comp Contin Educ Pract Vet* 20:1254-1259, 1998.
5. Roush JK, Lord PF: Clinical application of a distoproximal (axial) radiographic view of the scapula. *J Am Anim Hosp Assoc* 26:129-132, 1990.

65. FRACTURES OF THE HUMERUS

Spencer A. Johnston, V.M.D., Dip. A.C.V.S.

1. Do fractures of the humerus occur less commonly than fractures of the femur?

Yes. Because many fractures occur as a result of dogs and cats being struck by automobiles, the proximity of the front legs to vital structures (skull and thorax) results in a high incidence of fatalities when forelimbs are injured.

2. What is the most likely diagnosis for lameness and a swollen elbow in a puppy after a fall?

A Salter-Harris IV fracture of the lateral aspect of the humeral condyle.

3. Why does this fracture occur?

Because of the shape of the distal humerus and relationship of the radial head to the humeral condyle. The lateral aspect of the humeral condyle is offset from the axis of the humerus. This is also the portion of the humeral condyle that articulates with the radial head. When excessive force is transmitted up the radius (as the puppy lands), the force is transferred to the humeral condyle. The shearing force is sufficient to cause a fracture through the middle of the condyle and the lateral epicondylar crest.

4. Does the humerus contain medial and lateral condyles?

No. According to Miller's *Anatomy of the Dog*, the humerus has only one condyle, with medial and lateral epicondyles.

5. What is the best way to repair these fractures?

With a lag screw placed from the lateral aspect of the humeral condyle to the medial aspect of the humeral condyle and an antirotational pin placed from the lateral epicondyle into the shaft of the humerus. Although repair of these fractures with interfragmentary pins instead of a lag screw has been described, it is not the optimal method of fixation.

6. If the fracture is not severely displaced, can a soft padded bandage or splint be used to provide stabilization (then refer it in 3-6 weeks if it does not heal)?

Only if you want to doom the patient to a lifetime of discomfort resulting from a severely dysfunctional joint. Although this fracture involves the articular surface, the prognosis is good if repair is done soon after the injury. If the fracture is left untreated, there is irreversible damage to the articular surface, loss of identifying interdigitation of the fracture fragments, and periarticular fibrosis. Attempts to reestablish articular congruity and provide a functional joint this long after injury are usually frustrating. Arthrodesis or amputation may be the only options.

7. How soon should these fractures be repaired?

Within 3-5 days of the injury, sooner if possible.

8. Do these fractures occur only in young dogs?

No, they can occur in older patients, usually cocker or Brittany spaniels. This may be due to incomplete ossification of an intracondylar growth plate or reduced vascular density of the condyle in this breed, predisposing the dog to fracture secondary to minimal trauma.

9. How does a T or Y fracture differ from a fracture of the lateral aspect of the humeral condyle?

T or Y fractures involve fracture of the medial and lateral epicondylar crests as well as the articular surface. There is communication with the supratrochlear foramen from both the medial and lateral sides.

10. Are these fractures difficult to repair?

Yes. Repair can be achieved by a variety of methods but basically requires reconstruction of the condyle with a lag screw, then attachment to the humeral shaft by pins or plates. If comminution is present, it is difficult to obtain satisfactory alignment and reduction. Posttraumatic osteoarthritis may affect limb function despite near anatomic reduction in some cases.

11. Why is that so difficult?

Because of the exposure, difficulty in obtaining reduction, and amount of bone available for implant placement. Attachment of the flexors (medially) and extensors (laterally) distract fractured portions of the condyle, and visualization may be impaired by blood clots and torn and swollen tissues. Because of the proximity to the articular surface and shape of the humerus, plating techniques are limited by the ability to contour the plate and place screws with sufficient purchase to secure the plate. Pins are easier to place but have limitations with respect to rotational stability. One should not try to repair these fractures, unless one has a real love, talent, and patience for orthopedic surgery.

12. What type of approach is used to repair these fractures?

An approach to the lateral aspect of the humeral condyle and epicondyle is usually sufficient to allow repair of uncomplicated fractures of the lateral aspect of the humeral condyle. If greater exposure is necessary, osteotomy of the olecranon process allows access to the caudad compartment of the elbow and visualization and manipulation of the medial aspect of the humerus. This is frequently necessary when repairing T or Y fractures. Tenotomy of the triceps tendon can also be performed for exposure of T or Y fractures.

13. Do all fractures of the distal humerus involve the articular surface?

No. Supracondylar fractures, which involve the distal portion of the humerus but do not involve the articular surface, can also occur. Supracondylar fractures occur more commonly than condylar fractures in cats, but not in dogs.

14. List examples of biologic fixations of comminuted humeral fractures.

- Intramedullary pin and plate combination
- Interlocking nail (with screws)
- Intramedullary and external fixation (connected externally)

15. List the advantages of biologic fixations.

- Biomechanical stability
- Decreased soft-tissue dissection (infection, avascularity)
- Technical ease and reduced operative time
- Complementary implants

16. Discuss some factors that must be considered when selecting a method of repair for humeral shaft fractures.

The location of the fracture, the configuration and degree of comminution of the fracture, the size of the bone, and the forces that will be acting on the fracture repair (bending, rotation, shear, compression) must all be considered when choosing a method of fixation.

1. The humerus is a highly contoured bone that does not lend itself readily to fixation. It is difficult to fill the medullary cavity with pins because the medullary cavity is relatively broad proximally and has a relatively narrow isthmus in the distal third.
2. The contour of the bone sometimes makes plate application problematic because of the need to contour the plate in three planes to adapt to the surface of the bone (at least when the plate is applied to the lateral side).
3. The contour of the bone can also make cerclage wire application problematic because the tapering nature of the proximal and distal portions of the humerus predisposes the wire to slipping as it is tightened.
4. The narrowing of the distal humerus and division into lateral and medial epicondyles sometimes make interlocking nail application difficult because the width of the medial epicondyle can limit the size of nail used.
5. It is difficult to avoid overlying muscle with external fixator pins, and care must be taken to avoid the radial nerve when transfixation pins are applied to the distal third of the bone.
6. The muscle mass of the humerus also requires that the clamps be placed relatively far from the axis of the humerus, making the external fixator relatively weak.
7. In addition to the above-listed factors, the approach to the humerus is more difficult than the approach to the other long bones because of the overlying musculature and proximity of nerves.

17. Discuss specific problems with the surgical approaches to the humerus.

The lateral approach to the shaft of the humerus requires ligation or avoidance of the cephalic and axillobrachial veins; elevation of the deltoideus, superficial or deep pectoral muscles, and lateral head of the triceps; and retraction of the brachialis muscle and radial nerve.

The medial approach provides access to the midportion and distal portion of the humerus, which have straight and flat surfaces and lend themselves to plate application. The brachial artery and vein, along with the median, musculocutaneous, and ulnar nerves, must be avoided. Identification of these structures in traumatized tissue is not always easy. This approach does not provide good access to the proximal third of the bone.

18. Are there differences in humeral fracture repair in dogs and cats?**Cats**

Cats have supracondylar fractures more frequently than condylar fractures. Cats also have a straighter humerus than dogs, and this makes fixation with an intramedullary pin easier than in dogs. The distal humerus of the cat is slightly different from that of the dog. The median nerve and brachial artery pass through the supracondylar foramen. Also, the ulnar nerve lies under the medial head (short portion) of the triceps muscles.

Dogs

Condylar fractures are more common than supracondylar fractures. Fixation with an intramedullary pin is more difficult in dogs.

19. What nerve is of greatest concern with fractures of the humerus?

The radial nerve is most commonly injured with fractures of the distal portion of the humerus, where the nerve courses cranially and laterally along with the brachialis muscle. Long oblique fractures in this area or comminuted fractures with long sharp fragments of bone are most commonly associated with radial nerve injury. The radial nerve is important because the ability to extend the elbow is necessary for front limb ambulation. Although damage to the ulnar, median, and musculocutaneous nerves can occur, loss of these nerves does not cause severe limb dysfunction.

20. How is radial nerve injury identified?

Lack of pain sensation in the dermatome (dorsal surface of the paw) associated with the radial nerve. Sometimes the nerve is found to be transected at the time of surgery.

21. Why is the appearance of a dog with a humeral fracture sometimes misleading?

Dogs have a dropped elbow and do not extend the carpus (either drag the paw or are willing to place pressure on the dorsum of the paw). Nerve sensation should be evaluated.

22. If the radial nerve is transected, should the leg be amputated?

Not necessarily. It is important to determine at what level the injury has occurred. If the nerve is transected distal to the branches of the triceps, the dog will still have the ability to extend and fix the elbow. In this case, injury to the distal portion of the nerve results in lack of extensor functions, and the major defect is an inability to extend the carpus. Many dogs develop an ability to swing the limb forward, extending the carpus and placing the palmar surface of the foot appropriately. If the radial nerve is transected proximal to the branches innervating the triceps, amputation should be considered.

23. Do fractures of the proximal humerus occur commonly?

No. Salter-Harris fractures (usually type I or II) do occur through the proximal physis.

24. What about fractures of the proximal humerus in mature dogs?

Although these can occur secondary to trauma, the possibility of pathologic fracture associated with osteosarcoma or other tumor should always be considered. This is particularly true if the signalment (large-breed dog, middle-aged or older) is associated with a history of no or minimal trauma.

25. Can external coaptation be used for fractures of the humerus?

No. The proximal location of the humerus does not lend itself to external coaptation, with the exception of a spica (over the body) splint. A spica splint is not good for long-term management, but it is useful for short-term immobilization to provide comfort to the patient while awaiting definitive repair.

26. Should spica bandages be used postoperatively to reduce weight-bearing?

No. It is best to avoid the combination of internal fixation and external coaptation because this can lead to decreased range of motion of the elbow or shoulder. If a fracture repair is somewhat tenuous, weight-bearing can be avoided by placing the patient in a carpal sling (carpal flexion bandage), which allows motion of the elbow and shoulder, yet prevents the stress of weight-bearing on the fracture repair.

BIBLIOGRAPHY

1. Cook JL, Tomlinson JL, Reid AL: Fluoroscopically guided closed reduction and internal fixation of fractures of the lateral portion of the humeral condyle: Prospective clinical study of the technique and results in ten dogs. *Vet Surg* 28:315-321, 1999.
2. Gordon WJ: Frequency of post-traumatic osteoarthritis in dogs after repair of a humeral condylar fracture. *Vet Comp Orthop Traumatol* 16:1-5, 2003.
3. Guerin SR, Lewis DD, Lanz OI: Comminuted supracondylar humeral fractures repaired with a modified type I external skeletal fixator construct. *J Sm Animal Pract* 39:525-532, 1998.
4. Larsen LJ: Microangiography of the humeral condyle in cocker spaniel and non-cocker spaniel dogs. *Vet Comp Orthop Traumatol* 12:134-137, 1999.
5. Marcellin-Little DJ, DeYoung DJ: Incomplete ossification of the humeral condyle in spaniels. *Vet Surg* 23:475-487, 1994.
6. Piermattei DL, Flo GL: *Brinker, Piermattei, and Flo's handbook of small animal orthopedics and fracture repair*, ed 3, Philadelphia, 1997, W.B. Saunders, pp 261-287.
7. Sturgeon C. Triceps tenotomy and double plating of canine humeral condyle fractures. *Vet Comp Orthop Traumatol* 13:34-38, 2000.

66. FRACTURES OF THE RADIUS AND ULNA

Joseph Harari, M.S., D.V.M., Dip. A.C.V.S.

1. How common are radial and ulnar fractures?

Estimates range from 8% to 18% of all fractures in dogs and cats.

2. What are some important anatomic considerations for repair of radial and ulnar fractures?

- The radius is the major weight-bearing bone of the forearm and is more frequently repaired than ulnar fractures.
- Open injuries occur frequently because of paucity of soft tissue (muscle) coverage in the mid and distal aspects of the bones.
- Fractures in the distal third of the radius heal poorly in small dogs.
- The cranial or convex aspect of the radius is the tension side; the concave caudal border is the compression side.
- Limb shortening and angulation can occur secondary to proximal or distal physeal trauma.

3. What are some important surgical considerations for repair of radial and ulnar fractures?

- A hanging limb preparation permits ease in application of external fixators and promotes alignment.
- Dorsal recumbency and pulling the limb caudally provides medial and lateral access to the bones.
- Ventral recumbency and support of the head and sternum provide a dorsal approach to the bones with reduced technical assistance required.

4. Name some indications for repair of ulnar fractures.

- Fractures of the olecranon
- Monteggia lesions

- Severely displaced shaft fractures in large dogs with concurrent radial injury
- Styloid fractures and avulsions.

5. Which orthopedic principle forms the basis for repair of olecranon and styloid fractures?

Tension band stabilization with pins, screws, or wires to counteract the distractive forces of the triceps muscle proximally or lateral collateral ligament distally.

6. What is a Monteggia lesion?

Fracture of the proximal aspect of the ulna combined with cranial dislocation of the radial head; first described in people in 1814 by Monteggia, an Italian surgeon.

7. How is a Monteggia fracture-dislocation treated?

The ulnar fracture can be repaired with intramedullary pins, cerclage or figure-8 wires, and bone plate and screws. The radial head dislocation is stabilized with annular ligament repair or transfixation to the ulna with pins, screw, or wire.

8. If necessary, how are ulnar shaft fractures treated?

Intramedullary pin, or bone plate and screws (large dogs) applied caudolaterally.

9. How are radial shaft fractures treated?

- External support with a cast for minimally (50% overlap) displaced, interlocking, or incomplete fractures in young animals with good healing capabilities. Mason metasplints (provide only caudal support) are not recommended.
- Bone plate and screws applied in a neutral, compression, or buttress fashion along with cancellous bone grafting.
- Alternatively, biologic osteosynthesis using external skeletal fixation with minimal surgical invasiveness and cancellous grafting.

10. How are plates applied to mid or distal radial diaphyseal fractures?

Traditionally, plates are applied to the cranial (tension) surface after a craniomedial or dorsal surgical approach. Medial plate application has been used successfully because of thick medio-lateral bone diameter, use of more screws placed per fragment, avoidance of extensor tendons, and biomechanical stability.

11. Why are fractures of the distal aspect of the radius and ulna in small dogs predisposed to the high complication rates of inadequate bone healing (nonunion and delayed union)?

- Biomechanical instability of fracture site
- Decreased intraosseous vascular supply
- Reduced soft tissue coverage and extraosseous blood supply
- Persistent cartilage formation at the fracture site
- Weak implant holding capabilities of the bones
- Excessive periosteal dissection during surgery
- Reduced stimulation of osteogenesis because of limited weight-bearing by patients

12. What kind of external fixators can be applied to radial and ulnar fractures?

Acrylic or stainless steel (circular or linear). Types II (medial and lateral bars or columns attached to through-and-through pins) and Ib (unilateral, biplanar) are the most popular.

13. What option should be considered for fixation of proximal and distal metaphyseal radial fractures?

Hooked or T plates for internal fixation; temporary transarticular fixation with skeletal fixators, including stabilization of the ulna proximally. Cross pins, cerclage wire, and casting or Rush

pinning have been less frequently described for distal shaft and metaphyseal injuries. Experimentally created distal radial osteotomies have also been stabilized with orthopedic staples (bent 1.6-mm Kirschner wires).

14. Which external fixator pins are useful for treatment of radial fractures in small dogs?

Acrylic or miniature external fixator pins; these are small (1-2 mm shank diameter), double trocar pins with a threaded end and a central roughened area to enhance acrylic gripping.

15. Limb disuse after external fixation or splinting of radial and ulnar fractures in small dogs produces what radiographic features?

Osteopenia (disuse atrophy) of the distal ulna and, possibly, the carpal and metacarpal bones.

CONTROVERSIES

16. Which fixation method, internal with a bone plate and screws or external with a skeletal fixator, is preferred for treatment of radial fractures?

The answer may be more related to clinical experience, opinion, and prejudice than scientific data. Plates require more extensive dissection, provide immediate stability, do not require extensive postoperative management, can induce osteopenia from stress protection, can conduct cold environmental temperatures, and require a second surgery for removal.

External skeletal fixation provides less rigid stability, is more biologic for healing, is less invasive, is often more difficult to apply (yet easier to remove) from the side to a flat curved bone, and requires more intensive postoperative care.

Costs between external and internal fixation may be similar.

17. Is intramedullary pinning of radial fractures an acceptable treatment option?

Intramedullary pinning of radial fractures has consistently been associated with more complications in healing than either bone plating or external skeletal fixation. Causes of failure include inadequate stabilization and iatrogenic trauma to the carpus during retrograde placement. Many practitioners persist in using this technique. Few references to support the procedure are documented in the veterinary literature.

BIBLIOGRAPHY

1. Binnington AG, Miller CW: Fractures of the radius and ulna. In Brinker AO, Olmstead ML, editors: *Manual of internal fixation in small animals*, ed 2, Berlin, 1998, Springer, pp 142-148.
2. Larsen LJ, Roush JK: Bone plate fixation of distal radius and ulna fractures in small and miniature breed dogs. *J Am Anim Hosp Assoc* 35:243-250, 1999.
3. Linn LL, Rochat MC: Extraction resistance of 2.7 mm mediolateral screws compared to 2.7 mm and 3.5 mm craniocaudal screws in canine cadaver radii. *Vet Comp Orthop Traumatol* 14:1-6, 2001.
4. Muir PM: Distal antebrachial fractures in toy-breed dogs. *Comp Contin Educ Pract Vet* 19:137-145, 1997.
5. Piermattei DL, Flo GL: *Handbook of small animal orthopedics*, ed 3, Philadelphia, 1997, W.B. Saunders, pp 321-343.
6. Sardinas J, Montavon PM: Use of a medial bone plate for repair of radius and ulna fractures in dogs and cats. *Vet Surg* 26:108-113, 1997.
7. Schwarz PD, Schrader SC: Ulnar fracture and dislocation of the proximal radial epiphysis (Monteggia lesion) in the dog and cat. *J Am Vet Med Assoc* 185:190-194, 1984.
8. Thomson MJ, Read RA: Comparative strengths of orthopaedic staples versus a 2.7 mm T plate in the stabilization of distal radial osteotomies. *Vet Comp Orthop Traumatol* 11:100-104, 1998.

67. TRAUMATIC INJURIES OF THE CARPUS AND METACARPUS

Joseph Harari, M.S., D.V.M., Dip. A.C.V.S.

1. What is the carpus?

A compound joint composed of seven bones arranged in two transverse rows, plus a small medial sesamoid bone.

2. Where is the greatest joint movement in the carpus?

The antebrachiocarpal joint.

3. What are common injuries of the forepaw?

- Traumatic luxations or subluxations
- Hyperextension
- Shearing lesions
- Fractures involving the numerous bones and joints of the region

4. List diagnostic tests that are useful in delineating the location and severity of the injury.

- Physical examination to determine the degree of weight-bearing
- Palpation to evaluate dorsal/palmar and medial/lateral instabilities
- Stressed lateral and oblique radiographic projections to examine joint stability (including position of accessory carpal bone), fractures, and periosteal reactions

5. What problems of forepaw surgery should be addressed and managed to reduce complications?

Decreased visibility and increased operative time can occur secondary to constant hemorrhage from highly traumatized vascularized tissues; a forelimb tourniquet is useful in reducing blood flow.

Postoperative swelling secondary to the injury and surgery affecting lymphatic and venous drainage can be controlled by heavily padded limb bandages for 24-72 hours, before application of casts or splints.

6. How should a tourniquet be applied?

Ideally, exsanguination of the limb by elevation or an Esmarch bandage should be performed for 5 minutes before application of a pneumatic cuff proximally with pressures not exceeding 100 mm Hg above systolic pressure for less than 3 hours.

Realistically, sterilized elastic bandage is tightly applied to the forelimb for 60-90 minutes, and incisions are made through the bandage. Although controversial, some surgeons recommend concurrent intravenous corticosteroid medication (e.g., methylprednisolone, prednisolone sodium succinate) to mitigate cellular derangements associated with tissue ischemia, reperfusion injury, and subsequent edema all related to the initial trauma, surgery, or tourniquet.

7. What is an Esmarch bandage?

Named after a German surgeon (**Johann Friedrich August von Esmarch**, 1823-1908) and originally composed of rubber tubing, it is now a circumferential wrap of the distal aspect of the limb applied in a proximal direction to expel blood from the operative field.

8. Which ligamentous injuries occur most frequently in the carpus?

INSTABILITY	LESION
Lateral subluxation of radiocarpal joint	Tearing of medial (radial) collateral ligament
Dorsomedial middle carpal joint subluxation	Tearing of dorsomedial ligaments and joint capsules and palmar supporting structures
Hyperextension of the carpus	Tearing of palmar ligaments and fibrocartilage

9. How are ligament sprains classified?

- First degree—mild injury; minimal pathology; treatment not usually necessary
- Second degree—moderate injury; damaged fibers and hematoma present; external splintage required
- Third degree—severe injury; interstitial disruption or bone avulsion; surgical stabilization required

10. What is a common clinical feature of carpal hyperextension or palmar carpal breakdown?
Plantigrade stance following a history of falling or jumping.**11. Which joint space is most frequently affected in hyperextension injury?**
Carpometacarpal or middle carpal (both reported).**12. What surgical treatments are recommended for palmar carpal breakdown?**

Pancarpal or partial carpal arthrodesis of the middle and distal joints, with bone plates, screws, intramedullary or cross pins, and external skeletal fixation. Additionally, cartilage débridement, autogenous cancellous bone grafting, and external supports are mandatory.

13. Which carpal bones are most frequently fractured and treated surgically?

- Radiocarpal chip or slab fractures associated with jumps or falls in athletic dogs
- Accessory carpal bone fractures in racing greyhounds

14. What are some characteristics of accessory carpal bone fractures in greyhounds?

- Strain-avulsion fractures associated with ligamentous or tendinous attachments and classified type I (most common) through V based on location of the fracture.
- Most frequently identified in the right carpus and associated with stresses of racing in a counterclockwise direction.

15. How are these injuries usually treated to obtain performance levels similar to the pretrauma state?

Open reduction and stabilization with bone screws.

16. Discuss the usual treatment of shearing injuries of the carpus.

Most frequently, the medial aspect of the joints is affected and necessitates stabilization because of the normal slightly valgus deviation of a weight-bearing carpus. Treatments include débridement and open wound management of contaminated lesions, synthetic collateral suture replacement, and temporary immobilization with external splints or external fixation. Healing may take 1-3 months, including multiple rechecks.

Pancarpal arthrodesis or limb amputation may need to be performed in severely injured patients, in cases of failed stabilization, or because of financial constraints of the owner.

17. When is internal fixation with small pins or bone plate and screws recommended for treatment of metacarpal fractures?

- Fractures of the weight-bearing digits (metacarpals III and IV)
- Fractures of all four metacarpal bones
- Grossly displaced or malunion injuries
- Single bone (large) fractures in performance animals

Internal fixation with plates improves axial alignment of the bones more than pin fixation or external coaptation do; because progressive healing occurs with all stabilization methods, the clinical significance of plates versus pins may be irrelevant except in the treatment of severely displaced or malaligned lesions. Third metacarpal bone fractures have been described with dorsally applied pancarpal arthrodesis plates being less than 50% of the bone length. Clinical recovery occurred without the need for surgery.

18. Which sesamoids have been reportedly associated with clinically significant fractures?

The second and seventh proximal sesamoids in racing greyhounds and young rottweilers.

19. What is the treatment for these fractures involving carpal laxity sesamoids?

Surgical excision.

20. Nontraumatic carpal laxity syndrome has been described in which breeds?

- Immature German shepherds, Great Danes
- Doberman pinschers

21. What is the treatment for nontraumatic carpal laxity syndrome?

Light, temporary support wraps and housing on soft surfaces with mild exercise. Most animals recover within 1-2 months.

22. What is the clinical significance of periosteal bone formation (enthesophyte) on the proximal aspect of the radial styloid process?

Unknown. Historical evidence of trauma, localized pain, and joint instability are inconsistent findings. This location is the origin of the short radial collateral ligaments.

CONTROVERSIES**23. Should injuries of the middle and distal carpal joints be treated with pancarpal or partial arthrodesis?**

Panarthrodesis produces highly satisfactory clinical results with most dogs having improved and near-normal gait function; conversely, the normal radiocarpal joint is destroyed, and bone plating equipment is required.

Partial carpal arthrodesis may be technically easier to perform than pancarpal fusion, does not require a bone plate and screws, and maintains the integrity and motion of the radiocarpal joint preserving normal limb function; conversely, unrecognized lesions (chronic or acute) of the radiocarpal joint and the theoretical possibility of increased stress, as a result of fusion of the middle and distal joints, may cause subsequent proximal joint breakdown and necessitate panarthrodesis.

24. Where should a plate be applied for pancarpal arthrodesis?

Technically and ideally, plate application should be performed on the palmar or tension side of the forepaw; realistically the dorsal surgical approach is technically easier to accomplish because of reduced neurovascular and tendon structures. In this latter instance, external support (splints, casts) is mandatory for 2-4 months, until bone healing is apparent clinically and radiographically.

25. When should arthrodesis be performed for severe carpal shearing injuries?

Traditionally, treatments have focused on soft-tissue injuries and temporary stabilization of joints. A recent study described excellent clinical results using immediate arthrodesis with transarticular external fixation.

BIBLIOGRAPHY

1. Benson JA, Boudrieau RJ: Severe carpal and tarsal injuries treated with immediate arthrodesis. *J Am Anim Hosp Assoc* 38:370-380, 2002.
2. Guilliard MJ: Enthesiopathy of the short radial collateral ligaments in racing greyhounds. *J Small Anim Pract* 39:227-230, 1998.
3. Johnson KA: Carpal injuries. In Bloomberg MS, Dee JF, editors: *Canine sports medicine and surgery*, ed 1, Philadelphia, 1998, W.B. Saunders, pp 100-119.
4. Muir P, Norris JL: Metacarpal and metatarsal fractures in dogs. *J Sm Anim Pract* 38:344-348, 1997.
5. Piermattei DL, Flo GL: *Handbook of small animal orthopedics*, ed 3, Philadelphia, 1997, W.B. Saunders, pp 344-394.
6. Whitelock RG, Dyce J: Metacarpal fractures associated with pancarpal arthrodesis in dogs. *Vet Surg* 28:25-30, 1999.

68. PELVIC FRACTURES

Juan M. Marti, M.V.M., Dip. A.C.V.S.

1. What is the pelvis?

Ossa coxarum (ilium, ischium, pubis, and acetabulum), sacrum, and first caudal vertebrae.

2. How are fractures of the pelvis classified?

Based on location:

- Sacroiliac joint
- Ilium
- Acetabulum
- Ischium
- Pelvic symphysis/pubis

3. How common are pelvic fractures?

Approximately 20-30% of all fractures involve the pelvis.

4. When pelvic fractures and displacement occur, how many bones are affected?

The pelvis is similar to a rectangular box. For displacement to occur with pelvic fractures, the pelvis must be broken in at least two places.

5. What other evaluations are performed on patients with pelvic fractures?

- Abdominal—bladder, urethra
- Thoracic—pulmonary and cardiac contusions, pneumothorax, rib fractures, diaphragmatic hernias
- Neurologic—voluntary leg movement; deep pain perception; withdrawal reflex, patellar, femoral, anal sphincter reflexes
- Other long bones and vertebrae—polytrauma
- Rectal palpation—canal compromise, perforations

6. What radiographic evaluations are necessary for proper diagnosis and treatment of pelvic fractures?

Ventrodorsal, lateral, and oblique views. The oblique view is important in assessing acetabular fractures.

7. List some biologic and mechanical characteristics of pelvic fractures.

- Excellent healing resulting from periosteal vascularity and cancellous bone content
- Effective muscular support of bones
- Difficult reduction of fragments because of muscular contractions
- Transient nerve damage
- Difficult anatomic reduction and stabilization of small fragments
- Closed injuries most common
- Clinical recoveries usually within 4-6 weeks
- Implants not removed
- Low rates of infections

8. Which pelvic fractures are considered nonsurgical?

- Fractures with little or no displacement and intact acetabula
- Fractures with minor disruption of pelvic ring continuity
- Fractures affecting non-weight-bearing structures (pubis, ischium)

9. How are nonsurgical pelvic fractures managed?

- Cage rest
- Limited activity
- Well-padded area
- Monitoring defecation and urination
- Sling support of the animal in rising and ambulation

10. List pelvic fractures that are considered surgical.

- Acetabular
- Disruption of the weight-bearing arch (sacroiliac joint, ilium, acetabulum)
- Markedly decreased size of pelvic canal
- Unstable hip segment
- Compromised sciatic nerve or urethra

11. When is the best time to repair pelvic fractures?

Within 3-4 days pending resolution of other more pressing, life-threatening problems (e.g., pulmonary contusions, pneumothorax, traumatic myocarditis, hypovolemia, acid-base and electrolyte disorders).

12. In repairing fractures, which areas of the pelvis are of major consideration?

- Sacroiliac joint
- Ilium
- Acetabulum

If these are reduced and stabilized, other bones often are realigned or have little effect on weight-bearing.

13. What specific nerve injuries can occur with pelvic fractures?

- Sciatic—sacroiliac luxations, ilial shaft fractures, acetabular fractures, ischial fractures. Signs: foot knuckling, paw dragging, loss of skin sensation on caudolateral distal limb.
- Obturator—pubic fractures. Signs: no limb adduction.
- Femoral—sacroiliac luxation. Signs: lack of stifle extension, patellar reflex.
- Pudendal/pelvic—sacral fractures. Signs: urinary/fecal incontinence.

14. When is reduction stabilization of fracture-dislocation of the sacroiliac joint necessary?

- Unstable hemipelvis in medium and large dogs
- Inability to stand or ambulate in bilateral luxations
- Persistent pain and nerve deficits (a return to function may not occur after repair)

15. What approaches are recommended for the reduction and stabilization of the sacroiliac joint?

- Dorsolateral—gluteal roll down, better visualization of sacrum.
- Ventrolateral—gluteal roll up, digital palpation of sacrum.

16. How are sacroiliac luxations stabilized?

Two-point fixation with pins and screws.

17. What are the most common problems associated with screw stabilization of sacroiliac luxations?

Accurate reduction and placement of the screw is challenging because, in the average-size dog, the area for purchase of the sacral body with a screw is about 1 cm. Common errors include incomplete reduction and screw misplacement, including inadequate depth (<60% of sacral body width).

18. List possible locations of misplaced screws in stabilization.

- Lumbar articular process
- Lumbosacral disk space
- Seventh lumbar vertebra
- Missing the sacrum completely, engaging only sacral wing or entering sacral canal

19. What fixation methods are useful for ilial shaft fractures?

- Plate and screw fixation following a lateral approach to the ilium and a gluteal roll up
- Bone screw fixation applied in lag fashion across long oblique fractures
- Pin and wire fixation for oblique fractures in small patients

20. What neurovascular structures are encountered when performing a lateral approach (gluteal roll up) to the ilium?

- Lateral circumflex femoral artery and vein located just cranial to the acetabulum
- Cranial gluteal artery, vein, and nerve located midway
- Iliolumbar artery and vein located at the caudal ilial spine

21. When can acetabular fractures be treated conservatively?

Acetabular fractures, especially in young animals, with no displacement on lateral and ventrodorsal radiographs, can be treated with cage rest. Application of an Ehmer sling or a non-weight-bearing bandage may be helpful. There is risk that with early weight-bearing, displacement of the fracture may occur; recheck radiographs should be performed early (<7 days) during convalescence.

22. What approach is used to repair acetabular fractures?

- Dorsal approach via trochanteric osteotomy (Gorman approach)
- Dorsal approach via gluteal myotomies (limited exposure), or gluteal tenotomies

23. What two muscles are cut to permit better exposure to the posterior acetabulum and ischium and used to retract the sciatic nerve?

External rotators—gemellus and internal obturator muscles.

24. What treatment is recommended for comminuted fractures of the acetabulum with ventral coxofemoral luxation?

Femoral head and neck excision. Reconstruction of the acetabular weight-bearing surface is usually unsuccessful, and ventromedial luxation recurs because of the damaged acetabular fossa (collapse and failure of the medial wall of the acetabulum).

25. What fixation methods are best for stabilization of acetabular fractures?

Acetabular plates, reconstruction plates, and screw stabilization. For small dogs, a combination of two screws and figure-8 wire fixation with a Kirschner wire across the fracture to prevent rotation can be successful. Screw and wire fixation with polymethyl methacrylate has been described.

26. What is the treatment of choice for acetabular fractures that cannot be reconstructed?

Femoral head and neck excision.

27. When are pubic fractures managed surgically?

- Soft tissue impingement of the urethra.
- Tearing of the prepubic tendon and herniation of abdominal viscera.

28. When are ischiatic fractures managed surgically?

Fracture and distal displacement of the ischiatic tuberosity (attachment of biceps femoris, semitendinosus, and semimembranosus muscles) produces pain and lameness. Treatment is by tension band fixation using pins and a dorsal wire. Rarely necessary.

29. How are pelvic malunions that cause compromise of the pelvic canal treated?

Carefully with:

- Pubic symphysiotomy and distraction with implants
- Iliac osteotomy
- Triple pelvic osteotomy

30. In cats with acquired pelvic stenosis secondary to trauma, what is the prognosis after pelvic osteotomy?

Surgical widening is effective if obstipation and tenesmus are less than 6 months' duration and megacolon is not present.

CONTROVERSY

31. What is the treatment of choice for a caudal one-third acetabular fracture?

Some surgeons have suggested that because most of the weight-bearing (cranial two thirds) joint surface is intact, open reduction and stabilization may not be necessary for displaced segments. Others recommend stabilization of any acetabular fracture because of the high incidence of degenerative joint disease in patients in whom stabilization is not performed. Osteoarthritis occurs after natural and surgical trauma to the joint.

BIBLIOGRAPHY

1. Bookbinder PF, Flanders JA: Characteristics of pelvic fractures in the cat. *Vet Comp Orthop Traumatol* 5:122-127, 1992.
2. Boudrieau RJ, Kleine LJ: Nonsurgically managed caudal acetabular fractures in dogs: 15 cases (1979-1984). *J Am Vet Med Assoc* 193:701-705, 1988.
3. DeCamp CE, Braden TD: The surgical anatomy of the canine sacrum for lag screw fixation of the sacroiliac joint. *Vet Surg* 14:131, 1985.
4. Houlton J, Dyce J: Management of pelvic fractures in the dog and cat. *Waltham Focus* 4:17-25, 1994.
5. Hulse DA: Pelvic fractures—conservative and surgical management. *Vet Med Rep* 2:267-278, 1990.

6. Kuntz CA, Waldron D: Sacral fractures in dogs. *J Am Anim Hosp Assoc* 31:142-150, 1995.
7. Lewis DD, Stubbs WP: Results of screw/wire/polymethylmethacrylate fixation of acetabular fractures. *Vet Surg* 26:223-234, 1997.
8. Piermattei DL, Flo GL: *Brinker, Piermattei, and Flo's handbook of small animal orthopedics and fracture repair*, ed 3, Philadelphia, 1997, W.B. Saunders, pp 395-421.
9. Schrader SC: Pelvic osteotomy for obstipation in cats with acquired pelvic canal stenosis. *J Am Vet Med Assoc* 200:208-209, 1992.
10. Tomlinson JL: Fractures of the pelvis. In Slatter D, editor: *Textbook of small animal surgery*, ed 3, Philadelphia, 2003, W.B. Saunders pp. 1989-2001.
11. Verstraete FM, Lambrechts NE: Diagnosis of soft tissue injuries associated with pelvic fractures. *Comp Contin Educ Pract Vet* 14:921-930, 1992.

69. FRACTURES OF THE FEMUR

Spencer A. Johnston, V.M.D., Dip. A.C.V.S.

1. What is the capital physis?

The growth plate of the femoral head. It separates the neck from the epiphysis of the femoral head.

2. In which dogs does fracture through the capital physis occur?

Young dogs (usually <10 months) in which the growth plate has not yet completely closed. Once the dog is skeletally mature, fractures tend to occur through the femoral neck instead of the closed physis.

3. Do capital physeal fractures occur in cats?

Traumatic injuries, similar to those in dogs, have been described. Recently, spontaneous lesions in heavy, adult, neutered males have been reported.

4. When should these fractures be repaired?

As soon as possible after the initial injury to prevent further trauma to the growth plate—this usually means within 3-5 days or earlier.

5. How are these fractures repaired?

Typically, by placing multiple (two to four) Kirschner wires from the femur into the capital physis. These wires are placed in a divergent fashion to provide stability. Alternatively, a lag screw can be placed from the lateral aspect of the femur into the femoral head, perpendicular to the growth plate. If a lag screw is used, an additional Kirschner wire can be placed to aid in preventing rotation. Placement of a lag screw prevents further growth of the femoral neck, although the growth potential from the capital physis is probably severely compromised by the initial injury. In cats and small dogs, the amount of available bone for purchase by the implants is limited. Because these patients typically do well with femoral head and neck excision, that procedure is commonly chosen as the most practical method of treatment.

6. Are these fractures difficult to repair?

Yes. Exposure can be difficult, and landmarks for alignment and reduction can sometimes be difficult to identify, particularly if the fracture is more than a few days old. The bone is soft in this area and tends to lose identifying features if there is motion between the metaphysis and capital physis. There is only a small amount of bone for purchase of implants into the epiphysis.

7. What surgical approach is used?

A craniolateral approach to the hip provides satisfactory exposure. If additional exposure is needed, partial tenotomy of the deep gluteal muscle can be performed.

8. What is the prognosis associated with this type of fracture?

Relatively good overall, although the prognosis is worse if the patient is less than 4 months old. Studies suggest that long-term function is satisfactory, although most (>70%) patients develop osteoarthritis in that joint. The radiographic appearance of these fractures a few weeks after treatment typically demonstrates a unique remodeling of the femoral neck, called an apple core appearance. This is due to increased vascularity to the femoral neck associated with healing. This appearance is common and does not indicate failure of repair or future collapse of the femoral neck.

9. How do femoral neck fractures differ from capital physal fractures?

The amount of bone available for repair. There is usually more bone available for purchase by the implants in the case of a femoral neck fracture compared with a capital physal fracture. The method of fixation is essentially the same (lag screw or multiple small pins). Screw fixation is preferred with femoral neck fracture because compression of the fracture fragments aids in stability of the repair. The greater amount of bone available for screw purchase also makes screw application technically easier.

10. What approach is used to repair a midshaft femoral fracture?

Craniolateral approach most commonly. This allows exposure of the entire lateral aspect of the femur. If it is necessary to expose the distal portion of the femur, a branch of the caudal femoral artery needs to be identified and ligated.

11. What is the best way to repair a midshaft femoral fracture?

The location and configuration of the fracture, the degree of comminution, the size of the bone, the forces that will be acting on the fracture repair (bending, rotation, shear, compression), the degree of soft-tissue disruption, and the signalment of the patient must all be considered when choosing a method of fixation. Plates provide the most stable repair, but this does not mean all midshaft femoral fractures need to be plated. Pins and wire are satisfactory for oblique fractures if the shaft can be reconstructed. Interlocking nails are an alternative to plates for comminuted fractures and provide greater stability than intramedullary (IM) pins but less stability than plates. External fixators can also be used, alone or in combination (connected or tied-in externally) with an IM pin. Pin-and-plate constructs are useful for treating highly comminuted diaphyseal fractures.

12. What is a pin-and-plate combination?

Use of an IM pin to realign major femoral segments followed by plate application for rigid stability in the treatment of comminuted shaft fractures.

13. List the advantages of the pin-and-plate combination.

- Biomechanical stability and protection of implants (similar to interlocking nails and screws or IM pins and external fixators)
- No need for fragmentary reconstructions (high strain) and soft-tissue dissections (reduced surgery time)
- Technical ease of plate application, including use of lengthening plate and monocortical or bicortical screws
- Biologic healing with callus formation

14. Discuss some common mistakes with internal fixation of a femoral fracture.

Misuse of IM pins and cerclage wire. For IM pins and cerclage wire to be used satisfactorily as the sole method of treatment, the fracture must be able to be reconstructed so that the forces

of weight-bearing are transmitted by the bone and not the pin. This means nearly anatomic alignment and reduction. IM pins counteract bending but do not neutralize rotational forces. IM pins are not useful for transverse fractures, and use of a single IM pin for repair of a comminuted, transverse, or short oblique fracture may result in rotational instability, leading to nonunion. The common mistakes with cerclage wire are insufficient size or improper application (number and locations of wires) to counteract rotational forces; also the fractures may not be properly reconstructed to allow transmission of forces across the fracture without disrupting the repair.

15. What is the landmark for introduction of an IM pin into the proximal aspect of the femur?

The pin is placed into the trochanteric fossa. This can be identified by finding the greater trochanter with the tip of the pin, then walking the pin off the medial aspect of the greater trochanter. Care is taken to align the pin with the shaft of the bone before driving the pin distally. Initial penetration of the proximal femur by the pin may be difficult, but once the medullary cavity is entered, the pin should advance easily.

16. When repairing a femoral fracture with pins, how much of the femoral shaft should be occupied by the pin?

Because the femur is a curved bone that is wider proximally and distally and has an isthmus in the midportion, it is not possible to fill the entire medullary cavity with pins. Instead the size of the pins depends on the width of the isthmus, and this area should be filled to the greatest degree. Although there were once concerns regarding disruption of the endosteal blood supply by large implants, this can be reestablished quickly after trauma of pin placement, and, in the interim, blood supply increases from periosteal and muscular sources. Filling the medullary cavity provides strength to resist bending and shear forces. Because there is a natural curvature to the femur, it may be easier to fill the shaft of the femur with multiple pins instead of one large pin. Practically speaking, 80% or more of the medullary cavity should be filled at the isthmus.

17. How far distally should an IM pin be placed into the femur?

Because of the natural curvature of the canine femur, IM pins typically exit just proximal to the femoral trochlea. If the fracture is overreduced (so that there is a gap at the caudad aspect of the fracture site, effectively straightening the femur), an IM pin can be seated more deeply into a condyle. It is important to maximize seating of the pin for fractures of the distal diaphysis. It is less important to risk penetration of the articular surface if the fracture is in the midshaft or proximal one third.

18. How can joint penetration be avoided or identified?

Use the proximal aspect of the femoral trochlea and the patella as landmarks. By having a pin of identical length available and using these landmarks, an IM pin can be driven the appropriate distance without penetrating the joint. Once the pin is driven, the joint can also be extended and flexed to determine if there is any crepitus (rubbing of the pin on articular cartilage). If there is doubt regarding penetration of the pin into the joint, it is best to perform a small arthrotomy for direct visualization. The morbidity associated with arthrotomy is minimal compared with a pin entering the joint and damaging the patella.

19. Should pins with threaded ends be used to increase holding power and prevent migration?

No. Because IM pins are seated in cancellous bone, a threaded pin does not provide any increased resistance to migration compared with a smooth pin. A disadvantage to the use of threaded pins is breakage at the pin-thread junction.

20. To which side of the femur should a bone plate be applied?

Typically, to the lateral aspect because this is the tension side and has less overlying musculature and neurovascular elements than other regions of the bone.

21. Discuss problems associated with applying external fixators.

There is a tendency for soft-tissue irritation at the pin insertion sites because of muscle penetration, trauma from injury, and motion around the pins, particularly near the stifle. Also, to avoid the soft tissues, the clamps and connecting bar are placed relatively far from the axis of the bone, a biomechanical disadvantage. Problems with soft-tissue morbidity and weak constructs can be avoided by using new SK fixators, which are stronger than traditional KE fixators.

22. Can a femur fracture be repaired with a cast?

No. One of the principles of casting is to immobilize the joint above and below the fracture. This cannot be done effectively for a long enough period of time with a cast, even if it is placed in a spica (up and over the body) fashion.

23. Can a fracture of the distal femoral growth plate be treated with a Robert Jones bandage?

No. It is difficult to keep a Robert Jones bandage up high enough on the femur to immobilize any femoral fracture. The bandage tends to make the leg act as a fulcrum so that it bends at the fracture site. Attempted treatment in this manner is not effective and results in malalignment; the delay in repair makes internal fixation more difficult and the development of quadriceps contracture more likely.

24. How should fractures of the distal femur be treated?

With internal fixation, ranging from a single IM pin to plating. Most frequently, these fractures are repaired with a cross-pinning technique or pins placed in Rush pin fashion (inserted into the distal fragment, across the fracture line, and bouncing off the opposite cortex). Use of reconstruction plates has also been described for repair of these fractures.

25. Are these Salter-Harris I or II fractures?

They tend to be Salter-Harris II fractures in dogs and Salter-Harris I fractures in cats. This difference is due to the amount of undulation of the growth plate in each species. Dogs have a greater undulation, and it is more difficult to have a clean separation through the growth plate without including some of the metaphysis.

26. Does it matter if it is a Salter-Harris I or II fracture?

Not clinically; only in rounds or examinations.

27. To which side (metaphyseal or epiphyseal) are the cells with growth potential attached?

Physal fractures as originally described by Salter and Harris were thought to occur between the hypertrophic zone and the zone of provisional calcification. Growth potential remains with the epiphyseal fragment, and this surface should not be disrupted during repair. One study of naturally occurring physal fractures in dogs suggests that more severe disruption of the physis actually occurs, limiting growth potential after fracture repair.

28. Discuss complications with fractures of the distal femur.

Because the fracture occurs through the growth plate, the potential for loss of bone growth exists, although shortening of the limb does not seem to be a common problem. A more serious complication is the development of fracture disease (quadriceps contracture), in which fibrous change of the quadriceps mechanism eventually results in an inability to flex the stifle. This typically occurs within 1 month of fracture repair.

29. How can quadriceps contracture be prevented?

It is always difficult to predict which patients will develop this devastating complication, and specific recommendations for prevention are difficult to make. Minimal disruption of muscle

during surgery is beneficial. Rigid internal fixation with early return to function and passive range-of-motion exercises to help maintain joint and muscle pliability are beneficial. Avoiding immobilization of the stifle after fracture of the distal femur is prudent, although some surgeons prefer temporary early postoperative splintage of the joint in flexion to overcome extensor rigidity.

30. Can internal fixation be combined with external coaptation (spica bandage or a Schroeder-Thomas splint) for treatment of a femur fracture?

Only if you want to treat quadriceps contracture.

CONTROVERSIES

31. Should anatomic reconstruction be the goal of all femoral fracture repairs?

Anatomic reconstruction is important for articular fracture repair. For shaft fractures, current concepts of fracture repair suggest that the entire fracture environment must be considered during repair and that there is frequently a trade-off between disruption of vascular supply and obtaining rigid fixation. If satisfactory stability can be obtained with a treatment (interlocking nails, external fixators, buttress plates, pin-and-plate combinations) providing minimal disturbance of the fracture environment, it may be preferred to obtaining anatomic alignment and reduction at the expense of disrupting the fracture environment. Some surgeons use anatomic reconstruction for noncomminuted lesions wherein cortical realignment for load sharing can be obtained, whereas comminuted fractures are treated biologically with minimal dissection or implantation at the fracture sites. Elastic osteosynthesis using cuttable plates and few screws in young dogs with femoral shaft fractures has also been described.

32. When using IM pins to repair a long oblique midshaft femoral fracture, should the pins be placed in a normograde or retrograde fashion?

According to some surgeons, normograde (starting from the proximal end of the bone and driven distally). Pins started at the fracture site and retrograded proximally can exit from or near the femoral head, are difficult to cut because of location, and can impinge on the sciatic nerve. Others believe that during retrograde pinning, adduction of the proximal segment and placement in the caudomedial aspect of the femoral canal avoids proximal bone and joint problems.

BIBLIOGRAPHY

1. Cabassu JP: Elastic plate osteosynthesis of femoral shaft fractures in young dogs. *Vet Comp Orthop Traumatol* 14:40-45, 2001.
2. Chico AC: Trochlear femoral fractures in cats. *Vet Comp Orthop Traumatol* 14:51-55, 2001.
3. Dueland RT, Johnson KA, Roe SC: Interlocking nail treatment of diaphyseal long-bone fractures in dogs. *J Am Vet Med Assoc* 214:59-66, 1999.
4. Gibson KL, van Ee RT, Pechman RD: Femoral capital physeal fractures in dogs: 34 cases (1979-1989). *J Am Vet Med Assoc* 198:886-890, 1991.
5. Lorinson D, Millis DL, Bright RM: Determination of safe depth of pin penetration for repair of distal femoral physeal fractures in immature dogs: A comparison of normograde and retrograde pin placement. *Vet Surg* 26:467-471, 1997.
6. McNicholas WT: Spontaneous femoral capital physeal fractures in adult cats. *J Am Vet Med Assoc* 221:1731-1736, 2002.
7. Piermattei DL, Flo GL: *Brinker, Piermattei, and Flo's handbook of small animal orthopedics and fracture repair*, ed 3, Philadelphia, 1997, W.B. Saunders, pp 469-515.

70. FRACTURES OF THE TIBIA AND FIBULA

Joseph Harari, M.S., D.V.M., Dip. A.C.V.S.

1. How common are tibial fractures?

10-20% of all fractures in dogs and cats.

2. What are the causes of tibial fractures?

- Vehicular trauma
- Gunshot injuries
- Falls
- Fights

3. List the most common types of tibial fractures.

- Closed diaphyseal spiral
- Closed diaphyseal oblique

4. What are some important anatomic considerations for repair of tibia and fibula fractures?

- Surgical treatments are usually restricted to the tibia because it is the main weight-bearing bone, and fibular fractures often become realigned after reduction of the tibial lesion.
- The main vascular supply is the caudal tibial artery located at the caudolateral proximal third of bone.
- A generous amount of intramedullary vascularity, proximal cancellous bone, and a periosteal muscular envelope contribute to progressive fracture healing.
- Despite tissue paucity distally, delayed healing of distal fractures is not common compared with radial fractures in small dogs.
- The medial approach to the tibial shaft is most frequently used for repair of diaphyseal or metaphyseal fractures.
- Although tensile forces have been recorded along the cranial and lateral aspects of the bone, external fixators and bone plates have been traditionally applied to the medial bone surface.
- The proximal growth plates contribute 40% to bone length, and the distal growth plates contribute 60%.

5. Which postinjury and surgery protocol is extremely useful in reducing soft-tissue swelling and providing bone and limb support for tibial fractures?

Application of a Robert Jones bandage.

6. Which proximal tibial injuries can occur frequently in immature patients?

Avulsion of the tibial tuberosity (apophysis) and fracture-separation of the proximal tibial physis.

7. How are these apophyseal and physeal injuries repaired?

The tibial tuberosity is stabilized with pins and figure-8 wire or bone screw using the tension band technique to counteract the distractive forces of the patellar tendon. Physeal separations are stabilized with angled cross pins.

8. What is an apophysis?

A traction physis that is the site of origin or insertion of muscle groups; it contributes to bone shape and not longitudinal growth. The name is derived from the Greek *apo* (from) and *pausis* (growth) (i.e., an offshoot or growth from the bone).

9. How are diaphyseal fractures treated?

TREATMENT OPTIONS	REASONING
Closed repair	Incomplete, interlocking, aligned, or highly comminuted fractures in young patients. Natural, biologic repair
Open repair	Minimal dissection only (to preserve tissues, vascularity) for grafting, realigning major fragments, pin placement. Wide dissection for application of bone plates for stability
External skeletal fixation	Minimal surgical invasiveness, staged disassembly, postoperative care important, various frames
Intramedullary IM pin	Normograde pinning, axial alignment, combined with fixator or wires, or bone plate
Interlocking nail	Special instrumentation, stable, less dissection than plate
Bone plating	Extensive dissection, stable, early recovery, minimal postoperative care, complications necessitate second surgery; useful when combined with pin
Kirschner and cerclage wires	Ancillary devices, placement errors lead to complications with healing

10. List the factors on which decision making regarding fracture treatment is based.

- Nature of the injury (patient-fracture assessment score)
- Clinical expertise or prejudice of the surgeon
- Postoperative environment
- Owner's finances

11. What are advantages of autogenous, cancellous grafting during repair of tibial diaphyseal fractures?

Enhancement of fracture healing by osteoinduction, osteoconduction, and osteogenesis.

12. What is an alternative to a fresh, autogenous cancellous graft?

Commercially prepared demineralized bone matrix containing bone morphogenetic proteins.

13. What is biologic osteosynthesis?

A more normal (biologic) repair of comminuted fractures characterized by minimal dissection to preserve tissues and vascularity; stabilization (external fixator, pin/plate combo, or interlocking nail) avoids central comminutions and laborious anatomic reconstruction (bone plate, screws, pins, and wires).

14. What is a clamp-on-plate?

A small (3–4 mm length) plate with two pairs of crimp arms that encircle a long bone already aligned with an IM pin. They require minimal dissection and provide less stability than standard plates.

15. Which important neurovascular elements need to be preserved during a medial approach to the tibial diaphysis?

- Cranial branch of the medial artery and vein
- Saphenous nerve

16. Which fibular fractures require stabilization?

Proximal (head) and distal (lateral malleolus) fractures involving attachment sites of lateral collateral ligaments and causing varus instabilities.

17. How are these fractures repaired?

Following the tension band principle with the use of pins and figure-8 wires or screws to counteract the distractive forces of the lateral collateral ligaments.

18. How are proximal and distal tibial metaphyseal fractures repaired?

- T plates
- Rush pins
- Static or dynamic cross pins

19. How are distal tibial physeal fractures repaired?

With the placement of cross pins retrograde through the medial and lateral malleoli.

20. What is a useful preoperative and intraoperative protocol for application of an external fixator to an injured tibia?

Use of a hanging limb preparation—attachment of the paw to an intravenous stand or ceiling hook while the patient is placed in dorsal recumbency and the table lowered to produce a 2- to 4-cm gap between the table surface and body.

21. List the advantages of the hanging limb preparation.

- Limb alignment and parallelism of proximal and distal joints
- Circumferential access to the bone
- Lack of manual assistance required to stabilize or support the limb
- Reduction of muscular contraction

22. In which breed of dogs have spontaneously occurring distal tibial articular fractures been described?

Racing greyhounds; open anatomic reduction and rigid screw fixation were performed, although few dogs returned to racing.

23. What are some general healing rates for tibial fractures?

TYPE OF FRACTURE	HEALING TIME (MO)
Physeal fractures	1
Diaphyseal fractures treated with	
Casts	1
Pins and wires	1–2
External fixator	2–3
Bone plate and screws	2–4
NOTE: Variably based on the nature of injury, patient age, and method of fixation	

24. What are some trends in healing rates of tibial fractures?

Closed wounds or closed reductions were associated with shorter healing rates compared with open wounds or open fracture repair.

CONTROVERSY**25. How should an IM pin be placed for repair of a tibial diaphyseal fracture?**

Normograde, in a slightly caudolateral direction, medial to the patellar tendon midway along the craniomedial edge of the tibial plateau. This positioning avoids damage to the cranial cruciate ligament, medial meniscus, femoral condyle, and joint capsule.

Less frequently described options:

- Craniomedially directed retrograde pins seated below the articular surface
- IM pin exiting (retrograde pinning) or entering (normograde pinning) the cranial border of the tibial tuberosity

BIBLIOGRAPHY

1. Coetzee GL: Long bone fracture fixation with an intramedullary pin and C-clamp-on plate in dogs. *Vet Comp Orthop Traumatol* 12:26-32, 1999.
2. Dudley M, Johnson AL: Open reduction and bone plate stabilization, compared with closed reduction and external fixation, for treatment of comminuted tibial fractures in dogs. *J Am Vet Med Assoc* 211:1008-1012, 1997.
3. Dueland RT, Johnson KA: Interlocking nail treatment of diaphyseal long-bone fractures in dogs. *J Am Vet Med Assoc* 214:59-66, 1999.
4. Harari J, Seguin B: Closed repair of tibial and radial fractures with external skeletal fixation. *Comp Cont Educ Pract Vet* 18:651-665, 1996.
5. Pardo AD: Relationship of tibial intramedullary pins to canine stifle joint structures: a comparison of normograde and retrograde insertion. *J Am Anim Hosp Assoc* 30:369-374, 1994.
6. Piermattei DL, Flow GL: *Handbook of small animal orthopedics*, ed 3, Philadelphia, 1997, W.B. Saunders, pp 581-606.
7. Pratt JN: Avulsion of the tibial tuberosity and separation of the proximal physis in 7 dogs. *Vet Rec* 149:352-356, 2001.

71. TRAUMATIC INJURIES OF THE TARSUS AND METATARSUS

Joseph Harari, M.S., D.V.M., Dip. A.C.V.S.

1. What is the tarsus?

A complex joint composed of seven bones arranged in two transverse rows and supported by collateral ligaments, intertarsal ligaments, plantar ligaments, and fibrocartilage.

2. What are the components of the collateral ligaments?

The long part of the medial collateral ligament originates on the medial malleolus and firmly attaches to the first and central tarsal bones. The short parts run under the long section and attach caudally to the talus and the first tarsal and metatarsal bones. The long part of the lateral collateral ligament passes from the lateral malleolus to the base of the fifth metatarsal and attaches, along its course, to the calcaneus and fourth tarsal bone. The underlying short parts attach to the tuber calcaneus and talus.

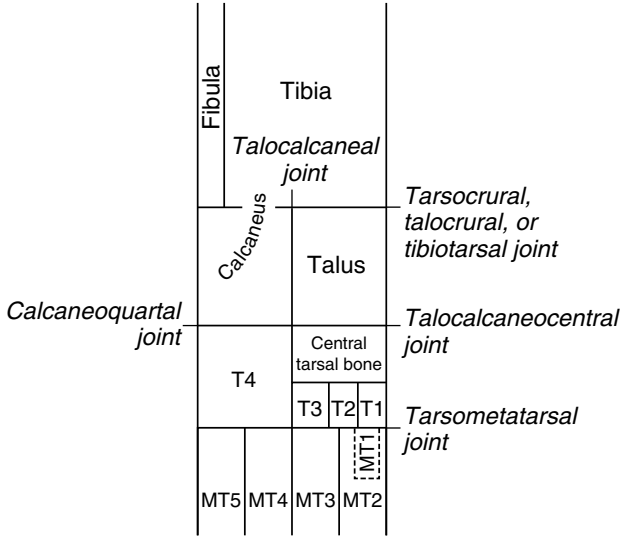


Figure 71-1 Relationships of bones and joints in the canine hock.

3. **What are the functions of these components?**
 1. The long parts stabilize the joint in extension.
 2. The short parts stabilize the joint in extension and flexion.
4. **What are the most common injuries of the tarsus?**

Traumatic luxations and subluxations of one or several joints, bone fractures, and shearing wounds.
5. **List the diagnostic procedures useful in determining the nature of a tarsal injury.**
 - Physical examination of gait during weight-bearing
 - Palpation to detect instability
 - Oblique and stressed radiographs to identify fractures and instabilities
6. **Which surgical protocol is useful in reducing intraoperative hemorrhage and surgical time during surgery of the tarsus?**

Use of a tourniquet.
7. **Which joint of the tarsus is responsible for the greatest degree of movement?**

Talocrural joint (also called tarsocrural or tibiotarsal joint).
8. **Tarsocrural luxation is often associated with which lesions?**
 - Rupture of collateral ligaments
 - Joint capsule tearing
 - Fractures of the malleoli
9. **How are collateral ligament instabilities treated?**

Prosthetic ligament replacement using synthetic, nonabsorbable suture placed in a figure-8 pattern under screws and washers, through bone tunnels, or with bone anchors. Placement follows the origins and insertions of short and long components of the collateral ligaments.

10. For tarsocrural arthrodesis, what is the dorsal angle for stabilization of the joint?

In general, the hock angle of the contralateral (normal) limb is the best example to follow.

- For dogs, 135°
- For cats, 120°

11. How is tarsocrural arthrodesis performed?

Bone screws, multiple pins, bone plate, or external skeletal fixation. In all cases, cancellous bone graft, cartilage débridement, and external support should be used.

12. What are the clinical results of pantarsal arthrodesis?

- Pantarsal arthrodesis with a dorsally applied plate provides the greatest stability to the limb for return of near-normal function.
- Implant failures are common.
- Incomplete bone fusion of the middle and distal joints may be apparent radiographically.
- Clinical outcomes are variable and do not match the success of pancarpal arthrodesis.

13. Which surgical protocol is useful when applying a bone plate dorsally on the compression side of the tarsus during panarthrodesis?

Tibiotarsal pinning (IM) to protect the plate.

14. In comparing the biomechanical properties of an acrylic versus metal external fixator for hock arthrodesis, which findings are noted?

The acrylic external fixator is biomechanically comparable to the stainless steel external fixator, and application of metatarsal pins in a dorsal-to-plantar direction is superior in maintaining joint angles.

15. Name the most common shearing injury of limbs.

Medial aspect of the tarsometatarsal area.

16. With shearing injuries of the medial tarsus, which technique, prosthetic collateral ligament placement or transarticular external fixation, is superior with regard to patient recovery?

Neither of the techniques is better in terms of healing rates, regaining limb function, or final clinical outcome. Both treatments produce nearly 75% excellent or good recovery rates within 2-3 months.

17. Which joint spaces make up the proximal intertarsal joint?

Laterally the calcaneoquartal and medially the talocalcaneocentral joint spaces.

18. Which breeds are predisposed to proximal intertarsal luxation or subluxation?

The Shetland sheepdog and the collie.

19. How is calcaneoquartal arthrodesis performed?

A laterally applied bone plate or tension band wire technique.

20. How is a talocalcaneal luxation treated?

A bone screw placed from talus to calcaneus.

21. Which treatment is recommended for tarsometatarsal luxation or subluxation?

Arthrodesis with pins or a laterally applied bone plate.

22. What are important characteristics of tarsal injuries in cats?

- The degree of soft-tissue trauma greatly influences final clinical outcome.
- Collateral ligament and intertarsal injuries can be easily treated.
- Tarsocrural luxations have a poor prognosis, although a recent report described improved recoveries using early stabilization and patient mobilization.
- Talar neck fractures can be successfully treated with traction and closed external fixation.

23. Which bones of the tarsus are frequently fractured?

The calcaneus and the central tarsal bone.

24. Which breed most frequently sustains tarsal fractures?

Greyhound

25. Which principle must be critically followed during repair of calcaneal fractures?

The tension band principle must be used to counteract the distractive forces of the common calcaneal tendon (Achilles' tendon); implants used can be pins and figure-8 orthopedic wire or a laterally applied bone plate. Cancellous grafting and external support with the hock in extension are also useful in promoting bone healing.

26. What is the Achilles' tendon?

The confluence of structures attaching to the tuber calcanei, including the tendons of the gastrocnemius muscle, superficial digital flexor muscle, biceps femoris muscle, semitendinosus muscle, and gracilis muscle.

27. How are central tarsal bone fractures treated?

Internal repair with bone screws is recommended based on the grade (I-V) or severity of injury (available bone stock). Highly comminuted fractures are externally coapted. Synthetic (titanium) replacement has also been described.

28. Which is the most common type of central tarsal bone fractures in racing greyhounds?

Type IV fracture, composed of dorsal and medial slabs.

29. In racing greyhounds, which hindlimbs have the highest incidence of distal paw fractures?

Fractures of the right tarsus (central bone) and the third metatarsal; these have been related to stresses from multiple turns, racing counterclockwise on circular or elliptical tracks.

30. What orthopedics principles are useful for treating metatarsal fractures?

- Similar to metacarpal fractures, intramedullary pinning and bone plating (large dogs) are reserved for multiple (three or more bones), displaced, or weight-bearing (third and fourth metatarsal) bone fractures.
- Fractures of the lateral or medial bones proximally should be stabilized if valgus or varus deformation of the tarsometatarsal region exists.

BIBLIOGRAPHY

1. Beardsley S, Schrader SC: Treatment of dogs with wounds of the limbs caused by shearing forces. *J Am Vet Med Assoc* 207:1071-1075, 1995.
2. Boemo CM: Injuries of the metacarpus and metatarsus. In Bloomberg MS, Dee JF, editors: *Canine sports medicine and surgery*, Philadelphia, 1998, W.B. Saunders, pp 150-164.
3. Diamond DW, Besso J: Evaluation of joint stabilization for treatment of shearing injuries of the tarsus in 20 dogs. *J Am Hosp Assoc* 35:147-153, 1999.

4. Dyce J, Whitelock RG: Arthrodesis of the tarsometatarsal joint using a laterally applied plate in 10 dogs. *J Sm Anim Pract* 39:19-23, 1998.
5. McCartney WT, Carmichael S: Talar neck fractures in 5 cats. *J Sm Anim Pract* 41:204-206, 2000.
6. Muir P, Norris JL: Tarsometatarsal subluxation in dogs: Partial arthrodesis by plate fixation. *J Am Anim Hosp Assoc* 35:155-162, 1999.
7. Piermatte DL, Flo GL: *Handbook of small animal orthopedics and fracture repair*, ed 3., Philadelphia, 1997, W.B. Saunders, pp 607-658.
9. Schmökel HG, Ehrismann G: Surgical treatment of talocrural luxation in 9 cats. *Vet Comp Orthop Traumatol* 14:46-50, 2001.

72. PHYSEAL FRACTURES

Randy J. Boudrieau, D.V.M., Dip. A.C.V.S.

1. What are the basic principles of treatment for physeal fractures?

- Preservation of the blood supply
- Accurate anatomic reduction
- Stable skeletal fixation

2. What are the primary concerns with a physeal fracture?

Prevention of angular deformities and limb shortening. Client communication is critical so that potential long-term problems are anticipated because 100% success is unlikely. A reasonable expectation must be proposed so that appropriate corrective surgery may be performed to prevent or treat a leg deformity or shortening.

3. How does longitudinal bone growth occur?

By endochondral ossification (the process by which cartilage is resorbed and replaced by bone).

4. Discuss the anatomic basis of endochondral ossification at the physis or growth plate.

The physis is traditionally divided into four zones:

1. Reserve zone—located adjacent to the epiphysis and composed of scattered chondrocytes and abundant cartilage matrix. Random cell division and matrix production occur in this zone.
2. Proliferating zone—chondrocyte division occurs in a linear fashion (cells closest to the epiphysis, at the base of each cell column, are true germinal cells of the physis). Cellular division occurs in columns extending away from the epiphysis. Additionally, these cells change shape from round or oval to broad and flat as they move away from the epiphysis; matrix production is maximum.
3. Hypertrophic zone—the flattened chondrocytes gradually enlarge to a more cuboidal shape (8× increase in volume). There is a corresponding decrease in the amount of matrix surrounding these cells; biochemical changes begin to occur in the matrix that prepare it for subsequent calcification.
4. Provisional calcification zone—seeding of the matrix with amorphous calcium phosphate leads to hydroxyapatite crystal formation and subsequent calcification of the longitudinal septa of the matrix. The cartilage matrix calcification provides a template for subsequent vascular invasion and a scaffold for bone deposition from the metaphysis or

formation of the primary spongiosa (woven bone). The primary spongiosa consequently undergoes further remodeling to secondary spongiosa (lamellar bone). The latter becomes the trabecular architecture of the metaphysis and gradually becomes the more dense cortical bone of the diaphysis.

5. Describe the blood supply to both sides of the physis.

The epiphysis and the metaphysis are supplied separately. The epiphyseal vessels supply the nutritional needs to the reserve and proliferative zones of the physis. The metaphysis is supplied by the metaphyseal vessels and their anastomosis with the terminal branches of the medullary circulation (originating from the nutrient artery). The metaphyseal vessels provide the access for subsequent ossification of the calcification zone and the primary spongiosa.

6. Why should one care about the anatomic configuration of the physis and its blood supply?

Understanding the anatomy helps delineate fracture location through the physis and determines prognosis (continued or arrested growth, shortened limb or angular deformity). Interruption of the epiphyseal blood supply results in necrosis of the germinal cells and cessation of growth (irreversible); interruption of the metaphyseal blood supply results in a temporary cessation of ossification, which resumes once the blood supply is restored (reversible).

7. Where is fracture through the physis most likely to occur?

The cartilaginous physis is weaker than surrounding bone and ligaments, making it most susceptible to injury. The weakest area of the physis is the junction between the hypertrophic and proliferative zones. The hypertrophic zone has the largest difference of cell-to-matrix ratio that weakens its structure. There is a difference in mechanical or material properties at this level between these two zones that results in an area of stress concentration. The result is a fracture that occurs through the hypertrophic zone.

8. Why is the specific fracture location in the physis significant?

A fracture through the hypertrophic zone does not affect the reserve or proliferating zones, preserving proliferation of the germinal cells, which permits further longitudinal bone growth.

9. Does knowledge of the anatomy and vascular supply have any bearing on the Salter-Harris classification of physeal fractures?

Yes. It helps to determine the prognosis or potential for remaining longitudinal bone growth.

10. What is the Salter-Harris classification scheme?

Classification of physeal fractures based on anatomic location and correlated with prognosis.

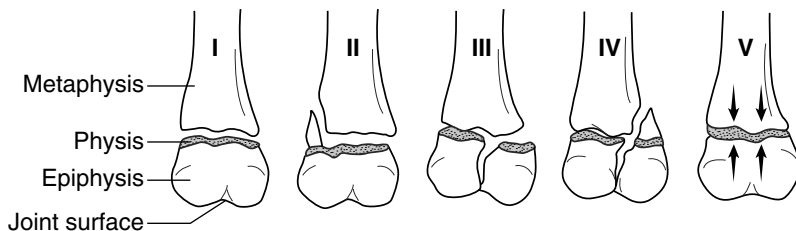


Figure 72-1

11. Describe the types of Salter-Harris fractures.

- Type I—fracture or separation through the physis.
- Type II—fracture or separation through a portion of the physis and metaphysis.
- Type III—fracture or separation through a portion of the physis and epiphysis (intraarticular).
- Type IV—fracture or separation through a portion of the physis, metaphysis, and epiphysis (intraarticular)
- Type V—a crushing injury of the physis.

12. Where are the most common physeal fracture locations for each of the individual Salter-Harris categories?

TYPE	LOCATION
I	Femoral head (capital physis)
II	Distal femur
III	Proximal tibia
IV	Distal humerus
V	Distal ulna

13. Is there a Salter-Harris type VI fracture?

Salter and Harris did not originally describe this fracture classification; in a subsequent publication, they added it as a variant of the Salter-Harris type V fracture. In this instance, trauma to the physis results in some bridging of new bone across one side of the growth plate (effectively resulting in cessation of growth in that area and an angular or rotational deformity). An example of iatrogenic trauma, which can cause this to occur, is with the use of a large-diameter pin to stabilize (bridge) the physis.

14. What is the prognosis for continued longitudinal bone growth based on each of the Salter-Harris classifications from type I to V?

The best prognosis (potential for continued longitudinal bone growth) is for a type I fracture. There is a progression of worsening prognosis from type I to V, with a type V fracture resulting in a cessation of physeal growth.

15. Does this mean that a type I or II fracture always has a good prognosis compared with a type III or IV fracture?

No. The Salter-Harris classification does not take into consideration the specific bone involved or location of the fracture (e.g., proximal versus distal femur). The age of the animal and remaining growth potential of the bone involved also are critical.

In general, types I and II fractures have a better prognosis than types III and IV fractures. The latter fracture types may have damage to a portion of the germinal cells and consequently may have cessation of growth in a portion of the physis, resulting in an angular deformity. There is an intraarticular component that may result in the subsequent development of degenerative joint disease (DJD). Type V fractures, because they are crushing injuries to the physis and by definition affect the germinal cells, result in cessation of growth and have the poorest prognosis.

16. What is the contribution of the blood supply to the prognosis for continued longitudinal bone growth?

Despite the proposed prognosis based on the Salter-Harris classification, damage to either the epiphyseal or the metaphyseal blood supply also affects continued growth. A traumatic event

sufficient to cause a fracture through the physis also is likely to cause damage to the supplying vasculature—resulting in an irreversible injury to the germinal cells. The germinal cells undergo necrosis as a result of this interruption of the blood supply with subsequent cessation of growth. This vascular injury may occur as a result of the initial trauma or the subsequent surgical intervention to stabilize the fracture.

17. Discuss the effect of fracture location on prognosis.

The best example is the comparison of proximal (type I) and distal physeal injury (type II) of the femur. In cases with significant remaining growth, the proximal femoral physeal injury has the worse prognosis because of intracapsular vascular injury. Displacement of this physis causes an interruption of the epiphyseal blood supply. Necrosis of the germinal cell layer occurs, and growth arrest invariably results. The end result (depending on remaining growth potential) is a shortened femoral neck, coxofemoral joint laxity with subluxation, and the eventual development of degenerative joint disease (DJD). Alternatively, the distal femoral epiphysis receives its blood supply extracapsularly. The blood supply enters the epiphysis directly and may be spared when displacement of the physis occurs, and the potential for longitudinal bone growth may be preserved.

18. What is the significance of patient age at the time of trauma?

A younger animal has a longer period of growth remaining and the greater potential to have a significant problem related to a short limb or an angular deformity. A puppy with a type I proximal femoral physeal fracture at 3–4 months of age has significant growth remaining, and injury causes cessation of femoral neck growth, resulting in subluxation of the femoral head and development of DJD. If the same fracture occurs by 7 months of age, 95% of femoral neck growth has occurred, and subsequent DJD problems are unlikely. With distal femoral physeal fractures, injuries after 5 months of age do not cause clinically significant limb shortening because 80% of longitudinal bone growth has already been achieved.

19. How might the age of the animal, and the relationship to its final adult size, make a difference with the prognosis?

Smaller breeds of dogs arrive at their adult height relatively sooner than larger breeds; the same physeal fracture in a chihuahua, as compared with a Great Dane, at 5 months of age has a markedly different outcome.

20. Why does limb shortening, in which only 80% of bone length is achieved, not result in a clinical problem?

Lack of functional impairment has to do with the flexed limb stance of dogs and cats. A compensatory increase in the stance angles of the adjacent joints eliminates this length discrepancy.

21. Does the specific bone in which trauma occurs make a difference regarding prognosis?

Yes. In contrast to the femur, the proximal and distal humeral physes close at approximately 10–12 and 6–7 months. The latter helps to explain why, despite a Salter-Harris type IV classification of most distal humeral fractures in young dogs, there is a good prognosis for return to function. The best example is the difference between single versus paired bones; the classic example is the radius and ulna paired bone system.

22. What is significant about the paired bone system of the radius and ulna?

The differential rates of growth that occur at each end of the respective bones: The radius and ulna must grow longitudinally and in concert with each other. The proximal and distal radial physes account for 40% and 60% of longitudinal bone growth, respectively. The proximal and distal ulnar physes account for 10–15% and 80–85% of the longitudinal bone growth, respectively. Fractures to any of these physes that result in cessation of physeal growth in any single location result in angular

limb deformities because of the constraint now present from the bone no longer keeping pace with continued growth of the remaining physes (the other bone in this paired system).

23. Why is the distal ulnar physis most often affected with a type V fracture?

A shearing force to the distal radius and ulna results in compression to the distal ulnar physis because of its conical shape, causing a crushing injury, or a type V fracture. The same shearing forces to the distal radius usually results in a fracture through the hypertrophic zone, or a type I fracture. The end result is distal ulnar growth arrest only.

24. Does a single bone growth arrest result in angular limb deformities?

Rarely, unless the growth arrest affects only a portion of the physis.

25. Does the paired bone combination of the tibia and fibula result in angular limb deformities?

Rarely.

26. What is the overall prognosis for an animal with a physal fracture?

In general, a guarded prognosis should be given for all fractures of a physis, regardless of the Salter-Harris classification, because there are many factors that contribute to the ultimate success or failure of treatment. If the animal has minimal growth potential remaining, the prognosis is quite good provided that accurate fracture repair (anatomic reduction and stable fixation) is obtained.

27. What are the effects of the fixation devices on continued physal growth?

Fixation devices that bridge the physis, such as an external skeletal fixator or a plate and screws, prevent further longitudinal bone growth. Implants that cross the physis directly (pins and screws) also can cause damage to the physis in the area of their penetration. The threads of a screw (or a threaded pin) can engage in the cartilage and prevent continued longitudinal growth. Smooth pins allow the proliferating cartilage to slide along the surface of the pin. Pins placed perpendicular to the physis have less of an effect on continued growth than pins placed obliquely. Small-diameter pins placed at an oblique angle (cross-pins) do not impede growth if an acute angle with the long axis of the bone is maintained.

BIBLIOGRAPHY

1. Johnson AL: Correction of radial and ulnar growth deformities resulting from premature physal closure. In Bojrab MJ, editor: *Current techniques in veterinary surgery*, ed 4, Philadelphia, 1998, Lea & Febiger, pp 1094-1101.
2. Piermattei DL, Flo GL: Treatment of premature physal growth arrest. In Piermattei DL, Flo GL, editors: *Handbook of small animal orthopedics and fracture repair*, ed 3., Philadelphia, 1997, W.B. Saunders, pp 689-712.
3. Salter RB, Harris WR: Injuries involving the epiphyseal plate. *J Bone Joint Surg Am* 45:587-622, 1963.

73. ORTHOPEDIC COMPLICATIONS

Joseph Harari, M.S., D.V.M., Dip. A.C.V.S.

1. What is a surgical complication?

A secondary condition developing during treatment of a primary disease. A complication appears unexpectedly and causes a change in existing plans, methods, or attitudes. Complications arise as a consequence of failure in following established guidelines and principles.

2. What is the goal of orthopedic repairs?

A rapid return of limb functions, similar to the preoperative or normal state, based on early rigid internal or external fixation, bone alignment, and preservation of periosteal soft tissues.

3. What are common complications of fracture fixation?

Abnormal limb function or disuse resulting from:

- Inappropriate bone union
- Implant failure
- Infection
- Soft-tissue compromise
- Neurovascular damage
- Degenerative osteoarthritis (articular fractures)
- Growth arrest (physeal fractures)

4. Define inappropriate bone unions (healing).

- Delayed unions are due to instability, infection, avascularity, and tissue atrophy.
- Nonunions never achieve healing because of mechanical instability or lack of osteogenesis.
- Malunions produce shortened, angular, or rotational bone deformations.

5. What is an elephant's foot callus?

A radiographic diagnosis of a nonunion characterized by abundant (hypertrophic) callus associated with inadequate fracture stabilization.

6. What is a horse's hoof callus?

A radiographic diagnosis of a nonunion characterized by mild callus, bone resorption under a plate, and screw or plate failure associated with inefficient fracture stabilization.

7. Define a pseudarthrosis.

Formation of false joint in a delayed union or nonunion characterized by fibrous union of bone ends bathed in synovial-like (serum) fluid and surrounded by a fibrous joint capsule-like structure; motion is present at the fracture site.

8. What is the difference between oligotrophic and atrophic fracture healing?

Oligotrophic nonunions have biologic activity (vascular fibrous tissue), whereas atrophic nonunions lack tissue viability.

9. How are inappropriate unions treated?

Based on the underlying causes of the lesion:

- Implant removal or replacement—restabilization

- Autogenous cancellous bone grafting—osteogenesis
- Antibiotic therapy—systemic or sustained local delivery
- Bone débridement—resect necrotic bone, open medullary cavity
- Z-plasties—overcome contractures
- Physical therapy—restore limb function
- Arthrodesis—salvage modified limb function
- Amputation—adequate quality of life

10. Why do implants fail?

- Misapplication and inability to counteract distractive fracture site forces (compression, tension, bending, rotation).
- Normal cycling or fatigue failures of the metals over time.

11. List specific complications of plates and screws.

- Inappropriate size selection leading to breakage (bone, implant) or stress protection and weakening of bone (too large, stiff implant)
- Inadequate load sharing by bone or ancillary implants
- Malpositioned plate
- Inadequate screw fixation

12. What are specific complications of pins and wires?

- Inadequate placement, number, and size of the implants
- Inadequate stability
- Migration into neighboring joint

13. What are specific complications of interlocking nails?

Nail breakage at screw hole (proximal hole, distal fragment) resulting from undersized nail or proximity to fracture site.

14. List specific complications of external fixation.

- Pin tract sepsis—excessive pin and skin motion
- Fixator problems—configuration, pins, and clamps
- Soft tissue impalement—neurovascular elements, muscles, and tendons

15. List specific complications of external splintage.

- Inadequate stability or fracture reduction
- Soft tissue compromise causing sores and stiff joints
- Cast or splintage soiling and/or breakage

16. Define fracture disease.

Disuse atrophy of bone, cartilage, joint capsule, ligaments, and muscles secondary to excessive immobilization after fracture repair, trauma, or external splintage. Fracture disease is most frequently associated with inadequate repair of femoral fracture (quadriceps contracture) in young dogs or humeral condyle lesions. In the former, the hindlimb is held in extension, whereas in the latter, the forelimb is in a mildly flexed position.

17. How can fracture disease be avoided?

Rigid stabilization and rapid return to limb functions; temporary postoperative flexion (hindlimb) or extension (forelimb) bandages to counteract muscle contractions, followed by physical therapy.

18. Which neurovascular elements can be damaged with specific orthopedic conditions?

NEUROVASCULAR ELEMENT	ORTHOPEDIC CONDITIONS
Radial nerve	Humeral diaphyseal fractures, lateral approach
Sciatic nerve	Iliac shaft, acetabular fractures; femoral pinning by greater trochanter
Median artery	Interosseous branches skewered by external fixator pins
Caudal tibial artery	Skewered by external fixator pins
Brachial artery; median, ulnar, and musculocutaneous nerves	Medial approach to humeral shaft

19. How can complications be prevented?

- Avoid “getting by” in surgery and “giving it (suspected complication) some time” as a treatment.
- Follow established and accepted perioperative protocols.
- Preoperatively, warn clients of potential complications (if they arise, they are not an unexpected problem, but rather a treatable event wisely predicted by the surgeon).

BIBLIOGRAPHY

1. Martinez SA: Fracture management and bone healing. *Vet Clin North Am Sm Anim Pract* 29:1029-1274, 1999.
2. Newton CD: Fracture repair. In Lipowitz AJ, Caywood DD, editors: *Complications in small animal surgery*, Philadelphia, 1996, Williams & Wilkins, pp 563-599.
3. Olmstead ML: Fracture complications. *Vet Clin North Am Sm Anim Pract* 21:641-872, 1991.

74. GROWTH DEFORMITIES

Juan M. Marti, M.V.M., Dip. A.C.V.S.

1. Why do growth deformities most frequently affect the antebrachium?

Because of the paired bone system and the unique shape of the distal ulnar physis. Synchronous growth of the radius and ulna in the dog is essential for the development of a forelimb and requires normal functioning of the proximal and distal physes of the radius and ulna.

2. Which physis contributes the greatest percentage of bone length in the paired radius and ulnar system?

- The radius receives 40% of its length from the proximal physis and 60% from the distal physis.
- The ulna receives 85% of its length from the distal physis and 15% from the proximal physis.

3. At what age are dogs most susceptible to developing a curvature after premature physal closure?

Although variable and based on breed, growth accelerates rapidly during the fifth to seventh months and tapers off during the ninth to tenth months. Toy-breed dogs may be finished growing by 6 months of age, whereas giant-breed dogs can continue to grow to 10 and 11 months of age.

4. What unique anatomic shape of the distal ulnar physis is responsible for its frequent involvement in growth deformities in the dog?

The cone shape of the distal ulnar physis prevents physal separation during injury. Instead, forces applied to the limb cause a Salter-Harris type V crushing injury, which damages the physis and results in complete closure.

5. What are the sequela to premature closure of the distal ulnar physis?

- Shortening of the ulna
- Cranial bowing
- Carpal valgus angulation
- External rotation of the paw
- Shortening of the radius
- Varying amounts of elbow and carpal incongruity

6. How is premature closure of the distal ulnar physis diagnosed?

Premature closure of a physis is suspected after injury to the immature forelimb, or the dog may be presented with an obvious forelimb curvature. Radiographs are necessary for definitive diagnosis. Craniocaudal and lateral views of the affected forelimb are made. Each radiograph should include the radius, ulna, elbow, and carpus. Radiographs of the opposite normal limb serve as a control for determining the normal length of the radius and ulna and the normal anatomy of the forelimb. In early cases of premature closure of the distal ulnar physis, a discrepancy in ulnar lengths may be determined before there is obvious deformity of the forelimb. Measurements of bone length and angular limb deformity should be made from the radiographs to establish a pre-operative standard against which the results of treatment are compared.

7. Can curvature after a premature physal closure be prevented by splinting or casting the limb?

No. The restraining effect of a short bone with a prematurely closed physis on the growing bone with active physes is too strong to be overcome with a splint. Surgical treatment (osteotomy of the affected bone) is necessary to remove the restraint on physal growth of the paired bone and should be done as soon as possible in an immature dog with significant growth potential.

8. How is premature closure of the distal ulnar physis treated in the growing dog?

The goal of treatment is to regain unrestricted growth of the normal physes of the radius and ulna, which allows for maximal limb development and, in some cases, correction of the angular deformity. An ulnar osteotomy is used to release the constraint placed on the radius by the ulna and may be coupled with the placement of a free autogenous fat graft to prevent premature union of the ulnar segments.

9. For show dogs, can the results of ulnar osteotomy be guaranteed?

Prognosis for normal appearance and function is guarded. Much of the outcome depends on the growth potential of the radial physes. With favorable conditions, an animal may achieve normal length of the limb and some correction of valgus angulation. Rotational deformities are not corrected. Owners must be informed of the possibility that additional surgical procedures may be necessary for complete recovery.

10. What deformities occur with premature closure of the distal radial physis?

- Symmetric complete closure of the distal radial physis results in a shortened but straight radius, incongruity of the elbow, and a varus or no angulation of the carpus.
- The limb deformity seen with asymmetric or partial physal closure of the distal radius depends on the location of the closure. The most common is a caudal lateral closure of the physis, resulting in a valgus deformity of the carpus. The normal anatomy of the carpus may be disrupted.

11. How is partial premature closure of the distal radial physis treated in the growing dog?

The goal of treatment is to allow unrestricted growth of the normal portion of the distal radial physis. Tomographic examination or direct palpation by needles of the distal radial physis may help define the area of the physis that is closed and bridged with bone. The animal is treated with a resection of the bone-bridged area of the physis and placement of a free autogenous fat graft in the defect to prevent reestablishment of the bone bridge.

12. How is complete premature closure of the proximal or distal radial physis treated in the growing dog?

The goals of treatment are to allow unrestricted growth of the normal physes of the radius and ulna and to restore and maintain congruity of the elbow. A radial osteotomy and free autogenous fat graft is performed to allow continued growth of the ulna.

13. How effective are an osteotomy and fat graft if the radial and ulnar distal physes have closed and the immature dog has a significantly shortened forelimb?

An osteotomy and fat graft does not work for these patients. The preferred treatment is a radial and ulnar osteotomy and an external fixation, which allows continuous distraction of the bone ends. The circular fixator is best suited for controlled distraction to restore bone length and can be used to correct angular deformity simultaneously.

14. How is a radius curvus resulting from premature closure of the distal ulnar physis treated in the mature dog?

If the dog has not lost a significant amount of limb length, the goals of treatment are to correct angular and rotational deformities, while preserving as much length of the limb as possible during the corrective osteotomy procedure. The procedure most frequently used is the oblique radial and ulnar osteotomy with repositioning of the distal radial segment and stabilization with an external fixator. If there is significant loss of limb length, a circular fixator can be used to distract the bones after an acute corrective osteotomy. The circular fixator can also be used to correct angular deformities and lengthen the bone. Circular external fixation is a complex procedure and requires a trained surgeon along with attentive clients.

15. What are the priorities when treating a case of antebrachial growth deformities?

- Restoration of joint congruity (especially elbow)
- Correction of angular limb deformities
- Restoration of limb length

Dogs can function well with some remaining limb angulation and with significant limb length discrepancy, but the osteoarthritis that ensues if joint congruity is not restored limits return to function.

16. What is the prognosis for function and appearance after a corrective osteotomy?

Always guarded. Cosmetic appearance depends on success in restoring the normal alignment of the limb. Function is affected by any additional pathology, such as degenerative joint disease resulting from incongruent joints.

17. What techniques can be used to restore congruity of the elbow caused by premature closure of the radial or the ulnar physes?

An alternative approach, in dogs with minimal limb-length discrepancies, to treatment of incongruity of the elbow caused by premature closure of the radial physis is an oblique osteotomy of the proximal ulna above the interosseous ligament. A small Steinmann pin is inserted in the bone to maintain alignment of the ulna and prevent distraction by the pull of the triceps muscle. The dynamic (weight-bearing and muscular contractions) shortening of the ulna allows the radial head to make contact with the capitulum of the humerus.

Treatment for elbow congruity caused by premature closure of the distal ulnar physis with minimal limb-length discrepancy or angular deformity is a proximal ulnar osteotomy. A small intramedullary Steinmann pin is used to maintain alignment of the ulna. The dynamic distraction of the proximal ulna caused by the pull of the triceps muscles allows the olecranon to contact the distal humerus.

18. What is pes varus?

A distal tibia deformity described in dachshunds and associated with asymmetric closure of the distal physis.

19. How is pes varus treated?

Corrective osteotomy and external skeletal fixation of the tibia.

BIBLIOGRAPHY

1. Forell EB, Schwartz PD: Use of external skeletal fixation for treatment of angular deformity secondary to premature distal ulnar physal closure. *J Am Anim Hosp Assoc* 29:460-476, 1993.
2. Gilson SD, Piermattei DL, Schwartz PD: Treatment of humeroulnar subluxation with a dynamic proximal ulnar osteotomy. *Vet Surg* 18:114-122, 1989.
3. Johnson AL: Correction of radial and ulnar growth deformities resulting from premature physal closure. In Bojrab MJ, editor: *Current techniques in small animal surgery*, ed 4, Baltimore, 1998, Williams & Wilkins, pp 1094-1101.
4. Johnson SG, Hulse DA: Corrective osteotomy for pes varus in the dachshund. *Vet Surg* 18:373-379, 1989.
5. Marcellin-Little DJ, Ferretti A, Roe SC, et al: Hinged Ilizarov external fixator for correction of antebrachial deformity. *Vet Surg* 27:231-245, 1998.
6. Salter RB, Harris WR: Injuries involving the epiphyseal plate. *J Bone Joint Surg* 45:587-622, 1963.
7. Shields Henney LH, Gambardella PC: Partial ulnar ostectomy for treatment of premature closure of the proximal and distal radial physes in the dog. *J Am Anim Hosp Assoc* 26:183-188, 1990.
8. Stallings JT, Lewis DD, Welch R, et al: An introduction to distraction osteogenesis and the principles of the Ilizarov method. *Vet Clin Orthop Traumatol* 11:59-67, 1998.

75. BONE GRAFTING

Katherine L. Wells, D.V.M., M.S.

1. List the most common types of bone grafts.

- Cancellous
- Cortical
- Corticocancellous

2. List the properties of bone grafts and discuss these properties.

- Osteogenesis
- Osteoinduction
- Osteoconduction
- Mechanical support

Osteogenesis is the formation of bone by living cells. The cells may come either from a transfer or from pluripotential cells of the host. Osteoinduction is the process whereby host mesenchymal cells differentiate to form bone. Bioactive factors stimulate osteoblasts, osteoclasts, endothelial cells, fibroblasts, and a variety of other cells to form new bone. Osteoconduction is the process whereby a template is provided for ingrowth of new host bone. Osteoconduction is

characterized by ingrowth of capillaries, perivascular tissues, and osteoprogenitor cells from the recipient bed that leads to bone formation. Lastly, depending on the type of graft, it can provide varying degrees of mechanical support.

3. List bone graft types based on their origin.

- Autograft—bone transferred from a donor site to a recipient site in the same individual
- Allograft—bone transferred from one individual to another of the same species
- Xenograft—bone transferred between species

4. What is bone morphogenic protein?

Bone morphogenic protein (BMP) is an osteoinductive polypeptide found in bone. It promotes bone formation by inducing the transformation of recipient perivascular mesenchymal cells to chondroblasts, which produce bone by endochondral ossification.

5. List common sources for autogenous cancellous bone graft in veterinary patients.

- Proximal humerus
- Proximal tibia
- Iliac wing
- Subtrochanter of femur

6. Describe how to harvest a cancellous autograft.

The proximal humerus and tibia usually contain quantities sufficient for most applications. The site is aseptically prepared at the same time the patient is being prepared for surgery. The harvest is performed after completion of the primary surgery. A small incision is made over the selected location and cortical penetration is performed using a drill bit or Steinmann pin. A bone curette is used to harvest the cancellous bone. Once the bone has been harvested, routine closure of the soft tissues can be performed.

7. How should a cancellous autograft be stored prior to use?

The graft should be placed in a bloody sponge or sterile bowl containing blood. Cancellous grafts should not be stored in saline or antibiotics and need to be clearly marked on the operating table to avoid inadvertent disposal.

8. Describe differences between an autogenous cancellous bone graft and an allograft.

Autogenous cancellous bone grafts are the most commonly used grafts in veterinary medicine. These grafts are collected surgically and several different sites are available. The collection procedure may increase surgical anesthetic time, risk of infection (rare), and intraoperative blood loss (rare). In addition, adequate quantities may not be available or may necessitate multiple donor sites, which could result in unacceptable patient morbidity. Autogenous grafts provide viable cells, promote rapid healing, and eliminate histocompatibility problems. Allografts elicit a greater immune response because of foreign cellular antigens of the allograft and the reaction of the host immune system. Donor screening and tissue processing can be expensive and labor intensive. Allografts have a limited shelf life, and bone banking is impractical for most veterinary practices. Commercial availability of allografts offers greater opportunities for veterinary surgeons.

9. What is demineralized bone matrix?

Demineralized bone matrix is prepared by extracting the mineral component from bone. Removal of the mineral component and acid-soluble proteins isolates acid-resistant bone morphogenic proteins and other growth factors, which remain in the matrix and induce bone formation. It is quickly revascularized (osteoconductive) and moderately osteoinductive (due to bone morphogenic proteins), but offers no structural support. It is usually prepared as a coarse powder, which increases surface contact area with the recipient tissue. If kept at room temperature for

more than 24 hours, it becomes biologically inactive. This product is used in humans to fill non-weight bearing gaps, for arthrodesis, for periodontal and maxillofacial reconstructive surgery to replace alveolar bone and to provide bony contour. Osteoinductive properties may be inactivated when it is implanted with common orthopedic substances such as polymethylmethacrylate.

10. Describe bone healing with an autogenous cancellous bone graft.

Hematoma formation occurs in the initial phase with inflammation and some cell death. Vascular buds invade the graft in conjunction with plasma cells, lymphocytes, and monocytes. Trabecular bone is lined by osteogenic cells derived from mesenchymal cell differentiation. Osteoblasts deposit osteoid and eventually become mineralized to form bone. Osteoclasts resorb necrotic bone while hematopoietic bone marrow elements accumulate within the remodeled graft. Once the graft has been completely resorbed, the new host bone is remodeled into cortical bone in response to mechanical forces applied to the graft. Osteoconduction can last up to several months. Mechanical strengthening is the final phase. Resorption and replacement take place so rapidly with autogenous cancellous grafts that mechanical strengthening usually does not occur.

11. List methods used to sterilize allografts.

- Gamma irradiation—more effective than ethylene oxide; may effect osteoinductive and biomechanical properties.
- Ethylene oxide—room temperature storage is possible; may affect the mechanical strength and incorporation of cortical allografts.

12. Do repeat freeze-thaw cycles affect biomechanical properties of canine cortical bone?

Yes, there is a significant decrease in destructive torsional strain with repeated freezing. Maintaining water content of bone is a principal factor in preserving its biomechanical properties. As bone dehydrates, it becomes stiffer and more brittle. At freezing temperatures above -28°C , ice crystals forming within the bone may expand and cause structural damage. Unless efforts are made to ensure proper hydration, repeated freezing will alter the mechanical properties of canine cortical bone.

13. List indications for each bone graft technique.

- Autogenous cancellous graft: This graft is chosen when rapid bone formation is desired. It is also used when optimal healing is not anticipated (delayed union, nonunion, geriatric patients, cortical defects) or to promote bone formation in infected fractures.
- Cortical bone autograft: The most common use of this graft is the transplantation of a rib to form a segmental strut for mandibular fractures. Harvest of the autograft (ribs, ilial wing, distal ulna, fibula) is done during fracture repair, and the graft is incorporated into the graft as a segmental graft or sliding only graft. They are usually held in place with the same implant used to stabilize the fracture.
- Cortical bone allograft: These are available commercially or can be harvested and transplanted immediately. These are most commonly used for limb-sparing procedures but can be used in comminuted fracture repair, bone lengthening, and delayed union/nonunions.

14. Describe harvesting of cortical allografts.

Cortical allografts are used whenever mechanical strength is needed during fracture healing. Donor site (rib, ilial wing, distal ulna/fibula) should not adversely affect limb function. Absolute aseptic surgical technique is required. Donors are placed under anesthesia and a standard approach to the selected bone is used. An oscillating bone saw is used to cut the bone. The graft is stripped of all soft tissue attachments and the medullary contents are removed. The medullary cavity is cultured and the graft is placed in a sterile container. The graft should be marked indicating left or right, with the name of the bone, segment of bone, date of harvesting, and donor

identification. The container and the graft are immediately placed in a freezer with a temperature of -20°C . These grafts can be stored for up to 1 year.

15. How are cortical allografts incorporated into fracture sites?

Fracture healing with cortical allografts consists of filling host-graft interfaces with bone, followed by graft vascularization, graft resorption, and graft replacement with host bone. Host-graft interfaces heal within 1 to 3 months, but graft remodeling can take months to years.

16. Describe radiographic healing of cortical allografts.

Host-graft interfaces initially fill with cancellous bone. As resorption and remodeling proceed from host-graft interfaces toward the graft center, grafts change from cortical structures to porous, cancellous bone. With time, the cancellous bone remodels into cortical bone. Plate removal should not be considered until definitive radiographic evidence of remodeling of the entire graft is noted.

17. How do you determine the time of plate removal in cortical allograft placement?

Plate removal should not be considered until definitive radiographic evidence of remodeling of the entire graft is noted. Waiting 18 to 36 months after implantation is generally recommended; although most bone plates are never removed.

18. List factors that affect successful outcome of cortical bone allograft implantation.

- Correct sizing
- Resolution/control of infection
- Good graft-host contact and stability
- Rigid internal fixation
- Use of cancellous bone autograft

19. List complications associated with cortical allografts.

- Infection—due to contamination
- Graft rejection—rare
- Failure of fracture repair—surgical errors
- Graft fracture—following implant removal

20. Discuss the preferred form of preservation for cortical allografts.

Freezing is preferred, although fresh-frozen cortical allografts are most commonly used in humans. Freezing is more convenient for storage, reduction of disease transmission, and reduction of immunogenicity. Freeze-drying cortical bone does provide a longer shelf life (at -70°C , 5 years can be expected), but can drastically weaken the mechanical properties.

21. List physical forms of allograft material that are available.

- Powder—may have better availability of bioactive proteins with faster vascularization and incorporation than other forms
- Particulate—larger particles and easier to handle
- Chips—moldable; provides cancellous scaffolding for osteoconduction
- Cortical sections/struts—used to fill defect or as an onlay, inlay, or stent for further mechanical support and osteoconduction
- Blocks/wedges—for mechanical support and incorporation as strut or inlay graft in spinal fixation
- Cortical section—used as an anatomic mechanical replacement of bone loss secondary to trauma or neoplasia.

22. Can FeLV-infected cats be used as donors for cortical allografts?

Allografts collected from FeLV-infected cats and sterilized with 98% glycerol solution still transmitted the retrovirus to recipients. Allografts sterilized with ethylene oxide did not transmit the retrovirus because of denaturation of DNA. Quantities of provirus in ethylene oxide-treated donor bone grafts were reduced (but not eliminated), indicating that these grafts may be a viable option for donor allografts.

23. What is an onlay graft?

An onlay graft is a cortical section of bone placed on the periosteal surface for additional support in fracture repair and arthrodesis. They have osteoinductive and osteoconductive properties and incorporate over time.

24. List future options for bone grafts.

- Growth mediators—these are osteoinductive
- Bone substitutes (synthetic implants)—these are osteoconductive
- Bone marrow transfer
- Vascularized bone transfer
- Ceramics—coralline is porous hydroxyapatites derived from the calcium carbonate structure of sea coral
- Composite graft—combination of materials including both osteoconductive matrix and an osteogenic or osteoinductive material (bovine collagen and calcium ceramic combination)

BIBLIOGRAPHY

1. Boutros CP, Trout DR, Kasra M, et al: The effect of repeated freeze-thaw cycles on the biomechanical properties of canine cortical bone. *Vet Comp Orthop Traumatol* 13:59-64, 2000.
2. Coranado GS, Swenson CL, Martinez SA, et al: Effects of a 98% solution of glycerol or sterilization with ethylene oxide on FeLV in bone allografts and effects on bone incorporation of allografts in cats. *Am J Vet Res* 61:665-671, 2000.
3. Fitch R, Kerwin S, Sinibaldi KR, et al: Bone autografts and allografts in dogs. *Comp Contin Educ Pract Vet* 19: 558-575, 1997.
4. Hulse DA, Johnson AL: Fundamentals of orthopedic surgery and fracture management. In Fossum TW, editor: *Small animal surgery*, ed 2, St Louis, 2002, Mosby, pp 821-893.
5. Sinibaldi KR: Bone grafting principles and techniques. In Bojrab MJ, editor: *Current techniques in small animal surgery*, ed 4, Baltimore, 1998, Williams & Wilkins, pp 901-907.

76. DEVELOPMENTAL BONE DISEASE

Joseph Harari, M.S., D.V.M., Dip. A.C.V.S.

1. What are developmental disorders of bone?

Conditions unrelated to trauma, infection, or immune-mediated causes but rather associated with abnormal growth in immature animals; conditions may be present at birth (congenital) or have a genetic basis (hereditary).

2. List some common skeletal developmental diseases described in dogs.

In decreasing frequency based on the National Veterinary Medical Data Base System (1980-1989):

- Hip dysplasia

- Osteochondrosis
- Patella luxation
- Panosteitis

3. List some of the less common developmental diseases in dogs.

- Craniomandibular osteopathy
- Hypertrophic osteodystrophy
- Osteochondromatosis
- Elbow dysplasia
- Retained ulnar cartilage cores

4. What is meant by the term dysplasia?

From the Greek *dys* (abnormal) and *plassein* (to form), meaning abnormality of development.

5. Define panosteitis.

A spontaneous, self-limiting, painful condition of the diaphyses and metaphyses of long bones in young, rapidly growing large or giant breeds of dogs.

6. Describe the pathophysiology of panosteitis.

Fatty degeneration of the bone marrow is followed by cellular proliferation and osteoid production. Vascular congestion secondary to osteoid synthesis leads to endosteal and periosteal reactions, subsequent bone resorption, and reestablishment of normal vascularity and adipose tissue.

7. List some pathognomonic features of panosteitis.

- Multiple limb pain
- Pyrexia, depression, and anorexia
- Increased intramedullary, multifocal densities identified in radiographs of long bones

8. What does the term pathognomonic mean?

From the Greek *patho* (disease) and *gnomonikos* (fit to give judgment), meaning distinct characteristics of a particular disease.

9. What are the recommended treatments for panosteitis?

Antiinflammatory “analgesic” (carprofen, etodolac deracoxib, aspirin) therapy and supportive care during periods of discomfort. The disease is self-limiting with complete recovery by 1 to 2 years of age.

10. Are glucocorticosteroids or vitamin C useful in treating panosteitis?

No.

11. What is craniomandibular osteopathy?

A proliferative hereditary disease of the mandible and tympanic bullae seen in young terriers exhibiting oral discomfort.

12. What is the pathophysiologic basis for the condition?

Bilateral resorption of lamellar bone and replacement by woven (immature) bone along endosteal and periosteal surfaces occurring in cyclic phases during growth.

13. How is this condition diagnosed?

- Signalment
- Clinical signs
- Radiographic features of bone proliferation

14. What are the treatments for craniomandibular osteopathy?

Symptomatic therapy to alleviate discomfort, soft diet, pharyngostomy, esophagostomy, or gastrostomy intubation to maintain normal nutritional status. The condition is self-limiting by 12 months of age (skeletal maturity).

15. Define hypertrophic osteodystrophy (HOD).

A painful, debilitating disturbance of metaphyseal bone in the long bones of young large and giant breeds of dogs.

16. Describe the pathophysiology of HOD.

An unknown cause of metaphyseal blood supply disruption leads to failure in ossification, bone necrosis, microfractures, and inflammation as well as periosteal new bone formation.

17. How is HOD recognized?

- Signalment
- Lameness
- Swollen metaphyseal regions of bones
- Radiographic changes of metaphyseal lucency and circumferential periosteal new bone formation

18. How is HOD treated?

Correction of dietary imbalances and cessation of any vitamin or mineral supplementation; analgesic and supportive fluid and nutritional treatments and padded kennels

19. What is the prognosis for HOD?

Mildly or moderately affected animals recover from the episodic nature of the condition; severely compromised patients have a guarded prognosis—intensive care and subsequent surgery to correct limb deformation may be required.

20. Define osteochondromatosis.

Also termed multiple cartilaginous exostoses, this condition is characterized by multiple ossified protuberances arising from the metaphyseal cortical surfaces of long bones, vertebrae, or ribs. An unusual tracheal osteochondromatosis in Alaskan malamutes has also been reported.

21. What is the difference between dogs and cats having this condition?

- In dogs, the disease may be familial and the ossified nodules cease growth at skeletal maturity.
- In cats, the condition may be a viral-associated (sarcoma) malignant transformation.

22. How is osteochondromatosis diagnosed?

Palpation of multiple, nonpainful, firm swellings and radiography revealing multiple pedunculated or sessile excrescences arising from bone surfaces.

23. What are the treatments for osteochondromatosis?

- Surgical excision if masses produce pain or dysfunction
- Neutering of dogs
- Monitoring and treating for signs of FeLV in cats

24. What is the prognosis for osteochondromatosis?

Good in dogs if the extent of the lesions are limited; in cats, it may be guarded and based on FeLV status.

25. What are retained ulnar cartilage cores?

An uncommon and variably painful lesion of the distal ulnar physes of young large and giant dogs.

26. Describe the pathophysiology of osteochondromatosis.

An unknown factor delays endochondral ossification in the distal ulnar physes, leading to ulnar growth arrest and restraint of radial development.

27. How is the condition diagnosed?

Clinical signs of angular limb deformity not associated with trauma, in young large dogs; radiography reveals radiolucent cartilage cases in the center of the physis and extending proximally into the metaphysis.

28. What are the treatments for retained ulnar cartilage cores?

- Cessation of any nutritional supplementation and feeding of a balanced diet.
- Partial ulnar ostectomy and fat grafting to reduce constraint on ulnar and radial growth.
- In mature patients, corrective radial osteotomy may be necessary to treat angular limb deformity.

29. What is the prognosis for retained ulnar cartilage cores?

Variable; based on severity of the condition.

30. What is elbow dysplasia?

Abnormal development of the elbow joint associated with:

- Traumatic physeal closures of the radius or ulna
- Hereditary disproportionate radial and ulnar growth in chondrodysplastic breeds
- Congenital lateral luxation in small breeds

31. List some chondrodysplastic breeds.

- Bulldog
- Pug
- Dachshund
- Beagle
- Welsh corgi
- Basset hound

32. How is disproportionate (nontraumatic) radial and ulnar growth treated?

- Neutering and cessation of breeding in chondrodysplastic dogs
- Nothing if asymptomatic
- Corrective osteotomies of the radius and ulna to restore (if possible) congruity of the elbow joint

33. List some corrective osteotomy procedures.

- Proximal dynamic ulnar osteotomy or ostectomy
- Radial osteotomy or ostectomy with or without distraction
- Distal ulnar ostectomy and fat grafting

34. What is the prognosis after surgery?

Variable; based on the severity of the condition and success in restoring congruity to a malformed joint.

35. What is the surgical treatment for congenital elbow luxation?

Temporary pinning of the proximal ulna to the humerus to reduce the luxation and overcome aplasia of the medial collateral ligament, hypoplasia of the proximal ulna processes, and a shallow humeral trochlear notch.

36. What is the prognosis?

Variable, based on the degree of malformations and ability to reduce the luxation.

37. What is Scottish fold osteodystrophy?

Skeletal malformations of the vertebrae and fore and hind paws, along with exostoses of the distal aspect of the extremities in this breed of cats. The condition is heritable and characterized by disturbed physal ossification and actual secondary centers entrapping soft tissue structures.

38. What are the treatments for this condition?

- Neutering
- Breeding these cats only with straight-eared cats
- Exostectomy
- Arthrodesis

39. What is the prognosis?

Variable; based on severity of osteodystrophic changes. Regrowth of exostoses can occur.

40. What is Legg-Calvé-Perthes disease?

Aseptic (or avascular) necrosis of the femoral head seen in young small breeds of dogs; may be heritable in Manchester terriers. Named after three physicians (**Arthur Legg** in Boston, **Jacques Calvé** in France, and **Georg Clemens Perthes** in Germany), who independently described the condition in 1910.

41. Describe the pathophysiologic basis for the condition.

Vascular insult (unknown cause) to the proximal femoral epiphyseal and physal bone leading to necrosis, revascularization, resorption, and remodeling with subsequent collapse of the head and neck when normally loaded.

42. List some pathognomonic clinical features of Legg-Calvé-Perthes disease.

- Unilateral or bilateral hip joint-associated lameness in young small dogs
- Good recovery after femoral head and neck excision and physical therapy

43. What are some confounding clinical features of Legg-Calvé-Perthes disease?

- The affected joints are dysplastic in the general sense of the term but not similar to the large dog disease.
- Patellar function needs to be evaluated in these patients.
- The debate between simultaneous or staged bilateral surgeries remains eternal.

BIBLIOGRAPHY

1. Beck JA, Simpson DJ: Surgical management of osteochondromatosis affecting the vertebrae and trachea in an Alaskan malamute. *Aust Vet J* 177:21-23, 1999.
2. Bojrab MJ: *Disease mechanisms in small animal surgery*, ed 3, Philadelphia, 1993, Lea & Febiger, pp 804-807, 821-833, 858-864, 892-899.
3. Harari J: Diseases of bone. In Morgan RV, editor: *Handbook of small animal practice*, ed 4, Philadelphia, 2003, W.B. Saunders, pp 790-794.
4. Jacobsen LS, Kirberger RM: Canine multiple cartilaginous exostoses. *J Am Anim Hosp Assoc* 32:45-51, 1996.

5. Lewis DD, McCarthy RJ: Diagnosis of common developmental orthopedic conditions in canine pediatric patients. *Comp Contin Educ Pract Vet* 14:287-298, 1992.
6. Matthews KG, Koblik PD: Resolution of lameness associated with Scottish fold osteodystrophy following bilateral osteotomies and pantarsal arthrodesis. *J Am Anim Hosp Assoc* 31:280-288, 1995.
7. Morgan JP, Wind AP: Bone dysplasias in the Labrador retriever: a radiographic study. *J Am Anim Hosp Assoc* 35:332-340, 1999.
8. Munjar TA, Austin CC: Comparison of risk factors for hypertrophic osteodystrophy, craniomandibular osteopathy and canine distemper. *Vet Comp Orthop Traumatol* 11:37-43, 1998.

77. OSTEOCHONDROSIS

Joseph Harari, M.S., D.V.M., Dip. A.C.V.S.

1. Who first described osteochondrosis?

Wade Brinker, at Michigan State, may have been the first to identify osteochondrosis (humeral head lesion) retrospectively in 1939, and **Wilhelm Brass** in Germany was the first to report the condition in 1956.

2. Who was the first person to assimilate the various manifestations of osteochondrosis, including the pathophysiology of the condition?

Sten-Erik Olsson from Sweden in 1976.

3. What is osteochondrosis?

A multifactorial disorder of maturing cartilage cells in the epiphyses and physes of long bones in young, rapidly growing large dogs. Ischemia to the articular-epiphyseal complex leads to focal failure in endochondral ossification and retention of cartilage instead of conversion to bone. The cartilage becomes necrotic; weakens; and, after trauma, develops clefts, flaps, and sometimes loose joint bodies; synovitis and subchondral remodeling or cysts subsequently occur. An articular cartilage defect along with a degradative enzyme milieu perpetuate a degenerative osteoarthritis characterized by lameness, pain, joint effusion, capsular fibrosis, osteophytosis, and subchondral bone sclerosis.

4. List some of the inflammatory chemical mediators associated with arthritis.

- Cytokines
- Leukotrienes
- Metalloproteinase
- Prostaglandins
- Proteases
- Collagenases
- Stromelysin

5. List the causes of osteochondrosis.

- Normal trauma to weakened cartilage
- Excessive trauma to normal cartilage
- Hereditary predisposition
- Rapid growth associated with high-energy dietary intake
- Ill-defined source of vascular injury to physeal cells

6. How common is osteochondrosis?

5.2 cases per 1000 veterinary medical teaching hospital patients; nearly 60% of the patients had a lesion involving the shoulder joint (Veterinary Medical Data Base System).

7. Where does osteochondrosis occur?

Unilaterally or bilaterally in the:

- Humeral head (caudal aspect)
- Humeral condyle (medial aspect)
- Trochlear ridges of the talus (medial more than lateral)
- Femoral condyles (lateral more than medial)

8. How is osteochondrosis diagnosed?

- I. History: recurrent lameness in one or more joints not associated with trauma or systemic disease.
- II. Physical examination: painful arthropathy, including swelling, crepitation, and reduced motion.
- III. Diagnostic imaging:
 - A. Survey radiography: effusion, osteochondral defect, joint mice, osteophytes, bone sclerosis
 - B. Contrast arthrography: cartilage and filling defects
 - C. CT: osteochondral fragments
 - D. MRI: cartilage and subchondral bone lesions
 - E. Scintigraphy: arthritis
- IV. Arthrocentesis: nearly normal, nonseptic, non-immune mediated
- V. Arthroscopy: atraumatic, confirmatory for diagnosis and treatment

9. Discuss treatment options for osteochondrosis.

Arthroscopy or arthrotomy is performed for resecting diseased cartilage, and subchondral bone curettage is performed to stimulate fibroplasia and retrieval of loose osteochondral fragments. Antiarthritic medications, such as aspirin, glucocorticosteroids, carprofen, etogesic, polysulfated glycosaminoglycans, hyaluronan, glucosamine, and chondroitin sulfate, are also used.

10. What are the surgical approaches for treating osteochondrosis of the humeral head?

Cranio-lateral with tenotomy of the infraspinatus muscle, caudolateral with dissection between the acromial and scapular parts of deltoideus (with or without teres minor tenotomy), and caudal approach between deltoideus and triceps muscles. All usually require technical assistance for limb manipulations to examine humeral head lesions.

11. What is osteochondritis dissecans?

The combination of an articular cartilage cleft and flap (dissecting lesion) and synovitis. From the Latin *dissec*, to separate.

12. What is a joint mouse?

A loosened cartilage flap ossified via nourishment from synovial fluid and either free-floating within the joint or attached to the synovium. Joint crepitation during palpation or ambulation, associated with these fragments, is said by some clinicians to resemble a squeaking noise.

13. What is an important clinical consequence of humeral head osteochondrosis?

Bicipital tenosynovitis secondary to migration of cartilaginous or osseous fragments from the shoulder joint into the biceps tendon sheath.

14. How is bicipital tenosynovitis diagnosed?

Not easily at times, because of subtlety of signs: lameness and pain during palpation of the intertubercular groove and tendon. Survey and contrast radiography may reveal fragments, filling defects, and synovial irregularities. Ultrasonography of the tendon and sheath may reveal abnormal changes; arthroscopy provides direct visualization of the structures.

15. How is bicipital tenosynovitis treated?

- Rest and local glucocorticosteroid (prednisolone acetate) injection for early inflammatory lesions
- Resection of the tendon from the supraglenoid tubercle and transfixation (tenodesis) to the medial aspect of the greater tubercle with a bone screw and spiked washer or suturing techniques

16. What is the prognosis for bicipital tenosynovitis?

Prognosis is good after surgery and fair with medical treatment.

17. With removal of cartilage lesions on the humeral head for treatment of osteochondrosis, should the edges of the defect be perpendicular or beveled?

Cartilage defects fill more completely with fibrocartilage after curettage or forage if the edges remain perpendicular to the joint surface.

18. What is the success rate for surgical treatment of osteochondrosis in the shoulder joint?

Excellent, after a convalescence of 1-2 months.

19. What is the commonest complication of the surgery?

Seroma from excessive patient activity and inadequate hemostasis or tissue apposition during closure.

20. What lesions are associated with osteochondrosis of the elbow joint?

Osteochondrosis of the medial aspect of the humeral condyle is frequently identified in joints with ununited anconeal process and fragmented medial coronoid process.

21. What is the prognosis after cartilage resection and bone curettage for osteochondrosis of the elbow joint?

Good if degenerative osteoarthritis has not developed in the joint; however, large clinical studies evaluating treatment for this singular lesion (and not for ununited anconeal process and fragmented medial coronoid process) are lacking.

22. What is ununited medial epicondyle?

An equivocally painful ossicle located within the origins of the flexor tendons in young dogs (Labrador retrievers) without a history of trauma; suspected to be either an osteochondrosis lesion or ectopic calcification. Treatment is via surgical excision.

23. What is the prognosis for osteochondrosis of the stifle joint?

Most authors report a guarded prognosis for large lesions in young dogs; small lesions or easily retrieved joint fragments have a better prognosis, although large case numbers are not evident.

24. What breeds of dogs are most frequently affected with osteochondrosis of the hock joint?

- Rottweilers
- Labrador retrievers

25. What is the prognosis after surgical treatment for tibiotarsal osteochondrosis?

Convalescence usually requires 1 month; residual lameness may be common. Pericapsular fibrosis secondary to arthritis and instability and periodic antiarthritic treatments may be features during recovery.

26. List the five recommended surgical approaches to the hock joint for treatment of osteochondrosis.

- Plantaromedial
- Caudal
- Dorsomedial
- Dorsolateral
- Plantarolateral

27. Which dietary components are related to development of osteochondrosis?

Excessive feedings with high-energy, fat- and calcium-containing food.

28. What are some useful recommendations to reduce the effect of improper nutrition on the development of osteochondrosis?

- Limit food intake based on calculated energy requirements.
- Dietary fat content should be 8-12%.
- Dietary calcium content should be 1-1.5%.
- Avoid vitamin or mineral supplementation.

29. How is the resting energy requirement (RER) calculated?

$$\text{RER (kcal/dog)} = (30 \times \text{wt in kg}) + 70$$

CONTROVERSIES**30. Which is the best surgical approach for treatment of humeral head osteochondrosis?**

Studies have revealed greater surgical exposure with the craniolateral versus caudolateral approach, although weight-bearing on the affected limb and joint range of motion may be less. Craniodorsal retraction of infraspinatus and teres minor muscles gives better exposure than separating the muscles. The caudal approach gives excellent exposure to the caudal cul-de-sac for removal of joint fragments, although major neurovascular elements (caudal circumflex humeral artery and vein, axillary nerve) must be identified and preserved. Although surgeons debate the merits of each approach, arthroscopists are rewarded with better visualization of the joint and reduced postoperative morbidity.

31. Is surgery beneficial for dogs with osteochondrosis of the tarsal joint?

Probably, but not absolutely, if the patient is young, has minimal degenerative changes in the joint, and undergoes a minimally invasive or arthroscopic procedure for a small lesion or free-floating fragment in a relatively stable joint. Progressive postoperative arthritic changes, as evaluated by radiographs, may be a consistent feature, although not synonymous with clinical evidence of lameness.

BIBLIOGRAPHY

1. Harari J: Osteochondrosis. *Vet Clin North Am Small Anim Pract* 28:1-195, 1998.
2. Piermattei DL, Flo GL: *Handbook of small animal orthopedics and fracture repair*, ed 3, Philadelphia, 1997, W.B. Saunders, pp 192-197, 300-317.
3. Read RA: Osteochondrosis and elbow arthrosis in young dogs. *Waltham Focus* 3:2-10, 1993.
4. Schenck RC, Goodnight JM: Osteochondritis dissecans. *J Bone Joint Surg Am* 78:439-454, 1996.
5. Stobie D, Wallace LJ: Chronic bicipital tenosynovitis in dogs. *J Am Vet Med Assoc* 207:201-207, 1995.

78. ELBOW DYSPLASIA

Mary K. Quinn, D.V.M., M.S., Dip. A.C.V.S.

1. What is elbow dysplasia?

A group of developmental diseases of the cubital joint, which are thought to be forms of osteochondrosis. These conditions include:

- Ununited anconeal process (UAP)
- Osteochondrosis of the humeral condyle
- Fragmented medial coronoid process
- Ununited medial epicondyle (included by some authors)

2. What are the typical signalment and clinical signs of affected patients?

- Young, large-breed, rapidly growing dogs with unilateral or bilateral forelimb lameness.
- Signs may be acute or gradual in onset.
- Affected animals may warm out of the lameness or may be worse after exercise because of secondary degenerative joint disease.

3. Discuss the cause of elbow dysplasia.

There is a positive association with growth plate trauma caused by rapid or long periods of growth and the development of elbow dysplasia. There is evidence to suggest that the group of diseases may be a manifestation of osteochondrosis or a failure of endochondrial ossification.

4. Discuss the role of elbow incongruity in developmental elbow disease.

Studies by Dr. A. Wind revealed that incongruity of the elbow is a consistent finding in dogs with elbow dysplasia. Abnormal development of the trochlear notch of the ulna results in an elliptical shape forming poor articulation with the humerus. The end result is a joint with major contact points in the area of the anconeal and medial coronoid processes.

5. What is UAP?

Failure of the ossification center of the anconeal process to fuse with the olecranon. Normally the fusion is complete by 5 months of age. This disease is seen primarily in large-breed dogs, with the German shepherd, basset hound, and St. Bernard being overrepresented. Instability or detachment of the process leads to inflammation and eventual osteoarthritis.

6. What are the clinical signs of UAP?

- Usually clinical signs are not apparent before 5-8 months of age.
- There is decreased range of motion at the elbow joint limiting the swing phase of the gait.
- Often the dog stands with the paw externally rotated.
- Crepitus may be present in older animals.

7. How is UAP diagnosed?

Both elbows should be radiographed (lateral-to-medial view) with the joint in acute flexion to facilitate visualization of the anconeal process. Osteoarthritis may be apparent in chronic conditions. Fusion of the process does not occur before 5 months of age.

8. List treatment options for UAP.

- Surgical excision following lateral arthrotomy
- Proximal ulnar osteotomy to promote fusion in young animals
- Lag screw fixation

9. Which ridge of the humeral trochlea is most commonly affected with osteochondrosis?
Medial aspect of the humeral condyle.**10. Which breeds of dogs and ages are most commonly affected with osteochondrosis?**

Retrievers, Bernese mountain dogs, and rottweilers between 5 and 8 months of age.

11. What are the typical clinical signs?

- Forelimb lameness and a stiff gait, which can worsen with exercise or after rest.
- Joint swelling may be palpated between the lateral epicondyle of the humerus and the olecranon.
- Pain may be elicited over the medial collateral ligament or by stressing the ligament (flexing the carpus 90° and rotating the foot laterally).

12. How is osteochondrosis diagnosed?

A triangular subchondral defect on the medial aspect of the humeral condyle may be evident on the craniocaudal radiographic projection. Roughening of the medial epicondylar surface may be an early sign. One may see only evidence of degenerative joint disease in chronic cases.

13. What are the surgical approaches to the elbow to remove the lesion?

- Lateral approach through anconeus muscle
- Muscle separating technique between the pronator teres and the flexor carpi radialis muscles
- Longitudinal myotomy of the flexor carpi radialis
- Epicondylar osteotomy
- Arthroscopy, which provides access for diagnosis and treatment with minimal morbidity

14. What is FCP?

Fragmented medial coronoid process of the ulna. The breeds affected, clinical signs, and etiopathology are similar to those for osteochondrosis. Rottweilers are unique in that, often, the coronoid is still attached, but a fissure is present instead of a fragment.

15. What is a kissing lesion?

A cartilage abrasion of the medial aspect of the humeral condyle caused by the loose coronoid process rubbing against the humerus. Typically the lesion is approximately 2 mm wide and extends practically the entire length of the articular surface. In younger dogs, the lesion may be narrower than in osteochondrosis. In older dogs, the two lesions appear similar.

16. What are the radiographic findings for FCP?

- Craniocaudal, lateral, and flexed lateral views should be obtained to rule out UAP, osteochondrosis, and ununited medial epicondyle.
- Typically the actual fragment cannot be visualized with survey radiographs.
- Occasionally, blunting of the coronoid process and a small vertical line may be present.
- Often, excessive osteoarthritis makes identification of the coronoid process difficult.
- Early in the disease process, osteophytes on the anconeal process may be evident.
- On the craniocaudal view, osteophytes may also appear medially on the coronoid process and the humeral condyle.
- Although radiographic signs may be suggestive of FCP, definitive diagnosis often requires arthrotomy or arthroscopy.

17. Discuss alternative imaging modalities.

A CT scan may show the separated coronoid or the fissured coronoid in affected Rottweilers. The technique should be used judiciously because overinterpretation occurs if loose osteophytes are present.

MRI has also been evaluated for usefulness in diagnosis of FCP. Compared with radiography, MRI was useful for detection of nondisplaced fragmented or fissured coronoid processes. The images correlated well with surgical findings.

18. Describe the surgical treatment for FCP.

Removal of all loose pieces of bone is the surgical objective. The approach to the joint is the same as previously mentioned for osteochondrosis. Sharp adduction and internal rotation of the antebrachium improves exposure. Placing a fulcrum on the lateral aspect of the elbow is also helpful. Either the fragmented process is loose and readily apparent, or it may require breakage at the fissure line. The operation can be performed bilaterally in young dogs, even if unilaterally lame. Older arthritic dogs probably benefit from surgery of the lame limb only because the prophylactic benefit has already been lost.

19. What is the prognosis for FCP?

The prognosis for function is good if the FCP is removed before degenerative joint disease is severe. Radiographically the arthritis is known to progress, but most dogs improve postoperatively. By 3 months postoperatively, most dogs recover maximal clinical function. Surgical removal of loose elbow fragments has been shown to resolve lameness even in older dogs with severe radiographic evidence of osteoarthritis.

20. What is ununited medial epicondyle?

Detached ossified bodies located at either the medial joint line or caudally just distal to the medial humeral epicondyle; believed to be a form of osteochondrosis in which fragments of cartilage avulse with the tendon. Over time, the cartilage changes to bone and enlarges. Lameness results when bone fragments rub against the humerus or ulna. In the mature dog, the fragments are just outside the articular surface and cause little irritation. Surgical removal of the fragments is usually helpful if there is no other coexisting elbow condition. Some clinicians believe this condition to be the result of two types of calcification within the flexor tendons at their attachment to the medial epicondyle. One, which can be unilateral or bilateral, is associated with elbow incongruity. The second form is a result of traumatic separation of the epicondyle with the attached flexor tendons.

21. Discuss the role of elbow incongruity.

Wind found that developmental incongruity of the trochlear notch of the ulna was associated with the development of UAP, osteochondrosis, and FCP. In affected animals, a slightly elliptic trochlear notch with a decreased arc of curvature develops. This arc is too small for the humeral trochlea, which causes major points of contact in the area of the anconeal process and medial coronoid process. The result is increased weight-bearing forces and constant micromotion resulting in UAP and FCP. Osteochondrosis results from interference of endochondral ossification caused by excessive pressure generated by the abnormal height of the medial coronoid process.

22. What is the role of elbow arthroscopy?

Arthroscopy of the elbow joint allows systematic inspection of the humeral condyle, medial and lateral coronoid processes, the head of the radius, and olecranon. Evolution of equipment and techniques has made arthroscopy an acceptable, and often desirable, alternative to standard imaging or arthrotomy for the diagnosis and treatment of many lesions of the elbow.

BIBLIOGRAPHY

1. Boulay JP: Fragmented medial coronoid process of the ulna in the dog. *Vet Clin North Am* 28:51-74, 1998.
2. Kippenes H, Johnston G: Diagnosis imaging of osteochondrosis. *Vet Clin North Am* 28:137-160, 1998.
3. Krotscheck U, Hulse DA: Ununited anconeal process: lag-screw fixation with proximal ulnar osteotomy. *Vet Comp Orthop Traumatol* 13:212-216, 2000.
4. Meyer-Lindenberg A, Fehr M: Short- and long-term results after surgical treatment of an ununited anconeal process in the dog. *Vet Comp Orthop Traumatol* 14:101-110, 2001.
5. Rovesti GL, Biasibetti M: Use of computed tomography in the diagnostic protocol of the elbow in dogs. *Vet Comp Orthop Traumatol* 15:35-43, 2002.
6. Sjorstrom L: Ununited anconeal process in the dog. *Vet Clin North Am* 28:75-86, 1998.
7. Snaps FR, Balligand MH, Saunders JH, et al: Comparison of radiography, magnetic resonance imaging and surgical findings in dogs with elbow dysplasia. *Am J Vet Res* 58:1367-1370, 1997.
8. Theyse LF, Hazewinkel HA: Force plate analyses before and after surgical treatment of unilateral fragmented coronoid process. *Vet Comp Orthop Traumatol* 13:135-140, 2000.
9. Van Bree JH, Van Ryssen B: Diagnostic and surgical arthroscopy in osteochondrosis lesions. *Vet Clin North Am* 28:161-189, 1998.

79. HIP DYSPLASIA

Ron McLaughlin, D.V.M., D.V.Sc., Dip. A.C.V.S.

1. What is hip dysplasia?

A skeletal developmental defect that occurs commonly in dogs and rarely in cats. It is characterized by hip joint laxity early in life leading to joint degeneration. It occurs most often in large, rapidly growing breeds of dogs and usually affects both hip joints.

2. What is the cause of hip dysplasia?

A combination of genetic (polygenic) and environmental factors that lead to laxity of the immature hip joint. The joint laxity leads to subluxation and poor congruence between the femoral head and the acetabulum. The resultant abnormal forces across the joint interfere with normal development and cause overload of articular cartilage. With time, degeneration (capsular fibrosis, articular erosion, subchondral bone sclerosis, osteophytosis) of the joint occurs.

3. List some environmental factors that affect the development and progression of canine hip dysplasia.

- Rapid weight gain in growing animals
- A high plane of nutrition (excessive caloric intake)
- Reduced pelvic muscle mass
- A mismatch between skeletal and muscular developments

4. List the clinical signs in a dog with hip dysplasia.

- Decreased activity
- Difficulty rising
- Reluctance to run or climb stairs
- Intermittent, hindlimb lameness
- Bunny hopping
- Swaying gait
- Narrow stance
- Hip pain

- Atrophy of thigh muscles
- Hypertrophy of shoulder muscles
- Crepitus and decreased hip joint motion

5. How is hip dysplasia diagnosed?

- A tentative diagnosis is based on signalment, history, clinical signs, and physical examination findings.
- In most cases, hip joint laxity (positive Ortolani sign or Bardens test) is palpable.
- Joint looseness may not be present in chronic cases because of periarticular fibrosis.
- A definitive diagnosis requires radiographic identification of hip joint laxity or secondary morphometric and degenerative changes within the joint.

6. What are the Ortolani sign and Bardens test?

- Ortolani sign: Dorsal coxofemoral luxation followed by abduction of the femur results in a click as the femoral head is reseated in the acetabulum. (Ortolani was an Italian pediatrician who identified a palpable and audible click while examining a 5-month-old infant in Ferrara, Italy, in 1935.)
- Bardens test: Elevation of the femoral shaft produces lateral displacement of the greater trochanter. (Bardens and Hardwick, Indiana veterinarians, described lateral displacement of the femur in dogs in 1968.)

7. What are the typical radiographic findings of hip dysplasia?

Joint subluxation

- Incongruity between the femoral head and acetabulum

Degenerative joint disease

- Flattening of the femoral head
- Thickening of the femoral neck
- Shallow acetabulum
- Irregular acetabular margin
- Enthesiophyte formation at the joint margins
- Sclerosis of the subchondral bone
- Increased density of the periarticular soft tissues

Hip dysplasia usually affects both hips, and one side may appear radiographically to be more severely affected than the other.

8. The Orthopedic Foundation for Animals (OFA) has a registry program to evaluate pelvic radiographs and grade hip conformation. What is the radiographic positioning method recommended by the OFA?

Dogs are usually heavily sedated and radiographed in dorsal recumbency with the pelvis symmetric. Both hips are fully extended (hip-extended position), the femurs are parallel, and the stifles are rotated internally to place the patellae on the midline.

9. How are pelvic radiographs evaluated?

Radiographs are evaluated for hip joint congruity and evidence of degenerative disease and given a score:

- Normal (excellent, good, fair)
- Borderline dysplastic
- Dysplastic (mild, moderate, severe)

10. PennHip is another registry program to evaluate hip radiographs and grade hip conformation. What is the radiographic positioning method advocated by PennHip?

Distraction/compression radiographic views are obtained with the dog under heavy sedation or general anesthesia and in dorsal recumbency. The hindlimbs are in a neutral position (hips not extended) to maximize joint laxity and prevent winding up of the joint capsule. The first view is a compression view with the femoral heads fully seated into the acetabula. The second view is a distraction view obtained by placing a custom-made device between the legs at the level of the ventral pelvis to create maximal lateral displacement of the femoral heads. The relative amount of femoral head displacement (joint laxity) is quantified to obtain a distraction index (DI).

11. How is the DI used in radiographic evaluation?

The DI ranges from 0 to 1 and is calculated by dividing the distance that the geometric center of the femoral head moves laterally from the center of the acetabulum by the radius of the femoral head.

- A DI of 0 indicates a fully congruent joint.
- A DI of 1 indicates a complete luxation with little or no acetabular coverage of the femoral head.

12. Does the estrus cycle have an effect on coxofemoral joint laxity as evaluated by the OFA and PennHip techniques?

No.

13. What other radiographic views for evaluating hip dysplasia have been described?

- Dorsolateral hip testing using radiography and CT of patients in sternal recumbency and a kneeling position
- Pelvic stress radiography with dogs in dorsal recumbency, with femurs angled at 60° and manually pushed craniodorsally

14. List the treatment options available for dogs with hip dysplasia.

1. Immature dog with joint laxity and no degenerative joint disease:
 - Triple pelvic osteotomy to correct forces on the joint and minimize progression of osteoarthritis
 - Medical management
2. Immature dog with joint laxity and degenerative joint disease:
 - Medical management
 - Femoral head and neck excision or total hip replacement if unresponsive to medical treatment
3. Mature dog with degenerative joint disease:
 - Medical management
 - Total hip replacement or femoral head and neck excision

15. List the factors that must be considered when selecting treatment for a dog with hip dysplasia.

- Dog's age, size, and activity
- Degree of laxity
- Degree of osteoarthritis
- Quality and depth of acetabulum
- Femoral head shape
- Clinician's preferences
- Home environment
- Medical and surgical costs

16. What is included in the medical treatment of hip dysplasia?

- Controlled activity
- Weight loss
- Physical therapy
- Antiinflammatory and analgesic medications
- Disease-modifying osteoarthritic agents

17. What is a TPO?

A corrective surgical procedure that reorients the acetabulum (following three osteotomies—pubic, ischial, and iliac) to establish congruity between the femoral head and acetabulum. It increases acetabular coverage of the femoral head to eliminate subluxation and improve joint stability. The rotated acetabulum is stabilized with an angled bone plate and screws.

18. What are the indications for performing a TPO to treat hip dysplasia?

Young dogs (6-12 months old) with radiographic evidence of joint laxity, minimal or no degenerative joint disease, and clinical signs of hip dysplasia are considered candidates for TPO. To be successful, the procedure must be performed early in the disease process, before osteoarthritic changes develop and while the remodeling capability exists to allow development of a more congruent joint. Early correction of the abnormal biomechanical forces acting on the joint may minimize the progression of osteoarthritis and may allow development of a more normal joint as the dog matures.

19. List complications that have been described after TPO surgery.

- Excessive narrowing of pelvic canal
- Temporary constipation
- Sciatic nerve injury
- Implant failures
- Persistent joint incongruity
- Wound infection

20. When is a total hip replacement used to treat hip dysplasia?

Total hip arthroplasty is the replacement of the femoral and acetabular components of the coxofemoral joint with prosthetic implants. In dogs with hip dysplasia, total hip arthroplasty is generally reserved for dogs with severe degenerative joint disease unresponsive to medical therapies. A cemented modular system composed of a polyethylene acetabular cap, a cobalt-chrome femoral head, a titanium femoral stem, and polymethylmethacrylate cement is frequently used.

21. List the complications of total hip replacement surgery.

- Infection
- Luxation
- Persistent lameness
- Implant loosening
- Sciatic nerve injury
- Femoral fracture

22. When is a femoral head and neck excision arthroplasty used to treat hip dysplasia?

This is a salvage procedure used when significant degenerative joint disease is present and hip pain cannot be controlled medically or when total hip replacement is cost prohibitive. The goal is to eliminate hip pain by removing the femoral head and neck and initiating the development of a fibrous pseudarthrosis that permits ambulation. The procedure can be performed in dogs of all sizes; however, results are usually better in smaller, lighter dogs (<20 kg).

23. What is a biceps sling?

Partial resection of the biceps femoris muscle used as an interpositional pad between the remaining proximal femur and acetabulum during femoral head and neck excision.

24. What is a femoral neck-lengthening procedure?

A surgical procedure that involves creating a longitudinal split in the proximal femur. Wedges are inserted to increase the distance from the greater trochanter to the femoral head, effectively lengthening the femoral neck and reducing subluxation. The use of the procedure is controversial.

25. What is juvenile pubic symphysiodesis (JPS)?

JPS is a surgical procedure used in immature dogs to prematurely close the pubic symphysis. Following a ventral approach to the pubis, electrocautery is applied every 2-3 mm along the symphysis at 40 watts for 12-30 seconds.

26. How does JPS benefit dogs with hip dysplasia?

Premature closure of the pubic symphysis results in ventrolateral rotation of the acetabulum, which increases acetabular ventroversion and the acetabular angle to improve coverage of the femoral head.

27. At what age should JPS be performed?

Improvement in hip conformation is greater when the procedure is performed in dogs between 3 and 4 months of age. When JPS was performed in dogs at 15 weeks of age, the acetabular angle was increased by 16°. However, when JPS was performed in dogs at 20 weeks of age, the increase in acetabular angle was only 8°. Dogs over 6 months of age do not benefit from the procedure.

28. Are there complications associated with JPS?

Few. A reduction in the pelvic inlet circumference area and width occurs, but may not cause clinical problems in dogs.

CONTROVERSIES**29. Discuss the controversy between the OFA system and the PennHip systems for the radiographic diagnosis of hip dysplasia.**

The OFA system has been the standard for many years. A scientific study comparing radiographic techniques found the distraction method used in PennHip to be 2.5 times more sensitive in identifying joint laxity. Because of the hip-extended positioning method, the OFA system is accurate in detection of hip dysplasia once secondary changes occur but is less accurate in detecting joint laxity alone. The grading system used by OFA is subjective, and the repeatability of the scores has been questioned. One report found an examiner variability of 48-75% using the OFA scoring system. The PennHip system is better able to show joint laxity, and this looseness, as measured by the DI, is strongly correlated with the future development of osteoarthritis in some breeds.

30. Do polysulfated glycosaminoglycans (PSGAG) help dogs with hip dysplasia?

Given to puppies susceptible to hip dysplasia, PSGAG improved radiographic, laboratory, and necropsy evaluations. Given to adult dogs with hip dysplasia, PSGAG failed to improve significantly (statistically) orthopedic scores compared with controls. Nonsteroidal antiinflammatory drugs, such as carprofen and etodolac, have been documented to improve limb function clinically in dogs with degenerative disease of the hip joint.

31. Is a TPO indicated for a young patient with palpable laxity and no clinical signs?

Some surgeons prefer to operate only on symptomatic patients, whereas others believe the complications of surgery are outweighed by the benefits, especially in breeds predisposed to

dysplasia and subsequent degenerative changes. Others downplay the efficacy of TPO surgery and prefer total hip replacement (or femoral head excisions) later in life for the animal. An absolute correct and scientifically valid decision may be elusive; clinical and professional preferences (or prejudices) may be important influences.

32. Can femoral head and neck excision arthroplasty be used successfully in large dogs?

Successful recovery from femoral head and neck excision surgery depends on the evaluator. Although few clinicians would argue about reduced weight-bearing and range-of-motion characteristics compared with a normal hip or a total hip replacement patient, functional postoperative pain-free limb usage has been described by owners and authors in large, active dogs that have been stimulated to use the limbs early during convalescence.

33. Are there other surgical procedures that have been used to treat hip dysplasia?

Several once-common procedures are not currently recommended, including pectineal myotomy, BOP shelf arthroplasty, and intertrochanteric osteotomy.

- Pectineal myotomy (or myectomy) may temporarily alleviate muscular or pericapsular pain, although it has little effect on the progression of joint disease.
- The BOP shelf arthroplasty procedure failed to promote a new dorsal acetabular shelf of bone to reduce subluxation (autogenous iliac bone transfer may be more realistic).
- Intertrochanteric osteotomy, used to improve coxofemoral biomechanics by varization, normoversion, and medialization of the femoral head and neck, has not prevented progressive degenerative joint disease in affected patients.

Recently, joint capsule denervation has been prescribed to activate pain and lameness.

BIBLIOGRAPHY

1. Adams WM, Dueland RT: Early detection of canine hip dysplasia: Comparison of two palpation and five radiographic methods. *J Am Anim Hosp Assoc* 34:339-346, 1998.
2. Bardens J, Hardwick H: New observations on the diagnosis and causes of hip dysplasia. *VM/SAC* 63:238-245, 1968.
3. Cook JL, Tomlinson JL: Pathophysiology, diagnosis and treatment of canine hip dysplasia. *Comp Contin Educ Pract Vet* 18:853-865, 1996.
4. Evers P, Kramek BA: Clinical and radiographic evaluation of intertrochanteric osteotomy in dogs. *Vet Surg* 26:217-222, 1997.
5. Farese JP, Todhunter RJ: Dorsolateral subluxation of hip joints in dogs measured in a weight-bearing position with radiography and computed tomography. *Vet Surg* 27:393-405, 1998.
6. Flückiger MA, Friedrich GA: A radiographic stress technique for evaluation of coxofemoral joint laxity in dogs. *Vet Surg* 28:1-9, 1999.
7. Johnson AL, Smith CW: Triple pelvic osteotomy, effect of limb function and degenerative joint disease. *J Am Anim Hosp Assoc* 34:260-264, 1998.
8. Lust G: An overview of the pathogenesis of canine hip dysplasia. *J Am Vet Med Assoc* 210:1443-1450, 1997.
9. Kinzel S: Evaluation of canine hip joint capsule denervation: retrospective study of 117 dogs. *Vet Comp Orthop Traumatol* 15: 51-56, 2002.
10. Oakes MG, Lewiss DD: Evaluation of shelf arthroplasty as a treatment for hip dysplasia in dogs. *J Am Vet Med Assoc* 208:1838-1845, 1996.
11. Ortolani M: Congenital hip dysplasia in the light of early diagnosis. *Clin Orthop* 119:6-10, 1976
12. Patricelli AJ, Dueland RT, Adams WM, et al: Juvenile pubic symphysiodesis in dysplastic puppies at 15 and 20 weeks of age. *Vet Surg* 31: 435-44, 2002.
13. Rasmussen LM, Kramek BA: Preoperative variables affecting outcome of triple pelvic osteotomy. *J Am Vet Med Assoc* 213:80-85, 1998.
14. Smith GK: Advances in diagnosing canine hip dysplasia. *J Am Vet Med Assoc* 210:1451-1462, 1997.

80. TRAUMATIC JOINT LUXATIONS

Ron McLaughlin, D.V.M., D.V.Sc., Dip. A.C.V.S.

1. Why is a complete physical examination so important in a patient suspected of having a traumatic joint luxation?

Concurrent injuries are common in patients receiving sufficient trauma to luxate a joint.

2. List possible concurrent injuries.

- Fractures
- Diaphragmatic hernias
- Abdominal hernias
- Bladder ruptures
- Pulmonary contusions
- Neurologic deficits
- Traumatic myocarditis
- Ligamentous injuries

3. Which is the most commonly luxated joint in dogs?

The coxofemoral joint.

4. What causes coxofemoral luxation?

Trauma, although severe hip dysplasia can also lead to complete luxation of the joint.

5. In a coxofemoral luxation, the femoral head is displaced in which direction?

Most hip luxations are craniodorsal (approximately 75%). This is due, in part, to the pull of the gluteal muscles on the greater trochanter. The remainder of hip luxations are ventral or caudad.

6. List the clinical signs of a coxofemoral luxation.

- Severe lameness (often non-weight-bearing)
- External rotation of the limb (stifle outward, hock inward)
- Asymmetry of the hips
- Apparent shortening of the luxated limb

7. What is the examination technique for palpating the hip joint to identify a coxofemoral luxation?

The thumb displacement test. The clinician's thumb is positioned in the palpable depression between greater trochanter and ischial tuberosity. As the limb is externally rotated, the greater trochanter moves caudally, and the clinician's thumb is displaced from the depression if the hip joint is reduced. When the hip is luxated, the femoral head slides cranially along the ilium when the limb is externally rotated and the clinician's thumb is not displaced.

8. Why is it important to radiograph the hips when a coxofemoral luxation is suspected?

To confirm and characterize (craniodorsal, ventral, or caudad) the luxation. Radiographs also allow the clinician to evaluate the pelvis for acetabular or femoral head fractures and concurrent hip disease.

9. How soon after injury should the coxofemoral luxation be reduced?

As soon as possible, to minimize destruction of cartilage and to decrease muscle spasticity and fibrosis. It is important that the patient be stable and able to undergo anesthesia safely before reduction is attempted. Closed reduction is usually successful if performed in the first several days after luxation.

10. Describe the technique for closed reduction of a craniodorsal coxofemoral luxation.

General anesthesia (or sedation and an epidural) is usually required. The patient is placed in lateral recumbency (with the luxated limb up), and an assistant stabilizes the pelvis using a towel or strap positioned between the patient's hindlimbs. The clinician performing the reduction grasps the hindlimb at the hock and stifle. The limb is externally rotated and pulled distally. The limb is then internally rotated and abducted to reduce the joint. Once the joint is reduced, firm medial pressure is applied to the trochanter as the limb is manipulated through a full range of motion. This process removes blood clots, joint capsule, and other soft tissues from the acetabulum. The stability of the joint is also assessed during this manipulation. Joint reduction is confirmed by palpation and radiography.

11. Once a closed reduction is achieved, how is the joint stabilized to prevent relaxation?

Application of an Ehmer sling.

12. How does an Ehmer sling work to stabilize the joint and prevent relaxation?

Not well. The sling is designed to prevent weight-bearing and positions the femoral head deeply within the acetabulum by holding the limb in an internally rotated and abducted position. Ehmer slings are able to prevent relaxation in only about 50% of cases.

13. List the potential complications of using an Ehmer sling after closed reduction.

- Relaxation of the coxofemoral joint before, during, or after application of an Ehmer sling.
- Gradual loosening of the sling, which can also lead to relaxation of the joint several days later.
- Swelling of foot and soft tissue injuries caused by the tape.

14. What is one contraindication for performing closed reduction for a coxofemoral luxation?

Articular fractures of the femoral head or acetabulum.

15. List the indications for open reduction and stabilization of a coxofemoral luxation.

- Articular fractures
- Unsuccessful closed reduction
- Joint relaxation
- Chronic luxation
- Joint examination
- Internal fixation

16. What surgical approaches are commonly used for open reduction of a coxofemoral luxation?

A craniolateral approach to the hip is used most commonly. A trochanteric osteotomy can be used to increase exposure. When reattaching the greater trochanter, it may be positioned caudodistally to increase the medial pull of the gluteal muscles and abduct and internally rotate the femur, increasing joint stability.

17. What is the extracapsular suture method for stabilizing a coxofemoral luxation?

Occasionally, after the femoral head is reduced, the joint capsule can be sutured. In many cases, the joint capsule is damaged and cannot be sutured completely. In these cases, two screws

(with washers) are placed in the dorsal acetabular rim (at approximately the 10 o'clock and 1 o'clock positions). Suture (nonabsorbable) material is woven from the femoral neck to the screws, creating a web over the joint and preventing relaxation.

18. What is the trochanteric rotation suture method for stabilizing a coxofemoral luxation?

Placement of nonabsorbable suture between the greater trochanter and ventral wing of the ilium to internally rotate the proximal femur and seat the head into the acetabulum.

19. What is the Devita pin method of stabilizing a coxofemoral luxation?

Placing an intramedullary pin from ventral to the ischium over the femoral neck and embedding it into the ilium. The pin provides dorsal acetabular support to prevent relaxation.

20. List potential complications of the Devita pin technique.

- Pin migration
- Injury to the sciatic nerve during pin placement
- Damage to the femoral head
- Relaxation

21. Describe the toggle pin technique for stabilizing coxofemoral luxations.

A hole is drilled through the femoral neck and head, and another hole is drilled through the medical acetabular wall. A strand of nonabsorbable suture material is attached to a small metal rod (toggle rod). The toggle rod is then inserted through the acetabular hole to anchor the suture. The free end of the suture is passed through the hole drilled in the femoral head and neck. The suture is tied laterally below the greater trochanter by passing it through another bone tunnel drilled in the femur by using a sterile surgical button. The suture effectively replaces the ligament of the head of the femur and provides stability.

22. How does triple pelvic osteotomy help stabilize a luxated (reduced) hip joint?

It allows the acetabulum to be reoriented to enhance the dorsal coverage of the femoral head. It would be useful only when stabilizing craniodorsal hip luxations.

23. What options are available if both closed and open techniques are unsuccessful in stabilizing a coxofemoral luxation?

Femoral head and neck excision arthroplasty or total hip replacement may be used. Transarticular pinning has been infrequently described in the literature, although joint disease and patient size are limiting factors.

24. Are shoulder luxations congenital or caused by trauma in dogs?

Both. Shoulder luxations are relatively uncommon in the dog, but when they do occur, they are usually a result of trauma. Lateral luxations are more prevalent in large-breed dogs. Small dogs, particularly toy poodles and shelties, can have medial shoulder luxation with no evidence of trauma.

25. Are all congenital shoulder luxations reducible?

No. If diagnosed early, the joint may be surgically reconstructed and stabilized. Some congenital luxations are irreducible because of malformations of the glenoid and humeral head. Severe erosion of the glenoid may be present in cases of chronic luxation. Excision of the glenoid or arthrodesis of the scapulohumeral joint may be required in such cases.

26. What are the common clinical signs of a traumatic shoulder luxation?

Dogs are often non-weight-bearing and hold the limb flexed at the elbow. Palpation reveals the relative malpositioning of the acromial process and the greater tubercle of the humerus.

27. After closed reduction of a traumatic shoulder luxation, what type of external coaptation may be used to provide stability?

- A Velpeau sling is preferred for stabilizing medial luxations (it distracts the humeral head laterally).
- A non-weight-bearing sling or Spica splint is preferred for stabilizing lateral luxations.

28. What surgical techniques are used to provide stability after open reduction of a shoulder luxation?

Once the joint is reduced, the joint capsule, glenohumeral ligaments, and surrounding soft tissues are imbricated. The tendon of the biceps brachii can be transposed to provide additional support. For medial luxations, the tendon is transposed medially; for lateral luxations, the tendon is transposed laterally. Alternatively, suture material can be passed through bone tunnels to augment or replace the glenohumeral ligament.

Capsular shrinkage using a surgical radiofrequency unit (applied via arthroscopic guidance) has also been described and is currently under evaluation for use in dogs.

29. What are the clinical signs of a traumatic elbow luxation?

- Acute non-weight-bearing lameness
- Pain
- Soft tissue swelling
- Reduced range-of-motion at the elbow joint

The limb is carried with the elbow flexed and adducted, while the foot and antebrachium are abducted.

30. Are elbow luxations more often medial or lateral?

Almost always lateral because of the restrictive size and shape of the medial humeral epicondyle. Because the elbow is an inherently stable joint, luxation often includes rupture (midsubstance tears or avulsion injuries) of the collateral ligaments and possibly concurrent fractures. Radiography of the joint is imperative.

31. Can closed reduction of an elbow luxation be successful?

Yes. Closed reduction is successful in most cases if performed within the first few days after luxation. A limb bandage helps reduce soft tissue swelling and assists in the reduction; patients with early closed reduction have a better prognosis than patients with chronic injuries undergoing open reduction.

32. Describe the technique for closed reduction of an elbow luxation.

General anesthesia is required, and muscle relaxants may help. Reduction can be achieved by applying medial pressure to the radial head and the olecranon with the elbow maximally flexed. Alternatively the elbow is flexed, and the antebrachium is abducted. The ulna is then rotated to engage the anconeal process within the condylar ridge of the humerus. The limb is then extended and internally rotated to reduce the radiohumeral joint. Flexion of the elbow should complete the reduction.

33. How is joint stability assessed after closed reduction?

Careful palpation of the elbow after reduction is important to evaluate the collateral ligaments. The elbow and carpus are flexed to 90°, and the paw is rotated medially and laterally. If the collateral ligaments are intact, the paw rotates laterally to approximately 45° and medially to approximately 70°. If the lateral collateral ligament is damaged, the paw rotates medially to 140°. If the medial collateral ligament is torn, the paw rotates laterally to approximately 90°. Physical comparison to the contralateral normal elbows is helpful along with posttreatment radiographs.

34. List the indications of open reduction of an elbow luxation.

- Joint fractures
- Unstable joint
- Unsuccessful reduction
- Visualization of joint structures

35. What treatments are used for open reduction?

- Collateral and annular ligament repairs
- Temporary transarticular fixation
- Postoperative coaptation

36. In which breeds of dog does congenital elbow luxation occur?

- Pekingese
- Yorkshire terriers
- Boston terriers
- Shelties
- Dachshunds
- Bassets

37. What are the clinical signs of congenital elbow luxation?

Clinical signs occur as early as 3-6 weeks of age and are characterized by lateral luxation and flexion of the elbow with the antebrachium pronated.

38. List the surgical techniques available for repairing damaged collateral ligaments in tarsocrural luxations.

1. Direct suturing of the ligament using a locking loop suture pattern and nonabsorbable suture material
2. Prosthetic ligament replacement using screws and washers and nonabsorbable suture
3. Replacement of the long and the short components of the collateral ligament (preferred technique)

BIBLIOGRAPHY

1. Bardet JF: Diagnosis of shoulder instability in dogs and cats. *J Am Anim Hosp Assoc* 34:42-54, 1998.
2. Dassler CL, Vasseur PB: Elbow luxation. In Slatter D, editor: *Textbook of small animal surgery*, ed 3, Philadelphia, 2002, W.B. Saunders, pp 1927-1952.
3. Evers P, Johnston GR: Long-term results of treatment of traumatic coxofemoral joint dislocation in dogs. *J Am Vet Med Assoc* 210:59-64, 1997.
4. Haburjak J, Lenehan T, Harari J, et al: Treatment of traumatic coxofemoral luxation with triple pelvic osteotomy in 19 dogs (1987-1999). *Vet Comp Orthop Traumatol* 14:69-77, 2001.
5. Piermattei DL, Flo GL: Orthopedic conditions of the fore and hind limbs. In Piermattei DL, Flo GL, editors: *Handbook of small animal orthopedics and fracture treatment*, ed 3, Philadelphia, 1997, W.B. Saunders, pp 228-260, 288-320.
6. Talcott KW, Vasseur PB: Luxation of the scapulohumeral joint. In Slatter D, editor: *Textbook of small animal surgery*, ed 3, Philadelphia, 2002, W.B. Saunders, pp 1897-1904.

81. PATELLAR LUXATIONS

Michael J. Singer, D.V.M.

C.W. Smith, D.V.M., M.S., Dip. A.C.V.S.

1. What is patellar luxation?

Lateral or medial displacement of the patella out of the trochlear groove of the distal femur.

2. Which type of patellar luxation is the most common?

- Medial patellar luxations are more common in all sizes and breeds of dogs and cats (75-80% of all cases).
- Large-breed dogs have an increased risk of lateral luxations, but medial luxations still predominate.
- Bilateral involvement occurs in 20-25% of cases.

3. What are the typical abnormal features in a stifle with a patellar luxation?

- A shallow trochlear groove
- Bowing of the distal femur
- Rotational abnormality of the proximal tibia leading to displacement of the tibial tuberosity

4. Why does the trochlear groove fail to develop in animals with early-onset patellar luxations?

The articular cartilage grows in response to increases and decreases in pressures. Increased pressure retards growth, and decreased pressure accelerates growth. When the patella is not in the trochlear groove, there is no pressure to retard the growth of the articular cartilage, and the groove essentially fills in during development. In a normal situation, the pressure from the patella in the groove is responsible for the formation of the depth of the groove.

5. What causes patellar luxations?

Patellar luxations can be congenital or traumatic. Most luxations are congenital and are related to the hip joint, quadriceps mechanism, and pelvic limb conformation. It has been suggested that the abnormal bowing of the femur is a result of the abnormal pull of the quadriceps and patella luxation and not a cause of the luxation.

6. What is the grading system used to characterize the degree of luxation and deformity in patellar luxations?

Grade 1—The patella is found in the groove on palpation. It can be manually luxated, but when released, it returns to the trochlear groove. There is minimal deviation of the tibial tuberosity or minimal rotation of the tibia.

Grade 2—The patella can be found in or out of the trochlear groove on palpation. When the limb is manipulated, the patella goes back into the groove. There is slight medial deviation of the tibial tuberosity, and approximately 30° of medial tibial rotation.

Grade 3—The patella is out of the trochlear groove on palpation. It can be manually reduced into the groove, but when released, it immediately luxates. The tibial tuberosity is moderately deviated, and there is 30-60° of tibial rotation.

Grade 4—The patella is found out of the groove and cannot be reduced into the groove manually. There is severe rotation of the tibial tuberosity, 60-90° of tibial rotation, and

there is frequently severe varus or valgus deformity of the distal femur. These animals usually have not developed a trochlear groove.

7. How do animals with patellar luxations present clinically?

Clinical signs vary with the degree of luxation, age of the patient, and degree of degenerative joint disease (DJD) present.

Grade 1—These animals are symptomatic or have mild intermittent lameness.

Grade 2—These animals typically have a persistent lameness. It is common for these animals to present with a history of having a lameness characterized by episodes of non-weight-bearing lameness and a normal gait (when the patella spontaneously reduces).

Grade 3—These animals have a persistent lameness, often non-weight-bearing.

Grade 4—These animals typically present with a non-weight-bearing lameness, with the leg held in a flexed position.

8. List other musculoskeletal abnormalities that occur with patellar luxations.

- Coxa vara (medial luxation)
- Coxa valga (lateral luxation)
- Displacement of the quadriceps muscle group (medial or lateral)
- Torsion and bowing of the distal femur (varus or valgus)
- Femoral epiphysis dysplasia
- Rotational instability of the stifle
- Tibial deformities

9. What are coxa vara and valga?

Varus—decreased ($<135^\circ$) angle of inclination (angle between femoral neck and shaft in a ventrodorsal radiographic projection)

Valgus—increased ($>145^\circ$) angle of inclination

10. What is the Q angle, and how does it relate to patellar luxations?

The Q (quadriceps) angle is the angle formed by the direction of the pull of the quadriceps group, the patella, and the patellar ligament. Using MRI, animals with grade 2 and 3 patellar luxations have larger Q angles than normal animals or those with a grade 1 patellar luxation.

11. Is there an association between hip dysplasia and patellar luxations?

No. Hip dysplasia, coxa valga, and lateral patellar luxations have not been consistently documented as concurrent or causative conditions.

12. Why are torsional and angular deformities associated with medial patellar luxations?

Torsional and angular deformities are caused by abnormal pressure exerted on the growth plates because of the displacement of the quadriceps muscle group. Increased pressure on the medial side of the femoral growth plate slows growth, and decreased pressure on the lateral side accelerates growth. This leads to lateral bowing of the femur. Tibial deformation occurs with the same types of forces acting on the tibial growth plates. These forces lead to medial displacement of the tibial tuberosity, medial bowing of the proximal tibia, and lateral torsion of the distal tibia.

13. If a middle-age to older-age animal presents with an acute onset of hindlimb lameness, is the patellar luxation the likely cause of the lameness?

No. It is more likely that the animal has sustained another concomitant injury, most likely a partial or complete tear of the cranial cruciate ligament.

14. How frequently does a ruptured cruciate ligament occur in dogs with chronic medial patellar luxations?

In 15-20% of cases.

15. Why would patellar luxation predispose a dog to cruciate ligament failure?

- Loss of quadricep muscles in reducing cranial drawer motion
- Abnormal stifle joint development causing stress of ligaments
- Concomitant degeneration of CrCL with age

16. What are the treatment principles used to surgically correct patellar luxations?

- Realign the quadriceps mechanism (decrease the Q angle)—tibial tuberosity transposition
- Create or deepen the trochlear groove—trochleoplasty techniques
- Modify the surrounding soft tissue structures to aid in reduction of the luxation—soft tissue releasing and imbricating techniques

17. What are the different trochleoplasty techniques, and what are the potential benefits or problems with each?

Trochlear sulcoplasty—Removing the articular cartilage and underlying subchondral bone to create a new groove. The resultant defect fills in with fibrocartilage, not as good as hyaline cartilage for articular surfaces.

Trochlear chondroplasty—A cartilage flap is elevated, the subchondral bone is removed, and the flap is replaced. This technique can only be used in young dogs (about 5 months of age) before the articular cartilage becomes more adherent to the underlying subchondral bone.

Trochlear wedge recession—An osteochondral wedge of bone is removed, additional subchondral bone is removed, the defect is widened, and the wedge is replaced. This allows for the replacement of the hyaline cartilage. There may be an increased risk of relaxation in stifle extension due to the limited amount of subchondral bone removed at the proximal aspect of the wedge.

Trochlear block recession—An osteochondral block of bone is removed, subchondral bone is removed, and the block is replaced. This technique is thought to decrease the incidence of luxations in stifle extension since the proximal aspect of the groove is deepened better than the wedge recession. It has been shown experimentally in a cadaver study that the block recession increased proximal patellar depth, increased the amount of the groove/patellar contact, recessed a larger portion of the groove, and better resisted luxation in an extended stifle as compared with the wedge recession technique.

18. What is the advantage of preserving the hyaline articular cartilage?

By preserving the hyaline cartilage, the amount of fibrocartilage deposited in the joint is minimized. Articular cartilage is a much better substance for articular surfaces. This allows for a quicker return to normal function.

19. What is a potential complication of a wedge recession?

Displacement of the wedge fragment and a resulting free bone fragment in the stifle.

20. How (generally) is a tibial tuberosity transposition performed?

The tibial tuberosity is freed from the tibia. Care is taken to leave the distal attachment of the patellar tendon intact. A small piece of cortical bone is removed from the recipient site (lateral or medial depending on the direction for the luxation). The tibial tuberosity fragment is levered into its new position and secured with 1 or 2 Kirschner wires engaging the caudal cortex of the tibia.

21. Why is it important to keep the distal attachment intact, and what should be done if it cannot be preserved?

The distal patellar tendon attachment acts as a tension band and aids in the stability of the transposed fragment, and opposes the proximal pull of the quadriceps group. If this attachment is lost, a tension band of orthopedic wire should be used to stabilize the fragment.

22. List soft tissue reconstruction techniques that are used to help stabilize the patella.

- Overlap tightening of the lateral or medial retinaculum
- Fascia lata overlap
- Medial sartorius muscle release
- Patellar and tibial antirotation sutures
- Desmotomy of medial or lateral retinaculum
- Quadriceps release

23. What is the most common cause of failure for the surgical treatment of patellar luxations?

Trying to overcome skeletal malformations by soft tissue reconstructive techniques alone. All grade 2 and higher luxations need realignment of the quadriceps mechanism via a tibial tuberosity transposition.

24. Is congenital patellar luxation hereditary?

Yes, medial patellar luxations are thought to be inherited; affected animals should be surgically sterilized and removed from the breeding pool.

25. In small dogs with medial patellar luxation, does surgery reduce the progression of DJD?

No. In studies of dogs with bilateral lesions, progression of DJD was noted in both treated and control groups. Increasing age at surgery was the only factor to correlate positively with the severity of joint degeneration.

26. How is a lateral patellar luxation treated?

The treatment plan is identical to the treatment for medial patellar luxations except on the opposite side of the joint (lateral release, medial imbrication, medial tuberosity transposition).

27. What is a frustrating complication of patellar luxation repair?

Causing a medial patellar luxation to become lateral luxation (or vice versa). It is important to check the adequacy of your repair prior to closing the skin.

28. Is it common for a patella to reluxate after surgical repair?

If the repair breaks down, relaxation is likely. It is not uncommon for animals to have a persistent grade 1 luxation after repair. The clinical significance of the residual luxation is unknown, however.

29. Discuss characteristics of patellar luxations in the cat.

Medial luxations are more common than lateral luxations. Devon Rex and Abyssinian cats are overrepresented. Angular and torsional deformities are not as common in the cat. Diagnosis is most frequently made in younger cats. Many cats are asymptomatic. Affected cats usually are weight-bearing. Persistent lameness requires surgical intervention. The prognosis is generally good postoperatively.

BIBLIOGRAPHY

1. Hayes AG, Boudrieau RJ, Hungerford LL: Frequency and distribution of medial and lateral patellar luxation in dogs: 124 cases (1982-1992). *J Am Vet Med Assoc* 205:716-720, 1994.

2. Johnson AL, Probst CW: Comparison of trochlear block recession and trochlear wedge recession for canine patellar luxation using a cadaver model. *Vet Surg* 30:140-150, 2001.
3. Kaiser S, Cornely D: The correlation of canine patellar luxation and the anteversion angle as measured using magnetic resonance images. *Vet Radiol Ultrasound* 42:113-118, 2001.
4. L'Eplattenier H, Montavon P: Patellar luxation in dogs and cats: pathogenesis and diagnosis. *Comp Contin Educ Pract Vet.* 24:234-240, 2002.
5. L'Eplattenier H, Montavon P: Patellar luxation in dogs and cats: management and prevention. *Comp Contin Educ Pract Vet* 24:292-298, 2002.
6. Remedios AM, Basker A: Medial patellar luxation in 16 large dogs. *Vet Surg* 21:5-9, 1992.
7. Roy R, Wallace L: Retrospective evaluation of stifle osteoarthritis in dogs with bilateral medial patellar luxation and unilateral repair. *Vet Surg* 21:475-479, 1992.
8. Vasseur PB: The stifle joint. In Slatter D, editor: *Textbook of small animal surgery*, ed 3, Philadelphia, 2002, W.B. Saunders, pp 2090-2132.

82. CRUCIATE LIGAMENT INJURIES AND TREATMENTS

Robert M. Radasch, D.V.M., M.S., Dip. A.C.V.S.

1. What are the origin and insertion points of the cranial cruciate ligament (CrCL)?

- Origin—medial surface of the lateral femoral condyle
- Insertion—craniomedial surface of the tibial plateau beneath the intermeniscal ligament

2. Is the CrCL one solid ligamentous structure?

No. It is divided into a small craniomedial and large caudolateral bands, which spiral around each other as the CrCL courses distally and medially.

3. What is the function of the CrCL?

To prevent craniocaudal movement of the tibia relative to the femur. It also limits excessive internal rotation of the tibia and, with the caudal cruciate ligament, provides a limited degree of varus-valgus support to the stifle joint during flexion.

4. Do the two distinct CrCL bands have any clinical importance?

Yes. Each band has a different function depending on the stifle joint flexion or extension. Animals can rupture one band (partial CrCL tear), while the other remains intact.

5. What is the function of each CrCL band?

The craniomedial band is taut during all phases of flexion and extension, whereas the caudolateral band is taut only in extension and becomes lax during flexion. The craniomedial band is the primary check against craniocaudal drawer motion.

6. With partial CrCL injuries, does one band tear more commonly than another?

Yes. The smaller craniomedial band ruptures more frequently than the caudolateral band. This results in subtle drawer motion in flexion but not in extension.

7. Why does the CrCL rupture?

- Excessive internal rotation of the tibia causes the CrCL to become twisted, subjecting the ligament to injury from the caudomedial edge of the lateral femoral condyle.

- Hyperextension of the stifle causes the roof of the femoral intercondylar notch to sever the CrCL.
- Biomechanical loss of structural and material strength of the ligament as a result of aging predisposes the CrCL to rupture from nontraumatic causes.
- Conformational (breed dependent) abnormalities result in straight standing stifle angles, and the roof of the intercondylar notch gradually cuts away or causes tearing of the craniomedial band of the ligament.
- Anti-collagen antibodies and immune complexes may weaken the ligament.
- Excessive tibial plateau slope resulting in repetitive increased strain of the CrCL leading to rupture.

8. List the three most common clinical presentations associated with CrCL injury.

1. Acute tear—sudden non-weight-bearing or partial weight-bearing lameness, which may improve slightly over 3-6 weeks.
2. Partial tear—a cyclical, recurrent mild weight-bearing lameness that resolves with rest or antiinflammatory drugs. Eventually the CrCL completely tears, and a non-weight-bearing lameness occurs. These animals often have significant degenerative joint disease of the stifle by the time the CrCL completely tears.
3. Chronic tear—acute exacerbation (severe lameness) of a chronic problem (mild lameness) and degenerative joint disease.

9. Do all dogs and cats with CrCL tears require surgery?

No. Dogs weighing <10 kg and cats often have adequate clinical function without surgery. Some surgeons believe conservative nonsurgical treatment in small dogs and cats may provide a good short-term clinical outcome but may predispose these patients to more severe progressive degenerative joint disease in the long term compared with an animal in which surgery was performed. Concomitant or subsequent (unstable stifle) meniscal injury may require surgery.

10. List typical physical examination findings for an animal with an acute CrCL rupture.

- Cranial drawer motion, increased internal tibial rotation
- Joint effusion
- Possible meniscal click
- Pain elicited on flexion and extension of joint

11. What tests can be performed clinically to identify stifle joint laxity and diagnose a CrCL tear?

- Positive cranial-drawer test (stifle palpation)
- Positive tibial-compression test (stifle and hock palpation)

12. List typical physical examination findings for an animal with a partial CrCL tear.

- Subtle drawer motion, with the joint in flexion, if the craniomedial band of the CrCL has torn. If the caudolateral band has torn or there is an incomplete interstitial tear of the CrCL, no instability is detected regardless of joint position.
- Crepitation on flexion and extension of the stifle.
- Pain on hyperextension of the joint.
- Medial joint buttress: periarticular joint fibrosis and osteophyte formation near the medial collateral ligament.
- Joint effusion.

13. How often can cranial drawer motion (either in flexion or extension) be detected in patients with a partial CrCL tear?

In a study of 25 patients with partial CrCL tears, only 50% of the patients had abnormal cranial drawer motion.

14. List typical physical examination findings for a chronic CrCL tear.

- Crepitation on flexion and extension of stifle
- Thigh musculature atrophy
- Partial or intermittent lameness
- Possible meniscal click
- Possible anterior drawer motion
- Periarticular joint capsule fibrosis (medial buttress)

15. Can an animal have a complete CrCL tear and no anterior drawer motion?

Sure. Severe degenerative joint disease and periarticular joint fibrosis can make detection of anterior drawer difficult. Some animals in which the caudal pole of the medial meniscus is folded cranially do not have drawer motion because the torn meniscus acts as a wedge in the joint, preventing drawer motion.

16. Is cranial drawer motion normal in immature patients?

Yes. Often young animals (<1 year old) have increased joint laxity (puppy drawer) with 3-5 mm of drawer present and an intact CrCL. A distinct end point is palpated as the tibia is moved cranially.

17. Do animals with bilateral CrCL tears have unusual clinical signs?

They appear as neurologic patients. The animal will not stand (crouched stance) unless forced to walk (on eggshells).

18. Is it common for a dog with CrCL reconstruction to injure the contralateral ligament?

Yes. Approximately 30-40% of dogs rupture the opposite CrCL within 12-18 months. This percentage increases (60%) if there is radiographic evidence of degenerative joint disease.

19. What is the signalment for an animal at a higher than average risk for a contralateral CrCL tear?

- Large, active animals
- Rottweiler breed
- Middle-age to older, spayed, female patients
- Overweight patients

20. In patients with an intermittent, non-weight-bearing lameness, pain on flexion and extension of the joint, and no drawer motion, are there any noninvasive, beneficial diagnostic tests?

Yes. These tests support, but cannot always confirm, CrCL injury. A definitive diagnosis usually requires joint exploration (or arthroscopy).

- Synovial fluid analysis (increased joint fluid quantity and elevation in total WBC count)
- Radiography (osteophytes along the femoral trochlear ridge, the tibial plateau and fabella, joint effusion, displacement of fat pad)
- Nuclear scintigraphy (joint inflammation)
- MRI (anatomic defects)

21. List epidemiologic parameters that place a dog at a high risk for CrCL rupture.

- Age (peak prevalence in dogs 7-10 years old or <4 years old)
- Large breed (rottweilers, Newfoundlands, retrievers, mastiffs, akitas)
- Neutered dogs (hospital population)
- Weight (>22 kg)

22. What percentage of dogs develop progressive osteoarthritis after a CrCL rupture has been surgically reconstructed?

Nearly 100%. However, the degree of osteoarthritis that develops may be dependent on the surgical procedure utilized (i.e., TPLO versus extracapsular repair).

23. What are the two general categories of CrCL reconstruction techniques?

1. Extracapsular (outside of the joint)
2. Intracapsular

24. List some commonly performed extracapsular techniques.

- Lateral (with or without medial) retinacular stabilization: Large, monofilament nonabsorbable sutures are placed from around the lateral (with or without medial) fabella through a hole in the proximal tibial crest.
- Imbrication technique: Multiple imbrication sutures (Lembert or mattress pattern) are placed along the lateral or medial joint capsule and fascia to stabilize the joint (often combined with retinacular sutures).
- Fibular head transposition: The fibular head and lateral collateral ligament are advanced cranially resulting in tension in the lateral collateral ligament and elimination of drawer motion.
- Tibial plateau leveling osteotomy (TPLO): A cylindrical osteotomy of the proximal tibia is performed, and the tibial plateau is rotated, leveled, and stabilized with a bone plate to eliminate cranial tibial thrust.

25. List some commonly performed intracapsular techniques.

- Over-the-top procedure: An autogenous graft of tissue is passed through the stifle joint, over the top of the lateral femoral condyle to mimic biomechanically the function of the CrCL. The graft is usually harvested from the patellar ligament and may contain a small wedge of patella and a portion of the quadriceps tendon or fascia lata.
- Under-and over technique: A 1-2 cm strip of fascia lata (with or without patellar tendon) is harvested and left attached to the proximal tibia, is passed under the intermeniscal ligament and through the joint, and is secured over the lateral femoral condyle.
- Paatsama technique: A 1-2 cm wide strip of fascia lata is harvested and left attached to the proximal tibia. The graft is then passed through bone tunnels created in both the proximal tibia and distal femur, which are placed at the anatomic origin and insertion points of the CrCL.
- Arthroscopic placement of an artificial synthetic CrCL: This has been performed in a limited number of clinical cases yielding impressive results.

26. What is a notchplasty?

A technique, often performed in humans, in which a stenotic intercondylar fossa of the femur is enlarged. The CrCL, CdCL, and fat are in the fossa.

27. Why would a notchplasty be performed?

- Because veterinary surgeons would try anything to improve the results of CrCL reconstructions.
- If there is stenosis of the ICF resulting from degenerative changes caused by a CrCL tear, placement of a ligament substitute in an orthotopic position may be difficult. Enlargement of the ICF permits better positioning and reduces trauma of the graft.
- There is some speculation that certain breeds or individual animals may have congenital ICF stenosis. If this is true, a prophylactic notchplasty might reduce the potential for CrCL rupture in these patients.

28. When using an extracapsular fabellotibial suture technique, does the type of knot used to secure the monofilament suture matter?

Yes. Experimentally a square knot is superior to a surgeon's or a sliding, half-hitch knot. A recently developed crimp-clamp system has been shown to be superior to all knotting methods.

29. Does placing a clamp across the first throw of a square knot used to secure the fabellotibial suture significantly weaken it?

Probably not, assuming adequate material was chosen in the first place. A study showed clamping the square knot had no adverse effects on the material properties of nylon polybutester, polypropylene, and nylon fishing line. This technique increased the stiffness of 27-kg leader fishing line.

30. Does the sterilization technique alter the strength of monofilament fishing lines commonly used to perform extracapsular repairs?

Depends on the material and manufacturers. Both steam sterilization and ethylene oxide have minimal effects on, and are suitable for, nylon leader line. Steam sterilization and ethylene oxide weakened standard nylon fishing line; ethylene oxide resulted in less weakening of the nylon in one study. Another study found that steam did not significantly alter the strength of fishing line but resulted in more elongation of the material. Overall, ethylene oxide is the preferred method of sterilization.

31. How many throws should be placed when using monofilament fishing line to perform an extracapsular repair?

Five; no significant improvement in strength is gained by using more throws.

32. Monofilament fishing line has become a popular material to perform extracapsular repairs. Is one type of fishing line better?

Yes. Monofilament nylon leader line has been found to be stiffer and resists higher loads than the standard nylon fishing line.

33. When performing a fabellotibial extracapsular reconstruction, what is the weakest part of the repair?

Assuming adequate size monofilament suture is used, the weakest point is where the monofilament suture passes around the fabella through the femoral-fabella ligaments. Often the monofilament suture can saw through the soft tissue, resulting in recurrence of anterior drawer motion.

34. A crimp-clamp system has become available for monofilament loop fixation when performing a fabellotibial extracapsular repair. Is this technique biomechanically superior to tied knots?

Possibly. The crimp-clamp system was found to be superior (experimentally) to knotted loops in all single load and cycled parameters tested, which include load to failure, initial loop tension, loop elongation, mode of failure, and point of failure. This assumes the weak link of the repair is the knot or crimp and not the anchor point of the suture around the fabella.

35. Which type of suture has been associated with pericapsular infections and draining tracts?

Large, braided (multifilament) suture.

36. List the most common complications associated with fibular head transportation (FHT).

- Iatrogenic fracture of the fibular head and neck
- Tearing or elongation of the lateral collateral ligament

- Postoperative seroma formation over the proximal lateral tibia
- Meniscal pathology and cranial drawer motion (experimentally)

37. What nerve is in the vicinity of the surgical approach for FHT?

The peroneal nerve passes caudally and below the fibular head.

38. What are the signs of inadvertent peroneal nerve injury?

- Overextension of the tarsus
- Knuckling of the digits
- Sensory loss over the dorsal aspect of the paw or the lateral aspect of the limb

39. When performing an autograph replacement for CrCL reconstruction, does harvest location of the graft affect its strength?

Yes. A graft based on the lateral third of the patellar tendon and fascia lata was found to be superior to other harvested grafts. Grafts taken from the central and lateral portions of the patellar tendon are biomechanically superior. Lateral grafts failed sequentially (versus abruptly as in central or medial grafts), which may allow recoverability of function if traumatically overloaded. The lateral graft is also wider and more accessible than a central graft.

40. When an autograft is harvested from dogs, is it as strong as the normal CrCL?

No. The CrCL can withstand approximately 3.5-9.5 times more load before failure and is 3-6 times stiffer than grafts taken from the central, middle, or lateral third of the patellar tendon. This is in contrast to human studies, which have shown that some autogenous grafts are stronger than the intact CrCL; this exemplifies why one cannot always extrapolate veterinary information from human data.

41. After an autograft is harvested, is its blood supply damaged?

Yes. After the graft is harvested, it is completely avascular and requires 5-6 months for the revascularization process. During this time, the graft undergoes ischemic necrosis, which compromises its material properties, making it susceptible to failure.

42. After an autograft revascularizes, will it ever be as strong as a normal CrCL?

No. Even after 26 weeks, when the graft reaches its maximum strength, it is only 28% that of a normal CrCL.

43. Can an extracapsular and intracapsular repair be combined?

Some surgeons advocate an extracapsular lateral retinacular stabilization technique in combination with an intracapsular autograft. They speculate that the extracapsular repair would support the stifle during the graft's revascularization period, minimizing graft failure.

44. What does TPLO stand for?

Tibial plateau leveling osteotomy.

45. What is cranial tibial thrust (CrTT)?

CrTT is a cranially oriented force resulting from: (1) tibial compression generated during weight-bearing and (2) contraction of the quadriceps muscle group and (3) the gastrocnemius muscle group.

46. How does a TPLO stabilize a CrCL-deficient stifle?

When the tibial plateau is leveled, the joint surface becomes perpendicular to the tibial functional axis. The tibial plateau slope assumes a cranial orientation during the stance phase of

the gait, converting the previous cranial tibial thrust into caudal tibial thrust. The caudal cruciate ligament then becomes the primary stabilizer of the stifle in a craniocaudal orientation.

47. After a TPLO is performed, will the stifle be palpably stable?

No. Cranial drawer motion will always be present. With this technique, cranial tibial thrust is eliminated by leveling the tibial plateau, but no replacement of the CrCL is performed.

48. Is there a difference in the tibial plateau slop (TPS) between dogs with CrCL rupture and normal unaffected dogs?

Some controversy exists! Several studies have suggested that dogs with CrCL rupture have greater TPS (23-25°) than normal unaffected dogs (TPS 18°). Other studies have not been able to substantiate this claim.

49. What is the ideal degree of tibial plateau leveling?

Tibial plateau leveling angle: 3.5 to 6.5°. This minimal tibial plateau rotation angle provides adequate stifle stability without causing excessive strain on the CdCL.

50. What is the potential detrimental effect of overrotation of the tibial plateau?

Overrotation could result in excessive strain on the CdCL resulting in its subsequent rupture.

51. Is the position of the osteotomy important?

You bet. If the osteotomy is positioned too anterior, the tibial crest will be weakened and potentially fracture. Ideally, the osteotomy arch should be centered over the intercondylar tubercles of the tibia while the distal end of the osteotomy is perpendicular to the caudal tibial cortex.

52. What is the best method of preventing tibial internal rotation when performing TPLO?

When rotating the osteotomy, be sure it is completely reduced and do not intentionally align the medial cortices during rotation. If a step exists between medial cortices, the plateau should be medially translated or the proximal cortex of the distal fragment should be shaved down to provide a flat surface for plate application.

53. What is the most common angular limb deformity reported following a TPLO?

Internal rotation of the tibia, although varus, valgus, and external rotations have been reported.

54. What is a meniscal release?

A technique in which the caudal meniscotibial ligament of the medial meniscus is transected to allow the caudal pole of the medial meniscus to move independently of the tibia.

55. Are there situations in which a TPLO should not be considered?

Yes, if the dog's CrCL is normal or the measured tibial plateau slope requires >12 mm of rotation (using a 24-mm biradial saw blade) to level it. Performing a TPLO with rotations >12 mm of the tibial plateau isolates the tibial tubercle and may predispose it to fracture from the pull of the quadriceps tendon.

56. If a dog has a tibial plateau slope requiring >12 mm of rotation, is there anything else that can be done?

Yes: combining a TPLO with a cranial closing wedge osteotomy of the cranial surface of the tibia. However, some surgeons will rotate the tibial plateau up to 35-40° and hope the tibial tubercle doesn't fracture. These surgeons feel there is a high complication rate with the cranial closing wedge osteotomy technique.

57. List potential complications associated with a TPLO.

- Plate breakage
- Screw breakage or loosening
- Tibial tubercle fracture
- Implant infection
- Seroma
- Malalignment of the osteotomy resulting in an angular limb deformity
- Nonunion
- Overrotation of the tibial plateau, resulting in subsequent damage to the caudal cruciate ligament

58. How effective has the TPLO procedure been?

Retrospective evaluation of 394 patients having a TPLO performed for either a complete or partial CrCL tear found normal function and activity returned for an excellent results in 73% of the cases, good function in 21%, fair result in 3%, and poor results in 2%. These evaluations were performed 1-8 years postoperatively. There is not a controlled study (yet) that compares the TPLO to other intracapsular and extracapsular procedures. Surgeons report the TPLO procedure has provided earlier return to function (often 2-4 weeks postoperatively) and better long-term results in dogs weighing <60 lb, compared with other techniques.

59. How much osteoarthritis should be expected after performing a TPLO?

Very little! Informal studies have documented that the TPLO procedure effectively slows the progression of osteoarthritis in dogs with CrCL tears. This is in contrast to most other extra- and intracapsular techniques, in which it is common to have rapid progression of arthritis within 6 months to 1 year following surgery.

60. What parameters influence the postoperative outcome after a CrCL reconstruction?

- Degree of preoperative osteoarthritis
- Absence or presence of a torn meniscus
- Patient's body weight
- Surgical procedure used (i.e., TPLO versus extracapsular retinacular stabilization in a 50-kg dog)
- Rehabilitation (physical therapy)

61. What lifestyle changes may be beneficial in recovering animals?

- Swimming activities to strengthen parapatellar support structures, maintain joint motions, and avoid concussive effects on damaged cartilage
- Avoidance of leaps out of pick-up trucks and decks or marathons on concrete surfaces

62. What are the origin and insertion points of the caudal cruciate ligament?

- Origin—intercondyloid fossa of the cranio-lateral (inside) surface of the medial femoral condyle
- Insertion—popliteal notch of the tibia

63. What is the function of the caudal cruciate ligament?

To prevent caudal translation of the tibia during flexion. It acts in concert with the CrCL to provide rotational support in flexion and varus-valgus stability during extension.

64. How often do isolated ruptures of the caudal cruciate ligament occur?

Rarely.

65. Why is isolated rupture rare?

- The caudal cruciate ligament is positioned in the joint such that loads sufficient to cause ligament damage are directed toward the CrCL.
- The caudal cruciate ligament is stronger than the CrCL.
- The direction of force needed to cause a caudal cruciate ligament tear is seldom clinically encountered.

66. What type of injury causes an isolated caudal cruciate ligament tear?

A cranial-to-caudal blow directed against the proximal tibia, most often a result of an automobile injury or the result of falling on the limb with the stifle flexed.

67. What physical examination findings are common with a dog presented with an isolated caudal cruciate ligament tear?

- Subtle caudal drawer motion (if palpation begins correctly with the joint in a neutral position)
- Mild intermittent, non-weight-bearing lameness

68. Do all isolated tears of the caudal cruciate ligament need to be repaired?

No. Retrospective clinical and experimental studies found the prognosis to be good regardless of how or if the patient was treated. Long-term prospective studies for efficacy of caudal cruciate ligament repairs have not been performed. Some surgeons recommend surgical reconstruction for large-breed dogs and athletic animals.

69. List surgical options that are currently available to reconstruct a torn caudal cruciate ligament.

- Suture stabilization—large monofilament sutures placed from the caudomedial corner of the tibia and fibular head to the proximal patellar tendon. Imbrication of the caudal and lateral joint capsule is also performed.
- Caudal redirection of the medial collateral ligament using a bone screw and spiked washer to eliminate caudal drawer motion.
- Tenodesis, or entrapment, of the popliteal tendon on the caudolateral aspect of the joint with a bone screw and spiked washer placed into the caudal tibia.

70. What is the terrible triad injury?

Combination of (1) CrCL, (2) caudal cruciate ligament, and (3) medial collateral ligament tears. Damage to the joint capsule, menisci, and lateral collateral ligament often occurs. This type of injury is often the result of an automobile injury or being kicked by a large animal. Total stifle-joint derangement, stifle-joint luxation, and multiple ligamentous stifle-joint injuries are terms used to describe the combination of lesions.

71. List treatment options for traumatic stifle derangement.

- Resection or suturing (peripheral) of torn menisci
- Repair of collateral ligament instabilities
- Repair of cruciate ligament instabilities
- Repair of capsular and retinacular tears
- External splintage (2-4 weeks) followed by physical therapy
- Transarticular pin stabilization with or without transarticular fixation for 4-6 weeks.
- Stifle-joint arthrodesis or hindlimb amputation in severe, irreparable cases

72. What is the prognosis for treatment of traumatic stifle-joint derangement?

Good to fair based on the severity of the injury and ability to repair individual lesions. Limb function is regained, although stifle-joint range of motion is reduced by 30-40°.

CONTROVERSIES

73. Is one form of CrCL reconstruction more successful than another?

One of the most frequently (and intensely) debated questions at surgery meetings during the past 15 years. Multiple studies have failed to prove (objectively) that one technique is superior to another; in general, success rates of 80-90% have been described for everything. However, the TPLO is rapidly gaining popularity and becoming the technique of choice in many veterinary teaching hospitals and referral surgical centers.

74. Do many dogs with CrCL rupture have concurrent immune-mediated synovitis?

Possibly. The debate is whether the lymphoplasmacytic synovitis is an immune-mediated arthropathy, causing weakening of the CrCL and eventual rupture, or if the chronic instability and joint degeneration with a CrCL tear lead to the lymphoplasmacytic synovitis.

75. When and why would a meniscal release incision be performed?

It should be performed during TPLO in animals with an intact caudal pole of the medial meniscus. Because a TPLO does not prevent cranial drawer, if an intact medial meniscus is left in place, the patient may develop a subsequent tear.

BIBLIOGRAPHY

1. Chauvet AE, Johnson AL: Evaluation of fibular head transposition, lateral fabellar suture, and conservative treatment of cranial cruciate ligament rupture in large dogs. *J Am Anim Hosp Assoc* 32:247-254, 1996.
2. Duval JM, Budsberg SC: Breed, sex, and body weight as risk factors for rupture of the CrCL in dogs. *J Am Vet Med Assoc* 215:811-814, 1999.
3. Morris E, Lipwix AJ: Comparison of tibial plateau angles in dogs with and without cranial cruciate ligament injuries. *J Am Vet Med Assoc* 218:363-366, 2001.
4. Nwadike BS, Roe SC: Mechanical comparison of suture material and knot type used for fabello-tibial sutures. *Vet Comp Orthop Traumatol* 11:47-52, 1998.
5. Reif U, Hulse DA, Hauptman JG: Effect of tibial plateau leveling on stability of the canine cruciate-deficient stifle joint: an in vitro study. *Vet Surg* 31:147-154, 2002.
6. Sicard GK, Hayaski K, Manley PA: Evaluation of five types of fishing material, two sterilization methods, and a crimp-clamp system for extra-articular stabilization of the canine stifle joint. *Vet Surg* 31:78-84, 2002.
7. Slocum B, Devine T: Tibial plateau leveling osteotomy for repair of cranial cruciate ligament rupture in the canine. *Vet Clin North Am Small Anim Pract* 23:777-795, 1993.
8. Vasseur PB: Stifle joint. In Slatter D, editor: *Textbook of small animal surgery*, ed 3, Philadelphia, 2002, W.B. Saunders, pp 2090-2132.
9. Warzee CC, Dejardin LM, Arnoczky SP, Perry RL: Effect of tibial plateau leveling on cranial and caudal tibial thrust in canine cranial-deficient stifles: an in vitro experimental study. *Vet Surg* 30:278-286, 2001.
10. Wheeler JL, Cross AR: The effect of tibial plateau leveling osteotomy angle and osteotomy reduction technique on angular and rotational limb deformities during the tibial plateau leveling osteotomy procedure. *Proceedings VOS*, Park City, Utah: 32: March 2002.

83. MENISCECTOMY

Elizabeth J. Laing, D.V.M., D.V.Sc., Dip. A.C.V.S.

1. What is a meniscus?

A plate of fibrocartilage that divides a joint cavity into two parts.

2. List three functions of a meniscus.

1. Aids in joint lubrication by spreading synovial fluid during movement
2. Absorbs shock and transmits load across articular surfaces
3. Increases stifle joint stability

3. How many menisci are in the dog?

Six. Two in each stifle (medial and lateral) and one in each temporomandibular joint.

4. What causes a meniscal injury?

In most cases, meniscus injuries occur concurrent with or secondary to cranial cruciate ligament (CrCL) injury.

5. Is this a common problem?

Among dogs and cats with stifle injuries, yes. Reported incidence ranges from 10% in small dogs and cats with acute CrCL instability to >90% in large or obese dogs with chronic instability.

6. Which meniscus is more commonly injured?

The medial meniscus, specifically the caudal portion.

7. Why?

The medial meniscus is more firmly attached to the tibia by the joint capsule and medial collateral ligament. In patients with CrCL instability, increased cranial drawer motion and internal stifle rotation places the femoral condyle in contact with the caudal horn of the medial meniscus. The increased pressure on the caudal meniscal rim causes longitudinal shearing and compression injuries. The lateral meniscus is more mobile and less prone to injury.

8. List the various types of meniscal injuries.

- Longitudinal or bucket-handle tears of the medial meniscus are the most common.
- Compression or crushing of the caudal horn of the medial meniscus; these injuries may progress to longitudinal tears if left untreated.
- Peripheral detachments usually occur after severe stifle trauma and usually have concurrent cruciate and collateral ligament tears and joint capsule disruption.
- Miscellaneous other injuries:
 - Axial fringe tears
 - Transverse tears
 - Discoid menisci
 - Calcified menisci

9. Is the type of injury important?

Yes and no.

- For the novice surgeon, knowing the common sites of injury increases the chance of recognizing and subsequently treating these injuries at surgery.
- For the patient, the type of tear has little bearing on prognosis.

10. What physical findings are suggestive of a meniscal injury?

Meniscal injuries should be suspected in every animal presenting with CrCL instability, especially those with a persistent lameness that does not improve with time, rest, and antiinflammatory medication. The amount of drawer motion can sometimes decrease after a meniscal tear if the torn portion becomes wedged between the cranial femoral condyle and the tibia. Gently pushing caudally on the tibial tubercle to replace the meniscus may allow better evaluation of drawer motion in these cases.

11. What is a meniscal click?

An audible or palpable snap produced when the torn piece of meniscus slips between the tibia and femoral condyle during stifle flexion or drawer motion.

12. Is a meniscal click pathognomonic for a meniscal injury?

No. Just as a meniscal tear may be seen but not heard, a stifle click may not necessarily indicate a torn meniscus. Other causes include crepitus from osteophytes or surgical sutures, cruciate ligament tags rubbing between articular surfaces, and luxation of the long digital extensor tendon.

13. What diagnostic (other than arthrotomy) tools may be useful?

- Diagnostic arthroscopy
- Contrast arthrography
- MRI

Unless calcified, menisci are not visible on survey radiographs.

14. What is the recommended treatment for a meniscal injury?

Surgery: a partial or complete meniscectomy. The relative merits of partial versus total excision are subject to debate.

15. What surgical approach is most useful?

Surgeon's preference. A medial parapatellar arthrotomy provides the best view and access to the medial meniscus. Others prefer a lateral approach, despite the increased challenge to visualization, because it is easily incorporated into an extracapsular CrCL repair.

16. How can visualization of the medial meniscus be enhanced?

- Placement of the patient in dorsal recumbency with the affected leg extended caudally, and the surgeon standing at the end of the table
- Cranial displacement of the tibia, either by an assistant or by placing a curved hemostat or Hohmann retractor into the popliteal fossa and gently levering the tibia forward
- Judicious use of self-retaining Gelpi retractors to open the joint space vertically and horizontally
- Partial removal of the fat pad, avoiding the small blood vessel contained therein
- Arthroscopy

17. When should one consider performing a primary meniscal repair?

Direct suturing of meniscal injuries is reserved for acute peripheral capsular tears without irreparable meniscal damage. Chronic or severe tears, especially if confined to the avascular portion of the meniscus, do not heal well and are better treated with meniscectomy.

18. What structures can be damaged during a meniscectomy?

- Articular cartilage
- Caudal cruciate ligament
- Medial collateral ligament (when working medially)
- Long digital extensor tendon (when working laterally)

19. What is the prognosis after a meniscectomy?

The more meniscal tissue removed, the greater the risk of subsequent articular cartilage degeneration and secondary osteoarthritis. This should not dissuade the surgeon from the procedure, however, because considerable relief of pain and lameness can be achieved by removing a severely damaged meniscus.

20. How can the prognosis be improved?

Physical therapy. Although the optimum timing and techniques have yet to be determined, dogs undergoing CrCL repair and medial meniscectomy show a clear benefit from postoperative rehabilitation.

CONTROVERSIES**21. Is there any benefit in removing the entire meniscus when just a portion of it is torn?**

Yes, at least in theory. Total meniscectomy removes any potential pathology, such as compression injury, in the intact portion of the meniscus that may have otherwise been overlooked at surgery. Also, by incising along the outer vascularized meniscal rim, this procedure may facilitate future meniscal regeneration. Finally, it is often technically easier for the novice surgeon to remove the entire portion rather than just the caudal horn.

22. What is the disadvantage of total meniscectomy?

The patient loses the spacer function of the meniscus, resulting in increased contact stress to the articular surfaces and potentially exacerbating the development of degenerative joint disease. Total meniscectomy has experimentally been shown to produce more degenerative articular cartilage changes than partial meniscectomy.

23. What is vascular access channeling?

A technique to enhance meniscal regeneration after partial meniscectomy. The meniscus is incised from the synovial attachment to the inner edge, theoretically allowing active pluripotent cells arising from the synovium to reach the damaged inner section of the meniscus and achieve healing. In experimental cases, menisci undergoing this procedure had increased regeneration when compared with menisci undergoing partial excision alone. It has not been evaluated in the clinical setting.

24. What is a meniscal release?

The caudal horn of the medial meniscus is incised at or near its lateral attachment on the intercondyloid eminence, to allow the caudal horn more freedom of movement during stifle motion and avoid the crushing effect of the femoral condyle. It is recommended for intact menisci in conjunction with tibial plateau leveling osteotomy, to minimize postsurgical meniscal damage after CrCL repair. Although of theoretic interest, its use has not been evaluated in conjunction with other methods of stabilization, and its long-term effects are unknown.

BIBLIOGRAPHY

1. Jackson J, Vasseur PB, Griffey S, et al: Pathologic changes in grossly normal menisci in dogs with rupture of the cranial cruciate ligament. *J Am Vet Med Assoc* 218:1281-1284, 2001.
2. Marsolais GS, Dvorak G, Conzemius MG: Effects of postoperative rehabilitation on limb function after cranial cruciate ligament repair in dogs. *J Am Vet Med Assoc* 220:1325-1330, 2002

3. Moses PA: Technique for surgical repair of peripheral tears and detachments of the canine medial meniscus. *Vet Comp Orthop Traumatol* 15:92-96, 2002.
4. Ralphs SC: Arthroscopic evaluation of menisci in dogs with cranial cruciate ligament injuries: 100 cases (1999-2000). *J Am Vet Med Assoc* 221:1601-1604, 2002.
5. Slocum B, Devine Slocum TD: Meniscal release. In Bojrab MJ, editor: *Current techniques in small animal surgery*, ed 4, Baltimore, 1998, Williams & Wilkins, pp 1197-1199.
6. Vasseur PB: Stifle joint. In Slatter D, editor: *Textbook of small animal surgery*, ed 3, Philadelphia, 2002, W.B. Saunders, pp 2090-2133.

84. TENDON INJURIES

Ron McLaughlin, D.V.M., D.V.Sc., Dip. A.C.V.S.

1. Is there such a disease as biceps bursitis in the dog?

No. Anatomically, there is no bursa associated with the biceps tendon as it traverses the shoulder joint. It is common for the tendon and its enveloping synovial sheath to become inflamed (bicipital tenosynovitis).

2. What causes bicipital tenosynovitis?

Inflammation of the biceps tendon and its synovial sheath may result from a strain injury to biceps, direct trauma to the tendon, or irritation from an osteochondrosis-related joint mouse. Adhesions between the tendon and the sheath may eventually limit shoulder joint motion. Recent evidence indicates that inflammation of the tendon and sheath is not a consistent finding, suggesting that a degenerative process within the tendon may contribute to the disease in some dogs.

3. What are the typical signalment and clinical signs of a dog with bicipital tenosynovitis?

Signalment

- Medium to large breed
- Middle age
- Hunting and active dogs

Clinical signs

- The onset of clinical signs is usually gradual.
- Initially, the lameness is mild, intermittent, and associated with exercise.
- The dogs willingly bear weight on the limb but are reluctant to flex and extend the shoulder joint (pain is induced as the tendon slides through the groove).
- Eventually the shoulder muscles atrophy.
- Pain can be elicited by applying digital pressure to the tendon region and manipulating the shoulder joint.

4. How is bicipital tenosynovitis diagnosed?

- Relevant history
- Clinical signs
- Radiography
- Ultrasonography

Radiographs may rule out other causes of shoulder lameness and, in more chronic cases, reveal calcification of the tendon and osteophytes on the intertubercular groove. Ultrasonographic evaluation may reveal irregularities in the tendon body, tendon ruptures, synovial hyperplasia,

and joint mice. High-frequency linear ultrasound transducers (7.5-10 MHz) are used to identify tendon ruptures, tenosynovitis, and medial luxation of the biceps brachii tendon.

Synovial fluid analysis, nuclear scintigraphy, and contrast arthrography are rarely used, but may help confirm a diagnosis of bicipital tenosynovitis.

5. Discuss treatment of bicipital tenosynovitis.

Results are better if the disease is treated early before degenerative joint or groove disease develops. The initial treatment is rest (6 weeks) and nonsteroidal antiinflammatory drugs. Intra-articular or local prednisolone acetate injections (20-40 mg) are often successful (about 70%) if used before severe pathologic changes occur and if adhesions or joint mice are not present. Tenodesis (surgical transposition of the origin of the biceps tendon) is indicated when response to medical treatment is unsatisfactory or when adhesions or joint mice restrict joint motion. The tendon is removed from the intertubercular groove and reattached to the humerus using a screw and spiked washer. Approximately 50-60% of dogs regain full use of the limb and a normal gait after surgery. The remainder are often intermittently lame as a result of chronic degenerative joint disease. A recent technique recommended for treatment of bicipital tenosynovitis is arthroscopic tenotomy. The tendon of origin of the biceps muscle is severed (using sharp transection or a bipolar radiofrequency electrosurgical unit) under arthroscopic guidance. Clinical results have thus far been promising, with most dogs regaining good to excellent function.

6. What is infraspinatus contracture?

An uncommon cause of lameness in hunting dogs resulting from acute trauma causing partial rupture and scarring of the infraspinatus muscle and tendon.

7. What are the clinical signs associated with infraspinatus contracture?

- Dogs generally develop an acute lameness while hunting.
- The initial lameness resolves but is replaced in 3-4 weeks by a chronic lameness characterized by an inability to internally rotate (pronate) the shoulder joint.
- Attempts to pronate the shoulder during examination cause the scapula to lift away from the body wall.
- The dogs are not painful during palpation, and the elbow is adducted while the paw is abducted.
- The limb is circumducted during ambulation.
- The condition can affect both forelimbs.

8. What is the treatment for infraspinatus contracture?

Tenotomy and excision of the insertion of the muscle on the proximal humerus. A craniolateral approach to the shoulder joint is used. The dog's gait should return to normal almost immediately after surgery.

9. Can mineralization of the supraspinatus tendon cause lameness in dogs?

Maybe. Mineralization of the supraspinatus tendon has been reported as an incidental finding and a cause of lameness in large dogs. The mineralization is evident radiographically near the greater tubercle of the humerus. Overuse or repetitive trauma may lead to degeneration of the tendon and dystrophic calcification, similar to calcifying tendinopathies seen in humans.

10. How is mineralization of the supraspinatus tendon differentiated from mineralization associated with bicipital tenosynovitis?

Dogs with mineralization of the supraspinatus tendon are typically not painful when flexing the shoulder joint. A tangential radiograph of the intertubercular groove is helpful to distinguish the location of the calcification.

11. What structures comprise the common calcaneal tendon (Achilles tendon)?

- Gastrocnemius tendon (largest component)
- Superficial digital flexor (SDF) tendon
- Common tendon of the biceps femoris, semitendinosus, and gracilis muscles

12. What clinical signs are associated with avulsion of the gastrocnemius tendon from its insertion on the calcaneus?

- Dogs are usually lame immediately after the injury and have a painful swelling proximal to the calcaneus.
- A defect in the tendon may be palpable or demonstrated ultrasonographically.
- With time, weight-bearing resumes, and a characteristic stance develops: The stifle is extended, the hock is moderately flexed, and the digits are flexed.

13. What causes the gastrocnemius tendon to avulse?

Degeneration of the tendon-bone junction is postulated as the cause in older, overweight females. Although an uncommon clinical entity in cats, traumatic rupture of the tendon has been reported.

14. Why do the digits flex during weight-bearing after avulsion of the gastrocnemius tendon?

Because of the added weight applied to the intact SDF tendon (as it passes over the calcaneus).

15. What are the origin and insertion of the SDF tendon?

The SDF tendon originates on the lateral fabella of the stifle joint, courses distally along with the gastrocnemius muscle, and crosses over the proximal end of the calcaneus before inserting on the digits.

16. Luxation of the superficial digital flexor tendon is a cause of lameness reported most commonly in what breeds of dogs?

- Shelties
- Collies

17. What is the most common luxation of the SDF tendon?

The SDF tendon is held in place by a medial and a lateral retinaculum as it passes over the tip of the calcaneus. The medial attachment is smaller and weaker and more likely to rupture, allowing the tendon to luxate laterally.

18. What morphologic differences in the proximal calcaneus may predispose dogs to luxation of the SDF tendon?

In many Sheltie and collie dogs with SDF luxation, the calcaneus is slender, the calcaneal groove is shallow, and the tip of the calcaneus is slanted distolaterally.

19. What are the clinical signs associated with luxation of the SDF tendon?

- A mild, intermittent lameness and swelling near the tip of the calcaneus
- A popping sensation that may be palpated over the calcaneus as the tendon luxates and reduces

20. Discuss the recommended treatment for luxation of the SDF tendon.

Stabilization of the tendon using external coaptation is usually unrewarding. Surgical stabilization is indicated and consists of replacing the tendon in the calcaneal groove and imbricating the torn retinaculum. Polypropylene mesh has been used for surgical failure and revisions of imbrication.

21. What are clinical signs of deep digital flexor tendon injuries?

Penetrating wounds to the palmar or plantar aspects of the distal limb producing variable lameness and hyperextension of the digits.

22. List the basic principles of tendon surgery.

- Atraumatic and aseptic techniques
- Strict hemostasis
- Anatomic, end-to-end anastomosis with monofilament, nonabsorbable suture using patterns designed specifically for tendon repair

23. List some suture patterns that are used for tendon repairs.

- Mason-Allen
- Krackow
- Modified Kessler (locking loop)
- Three-loop pulley horizontal mattress
- Modified Bunnell-Mayer

24. How do tendons heal?

Via extrinsic and intrinsic (epitenon) mechanisms characterized by inflammation, phagocytosis, fibroplasia, and collagen deposition. Passive motion and controlled mobilization beginning 3 weeks after injury are ideal for reducing adhesions and increasing tensile strength. Realistically, in veterinary patients, external splintage and immobilization are used for 6 weeks after injury or surgery.

BIBLIOGRAPHY

1. Gilley RS, Wallace LJ, Hayden DW: Clinical and pathological analysis of bicipital tenosynovitis in dogs. *Am J Vet Res* 63:402-407, 2002.
2. Guerin S, Burbridge H: Achilles tenorrhaphy with a modified surgical technique and cranial half cast. *Vet Comp Orthop Traumatol* 11:205-210, 1998.
3. Kramer M, Gerwing M, Sheppard C, Schmike E: Ultrasonography for the diagnosis of diseases of the tendon and tendon sheath of the biceps brachii muscle. *Vet Surg* 30:64-71, 2001.
4. Mauterer JV, Prata RG, Carberry CA, et al: Displacement of the tendon of the superficial digital flexor muscle in dogs: 10 cases (1983-1991). *J Am Vet Med Assoc* 8:1162-1165, 1993.
5. Mughannam A, Reinke J: Avulsion of the gastrocnemius tendon in three cats. *J Am Anim Hosp Assoc* 30:550-556, 1994.
6. Piermattei DL, Flo GL: Diagnosis and treatment of orthopedic conditions of the fore and hindlimbs. In *Handbook of small animal orthopedics and fracture treatment*, ed 3, Philadelphia, 1997, W.B. Saunders.
7. Reinke JD, Mughannam AJ, Owners JM: Avulsion of the gastrocnemius tendon in 11 dogs. *J Am Anim Hosp Assoc* 29:410-418, 1993.
8. Stobie D, Wallace LJ: Chronic bicipital tenosynovitis in dogs. *J Am Vet Med Assoc* 207:201-207, 1995.
9. Wall CR, Taylor R: Arthroscopic biceps brachii tenotomy as a treatment for canine bicipital tenosynovitis. *A Am Anim Hosp Assoc* 38:169-175, 2002.
10. Williams N, Payne JT: Deep digital flexor tendon injuries. *Comp Contin Educ Pract Vet* 19:853-861, 1997.

85. TRAUMATIC MYOPATHIES

Randall B. Fitch, D.V.M., M.S., Dip. A.C.V.S.

1. What is the prevalence of muscle injuries in the dog?

The true prevalence in dogs is unknown, but it is probably underestimated. Skeletal muscle constitutes approximately 50% of the total body mass in the dog, but only 5% of reported injuries. The low frequency of muscle injuries in dogs and cats may be due to failures in reporting and diagnosing injuries, especially when they accompany more apparent or severe injuries.

2. List the major mechanisms of muscle injury.

- Contusion
- Laceration
- Rupture
- Strain
- Compartment syndrome
- Ischemia
- Denervation

3. How does muscle heal?

By the same mechanisms as all tissues:

- Inflammation
- Débridement
- Repair and remodeling

The type and severity of injury determine whether the muscle heals by regeneration of functional myofibrils or scar formation. The extracellular matrix that surrounds and organizes muscle fibers also provides a scaffolding for regenerating myofibers and the building blocks (mucopolysaccharides, proteoglycans, and collagen) required for repair. The orientation and structure maintained by the extracellular matrix are essential for muscle contraction.

4. Is fibrosis beneficial or detrimental in the healing of muscle?

Although fibrous scar tissue provides tensile strength and plays a part in normal muscle healing, excessive scar tissue impedes muscle fiber regeneration and interferes with muscle contraction. Healing by scar tissue may decrease the muscle's functional ability to produce tension by 50%. Resection of devascularized or fibrotic muscle may be required to regain functional characteristics of the muscle. Apposition and immobilization of tissue edges minimize scar tissue formation and allow penetration of regenerating muscle fibers.

5. What type of suture patterns should be used in muscle?

Ideally, none. The holding strength of muscle is poor, and muscle, being a dynamic organ, is ill suited to any suture penetrating the contractile components. When it is possible, the surgeon should take advantage of surrounding tendons and aponeuroses for suture purchase. Sutures can be placed in muscle sheaths using a mattress pattern or tension-relieving sutures (e.g., near-far-far-near suture pattern) with absorbable, monofilament suture, which may require bolstering with stents or fascia lata. Multiple sutures may be preplaced so that the repair can be progressively tightened to overcome natural muscle contraction.

6. When should physical therapy be initiated after muscle repair?

Mobility across the healing muscle should not begin until the remodeling stage of healing is reached. Premature mobilization of muscle after injury or surgery increases granulation and scar tissue production, resulting in poor penetration by regenerating muscle fibers and disruption of the repair. Prolonged immobilization results in irregular orientation of muscle fibers, decreased tensile strength, and excessive scar contraction. Controlled motion and stress during later stages of healing are required to promote functional parallel orientation of regenerating muscle. For optimal function, complete immobilization is recommended for the first 3 weeks after repair or injury. The immobilization period is followed by controlled mobilization (restricted activity with cage confinement or soft support bandage, controlled leash walks, and passive range of motion) for an additional 3-6 weeks, then a gradual return to normal activity over several weeks.

7. What is a muscle strain injury?

Injury during athletic activities from overstretch and overuse resulting in disruption of muscle fibers, most commonly near the muscle-tendon junction. These injuries are characterized by inflammation, followed by healing with marked fibrosis.

- Grade I muscle strains (the least severe) involve tearing of a few muscle fibers with pain and local spasm.
- Higher grades indicate increased structural damage, pain, and hemorrhage, with grade IV being complete muscle rupture.

8. Does muscle strain injury affect muscle function?

Strength of muscle contraction is greatly affected by strain injury, but recovery appears to be rapid. Muscle disruption and minor hemorrhage are present immediately after injury. Inflammation becomes pronounced in the days following, and by 1 week, the inflammation is replaced by fibrous tissue. Some muscle fibers regenerate, but normal histology is not restored, and scar tissue persists depending on the degree of injury. Healing of muscle by fibrous scar tissue predisposes it to reinjury and possible muscle contracture.

9. If damaged muscle is predisposed to trauma, what preventive measures can be taken to avoid reinjury?

Although stretching is considered by many to prevent muscle strain injury, evidence for this is lacking. Stretching may be difficult to initiate in pets. Muscle is viscoelastic; warm-up exercise or simply warming up the temperature of the muscle has a protective effect in muscle injury.

10. Which is the most commonly injured region of muscle?

Musculotendinous junction.

11. What muscle strain injuries have been reported in the dog?

FORELIMB	HINDLIMB
Rhomboideus	Iliopsoas
Serratus ventralis	Tensor fascia lata
Biceps	Sartorius
Pectorals	Pectineus
Triceps	Gracilis
Flexor carpi ulnaris muscles	Achilles mechanism

12. How are muscle strain injuries diagnosed?

- Mature, athletic dogs are most commonly affected and are presented with varying degrees of lameness, focal swelling, subcutaneous hemorrhage, palpable muscle displacement, and pain.
- Muscle strain injury should not be treated as an exclusionary diagnosis.
- Further confirmation can be provided through direct specific palpation (shaving the region can be enlightening in some cases), specific stressing of the muscle in question, sonographic imaging, and MRI.

13. How is muscle strain injury treated?

- Ice packs during the first 24 hours posttrauma
- Warm compresses after 24 hours
- Compressive wraps
- Antiinflammatory medications
- Analgesic medications
- Muscle relaxants
- Rest
- Controlled physical therapy
- Surgery

Although acute, minor injuries appear to respond well to nonaggressive treatment, chronic and severe muscle injuries may not. Severe muscle strains may require a more aggressive approach involving surgical débridement, repair, or tenomyectomy.

14. What is muscle contracture?

Muscle is replaced by a noncompliant, nonfunctional fibrous tissue that restricts normal motion, often adhering to adjacent joint structures and interfering with normal limb action. The most common muscle contractures in the dog include the infraspinatus, quadriceps, gracilis, supraspinatus, and semitendinosus muscles.

15. Discuss treatment of muscle contractures.

Based on the location of the lesion.

Infraspinatus contracture results in tethering of normal shoulder motion, producing an unusual limb action characterized by circumduction of the leg. Treatment is by infraspinatus tenotomy, which releases the infraspinatus tendon pull and restores a nearly normal gait.

Quadriceps muscle contracture occurs primarily in young dogs after fractures of the distal femur resulting in voluntary or enforced immobilization of the limb and eventual fibrous ankylosis of the stifle joint. Initially, many of these changes are reversible, but they become permanent after several weeks. Advanced quadriceps contracture has a poor prognosis even with treatment and commonly results in a nonfunctional leg. Treatment should be directed toward prophylaxis (90°-90° flexion splint for 3-5 days) and early recognition of this condition. Rigid fracture stabilization and early return to function are critical to preventing the condition. Resection of fibrotic tissues, restabilization of femoral fractures, and active physical therapy may help chronic conditions.

Gracilis muscle contracture occurs in active, middle-age German shepherd dogs. Affected dogs are able to maintain normal activity and exercise freely but have a characteristic jerky gait. Surgery (resection of affected muscle) initially alleviates the lameness, but recurrence has been reported several months after surgery. Both conservatively and surgically treated dogs remained active and healthy with no progression of the disorder, although the abnormal gait remained unchanged.

Fibrotic myopathy of the semitendinosus muscle also is reported in the German shepherd dog, resulting in restrictive fibrotic bands in the muscle producing a characteristic gait abnormality with hyperflexion of the stifle joints. Surgical resection of these fibrous bands produces only temporary relief with recurrence usually within 6 months.

16. Discuss myositis ossificans.

Myositis ossificans results in mineralization within muscle possibly producing discomfort and lameness. This condition has been described in several locations in the dog, including muscles of the caudal hip region, shoulder, quadriceps, and cervical musculature. Large, middle-age, active dogs are most commonly affected. Lameness is believed to result from mechanical interference caused by the mineralized mass; the size and location of the mineralization plays an important role in the severity of lameness. Surgical excision of the mass is curative; local injection of antiinflammatory medications, including steroids, is usually unrewarding.

17. What is compartment syndrome?

Pressure-induced injury to muscle resulting from swelling or hemorrhage within a confined osteofascial space. Elevated interstitial pressure impairs microvascular perfusion and produces neuromuscular injury with pain, swelling, and eventual necrosis of muscle. Three general mechanisms exist for increasing the compartmental pressure:

1. Hemorrhage or injection into the compartment
2. Postischemic tissue swelling within the compartment
3. External pressure from a bandage or cast

18. What are the clinical symptoms and locations of compartment syndrome in the dog?**Symptoms**

- Nonresolving swelling
- Pain
- Tense muscle

Locations

- Craniolateral crus
- Caudal crus
- Caudal antebrachium
- Quadriceps (cranial femur)

19. How is compartment syndrome diagnosed?

By measuring compartmental pressure using a pressure catheter (Wick catheter, Slit catheter, transducer-type catheter, and hypodermic needle connected to a three-way stopcock and manometer). Normal intrafascial pressure is -2 to $+8$ mm Hg. Pressures exceeding 30 mm Hg are clinically significant and result in necrosis of skeletal muscle if the duration is >8 hours.

20. Are there common muscle injuries that occur in humans that may be undiagnosed in the dog?

Yes. An example is delayed-onset muscle soreness (DOMS). In this common condition, muscle pain occurs 24-72 hours after vigorous exercise. Muscle weakness may persist for several days after resolution of soreness.

BIBLIOGRAPHY

1. de Haan JJ, Beale BS: Compartment syndrome in the dog: Case report and literature review. *J Am Anim Hosp Assoc* 29:134-140, 1993.
2. Laitinen OM, Flo G: Mineralization of the supraspinatus tendon in dogs: a long-term follow up. *J Am Anim Hosp Assoc* 36:262-267, 2000.
3. Lewis D: Gracilis or semitendinosus myopathy in 18 dogs. *J Am Anim Hosp Assoc* 33:177-188, 1997.
4. Montgomery R, Fitch R: Muscles and tendons. In Slatter D, editor: *Textbook of small animal surgery*, ed 3, Philadelphia, 2002, W.B. Saunders, pp 2264-2271.

86. ARTHRODESIS

Trevor N. Bebchuk, D.V.M., Dip. A.C.V.S.

1. What are the differences among arthrodesis, fusion, and ankylosis?

Arthrodesis is surgical fixation of a joint designed to accomplish fusion of the joint surfaces by promoting the proliferation of bone cells. Fusion of a joint is the end result of arthrodesis, but it may occur naturally after severe joint disruption (comminuted intraarticular fractures). Arthrodesis should be distinguished from ankylosis, which is the immobility or consolidation of a joint because of disease or injury and is usually a result of periarticular contracture and fibrosis.

2. For which joints has arthrodesis been described?

- Carpus
- Tarsus
- Metacarpophalangeal
- Metatarsophalangeal
- Stifle
- Elbow
- Shoulder
- Intervertebral joints

3. What is the purpose of bone graft in arthrodesis?

The bone graft hastens the rate of bone fusion (cancellous graft) and, in some instances, provides structural support (cortical graft).

4. What are the different properties of cancellous, cortical bone, and substitute grafts?

CANCELLOUS BONE GRAFT	CORTICAL BONE GRAFT	CERAMIC GRAFT WITH BMP
Osteoconductive properties	Osteoconductive properties	Osteoconduction
Osteoinductive properties	Structural support	Osteoinduction
Osteogenic properties		Osteogenesis
BMP, bone morphogenetic proteins.		

5. Which type of bone graft is used most often in arthrodeses?

Cancellous bone graft is the gold standard for arthrodesis; cortical grafts have been used as inlay grafts for additional structural support.

6. What sites can be used for harvest of cancellous bone graft?

- Proximal lateral humerus
- Proximal medial tibia
- Iliac crest

In the mature animal, the proximal humerus provides the most accessible and greatest quantity of graft. In young animals, the flared metaphyses of most long bones contain good cancellous bone with high osteogenic potential.

7. How should bone graft be treated during harvest and transfer?

The graft should be collected before application and placed in a sterile metal bowl immersed with the patient's blood. It must be protected from dehydration, and graft chips should be <2-3 mm in diameter to maximize graft nutrition by diffusion. Graft should be placed loosely at the site on viable bone and healthy soft tissues closed over the wound.

8. List the means of stabilization for arthrodesis.

- Dynamic compression plate
- Specialty bone plates such as T-plates, 2.7 mm/3.5 mm or 2.0/2.7 mm arthrodesis plates
- Transarticular lag screws
- Cross pins
- Pins and tension band wire
- External skeletal fixators



Figure 86-1 Lateral projection of a pantarsal arthrodesis performed using a plantar approach and a 2.7/3.5 hybrid dynamic compression plate.

9. Is rigid internal fixation alone adequate for successful arthrodesis?

No. In many situations, the fixation is placed on the compression side rather than the tension side of an arthrodesis. A region that normally has motion and is now fixed is less mechanically stable than a bone with proper rigid internal fixation. Fixation, regardless of its stiffness, is in a mechanically compromised position. For these reasons, it is advisable to use supplemental support, such as a cast, splint, or non-weight-bearing sling, in most arthrodeses.

10. What are the major considerations for selecting a method of arthrodesis?

- Amount of motion at the joint
- Stability of the fixation

For a joint with a large amount of normal mobility, more rigid fixation is required than for a less mobile joint.

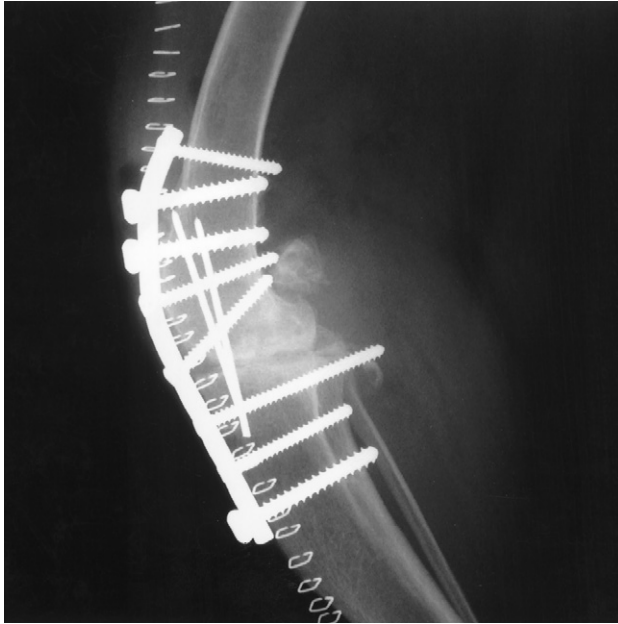


Figure 86-2 Lateral projection of a stifle arthrodesis performed using a 3.5 broad dynamic compression plate and crossed Kirschner wires. Note that the angle of arthrodesis is 135° , which is slightly larger than the opposite stifle standing angle of 145° .

11. Is it important to remove the articular cartilage when performing an arthrodesis?

Yes. The cartilage should be removed to leave congruent bone surfaces of subchondral cancellous bone to facilitate fusion. Any areas of cartilage not removed can lead to delayed fusion. Drilling (or forage) into subchondral bone (medullary cavity) also aids in osteogenesis.

12. Which planes must be evaluated during an arthrodesis?

- Flexion-extension
- Varus-valgus
- Axial or rotational alignment

13. List the basic principles of successful arthrodesis.

- Complete removal of all articular cartilage
- Autogenous cancellous bone grafting
- Rigid internal fixation
- Supplemental external fixation
- Functional angle of fusion

14. What adjustments may need to be made to normal stifle angle when performing stifle arthrodesis?

During stifle arthrodesis, femoral and tibial osteotomies (to remove the articular cartilage and provide congruency for stabilization) cause limb shortening. Leg length can be recovered by stabilizing the joint in an angle 5° - 10° greater (more extension) than the normal (contralateral) standing stifle angle.

15. Which types of injuries are appropriately treated by arthrodesis?

In general, the procedure is indicated for conditions that result in pain, instability, and loss of joint function for which no reconstructive option is available:

- Acute severe joint derangements involving loss of bone or ligamentous structures such that joint integrity cannot be reestablished
- Chronic joint instability not amenable to reconstructive surgery
- Painful intraarticular or periarticular malunion or nonunion
- Painful degenerative joint disease not amenable to medical therapy
- Severe growth deformities and congenital luxations
- Peripheral nerve injury that results in loss of function of a distal joint

16. List contraindications for arthrodesis.

- Fulminating infection
- Previously fused, contralateral joints (elbow and stifle)

17. Discuss complications and morbidity associated with arthrodesis.

Delayed union, malalignment, and implant complications. Limb disuse is the major manifestation of morbidity. The more distal the joint, the less likelihood of morbidity after arthrodesis because distal joints are less mobile than proximal joints. Other sources of morbidity include implant breakage, loosening, and osteomyelitis.

18. How does a bone plate affect the bone proximal and distal to an arthrodesis?

Stress risers at the plate ends proximal and distal to the arthrodesis can lead to fractures. This is a risk in the metacarpals and metatarsals after pancarpal or pantarsal arthrodesis because the bones are small and the plates are larger than normal to accommodate the radius or tibia. Increasing the length of the metacarpal bone covered by the plate and decreasing the screw hold diameter may decrease the risk of fractures.

19. How long does it generally take an arthrodesis to achieve joint fusion?

Fusion is radiographically evident after 8-20 weeks. The range is based on:

- Type of injury
- Patient age
- Quality and quantity of graft material
- Type of fixation

20. What are the appropriate angles of arthrodesis for the shoulder, elbow, carpus, and tarsus?

In all joints, this angle should be (measured with a goniometer) equal to the opposite limb in a standing position. If this is not possible, the following guidelines (canine) may be used:

- Elbow—130°-140°
- Carpus—170°
- Shoulder—105°-110°
- Tarsus—135°-145°

21. Is the functional outcome after successful arthrodesis acceptable?

- Arthrodesis of the carpus and tarsus provides a functional, pain-free limb with mild gait abnormalities.
- Arthrodesis of the elbow, shoulder, and stifle results in a more obvious gait disturbance; most dogs use the leg with pain-free function at slower gaits and when standing.
- Amputation may be an option in some dogs.

BIBLIOGRAPHY

1. Cofone MA, Smith GK, Lenehan TM: Unilateral and bilateral stifle arthrodesis in eight dogs. *Vet Surg* 21:299-303, 1992.
2. Decamp CE, Martinez SA, Johnston SA: Pantarsal arthrodesis in dogs and a cat: 11 cases (1983-1991). *J Am Vet Med Assoc* 203:1705-1707, 1993.
3. de Haan JJ, Roe SC, Lewis DD: Elbow arthrodesis in twelve dogs. *Vet Comp Orthop Traumatol* 9:115-118, 1996.
4. Li A, Gibson N, Carmichael S: Thirteen pancarpal arthrodeses using 2.7/3.5 mm hybrid dynamic compression plates. *Vet Comp Orthop Trauma* 12:102-107, 1999.
5. Piermattei DL, Flo GL: Principles of joint surgery. In Piermattei DL, Flo GL, editors: *Brinker, Piermattei and Flo's handbook of small animal orthopedics and fracture repair*, Philadelphia, 1997, W.B. Saunders, pp 201-220.
6. Whitelock RG, Dyce J, Houlton JEF: Metacarpal fractures associated with pancarpal arthrodesis in dogs. *Vet Surg* 28:25-30, 1999.
7. Wilke VL, Robinson TM, Dueland RT: Intertarsal and tarsometatarsal arthrodesis using a plantar approach. *Vet Comp Orthop Traumatol* 13:28-33, 2000.

87. OSTEOMYELITIS

Joseph Harari, M.S., D.V.M., Dip. A.C.V.S.

1. What is osteomyelitis?

Inflammation of the periosteum, cortex, and medullary cavity of bone; most frequently associated with bacterial infections, although nonsuppurative osteomyelitis associated with skeletal mycotic infections or reactions to metal implants have been described.

2. Name the causes of osteomyelitis.

- Trauma or operative procedures (most common)
- Contiguous extension from soft tissue structures
- Hematogenous spread from distant focus (diskospondylitis)

3. What are the pathophysiologic events of septic osteomyelitis?

- Bacterial colonization, replication
- Vascular stasis, tissue ischemia
- Capillary permeability, neutrophilic infiltration, and engulfment of bacteria
- Neutrophil lysis, enzymes release, tissue destruction
- Focal abscessation (Brodie's abscess) if adequate host defenses or periosteal invasion and inflammation leading to bone destruction

4. What is a sequestrum?

Dead bone involved as a nidus for inflammation or infection.

5. What is an involucrum?

Zone of sclerotic bone surrounding inflammatory or septic bone disease.

6. List clinical signs of osteomyelitis.

- Focal pain, swelling, discharge at wound site
- Limb dysfunction
- Leukocytosis, nonregenerative anemia
- Pyrexia (infrequent)

7. **List radiographic signs of osteomyelitis.**
 - Soft tissue swelling
 - Irregular periosteal reactions
 - Implant failure
 - Delayed healing
 - Cortical lysis
 - Increased medullary density
8. **When do radiographic changes become evident?**

At a minimum, 10-14 days after injury or surgery.
9. **How is osteomyelitis diagnosed?**
 - Clinical history of trauma or surgery
 - Clinical signs
 - Radiographic changes
 - Cytologic and microbiologic evaluations of wounds
 - Nuclear scintigraphy (increased uptake)
10. **Which aerobic bacteria have been associated with osteomyelitis?**
 - *Staphylococcus* (most common)
 - *Escherichia coli*
 - β -Hemolytic *Streptococcus*
 - *Proteus*
 - *Pseudomonas*
 - *Corynebacterium*
 - *Pasteurella*
 - *Klebsiella*
11. **Which anaerobic bacteria have been associated with osteomyelitis?**
 - *Bacteroides*
 - *Peptostreptococcus*
 - *Clostridium*
 - *Fusobacterium*
 - *Actinomyces*
12. **List characteristics of anaerobic infections.**
 - Polymicrobial Gram staining results
 - Persistent exudative lesions
 - Failure in antibiotic treatment or aerobic bacterial isolation
13. **Why are anaerobic infections of osteomyelitis difficult to identify?**
 - True low rates of incidence
 - Sampling, transport, or isolation errors
 - Difficulty in performing antimicrobial sensitivity patterns
 - Overlooked in polymicrobial infections involving more common aerobes
14. **What are important considerations for antibiotic therapy of osteomyelitis?**
 1. What are the likely causative organisms?
 2. What is the susceptibility of these microbes?

3. Will drug therapy provide effective local concentration?
4. What are untoward effects of the drug therapy?

15. List characteristics of mycotic infections.

- Geographic distribution
- Hematogenous dissemination after spore inhalation
- Multicentric lesions
- Possible underlying immunodeficiency

16. Which mycotic agents have been identified with osteomyelitis?

- *Coccidioides immitis*
- *Blastomyces dermatitidis*
- *Histoplasma capsulatum*
- *Cryptococcus neoformans*

17. What are cryptic infections?

Chronic, recurrent, or dormant bacterial proliferation associated with plates or screws and often not producing overt clinical signs. Causative agents produce a peribacterial mucopolysaccharide film (glycocalyx) promoting adherence to implants and covering the microbes as a barrier to cellular and humeral defense mechanisms and antimicrobial therapy.

18. What is bacterial slime?

The glycocalyx or biofilm composed of matrix and serum proteins, ions, cellular debris, and carbohydrate.

19. How is osteomyelitis treated?

- Débridement of necrotic bone and soft tissues
- Lavage with isotonic solutions
- Open wound drainage, closure via second intention
- Removal of failed implant and fracture restabilization
- Cancellous bone grafting
- Appropriate antimicrobial therapy

20. Name the benefits of using autogenous cancellous grafts in the treatment of osteomyelitis.

- To fill in osteomyelitic bone cavity
- To substitute for resected nonviable bone
- To promote healing of a motion-associated, septic nonunion

21. List some commonly used antibiotics.

- Amoxicillin-clavulanate
- Cefazolin
- Ciprofloxacin or enrofloxacin
- Clindamycin
- Cloxacillin
- Metronidazole
- Potentiated sulfas

22. What are the spectra of activity of commonly used antimicrobial drugs?

DRUG	GRAM-POSITIVE AEROBES	GRAM-NEGATIVE AEROBES	ANAEROBES
Amoxicillin-clavulanate	++	+	++
Cefazolin	+	+	+
Clindamycin	++	—	++
Cloxacillin	++	—	+
Enrofloxacin	+	—	++
Potentiased sulfas	+	+	+

23. How long should bacterial infections be treated?

Minimum of 2-4 weeks; continued even after cessation of overt clinical or radiographic signs.

24. What is the Papineau technique for treatment of chronic osteomyelitis?

- Open drainage after débridement (saucerization)
- Delayed internal fixation and autogenous, cancellous bone grafting
- Second intention wound healing or secondary closure

25. What are some novel approaches to treatment of osteomyelitis?

- High local wound concentration delivery via gentamicin-impregnated polymethyl-methacrylate beads.
- Local, biodegradable (polylactic acid polymers, collagen) implants containing ampicillin, gentamicin, or cephalosporins
- Regional or intravascular perfusion via pumps or direct injections

26. How can osteomyelitis be avoided?

- Aseptic and biologic surgical techniques
- Appropriate prophylactic or therapeutic antimicrobial therapy
- Early detection and aggressive intervention to prevent bone necrosis and implant failures

BIBLIOGRAPHY

1. Dernell WS: Treatment of severe orthopedic infections. *Vet Clin North Am Sm Anim Pract* 29:1261-1274, 1999.
2. Johnson KA: Osteomyelitis in dogs and cats. *J Am Vet Med Assoc* 205:1882-1887, 1994.
3. Lew DP, Waldvogel FA: Osteomyelitis. *N Eng J Med* 336:999-1007, 1997.
4. Muir P, Johnson KA: Anaerobic bacteria isolated from osteomyelitis in dogs and cats. *Vet Surg* 21:463-466, 1992.
5. Rochat MC: Preventing and treating osteomyelitis. *Vet Med* 96:678-684, 2001.
6. Tobias KM, Schneider RK: Use of antimicrobial-impregnated polymethyl methacrylate. *J Am Vet Med Assoc* 208:841-845, 1996.

88. OSTEOARTHRITIS

Spencer A. Johnston, V.M.D., Dip. A.C.V.S.

1. What is osteoarthritis (OA)?

The gross and histopathologic, biochemical, and biomechanical alterations (including deterioration) in articular cartilage and periarticular tissues leading to decreased joint function. Clinically, it is characterized by joint pain, tenderness, limitation of movement, crepitus, occasional effusion, and variable degrees of local inflammation. The term degenerative joint disease is often used synonymously with OA.

2. Describe the alterations in articular cartilage.

Articular cartilage is composed primarily of chondrocytes and cartilage matrix and is a smooth surface that serves to distribute load over and provide nearly frictionless movement between the ends of the bones. The cartilage matrix contains mainly collagen, proteoglycans, and water. Collagen provides tensile strength, and proteoglycans contribute compressive strength to this tissue. The earliest changes of osteoarthritis are characterized by disruption and loss of the collagen fibrils and proteoglycans. This eventually leads to gross changes ranging from fibrillation and fissures to complete loss of surface cartilage, exposing underlying bone. As these changes occur, cartilage loses its ability to distribute forces over the surface of the joint, and there is decreased smooth joint motion.

3. Discuss causes of OA.

OA usually occurs secondary to some type of injury to the cartilage. This injury may occur as the result of direct trauma to the cartilage, such as a fracture involving the articular surface. Alternatively, cartilage trauma may result from abnormal biomechanics associated with the loss of ligamentous support, such as cruciate ligament rupture. OA may also result from abnormal cartilage development whereby chondrocytes in the abnormal cartilage are injured by normal forces, as in the case of osteochondritis dissecans.

In nearly all instances, some type of injury or abnormality of the chondrocyte initiates the release of prostaglandin E_2 and proteoglycan and collagen fragments. The synovial membrane is stimulated by these substances to produce inflammatory products, such as cytokines (interleukin-1, interleukin-6, and tumor necrosis factor- α) and more prostaglandins. The cytokines stimulate the anabolic and catabolic function of the chondrocytes, so that there is increased production of collagen, proteoglycans, and metalloproteinases (which break down collagen and proteoglycans). If this cycle of increased anabolic and catabolic function continues, the anabolic capacity is eventually exhausted, and catabolic processes prevail, leading to deterioration of the articular cartilage and periarticular fibrosis.

4. Do joints wear out as the result of overuse?

Not really. Articular cartilage has limited ability to repair itself after injury. It is a metabolically active tissue that responds to stresses. Although aging changes occur in articular cartilage, there is evidence to suggest that a high level of activity does not cause OA unless that activity places a supraphysiologic force on the joint.

5. Will a dog with an acetabular fracture, cruciate ligament rupture, or hip dysplasia develop OA?

Yes.

- With articular fractures, an injury to the cartilage is sustained, initiating a complex series of biochemical changes that result in further damage to the joint.
- With cruciate ligament rupture, the articular cartilage experiences abnormal forces that initiate the same change.
- Although genetic factors have a large role in the development of hip dysplasia, the clinical manifestations of hip dysplasia in the mature dog are due to the osteoarthritic changes that result from this complex condition.

6. Do all patients suffering an injury to cartilage develop severe OA that requires treatment?

No. Articular cartilage has a variety of control mechanisms to limit cartilage destruction. These products include tissue inhibitors of metalloproteinase (TIMP) and various growth factors (insulin-like growth factor) to promote cartilage repair. If normal biomechanical function can be restored (anatomic alignment and reduction of an articular fracture), further cartilage injury may be reduced or avoided. If other factors can be modified to reduce stress placed on an injured joint, it is less likely that further chondrocyte injury will occur. OA can range from being mild (not requiring treatment) to severe instances requiring joint replacement or fusion.

7. If OA is a disease of articular cartilage and articular cartilage is aneural, why do patients experience pain with this condition?

Although OA is defined primarily by changes in the articular cartilage, it is not the only tissue affected. In addition to articular cartilage, there are changes in the synovial membrane, joint capsule, and subchondral bone. The joint capsule has a rich supply of nociceptors (pain receptors), and the subchondral bone also contains nociceptors, although to a lesser degree. Stimulation of these nociceptors owing to biochemical changes that occur within the joint as well as owing to alterations in biomechanics and stresses placed on the periarticular tissues results in pain associated with movement, leading to the discomfort typically associated with OA. Pain does not come from the articular cartilage itself but is a consequence of the cascade of changes associated with damage to this normally smooth, nearly frictionless surface.

8. Which is worse—loss of motion or pain associated with OA?

Pain is usually considered to be the major complaint associated with OA. Loss of function, typified by decreased range of motion, can usually be accommodated unless an individual is performing at a high athletic level. For the typical pet, pain relief is the primary goal.

9. What is the best way to treat OA?

Specific recommendations vary in each case.

- Therapy common to all patients with OA includes modification of exercise patterns to include regular periods of exercise that does not place excessive strain on the affected joint (instead of irregular periods of highly strenuous exercise) and weight loss, if appropriate.
- The next level includes treatment with nonsteroidal antiinflammatory drugs (NSAIDs).
- The last level involves surgery to replace or eliminate the joint.

10. Why exercise a painful joint that has altered biomechanics?

One of the ways that the joints are spared excessive loads is through the support of the muscles, ligaments, and tendons surrounding the joint. If a joint is not used, these tissues atrophy, which results in less support for the already abnormal joint. This causes the already abnormal cartilage to experience more force, contributing to further damage to the articular surface and

resulting in more pain. Moderation of exercise, so that pericapsular muscle mass is maintained (without causing excessive loads on the articular cartilage), is considered beneficial.

11. How much exercise is appropriate?

Common sense needs to prevail here. Some patients are good about limiting their activity, whereas others run and jump until they cannot use the limb anymore. For patients that exercise hard and suffer pain and stiffness, the owners must try to limit the amount of strenuous activity through leash restriction or controlled duration and type of activities (especially on hard surfaces).

12. Does obesity cause OA?

Obesity alone is unlikely to cause OA. Obesity causes increased stress on joints. If these joints are abnormal to begin with, either because of previous injury or because of congenital predisposition (hip dysplasia), obesity exacerbates the changes and clinical signs associated with OA. Often the clinical signs of OA can be substantially alleviated by weight reduction.

13. How do NSAIDs work?

By inhibiting prostaglandin production, decreasing the low level of peripheral inflammation present in OA. NSAIDs also provide analgesia by inhibiting prostaglandin production in the central nervous system.

14. Do NSAIDs cure OA?

No. NSAIDs are useful for treating the pain associated with OA and increasing the patient's levels of comfort and function.

15. Discuss the role of COX-2 inhibitors.

Cyclooxygenase (COX) is the major enzyme responsible for the conversion of arachidonic acid (produced as the result of cell membrane damage) to prostaglandins. Prostaglandins, specifically prostaglandin E_2 , increase the sensitivity of nociceptors to stimuli and are important mediators of pain in the osteoarthritic joint. Other prostaglandins produced as the result of cyclooxygenase activity include prostaglandin E_1 , prostacyclin, and thromboxane. These prostaglandins have important physiologic functions.

In the early 1990s, two forms of cyclooxygenase were discovered and named COX-1 and COX-2. COX-1 is thought to be responsible for the production of prostaglandins associated with normal physiologic function and is found in such tissues as the stomach, kidney, and platelets. COX-2 was thought to be induced as the result of inflammation and responsible for producing prostaglandins such as prostaglandin E_2 . It was hypothesized that if COX-2 could be inhibited without inhibiting COX-1, many of the side effects associated with NSAID use could be avoided.

Although the entire story regarding the use of NSAIDs is not as straightforward as the description of COX-1 and COX-2 would lead one to believe, there is evidence to suggest that COX-2-specific inhibitors do decrease the number of serious side effects (especially related to the gastrointestinal system) associated with NSAID use in humans. There is no evidence to suggest that they are any more effective for the palliation of painful symptoms associated with OA or that they can halt or reverse the progression of OA.

16. What NSAIDs are approved for use in dogs?

- Phenylbutazone
- Meclofenamic acid
- Carprofen
- Etodolac
- Deracoxib (new COX-2 inhibitor)
- Meloxicam
- Tepoxalin (combination cyclooxygenase/lipoxygenase (COX/LOX) inhibitor)

All of these drugs except phenylbutazone and meclofenamic acid have undergone study in trials specifically designed to test their efficacy in dogs with OA.

Aspirin has been used for many years in dogs, but is not approved by the U.S. FDA for this purpose.

17. Which NSAID is the most effective for alleviating the painful symptoms of OA?

There have not been any studies in veterinary medicine comparing NSAIDs for efficacy in treating OA. There is evidence from human studies to suggest that a specific NSAID may be more effective for a single individual, but comparative studies on large populations do not consistently indicate superior efficacy of any single NSAID. It is reasonable to believe that if one NSAID is not effective for a particular patient, that patient may respond to a different NSAID. A lack of response does not mean that all NSAIDs will be ineffective for that patient.

18. What side effects are associated with NSAIDs?

The major side effect is usually GI toxicity, ranging from mild GI upset to severe and life-threatening bleeding or gastric ulceration and perforation. Although consistent difference among NSAIDs has not been noted with respect to efficacy, there is a well-recognized difference among NSAIDs with respect to ability to cause GI bleeding and ulceration in humans. Other GI effects include nausea, vomiting, diarrhea, and gastric pain. Although GI toxicity is recognized with NSAID use in dogs, epidemiological study characterizing and defining the risk of an adverse GI event with use of the various NSAIDs in dogs has not been performed in a large clinical population.

19. What about hepatotoxicity?

Carpfen has been reported to cause hepatotoxicity in a small percentage of dogs that receive it. This condition is characterized by hepatocellular necrosis. Hepatotoxicity, regardless of the NSAID involved, seems to be an idiosyncratic reaction and is perhaps due to unusual metabolism of the drug in certain patients whereby toxic metabolites of the drug result from hepatic metabolism. An alternative hypothesis is that hepatotoxicity is due to an immune-mediated phenomenon. Most patients that develop hepatotoxicity recover from the condition if the drug is discontinued and they receive supportive care.

20. What about nephrotoxicity?

NSAIDs work by inhibiting prostaglandins, and prostaglandins are important for vasodilation in the kidney. In animals that are normovolemic, there is little prostaglandin activity in the kidney and the effect of NSAID administration seems to be negligible. There is little evidence to suggest that long-term administration of NSAIDs to healthy animals results in renal failure. NSAIDs should be used cautiously in patients that have preexisting renal disease or are hypovolemic.

21. What are the treatments for OA in cats?

- Environmental modifications to reduce leaping and climbing
- Weight reduction if obese patient
- Aspirin
- Meloxicam
- Possibly butorphanol or corticosteroids
- Possibly oral nutritional supplements (glucosamine and chondroitin sulfate)

CONTROVERSIES

22. Are glucosamine and chondroitin sulfate efficacious?

Maybe. Glucosamine and chondroitin sulfate are marketed as nutritional supplements and have not undergone the scientific scrutiny of pharmaceuticals such as NSAIDs. As a result, convincing evidence of their efficacy is not necessary for them to be sold.

There is a growing body of evidence that indicates glucosamine and chondroitin sulfate can modulate the metabolism of chondrocytes in vitro. This modulation often includes an increase in proteoglycan synthesis or a decrease in metalloproteinase production, or both. There is a paucity of well-controlled, double-blind studies indicating the effectiveness of these products clinically. Some evidence (studies in humans) is beginning to emerge that the products may be effective for treating symptoms associated with low grades of OA, but it is not yet clear that the products modulate the actual progression of OA.

23. What are the most effective dose and formulation of glucosamine and chondroitin sulfate?

Because the nutritional supplementation industry is not strictly controlled, there are many different formulations available. The actual content of glucosamine or chondroitin sulfate in these products may vary. Scientific dose-efficacy studies have not been performed to determine the most effective dose for many of these products.

24. Discuss the role of polysulfated glycosaminoglycans (PSGAGs).

Although there is in vitro information suggesting that PSGAGs may be effective in stimulating proteoglycan production, increasing hyaluronan production, and decreasing degradative enzyme activity in isolated chondrocytes or cartilage explants, results of various studies have been inconsistent. A beneficial effect has been reported in the cruciate ligament transection model (acute injury) of canine OA. Although there are many anecdotal reports regarding efficacy of this product, there are no published studies involving a large number of clinically affected dogs that confirm the efficacy of this product. A study by Lust et al. showed a protective effect of PSGAGs when given to puppies genetically predisposed to hip dysplasia.

25. Do glucosamine, chondroitin sulfate, or PSGAGs cause any harm?

Although minor alterations in clotting profiles have been reported, they do not have a major clinical impact, unless another disease process that also affects clotting is present. Minor gastrointestinal upset has been anecdotally reported for glucosamine and chondroitin sulfate in a small percentage of canine patients and a larger percentage of human patients.

BIBLIOGRAPHY

1. Budsberg SC, Johnston SA, Schwarz PD: Efficacy of etodolac for the treatment of osteoarthritis of the hip joints in dogs. *J Am Vet Med Assoc* 214:206-210, 1999.
2. Dassler CL: Histological features of osteoarthritic canine cartilage after prolonged administration of carprofen. *Vet Comp Orthop Traumatol* 16:32-37, 2003.
3. Impellizzeri JA: Effect of weight reduction on clinical signs of lameness in dogs with hip osteoarthritis. *J Am Vet Med Assoc* 216:1089-1091, 2000.
4. Johnston SA: Osteoarthritis. *Vet Clin North Am Sm Anim Pract* 27:699-953, 1997.
5. Lust G, Williams AJ, Burton-Wurster N: Effects of intramuscular administration of glycosaminoglycan polysulfates on signs of incipient hip dysplasia in growing pups. *Am J Vet Res* 53:1836-1843, 1992.
6. MacPhail C, Lappin MR, Meyer DJ: Hepatocellular toxicosis associated with administration of carprofen in 21 dogs. *J Am Vet Med Assoc* 212:1895-1901, 1998.
7. Reimer ME, Johnston SA, Leib MS: The gastroduodenal effects of buffered aspirin, carprofen, and etodolac in healthy dogs. *J Vet Intern Med* 13:472-477, 1999.
8. Seavalla K: Effect of polysulfated glycosaminoglycan on DNA content and proteoglycan metabolism in normal and osteoarthritic canine articular cartilage explants. *Vet Surg* 29:407-414, 2000.
9. Lascelles BD, Henderson AJ, Hackett IJ: Evaluation of the clinical efficacy of meloxicam in cats with painful locomotor disorders. *J Small Anim Pract* 42:587-593, 2001.

Section IV

Neurosurgery

89. INTERVERTEBRAL DISC DISEASE

Ron McLaughlin, D.V.M., D.V.Sc., Dip. A.C.V.S.

1. What is the name of the outer, fibrous portion of the intervertebral disc?

Annulus fibrosus.

2. What is the name of the central, gelatinous portion of the intervertebral disc?

Nucleus pulposus.

3. What is Hansen type I disc degeneration?

Occurs primarily in chondrodystrophic breeds of dogs. Chondroid metaplasia (more collagen, less proteoglycans, less water) of the nucleus pulposus and weakening of the annulus fibrosus begin at 2-9 months of age. As the disease progresses, routine spinal movement can result in prolapse of the nucleus pulposus through the degenerative annulus. The herniated disc material causes signs of acute, compressive myelopathy. Dogs often show clinical signs of acute disc herniation at 3-6 years of age.

4. What is Hansen type II disc degeneration?

Occurs in nonchondrodystrophic dogs, including large breeds. Fibroid metaplasia occurs within the disc and leads to protrusion or bulging of the disc. The result is a chronic, slowly progressive myelopathy in older dogs (5-12 years of age).

5. What causes the neurologic dysfunction associated with disc herniation?

- Dynamic force of the herniated disc material injuring the spinal cord
- Physical displacement of the spinal cord by disc material in the epidural space (mass effect)
- Hypoxic changes caused by pressure on the vascular system within the cord
- Ischemia and edema within the cord
- Increased pressure caused by cord swelling within the confines of the dura and vertebral canal
- Inflammatory response to the herniated disc material

6. What are the goals of the neurologic examination?

Determination of the location and severity of the spinal lesion.

7. What is the difference between paresis and paralysis (plegia)?

- Paresis is a partial deficit in motor function.
 - Plegia indicates complete loss of voluntary movement.
- Some authors use plegia (paralysis) to indicate voluntary motor and sensory (deep pain) losses.

8. What is a useful grading system for neurologic signs?

Increasing severity with higher number:

- Grade 1—spinal pain

- Grade 2—mild ataxia (proprioception deficits)
- Grade 3—severe ataxia, no weight-bearing
- Grade 4—no voluntary motor function
- Grade 5—no motor function or deep pain perception

9. What is meant by the term upper motor neuron (UMN) disease?

UMNs are the motor systems in the brain that control the lower motor neurons and are responsible for initiation and maintenance of movement and tone in the extensor muscles of the body. The primary clinical sign of UMN disease is paresis or paralysis caudal to the injury, along with exaggerated reflexes (hyperreflexia) and increased extensor tone. UMN disease of the hindlimbs indicates a lesion cranial to L4 and is commonly seen with thoracolumbar disc herniation. UMN disease to the forelimbs suggests a lesion cranial to C6. Atrophy after UMN injury is mild and gradual and a result of disuse.

10. What is meant by the term lower motor neuron (LMN) disease?

LMNs are the efferent neurons connecting the central nervous system to the muscles. They are located in the gray matter of all spinal cord segments where their axons form peripheral spinal nerves. LMN disease is characterized by paralysis, decreased muscle tone, and decreased reflexes (hyporeflexia or areflexia). Muscle atrophy occurs quickly after LMN injury. LMN disease can occur after disc herniation affecting the brachial or pelvic intumescence.

11. What are clinical signs in a dog with thoracolumbar disc herniation?

- The forelimbs and cranial nerves are normal.
- The hindlimbs show signs of upper motor neuron disease. Depending on the severity and chronicity of the herniation, the hindlimbs may be paretic or paralyzed. If ambulatory, the patient is often ataxic and has hyperreflexic femoral and patellar reflexes.
- Other signs might include focal hyperpathia along the spine, bowel or bladder dysfunction, reluctance to jump or climb stairs, crying in pain, and an arched back (kyphosis).

12. What clinical signs might be seen in a dog with cervical disc herniation?

- The cranial nerves are normal.
- Dogs have neck pain, are reluctant to move their head or neck, cry out in pain, and have few neurologic deficits.
- Neurologic signs, if present, are usually consistent with UMN disease (including paresis, ataxia, and hyperreflexia affecting the hindlimbs, forelimbs, or both).
- Paralysis of the limbs is uncommon after cervical disc herniation, but can occur.

13. What is a root signature?

In some cases, dogs are presented for forelimb lameness (hold limb in flexion) or associated with neck pain. This is called a root signature and is caused by compression or irritation of the nerve roots (C6-T2 cord segments between C4-5 to T1-2 vertebrae) innervating the forelimb.

14. What are the differential diagnoses for intervertebral disc disease?

- Fibrocartilaginous emboli
- Spinal trauma (fracture or luxation)
- Primary or metastatic neoplasia of the spinal cord or vertebrae
- Myelomalacia
- Myelitis
- Meningitis
- Discospondylitis
- Endocrine neuropathies

- Degenerative myelopathy
- Vertebral anomalies and spinal dysraphism
- Demyelinating diseases
- Peripheral neuropathies

15. What are the most common sites for cervical disc herniation?

C2-3 and decreasing caudally.

16. What are the most common sites for thoracolumbar disc herniation?

T11-12 to L1-2 (75%).

17. Why does thoracolumbar disc herniation occur infrequently cranial to T10?

An intercapital ligament courses dorsally over the discs from T2 to T10 and helps prevent herniation of disc material into the epidural space.

18. List the typical survey radiographic findings of intervertebral disc herniation.

- Narrowing or wedging of an intervertebral disc space
- Change in shape of the intervertebral foramen at the site of the herniation
- Narrowing of the space between facets
- Mineralized disc material visible in the spinal canal

19. How accurate are survey radiographs for identifying the site of thoracolumbar disc herniation?

Evaluation of these films may fail to determine the site of herniation accurately in 30-40% of patients.

20. How accurate are survey radiographs for identifying the site of cervical disc herniation?

The overall accuracy rate of survey radiographs for correctly identifying the site of cervical disc extrusion is approximately 35%.

21. What are the typical myelographic signs of intervertebral disc herniation?

- Extradural compression, including loss or deviation of the contrast column over the disc space.
- Spinal cord may appear widened on the orthogonal radiographic view.

22. How accurate is myelography?

Evaluation correctly identifies the site in 85-95% of patients.

23. What other imaging modalities may be helpful in diagnosing disc herniation?

MRI and CT are beneficial and available in a limited number of hospitals.

24. How does one evaluate a patient for conscious deep pain sensation?

The clinician firmly pinches the patient's digits with a forceps and assesses the response. Conscious perception of pain is indicated by the patient crying out, or attempting to bite, attempting to get away; in some cases, the response may be limited to dilation of the pupils. Withdrawing the foot without conscious recognition of pain is a reflex and suggests only loss of deep pain sensation.

25. What is progressive myelomalacia?

Also called hematomyelia or progressive, hemorrhagic myelomalacia. Although the exact cause is uncertain, it is likely the result of severe ischemia caused by trauma, hemorrhage,

vasospasm, and hypoxia within the damaged spinal cord. Massive catecholamine release may be an important factor in the development of myelomalacia. The ischemic cord quickly undergoes necrosis and complete nervous tissue destruction. The autocatalytic process causes ascending and descending necrosis of motor neurons and sensory fibers. Clinical signs include LMN dysfunction and ascending analgesia soon after spinal trauma. The prognosis is grave, and patients usually die of respiratory failure within days of injury.

26. When is medical therapy indicated for treatment of disc herniation?

In patients with pain alone (no neurologic deficits) or with a first episode of mild ataxia. Medical treatment is also recommended in patients when the prognosis is grave with or without surgery, such as those with a loss of deep pain recognition for 48 hours or those with myelomalacia.

27. What is the appropriate medical therapy for disc herniation?

- The most important part of medical therapy is strict confinement.
- Analgesics and antiinflammatory medications are often given but may have minimal effect on the disease.
- For paralyzed patients, care should include prevention of decubital ulcers, proper bladder care, and physical therapy.

28. What surgical procedures are used for treatment of disc herniation?

Disc herniation is generally treated by decompressive surgery. Cervical disc herniations can be decompressed by performing a ventral slot procedure. Thoracolumbar herniations are usually decompressed by performing a hemilaminectomy or foraminotomy procedure. The herniated disc material is removed from the epidural space.

29. What are the advantages of a hemilaminectomy compared with a dorsal laminectomy?

- Allows complete removal of the herniated disc material
- Less invasive
- Less traumatic to the cord
- Less likely to result in a postoperative scarring that can compress the spinal cord

30. What is a laminectomy membrane?

Constrictive fibrosis between epaxial musculature and the spinal cord and dura mater after decompressive surgery.

31. How is a laminectomy membrane avoided?

- Retaining lateral facets and lamina during dorsal laminectomy
- Placement of absorbable gelatin sponge or fat in bone defects
- Meticulous closure of overlying muscles and fascia

32. What is the prognosis after surgery?

Variability in clinical signs, treatments, and postoperative follow-up evaluations makes it difficult to provide definitive, scientifically valid statements. In general, dogs with deep pain before surgery recover 65-95% of the time, usually within 6 weeks. Recovery rates for dogs with loss of deep pain sensation before surgery are 25-75%.

33. Which perioperative variable is most useful as a prognostic indicator for time to ambulation after surgical decompression for intervertebral disc herniation?

Nonambulatory dogs with intact pain sensation that undergo decompressive surgery for intervertebral disc herniation return to ambulation more rapidly if they have voluntary motor function after surgery.

34. What are indications of recovery?

Reverse order of preoperative signs:

- Deep pain perception
- Voluntary motor function
- Ataxia—proprioception deficits
- Weight-bearing, ambulation

35. How common are recurrences after disc surgery?

After decompressive thoracolumbar disc surgery, recurrent neurologic signs occur in 35–42% of patients. Reoperations were described in 6% of dogs, primarily dachshunds.

36. When is a durotomy indicated?

Many surgeons believe a durotomy is rarely, if ever, helpful. Some surgeons perform a durotomy in patients with severe neurologic deficits and a grave prognosis, and when the spinal cord appears to be severely injured. Although a durotomy is unlikely to be helpful in these circumstances, gross visualization of myelomalacia assists in providing a true prognosis to the owner.

37. What is meant by the term UMN bladder?

Injury to the spinal cord between the brain stem and L7 (cranial to the innervation to the bladder) can result in detrusor areflexia and sphincter hypertonus (UMN bladder). The bladder becomes distended and is difficult to express manually. Permanent damage to the detrusor muscle can occur if the condition is not treated properly.

38. What is the appropriate therapy after surgery for a disc herniation?

- In paralyzed patients, frequent bladder expression or closed urinary collection systems are used to keep the bladder decompressed and to minimize the development of cystitis.
- Physical therapy is used to prevent decubital ulcers and minimize muscle atrophy.
- Analgesics are indicated for the first several days after surgery.
- Steroid therapy is controversial and is likely to have minimal effect 24 hours after surgery.
- Complications of steroid use (primarily gastrointestinal complications) are common and may preclude the use of steroids for more than the initial perioperative period.

39. List other (nonsurgical) treatments for disc disease.

- Chemonucleolysis—percutaneous, fluoroscopically guided, intradiscal injection of collagenase
- Thermal ablation—fluoroscopically guided YAG laser
- Acupuncture—for mildly affected patients

CONTROVERSY**40. When are corticosteroids used for treatment of disc herniation?**

Most studies indicate corticosteroids are helpful in controlling spinal disease only if administered before spinal injury, which is difficult to do in a clinical situation. Most clinicians use steroid therapy in disc cases. Methylprednisolone sodium succinate (30 mg/kg) is administered intravenously and followed by a continuous infusion (5 mg/kg/hr for 24 hours). Others prefer to administer two subsequent doses of 15 mg/kg every 8 hours rather than an infusion. Steroid administration >24 hours after injury is unlikely to have therapeutic effect.

41. When is surgery indicated for treatment of disc herniation?

Many dogs respond, at least initially, to medical treatment. Surgery is likely to yield better results than medical treatment in patients with multiple episodes of ataxia and paresis, those with moderate or severe neurologic deficits, and those that have not responded or have worsened with medical therapy. Dogs with acute loss of deep pain sensation (>24 hours) are more likely to

improve after surgery than with medical therapy. Whenever surgery is considered, early surgical decompression is the key to success.

42. When is intervertebral disc fenestration indicated?

The procedure involves opening the annulus fibrosus and removing the nucleus pulposus to reduce the incidence of future disc rupture. To date, no studies have definitively shown that the incidence prospective of future herniation in chondro-dystrophic dogs is sufficiently high to warrant this as a primary surgical procedure. Many surgeons perform a disc fenestration procedure on the surrounding discs after primary decompressive surgery at the herniated site. Some surgeons complete the procedure in the cervical region (easy to perform), but do not fenestrate discs in the thoracolumbar region, where it is more difficult.

BIBLIOGRAPHY

1. Davis GJ, Brown DC: Prognostic indicators for time to ambulation after surgical decompression in nonambulatory dogs with acute thoracolumbar disk extrusion: 112 cases. *Vet Surg* 31:513-518, 2002.
2. Dhupa S, Glickman N: Reoperative neurosurgery in dogs with thoracolumbar disc disease. *Vet Surg* 28:421-428, 1999.
3. Jerram RM, Dewey CW: Acute thoracolumbar disk extrusion in dogs: Parts I, II. *Comp Contin Educ Pract Vet* 21:922-930, 1037-1046, 1999.
4. Rayward RM: Feline intervertebral disc disease: a review of the literature. *Vet Comp Orthop Traumatol* 15:137-144, 2002.
5. Schultz KS, Walker M, Moon M: Correlation of clinical, radiographic, and surgical localization of intervertebral disc extrusion in small-breed dogs: A prospective study of 50 cases. *Vet Surg* 27:105-111, 1998.
6. Somerville ME, Anderson SM: Accuracy of localization of cervical disk extrusion using survey radiography in dogs. *J Am Anim Hosp Assoc* 37:563-572, 2001.
7. Toombs JP, Waters DJ: Intervertebral disc disease. In Slatter D, editor: *Textbook of small animal surgery*, ed 3, Philadelphia, 2002, W.B. Saunders, pp 1193-1208.

90. DISCOSPONDYLITIS

James M. Fingerroth, D.V.M., Dip. A.C.V.S.

1. What is “discospondylitis”?

“Disco”—refers to the intervertebral disc. “Spondylo”—refers to the vertebral body. “Itis”—refers to inflammation. So disco (some prefer disko) spondylitis refers to an inflammatory process of the intervertebral disc and the adjacent vertebral bodies. Another term that has been used in the veterinary literature in an effort to demystify the disease is “intradiskal osteomyelitis,” but it has never come into widespread use. All documented cases involve an infectious etiology.

2. What are the signs of discospondylitis?

The disease can have many of the same manifestations as other skeletal infections. These include fever, pain, draining tracts, and decreased function of the affected portion of the skeleton. The unique feature of discospondylitis is the proximity of the infection/inflammation to the spinal cord and the spinal nerve roots. Consequently, signs referable to compression or inflammation of these structures may also form a part of the clinical syndrome. Most dogs with discospondylitis are presented because of malaise, spinal pain, and reluctance to move normally.

3. If the infection is in the disc and vertebral body, why do neural structures become involved?

These infections are equivalent to spinal abscesses and can expand outward. They also induce reaction in adjacent structures such as periosteum, so that these may hypertrophy and become more active. The consequences may be development of a mass effect dorsally and/or dorsolaterally, which would impinge on the dural tube containing the spinal cord and the emerging nerve roots as they exit the intervertebral foramina.

4. How does the infection occur?

Most cases are presumed to be the result of hematogenous seeding of microorganisms from a wound or infection site elsewhere in the body. In some cases there can be direct inoculation by external wounding, iatrogenic contamination (such as during the course of a spinal operation involving the intervertebral disc space), or migration of motile plant parts such as the infamous grass awns.

5. Is there any special reason that a blood-borne microorganism would localize in the vertebrae?

It is postulated that the vascular anatomy of the vertebral endplate (metaphyseal zone) predisposes it to hematogenous infection. Because the nucleus pulposus of the normal intervertebral disc is an essentially avascular structure, the blood vessels (capillaries) in the endplate zone of the vertebral body are forced to make hairpin turns as they enter into sinusoidal (nonvalved) veins without anastomosing among the loops. At these sites blood flow is more sluggish. Bacteria will tend to accumulate at these sites and colonize them. Infecting agents arrive from arterioles as opposed to retrograde flow from the venous system.

6. What types of infections have been reported?

Bacterial infections are the most common, and of these, the most prevalent have been *Staphylococcus* sp., *Streptococcus* sp., *E. coli*, and *Brucella canis*. Fungal disease is more common in immunocompromised animals, with the most often reported pathogens being *Aspergillus* and *Paecilomyces*. In enzootic areas, coccidiomycosis has been implicated as a cause of discospondylitis.

7. What is the source of these infections?

A common source is the urogenital tract, and dogs with suspected discospondylitis should have a urinalysis/urine culture performed. Nonneutered dogs, particularly male dogs, should be screened for brucellosis via card tests or titers, especially if they are sexually active or living in enzootic areas for *B. canis* infection. Migrating grass awns follow a common trajectory along the crura of the diaphragm, so they most often cause signs at L₂-L₃ and L₃-L₄.

8. Beside male dogs harboring testicular *Brucella*, are there any other predispositions?

Discospondylitis can be seen with any signalment, but there appears to be a greater prevalence in young (4 months to 4 years), medium-to-large (>25-30 kg) animals. Males are diagnosed with discospondylitis twice as often as females. Some infections are intrauterine, embolize the intercostal arteries, and result in a congenital kyphosis of the thoracic spine. This is most commonly seen in the Doberman breed and gives affected pups (usually evident around 3-4 months of age) the appearance of having a "buffalo hump." Discospondylitis is infrequently diagnosed in cats, but can occur.

9. What diagnostic tests should be performed?

The key diagnostic modality is imaging of the spine, usually via roentgenograms (survey x-rays). Computed tomography (CT) and magnetic resonance imaging (MRI) are also excellent spinal imaging technologies, but most cases of discospondylitis can be diagnosed without these

advanced, cross-sectional studies. As alluded to above, urine cultures and *Brucella* screening may also be useful. Radiographic lesions can be subtle or obscured by superimposition of other anatomic structures such as ribs. If in doubt, have the films reviewed by a board-certified radiologist, or go on to advanced imaging modalities such as CT or MRI.

10. What are the radiographic signs of discospondylitis?

The inflammatory process in the endplate zones of the vertebral bodies results in aggressive degradation and lysis of the endplate/intervertebral disc interface. This is appreciated as an irregular appearance of this area, as opposed to the usual smooth margins. With chronicity there may be associated sclerosis in this zone, and the disc space itself may look partially collapsed because of lysis of the disc. With more chronicity there is evidence of subperiosteal new bone along the ventral margins of the involved vertebrae. This spur formation is a fairly nonspecific response by the spine to any conditions that incite instability or inflammation, usually associated with instability in the ventral elements (intervertebral disc and adjacent vertebral bodies).

11. Are spondylosis and discospondylitis synonyms?

NO! Spondylosis (or spondylosis deformans) is a condition that probably develops because of chronic degenerative intervertebral disc disease (no inflammation or infection). It is most commonly seen in older animals and in most cases appears as an “incidental” radiographic finding. It can be distinguished from discospondylitis in that the endplates are smooth and non-ragged with spondylosis. However, it is possible to have both spondylosis and discospondylitis at the same level. This is most commonly seen in the lumbosacral area of middle-aged and older patients.

12. What is ankylosing spondylitis, spondylolisthesis, and spondylolysis?

Other than sharing the Greek root for vertebral body (*spondylo-*), these are all different diseases. Ankylosing spondylitis is a noninfectious, inflammatory, immune-mediated disease causing bridging spondylosis over several or many adjacent spinal segments (“bamboo spine”), with no evidence of underlying disc disease. It is poorly documented in dogs. Spondylolisthesis (shifting or slipping of adjacent vertebrae) and spondylolysis (separation of the articular facets, often resulting in spondylolisthesis) are also entities that have really not been documented in dogs, although some older literature uses these terms inappropriately in connection with cervical spinal (“wobbler’s”) disease in large-breed dogs. Vertebral osteomyelitis can occur without involvement of the disc space (direct infection from foreign bodies such as grass awns being the most common etiology), and vertebral physitis has been reported (radiographic widening, then collapse, of the growth plate without involvement of the epiphysis (vertebral endplate) or disc space).

13. For discospondylitis, are there any predilected sites?

Spinal infections can occur anywhere. The most commonly reported level is L7-S1, and this may be especially true in dogs with brucellosis. The reason for this is obscure, but may be related to vascular anatomy/proximity to the site of the origin in the urogenital tract, as well as the high level of motion at this spinal segment. Survey films are warranted of the cervical, thoracic, and lumbar spine. Lesions are most common in the lumbar spine, followed by the thoracic spine, and least commonly documented in the cervical spine. As alluded to above, pediatric Doberman pinschers may have a predilection for congenital thoracic spine infections, and dogs with grass awn migration may be most likely to be affected between L₂ and L₄.

14. Once the diagnosis of discospondylitis is established radiographically, how should it be treated?

Most cases will respond to medical management alone. The infections should be treated with appropriate antimicrobial drugs, and discomfort should be managed with analgesics, typically NSAIDs.

15. What antimicrobial drugs should be selected?

Ideally, all cases would be managed based on positive cultures and in vitro sensitivity testing. Having a positive urine bacterial culture or positive *Brucella* test would greatly assist in the decision making. However, many cases will lack these useful data. Therefore, the most common approach is to start the patient on an antibiotic known to have good activity against the "usual suspects." With *Staphylococcus* being the most often reported germ causing discospondylitis, many will initially treat with a first-generation cephalosporin. Geography may play a role here, too, since a differing prevalence of causative agents may be noted based on location. This may alter your first line of treatment.

16. How long is the treatment?

If there is an initial response, a 6-week course of antibiotics is recommended. Monitoring can be by radiography. Once the infection is resolved, the associated inflammatory response should subside as well, and the endplates should become smoother again. The spondyle (spur) formation, however, will probably not regress and may go on to complete bridging because of the instability left by the damage to the intervertebral disc. Some sclerosis of the endplates may also persist.

17. How are initial treatment failures handled?

If there is a failure to respond within 5-7 days of initiating treatment, or if signs recur during treatment, the antimicrobial regimen probably needs to be changed. This can be done empirically again, but it may also be worth harvesting specimens from the affected site(s) for specific determination of causative agent. This can be done percutaneously with adequate means of imaging guidance (fluoroscopy or CT), or via a surgical procedure. In the latter instance, consideration should be given to aggressive curettage/lavage so as to try and gain some therapeutic benefit from surgery, in addition to the diagnostic value.

CONTROVERSY**18. Should steroids be used in a dog with paresis or ataxia?**

The role of steroids for compressive myelopathies in general is controversial, and one has to be especially cautious in the face of infectious disease because of the potential immunosuppressive effects. Pain alone can cause signs of apparent immobility; initial treatment is with nonsteroidal antiinflammatory drugs. However, if there are clear signs of neurologic deficits, it would be appropriate to perform myelography or MRI to determine if the lesion is compressive or if there has been breaching of the dura and resultant meningitis or myelitis.

19. Is there ever a role for surgical treatment of discospondylitis?

If myelopathic (proprioceptive deficits, weakness) signs are severe, it may be necessary to operate to achieve decompression of the spinal cord, along with curettage/drainage of the epidural abscess. If there is gross instability of the affected segment it may be necessary to stabilize the vertebrae. Lumbosacral discospondylitis can erupt into the vertebral canal, destabilize the motion segment, and produce signs related to the cauda equina; this is the most common indication for surgical treatment of discospondylitis. Curettage of infected sites (with or without concurrent laminectomy) can be employed in those instances where a foreign body is suspected, there is poor response to medical therapy, or spinal instability is becoming a concern.

BIBLIOGRAPHY

1. Auger J, Dupuis J, Quesnel A, et al: Surgical treatment of lumbosacral instability caused by discospondylitis in four dogs. *Vet Surg* 29:70-80, 2000.
2. Crock HV, Goldwasser M: Anatomic studies of the circulation in the region of the vertebral end-plate in adult greyhound dogs. *Spine* 9:702, 1984.
3. Davis MJ, Dewey CW, Walker MA, et al: Contrast radiographic findings in canine bacterial discospondylitis: A multicenter, retrospective study of 27 cases. *J Am Anim Hosp Assoc* 36:81-85, 2000.

4. Fischer A, Mahaffey MB, Oliver JE: Fluoroscopically guided percutaneous disk aspiration in 10 dogs with diskospondylitis. *J Vet Intern Med* 11:284, 1997.
5. Kraft SL, Mussman JM, Smith T, et al: Magnetic resonance imaging of presumptive lumbosacral diskospondylitis in a dog. *Vet Radiol Ultrasound* 39:9-13, 1998.
6. Thomas WB: Diskospondylitis and other vertebral infections. *Vet Clin North Am Sm Anim Pract* 30:169-182, 2000.

91. CERVICAL VERTEBRAL INSTABILITY

Thomas R. Fry, D.V.M., M.S., Dip. A.C.V.S.

1. What is cervical vertebral instability (CVI)?

A condition of large-breed dogs in which abnormalities of the cervical vertebrae and discs lead to spinal cord or nerve root compression resulting from mass effect, instability, or both. Chronic and progressive compression leads to demyelination and malacia.

2. What are synonyms for CVI?

- Cervical malformation-malarticulation syndrome
- Cervical spondylopathy
- Cervical spondylolisthesis
- Cervical spondylomyelopathy
- Wobbler syndrome

3. What is the signalment?

Great Danes, Doberman pinschers, and Basset hounds are predisposed, but other large breeds are affected. Young Great Danes and Dobermans and middle-aged to older male Dobermans make up two distinct populations.

4. What is the pathogenesis of CVI?

1. Congenital osseous malformation:

Pedicles, arches, or facets become malformed. This syndrome occurs in young Great Danes and Doberman pinschers. Levels C3-7 are affected.

2. Cervical vertebral instability with chronic degenerative disc disease:

Chronic disc herniation leads to annular hypertrophy and static or dynamic spinal cord compression. This syndrome occurs in middle-aged male Dobermans. Levels C5-7 are predisposed.

3. Vertebral tipping:

Dorsal displacement of the cranial vertebral body into the spinal canal occurs, caused by or leading to disc degeneration. This type of abnormality is seen in middle-aged male Dobermans. C5-7 lesions are most common.

4. Ligamentum flavum disease or vertebral arch malformations:

Instability leads to hypertrophy of the ligamentum flavum. Also, with vertebral arch or facet malformations, static or dynamic dorsal compression of the spinal cord may occur. Young Great Danes at dorsal C4-7 are predisposed. Malformations may be due to heritable tendencies, nutritional imbalances, trauma, or osteochondroses.

5. Hourglass compression:

Ligamentum flavum, dorsal annulus, and facet hypertrophy lead to simultaneous ventral, lateral, and dorsal spinal cord compression. This form also occurs in young Great Danes at all levels of the cervical spine.

5. What are typical clinical signs of CVI?

- Signs of radiculopathy include neck pain, root signature, or both.
- Signs of myelopathy include ataxia, rear limb weakness followed by forelimb weakness, and ambulatory tetraparesis progressing to nonambulatory tetraparesis. Dogs (as should the veterinarian) avoid dorsiflexion if a dynamic lesion is present.

6. How is CVI diagnosed?

- Survey radiographs do not allow for accurate diagnosis.
- Because of the potential dynamic nature of lesions, myelography is critical. Standard (lateral, ventrodorsal, oblique) and stress (linear traction, ventroflexed, and dorsiflexed) myelographic views are indicated.
- CT and CT myelography may be used but are not critical for diagnosis and surgical decision making.

7. What is the differential diagnosis for CVI?

Young dogs: atlantoaxial subluxation, arachnoid cyst, synovial cyst, syringohydromyelia, neoplasia, inflammatory spinal cord diseases, discospondylitis, and trauma.

Old dogs: disc herniations, degenerative myelopathy, neoplasia, trauma, and fibrocartilaginous emboli.

8. When should surgical intervention be recommended?

A static (3-4 weeks) or worsening neurologic status is an indication. Lack of response to medical management is common, so it is critical for the veterinarian to examine patients serially during conservative therapy.

9. Discuss surgical treatments for CVI.

Decompression includes dorsal laminectomy and ventral slot. Both approaches allow for spinal cord decompression, but they do not address dynamic lesions completely. Ventral slot may be combined with stabilization procedures indicated for dynamic compressive lesions. Ventral slot is used for single-level or two-level chronic disc herniation. It is ineffective for treatment of a dorsal component. Ventral slot may provide less than ideal decompression because of limited spinal canal access. Dorsal laminectomy may be used to treat all types of wobblers except chronic intervertebral disc herniation and vertebral tipping because there is a primary dorsal compressive component to the disease. Some surgeons treat greater than two-level herniations with dorsal laminectomy.

Stabilization procedures include use of cortical bone grafting of interspaces combined with polyvinylidene spinal plating, ventral Harrington rods, pins and methylmethacrylate, bone screw and washer, and an interbody polymethylmethacrylate plug. In these procedures, the spine is placed under traction to reduce compression from a dynamic lesion, and implants are used to stabilize the spine until osseous fusion occurs. With these techniques, most of the decompression is afforded indirectly via distraction of structures that are causing dynamic compression, versus the more direct decompression afforded by the slot of laminectomy procedures.

10. What factors affect the prognosis?

1. Number of spinal levels involved: Lesions involving more than two levels dramatically lower the prognosis.
2. Anatomic abnormality: Congenital osseous malformations do not have a favorable prognosis compared with chronic discs.
3. Static versus dynamic lesions: Static lesions may have a more favorable prognosis than dynamic lesions.
4. Presenting neurologic status: Pain alone or mild long tract signs carry a much more favorable prognosis than nonambulatory tetraparesis.

5. Timing of surgical intervention is critical: Success is more likely if surgery is performed before chronic changes (demyelination) have occurred.

11. What is the prognosis for CVI in general?

Animals that are moderately to severely tetraparetic, particularly with multiple spinal levels of involvement, have a guarded-to-poor prognosis. Dogs that are presented with single-level involvement in which surgical intervention is elected early have a good-to-excellent prognosis. Success rates approaching 80% are possible with early surgical intervention.

12. What postoperative care is necessary?

- Appropriate postoperative analgesic therapy is essential.
- Discontinue steroids and provide excellent nursing care to nonambulatory patients.
- Frequent turning, padding to avoid decubital ulcers, bathing, and prevention of urinary tract infection are critical.
- Pick appropriate surfaces for walking (rubber mats, carpet, lawn) and encourage daily exercise.
- Provide hydrotherapy and physical therapy (passive flexion and extension exercises) as necessary.
- Neck braces are required after Harrington rods and polyvinylidene plate surgeries for 6 weeks postoperatively.
- Vigorous activity should be avoided for 8 weeks postoperatively.
- Support via construction of carts is possible in some cases.

13. List the complications of surgery for wobblers's syndrome.

Intraoperative

- Hemorrhage
- Nerve trauma
- Hypotension
- Cardiac dysrhythmia or arrest

Immediate postoperative

- Graft or implant failures
- Worsening neurologic signs

Long-term

- Further instability (domino effect)
- Urinary tract infection
- Pressure sores

14. How common are subsequent neurologic lesions after surgery?

Approximately 25% of dogs that undergo fusion develop disc herniations adjacent to the fused segment within 5 years of surgery.

BIBLIOGRAPHY

1. Dixon BC, Tomlinson JL: A modified distraction-stabilization technique using an interbody polymethylmethacrylate plug in dogs with CVI. *J Am Vet Med Assoc* 208:61-68, 1996.
2. McKee WM, Butterworth SJ: Management of cervical spondylopathy-associated disc protrusions using metal washers in 78 dogs. *J Small Anim Pract* 40:465-472, 1999.
3. McKee WM, Sharp NJH: Cervical spondylopathy. In Slatter D, editor: *Textbook of small animal surgery*, ed 3, Philadelphia, 2002, W.B. Saunders, pp 1180-1193.
4. Seim HB: Wobbler syndrome. In Fossum TW, editor: *Small animal surgery*, ed 2, St Louis, 2002, Mosby, pp 1237-1250.

5. Walker TL: Use of Harrington rods in caudal cervical spondylomyelopathy. In Bojrab MJ, editor: *Current techniques in small animal surgery*, ed 4, Philadelphia, 1998, Lea & Febiger, pp 830-832.
6. Wheeler SJ, Sharp NJH: *Small animal spinal disorders diagnosis and surgery*, London, 1994, Mosby-Wolfe, pp 135-155.

92. VERTEBRAL FRACTURES AND LUXATIONS

Otto I. Lanz, D.V.M., Dip. A.C.V.S.

1. What are the initial evaluations of a dog or cat with suspected vertebral column fracture?

1. Life-threatening injuries should be dealt with accordingly.
2. The next priority is immobilization of the spine to prevent further displacement of an unstable spinal fracture-luxation. The animal should be placed onto a flat board and taped in lateral recumbency.
3. A neurologic examination should be performed to localize and determine the severity of the lesion. Palpation of the spine and assessment of spinal cord reflexes, pain perception, and cranial nerves should be performed.

2. What medications should be administered if a spinal injury is suspected?

Once the neurologic assessment has been made, opioids can be administered as an analgesic. Methylprednisolone sodium succinate or prednisolone sodium succinate is the treatment of choice. The protocol is 30 mg/kg IV bolus, followed by a 15 mg/kg bolus 2 hours later. Additional 15 mg/kg IV bolus doses are continued every 6 hours for 24 hours. Starting treatment >8 hours after spinal trauma is detrimental by causing inhibition of neuronal sprouting and neuronal glucose uptake. Cimetidine and misoprostol have been used for treatment of gastric ulceration if steroids are administered. Fluid therapy should be used to maintain blood pressure in patients with spinal cord trauma.

3. What diagnostic tests should be performed?

- Radiographs
Lateral and horizontal beam (ventrodorsal projection) radiographs of the suspected fracture
Thoracic radiographs to rule out pulmonary contusions, diaphragmatic hernia, and pneumothorax.
- A complete blood count
- Serum chemistry analysis
- Urinalysis

4. Discuss the three-compartment theory.

The canine vertebrae are divided into three regions defined by anatomic structures:

1. The dorsal compartment contains the articular facets, laminae, pedicles, spinous processes, and supporting ligamentous structures (A).
2. The middle compartment contains the dorsal longitudinal ligament, the dorsal annulus, and the dorsal vertebral body (B).
3. The ventral compartment contains the remainder of the vertebral body, the lateral and ventral aspects of the annulus, nucleus pulposus, and the ventral longitudinal ligament (C).



Figure 92-1 Cranioventral chip fracture of L₂ and subluxation.

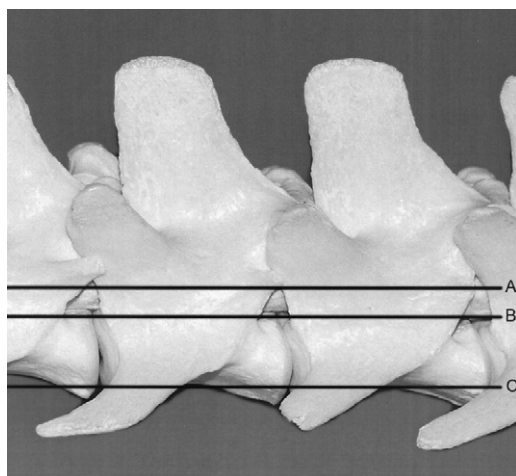


Figure 92-2 Lateral view of vertebrae.

Radiographs are assessed to evaluate which of the three compartments are damaged. When two or three compartments are fractured or displaced, the fracture is considered unstable. If only one compartment is involved, the fracture is considered stable. (See Figures 92-2 and 92-3.)

5. When is myelography performed for spinal fractures?

- Myelography is usually not performed if the spinal fracture can be treated conservatively or if there is a substantially displaced fracture-luxation that obviously requires surgical stabilization.
- Myelography should be performed in animals with marked neurologic deficits and normal or equivocally abnormal radiographs. In these cases, myelography can identify persistent spinal cord compression resulting from an extruded disc, which may need surgical decompression.
- Myelography can also detect occult spinal lesions (20% of animals with spinal trauma) and spinal cord transection in animals with no deep pain.

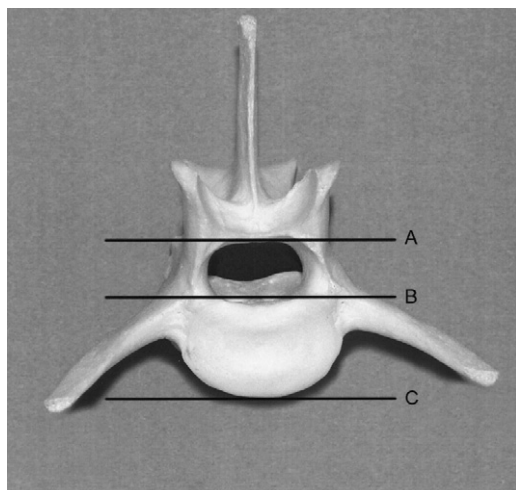


Figure 92-3 Cross-sectional view of vertebrae.

6. What are the advantages of performing preoperative CT and MRI scans on animals with spinal fractures?

CT

- Visualizes osseous abnormalities, such as vertebral fractures
- Accurately identifies fracture stability by determining which compartments are involved
- Helps surgeon plan surgery and determine which means of fixation will be used through three-dimensional reconstruction of the vertebral fracture

MRI

- Offers superior soft tissue definition, which is helpful when evaluating the spinal cord.

7. Where do most spinal fracture-luxations occur?

In the junction of a mobile and immovable (static/kinetic) vertebral segment. In dogs and cats, these areas include:

- Lumbosacral junction
- Thoracolumbar junction
- Cervicothoracic junction
- Atlantoaxial junction
- Atlantooccipital junction

8. What are the primary forces responsible for causing vertebral fracture-luxations?

The forces responsible are bending (extension, flexion), torsion (rotation), and compression (axial loading). Flexion injuries of the spine are the most common type of injury and usually cause the most severe neurologic dysfunction.

9. List the elements of nonsurgical management.

- Strict cage rest for 4-6 weeks
- Back braces or body casts
- Cessation of steroids, use of analgesics
- Serial neurologic examinations (deterioration warrants reevaluation, with or without surgery or euthanasia)

10. List the indications for surgical intervention of spinal fracture-luxations.

- Substantial neurologic deficits
- Evidence of spinal cord compression based on radiographs, myelogram, or CT scans
- Stable fracture that is responding poorly to conservative therapy
- Deteriorating neurologic status after conservative management
- Vertebral instability (two or three affected compartments) demonstrable on radiographs or CT scans

11. What factors must be considered when selecting a surgical technique for stabilization of vertebral fracture-luxations?

- Location of the lesion
- Presence of a compressive lesion within the canal
- Size of the animal
- Equipment available
- Experience of the surgeon

12. List surgical techniques for stabilization of vertebral fractures-luxations.

- Pins and polymethylmethacrylate
- Vertebral body plating
- Spinous processes plating
- Pins and wires
- External fixators

13. What are the advantages of using pins and polymethylmethacrylate?

- Relative ease of application
- Versatility for most regions of the spine
- Affords good stabilization
- Is stronger than dorsal fixation
- No special instrumentation needed
- Relatively inexpensive materials

14. What is the optimal number and configuration of pins when using pins and polymethylmethacrylate?

An eight-pin configuration with the pins angled away from the fracture site. The pins in the cranial two vertebral bodies are directed in a caudoventral direction, and the pins in the caudal two vertebral bodies are directed in a cranioventral direction. Pins are placed on both sides of the vertebral body.

15. What pin configuration is necessary if only four pins are used?

If a four-pin configuration is used, the pins should be angled toward the fracture site. The pins in the cranial vertebral body are angled caudoventrally and the pins in the caudal vertebral body are angled cranioventrally.

16. List the advantages and disadvantages of spinous process plating.***Advantages***

- Inherent stability provided by the articular facets; supraspinous and interspinous ligaments preserved.
- Can be combined with other techniques (vertebral body plating or pins and methylmethacrylate).

Disadvantages

- Plate slippage and fracturing of the spinous processes in the postoperative period.
- Spinous processes must be large and the bone compact to support the plate.

- A minimum of two spinous processes on each side of the fracture-luxation must be engaged with the plate and the plate placed close to the base of the spinous process.

17. How many cortices should be engaged when using a vertebral body plate for stabilization of spinal fracture-luxations?

At least four cortices engaged cranial and caudal to the fracture-luxation. Stabilization of two adjacent vertebral bodies is recommended; however, if a midbody vertebral fracture is encountered, three vertebral bodies should be spanned with the vertebral body plate.

18. Describe the anatomic landmarks for placing pins or screws in a vertebral body.

- When placing screws or pins from a dorsolateral approach to the thoracic spine, the tubercle of the ribs and the base of the accessory processes are used as landmarks.
- In the lumbar vertebrae, the accessory processes and transverse processes are used as landmarks. Pins and screws placed in the thoracic vertebrae or lumbar vertebrae should be directed at a 45° angle relative to the spinous processes.
- When ventral stabilization of the cervical spine is performed, screws or pins are directed in a dorsolateral direction at a 30°-35° angle from the ventral midline of the vertebral body.

19. What kind of joint is the atlantoaxial joint?

A diarthrodial joint that lacks the support of an intervertebral disc. This joint depends entirely on the fibrous joint capsule and surrounding ligaments for stability.

20. What causes atlantoaxial instability?

A congenital or developmental problem resulting in instability of the atlantoaxial joint. Instability may result from fracture, absence, hypoplasia, or malformation of the odontoid process, resulting in a nonfunctional attachment of the ligamentous structures supporting the atlas and axis. Rupture or laxity of the alar, apical, transverse, or dorsal atlantoaxial ligaments may also result in laxity between the atlas and axis.

21. What is the usual signalment and history of an animal presented for atlantoaxial instability?

Atlantoaxial instability occurs primarily in toy-breed dogs <1 year of age. Dogs that are presented with clinical signs of atlantoaxial instability at an older age have instability since birth, but recent trauma causes a significant amount of instability leading to spinal cord compression.

The history of an animal with atlantoaxial instability is one of progressive tetraparesis, incoordination, and neck pain. Acute presentation usually occurs after minor trauma.

22. List problems with dorsal fixation of atlantoaxial luxations using a loop of orthopedic wire, nonabsorbable suture material, or autogenous graft (nuchal ligament).

- Failure of the suture or bone during initial fixation
- Tearing of the suture or wire through the dorsal arch of C1 or spinous process of C2
- Continued micromotion of C1-2 leading to fatigue and failure of the suture or orthopedic wire
- Spinal cord trauma as the fixation material is passed underneath the dorsal arch of C1
- Cannot relieve ventral spinal cord compression caused by an abnormally shaped odontoid process

23. List the advantages of ventral stabilization techniques for the surgical repair of atlantoaxial luxations.

- Accurate anatomic reduction of C1-2 for adequate decompression of the spinal cord.
- Pins placed in the most solid portion of C1-2.
- C1-2 can be arthrodesed through a ventral approach.
- Odontoidectomy can be performed through a ventral approach, if necessary.

24. What is the most common complication after ventral cross-pinning for stabilization of atlantoaxial luxations?

Early pin migration in the postoperative period. Placing polymethylmethacrylate bone cement on the exposed surfaces of the pins can prevent pin migration.

25. Describe the proper pin placement for ventral cross-pinning of C1-2.

Two pins should be started close to the midline on the caudoventral surface of C2. Each pin should be directed medially toward the alar notch on the cranial edge of C1 with the point of the pin directed ventrally. Pins placed in this manner minimize the chances of penetrating and damaging the spinal cord.

26. Discuss special postoperative care for animals recovering from surgical stabilization of spinal fracture.

Caring for recumbent animals, especially large-breed dogs, can be challenging. Long-haired dogs should have the perineal area clipped to prevent urine scalding and fecal contamination. Animals should be encouraged to lie in a sternal position; if they are in lateral recumbency, they should be turned every 4 hours. Incontinent animals require frequent attention to prevent pressure sores and decubital ulcer formation. Water beds can also be used to decrease the chances of decubital ulcer formation. Urinary incontinence (urine retention) is ideally managed by manual expression of the bladder every 8 hours. If the animal cannot be expressed manually, an indwelling urinary catheter is sterilely inserted and connected to a close collection system. Animals should be constantly monitored for early signs of urinary tract infections. Walking slings and supports should be used with caution in the early postoperative period, especially in large-breed dogs in which repair techniques may be challenged by the forces associated with vertebral loading. Swimming and hydrotherapy are ideal for encouragement of motor function and hygiene. Passive physiotherapy should be instituted three times daily, taking each joint through a complete range of motion.

CONTROVERSY

27. Should a neck brace be used in the postoperative management of surgically stabilized atlantoaxial luxations?

Some surgeons believe neck braces inadequately stabilize C1-2 and are impractical for use in veterinary medicine. Others report that regardless of whether a ventral or dorsal technique is used for the stabilization of C1-2, a neck brace should be placed on the animal. Because the goal is either obtaining a fibrous union of C1-2 (dorsal approach) or arthrodesis of C1-2 (ventral approach), rigid immobilization is important. Neck braces should be placed on the animal for a period of 4-6 weeks or until radiographic evidence of union has occurred. The neck brace should be checked weekly. Strict cage confinement should be part of the postoperative therapy.

BIBLIOGRAPHY

1. Carberry CA, Flanders JA: Nonsurgical management of thoracic and lumbar fractures/luxations in the dog and cat. *J Am Anim Hosp Assoc* 25:43-53, 1989.
2. Hawthorne J, Blevins WE: Cervical vertebral fractures in 56 dogs. *J Am Anim Hosp Assoc* 35:135-146, 1999.
3. McCarthy RJ, Lewis DD, Hosgood G: Atlantoaxial subluxation in dogs. *Comp Contin Educ Pract Vet* 17:215-220, 1995.
4. Schulz KS, Waldron DR: Application of ventral pins and PMMA for treatment of atlantoaxial instability in 9 dogs. *Vet Surg* 26:317-325, 1997.
5. Selcer RR, Budd WJ, Walker TL: Management of vertebral column fractures in dogs and cats: 211 cases (1977-1985). *J Am Vet Med Assoc* 198:1965-1968, 1991.
6. Walker TM, Pierce WA: External fixation of the canine lumbar spine. *Vet Surg* 31:181-188, 2002.

93. NEOPLASMS OF THE SPINE

Otto I. Lanz, D.V.M., Dip. A.C.V.S.

1. What are the three basic tumor types that affect the spine?

PRIMARY NEURAL TUMORS	SECONDARY TUMORS	METASTATIC TUMORS
Spinal cord	Bone	Mammary adenocarcinoma
Astrocytomas	Osteosarcoma	Lymphosarcoma
Ependymomas	Fibrosarcoma	Hemangiosarcoma
Medulloepithelioma	Chondrosarcoma	Prostatic adenocarcinoma
Sarcoma	Meningioma tissue	
Spinal nerves	Meningioma	
Neurofibroma	Fibrosarcoma	
Neurofibrosarcoma		

2. What are the clinical signs in patients presented with spinal tumors?

LOCATION OF LESION	FORELIMBS	HINDLIMBS	OTHER
Cervical (C1-5)	UMN	UMN	Ataxia in all four limbs
Cervicothoracic (C6--T2)	LMN	UMN	Ataxia in all four limbs
Thoracolumbar (T3-L3)	Normal	UMN	Hind limb ataxia ± forelimb extensor rigidity
Lumbosacral (L4-S3)	Normal	LMN	LMN signs in perineal structures or tail

UMN = upper motor neuron, LMN = lower motor neuron.

3. Do tumors symmetrically involve the spinal cord and nerves?

No. Animals may present with asymmetric signs of spinal-cord or nerve-root involvement. Hemiparesis or hemiplegia may be seen with asymmetric cervical and cervicothoracic lesions. Monoparesis or monoplegia may be seen with tumors affecting only the brachial plexus on one side and in the hindlimb with an asymmetric lumbosacral involvement. Neurofibromas of the nerve roots cause asymmetric signs early in the course of the disease. These animals may be exhibiting much discomfort (radicular pain) in only one limb. Animals with extradural or intradural extramedullary lesions are usually painful, whereas animals with intramedullary masses may not be presented with spinal hyperesthesia.

4. List the anatomic locations of spinal tumors.

- Intramedullary
- Intradural (extramedullary)
- Extradural

5. Describe the myelographic appearances of spinal cord tumors.

- Extradural tumors compress the spinal cord, causing the contrast column to deviate away from the mass, resulting in a widening of the epidural space.
- Intradural, extramedullary tumors act as a wedge displacing the dura mater abaxially and the spinal cord axially. As the contrast material surrounds the tumor, a golf tee configuration is formed.
- Intramedullary tumors cause compression of the spinal cord from within, resulting in a circumferential enlargement of the spinal cord. The swelling of the spinal cord results in diverging attenuation of the contrast material in all views.
- Multiple radiographic views (ventrodorsal, lateral, and oblique) are necessary to show the exact location of the mass. Further imaging modalities, such as CT or MRI scans, are helpful in localizing the tumor.

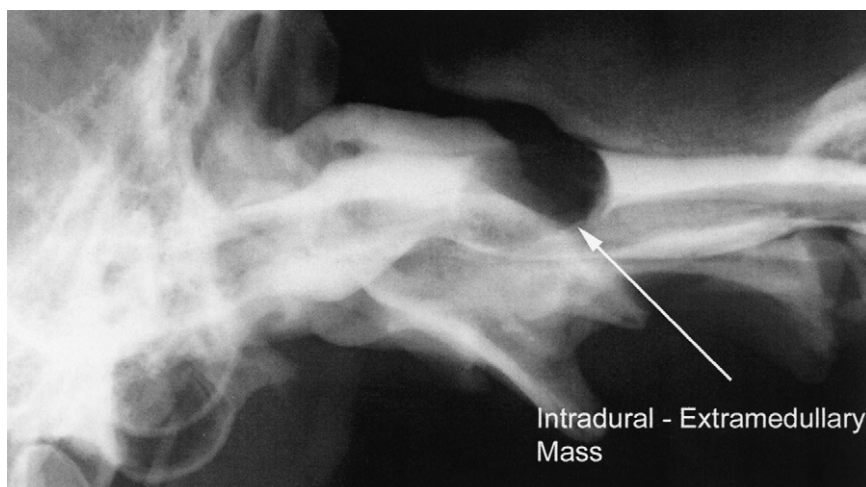


Figure 93-1 Myelography of a C1-2 tumor.

6. What are the most common intradural extramedullary tumors found in the dog?
Meningiomas and nerve sheath tumors.

7. What is the most common spinal tumor diagnosed in cats?
Lymphosarcoma.

8. What tumors have been shown to have a propensity for CNS metastasis?

- Mammary adenocarcinoma
- Melanoma
- Hemangiosarcoma
- Lymphosarcoma
- Prostatic adenocarcinoma

9. Discuss abnormalities that are seen in CSF analyzed from animals with spinal tumors.

Sometimes, none. Albuminocytologic dissociation (increased protein in the absence of increased cells) has been described. Neoplastic cells are rarely seen. Tumor cells are seen when the tumor has invaded the subarachnoid space; an inflammatory response is more commonly observed in CSF from animals with spinal tumors. Elevated CSF pressures have also been

reported in animals with spinal tumors. Meningiomas have been associated with a neutrophilic pleocytosis.

10. Where is the best location, relative to the spinal mass, for a diagnostic spinal tap?

Caudal to the suspected tumor.

11. When is myelography contraindicated?

When CSF analysis indicates inflammation or infection. Myelography may potentiate clinical signs or spread of the infection within the CNS.

12. List characteristics of contrast agents to perform myelography.

Characteristics of an ideal myelographic contrast agent are:

- Nontoxic
- Miscible with CSF
- Water-soluble
- Radiopaque
- Absorbable
- Inexpensive

13. What myelographic contrast agents are specifically recommended?

- Iopamidol (Isovue)
- Iohexol (Omnipaque)

14. What are the radiographic findings of vertebral multiple myeloma?

Osteolysis in the spinous processes and pelvis.

15. Where does spinal cord compression secondary to spinal tumors occur, compared with disc-associated compression, when viewed on a myelogram?

Within the body of the vertebrae, whereas cord compression caused by intervertebral disc disease is dorsal to the intervertebral disc space.

16. Discuss the surgical approach recommended for the removal of spinal tumors.

The surgical approach is based on the location of the tumor and can be aided with enhanced diagnostic imaging (CT or MRI). Tumors with a ventral location in the thoracic or lumbar spine may be approached through a hemilaminectomy. Hemilaminectomies of the cervical spine have been reported in the veterinary literature; however, dorsal laminectomies are most often performed for tumors located in the cervical spine. Dorsal laminectomies may be used for tumors with a lateral location in the thoracic or lumbar spine. If exploration does not reveal evidence of a spinal tumor, a biopsy specimen of epidural fat should be obtained to rule out lymphosarcoma or myxosarcoma. A durotomy should also be performed to rule out an intradural extramedullary or intradural tumor. In this case, the dura should also be submitted for histopathology.

17. What adjunctive therapy can be combined with surgery for animals with spinal tumors?

- Chemotherapy (steroids) has been used for animals with spinal lymphosarcoma.
- Radiation therapy after surgical decompression and tumor removal increases surgical time in dogs with spinal tumors. Response to radiation therapy depends on tumor type, histologic grade, tumor extent, anatomic location, and metastasis.

BIBLIOGRAPHY

1. Levy MS, Kapatkin AS, Patnaik AK: Spinal tumors in 37 dogs: Clinical outcome and long-term surgical results (1987-1994). *J Am Anim Hosp Assoc* 33:307-312, 1997.

2. Dernell WS, Van Kechten BJ: Outcome following treatment of vertebrae tumors in 20 dogs. *J Am Anim Hosp Assoc* 36:245-251, 2000.
3. Morrison WB: Cancer affecting the nervous system. In Morrison WB, editor: *Cancer in dogs and cats*. Philadelphia, 1999, Lippincott, pp 655-667.
4. Prata RG: Diagnosis of spinal cord tumors in the dog. *Vet Clin North Am Sm Anim Pract* 7:165-185, 1997.
5. Siegel S, Kornegay J, Thrall DE: Postoperative irradiation of spinal cord tumors in 9 dogs. *Vet Radiol Ultrasound* 37:150-153, 1996.

94. LUMBOSACRAL DISEASE

Lisa Klopp, D.V.M., M.S., Dip. A.C.V.I.M. (Neurology)

1. Outline the functional neuroanatomy of the lumbosacral spinal cord and nerve roots.

SPINAL CORD SEGMENTS AND NERVE ROOTS		MOTOR INNERVATION
L4-6	Femoral nerve	Quadriceps femoris m. Sartorius m. Iliopsoas m. Pectineus m. Adductor m. Gracilis m. External obturator m.
	Obturator nerve	Middle and deep gluteal mm. Tensor fascia lata m. Biceps femoris m.
L6-S2	Cranial gluteal nerve (L6, L7, S1)	
	Sciatic nerve (L6, L7, S1, $\pm$ -S2)	
	Branches of the sciatic nerve	
	Common peroneal n.	Cranial tibial m. Lateral digital extensor m. Long digital extensor m. Peroneus longus m. Deep and superficial digital flexor mm. Popliteus m. Gastrocnemius m. Semimembranosus m. Semitendinosus m.
	Tibial nerve	Middle and superficial gluteal mm.
	Caudal gluteal nerve (L7, S1, S2)	External anal sphincter
S1-3	Pudendal nerve	Urethralis m. (external urinary sphincter)
	Pelvic nerve (parasympathetic)	Detrusor m. (bladder muscle)

2. What is unique about the anatomy of the lumbosacral region?

A differential growth rate of the spinal cord and vertebral column results in termination of the spinal cord at the L6 vertebra in the dog and L7 in the cat. For this reason, lesions affecting the lumbosacral joint generally affect the cauda equina (CE) and not the spinal cord.

3. What is the difference between lumbosacral and CE syndromes?

- Lumbosacral syndrome encompasses spinal cord segments L4-S3.
- CE syndrome reflects the peripheral nerve roots in the caudal lumbar and sacral spinal canal. In essence, CE syndrome is a neuropathic disease rather than a spinal cord disease.

4. What does the term lower motor neuron (LMN) mean?

LMNs that supply muscles of the pelvic limbs arise from L4-S2 spinal cord segments. Injury to this area of the spinal cord, peripheral nerves, or nerve roots may result in LMN signs in the pelvic limbs:

- Flaccid paresis or plegia
- Hyporeflexia to areflexia
- Neurogenic atrophy

5. What does the term upper motor neuron (UMN) mean?

UMNs arise from motor centers in the cerebrum (corticospinal tracts) and brain stem (rubrospinal, medullary and pontine reticulospinal, vestibulospinal tracts). These neurons influence and modify LMNs. UMN signs involve:

- Normal tonic to spastic paresis or plegia
- Normoreflexia to hyperreflexia
- Disuse atrophy if dysfunction is severe and prolonged

6. What is lumbosacral stenosis?

Narrowing of the L7 and sacral spinal canal secondary to congenital malformation or acquired degenerative changes.

7. What does the term lumbosacral disease encompass?

- Degenerative disc disease, type I or II
- Congenital stenosis, malformation, or malarticulation
- Degenerative changes and hypertrophy of:
 - Ligamentum flavum
 - Dorsal longitudinal ligament
 - Articular facet joint capsule

8. What is spondylosis?

A common radiographic finding in asymptomatic middle-age to older dogs characterized by ventral bone bridging between vertebrae. It rarely interferes with neural structures, unless severe lateral spondylosis causes nerve-root impingement near the intervertebral foramen.

9. What is the signalment of dogs most commonly affected by lumbosacral disease?

Young to middle-age, large-breed and working male dogs.

10. List the common signs of lumbosacral disease.

- Lumbosacral pain
- Intermittent or persistent hindlimb lameness
- Mild paraparesis
- Proprioceptive deficits
- Tail paresis
- Incontinence

11. Why is it important to assess hock flexion specifically when performing the withdrawal reflex?

The tarsus can passively flex with flexion of the stifle and hip. Lumbosacral disease often affects the nerve roots that supply sciatic innervation to the distal musculature of the limb. Manual pressure in front of the stifle keeps it from flexing and allows evaluation of hock flexion specifically, which may be found to be depressed or absent with sciatic nerve dysfunction.

12. Why is the patellar reflex spared?

The sensory and motor components of the patellar reflex are supplied by the femoral nerve that arises from spinal cord and nerve roots L4-6. The last nerve root contributing to this reflex exits in the L6-7 intervertebral foramen.

13. List some methods to evaluate dogs for lumbosacral pain.

- Deep lumbosacral palpation
- Dorsal elevation of the tail base
- Pelvic limb wheelbarrow reaction

14. What condition is critical to rule out for dogs with lumbosacral disease?

Osteoarthritis of the hip joints.

15. What is pseudohyperreflexia?

A term used for an exaggerated patellar reflex secondary to loss of antagonistic muscles supplied by the sciatic nerve.

16. What is intermittent claudication?

From the Latin *claudicato*—limping. A complex of symptoms characterized by absence of pain or discomfort in a limb at rest and the commencement of pain, tension, and weakness during exercise. Exercise increases metabolic demands for oxygen and nutrients by the spinal cord and cauda equina. The radicular arteries passing through the stenotic intervertebral foramen become compressed and cannot meet the metabolic demands of the nervous system. Nerve root ischemia results in radicular pain, which is referred to the back, perineum, and extremities.

17. What is paresthesia?

Abnormal sensation resulting from nerve root injury or compression. Signs of licking, chewing, and self-mutilation represent behavioral manifestations of paresthesia in animals.

18. What is dysesthesia?

An unpleasant, abnormal sensation with normal stimuli, such as touch or mild manipulation.

19. What is the source of pain in animals with lumbosacral disease?

Compressive ischemia to a peripheral nerve produces dysfunction in large-caliber (heavily myelinated) nerve fibers first. Compression of sensory roots results in mechanical depolarization perceived by the central nervous system as radiating pain. Discogenic pain also plays a role.

20. List common traumatic lesions of the lumbosacral area in dogs and cats.

- Lumbosacral fracture and luxations
- Pelvic fractures
- Sacroiliac luxation
- Sacrocaudal fracture and avulsion

21. List other diseases that affect the lumbosacral spine and spinal cord, peripheral nerves, and CE in dogs.

- Discospondylitis
- Fibrocartilaginous emboli
- Spina bifida
- Neoplasia
- Neuropathies

22. List other diseases that affect the lumbosacral spine and spinal cord, peripheral nerves, and CE in cats.

- Aortic thromboembolism
- Diabetic neuropathy
- Metastatic neoplasia
- Sacrocaudal dysgenesis
- Traumatic ischemic myelopathy

23. What imaging procedures are used for lumbosacral disease?

- Survey radiography
- Myelography
- Epidurography
- Discography
- CT
- MRI

24. Which imaging procedures are best?

CT provides the best bone detail, whereas MRI is most accurate for soft tissue lesions.

25. What electrodiagnostic studies are helpful in the diagnosis of lumbosacral disease?

Needle electromyography is used to determine if there is normal muscle physiology and integrity of muscle membrane and physiology.

26. How is lumbosacral syndrome treated medically?

Most dogs with pain alone respond to antiinflammatory medications and short-term (4-6 weeks) exercise restriction. Slow return to more normal activity over a few months is recommended. Permanent lifestyle changes, including no jumping, climbing stairs, or excessive physical activity, are also helpful.

27. Discuss surgical options for lumbosacral disease.

Dorsal laminectomy or hemilaminectomy at L7-S1. Unilateral and bilateral facetectomy or foraminotomy may be used when pathology involves the lateral recesses or intervertebral foramen. Laminectomy allows access to the spinal canal for débridement of ruptured disc material, hypertrophied ligaments, and fibrous scar tissue. Discectomy can be performed via this approach.

28. When is decompressive surgery indicated?

When animals are not responsive to medical (conservative) therapy or have multiple recurrences of clinical signs despite lifestyle changes. Animals with severe marked progressive neurologic dysfunction are surgical candidates. Adequate postoperative rest and convalescence is imperative for a positive outcome.

29. What are the complications of surgical treatment of lumbosacral disease?

- Injury to nerve roots and excessive hemorrhage.
- Dogs are often in pain and clinically worse for a few days (application of epidural

anesthesia, e.g., morphine or morphine and medetomidine, before surgical closure is beneficial in short-term postoperative pain control).

30. What is the recommended aftercare for surgical treatment of lumbosacral disease?

Strict rest with leash walks only for 6-8 weeks. Minimal controlled activity is warranted to provide physical therapy. Passive and active pelvic limb physical therapy is recommended for animals with neurologic dysfunction. After the initial 6-8 weeks of limited activity, it is best to retrain slowly and increase activity over 3-4 months. If it is not necessary for animals to work (jump, climb, hunt), permanent lifestyle restrictions are encouraged.

31. What determines the prognosis of animals with lumbosacral disease?

Nerve roots, which are ensheathed by meninges near the spinal cord and epineurium distally, are more resistant to injury than the spinal cord. Dogs with signs of back pain, mild neurologic dysfunction, or claudication have a good-to-fair prognosis. Animals with severe neurologic dysfunction or autonomic dysfunction warrant a guarded-to-poor prognosis.

CONTROVERSY

32. Discuss controversial issues regarding surgical treatment of lumbosacral disease.

Dorsal fusion and fixation entails distraction of the dorsal aspect of the lumbosacral laminae, pin placement through the articular facets of L7 and S1, and bone graft over the dorsal laminae. Laminectomy is not performed. The aims are to enlarge the intervertebral foramen, relieve the compressive radiculopathy, and stabilize the lumbosacral articulations. This procedure has merit in congenital instability before secondary acquired stenosis. It does not address acquired stenosis secondary to disc extrusion and fibrous proliferation of soft tissues in the lumbosacral joint. Middle-age to older animals that undergo surgery for acquired stenosis rarely have obvious gross instability evaluated intraoperatively. Performing dorsal fusion and fixation without entering the canal may not truly address the primary pathology. Complications with this procedure include fracture of articular facets, pin migration, and improper pin placement.

33. Do CT and MRI findings correlate well with clinical signs and postoperative prognosis?

No. In two studies, imaging findings were not directly related to either disease severity or postoperative outcome.

BIBLIOGRAPHY

1. Danielsson F, Sjöström L: Surgical treatment of degenerative lumbosacral stenosis in dogs. *Vet Surg* 28:91-98, 1999.
2. DeRisio L, Sharp NJH: Predictors of outcome after dorsal decompressive laminectomy for degenerative lumbosacral stenosis in dogs. *J Am Vet Med Assoc* 219:624-628, 2001.
3. Janssens LA, Moens Y: Lumbosacral degenerative stenosis in the dog. *Vet Comp Orthop Traumatol* 13:97-103, 2000.
4. Jones JC, Banfield CM: Association between postoperative outcome and results of MRI and CT in working dogs with degenerative lumbosacral stenosis. *J Am Vet Med Assoc* 216:1769-1774, 2000.
5. Mayhew PD, Kapatkin AS: Association of cauda equina compression in MRI and clinical signs in dogs with degenerative lumbosacral stenosis. *J Am Anim Hosp Assoc* 38:555-562, 2002.
6. Ramirez O, Thrall DE: A review of imaging techniques for cauda equina syndrome. *Vet Radiol Ultrasound* 39:283-296, 1998.
7. Wheeler SJ, Sharp NJH: Lumbosacral disease. In Wheeler SJ, Sharp NJH, editors: *Small animal spinal disorders*. London, 1994, Mosby-Wolfe, pp 122-134.

95. PERIPHERAL NERVE SURGERY

C.W. Dewey, D.V.M., M.S., D.A.C.V.S., D.A.C.V.I.M. (Neurology)

1. How frequently is peripheral nerve surgery performed in veterinary patients?

Not often.

2. What are indications for peripheral nerve surgery?

- The most common indication is a diagnostic procedure: nerve biopsy for suspected neuropathies.
- Less frequently, perineural dissection has been performed for patients with sciatic neuropathy resulting from fibrous tissue entrapment subsequent to trauma in the region of the proximal femur. In such cases, it is important to find normal, nonentrapped nerve and establish a dissection plane between nerve and fibrous tissue. Microsurgical equipment and magnification head loupes are used for this type of delicate surgery.
- Uncommonly, the brachial plexus area is explored if a nerve sheath tumor in the axillary region is suspected.
- Surgical procedures for reanastomosis (neurorrhaphy) of major nerve trunks are well described in the veterinary literature, but rarely performed.

3. How does one perform a nerve biopsy?

A readily accessible nerve, such as the ulnar or common peroneal, is selected for biopsy. A small (<30% diameter) longitudinal sample of nerve fascicles is removed for histologic examination. Stay sutures are placed at the proximal-distal aspects of the nerve biopsy ends, and the segment is cut using a No. 11 blade or fine iris scissors.

4. Discuss surgical procedures that are recommended for brachial plexus avulsions.

Typically, the procedure of choice in complete brachial plexus avulsions is thoracic limb amputation. Nonavulsion or cranial plexus (radial nerve spared) injuries are uncommon. The prognosis for salvaging a functional limb is poor in most brachial plexus injuries. Surgical reestablishment of innervation at the point of injury with nerve grafts, nerve transfers, or nerve root reimplantation into the spinal cord has been suggested. Even if this type of difficult surgery is successfully performed, the chance for functional recovery in a veterinary patient is quite low because the distance the axons must regrow to reach target muscles is considerable. Most likely, the target muscles will become fibrotic before the axons reach them. Also, recovery of a dog or cat's thoracic limb function is translated into weight-bearing, and this degree of functional recovery is unrealistic, compared with the degree of recovery that is considered successful in human cases.

With suspected brachial plexus avulsion, it is appropriate to provide time (4-6 months) for axonal regeneration, in case the nerve roots are not physically torn from the spinal cord. If at any time during this period the patient excoriates or begins to self-mutilate the foot, amputation of the dysfunctional limb should be performed. Dogs and cats, with few exceptions, do well with three legs.

BIBLIOGRAPHY

1. Rodkey WG, Sharp NJH: Surgery of the peripheral nervous system. In Slatter D, editor: *Textbook of small animal surgery*, ed 3, Philadelphia, 2002, W.B. Saunders, pp 1218-1226.
2. Shores A: Peripheral nerve injury and repair. In Bojrab MJ, Ellison GW, Slocum B, editors: *Current techniques in small animal surgery*, ed 4, Baltimore, 1998, Williams & Wilkins, pp 73-82.

96. BRAIN TUMORS

C.W. Dewey, D.V.M., M.S., D.A.C.V.S., D.A.C.V.I.M. (*Neurology*)

1. What types of brain tumors affect dogs and cats?

Primary brain tumors arise from brain parenchyma, cells that line the brain tissue, or vascular elements of the brain:

- Meningiomas
- Gliomas (astrocytoma, oligodendroglioma)
- Choroid plexus tumors
- Ependymomas

Secondary brain tumors arise from structures that are not intrinsic to the brain and are less common:

- Pituitary tumors
- Invasive nasal–frontal sinus tumors
- Calvarial tumors (e.g., multilobular osteochondrosarcoma)
- Metastatic neoplasia

2. Name the most common primary brain tumor encountered in dogs and cats.

Meningiomas. Cats are unlikely to develop brain tumors other than meningioma.

3. Are these patients typically older animals?

Yes. The median age for dogs with brain tumors is 9 years and >10 years for cats.

4. Describe clinical signs in dogs and cats with brain tumors.

Most brain tumors are in the front part of the brain (cerebrum, diencephalon), and clinical signs such as seizures, circling, head-pressing, visual disturbances, and behavioral changes are common. Palpable neck pain is also common with forebrain tumors.

Dogs and cats with more caudally located (midbrain through medulla) tumors tend to have severe disturbances of consciousness, gait, and cranial nerve deficits (other than visual or CN II dysfunction). Animals with cerebellar tumors display intention tremors and hypermetria.

5. What is hemineglect or hemi-inattention?

In dogs and cats with structural forebrain (cerebrum-diencephalon) masses, the animal ignores environmental cues from the side opposite the tumor. Such a patient tends to eat from one side of the food bowl and responds to sounds and localizes noxious stimuli (skin pinch) on one side.

6. How is a brain tumor diagnosed?

Advanced imaging (CT, MRI) is needed to make the diagnosis. Imaging also provides information pertaining to the surgical accessibility of the tumor. Cerebrospinal fluid examination, without imaging, is unlikely to provide valuable information because tumor cells are rarely shed in the cerebrospinal fluids and abnormal cell counts or an elevated protein level are variable. At some institutions, a stereotactic CT-guided biopsy device is used to obtain a sample of the neoplasm at the time of imaging.

7. How are brain tumors treated?

Supportive therapy for secondary effects (edema, seizures) of tumor:

- Prednisone

- Anticonvulsants (phenobarbital, potassium bromide)
- Definitive therapy to destroy tumor cells:
- Chemotherapy (nitrosoureas for gliomas)
 - Surgery with or without irradiation
 - Cobalt-60 irradiation for deep-seated lesions
 - None (metastatic lesions, invasive nasal–frontal sinus carcinomas)

8. Discuss the surgical approach used for brain tumor removal.

For rostral tumors (olfactory bulb), a transfrontal craniectomy and limited lateral craniectomy are performed. Often the orbital ligament is transected near its attachment to the zygomatic process of the frontal bone on one or both sides of the craniectomy to remove the medial wall of the orbit. The eyeball, in its protective orbital sheath, can be gently retracted laterally once this ligament is transected. With this approach, the dorsal sagittal sinus may become lacerated. If the bleeding does not stop with application of a hemostatic agent (Surgicel), the sinus can be ligated at this rostral location. This approach necessitates invasion of the frontal sinus. It is imperative to create a barrier between the brain and frontal sinus during any craniotomy–craniectomy. One option is to pack the sinus area with cephalothin-impregnated polymethylmethacrylate after removing the sinus lining. The dural defect is closed with temporalis fascia or synthetic dura. Failure to separate the brain from the frontal sinus area can lead to encephalitis or pneumocephalus.

A caudal approach is used to remove cerebellar masses. One of the transverse sinuses can be sacrificed (bone wax into these areas to occlude the vessel) to remove a tumor at the cerebellomedullary angle. Attempts to ligate this sinus lead to further hemorrhage. With a caudal approach, the confluens sinuum (where the two transverse sinuses converge) can be lacerated if the surgeon carries the craniectomy too far dorsally.

9. How does one get the tumor out?

- Gentle traction (feline meningioma)
- Microsurgical brain tumor instrumentation
- Suction and bipolar cautery
- Cavitron ultrasonic aspirator

10. List difficult aspects of the postoperative convalescence.

- Extensive hospital and home aftercare
- Pharyngeal dysfunction and aspiration pneumonia (1-2 days postoperatively)
- Pulmonary atelectasis (recumbency) and subsequent pneumonia
- Acute idiopathic anemia (feline patients, 1-3 days postoperatively)
- Overmedication (confusing dementia with pain)

11. What is the prognosis for the brain tumor patient?

With supportive therapy alone, most dogs and cats with brain tumors either die or are euthanized because of worsening neurologic dysfunction within 3 months of initial presentation. In cats with meningiomas, the prognosis appears good after surgical removal, with median survival times of about 2 years. The prognosis for canine brain tumor patients treated with various definitive therapies is considerably more vague. Radiation therapy alone, for gliomas and meningiomas, may provide median survival times of approximately 10 and 12 months. Lomustine therapy may be effective in treating canine gliomas. Reported survival times for dogs with gliomas treated with lomustine vary between 7 and 11 months. Several canine meningioma patients treated by the author with a combination of surgery and radiation therapy have lived well beyond a year. The longest median survival times for dogs with intracranial meningiomas have been reported with a combination of surgery and radiation therapy. In one report, the median survival time was 16.5 months. In another the median disease-free interval was 30 months.

BIBLIOGRAPHY

1. Brearley MJ, Jeffery ND, Phillips SM: Hypofractionated radiation therapy of brain masses in dogs: A retrospective analysis of survival of 83 cases (1991-1996). *J Vet Intern Med* 13:408-412, 1999.
2. Dewey CW, Coates JR, Bahr A: How I treat primary brain tumors in dogs and cats. *Comp Contin Educ Pract Vet* 22:756-762, 2000.
3. Lecouteur RA: Current concepts in the diagnosis and treatment of brain tumors in dogs and cats. *J Sm Anim Pract* 40:411-416, 1999.
4. Theon AP, LeCouteux RA, Carr EA: Influence of tumor cell proliferation and sex-hormone receptors on effectiveness of radiation therapy for dogs with incompletely resected meningiomas. *J Am Vet Med Assoc* 216:701-707, 2000.
5. Axlund TW, McGlasson ML, Smith AN: Surgery alone or in combination with radiation therapy for treatment of intracranial meningiomas in dogs: 31 cases (1989-2002). *J Am Vet Med Assoc* 221:1597-1600, 2002.

Section V

Oncologic Surgery

97. PRINCIPLES OF ONCOLOGIC SURGERY

Bernard Séguin, D.V.M., M.S., Dip. A.C.V.S.

1. What are the different types of goals of surgery in the oncologic setting?

Surgery can be performed for various goals:

- Surgery for prevention of cancer development
- Surgery to obtain a diagnosis (biopsy)
- Surgery to achieve a cure
- Surgery for palliative purposes
- Cytoreductive surgery
- Ancillary surgical procedures to indirectly improve quality of life

2. What can be done to decrease the risk of developing mammary tumors in dogs and cats?

Performing ovariohysterectomy. In dogs, when the procedure is done before the first heat, the relative risk of developing mammary tumors is 0.5%, between the first and second heat the relative risk is 8%, and between the second and third heat the relative risk is 26%. After 2.5 years of age there is no more protective benefit. However, it is believed that intact dogs that develop a hormone-dependent mammary tumor later on in life will benefit in terms of survival by being spayed around the time of having the mammary tumor removed. In cats, the risk of developing a mammary tumor decreases sevenfold if the cat is spayed at puberty.

3. Why is it so important to perform a biopsy in patients suspected of suffering from cancer?

Without knowing what the disease is, it is very easy to administer inadequate, inappropriate, or even erroneous treatments to the patient. In order to properly treat a patient with suspected cancer, you must know “who the enemy is.”

4. Why not treat every lump as a malignancy?

Because patients with benign tumors would end up being overtreated. This increases morbidity, risks of complications, and costs.

5. Why not treat every lump as a benign tumor and come back with more aggressive treatments once it is known to be a malignancy?

Because most often the first surgery is the best chance for a cure. When a surgery is performed, tissue planes are disrupted and tumor cells can be seeded away from the primary tumor. If an incomplete excision was performed the first time, it may not even be possible to perform a second surgery, or the second surgery will create a much larger incision than if a proper wide excision was done the first time around. In the end this creates increased morbidity to the patient and increased costs.

6. What are ways of knowing “who the enemy is”?

Fine needle aspirate (FNA), incisional biopsy, and excisional biopsy.

7. What are the seven tumors that can usually be easily diagnosed with an FNA?

Lymphoma, plasma cell tumor, histiocytoma, mast cell tumor, melanoma, transmissible venereal tumor, and lipoma.

8. What is an incisional biopsy?

A procedure that involves incision into the tumor to remove a section that appears most representative with minimal disruption of the remainder of the tumor or surrounding tissue.

9. What is an excisional biopsy?

A procedure where the entire suspected tumor mass is excised with no attempt made to obtain generous margins of adjacent normal tissue.

10. What is the advantage of an excisional biopsy?

It can be both diagnostic and therapeutic if the mass is a benign tumor.

11. What is the disadvantage of an excisional biopsy?

It may compromise the chance of a cure if it is a malignant tumor.

12. When is an incisional or excisional biopsy performed?

Whether to perform an excisional or incisional biopsy depends on the answer to this question: "If I perform an excisional biopsy, will I compromise the chance for a cure if I need to perform a more aggressive surgery in the event that this is a malignant tumor?" If the answer is yes, then an incisional biopsy should be performed. The answer to this question is dependent on tumor size and tumor location. A 1-cm tumor over the chest is surgically different from the same tumor over the distal aspect of a limb.

13. When is a preoperative biopsy not usually performed?

A preoperative biopsy should not be performed when the biopsy procedure is as difficult and dangerous or is the same procedure as the definitive surgery:

- Lung lobectomy for lung tumor (as invasive and difficult).
- Brain tumor (as dangerous, although CT-guided stereotactic brain biopsy is now possible in dogs).
- Castration (same surgery for biopsy and treatment).
- Splenectomy for splenic mass (as invasive and difficult).
- Canine thyroid tumors should not be biopsied with a keyhole incision; thyroid tumors can be highly vascular and dogs can die from bleeding out after a biopsy.

14. What are the guidelines to performing a biopsy?

- First plan the site properly. It should be planned such that it will be easy to include the biopsy tract in the definitive resection or radiation field.
- Pay close attention to hemostasis and obliteration of dead space. Avoidance of seromas and hematomas will minimize local contamination of the biopsy site with cancer cells. However, avoid use of drains, as their tracts can also become contaminated with tumor cells.
- If a biopsy is performed on the tail or legs, the incision should be longitudinal and not transverse.
- The junction between the normal and abnormal tissue is the best area for the pathologist to see differences and invasiveness. However, bone tumors are best biopsied in the middle of the tumor because the periphery of the lesion is often made of reactive bone.
- The larger the sample, the more likely it is to be diagnostic. Tumors are usually heterogeneous and can contain areas of necrosis. Several samples of the same mass are more likely to provide a diagnosis.

- Avoid obtaining a biopsy with electrocautery, as it tends to deform cellular architecture. It is better to use electrocautery for hemostasis after blade removal of the biopsy sample.
- Care should be taken not to traumatize the sample with forceps or other handling instruments prior to fixation.
- If excisional biopsy was performed, mark the margins with a suture or, better yet, ink the surgical margins (e.g., India ink).
- If indicated, acquire other samples at the same time as the biopsy, such as samples for culture.
- It is best to use “uncontaminated” instruments (instruments that were not used for acquiring the biopsy sample) when closing the biopsy tract.
- Proper fixation is vital. Tissue is generally fixed in 10% buffered formalin with 1 part tissue to 10 parts fixative. If more than one lesion has been biopsied, each should be submitted in a different container. Tissue should not be thicker than 1 cm in the fixative or it will not fix deeply. Large masses can be sliced like a loaf of bread, leaving inked margins intact.
- A veterinary-trained pathologist is preferred over a pathologist trained in human diseases. Also provide a complete signalment and accurate history with the sample. As a general rule: “garbage in, garbage out!”

15. What are the “doses” of surgery that can be applied to neoplasms?

The “doses” of surgery refer to the aggressiveness of the excision when performing surgery for a cure.

Intracapsular excision: piecemeal removal of a mass. Dissection plane is intracapsular.

When performed on a neoplastic disease, intracapsular removal results in microscopic and/or macroscopic disease left behind and tumor recurrence. Examples of indications: curettage of a bone cyst.

Marginal excision: removal just outside or on pseudocapsule of tumor, “shelling out.” For most malignant tumors, marginal excision results in microscopic disease left behind and tumor recurrence. Examples of indications: lipoma, sebaceous adenoma.

Wide excision: Tumor and pseudocapsule never entered. Normal tissue surrounds tumor.

Usually 2-3 cm of normal tissue around tumor (lateral margins) and one tissue plane below tumor (deep margin). Examples of indications: soft tissue sarcomas, mast cell tumors.

Radical excision: entire compartment or structure containing tumor is removed. Examples: amputation, lung lobectomy, splenectomy.

16. What are the principles of curative surgery?

- Never puncture or rupture the tumor. Therefore manipulate and handle the tumor with great care.
- Ligate the vascular supply before transecting (controversy regarding which to ligate first, artery or vein?).
- Remove previous drainage and biopsy tract.
- Use sharp dissection.
- Use monofilament suture material.
- Isolate (pack off) the tumor from the rest of the surgical wound.
- Irrigate as needed with sterile saline.
- Avoid touching ulcerated areas of the tumor with gloves or instruments.
- Remove the tumor with adequate margins (lateral and deep).
- Use separate instruments, gloves, and drapes for closure and reconstruction and also when removing another mass.
- Adhesions should be removed en bloc with the tumor.
- Avoid placing surgical drains, or if a drain is necessary, place it such that it will not compromise a second surgery or radiation therapy.
- Place hemoclips into the surgical wound before closing.

- Lavage the wound bed or body cavity (some controversy exists regarding the validity and risk of lavaging after tumor excision).

17. Why should the tumor never be punctured and separate instruments and gloves be used for closure?

Because tumor cells are contaminants that can seed and spread. Many principles of biopsy and curative surgery in oncology are meant to decrease the risks of “neoplastic contamination and seeding.”

18. What is a quality margin versus a quantity margin in curative oncologic surgery?

With wide excision, a 2- to 3-cm margin of normal tissue is taken on all sides of the tumor (lateral margins, go for quantity). However, for cutaneous/subcutaneous tumors, the deep margin is provided by a fascial layer that is not penetrated by the tumor. That fascial layer is removed en bloc with the tumor. It may not be 3 cm deep from the tumor, but it most often is an adequate margin (deep margin, go for quality). A quality margin refers to the fact that there is some evidence to show that fascial layers act as biologic barrier against cancer.

19. What is meant by the “second surgery” in oncologic surgery?

The second surgery refers to the instance where the first surgery did not accomplish complete excision and therefore neoplastic cells have been left behind (referred to as microscopic disease). Because neoplastic cells could have been seeded anywhere in the wound bed during the first surgery, the second surgery must remove the entire previous incision line and tumor bed with a margin of normal tissue. It is removed en bloc, meaning in one piece without penetrating the previous wound bed/area.

20. What is cytoreductive surgery?

Cytoreductive surgery refers to a planned incomplete removal of a tumor. The only indication to perform this is an instance where a more aggressive surgery carries an unacceptable consequence (e.g., amputation for some patients) and the aim of the surgery is to enhance the efficacy of other treatment modalities. As a general rule, chemotherapy and radiotherapy work best on the smallest amount of disease. Therefore if the disease can be “downstaged” with surgery, then the other therapies may work better. Ideally, the surgeon should remove all of the gross disease and leave only microscopic disease in the patient.

21. What is palliative surgery?

Palliative treatment refers to improving quality of life without trying to prolong survival. Quality of life may be improved either from pain relief or improved function. This type of surgery requires very careful consideration of the expected morbidity versus anticipated gain to the patient. A classic example of a palliative surgery is amputation without adjuvant chemotherapy for osteosarcoma in dogs.

22. What are examples of ancillary surgical procedures performed in oncologic patients?

Surgeons may be called upon to perform ancillary procedures that do not directly treat the tumor but enhance quality of life for the patient. Examples include placement of vascular access ports for delivery of fluids, chemotherapy, anesthesia, or for blood draws, and placement of feeding tubes such as esophagostomy, gastrostomy, or jejunostomy tubes.

BIBLIOGRAPHY

1. Withrow SJ: Biopsy principles. In Withrow SJ, MacEwen EG, editors: *Small animal clinical veterinary oncology*, ed 3, Philadelphia, 2001, W.B. Saunders, pp 63-76.
2. Gilson SD, Stone EA: Principles of oncologic surgery. *Comp Cont Educ Pract Vet* 12: 827-838, 1990.

98. BONE TUMORS

Bernard Séguin, D.V.M., M.S., Dip. A.C.V.S.

1. What are the four most common primary bone tumors in dogs?

- Osteosarcoma (OSA)
- Chondrosarcoma
- Fibrosarcoma
- Hemangiosarcoma

2. Which one is the most common, and what percentage of primary bone tumors are of this particular type in dogs?

Osteosarcoma; about 85%.

3. What sizes of dogs are mostly affected by OSA?

Large and giant breeds.

4. What is the major difference between OSA arising in a small-breed dog and that arising in a large-breed dog?

Location; large-breed dogs usually have the appendicular skeleton affected, whereas small-breed dogs usually have the axial skeleton affected.

5. What are the two most common locations for OSA?

Distal radius and proximal humerus.

6. What percentage of dogs with OSA have metastases at the time of initial diagnosis?

Over 90% of dogs have metastases at the time of initial presentation. Although less than 10% have detectable metastases with the current diagnostic tests, the vast majority have micrometastases.

7. What are the two most common anatomic sites for metastasis with OSA?

Lungs and bones. Therefore the diagnostic tests with the highest yield to find evidence of metastasis are chest radiographs and bone scintigraphy. However, because bone metastases are not very common (10 to 15%) and scintigraphy is not readily available, bone scintigraphy is not necessarily performed routinely at all veterinary centers.

8. If over 90% of dogs with OSA have metastasis at initial presentation, why even bother with staging the patient?

Because it greatly changes the prognosis. Dogs with micrometastasis (i.e., nondetectable metastasis) can have their survival prolonged with chemotherapy, whereas those with detectable metastasis on staging diagnostic tests are highly unlikely to benefit from adjuvant chemotherapy and will therefore live a shorter period of time.

9. What are the treatment approaches with canine OSA?

There are two approaches: curative and palliative.

10. Is curative an appropriate term to use with canine OSA?

No. Although the goal may be to cure the dog, more than 90% will die from the OSA. Therefore “curative intent” is a more accurate description. A curative-intent treatment approach in cases of canine OSA implies that prolonging survival is one of the intended goals.

11. When are each of these approaches used?

The curative-intent approach is used when (1) the owners do want to prolong the survival of the dog, (2) there is no evidence of detectable metastasis upon staging of the dog, and (3) the dog is otherwise relatively healthy, with no other major health issue. The palliative approach is used when (1) prolonging survival is not one of the owner’s goals, (2) there is evidence of metastasis upon staging, or (3) the dog suffers from another significant health problem (e.g., end-stage renal or heart failure).

12. What is the treatment when the curative intent approach is chosen for appendicular OSA?

There are two issues to address. One is the local disease, that is, the OSA in the leg, and the second issue is the metastatic disease. To treat the local disease, amputation remains the standard of care, although limb-sparing surgery can be performed if possible. For the metastatic disease, chemotherapy is administered.

13. What are the best cases to perform limb-sparing in terms of tumor location?

The best anatomic sites amenable to limb-sparing are ulna, scapula, and distal radius. However, both ulnar and scapular sites are uncommon locations for OSA.

14. What are the ideal criteria to qualify for a limb-sparing surgery?

No evidence of metastasis, amenable anatomic site, tumor involves <50% of the length of the bone (except scapula where more than 50% can be involved), and no evidence of a pathologic fracture.

15. What are the three most common complications of limb-sparing surgery?

Infection, implant/graft failure, and local recurrence of the tumor.

16. Is the prognosis for survival different if limb-sparing surgery is performed instead of amputation?

The prognosis for survival is the same for dogs treated by amputation and limb-sparing. However, dogs that develop a postsurgical infection on average live longer than dogs without an infection. Dogs that have limb-sparing surgery are much more likely to get an infection than dogs with an amputation. Developing an infection is the factor that provides the survival advantage. The reasons why infection provide a survival advantage remain undetermined.

17. Is it true that an amputation should not be performed on a giant-breed dog because of its size?

No, this dogma is false. Giant-breed dogs can have an excellent quality of life on three legs even when it is a thoracic limb being amputated. Size of the dog alone is not a reason not to perform an amputation.

18. What is the current standard of care to prolong survival in dogs with OSA?

The administration of chemotherapy.

19. What are the three chemotherapeutic agents most commonly used to treat dogs with OSA?

Cisplatin, carboplatin, and doxorubicin.

20. What is the prognosis for survival when chemotherapy is administered versus not?

With chemotherapy, the median survival is 10-12 months; without chemotherapy, the median survival is 3-5 months.

21. Which chemotherapeutic protocol, including protocols that combine different chemotherapeutic agents, is the best at prolonging survival?

None; at this point in time no protocol has proven to be far superior to any other one. Even combination protocols, including that for cisplatin/doxorubicin given on 2 consecutive days every 3 weeks, have failed to prove superior. The important point to remember is that most veterinary studies are based on very few patients, rendering the survival statistics vulnerable to aberrant fluctuations.

22. What are the different treatments available for the palliative approach?

The palliative approach concentrates solely on controlling pain to improve quality of life. The different treatments include palliative radiation therapy, use of analgesic drugs such as opioids and nonsteroidal antiinflammatories, and administration of anti-osteoclastic-activity drugs such as biphosphonates and diphosphonates.

23. What is the prognosis for cats suffering from OSA?

The prognosis is thought to be better than it is for dogs. For appendicular OSA, in one study 50% of cats were still alive 13 to 64 months postamputation. Of those that had died, the median survival was 49 months. However, in a more recent study, mean survival was 11.8 months.

24. What should one be concerned about when a cat has been diagnosed with a chondroma or chondrosarcoma?

The cat may be suffering from osteochondromatosis, also known as multiple cartilaginous exostosis. Although this terminology is also used in the dog, this refers to a completely different disease in the cat. The cat may be presented with a single lesion, but this is a polyostotic disease and therefore the clinician should look for other bones being affected. Most cats are feline leukemia virus positive. The prognosis is grave because no chemotherapy is known to be effective and amputation is at best palliative.

BIBLIOGRAPHY

1. Dernell WS, Straw RC, Withrow SJ: Tumors of the skeletal system. In Withrow SJ, MacEwen EG, editors: *Small animal clinical veterinary oncology*, ed 3, Philadelphia, 2001, W.B. Saunders, pp 378-417.
2. Heldmann E, Anderson MA, Wagner-Mann C: Feline osteosarcoma: 145 cases (1990-1995). *J Am Anim Hosp Assoc* 36:518-521, 2000.
3. Ramirez O, Dodge RK, Page RL, et al: Palliative radiotherapy of appendicular osteosarcoma in 95 dogs. *Vet Radiol Ultrasound* 40:517-522, 1999.
4. Green EM, Adams WM, Forrest LJ: Four fraction palliative radiotherapy for osteosarcoma in 24 dogs. *J Am Anim Hosp Assoc* 38:445-451, 2002.
5. O'Brien MG, Withrow SJ, Straw RC: Recent advances in the treatment of canine appendicular osteosarcoma. *Comp Cont Educ Pract Vet* 15: 939-945, 1993.
6. Bitetto WV, Patnaik AK, Schrader SC, Mooney SC: Osteosarcoma in cats: 22 cases (1974-1984). *J Am Vet Med Assoc* 190: 91-93, 1987.

99. SOFT TISSUE SARCOMAS

Bernard Séguin, DVM, MS, Dip ACVS

1. What are soft tissue sarcomas?

Soft tissue sarcomas (STSs) are a family of tumors that share some common biologic behavior features. Soft tissue sarcomas most commonly arise in the cutaneous/subcutaneous area, although they can also arise from other organs such as the gastrointestinal tract, the genitourinary tract, and the spleen.

2. What are the biologic features shared by STSs?

1. They possess a pseudocapsule and are therefore locally invasive.
2. They do not metastasize very frequently (overall metastatic rate around 20%).
3. When they do metastasize, they do so preferentially to the lungs and rarely to the regional lymph nodes.

3. What are the classic STSs in dogs that follow these features?

Fibrosarcoma, myxosarcoma, undifferentiated sarcoma, malignant fibrous histiocytoma, hemangiopericytomas, schwannoma, neurofibrosarcoma, and malignant peripheral nerve sheath tumor.

4. What are less common STSs in the dog?

Liposarcoma, lymphangiosarcoma, rhabdomyosarcoma, leiomyosarcoma, synovial cell sarcoma.

5. Is splenic hemangiosarcoma considered a classic STS?

No, because the metastatic rate is much higher (over 90% for splenic hemangiosarcoma).

6. What is the treatment of choice for STSs?

Wide surgical excision; because STSs are locally invasive, they require a 3-cm margin of normal tissue laterally and one fascial plane deep to the tumor.

7. When surgery alone is used to treat STSs in dogs, what is the single most important factor to predict local recurrence?

Status of the surgical margins; with an incomplete excision, the dog is 10.5 times more likely to have local recurrence.

8. What diagnostic test can be performed before surgery to help achieve a complete excision?

Computed tomography or magnetic resonance imaging. An alternative test would be ultrasonography. Without prior imaging, the likelihood of achieving a complete excision is greatly compromised. Performing advanced imaging prior to surgery is referred to as planned excision and is the standard of care in human medicine.

9. Is radiation therapy alone an appropriate treatment for STSs?

No. Soft tissue sarcomas are relatively radioresistant. Soft tissue sarcomas that show a response are the exception, and when there is a response, it is most often short-lived.

10. What can be done if an incomplete excision has been performed/achieved?

There are two acceptable possibilities: Performing another surgery or performing radiation therapy. If the tumor was in a location on the body that allows wider, more aggressive excision, then that can be performed. If a wider excision is not possible, adjuvant radiation therapy should be performed. Although radiation therapy is not appropriate for gross disease, it is quite effective against microscopic disease when dealing with STSs.

11. What can be done if a relatively large STS is located on a limb and owners refuse to amputate yet want to prevent local recurrence?

The treatment is to perform a marginal excision of the tumor (minimal normal tissue excised with tumor) and adjuvant radiation therapy. Whether presurgical or postsurgical radiation is better is unknown and still highly debated.

12. What is the prognosis for local recurrence when adjuvant radiation therapy is performed?

Rates of local recurrence vary between 17% and 43% when treating canine STSs.

13. Is chemotherapy alone an appropriate treatment for STSs?

No. As with radiation therapy, STSs that show a response to chemotherapy are the exception, and when there is a response, it is most often short-lived.

14. In what capacity is chemotherapy used in patients with STSs?

- As a palliative measure where the tumor is nonresectable.
- Patients that have a high-grade STS and are therefore more likely to metastasize.
- Patients presented with detectable metastases at the initial diagnosis. However, a response is very unlikely.

15. What chemotherapeutic agents have been used with some degree of success in dogs?

Doxorubicin, mitoxantrone, and VAC protocol (vincristine, doxorubicin, cyclophosphamide).

16. Do cats suffer from STSs like dogs do?

Yes. However, cats also suffer from vaccine-associated sarcomas. Vaccine-associated sarcomas are more locally invasive and more likely to recur following treatment than non-vaccine-associated sarcomas. Therefore an important distinction must be made between the vaccine-associated and non-vaccine-associated sarcomas in cats because of the significant difference in prognosis.

17. Are vaccines the only agents that can cause the development of a sarcoma?

No. Sarcomas developing at the sites of antibiotic and lufenuron administration have been reported. It is now believed that virtually anything that produces local inflammation has the potential to cause the development of a sarcoma in susceptible cats. Because the incidence is relatively low and vaccines are the compounds that are given to most cats in the population with enough frequency to allow a correlation, vaccines have received the most attention as potential causative agents.

18. What is the incidence of vaccine-associated sarcoma in cats?

The incidence has been reported to be between 1 per 1000 to 1 per 10,000 vaccines administered. A recent epidemiologic study has determined the incidence of postvaccinal injection-site sarcoma to be 0.63 sarcoma per 10,000 cats vaccinated and 0.32 sarcoma per 10,000 doses of all vaccines administered. Therefore the incidence is now believed to be 1 case per 10,000 to 30,000 cats vaccinated.

19. After a vaccine has been administered in a cat and a lump is detected at the site, when should it be biopsied?

A biopsy should be performed when any one of these three situations is encountered:

- A mass persists at the injection site for more than 3 months after injection
- A mass is present and is larger than 2 cm, regardless of time since injection
- A mass is still increasing in size 1 month after injection

20. Once a lump has been confirmed as a sarcoma and not an injection reaction (granuloma), what should be the ideal approach?

First the cat needs to be staged to find out if the tumor has metastasized, and the overall health status of the cat should be evaluated (including complete blood count, chemistry panel, and urinalysis). Then computed tomography or magnetic resonance should be performed to image the tumor to properly plan the treatment.

21. What is the local treatment for injection-site sarcomas in cats?

For tumors on the trunk, wide surgical excision with radiation therapy is recommended; whether presurgical or postsurgical radiation is better is unknown and still highly debated. For tumors that are localized relatively distally on a limb, limb amputation without radiation is recommended.

22. What is the prognosis for feline injection-site sarcomas in terms of local recurrence when treatment is surgery and radiation therapy?

Local recurrence rates vary between 40% and 46%. The median disease-free interval varies between 398 and 584 days.

23. What is the metastatic rate for feline injection-site sarcomas?

It has been reported to be between 10% to 24%.

CONTROVERSY

24. Should chemotherapy be routinely administered to treat cats with vaccine-associated sarcomas?

Systemic chemotherapy is usually given to treat the “systemic” disease, meaning the metastatic disease. There is no information regarding any effect of chemotherapy on metastatic disease for feline injection-site sarcomas. There is evidence, however, that some gross tumors will show some response to chemotherapy (either partial or complete response). Because of the very aggressive nature of the tumors (at least locally), some clinicians believe that cats should be given the benefit of the doubt that their tumor will be chemosensitive, and these clinicians administer chemotherapy to all cats suffering from injection-site sarcoma. If the tumor is chemosensitive, then theoretically chemotherapy should help delay local recurrence. Typically, chemotherapy is not given in the neoadjuvant setting to find out whether or to what drug the tumor is sensitive, because this delays surgery or the start of radiation therapy. Also, a tumor may be more likely to be sensitive in the microscopic setting than in the gross setting. Therefore chemotherapy is usually administered after surgery and radiation therapy.

BIBLIOGRAPHY

1. Kuntz CA, Dernell WS, Powers BE, et al: Prognostic factors for surgical treatment of soft tissue sarcomas in dogs: 75 cases (1986–1996). *J Am Vet Med Assoc* 211:1147–1151, 1997.
2. Dernell WS, Withrow SJ, Kuntz CA, Powers BE: Principles of treatment for soft tissue sarcoma. *Clin Tech Small Anim Pract* 13:59–64, 1998.
3. Séguin B: Injection-site sarcomas in cats. *Vet Clin North Am Sm Anim Pract* 32:983–996, 2002.
4. MacEwen EG, Powers BE, Macy D, Withrow SJ: Soft tissue sarcomas. In Withrow SJ, MacEwen EG, editors: *Small animal clinical veterinary oncology*, ed 3, Philadelphia, 2001, W.B. Saunders, pp 283–304.

100. ORAL TUMORS

Bernard Séguin, D.V.M., M.S., Dip A.C.V.S.

1. List the four most common cancers of the mouth in dogs.

1. Malignant melanoma
2. Squamous cell carcinoma
3. Fibrosarcoma
4. Osteosarcoma

2. List the two most common oral cancers in cats.

1. Squamous cell carcinoma
2. Fibrosarcoma

3. What other tumor arises from the periodontal ligament and is commonly found in dogs but rarely in cats?

Epulides. There are three different types: (1) acanthomatous, (2) ossifying, and (3) fibromatous. Some pathologists refer to these as ameloblastomas.

4. Which of the four previously mentioned tumors developing on the jaw in the dog has the highest metastatic rate?

Malignant melanoma.

5. Which of the four previously mentioned tumors in the dog has the highest local recurrence rate?

Fibrosarcoma.

6. Are there any concerns if a biopsy specimen from a mass in the mouth of a dog comes back fibroma?

Yes. You may be dealing with a histologically low-grade yet biologically high-grade fibrosarcoma. If the tumor is rapidly growing, recurrent, or invading bone, aggressive therapy is indicated despite the histologic diagnosis.

7. What is the treatment for the four most common oral neoplasms of the dog when they are located on the gingiva?

Small lesions (<2 cm in diameter) that are fixed or minimally invasive into bone can be treated with cryosurgery. Larger or more extensive lesions require mandibulectomy or maxillectomy. A minimum 2-cm margin is advised to provide the best local control. Radiation therapy can be used as an adjuvant after incomplete tumor removal. When used as the sole mode of treatment, megavoltage irradiation has provided good median progression-free intervals for oral cancers (8 months for malignant melanoma, 26 months for fibrosarcoma, and 36 months for squamous cell carcinoma). Because of the high metastatic rate of malignant melanomas, adjuvant chemotherapy is indicated. Currently, platinum drugs appear to be the best option.

8. What is the most serious complication of a maxillectomy?

Wound dehiscence because it can lead to an oronasal fistula. It occurs in 7-33% of cases.

- 9. List two factors that are known to promote wound dehiscence after maxillectomy.**
 1. Excessive tension on the suture line (caudad maxillectomies)
 2. Use of electrocoagulation during the surgery
- 10. What are the positive prognostic factors specific for malignant melanoma in the dog?**
 - Lesions smaller than 2 cm
 - Lesions treated with clean margins with the first attempt
 - No evidence of metastasis
- 11. When performing a maxillectomy or mandibulectomy, does the prognosis depend on tumor site?**

Yes. Tumors in a rostral location have a better prognosis.
- 12. Do mandibular and appendicular osteosarcomas have a similar prognosis?**

No.

 - Dogs treated with surgery alone for appendicular osteosarcoma have a 10% 1-year survival.
 - Dogs with mandibular osteosarcoma treated with surgery alone have a 71% 1-year survival.
- 13. What is the age of dogs with papillary squamous cell carcinoma?**

Young dogs, 2 months to 2 years old.
- 14. What is the treatment for papillary squamous cell carcinoma?**

Surgical debulking and curettage followed by radiation. If the lesion is amenable to complete resection, maxillectomy or mandibulectomy should be curative. No metastasis has been reported, and long-term control is achieved.
- 15. List treatments for acanthomatous epulides.**
 - Mandibulectomy
 - Maxillectomy
 - Radiation therapy
- 16. What is the prognosis after treatment for acanthomatous epulides?**

Recurrence rate after surgery is less than 5%. Control rate greater than 90% is achieved with irradiation. Malignant cancer developing in the irradiated site can occur in 20% of the cases, especially when orthovoltage is used. It can take several years for these malignancies to develop.
- 17. What is the treatment for fibromatous or ossifying epulides?**

Conservative blade excision. The base can be treated with electrocautery or cryosurgery if it invades bone or if the lesion has recurred.
- 18. What is the most common primary neoplasm of the tonsils in dogs?**

Squamous cell carcinoma.
- 19. What is the treatment for tonsillar squamous cell carcinoma?**
 - Tonsillectomy is rarely curative because greater than 90% of cases develop metastases after tonsillectomy. Only 10% of animals survive for more than 1 year. Tonsillectomy remains a palliative treatment in most cases and should be performed bilaterally because of the high percentage of bilateral disease.
 - Radiation can control local disease in greater than 75% of cases, but systemic disease remains the problem.
 - Chemotherapy provides limited success.

20. What are the most common lingual tumors in dogs?

Squamous cell carcinoma, followed by granular cell myoblastoma, melanoma, mast cell, and fibrosarcoma.

21. Is squamous cell carcinoma of the tongue more likely to metastasize than gingival squamous cell carcinoma?

Yes.

22. What percentage of the tongue can be removed for rostrally located tumors?

40-60%. It has been recently reported that dogs can adapt and be able to drink and eat following a complete (100%) glossectomy.

23. What is the treatment and prognosis for lingual granular myoblastoma?

The treatment is surgical resection, and the prognosis is good. The surgery requires only conservative, close margins and is often curative (in >80% of cases). Local recurrence can be treated by surgical resection again.

24. What is the treatment for viral papillomatosis?

None in the majority of patients. Most patients undergo spontaneous regression of the disease within 4-8 weeks.

25. What is the treatment for oral squamous cell carcinoma in cats?

There is no effective treatment at this time. Surgical excision followed by radiation therapy may offer the best option. Local control of this disease remains challenging because the tumor is locally invasive. One-year survival rarely exceeds 10% in the cat.

BIBLIOGRAPHY

1. Berg J: Principles of oncologic orofacial surgery. Clin Tech Sm Anim Pract 13:38-41, 1998.
2. Dhaliwal RS: Oral tumors in dogs and cats. Comp Contin Educ Prac Vet 20:1011-1020, 1998.
3. Dvorak LD: Major glossectomy in dogs. Proc ACVS Annual Conf, San Diego, 2002, p 6.
4. Morrison WB: Cancers of the head and neck. In Morrison WB, editor: *Cancer in dogs and cats*, Baltimore, 1998, Williams & Wilkins, pp 511-519.
5. Withrow SJ: Tumors of the gastrointestinal system: A. Cancer of the oral cavity. In Withrow SJ, MacEwen EG, editors: *Small animal clinical veterinary oncology*, ed 3, Philadelphia, 2001, W.B. Saunders, pp 305-317.

101. CUTANEOUS AND SUBCUTANEOUS TUMORS

Bernard Séguin, D.V.M., M.S., Dip A.C.V.S.

1. List the three classes of cutaneous and subcutaneous tumors based on cytology.

1. Epithelial
2. Mesenchymal
3. Round cell or discrete cell

2. What is the basis for this classification?

The tissue of origin as well as certain cytologic features.

3. Should a fine-needle aspirate be performed on cutaneous and subcutaneous masses?

Always. Although a fine-needle aspirate may not be able to identify an epithelial or mesenchymal tumor, it can usually identify round cell tumors.

4. What are the round cell tumors?

- Lymphoma
- Plasma cell tumor
- Histiocytoma
- Mast cell tumor
- Transmissible venereal tumor
- Melanoma

5. What if the fine-needle aspirate is nondiagnostic?

Biopsy is the next procedure. The biopsy can be excisional or incisional. The decision to perform one over the other depends on whether the results of the biopsy would change the therapeutic plan.

6. What else should be performed in the diagnostic evaluation before definitive treatment?

If the tumor is known or suspected to be malignant, the patient needs to be evaluated for metastases (radiography or ultrasound) and overall health (hematology and chemistry profiles).

7. List the tumors of epithelial origin.

- Basal cell tumor
- Sweat-gland tumors
- Trichoepithelioma
- Pilomatricoma
- Squamous cell carcinoma
- Papillomas
- Sebaceous-gland tumor
- Perianal-gland tumor
- Anal-sac adenocarcinoma

8. What are the tumors of mesenchymal origin?

- Soft tissue sarcomas
- Lipomas
- Hemangiomas/hemangiosarcomas

9. As a general rule, what is the treatment of choice for cutaneous and subcutaneous tumors?

Surgical excision.

10. Define actinic keratosis.

A condition induced by solar radiation that occurs frequently in poorly haired, pale-skin areas, such as the nose and the pinnae. It is not a neoplastic disease but can progress to become squamous cell carcinoma. It is not possible to tell the two conditions apart grossly; a biopsy is required. Because the potential exists for actinic keratosis lesions to progress into squamous cell carcinoma, surgical excision or cryosurgery is recommended.

11. What is squamous cell carcinoma in situ?

A superficial cluster of neoplastic keratinocytes confined to the epidermis, hair follicles, or both. It may invade the basement membrane and dermis to become invasive squamous cell carcinoma with the potential for local invasion and distant metastasis.

12. What are hepatoid tumors?

Tumors arising from the perianal glands, which are modified sebaceous glands. Most tumors are located in the perineum, but 10% are at other locations, such as the base of the tail or abdomen. Most are adenomas, but adenocarcinomas are possible.

13. Discuss the treatment for perianal adenomas.

Because most dogs affected by these tumors are intact males, castration is the treatment of choice. Estrogen therapy is also effective, but the risk of myelosuppression prohibits its use. Ninety-five percent of adenomas regress after castration.

If the tumor is large or in female dogs, surgical excision is necessary. Adenocarcinomas of perianal glands do not regress after castration and need to be surgically excised.

The role of radiation therapy and chemotherapy when margins are dirty after surgical excision, or when metastases are present, remains questionable.

14. Describe anal-sac tumors.

Anal-sac adenocarcinoma is the most common tumor of the anal sac. Adenocarcinomas arise from apocrine glands in the anal sac. Some studies have reported these tumors being more prevalent in female dogs, while others have failed to show a gender predilection.

15. What is the most common paraneoplastic syndrome associated with anal-sac adenocarcinoma?

Hypercalcemia. The pathogenesis involves the tumor producing parathyroid hormone-related protein.

16. Describe the biologic behavior of cutaneous melanomas in dogs.

Cutaneous melanomas can be benign or malignant (>85% are benign). This distinction may be hard to make because some crossover occurs in biologic behavior. Mitotic index seems to be a good predictor of biologic behavior. Malignant melanomas can metastasize in >50% of patients, preferentially to the regional lymph nodes and lungs.

17. What are the tumors of the digits in dogs?

- The most common is squamous cell carcinoma. It is locally invasive and can metastasize.
- The second most common is malignant melanoma. It is less likely to have local bony lysis on radiographs than squamous cell carcinoma, but more likely to metastasize.
- The third most common is mast cell tumor.

18. What is the treatment for tumors of the digits?

Amputation is the treatment of choice for all three. Adjuvant chemotherapy is indicated for malignant melanoma, but its benefit is questionable. Adjuvant chemotherapy for mast cell tumor is indicated depending on the grade and stage of the disease.

19. Describe the biologic behavior of histiocytomas.

Histiocytomas generally occur in young dogs 1 to 2 years of age. It is a benign tumor arising from the monocyte-macrophage cell line. Most spontaneously regress within weeks to 4 months.

20. How are histiocytomas treated?

If histiocytomas are not causing any problems, no treatment is the best approach at first. If they become ulcerated or self-trauma occurs, they are surgically removed. Topical and systemic corticosteroids have been reported to cause regression of multiple lesions.

21. What is the most significant prognostic factor for cutaneous/subcutaneous mast cell tumors in dogs?

The grade, which can only be determined with histopathology. There are two schemas in veterinary medicine. The most commonly used is the Pathaik grading, where grade I is most benign and grade III is most malignant in biologic behavior.

CONTROVERSIES

22. How are mast cell tumors staged, and what is the significance of the staging scheme?

Mast cell tumors preferentially metastasize to the regional lymph nodes, the spleen, the liver, and the bone marrow. They rarely metastasize to the lungs. Staging involves looking for disease in these areas by aspirating regional lymph nodes, performing ultrasound of the abdomen, aspirating the spleen and liver, and performing a bone-marrow aspirate. A buffy coat examination can also be performed, but most agree that the bone-marrow aspirate is more sensitive. Controversy arises when mast cells are seen in the spleen or liver or when mastocytemia is present. Normal dogs can have mast cells in the spleen or liver, and a report has shown that dogs with mastocytemia are more likely to have a disease other than mast cell tumor. In an animal that is presented with a mast cell tumor on the skin, does finding mastocytemia or mast cells in the spleen or liver mean that the tumor has metastasized?

23. What is the best treatment for a cutaneous/subcutaneous grade II mast cell tumor in the dog?

Surgical excision with wide margins (2-3 cm) is the treatment of choice. However when a complete excision is not possible, providing adjuvant radiation therapy has been shown to be very effective. The controversy arises when a grade II mast cell tumor has been removed with “clean by close” margins. The question is to provide an additional treatment, such as additional surgery with wider margins or radiation therapy, or do nothing.

BIBLIOGRAPHY

1. Thomas RC, Fox LE: Tumors of the skin and subcutis aggressive cancer surgery and aftercare. In Morrison WB, editor: *Cancer in dogs and cats*, Baltimore, 1998, Williams & Wilkins, pp 489-510.
2. Vail DM, Withrow SJ: Tumors of the skin and subcutaneous tissues. In Withrow SJ, MacEwen EG, editors: *Small animal clinical oncology*, ed 3, Philadelphia, 2001, W.B. Saunders, pp 233-260.

Section VI

Oral Surgery

102. EXODONTIA

Sandra Manfra Maretti, M.A., D.V.M., Dip. A.C.V.S., Dip. A.V.D.C.

1. What is exodontia?

The portion of dentistry that deals with the extraction of teeth.

2. What is the most common indication for exodontia in dogs and cats?

- In dogs—advanced periodontal disease
- In cats—odontoclastic resorptive lesions

3. List other indications for exodontia in dogs and cats.

- Overly retained deciduous teeth
- Supernumerary teeth
- Dental crowding
- Fractured teeth with pulpal exposure (owners decline endodontic therapy)
- Teeth with fractured roots
- Teeth with severe dental caries
- Maloccluded teeth causing tissue trauma in which owners decline alternative therapy

4. Name three extraction techniques commonly used in dogs and cats.

1. Simple (small, single-rooted teeth affected by periodontal disease)
2. Multirooted (tooth sectioned into single-rooted segments)
3. Complicated or surgical extraction (canine, mandibular first molar, maxillary fourth premolar)

5. List important steps of a surgical extraction.

1. Creation of a mucoperiosteal flap
2. Location of the furcation and sectioning of a multirooted tooth
3. Removal of buccal alveolar bone as needed
4. Elevation and extraction of segments
5. Performance of an alveoloplasty
6. Curettage and flushing of the alveolus and flap
7. Repositioning and closure of the mucoperiosteal flap

6. How can tension on a mucoperiosteal flap be relieved before closure?

Tension on a mucoperiosteal flap when closing a surgical extraction site or an oronasal fistula repair can be prevented by incising the innermost layer of the flap, the inelastic periosteum, at the apical portion of the flap.

7. When performing a mucoperiosteal flap for the surgical extraction of the maxillary fourth premolar, what structures should be carefully avoided?

When making the mesial (rostral) portion of the incision, the infraorbital artery, vein, and nerve should be avoided as they exit the infraorbital canal immediately rostral to the periapical bone of the mesiobuccal root of the maxillary fourth premolar.

When making the distal (caudal) part of the incision, the parotid and zygomatic salivary duct papillae should be visualized and avoided.

8. What factors may lead to failures in extraction?

- Ankylosis
- Supernumerary roots
- Abnormal direction of the roots
- Hypercementosis with bulbous swelling on the apical portion of the root

In addition, if the operator is elevating against the bone or the tooth itself, no progress can be made.

9. How can extraction failures be avoided?

- Dental radiography
- Conversion to a surgical extraction

10. How should a case be treated when ankylosis is documented radiographically (absence of periodontal ligament space)?

- Call the client and raise your estimate.
- Find a comfortable chair, complete the extraction using a surgical extraction technique, and cancel the next two to eight appointments, depending on how many teeth are ankylosed and require extraction.
- Have your associate complete the extraction while you go out for a long lunch.

11. Discuss two approaches for surgical extraction of mandibular canine teeth.

The labial approach uses a mucoperiosteal flap located on the labial aspect of the tooth, whereas a lingual approach uses a lingually located flap. Equal amounts of alveolar bone are present labially and lingually so that there is no advantage of one technique over the other with regard to bone removal. The mental artery, vein, and nerve exit through the mental foramen located near the labial aspect of the apex of this tooth. A lingual approach avoids potential damage to these structures.

12. What factors aid in the localization of broken root tips during exodontia?

- Adequate lighting
- Magnification
- Dental radiographs
- Conversion to a surgical extraction technique

13. What distinguishing characteristics can be used to differentiate fractured root tips from surrounding alveolar bone?

- Color: The root tip is white and the bone is off-white.
- Blood: The hard tissue of the tooth does not bleed, whereas the bone does.
- Tissue density: The root tip is hard and cannot be penetrated with the tip of a dental explorer; the bone is softer and can be penetrated with an explorer tip.

14. Once a fractured root tip is localized, how can it be removed?

Once the root is visualized and the periodontal space is located around the root, the dental elevator is inserted into this space and advanced apically around the retained fractured root tip. If necessary, the root can be retrieved using a surgical extraction technique.

15. What ophthalmic complications may be associated with dental extractions?

- Penetration of the retrobulbar space with the potential for bacterial inoculation
- Laceration of periorbital vessels
- Perforation of the globe, including laceration of the retina or lens
- Postoperative corneal ulcers (may occur if the eyes are not adequately lubricated intraoperatively or the cornea is inadvertently abraded during the dental procedure)

16. How can ophthalmic complications be prevented?

Use of a short finger stop (index finger positioned near the elevator tip) when extracting the maxillary fourth premolars and the first and second molars

17. What factors predispose exodontia to ophthalmic complications?

- Periodontal or endodontic disease of the maxillary fourth premolars, first and second molars may increase the risk of ophthalmic complications because the periapical bone can be compromised.
- Brachycephalic breed dogs and cats have a shallow orbit, which is in close approximation to the maxillary fourth premolars and molars, thus increasing the risk of ophthalmic complications in these animals.

BIBLIOGRAPHY

1. Manfra Marretta S: Dentistry and diseases of the oropharynx. In Birchard S, Sherding R, editors: *Saunders manual of small animal practice*, ed 2, Philadelphia, 2000, W.B. Saunders, pp 702-725.
2. Smith MM: Lingual approach for surgical extraction of the mandibular canine tooth in dogs and cats. *J Am Anim Hosp Assoc* 32:359-364, 1996.
3. Ramsey DT, Manfra Marretta S, Hamor RE, et al: Ophthalmic manifestations and complications of dental disease in dogs and cats. *J Am Anim Hosp Assoc* 32:215-224, 1996.

103. PALATAL DEFECTS

Sandra Manfra Marretta, M.A., D.V.M., Dip. A.C.V.S., Dip. A.V.D.C.

1. Name two basic categories of congenital palatal defects and their location.

- Cleft hard palate—fissure along the midline of the hard palate usually extending from the incisive papilla to the caudal edge of the hard palate
- Cleft soft palate—fissure usually along the midline of the soft palate usually extending from the caudal edge of the hard palate to the caudal edge of the soft palate

2. What relationship exists between hard and soft palate defects?

Although soft palate defects may occur when hard palate defects are absent, they are more frequently identified when hard palate defects are present.

3. What are the causes of congenital palatal defects?

- The two palatine shelves fail to fuse during fetal development.
- Incomplete closure of the palate is attributed to:
 - Inherited (recessive or irregular dominant, polygenic traits) factors
 - Nutritional factors
 - Hormonal factors (steroids)

Mechanical factors (in utero trauma)

Toxic (viral) factors

4. What are the two basic techniques used for the repair of congenital hard palate defects?

1. The epithelial margins of the defect are removed with apposition of the edges of the defect after the creation of bilateral releasing incisions along the upper dental arch.
2. Overlapping-flap technique: A large mucoperiosteal flap is created unilaterally along the dental arch and hinged at the edge of the palatal defect. It is placed beneath the other edge of the defect through a mucoperiosteal flap raised from the edge of the defect and held in place with vest-over-pants sutures.

5. List three reasons why the overlapping-flap technique is preferred.

1. Less tension on the suture line
2. Suture line not located directly over the defect
3. Larger area of opposing connective tissue resulting in a stronger scar

6. Briefly describe the technique for closing midline soft palate defects.

Incisions are made along the medial margin on each side of the palatal cleft. The palatal tissue is divided into dorsal and ventral components. The two dorsal flaps are apposed and the two ventral flaps are apposed until the soft palate edge reaches the midpoint or caudal end of the tonsils and touches the tip of the epiglottis.

7. List the causes of acquired palatal defects.

- Dental disease
- Blunt head trauma
- Bite wounds
- Electrical burns
- Gunshot wounds
- Foreign body penetration
- Pressure necrosis
- Iatrogenic (post-maxillectomy procedures, post-radiation therapy)

8. Where are acquired palatal defects located?

Defects secondary to dental disease are located in the region of the dental arch, whereas defects secondary to other agents may be located anywhere in the hard palate. Rarely, acquired palatal defects may be located in the soft palate.

9. What clinical signs are associated with palatal defects?

- Sneezing
- Chronic unilateral or bilateral mucopurulent nasal discharge

10. When should traumatically acquired palatal defects be repaired?

Acquired palatal defects are not life-threatening lesions. The acute inflammatory reaction and the overall clinical status of the patient with acute trauma should be managed before surgical intervention of palatal defects.

11. What are the guidelines for successful palatal reconstruction?

- Treat only symptomatic animals.
- Choose the appropriate procedure based on location of the defect.
- Make flaps as large as possible.
- Suture cut edges together, not intact epithelial edges.

- Use two-layer closure when possible.
- Do not locate an incision over the defect, if possible.
- Maintain blood supply to the flap.
- Control hemorrhage with firm pressure, and avoid use of electrocautery.
- Avoid tension on suture lines.

12. List the various surgical techniques that can be used to repair acquired palatal defects.

- Buccal flaps
- Rotation flaps
- Advancement flaps
- Tongue flaps
- Split palatal U-flaps
- Island palatal flap

13. What are the indications for use of buccal flaps?

Closure of:

- Oronasal and oroantral fistulas
- Maxillectomy and mandibulectomy procedures
- Peripherally located palatal defects

14. What inelastic structure located in the mucoperiosteal flap, if not incised, may result in tension across the incision line and dehiscence of the flap?

Periosteal layer of the mucoperiosteal flap.

15. What are the indications for use of rotation flaps?

Closure of small circular defects (especially defects located lateral to the midline).

16. What are the indications for advancement flaps?

Closure of wide defects of the caudal hard palate.

17. When are split palatal U-flaps recommended?

To repair acquired hard palatal defects located in the caudal hard palate. The edges of the palatal defect are debrided and a large U-shaped flap is created rostral to the defect. The major palatine arteries are preserved during the creation of the U-flap. The U-flap is divided on the midline. One side of the U-flap is rotated 90° into the defect and sutured in place. The second side of the U-flap is rotated 90° and sutured to the previously rotated flap.

18. What is an island palatal flap?

A palatal flap based on the incorporation of the major palatine artery with complete separation of the flap from the surrounding palatal mucoperiosteal tissues; the flap is an island of tissue that can be freely rotated around the major palatine artery.

19. What occurs postoperatively at the site on the palate from which mucoperiosteal flaps are harvested?

The harvest site appears as denuded palatal bone. Within 2 to 3 weeks, this site is filled with granulation tissue, which is covered with epithelium in 4 to 8 weeks.

20. The ventral approach to the nasal cavity or nasopharynx involves the creation of a midline palatal incision and, possibly, removal of midline palatal bone. What are the indications for this infrequently used surgical approach?

- Removal of nonendoscopically retrievable, ventral nasal foreign bodies
- Biopsy and removal of ventral nasal tumors (previous nondiagnostic biopsy techniques)

- Surgery for nasopharyngeal stenosis in cats
- Surgery for choanal atresia

CONTROVERSIES

21. Discuss the most appropriate treatment for hypoplasia or congenital absence of the soft palate.

Various recommendations have been made ranging from surgical correction to euthanasia. Surgical correction of this condition involves bilateral overlapping buccal mucosal flaps based at the palatoglossal arches with the mucosal surface of flaps forming the caudal nasopharynx and oropharynx. Surgical intervention, however, does not resolve the clinical signs associated with this condition. Persistent clinical signs include sneezing, mucopurulent nasal discharge, and chronic rhinitis. These clinical signs persist because the newly created soft palate lacks appropriate neurologic function. Euthanasia has been recommended as the treatment of choice for this condition because of the poor prognosis even with surgical correction. This condition has been successfully managed long-term with conservative medical management. Conservative treatment includes feeding from an elevated platform, drinking from a water bottle, and treatment of intermittent rhinitis with antibiotics.

22. What is the clinical indication for the use of tongue flaps, and how successful is this procedure?

Treatment of large rostral palatal defects. This technique has a high incidence of dehiscence, and alternative techniques are recommended whenever possible.

BIBLIOGRAPHY

1. Harvey CE, Emily PP: Oral surgery. In Harvey CE, Emily PP, editors: *Small animal dentistry*, St. Louis, 1993, Mosby, pp 312-377.
2. Hedlund CS: Congenital and acquired oronasal fistulas. In Fossum TW, editor: *Small animal surgery*, ed 2, St Louis, 2002, Mosby, pp 285-297.
3. Manfra Marretta S: Maxillofacial surgery. *Vet Clin North Am Sm Anim Pract* 28:1285-1296, 1998.
4. Nefen S, Sager S: Use of buccal mucosal flaps for the correction of congenital soft palate defects in three dogs. *Vet Surg* 27:358-363, 1998.
5. Smith MM: Island palatal mucoperiosteal flap for repair of oronasal fistula in a dog. *J Vet Dent* 2001 18:127-129.

Section VII

Veterinary Surgery as a Specialty

104. ACADEMIC VERSUS PRIVATE PRACTICE

Joseph Harari, M.S., D.V.M., Dip. A.C.V.S.

Mark B. Parchman, D.V.M., Dip. A.C.V.S.

1. What are some of the major trends of the past 10 years in the development of small animal surgery as a specialty field?

- Increasing residency training applications
- Increasing number of women in the field
- Increasing numbers of private practice positions
- Increasing movement of faculty surgeons away from academia and into private practice

2. Why do surgeons leave academia?

Perceived and real financial rewards in the private sector along with professional and personal independence. Academia lacks respect and understanding of clinical specialists compared with researchers. In the real world, the reverse situation exists; surgeons choose the path of least resistance.

3. Is this a bad situation?

No. Positive market forces reward surgeons (specialists) for their training and competence. Society, including animals, benefits from an ample supply of sophisticated veterinary surgical care. Academic surgeons (as well as other specialists) will be recruited and retained at a higher value than before as university administrators receive the wake-up call of competition.

4. What are the benefits of a surgical position in academia?

- Intellectual stimulation and prestige of a university environment
- Reduced influence of finances on salary, case management, and work schedule
- Off-clinic time devoted to personal development, research, and teaching
- Guaranteed salary, health and retirement benefits
- Academic rewards for teaching students and training young surgeons
- Ability to focus on and refine a narrow field of interest
- Ability to rise administratively and effect positive changes based on clinical experiences
- Intraoperative assistance from students and trainees
- Access to a university library system and multimedia offices
- Protection from lawsuits based on the corporate powers of the university

5. List the disadvantages of a surgical position in academia.

- Inefficient, nonclinical, bureaucratic system
- Reduced salaries compared with the private sector
- Unpredictable rewards system
- Burdensome team approach for case management, negatively affected, at times, by academic specialists with little practical experience and large egos
- Rural geographic location of academic institutions

6. List some advantages of a private practice position.

- Increased, direct, and controllable financial rewards
- Professional and personal freedoms not encumbered by university policies
- Increased efficiency, quality, and quantity of case management
- Desirable geographic locations
- Ability to establish a collegial multispecialty group

7. List some disadvantages of a private surgical practice.

- Lack of time for personal and professional development
- Persistent financial pressure to complete cases
- Variable technical assistance
- Inconsistent interaction with other specialists for intellectual stimulation
- Reduced access to a university library system and multimedia centers

8. Is there a middle ground between academic and private surgical practices in terms of advantages and disadvantages?

Yes. Established and well-known clinical centers, such as Angell Memorial in Boston and the Animal Medical Center in New York City. These centers provide high-case exposure in a frenetic, quasiintellectual environment contained in a unique (nonacademic) bureaucratic system. More recently, specialists are forming multiperson, group practices with advanced services, comparable and sometimes superior to universities, available in large, affluent metropolitan regions.

9. Why should prospective surgeons seek training in a university setting?

ADVANTAGES	DISADVANTAGES
Intellectual environment	Inefficient bureaucracy
Faculty diversity for training	Faculty with little practice or stagnant university experiences
Introduction to writing, research, and teaching	Low salary for long work schedule, including emergencies
Financial support for continuing-education programs	Unyielding hierarchical structure
Time off for personal development	Academic interest (classes, laboratories) conflict with clinical interests
University prestige	
Access to library and multimedia centers	

10. Why should prospective surgeons seek training in a private referral setting?

ADVANTAGES	DISADVANTAGES
Efficient case management	Lack of faculty diversity
High surgical caseload	Mediocre ancillary training in anesthesia, medicine, and pathology
Future job security (regionally)	Reduced time off for professional development

11. What types of academic positions are available for surgeons?

- Instructorships or fellowships following a residency
- Clinical (nontenured), renewable faculty positions
- Tenure-track (assistant, associate, and full professor) positions
- Temporary or visiting (non-tenure track, assistant, associate, and full professor) faculty positions

12. What type of positions are available in a fixed or mobile private practice?

Owner or employee (with an option to buy in) in:

- Solo venture
- Small or large group containing other specialists
- General practice

13. What types of private practices have become popular nationwide during the past 5 years?

A mobile practice delivering surgical care to individual general practices or emergency centers; and multispecialty centers combined with an intensive care or emergency facility.

14. What is the future of small animal surgery as a specialty field?

Brighter than ever; diverse employment opportunities are available around the world with increasing salaries in referral practice, academia, and industry.

Employment Percentage of Surgeons

YEAR	ACADEMIA	PRACTICE	INDUSTRY
1980	65	32	1
1985	61	33	0
1990	60	30	5
1995	52	41	2
2000	41	51	2
2002	37	59	2

Source: ACVS office, Bethesda, MD

105. SURGEONS IN INDUSTRY

Lynetta J. Freeman, D.V.M., M.S., Dip. A.C.V.S.

1. How many veterinary surgeons are employed in industrial positions?

According to information from the American College of Veterinary Surgeons, about 15 (2%) of the ACVS diplomates are employed in industry.

2. Why consider a position in industry?

- Opportunity to learn new skills
- Potential to work on projects with a unique and far-reaching impact on animal and human health

- Better research funding
- Better opportunities for advancement

3. How does one find out about positions in industry?

- Advertisements in professional journals
- Professional employment recruiters
- Employment opportunities posted on company Internet sites
- Networking with industry veterinarians

4. Why do firms hire veterinary surgeons?

Medical device manufacturers evaluate the safety and efficacy of new devices and procedures in animals to meet FDA regulatory requirements before they are used in human surgery. Veterinary surgeons use their surgical skills to perform the procedure using a medical device on an animal, as it would be performed in a human operating room. Veterinary surgeons participate in designing the preclinical (animal) test protocols, conducting the studies, and reporting the results. They ensure the minimum number of animals are used; alternatives to animals have been evaluated and the highest standards of animal care are provided, as specified by the Animal Welfare Act.

5. In addition to surgical skills, what other credentials are required?

Most positions in industry require previous **research experience**. From previous experience, one knows that the first step in conducting a research protocol is to design a small pilot study, develop the procedures, and refine the test methods. Following this, a larger study with statistical endpoints (such as the degree of postoperative adhesions) would be performed.

Managerial experience helps prepare one for a position in industry. Ultimately, the industry veterinarian will play a leadership role within the team or work group. Veterinarians share or assume the responsibility for employee supervision and personal development on a long-term basis.

Individuals having a high level of **analytical, communication, and interpersonal skills** are successful in industry. Analytical skills are important because the industrial environment changes rapidly in response to competitive pressures and the global environment. Communication and interpersonal skills are essential because nearly all departments in industry seek to function as high-performance teams.

6. What factors influence job satisfaction for veterinary surgeons in industry?

- Being an influential participant in establishing the standard of care in medicine and surgery
- Seeing ideas go from bench-top to affecting animal and human health
- Developing cross-functional relationships with other professionals
- Interactions with physicians and scientists
- Focus and resources that enable one to move quickly with research
- Compensation and benefits

7. What are the duties and responsibilities of veterinary surgeons in industry?

- Design, conduct, and report studies to evaluate devices, pharmaceutical agents, or surgical procedures
- Validate product safety and efficacy for regulatory submissions
- Develop and implement research and technology strategies to supply technology for new products and product improvements, and to support claims about existing products
- Synthesize commercial, clinical, and technical inputs to contribute to business decisions
- Provide strategic planning and scientific leadership
- Business unit management
- People development

8. How is performance determined and measured?

The corporate vision, mission, and strategic plan drive departmental or work-group goals. With input and guidance from the supervisor, associates develop a list of personal objectives, consistent with the goals of the corporation. Employees then work with their supervisors to define what level of performance is expected, above expected, and outstanding for each stated objective.

9. How do salary and benefits in industry compare to those in private practice and academia?

Veterinarians in industry usually receive higher salaries than do those working in academic or private practice positions.

The following table lists the starting salaries and mean professional income for private practice, academic, and government and industry veterinarians.

Salaries for Veterinarians		
	MEAN STARTING SALARY FOR NEW GRADUATE VETERINARIANS IN 1998	MEAN PROFESSIONAL INCOME (1997)
Private practice	\$36,724	\$65,844
Academic position	\$17,500	\$75,984
Government and military	\$43,533	\$68,153
Industry	Insufficient data	\$109,941

According to the 1997 Compensation Survey by the American Association of Industrial Veterinarians, the mean salary (including bonuses) was \$105,664. This salary was associated with a management position (for at least 5 years), in industry for at least 10 years with at least 5 years in the present job. Post-DVM training or board certification, the geographical area, and the nature of the employer (e.g., whether a human pharmaceutical or device company or an animal health company) may influence salaries.

The AVMA reported the 1999 salaries for veterinarians by the number of hours worked. Table 105-2 lists the mean annual income by hours worked per week:

	INDUSTRY	COLLEGE OR UNIVERSITY	SMALL-ANIMAL EXCLUSIVE PRACTICE OWNER	LARGE-ANIMAL EXCLUSIVE PRACTICE OWNER
30–45 hours	\$100,254	\$73,000	\$100,999	\$95,005
46–59 hours	\$111,502	\$79,237	\$116,355	\$88,825
> 60 hours	\$122,378	\$76,451	\$104,884	\$95,097

In 1999, a salary survey of laboratory animal veterinarians reported the total gross professional salary as \$99,095 from the primary employer, with nearly half reporting secondary sources of professional income averaging \$15,006 from a secondary income source.

10. Do salaries increase with time in grade and increased responsibility?

Yes. According to data from the AVMA, salaries from 1995 to 1997 increased 14% for individuals in private practice, 19% for those holding university positions, and 17% for industry veterinarians. Salary growth in military and public health positions was consistent, tied to cost of living and performance measures, and increased 4.3%.

11. What benefits are offered?

Most companies offer paid vacation time and may pay for professional liability, life, health, and disability insurance. Individuals may participate in retirement programs with the company matching individual contributions up to a certain level. Some firms furnish a company car. Firms provide educational assistance by paying for attendance at professional meetings, professional dues and subscriptions, and tuition for continuing education. Industry positions may allow veterinarians to participate in bonus and stock options, new product royalties, profit sharing, or company stock purchase programs.

12. What are potentially negative aspects of working in industry?

- Need for expanded awareness of the capabilities of veterinary surgeons
- Potentially political environment

13. What are potential career paths for veterinary surgeons in industry?

Most companies recognize that technical leadership is critical to long-term viability of the firm and offer two career ladders—**technical** and **managerial**. The dual path offers scientists the opportunity to develop their technical knowledge and skills, to contribute innovative ideas for products that become commercialized, and to devote a portion of their time to pursuing personal research interests. Senior technical staff is expected to serve as role models and mentors for young scientists.

Managerial positions include team leaders, managers, directors, and vice-presidents. The team leader is responsible for a group of 10-12 people directed toward a specific goal, such as developing a product for market introduction in 12 months. Managers oversee a department that may include diverse work areas. Directors usually oversee four to five team leaders or managers. Vice presidents oversee a group of directors.

14. What are future roles for veterinary surgeons in industry?

Because of the broad training offered in the professional curriculum and the skills developed either on the job or prior to entering industry, veterinarians are well suited to assume increasing levels of responsibility. Veterinarians may play an important role in any field in which problem solving and influence management are key success factors, such as:

- Clinical trial design and management
- Regulatory affairs and compliances
- Applied research and development
- Marketing/business development
- Sales
- Leadership roles

BIBLIOGRAPHY

1. American Associate of Industrial Veterinarians: 1997 compensation survey, 1998.
2. AVMA Centers for Information Management: Employment, starting salaries, and educational indebtedness of 1998 graduates of U.S. veterinary medical colleges. *J Am Vet Med Assoc* 214:488-490, 1999.
3. Wise JK, Gonzalex ML: Veterinary income per hour, 1999. *J Am Vet Med Assoc* 220:1157-1158, 2002.
4. Weigler BJ, Slattum MM: Multivariable regression analysis and other findings from the 1999 joint ASLAP/ACLAM economic survey of laboratory animal veterinarians. *Contemp Top Lab Anim Sci* 40:9-13, 2001.
5. AVMA Centers for Information Management: 1997 Income of U.S. Veterinarians. *J Am Vet Med Assoc* 214:1489-1491, 1999.
6. Brown JP, Silverman JD: The current and future market for veterinarians and veterinary medical services in the United States: Executive summary, May 1999. *J Am Vet Med Assoc* 215:161-183, 1999.
7. Gehrke BC, et al. AVMA Center for Information Management: Veterinary human capital—knowledge, skills, and abilities that enhance employment opportunities outside private practice. *J Am Vet Med Assoc* 214:1781-1784, 1998.

8. American College of Laboratory Animal Medicine: 1999 salary survey of laboratory animal veterinarians: <http://www.aclam.org/PDF/Report.pdf>.
9. American College of Veterinary Surgeons: About the ACVS: <http://www.acvs.org/about.html>.
10. Miller GY: Earnings, feminization, and consequences for the future of the veterinary profession. *J Am Vet Med Assoc* 213:340-344, 1998.
11. Oeller DS: Veterinary careers in the U.S. Public Health Service Commissioned Corps. *J Am Vet Med Assoc* 212:962-965, 1998.

INDEX

A

- Abdomen, minimally invasive surgery for, 50, 51, 52
- Abdominal cavity, 40
- Abdominal effusion, pancreatic adenocarcinoma and, 190
- Abscess, paraneural, 83
- Acanthomatous epulides, 389
- Acepromazine, overdose of, 16
- Acetabular fractures, 259, 260
- Achilles' tendon, 272, 329
- ACT, 40
- Actinic keratosis, 391
- Actinomyces, 340
- Addison's disease, 106
- Adenocarcinoma
 - salivary glands and, 86
 - treatment for, 86
- Adhesives, tissue, 45
- Adrenal cortex, 185
- Adrenal cortical tumors
 - diagnostic tests for, 187
 - mortality rate of, 189
 - prognosis of, 188-189
- Adrenal glands
 - blood supply to, 185
 - ferrets and, 186, 187
 - location of, 185
 - pheochromocytoma, 186
 - tumor types in, 185, 188-189
- Adrenal medulla, 185
- Adrenalectomy, 185
 - contraindications to, 188
 - metastasis and, 188
 - retroperitoneal approach in, 188
 - surgical technique for, 188
 - suture material and, 188
 - ventral midline approach in, 188
- Afghans, 113
- Agonist-antagonists, 22
 - α_2 -Agonists, 16
 - analgesia production by, 21
 - anticholinergic and, 16
 - cardiac dysrhythmias and, 15
- Allografts, 284
 - cortical, 285-286
 - complications with, 286
 - plate removal of, 286
 - Allografts (*continued*)
 - preservation for, 286
 - radiographic healing of, 286
 - success of, 286
 - material for, 286
 - sterilization of, 285
- Alovera, 36
- Alveolar-arterial gradient, 39
- Ameroid constrictor, 148, 149
- Amoxicillin, 10
- Anal sacs
 - anal glands v., 183
 - classifications of, 183
 - complications with, 184
 - differential diagnosis of, 183-184
 - function of, 183
 - pathophysiology of, 183
 - sacculotomy of, 184
 - signs of, 183
 - therapy for, 184
 - tumors of, 184, 392
- Analgesia
 - administration of, 21
 - α_2 -agonists production of, 21
 - classes of, 21
 - multimodal, 20
 - preemptive, 20
 - supplemental, 21
- Analgesic adjuncts, 21
- Anesthesia, 18
 - acepromazine overdose, 16
 - brachycephalic patient and, 88
 - cardiac dysrhythmias and, 15
 - diaphragmatic hernias and, 142
 - goals of, 15
 - hypercalcemia and, 107
 - hypercapnea, 16
 - hyperthyroidism and, 104
 - laryngeal paralysis of, 92
 - pheochromocytomas and, 187
 - portosystemic shunts and, 148
 - trachea and, 100, 101
- Anesthesia/analgesia epidural, 23, 24
- Animals
 - older v. younger, 6
 - pain and, 20
 - physical therapy for, 26

- Ankylosing spondylitis, 355
- Annulus fibrosus, 348
- Anomalous vessel, occlusion of, 148
- Anorchidism, 228
- Anorectic patient, 30
- Anticholinergic, 16
- Antisepsis, disinfection v., 7
- Aortic arch, right
- abnormalities of, 131
 - breed predilections of, 131
 - definition of, 131
 - long-term outcome of, 134
 - management of, 134
 - operative site of, 133f
 - postoperative care of, 134
- Aortic stenosis
- anatomic anomaly in, 129
 - death and, 129
 - diagnosis of, 129
 - dogs and, 128
 - history of, 129
 - incidence of, 128
 - management of, 129
 - physical examination findings in, 129
 - surgical treatments for, 129-130
 - treatment of, 129
- Apnea, propofol and, 16
- Apophyseal injuries, 266
- Apophysis, 267
- Arterial blood gas, analysis of, 38-39
- Arthritis, inflammatory chemical mediators of, 292
- Arthrodesis
- ankylosis and, 335
 - bone graft and, 335
 - complications with, 338
 - contraindications for, 338
 - fusion and, 335
 - joint fusion and, 338
 - joints and, 335
 - method selection in, 336
 - morbidity and, 338
 - outcome of, 338
 - rigid internal fixation for, 336
 - stabilization of, 336
- Arthroscopy
- advantages of, 54
 - arthroscope for, 61
 - complications of, 60
 - contraindications for, 60
 - disadvantages of, 54
 - equipment cost, 54, 56
 - fragmented coronoid process syndrome, 61
 - indications for, 54
- Arthroscopy (*continued*)
- joint diagnoses with, 54-55
 - joint fluid during, 56
 - portal sites, 56-59, 57f, 58f, 59f, 60f
 - positioning for, 60
 - postoperative recovery for, 60
 - power shaver, 56
 - procedure length of, 60
 - study of, 61
 - surgical procedures, 55-56
- Articular fractures, 246
- Arytenoid cartilage lateralization, 94, 95
- Asepsis, sterilization v., 8
- Aspergillus*, 354
- Aspirin, 24
- Atlantoaxial joint, 364
- Atrophic fracture, healing of, 278
- Atropine, 187
- Autogenous tissues, thoracic wall closure with, 118
- Axial flaps, 71, 72
- B**
- Back pain, acute, physical therapy for, 28
- Bacterial septicemia, 216
- Bacterial slime, 341
- Bacteroides*, 10, 340
- Bandages
- adherent, 34, 35f
 - application of, 36-37
 - biologic tissues as, 34
 - component of, 34
 - function of, 34
 - indications for, 34
 - intermediate layer, 36
 - nonadherent, 34, 35f
 - outer layer, 36
 - Robert Jones, 37
 - Schanz, 37
 - types of, 34
- Bardens test, 300
- Basset hounds, 198, 290, 309
- B-cell islet cell tumors, diagnosis of, 192
- Beagles, 126, 290
- Benign prostatic hyperplasia (BPH)
- concern of, 223
 - definition of, 223
 - diagnosis of, 223
 - treatment of, 223
- Benzopyrone compounds, mechanisms of, 114-115
- Bernese mountain dogs, 297
- Biceps sling, 303
- Bichon frise, 121, 206

- Bicipital tenosynovitis
 - causes, 327
 - signs of, 327
 - diagnosis of, 294, 327-328
 - prognosis of, 294
 - treatment of, 294, 328
- Bile peritonitis
 - prognostic factors of, 152
 - treatment for, 152
- Biliary tree
 - functions of, 150
 - repair of, 151
 - rupture of, 151
- Billroth, Theodore, 163
- Billroth I/II gastroenterostomy, 161, 162
- Biopsy
 - excisional, 379
 - guidelines of, 379-380
 - incisional, 379
- Bladder
 - cancer of, 209
 - chemotherapeutic options for, 210-211
 - chemotherapy and, 211
 - complications with, 210
 - hyperthermic therapy and, 211
 - immunotherapy and, 211
 - radiation and, 210, 211
 - resection of, 210
 - handling of, 202
 - reconstruction of, 210
 - suture material for, 202
- Bladder neoplasia. *See* Bladder
- Blastomyces dermatitidis*, 341
- Blood pressure, 40
- BMBT. *See* Buccal mucosal bleeding time
- BMP. *See* Bone morphogenic protein
- Bone grafts
 - arthrodesis and, 335
 - future options for, 287
 - indications for, 285
 - properties of, 283-284
 - types of, 283
- Bone healing
 - abdominal, 5
 - characteristics of, 4-5
- Bone morphogenic protein (BMP), 284
- Bone plate, 237
- Bone tumors
 - location of, 382
 - metastasis and, 382
 - treatment of, 382, 383
 - types of, 382
- Bones
 - developmental disorders of, 287
 - fracture of, 232, 234-235
- Border collie, 121
- Boston terrier, 87, 88, 126, 309
- Boxers, 87, 88, 128, 131
- BPH. *See* Benign prostatic hyperplasia
- Brachycardia, causes of, 19
- Brachycephalic syndrome
 - anesthesia and, 88
 - breeds with, 87
 - cats and, 90
 - components of, 87
 - definition of, 87
 - evaluation of, 88
 - laryngeal collapse and, 90
 - signs of, 87-88
- Brain tumors
 - diagnosis of, 375
 - hemiinattention, 375
 - hemineglect, 375
 - prognosis of, 376
 - removal of, 376
 - signs of, 375
 - surgical approach to, 376
 - treatment of, 375-376
 - types of, 375
- Branham reflex, 123
- Brinker, Wade, 292
- Brucella canis*, 225, 354
- Buccal mucosal bleeding time (BMBT), 40
- Bulldog, 87, 88, 290
- Bupivacaine, 23t
 - toxic doses of, 23
- Burke, John, 11
- Burn wounds, 36
 - bandaging of, 76
 - causes of, 74
 - classification of, 74
 - debridement for, 76
 - electrolyte monitoring after, 75
 - evaluation of, 77
 - fluid shifts after, 75
 - inhalation injury, 76
 - lower airways and lungs, 76
 - nutritional support and, 76
 - potassium and, 75
 - recognition of, 74-75
 - reconstruction of, 77
 - red blood cells and, 75
 - respiratory tract injury, 76
 - rule of nine, 74
 - sodium and, 75
 - systemic antibiotic therapy and, 76
 - thermal injury in, 74
 - treatment of, 75

C

- Calcaneouartal arthrodesis, 271
- Cancellous autograft
 - allograft v. autogenous, 284, 285
 - harvesting of, 284
 - storing of, 284
- Cancellous bone graft, properties of, 335
- Cancer. *See* Tumors; *specific type*
- Capillarity, 44
- Capital physis fractures
 - casts and, 264
 - cats and, 261
 - definition of, 261
 - dogs and, 261
 - femoral neck fractures and, 262
 - prognosis of, 262
 - repair of, 261
 - surgical approach to, 262
- Carcinoma. *See also specific type*
 - ectopic thyroid, 135
 - metastatic, 135
- Cardiovascular system, 39
- Carpal hyperextension, 255
- Carpal laxity sesamoids, 256
- Carprofen, 24
- Carpus
 - bones of, 255
 - definition of, 254
 - joint movement in, 254
 - ligamentous injury of, 255
 - shearing injury of, treatment of, 255
- Cartilage
 - healing of, 5
 - treatment of damaged, 5
- Cast
 - fiberglass, 37
 - plaster of Paris, 37
- Castellated laryngofissure, 94
- Castration, 224, 229, 231
- Catgut suture, 42
- Cats
 - arthroscopy and, 54
 - axial flap pattern in, 72
 - bladder cancer in, 209
 - blood pressure of, 40
 - brachycephalic breeds of, 87
 - brachycephalic syndrome and, 90
 - burn wounds and, 75
 - capital physis fractures and, 261
 - with chylothorax, 114
 - with chylous effusion, 115
 - cisterna chyli location on, 113
 - episioplasty and, 218
 - gastric neoplasia and, 161
- Cats (*continued*)
 - gastric outflow obstruction in, 160
 - humerus fractures and, 250
 - hyperthyroidism, 103, 104
 - hypocalcemia in, 108
 - laryngeal paralysis and, 92
 - lidocaine and, 23
 - mammary gland tumors and, 221
 - nephrolithiasis in, 198
 - opioid agonists and, 22
 - osteochondromatosis and, 289
 - osteomyelitis in, 346
 - otopharyngeal polyps, 79, 80
 - pancreatic malignant tumor in, 190
 - parathyroid glands and, 105
 - pericardial effusion in, 135
 - portosystemic shunts and, 147
 - propofol and, 18
 - prostate and, 229
 - pyometra, 216
 - splenic diseases of, 194
 - stenotic nares and, 89, 90
 - surgical bullae osteotomy, 79, 80
 - telezol and, 17
 - thyroid gland vascular supply in, 102
 - thyroid tumors and, 102-103
 - tracheal neoplastic disease in, 99
 - traction-avulsion, 79, 80
 - ureteral calculi and, 206
 - urethrostomy and, 213
 - urinary function preservation in, 214
 - urine output of, 40
 - vascular omental pedicle graft, 3
- Cauda equina (CE) syndrome, 370
- Caudad cruciate ligament, 321
- Cavalier King Charles spaniel, 121
- CE. *See* Cauda equina syndrome
- Cefazolin, 9, 10
- Central venous pressure, 39
- Cephalexin, 10
- Cerclage wire, 236, 237
- Cervical vertebral instability (CVI)
 - complications of, 359
 - definition of, 357
 - diagnosis of, 358
 - differential diagnosis of, 358
 - pathogenesis of, 357
 - postoperative care of, 359
 - prognosis of, 358-359
 - sings of, 357, 358
 - surgical treatment of, 358
- Charcot's triad, 151
- Chemodectoma/aortic body tumors, 135, 136
- Chihuahua, 126, 228

- Chlorhexidine diacetate solution, 10, 36
- Cholecystenterotomy, opening for, 151
- Cholecystitis, 150
- Charcot's triad and, 151
 - dogs and, 151
 - Escherichia*, 151
 - indication for, 151
 - Klebsiella*, 151
- Cholecystoduodenostomy, cholecystojejunostomy v., 152
- Cholecystojejunostomy, cholecystoduodenostomy v., 152
- Choleliths, canine, 150
- Chondrosarcoma, 118, 382
- prognosis of, 118
- Chyle, definition of, 112
- Chylothorax
- breed risk for, 113
 - cats and, 114
 - causes of, 113
 - conditions of, 113
 - diagnosis of, 114
 - dogs and, 114
 - idiopathic, 114, 115, 117
 - omentum and, 116
 - signs of, 114
 - Superglue and, 116
- Chylous effusion, 112
- characteristics of, 113
 - surgical approaches for, 115
- Cisplatin, 104, 210
- Cisterna chyli, 113
- Clam shell bandage, 70
- Clamp-on-plate, 267
- Claudication, 371
- Clavulanate, 10
- Clindamycin, 10
- Closed anesthesia, 18
- Clostridium*, 340
- Coagulation system, 40
- Coccidioides immitis*, 341
- Cocker spaniels, 126
- Coherent wavelength, 47
- Collagen, 2
- Collateral ligaments, components of, 269
- function of, 270
 - instability, 270
- Collimated wavelength, 47
- Colloid solution, shock and, 13, 14
- Colon
- anatomy of, 172
 - blood supply to, 172
 - function of, 172
 - megacolon. *See* Megacolon
 - nerve supply to, 172
- Colostomy, dogs and, 177
- Compartment syndrome, 334
- Congenital elbow luxation, 291
- prognosis of, 291
- Constipation, obstipation v., 173
- Constrictive pericarditis, 137
- Cortical bone grafts, properties of, 335
- Corticosteroids, shock and, 15
- Corynebacterium*, 340
- COX-2 inhibitors, osteoarthritis and, 345
- Coxa valga, 311
- Coxa vara, 311
- Coxofemoral joint, 305
- Cranial cruciate ligament (CrCL)
- band, 314
 - function of, 314
 - injuries, 314
 - insertion points of, 314
 - origin of, 314
 - repair of, 28
 - rupture of, 314-315
 - surgery on, 315
- Cranial tibial thrust (CrTT), 319
- Craniomandibular osteopathy, 288
- CrCL. *See* Cranial cruciate ligament
- Cricoaerytenoideus, 91
- Cricopharyngeal achalasia, 79
- CRTT. *See* Cranial tibial thrust
- Cruse, Peter, 11
- Cryptic infections, 341
- Cryptococcus neoformans*, 341
- Cryptorchidism, 227, 228
- Crystalloid, shock and, 13-14
- Curative surgery, 380-381
- Cutaneous tumors
- classification of, 390
 - fine-needle aspiration and, 391
- CVI. *See* Cervical vertebral instability
- Cyanoacrylates, 45
- Cyanosis, differential, 122
- Cyclophosphamide, 196, 211
- Cytoreductive surgery, 381
- D**
- Dachshund, 290, 309
- Dalmatians, 147, 198, 206
- Dehiscence, 4, 43
- factors of, 4
 - intestine and, 6
 - occurrence of, 4
 - sights of, 4
 - symptoms of, 4
 - treatments of, 4
- Demineralized bone matrix, 284-285

- Deracoxib, 24
- Desflurane, 18
- Devita pin, 307
- Diaphragmatic advancement, 118
- Diaphragmatic hernia. *See* Hernia, diaphragmatic
- Diaphyseal fractures, treatment of, 267
- Diethylstilbestrol, 202
- Diode, 45, 46f, 47
- Disc herniation
 - corticosteroids for, 352
 - myelography and, 350
 - neurologic dysfunction and, 348
 - nonsurgical treatment of, 352
 - radiographic findings of, 350
 - sings of, 349
 - sites for, 350
 - surgical procedures for, 351
 - therapy after, 352
 - thoracolumbar, 350
 - treatment of, 351
- Discospondylitis
 - definition of, 353
 - diagnostic tests for, 354-355
 - infection and, 354
 - radiographic signs of, 355
 - signs of, 353
 - sites of, 355
 - surgical treatment of, 356
 - treatment of, 355, 356
- Disinfection, antisepsis v., 7
- Doberman pinschers, 256
- Dogs
 - aortic stenosis and, 28
 - arthroscopy and, 54
 - axial flap pattern in, 72
 - bladder cancer in, 209
 - blood pressure of, 40
 - brachycephalic breeds of, 87
 - burn wounds and, 75
 - capital physis fractures and, 261
 - cholecystitis and, 151
 - choleliths in, 150
 - with chylothorax, 114
 - with chylous effusion, 115
 - cisterna chyli location on, 113
 - colostomy and, 177
 - digit tumors in, 392
 - functional skills in, 29
 - gastric dilatation-volvulus and, 152-153
 - gastric neoplasia and, 161
 - gastric outflow obstruction in, 160
 - gastrinoma and, 193
 - heart-based masses and, 138
 - humerus fractures and, 250
 - Dogs (*continued*)
 - hyperadrenocorticism in, 185
 - hyperparathyroidism, primary, 106
 - hyperparathyroidism and, 106
 - hypocalcemia in, 108
 - hypoplastic trachea and, 88
 - insulin-secreting islet cells and, 192
 - lateral bulla osteotomy, 82, 83
 - lidocaine and, 23
 - liver removal in, 145
 - menisci in, 324
 - mitral valve insufficiency and, 125
 - mucocoeles and, 86
 - neoplasms and, 111
 - nephrolithiasis in, 198
 - oropharyngeal injuries in, 80
 - osteochondromatosis and, 289
 - pancreatic malignant tumor in, 190
 - paraneural abscess in, 83
 - parathyroid gland and, 106
 - parathyroid gland tumor palpation in, 107
 - parathyroid glands and, 105
 - patent duct arteriosus and, 122
 - perineal urethrostomy in, 212
 - peritonitis and, 168
 - prescrotal urethrostomy in, 212
 - pulmonary lobectomy tissue removal in, 110
 - pulmonic stenosis and, 128
 - pythiosis and, 161
 - renal dysfunction in, 215
 - sight hounds, 17
 - skeletal developmental disease in, 287-288
 - splenic diseases of, 194
 - splenic neoplasia and, 195
 - spontaneous pneumothorax in, 112
 - telezol and, 17
 - thyroid gland vascular supply in, 102
 - thyroid tumors, 103
 - tonsillitis and, 80
 - tracheal neoplastic disease in, 99
 - ureteral calculi and, 206
 - urethral obstruction in, 211
 - urethrostomy and, 211
 - urine output of, 40
- Double-lumen tracheostomy tube, 97
- Doxorubicin, 104, 196, 211
- Drain, total ear ablation and, 83
- Dressings. *See also* Bandages
 - burns and, 36
 - topical, 36
- Ductus arteriosus. *See also* Patent duct arteriosus (PDA)
 - definition of, 120
 - patent, 120
 - shunt closure, 120

Durotomy, indication of, 352

Dysesthesia, 371

Dysphagia, 78

Dysplasia, 288

E

Ear canal

resection

complications of, 82

lateral, 81

vertical, 81, 82

total ablation, 81, 82, 83

tumors

benign, 82

inflammatory masses, 82

malignant, 82

Ear infection, lateral ear canal resection for, 81

ECG, 39

Ectopic thyroid carcinoma, 135

Ectopic ureters

bladder and, 202

cause of, 200, 201

definition of, 200

diagnosis of, 201

extraluminal, 200

gender and, 201

intraluminal, 200

laboratory evaluation of, 201

signs of, 201

surgical treatment of, 202

termination, 200

treatment of, 201

urinary incontinence and, 202

Ehmer sling, 37, 306

Elbow

arthroscopy and, 54-55

joint portals, 56-58, 57f

surgical procedures, 55

Elbow arthroscopy, role of, 298

Elbow dysplasia, 290

cause of, 296

definition of, 296

signs of, 296

UAP and, 296

Elbow incongruity, 298

Electrolytes, burn wounds and, 75

Elephant's foot callus, 278

Embryonic structures, parathyroid glands and, 105

Empty abdomen syndrome, 144

En bloc resection, 117

size of, 118

Endochondral ossification, 273-274

English bulldogs, 126, 206

English springer spaniel, 121

Enrofloxacin, 10

Enteral nutrition, 31

advantages/disadvantages of, 32

complications of, 33

Epidermal growth factor, 2

Epidural analgesia/anesthesia, 23

beneficial procedures for, 24

Episioplasty

cats and, 218

procedure for, 218

Episiotomy

definition of, 216

indications for, 216-217

Epithelial origin, tumors of, 391

Equipment

arthroscopy and, 54, 56

physical therapy clinic, 26-27

Escherichia coli, 9, 151, 214, 225, 340

Esmarch bandage, 254

Esophageal foreign bodies

complications with, 140

dehiscence from, 140

diagnosis of, 139

esophagotomy closure for, 139

esophogram and, 140

nonsurgical removal of, 139

postoperative care after, 140

shape of, 139

signs of, 139

surgical removal of, 139

Esophagostomy tube, 32

Esophagotomy closure, 139

advantages/disadvantages of, 140

reinforcement of, 140

Esophagus

dilated, 133, 134

holding layer of, 139

Ethylene oxide, 11

Etodolac, 24

Eustachian tube, 77

Eventration, 4

Evisceration, 4

Exercises

active, 29

passive, 29

Exocrine pancreatic adenocarcinoma

diagnosis of, 191

surgical treatment for, 191

Exodontia

definition of, 394

extraction of, 394

indications for, 394

location of, 394

- External fixation, complications of, 279
- External splintage, complications of, 279
- Extrahepatic biliary system, obstruction of
- anatomy of, 150
 - causes of, 150
 - choleliths and, 150
 - coagulation profile and, 150
 - neoplasia and, 150
- F**
- Facial nerve injury, 83
- FCP
- definition of, 297
 - prognosis for, 298
 - radiographic findings of, 297
 - surgical treatment for, 298
- Feces, bloody, passage of, 173
- Feeding. *See* Nutrition
- Feline. *See* Cats
- Femoral neck fractures
- bone plate and, 263
 - capital physis fractures and, 262
 - external fixators and, 264
 - internal fixation and, 262-263
 - midshaft, 262
 - pin placement in, 263
 - pin-and-plate combination, 262
- Femoral neck-lengthening procedure, 303
- Femur fractures. *See* Capital physis fractures
- complications with, 264
 - quadriceps contracture and, 264-265
 - treatment of, 264
- Fentanyl, 24t
- complications with, 23
 - patch, 22-23
- Ferrets
- adrenal tumor and, 186, 187
 - insulin-secreting islet cells and, 192
- FHT. *See* Fibular head transportation
- Fibroblast and insulin-like growth factors, 2
- Fibrosarcoma, 382, 388
- Fibrotic ring resection, 130
- complications with, 130
- Fibula fractures
- repair of, 266, 268
 - stabilization of, 268
- Fibular head transportation (FHT), 318-319
- Fine-needle aspiration (FNA), 378, 379, 391
- Fistulas, postablation, 83
- FNA. *See* Fine-needle aspiration
- Force feeding, 30
- Ford, Rosemary, 11
- Foreign bodies, esophageal. *See also* Esophageal
- foreign bodies, location of, 139
- Foreign bodies, gastrointestinal
- anastomosis, 159
 - bowel biopsy and, 159
 - conservative management of, 158
 - intestinal wound dehiscence and, 159
 - linear. *See* Linear foreign bodies
 - location of, 158
 - radiographic findings of, 157
 - removal of, 158
 - resection, 159
 - signs of, 157
 - treatment of, 159
- Forepaw
- injury of, 254
 - problems of, 254
- Fractures
- IN and, 238
 - acetabular, 259, 260
 - assessment score, 233-234
 - auxiliary implants and, 234
 - biologic osteosynthesis, 235
 - bone, healing of, 234-235
 - bone plate and, 237
 - buttress plate, 238
 - capital physis. *See* Capital physis fractures
 - circular external fixator, 240
 - classification of contaminated, 11
 - complications with, 241
 - diaphyseal, 267
 - disease, 241, 279
 - dynamization and, 235
 - femoral neck. *See* Femoral neck fractures
 - fibula. *See* Fibula fractures
 - fixation
 - dogs and, 232
 - goal of, 232
 - fixation of, complications with, 278
 - forces causing, 232, 233
 - humerus. *See* Humerus fractures
 - hybrid fixator, 240
 - implant system for, 233, 234, 235
 - jaw. *See* Jaw fractures
 - linea external fixators for, 239, 240
 - location of, 232
 - metacarpal, 256
 - olecranon, 252
 - olive wire, 240
 - open, classification of, 235
 - postoperative osteomyelitis and, 235
 - open reduction and internal fixation of, 235
 - pattern of, 232, 233
 - pelvis. *See* Pelvis fractures
 - pins and, 239, 240
 - plate-rod construct, 238

Fractures (*continued*)

- pubic, 260
- radius. *See* Radial fractures
- recovery enhancement of, 29
- Rush pin and, 236
- scapula. *See* Scapula fractures
- stabilization of, 238
- stack pinning and, 236
- staged disassembly and, 235
- stress potential/shielding, 241
- styloid, 252
- tibial. *See* Tibial fractures
- Trilam nail and, 236
- triple A score, 241
- trocar pin and, 236
- ulnar. *See* Ulnar fractures
- in vivo, 233
- Fredet, Pierre, 162
- Fredet-Ramstedt pyloromyotomy, 161, 162
- Fusobacterium*, 340

G

- Gallbladder
 - cholecystitis of, 150
 - location of, 150
 - mucocoele, 151
- Gastrectomy, partial, 156
- Gastric dilatation-volvulus (GDV) syndrome, 154f
 - decompression for, 155
 - definition of, 152
 - diagnosis of, 153
 - differential diagnosis of, 154-155
 - dogs and, 152-153
 - fatality rate of, 156
 - necrosis and, 155
 - pathophysiology of, 153
 - postoperative complications with, 156
 - pyloromyotomy and, 156
 - pyloroplasty and, 156
 - radiographs for, 153, 154
 - risk factors of, 152-153
 - signs of, 153
 - simple gastric dilatation and, 154
 - splenectomy and, 155
 - stomach rotation during, 153
 - surgery goals in, 155
 - surgery timing of, 157
 - treatment of, 155
- Gastric neoplasia
 - cats and, 161
 - prognosis of, 163
 - signs of, 161
 - stomach and, 161

- Gastric outflow obstruction
 - in cats, 160
 - causes of, 160
 - in dogs, 160
 - incision closure in, 162
 - medical management of, 161
 - Pithium insidiosum* and, 160
 - signs of, 161
 - surgical procedures for, 161
 - tests for, 161
 - treatment for, 161
 - Gastrinoma
 - hypocalcemia and, 193
 - prognosis of, 193
 - therapy for, 193
 - Gastrocnemius tendon, avulsing of, 329
 - Gastroenterostomy, 163
 - complications with, 163
 - Gastropexy
 - circumcostal, 156
 - permanent, 156
 - prophylactic, 157
 - GDV. *See* Gastric dilatation-volvulus syndrome
 - Geriatric patients, rehabilitation for, 27
 - German shepherds, 86, 121, 126, 128, 131, 256
 - perianal fistulae and, 178
 - Glenoid fractures, 246, 247
 - Glucagon-secreting islet cells, 191
 - Glutamine, 32
 - Golden retriever, 128, 201, 297
 - Grafts
 - bone. *See* Bone grafts
 - skin. *See* Skin graft
 - vascular omental pedicle, 3
 - Granulation tissue, 2
 - Great Danes, 256
 - Greyhounds
 - carpal bone fractures in, 255
 - tarsal fractures and, 272
 - Growth deformities, antebrachium and, 280
- H**
- Halothane, 18, 187
 - Halsted's principles, 3
 - Hansen type I degeneration, 348
 - Hearing, 83
 - Heart, masses of, in dogs, 138
 - Heineke, Walter Hermann, 162
 - Heineke-Mikulicz pyloroplasty, 161, 162
 - Hemangiosarcoma, 135, 136, 382
 - Hematochezia, 173
 - Hemilaminectomy, dorsal laminectomy and, 351
 - β-Hemolytic *Streptococcus*, 10, 340
 - Hepatic artery, 146

- Hepatic duct, 146
- Hepatoid tumors, 392
- Hepatotoxicity, 346
- Hernia, diaphragmatic
 - anesthetic guidelines for, 142
 - antibiotics for, 144
 - closure of, 144
 - complications of, 143
 - definition of, 141
 - equipment for, 144
 - etiology of, 141
 - healing of, 141
 - intrathoracic pressure and, 144
 - medical management of, 143
 - mortality rate of, 142
 - nitrous oxide and, 143
 - postoperative monitoring of, 144
 - prognosis of, 142
 - reduction of, 143
 - reperfusion injury in, 142
 - signs of, 141
 - surgical management of, 143
 - tears in, 143
 - tests for, 142
 - thoracic radiography after, 141
 - thoracostomy tube for, 144-145
 - ventilation for, 143
- Hernia, perineal
 - complications of, 182
 - contents of, 182
 - internal obturator transposition and, 181-182
 - medical management of, 181
 - prevalence of, 181
 - recurrence of, 182
 - signs of, 181
 - surgical options for, 181
- Himalayans, 87, 89, 113
- Hip
 - arthroscopy and, 55
 - joint portals, 58, 59f
- Hip dysplasia
 - arthroplasty and, 302
 - cause of, 299
 - definition of, 299
 - development of, 299
 - diagnosis of, 300
 - patellar luxation and, 311
 - polysulfated glycosaminoglycans and, 303
 - progression and, 299
 - radiographic findings of, 300
 - signs of, 299-300
 - total hip replacement and, 302
 - TPO and, 302
 - treatment for, 301, 302
- Hirschsprung's disease, 173
- Histiocytomas, 392
- Histoplasma capsulatum*, 341
- Hock
 - arthroscopy and, 55
 - joint portals, 59, 60f
 - surgical procedures, 56
- HOD. Hypertrophic osteodystrophy (HOD)
- Horse's hoof callus, 278
- Howell-Jolly bodies, 194
- Humerus fractures
 - articular surface of, 248
 - biologic fixation of, 249
 - cats and, 250
 - condyles and, 247
 - dogs and, 250
 - external coaptation for, 250
 - femur fractures v., 247
 - frequency of, 250
 - occurrence of, 247
 - radial nerve and, 250
 - repairing of, 247, 248, 249
 - spica bandages and, 250
 - surgical approach to, 249
- Humidification, 97
- Hyalin articular cartilage, preservation of, 312
- Hydrogels, 36
- Hymen, persistent, 217
- Hyperadrenocorticism
 - in dogs, 185
 - perioperative considerations of, 187-188
- Hypercalcemia
 - anesthesia and, 107
 - causes of, 106
- Hyperparathyroidism
 - dogs and, 106
 - primary, 106, 107
 - secondary, 107
- Hypertension, acute portal
 - avoidance of, 148
 - detection of, 148
- Hyperthyroidism, 103, 104
 - anesthesia and, 104
 - hypoparathyroidism and, 104
- Hypertonic saline, 14
- Hypertrophic osteodystrophy (HOD), 289
 - pathophysiology of, 289
 - prognosis of, 289
 - recognizing, 289
 - treatment of, 289
- Hypertrophic pyloric gastropathy, chronic
 - definition of, 160
 - gender and, 160
 - prognosis of, 163
 - signs of, 160

Hypocalcemia
 cause of, 108
 gastrinoma and, 193
 postoperative, 108
Hypoextension injury, 255
Hypoparathyroidism
 iatrogenic, 105, 106
 rebound, 108
Hypoplastic trachea, 88
 clinical significance of, 88
 treatment of, 88

I

Iatrogenic hypoparathyroidism, 105
 identification of, 105-106
ICP. *See* Intracranial pressure
Idiopathic pericardial disease, 136
IER. *See* Illness energy requirement
Ileocolic valve, 174
Ilizarov, 240
Illness energy requirement (IER), 33
Infarction, 85
Infection, control of
 animal infection rate, 7t
 antibiotic prophylaxis and, 9, 10
 antibiotic sensitivity assays, 12
 antibiotics and, 9, 10
 bacteria and, 9-10
 bacterial cultures, 12
 bacterial sources, 8
 classification of, 7
 contamination and, 7
 definition of, 7
 evaluation of, 9
 golden period, 11
 human infection rate, 7t
 human patient factors, 8t
 instrument sterilization, 11
 lavage solutions, 10-11
 nosocomial infections, 10
 open wound fractures and, 11
 operative factors, 8t
 propofol and, 9
 signs of, 7
 surgery and, 9
 surgical preparation protocols, 10
 sutures and, 11
 treatment of, 10
 veterinary patient factors, 9t
 wound factors, 8
Inflammatory mammary carcinoma
 coagulogram for, 220
 mastitis v., 219
 treatment of, 220

Inflammatory masses, tumors and, 82
Infraspinatus contracture, 328
 signs of, 328
 treatment of, 328
Instruments
 for minimally invasive surgery, 50-51
 sterilization of, 11
Insulinomas. *See also* Insulin-secreting islet cell tumors
 methylene blue injection for, 192
Insulin-secreting islet cell tumors, 191-192
 complications with removal of, 192
 dogs and, 192
 ferrets and, 192
 prognosis of, 193
Intensive care unit (ICU), rehabilitation, 27
Interfragmentary strain theory, 233
Interlocking nails, complications of, 279
Intervertebral disc disease, differential diagnoses
 for, 349-350
Intestinal anastomosis, 165
Intestinal volvulus
 definition of, 167
 identification of, 167
 morbidity of, 168
 pathology of, 167
 postresuscitation injury of, 168
 prognosis of, 168
 reperfusion of, 168
 surgical procedures of, 167
 treatments of, 167
Intestines
 healing characteristics of, 4
 hypoproteinemic patient, 6
Intracranial pressure (ICP), ketamine and, 17
Intravascular coil occlusion, 123
 advantages/disadvantages of, 124
Intussusception
 anastomosis for, 165
 cause of, 164
 definition of, 164
 differential diagnosis for, 164, 165
 manual reduction for, 165
 medical management of, 165
 resection for, 165
 signs of, 164
 surgery and, 165
 types of, 164
Involucrum, 339
Irish settlers, 131
Isoflurane, 18

J

Jackson-Henderson ligation technique, 123

- Jaw fractures
 assessment score, 243
 causes of, 242
 complications of, 243
 external skeletal fixators on, 244
 location of, 242
 neurovascular damage with, 244
 pharyngotomy and, 242
 preanesthetic considerations of, 242
 repair of, 242, 243
 surgical treatment for, 244
 tape muzzles and, 244
 teeth and, 245
 temporomandibular joint, 244
 treatment of, 243
- Jejunostomy tube, 32
- Joint mouse, 293
- Joints
 arthroscopy and, 44-46, 54
 portals, 56-59, 57f, 58f, 59f, 60f
- JPS. *See* Juvenile pubic symphysiodesis
- Juvenile pubic symphysiodesis (JPS), 303
- K**
- Keeshoden, 121
- Ketamine, 187
 intracranial pressure and, 17
 mechanism of, 21
 ventilation and, 17
- Ketoprofen, 24
- Kidneys. *See also* Renal tumors
 hemangiosarcomas and, 197
 lymphoma and, 197
 metastases and, 197
 nephroblastomas and, 197
 renal tubular adenocarcinoma and, 197
 squamous cell carcinoma and, 197
 stones of, 198
 transitional cell carcinoma and, 197
 tumors of, 197
- Kirschner-Ehmer fixator, 239
- Kissing lesion, 297
- Klebsiella*, 10, 151, 340
- Knot security, 43
- L**
- Lacroix procedure, 81
- Lactated Ringer's, 36
- Laminectomy, dorsal, hemilaminectomy and, 351
- Laparotomy, nephrolithotomy via, 199
- Laryngeal paralysis
 acquired, 91
 anesthesia and, 92
- Laryngeal paralysis (*continued*)
 cats and, 92
 cause of, 91-92
 congenital, 91
 definition of, 91
 diagnosis of, 92
 laryngoscopy and, 92
 respiratory distress and, 93
 signs of, 92
 tests for, 92-93
 tracheostomy for, 95
- Laryngeal rima glottis, opening of, 91
- Laryngeal tie-back, 94, 95
- Laryngectomy
 advantages/disadvantages of, 93
 complications of, 93-94
 contraindications of, 94
 partial, 93
- Laryngopharynx, 77
- Laser
 absorption, 48, 49
 beam output, 46
 choosing of, 46f, 48-49
 cold, 47
 components of, 45-46
 definition of, 45
 delivery systems of, 46
 derivation of, 45
 electrosurgery devices and, 47
 helium neon, 47
 light characteristics, 47
 photochemical reaction, 48
 photodisruptive, 48
 photomechanical, 48
 photothermal laser-tissue interaction, 48
 radiation emission of, 45, 46f
 safety standards, 47
 tissue interaction, 46, 47, 48
 uses for, 49
- Laser pointers, 47
- Lateral bulla osteotomy, 82, 83
- Lateral intercostal thoracotomy, 109
- Lavage solutions, topical, 36
- LC-DCP. *See* Limited contact dynamic compression plate
- Leff-Calvé-Perthes disease, 291
- Lhasa apso, 87, 198
- Lidocaine, 23t
 toxic doses of, 23
- Ligaments
 crush injury, 5
 pulmonary, 110
 sprain of, 255
- Ligamentum, 133

Limited contact dynamic compression plate (LC-DCP), 237-238

Linear foreign bodies
 definition of, 158
 lodging of, 158
 pathophysiology of, 158
 radiographic findings of, 158

Lingual tumors, 390

Lister, Joseph, 11

Liver, removal of, 145

LMN. *See* Lower motor neuron disease

Lobectomy
 hepatic
 hemorrhage and, 145, 146
 liver and, 145
 partial, 145
 stapling and, 146
 total, 145
 pulmonary
 advantages/disadvantages of, 109
 complications, postoperative, 111
 conventional, 110
 dogs and, 110
 indications for, 109
 lateral thoracotomy and, 109
 metastasectomy and, 111
 methods of, 109
 monitoring techniques, postoperative, 111
 partial lung, 110, 111
 pneumonia and, 111
 reexploration of, 111
 stapling equipment for, 110
 surgical approaches for, 109
 total, 110, 111

Low flow anesthesia, 18

Lower motor neuron (LMN) disease, 349, 370

Lumbosacral epidural space, opioids and, 24t

Lumbosacral spinal cord
 anatomy of, 370
 cauda equina syndrome and, 370
 disease, signs of, 370
 nerve roots, 369

Lumbosacral stenosis, 370

Lumpectomy
 mastectomy v., 220
 nodulectomy and, 221

Lung lobe torsion, treatment of, 112

Lungs, peeling of, 116

Lymphosarcoma, 135

M

Macrophages, 2

Malignant melanoma, 388

Maltese, 121

Mammary gland tumors (MGTs)
 cats and, 221, 222
 diagnostic workup of, 219-220
 fine-needle aspirate and cytology for, 220
 hormone receptors and, 219
 inflammatory mammary carcinoma and, 219
 location of, 219
 malignant, 219, 220, 221
 metastatic, 221
 ovariectomy and, 219
 prevalence of, 219
 prognosis of, 222
 prognostic factors of, 221
 pulmonary metastasis, 222
 staging of, 220
 surgery goal in, 220
 surgical dose for, 221, 222
 treatment of, 220

Mandible, tension side of, 244

Mandibular duct, 84

Mandibular gland, 84, 85

Mandibular/maxillary fractures. *See* Jaw fractures

Marsupialization, 86, 225

Massage, techniques, 27-28

Mastectomies
 radical, 220
 types of, 220

Mastiffs, 126

Maxillectomy, 388, 389

McCoy, Louis, 37

MCT. *See* Medium-chain triglycerides

Meclofenamic acid, 24

Medetomidine, 15, 21

Median sternotomy, 109

Medium-chain triglycerides (MCT), 114

Megacolon
 causes of, 173
 definition of, 172
 descending colon and, 174
 diarrhea and, 175
 fetal incontinence and, 175
 ileocolic valve and, 174
 postoperative care of, 174-175
 prognosis of, 175
 signs of, 173
 surgery and, 173, 174
 sutures and, 174
 treatment of, 173
 vessel transection and, 174

Megavoltage irradiation, 104

Meloxicam, 24

Meniscal click, 325

Meniscal release, 326

- Meniscectomy
 - prognosis after, 326
 - structural damage during, 326
 - total, 326
 - Meniscus
 - definition of, 324
 - function of, 324
 - injury to
 - causes of, 324
 - surgical approach to, 325
 - treatment of, 325
 - types of, 324
 - Mesenchymal origin, tumors of, 391
 - Mesh, for thoracic wall reconstruction, 119, 120
 - Mesothelioma, 135, 136
 - Metacarpal fractures, 256
 - Metacromoin, 246
 - Metastatic carcinomas, 135
 - Methoxyflurane, 18
 - Methylene Blue, 108
 - administration of, 108
 - complications with, 192
 - for insulinomas, 192
 - intravenous, 108
 - Metronidazole, 10
 - MGTs. *See* Mammary gland tumors
 - Microvascular dysplasia, portosystemic shunts and, 147
 - Mikulicz-Radecki, Johann von, 162
 - Miniature schnauzers, 126, 198, 206, 228
 - Minimally invasive surgery
 - advantages of, 50
 - complications of, 53
 - contraindications for, 53
 - cost-effectiveness of, 50
 - electrosurgery for, 51
 - equipment investment for, 51, 52
 - indications for, 50
 - instruments for, 50-51
 - insufflation gases for, 52
 - insufflator for, 51
 - learning curve for, 53
 - length of, 50
 - one-lung ventilation for, 52
 - positioning for, 52
 - postoperative recovery, 53
 - preparation for, 52
 - pressures for, 52
 - profitability of, 50
 - references for, 53
 - telescope size for, 51
 - training for, 53
 - video camera and, 51
 - Mitral valve
 - disease of, 125
 - insufficiency of, 125
 - diagnosis of, 125
 - dogs and, 125
 - incidence of, 125
 - pathophysiology of, 125
 - surgery, 125
 - repair of, 125
 - replacement, 126
 - Monochromatic wavelength, 47
 - Monorchidism, 227, 228
 - Monteggia fracture-dislocation, treatment of, 252
 - Monteggia lesion, 252
 - Morphine, 24t
 - Mucocele, 85
 - dogs and, 86
 - surgery complication, 86
 - treatment of, 86
 - Mucostasis, 101
 - Multimodal analgesia, 20
 - Muscle
 - contracture
 - definition of, 333
 - treatment of, 333
 - injury
 - common, 332
 - diagnosis of, 333
 - fibrosis and, 331
 - healing of, 331
 - mechanisms of, 331
 - physical therapy after, 332
 - strain, 332
 - suture patterns in, 331
 - treatment of, 333
 - repair, 6
 - Muscle-nerve pedicle transposition, 94
 - Musculoskeletal injuries, treatment of, 28
 - Muzzles, tape, fractures and, 244
 - Myelomalacia, 350-351
 - Myositis ossificans, 334
- N**
- Nasoesophageal tubes, 32
 - Nasogastric tubes, 32
 - Nasopharyngeal meatus, 78
 - Nasopharynx, 78
 - Neodymium, 45, 46f
 - Neoplasia, 85
 - Neoureterostomy, 201-202
 - Nephrolithiasis
 - in cats, 198
 - clinical manifestations of, 198
 - diagnosis of, 198-199

Nephrolithiasis (*continued*)
 in dogs, 198
 surgical techniques for, 199
 treatment for, 199
 Nephrolithotomy
 complications of, 199
 via laparotomy, 199
 Nephroliths, 198
 Nephrotoxicity, 346
 Nerve, facial, 83
 Neurologic system, 40
 New Methylene Blue (NMB), 108
 thoracic duct ligation and, 115
 Newfoundland, 128
 Nitrous oxide, diaphragmatic hernia and, 143
 NMB. *See* New Methylene Blue
 NMDA. *See* *N*-methyl-D-aspartate
N-methyl-D-aspartate (NMDA), 21
 Nonadherent dressings, 34, 35f
 Nonsteroidal antiinflammatory drugs (NSAIDs),
 21
 osteoarthritis and, 345, 346
 pain management and, 24
 side effects of, 24
 Notchplasty, 317
 NSAIDs. *See* Nonsteroidal antiinflammatory
 drugs
 Nucleus pulposus, 348
 Nutrition, 30
 enteral, 31
 goals of, 30
 monitoring support of, 33
 paraenteral, 31
 Nutritional pharmacology, 32

O

OA. *See* Osteoarthritis
 Obstipation, constipation v., 173
 OHE. *See* Ovariohysterectomy
 Olecranon fractures, 252
 Oligotrophic fracture, healing, 278
 Olsson, Sten-Erik, 292
 Omentalization, 225
 Oncologic surgery
 biopsy and, 378
 types of, 378
 One wound-one scar, 5
 Onlay graft, 287
 Opioid agonists, 22
 Opioids, 16, 21
 efficacy of, 22
 lumbosacral epidural space and, 24f
 potency of, 22
 side effects of, 22

Optical resonator, 45
 Oral cavity, opening into, 85
 Oral tumors, types of, 388
 Oropharyngeal swallowing, 78, 79
 Orthopedic complications
 preventing, 280
 surgical, 279
 Orthopedic Foundation for Animals (OFA), 300
 Ortolani sign, 300
 OSA. *See* Osteosarcoma
 Osteoarthritis (OA)
 acetabular fracture and, 344
 articular cartilage and, 343
 causes of, 343
 COX-2 inhibitors and, 345
 cruciate ligament rupture and, 344
 definition of, 343
 hip dysplasia and, 344
 nonsteroidal antiinflammatory drugs and, 345,
 346
 obesity and, 345
 rehabilitation for, 27
 treatment of, 344
 Osteochondritis dissecans, 293
 Osteochondromatosis, 289
 cats and, 289
 diagnosis of, 289, 290, 297
 dogs and, 289
 pathophysiology of, 290
 prognosis of, 289
 treatment of, 289
 Osteochondrosis
 cause of, 292
 definition of, 292
 diagnosis of, 293
 frequency of, 293
 humeral head, 293
 location of, 293
 surgical approaches for, 293
 treatment of, 293
 Osteomyelitis
 antibiotics for, 340-341
 avoidance of, 342
 bacteria and, 340
 cats and, 346
 causes of, 339
 definition of, 339
 diagnosis of, 340
 septic, 339
 signs of, 339, 340
 treatment of, 341
 Osteosarcoma (OSA), 118, 382, 388
 prognosis of, 118
 Osteosynthesis, biologic, 267

- Otitis, end-stage
 - characteristics of, 82
 - treatment for, 82
- Otitis externa, treatment for, 81
- Ovariohysterectomy (OHE), mammary gland tumors and, 219, 222
- Oxymorphone, 24t
- P**
- Paecilomyces*, 354
- Pain
 - acute postoperative, 20
 - animals and, 20
 - nonsteroidal antiinflammatory drugs and, 24
 - postoperative monitoring of, 38, 40-41
- Palatal defects
 - advancement flaps, 398
 - buccal flaps, 398
 - causes of, 396-397, 397
 - hard v. soft, 396
 - island palatal flap, 398
 - location of, 397
 - overlapping-flap technique and, 397
 - reconstruction of, 397-398
 - repair of, 397
 - rotation flaps, 398
 - signs of, 397
 - types of, 396
- Palate, soft
 - excision, 89
 - normal v. elongated, 88, 89
 - perioperative concerns with, 89
 - postoperative care, 89
- Palatine tonsils, 78
- Palliative surgery, 381
- Palmar carpal breakdown, 255
- Pancarpal arthrodesis, 256, 257
- Pancreas
 - lobes of, 191
 - nodules on, 191
 - wound healing of, 191
- Pancreatectomy
 - partial, 191
 - total, 191
- Pancreatic abscess
 - prognosis of, 190
 - treatment of, 190
- Pancreatic islet cells, 191
- Pancreatic polypeptide-secreting cells, 191
- Pancreatic pseudocyst
 - definition of, 190
 - treatment of, 190
- Pancreatitis
 - acute
 - Pancreatitis (*continued*)
 - perioperative complications of, 190
 - postoperative care of, 189
 - surgery indication for, 189
 - surgical principles for, 189
 - chronic
 - complications of, 190
 - surgical treatment for, 190
- Panosteitis
 - definition of, 288
 - glucocorticosteroids and, 288
 - pathognomonic features of, 288
 - pathophysiology of, 288
 - treatment of, 288
 - vitamin C and, 288
- Pantarsal arthrodesis, 271
- Papineau technique, 342
- Paralysis, paresis v., 348
- Paraneural abscess, 83
- Parathyroid glands
 - embryonic structures and, 105
 - function of, 105
 - problems with, 105, 106
 - tumors, surgery of, 102
 - tumors of
 - absence of, 108
 - ectopic tissue identification of, 108
 - palpation of, 107
 - preoperative workup for, 107
 - surgery for, 107-108
 - treatments of, 107
- Parathyroid hormone (PTH), 105, 106
- Parathyroidectomy, postoperative concerns following, 108
- Paré, Ambroise, 34
- Parenteral nutrition, 31
 - complications of, 33
- Paresis, paralysis v., 348
- Paresthesia, 371
- Parotid duct, 84
- Parotid gland, 84
- Partial energy requirement (PER), 33
- Partial paraenteral nutrition (PPN), 31
 - advantages/disadvantages of, 31
 - indications for, 32
- Partial thromboplastin time (PTT), 40
- Pasturella multocida*, 10, 340
- Patch graft valvuloplasty, 128
 - complications with, 128
 - full-bypass, 128
- Patella, reflex of, 371
- Patellar luxation
 - causes of, 310
 - characterization of, 310-311

- Patellar luxation (*continued*)
 definition of, 310
 features of, 310
 frequent, 310
 musculoskeletal abnormalities of, 311
 Q angle and, 311
 trochlear groove and, 310
- Patent duct arteriosus (PDA)
 breeds and, 121
 cardiac effects of, 120
 circulatory pathways of, 121f
 clinical signs of, 121-122
 complications of, 123
 consequences of, 120
 dogs and, 122
 liver and, 146
 reverse, 121
 saline bubble test for, 122
 surgery and, 124
 treatment of, 122, 124
 uncorrection of, 120-121
- Pathognomic, definition of, 288
- PDA. *See* Patent duct arteriosus
- PDS. *See* Polydioxanone sulfate
- Pekingese, 87, 309
- Pelvic diaphragm, 180
- Pelvic limb sling, 37
- Pelvis, definition of, 257
- Pelvis fractures
 bones and, 257
 characteristics of, 258
 classification of, 257
 evaluation of, 257
 frequency of, 257
 nerve injuries and, 258
 nonsurgical, 258
 radiographic evaluation of, 258
 repair of, 258
 sacroiliac joint and, 259
 surgical, 258
- PennHip, 301
- Peptostreptococcus*, 340
- PER. *See* Partial energy requirement
- Percutaneous endoscopic gastrostomy tube, 32
- Perianal fistulae
 anal sacs and, 178, 180
 cause of, 178
 deroffing and, 178
 fulguration, 179
 German shepherds and, 178
 lesions, 178
 medical management of, 179
 neoplasia and, 178
 stool softeners for, 179
- Perianal fistulae (*continued*)
 surgery and, 179
 tail amputation for, 179
 treatment of, 178, 179
- Pericardial disease
 idiopathic, 136
 manifestation of, 135
 surgery indication for, 137
 surgical techniques for, 137
- Pericardial effusion, 135
 cats and, 135
 diagnosis of, 136
 echocardiography for, 136
 effects of, 135
 electrocardiograph for, 136
 neoplasms causing, 135, 136
 signs of, 136
 thoracic radiography for, 136
- Pericardial window, 137
- Pericardiectomy
 pleural effusion related, 137
 prognosis of, 138
 subtotal, 137
 thoracoscopic, 137-138
 total, 137
- Pericardiocentesis, 136
- Pericarditis, constrictive, 137
- Pericardium
 definition of, 135
 disease of. *See* Pericardial disease
 effusion of. *See* Pericardial effusion
 functions of, 135
- Perineal adenomas, treatment for, 392
- Perineal region, 180
 herniation of, 180, 181f. *See also* Hernia,
 perineal
 neurovascular structures of, 180
- Peripheral nerve surgery, 374
- Peritoneum
 drainage of, 170, 170f
 function of, 168
- Peritonitis
 abdominal cavity closure and, 170-171
 aseptic, 169
 bile
 prognostic factors of, 152
 treatment for, 152
 definition of, 168
 dogs and, 168
 laparoscopic treatment and, 171
 peritoneal tap, 169
 prognosis of, 171
 septic, 169, 171
 signs of, 169

- Peritonitis (*continued*)
 - surgery goals of, 169
 - tests for, 169
 - treatment of, 169, 171
- Peroneal nerve injury, 319
- Persian cats, 87, 89, 228
- Persians, 131
- Pharyngotomy tube, 32
- Pharynx
 - diseases of, 78
 - Eustachian tube, 77
 - laryngopharynx, 77
 - nasopharyngeal meatus, 78
 - nasopharynx, 78
 - palatine tonsils, 78
 - portions of, 77
 - swallowing and, 78
- Phenothiazine, 16
- Phentolamine, 187
- Phenylpropanolamine, 202
- Pheochromocytomas, 186
 - anesthesia and, 187
 - diagnostic tests for, 187
 - treatment of, 187
- Physcal fractures
 - blood supply and, 274
 - concerns of, 273
 - location of, 274
 - prognosis of, 277
 - Salter-Harris classification of, 274, 274f, 275
 - treatment of, 273
- Physcal injuries, 266
- Physical therapists
 - intervention of, 25-26
 - requirements for, 25
- Physical therapy, 25
 - acute back pain, 28
 - animal benefits of, 25
 - equipment for, 26-27
 - interventions, 26
 - session, 26
- Pins, complications with, 279
- Pithium insidiosum*, 160
- Platelet-derived growth factors, 2
- Plates, complications with, 279
- Pleural effusion, pericardiectomy and, 137
- Pleurodesis, 115, 116
- Pneumothorax, spontaneous
 - dogs and, 112
 - histopathologic findings in, 112
- Polydioxanone sulfate (PDS), 43
- Polyps, middle ear, 83
- Polysulfated glycosaminoglycans (PSGAGs), 303, 347
- Pomeranian, 121, 228
- Poodles, 86, 121, 201, 228
- Portal vein, 146
- Portosystemic shunts (PSS)
 - anesthesia and, 148
 - cats and, 147
 - characterization of, 146
 - development of, 147
 - extrahepatic, 146
 - fetal vessel and, 146
 - intrahepatic, 146
 - laboratory findings of, 147
 - location of, 148
 - medical therapy for, 148
 - microvascular dysplasia and, 147
 - physical examination findings of, 147
 - postoperative complications of, 149
 - recovery from, 149
 - seizure and, 149
 - signs of, 147
 - treatment of, 149
 - urinary calculi and, 147
 - vessel origin of, 146-147
- Postablation facial nerve injury, treatment of, 83
- Postoperative, monitoring, 38, 40-41
 - abdominal cavity, 40
 - cardiovascular system, 39
 - ins and outs of, 40
 - neurologic system, 40
 - respiratory system, 38
- Postoperative pain, physiologic effects of, 20
- Potassium, burn wounds and, 75
- Pouch flap, 72
- Povidone-iodine, 10, 36
- PPN. *See* Partial paraenteral nutrition
- Preemptive analgesia, 20
 - drug combinations for, 21
- Pringle maneuver, 145
- Propofol, 9, 18
 - apnea and, 16
 - biotransformation of, 17
 - cardiopulmonary function and, 16
 - recovery from, 17
 - respiratory arrest, 16
- Prostate
 - abscesses of, 226, 227
 - cats and, 229
 - cyst of, 224, 225
 - infection of, 225, 226
 - isolated pathogens of, 225
- Prostate cancer
 - castration and, 224
 - diagnostic plan for, 224
 - frequency of, 223

- Prostate cancer (*continued*)
 prognosis of, 224
 signs of, 224
 therapy for, 224
 types of, 223-224
- Prostatectomy
 subtotal, 226
 total, 226
- Prostatitis
 diagnosis of, 226
 treatment of, 226
- Proteus*, 225, 340
- Prothrombin time (PT), 40
- Pseudomonas*, 225
- Pseudarthrosis, 278
- Pseudohermaphroditis, 214
- Pseudohyperreflexia, 371
- Pseudomonas aeruginosa*, 10, 340
- PSGAGs. *See* Polysulfated glycosaminoglycans
- Psoas cystoplexy, 204
- PSS. *See* Portosystemic shunts
- PT. *See* Prothrombin time
- PTH. *See* Parathyroid hormone
- PTT. *See* Partial thromboplastin time
- Pubic fractures, 260
- Pugs, 87, 198, 290
- Pulmonary artery catheter, 39
- Pulmonary complications, 29
- Pulmonary ligaments, 110
- Pulmonary lobectomy. *See* Lobectomy, pulmonary
- Pulmonic stenosis, 126
 anatomic anomaly in, 126, 127
 breeds and, 126
 diagnosis of, 127
 dogs and, 128
 history of, 127
 management of, 127
 physical examination findings in, 127
 treatment of, 127-128
- Pulse oximetry, 19, 38
- Pyelolithotomy, 199
- Pyloric stenosis, 160
 definition of, 160
 prognosis of, 163
 signs of, 160
- Pyloromyotomy
 complications with, 163
 gastric dilatation-volvulus syndrome and, 156
- Pyloroplasty, 162
 complications with, 163
 gastric dilatation-volvulus syndrome and, 156
- Pyometra
 bacterial septicemia and, 216
- Pyometra (*continued*)
 chemistry finding of, 215
 closed, 215
 cystic endometrial hyperplasia and, 215
 definition of, 214
 diagnosis of, 214, 216
 disseminated intravascular coagulation and, 215
Escherichia coli, 214
 estrogen and, 214
 incidence of, 215
 intraoperative problems of, 215
 metabolic acidosis and, 215
 postoperative problems of, 216
 progesterone and, 214
 prognosis of, 216
 pseudohermaphroditism and, 214
 renal dysfunction and, 215
 respiratory alkalosis and, 215
 sertoli cell tumors and, 214
 signs of, 216
 stump, 216
 treatment of, 215
- Pythiosis, dogs and, 161
- R**
- Radial fractures
 anatomic considerations of, 251
 diaphyseal, 252
 external fixators for, 252
 frequency of, 251
 metaphyseal, 252-253
 plates and, 252
 surgical considerations of, 251
 treatment of, 252
- Radiocarpal
 arthroscopy and, 55
 joint portals, 58, 58f
 surgical procedures, 55
- Ramstedt, Wilhelm, 162
- Rectal tumors
 biopsy and, 176
 disease confirmation of, 176
 findings of, 176
 metastasis and, 176
 occurrence of, 175, 176
 prognosis of, 177
 surgical resection of, 176-177
 tissue excision of, 177
- Red blood cells, burn wounds and, 75
- Refeeding syndrome, assessment of, 33
- Rehabilitation. *See* Physical therapy
- Renal calculi, 198
- Renal descensus, 204

- Renal tumors
 - biologic behavior of, 197
 - clinical presentation of, 197
 - diagnostic procedures for, 197
 - prognosis of, 198
 - signs of, 197
 - therapy for, 197-198
 - types of, 197
- RER. *See* Resting energy requirement
- Respiratory system, 38
- Resting energy requirement (RER), 33, 295
- Right aortic arch. *See* Aortic arch, right
- Robert Jones bandage, 37, 264
- Root signature, 349
- Rottweilers, 128, 297
- Round cell tumors, 391
- Rush pin, 236
- Rutin, mechanisms of, 114-115
- S**
- Sacculectomy
 - closed, 184
 - complications with, 184
 - open, 184
- Saccules everted laryngeal, 89
 - appearance of, 89
 - treatment of, 89
- Sacroiliac joint, 259
- Saline, 10, 36
- Saline bubble test, 122
- Salivary glands, 84
 - adenocarcinoma and, 86
 - tumor of, 86
- Salivary system, disease of, 85
- Salter-Harris classification, of physal fractures, 274, 274f, 275
- Salter-Harris I/II fractures, 264
- Samoyeds, 126, 128
- Scapula fractures
 - anamnesis of injury for, 245
 - classification of, 246
 - diagnosis of, 245, 246
 - frequency of, 245
 - plates and, 246
 - prognosis of, 247
 - treatment of, 246
- Schanz bandage, 37
- Schroeder-Thomas splint, 37, 265
- Scottish fold osteodystrophy, 291
 - prognosis of, 291
 - treatment of, 291
- SDF. *See* Superficial digital flexor
- Semiclosed anesthesia, 18
- Semmelweis, Ignaz, 11
- Sequestrum, 339
- Seroma, definition of, 3
- Sertoli cell tumors, 214
- Serum calcium, elevated, 106
- Sevoflurane, 18
- Shar-pei, 87
- Sheba Inus, 113
- Shelties, 121, 309
- Shetland sheepdog, 228
- Shih Tzus, 198
- Shock
 - antibiotics and, 14
 - cardiogenic, 13
 - colloid solution, 13, 14
 - corticosteroids and, 15
 - crystalloid fluid and, 13-14
 - definition of, 12
 - distributive, 13
 - etiology of, 13
 - hypovolemic, 12, 13
 - monitoring of, 14
 - occlusive, 13
 - organs and, 13
 - oxygen therapy, 14
 - signs of, 13
 - treatment of, 13
 - types of, 12
- Short-bowel syndrome, 166
- Shoulder
 - arthroscopy and, 54
 - joint portals, 56, 57f
 - surgical procedures, 55
- Shunts
 - active v. passive, 116
 - contraindication of, 116
 - portosystemic. *See* Portosystemic shunts (PSS)
- Sialoceles, 85
- Sialadenitis, 85, 86
- Sialadenosis, 85, 86
- Sialolithiasis, 85
- Sialoliths, 86
- Siamese, 113, 131
- Siberian huskies, 201, 228
- Sight hounds, thiopental and, 17
- Silver sulfadiazine, 36
- Skeletal developmental diseases, in dogs, 287-288
- Skin flap
 - axial, 71
 - classification of, 71
 - cutaneous attachment of, 73
 - definition of, 71
 - dimensions, 72, 73
 - pouch, 72
 - reconstruction using, 73

Skin flap (*continued*)

- reverse saphenous conduit, 73
- rotation of, 73
- skin fold advancement, 73
- skin graft v., 62
- subdermal plexus, 71
- sutures and, 72
- transverse, 96
- vascular pedicle, 72

Skin graft

- affixation of, 66
- appearance of, 66
- bandages for, 66-67, 70
- clam shell bandage, 70
- dermal surface of, 64
- donor site, 63, 69
- donor site closure technique, 65
- epithelium removal, 63, 64f
- far-near-near-far suture pattern, 70
- granulation tissue, 63
- harvesting for, 63, 64
- healing of, 62
- location of, 62
- maintaining of, 69
- materials for, 66-67
- medications for, 66-67
- mesh, 63, 65, 66, 67, 70
- patient comfort and, 70
- paw pad graft, 69, 70
- paw wounds and, 62
- pinch/punch, 63, 68-69, 68f
- placement of, 66
- preparation for, 63, 64
- recipient site for, 69
- shape of, 64
- skin flap v., 62
- splint/bandage removal, 70
- stretching/relaxing technique, 62
- strip, 63, 67-68
- suture removal for, 67, 70
- tissue for, 62
- towel pattern for, 64
- traumatic wound management for, 63
- walking sutures, 65, 65f, 66
- wound pattern for, 63-64

Sling

- Ehmer, 37
- pelvic limb, 37
- Velpeau, 37

Sodium, burn wounds and, 75

Soft tissue sarcomas (STSs)

- cats and, 386
- chemotherapy and, 386
- definition of, 385

Soft tissue sarcomas (STSs) (*continued*)

- prognosis of, 386
- radiation therapy for, 385
- splenic hemangiosarcoma and, 385
- treatment of, 385
- types of, 385

Somatostatin-secreting islet cells, 191

Spica splint, 37

Spinal injury. *See* Vertebral column fracture

Spine, neoplasms of, 366

- appearance of, 367
- cats and, 367
- dogs and, 367
- involvement of, 366
- location of, 366
- myelography and, 368
- signs of, 366
- spinal tap and, 368
- surgical approach to, 368

Spleen

- disease of. *See* Splenic diseases
- functions of, 193
- hemangiosarcoma of, 195
- vascular anatomy of, 19

Splenectomy

- complication of, 194
- gastric necrosis and, 195
- hematologic changes after, 194
- indications for, 194
- partial, 194

Splenic diseases

- of cats, 194
- of dogs, 194

Splenomegaly, law of two-thirds for, 196

Splint

- Schroeder-Thomas, 37
- spica, 37

Spondylolisthesis, 355

Spondylolysis, 355

Spondylosis, 370

Squamous cell carcinoma in situ, 391

Staphylectomy, 89

Staphylococcus intermedius, 9, 225, 340, 354

Stapling, instruments for, 44-45

Starvation, 30

Stenotic nares, 89, 90

Sterilization, asepsis v., 8

Sternotomy, median, 109

Stifle

- arthroscopy and, 55
- joint portals, 58-59, 59f
- surgical procedures, 55

Stomach

- rotation of, during gastric dilatation-volvulus, 153

- Stomach (*continued*)
 - vascular anatomy of, 195
 - Strain, 233
 - Streptococcus*, 225, 354
 - STSSs. *See* Soft tissue sarcomas
 - Styloid fractures, 252
 - Subclavian, aberrant left, 133
 - Subcutaneous tumors
 - classification of, 390
 - fine-needle aspiration and, 391
 - Subdermal plexus flaps, 71
 - axial flaps v., 71
 - Sublingual gland, 84, 85
 - Superficial digital flexor (SDF), 329
 - Superglue, chylothorax and, 116
 - Surgeons, veterinary
 - benefits of, 405
 - career path of, 405
 - duties of, 403
 - employment of, 402
 - future roles of, 405
 - job satisfaction for, 403
 - performance of, 404
 - positions for, 402, 403
 - responsibilities of, 403
 - salary of, 404
 - skills of, 403
 - Sutures
 - absorbable, 42, 43
 - catgut, 42
 - classification of, 42
 - function of, 41
 - infected wounds and, 11
 - interrupted patterns of, 43-44
 - material, 41, 42
 - monofilament, 42
 - multifilament, 42
 - natural, 42
 - needles, 44
 - negative effect of, 41
 - nonabsorbable, 42, 43
 - placement of, 41
 - synthetic, 42
 - Swallowing, 78, 79
 - Swan-Ganz catheter, 14-15, 39
 - Swenson pull-through procedure, 177
- T**
- Tail, amputation of, 180
 - Tamoxifen, 221
 - Tap water, 36
 - Target cells, 194
 - Tarsocrural arthrodesis, 271
 - Tarsus
 - bones of, 272
 - definition of, 269
 - frequent injuries of, 270
 - injury characteristics of, 272
 - joint of, 270
 - Teeth, jaw fracture and, 245
 - Telezol, 17
 - Temporomandibular joint, fractures of, 244
 - Tendons
 - crush injury, 5
 - healing of, 330
 - surgery of, 330
 - suture patterns of, 330
 - Tension band principle, 237
 - Terriers, Boston, 87, 88, 126, 309
 - Testicles, ectopic
 - definition of, 227
 - location of, 227
 - retained, 228, 229
 - scrotum descent of, 227, 228
 - tumors of, 229, 230
 - cats and, 230
 - diagnosis of, 230
 - hyperestrogenism and, 230-231
 - signs of, 230
 - treatment of, 231
 - undescended testicles and, 230
 - Thiobarbiturates, dysrhythmia, 17
 - Thiopental
 - biotransformation of, 17
 - cardiopulmonary function and, 16
 - recovery from, 17
 - respiratory arrest, 16
 - sight hounds and, 17
 - Thoracic, minimally invasive surgery for, 50, 51, 52
 - Thoracic duct, surgery, 115
 - Thoracic duct ligation, 115
 - complications after, 116
 - New Methylene Blue and, 115
 - preoperative/postoperative studies for, 115
 - success rate of, 115
 - Thoracic percussion, 39
 - Thoracic wall
 - defect of, 119
 - reconstruction of
 - autogenous tissues and, 118
 - diaphragmatic advancement in, 118, 119
 - en bloc resection in, 117, 118
 - goals of, 118
 - indications for, 117
 - infections and, 120
 - mesh for, 119, 120
 - muscle flap elevation in, 118

- Thoracic wall (*continued*)
 options for, 118
 synthetic materials for, 119
 tumors, 118
- Thoracotomy
 lateral intercostal, 109
 ligation via, 122-123
- Three-compartment theory, 360-361
- Thyroid
 cancer treatment of, 104
 surgery of, 102
- Thyroid carcinoma, ectopic, 135
- Thyroid gland, vascular supply to, 102
- Tibial fractures
 causes of, 266
 diaphyseal, 267
 frequency of, 266
 healing rates of, 268, 269
 metaphyseal, 268
 repair of, 266
 types of, 266
- Tibial plateau leveling osteotomy (TPLO), 319
 complications with, 321
- Tibial plateau slop (TPS), 320
- Tibiotarsal osteochondrosis, 295
- Tissue adhesives, 45
- Tissues, holding strength of, 43
- TIVA. *See* Total intravenous anesthesia
- Tonsillitis, dogs and, 80
- Tonsils, palatine, 78
- Total hip replacement, complications of, 302
- Total intravenous anesthesia (TIVA), 18
- Total paraenteral nutrition (TPN), 31, 114
 advantages/disadvantages of, 31
 indications for, 32
- Tourniquet, 254
- TPLO. *See* Tibial plateau leveling osteotomy
- TPN. *See* Total paraenteral nutrition
- TPO, 302
- TPS. *See* Tibial plateau slop
- Trachea
 anastomosis of, 99, 100
 anatomy of, 99
 anesthesia and, 100
 anesthetic gases and, 100-101
 collapse of, 100
 complications of, 101
 dehiscence of, 102
 lesion localization, 99
 neoplastic diseases of, 99
 oxygen and, 100-101
 postsurgical stricture formation, 101
 resection of, 99
 ring removal, 100
- Trachea (*continued*)
 surgical approaches to, 99-100
 suturing of, 100
- Tracheal lumen, incision into, 96
- Tracheostomy
 aftercare for, 98
 antibiotics and, 98
 characteristics of, 97
 complications of, 97
 damage minimization with, 97
 definition of, 95
 double-lumen, 97
 as elective procedure, 97
 indications for, 96
 laryngeal paralysis and, 95
 maintenance of, 97
 permanent, 98
 respiratory tract drying and, 97
 respiratory tree changes and, 96
 suctioning and, 97
 suturing of, 98
 temporary, 96, 98
 tube placement, 96
- Transcolonic scintigraphy, 148
- Transforming growth factors, 2
- Transventricular valve dilation, 128
- Traumatic elbow luxation, 307, 308
- Traumatic joint luxation, 305
 causes of, 305
 concurrent injuries in, 305
 reduction of, 306
 signs of, 305
- Traumatic stifle derangement, 322
- Tricuspid valve dysplasia, surgical treatment for, 130
- Trilam nail, 236
- Tris-EDTA, 36
- Trochleoplasty
 benefits of, 312
 problems with, 312
- Tumors
 bone. *See* Bone tumors
 brain. *See* Brain tumors
 cutaneous. *See* Cutaneous tumors
 of epithelial origin, 391
 hepatoid, 392
 lingual, 390
 of mesenchymal origin, 391
 oral. *See* Oral tumors
 puncturing of, 381
 renal. *See* Renal tumors
 subcutaneous. *See* Subcutaneous tumors
 vagina, 218
 vulva, 218

U

UAP

- definition of, 296
- diagnosis of, 296
- signs of, 296
- treatment of, 297

Ulnar cartilage cores, retained, 290

- prognosis of, 290

Ulnar fractures

- anatomic considerations of, 251
- external fixators for, 252
- frequency of, 251
- repair of, 251-252
- surgical considerations of, 251
- treatment of, 252

UMN. *See* Upper motor neuron disease

Unions, bone, 278

- treatment of, 278-279

Ununited medial epicondyle, 294, 298

Upper motor neuron (UMN) disease, 349, 352, 370

Upper respiratory obstructive conditions,

- brachycephalics and, 87

Ureter

- surgery of, 204
- tears of. *See* Ureteral tears

Ureteral calculi, 204

- cats and, 206
- clinical manifestations of, 205
- diagnosis of, 205
- dissolving of, 205
- dogs and, 206
- surgical techniques for, 205
- treatment of, 205

Ureteral tears

- clinical manifestations of, 203
- complications of, 204
- diagnosis of, 203
- postoperative protocols of, 204
- renal descensus and, 204
- surgical techniques of, 204
- treatment of, 203-204

Ureteroneocystostomy, 202

Urethral obstruction

- dogs and, 211
- location of, 211

Urethrostomy

- cats and, 213
- definition of, 211
- dogs and, 211
- indication for, 211
- levels of, 212
- perineal
 - complications of, 212

Urethrostomy (*continued*)

- complications with, 213
- preoperative care of, 213
- stricture management after, 214
- postoperative complications with, 213-214
- prescrotal
 - complications of, 212
 - indications of, 212
- scrotal
 - advantages of, 212
 - complications of, 212
 - simple continuous suture technique for, 212
 - single-layer suture technique, 212
- site of, 212
- subpubic, 213

Urinary bladder calculi, management of, 207

Urinary incontinence, 202

Urinary tract infection (UTI), uroliths and, 206

Urine, calculi of, 147

Urolith

- calcium oxalate, 206
- cystine, 206
- phosphate, 206
- removal of, 207
- urates, 206

Urolithiasis

- problems with, 207
- systemic metabolic conditions and, 207

Uroliths, 207

- removal of, 208, 208f, 209
- tests for, 207
- urinary tract infection and, 206

Uterus, progesterone and, 214

UTI. *See* Urinary tract infection

V

Vagina, tumors of, 218

Vaginal hyperplasia

- breeds of, 217
- definition of, 217
- treatment of, 218
- vaginal prolapse v., 217

Vaginal septa

- diagnosis of, 217
- signs of, 217
- treatment of, 217

Vascular ring anomalies (VRAs), 131

- angiography for, 132
- contrast esophagography for, 132
- endoscopic esophagography, 132
- fluoroscopic esophagography for, 132
- laboratory analysis for, 132
- preoperative medical therapy for, 132
- significance of, 131-132

Vascular ring anomalies (VRAs) (*continued*)
 signs of, 132
 thoracic radiograph for, 132
 treatment of, 132
VATS. *See* Video Assisted Thoracic Surgery
Vein, left hemizygous, 133
Velpeau sling, 37
Vena cava, persistent left cranial, 133
Ventilation, ketamine and, 17
Ventral midline laryngotomy, 93
Ventriculocordectomy, complications of, 93-94
Vertebral column fracture
 diagnostic tests for, 360
 medications for, 360
 myelography and, 361
 nonsurgical management of, 362
 occurrence of, 362
 pins and, 363
 polymethylmethacrylate and, 363
 stabilization of, 363
 surgical intervention of, 363
 three-compartment theory, 360-361
Vestibulovaginal stenosis
 signs of, 217
 treatment of, 217
Veterinary Endosurgery, 53
Veterinary surgeon. *See* Surgeons, veterinary
Veterinary surgery
 academia and, 400
 academic positions for, 402
 fixed/mobile private practice, 402
 future of, 402
 private practice position, 401
 private referral setting for, 401
 specialty of, 400
 university setting for, 401
Video Assisted Thoracic Surgery (VATS), 52
Vincristine, 196
Viral papillomatosis, 390
VRAs. *See* Vascular ring anomalies
Vulva, tumors of, 218
Vulvar stenosis
 definition of, 217
 treatment of, 217

W

Walking sutures, 65
 definition of, 65
 material for, 65
 placement of, 65, 65f
 properties of, 66

Wedge recession, complication with, 312
Weight bearing, postoperative, 28-29
Welsh corgi, 290
Whipple's triad, 192
Wires, complications with, 279
Wobbler's syndrome, 359
Wolff's law, 5
Wound healing
 antineoplastic therapy and, 6
 categories of, 2
 causes of, 1
 characterization of, 1
 controversies, 6
 defect closure, 2
 definition of, 1
 dehiscence, 4
 epithelial migration, 2
 granulation tissue, 2
 growth-factors, 2
 local factor effect on, 2-3
 neovascularization, 2
 older animals v. younger, 6
 strength, 2
 systemic factor effect on, 3
 treatment of, 3
 understanding of, 1
Wounds
 lavage solutions for, 36
 strength of closed, 43

X

Xylazine, 15, 21, 187

Y

Yorkshire terriers, 121, 198, 206, 228, 309
Y-U pyloroplasty, 161, 162

Z

Zepp procedure, 81
Zollinger-Ellison syndrome, 193
Zygomatic duct, 85
Zygomatic gland, 84
 location of, 85